



Jornal Brasileiro de Patologia e Medicina Laboratorial

ISSN: 1676-2444

jbpm@sbpc.org.br, adagmar.andriolo@gmail.com

Sociedade Brasileira de Patologia Clínica/Medicina Laboratorial

ERRATA

Jornal Brasileiro de Patologia e Medicina Laboratorial, vol. 50, núm. 4, julho-agosto, 2014, p. 305

Sociedade Brasileira de Patologia Clínica/Medicina Laboratorial
Rio de Janeiro, Brasil

Available in: <http://www.redalyc.org/articulo.oa?id=393541983011>

- How to cite
- Complete issue
- More information about this article
- Journal's homepage in redalyc.org

redalyc.org

Scientific Information System

Network of Scientific Journals from Latin America, the Caribbean, Spain and Portugal

Non-profit academic project, developed under the open access initiative

Errata

O artigo “Solitary plexiform neurofibroma determining pyloric obstruction: a case report”, publicado no volume 50, número 3, do Jornal Brasileiro de Patologia e Medicina Laboratorial [JBPML. 2014; 50(3): 238-41], sofreu as seguintes alterações nas Figuras 2 e 3:

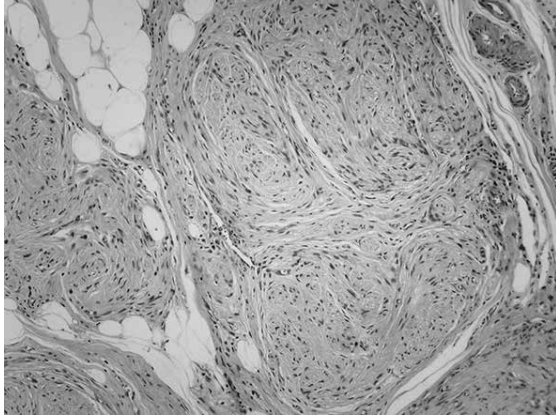

FIGURE 2 – *Plexiform neurofibroma: a benign soft tissue tumor composed of cells which have oval to elongate normochromatic nuclei, expanding the nerve fascicle, HE, 200×*
HE: hematoxylin and eosin stain.

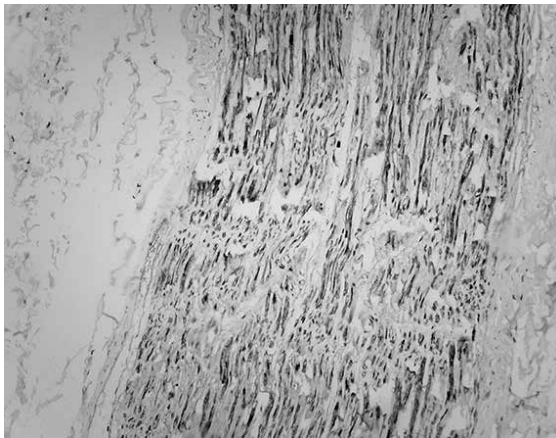

FIGURE 3 – *Plexiform neurofibroma: positive immunoreexpression for S100 antibody, streptavidin-biotin, 200×*