



Revista Colombiana de Anestesiología

ISSN: 0120-3347

SCARE-Sociedad Colombiana de Anestesiología y Reanimación

Echeverry-Marín, Piedad Cecilia; Bustamante-Vega, Ángela María
Anesthetic implications of muscular dystrophies
Revista Colombiana de Anestesiología, vol. 46, no. 3, 2018, July-September, pp. 228-239
SCARE-Sociedad Colombiana de Anestesiología y Reanimación

DOI: 10.1097/CJ9.0000000000000059

Available in: <http://www.redalyc.org/articulo.oa?id=195159729008>

- How to cite
- Complete issue
- More information about this article
- Journal's webpage in redalyc.org

UDEM  redalyc.org

Scientific Information System Redalyc
Network of Scientific Journals from Latin America and the Caribbean, Spain and Portugal

Project academic non-profit, developed under the open access initiative



Colombian Journal of Anesthesiology

Revista Colombiana de Anestesiología

www.revcolanest.com.co

OPEN

Wolters Kluwer

Anesthetic implications of muscular dystrophies *Implicaciones anestésicas de las distrofias musculares*

Piedad Cecilia Echeverry-Marín^a, Ángela María Bustamante-Vega^b

^a Instituto Roosevelt, Bogotá, Colombia

^b Fundación Universitaria de Ciencias de la Salud, Bogotá, Colombia.

Keywords: Muscular Dystrophies, Myotonic Dystrophy, Muscular Dystrophy, Duchenne, Myotonia Congenita, Anesthesia

Palabras clave: Distrofias Musculares, Distrofia Miotónica, Distrofia Muscular de Duchenne, Miotonía Congénita, Anestesia

Abstract

Introduction: Muscular dystrophies are a group of genetic diseases characterized by the compromised synthesis or regeneration of the muscle contractile proteins. Although they belong to the same group of diseases, they have different characteristics in their clinical presentation and in their genetic origin. These diseases are classified as orphan as they have a low incidence among the general population, but represent a huge anesthetic challenge, particularly among the pediatric population.

Objective: To describe the main clinical aspects of muscular dystrophies, their etiology, anesthetic implications, and the major complications that may occur during the perioperative management.

Methodology: A review article is discussed based on a systematic search of the literature to produce a descriptive review. The main source of information is case reports obtained from databases as PubMed, Google Scholar, and websites specialized in rare diseases, to describe the main anesthetic implications of muscular dystrophies.

Results: A total of 65 references were identified by the authors in accordance with the relevance of the topic for the final review.

Conclusion: Muscular dystrophies are a heterogeneous group of diseases that share a common etiology due to direct injury of the muscle fiber with a progressive and systemic compromise. Each type of muscular dystrophy is different in terms of its clinical presentation, genetic origin, and anesthetic risks which are

mainly cardiovascular complications due to malignant arrhythmias, acute rhabdomyolysis triggered by drugs used in anesthesia, and perioperative respiratory failure.

Resumen

Introducción: Las distrofias musculares son un grupo de enfermedades genéticas que se caracterizan por compromiso en la síntesis o regeneración de las proteínas contráctiles del músculo. Aunque pertenecen al mismo grupo de enfermedades tienen características muy diferentes en su presentación clínica y en su origen genético. Estas enfermedades se clasifican como huérfanas debido a que tienen una incidencia muy baja en la población general, pero representan un enorme reto anestésico, especialmente en la población pediátrica.

Objetivo: Describir los principales aspectos clínicos de las distrofias musculares, su etiología, implicaciones anestésicas y principales complicaciones que pueden ocurrir durante el perioperatorio.

Metodología: Se presenta un artículo de revisión basado en una búsqueda sistemática de la literatura para una revisión descriptiva, donde la principal fuente de información son los reportes de caso obtenidos en las bases de datos de pubmed, google académico y páginas web especializadas en enfermedades raras, con el propósito de describir las principales implicaciones anestésicas de este grupo de enfermedades.

How to cite this article: Echeverry-Marín PC, Bustamante-Vega AM. Anesthetic implications of muscular dystrophies. Rev Colomb Anesthesiol. 2018;46:228-239.

Read the Spanish version of this article at: <http://links.lww.com/RCA/A78>.

Copyright © 2018 Sociedad Colombiana de Anestesiología y Reanimación (S.C.A.R.E.). Published by Wolters Kluwer. This is an open access article under the CC BY-NC-ND license (<http://creativecommons.org/licenses/by-nc-nd/4.0/>).

Correspondence: Instituto Roosevelt, Carrera 4 Este No. 17-50, Bogotá, Colombia. E-mail: echeverrypiedad@gmail.com

Rev Colomb Anesthesiol (2018) 46:3

<http://dx.doi.org/10.1097/CJ9.0000000000000059>

Resultados: Se obtuvo un total de 65 referencias bibliográficas las cuales fueron seleccionadas por los autores de acuerdo con la relevancia del tema para la revisión final.

Conclusión: Las distrofias musculares son un grupo heterogéneo de enfermedades que comparten una etiología común que es la lesión directa en la fibra muscular con un compromiso sistémico progresivo. Se diferencian en su presentación clínica, origen genético y riesgos anestésicos que son principalmente complicaciones cardiovasculares por arritmias malignas, rabdomiolisis aguda desencadenada por fármacos utilizados en la anestesia y falla respiratoria perioperatoria.

Introduction

Muscular dystrophies are a set of more than 30 genetic diseases characterized by a compromised synthesis or regeneration of contractile proteins, which causes weakness and progressive degeneration of the skeletal muscles. Although they belong to the same group of diseases, they have very different characteristics in their clinical presentation and in their genetic origin. The incidence of these diseases varies around 1 case per every 10,000 to 100,000 life births.^{1,2} Although these are very rare diseases, they represent a huge anesthetic challenge, particularly among the pediatric population.

The purpose of this review is to describe the major clinical aspects of muscular dystrophies, the etiology, the anesthetic implications, and the most relevant complications that may arise over the perioperative period.

Methodology

PubMed, Google academic, and the web page of orphan-anesthesia databases were consulted, using the MeSH terms for each disease and the term MeSH: anesthesia (Table 1). The publications of the last 12 years in English or Spanish available as full text and relevant for anesthetic management were selected. The articles were chosen based on the principal authors (P.E.M. and A.M.B.), in accordance with the purpose of the review. The final selection and classification of the articles is described in Table 2 and Fig. 1. Due to the type of articles identified—mostly reports and case series—the decision was made not to make Grading of Recommendations Assessment, Development and Evaluation (GRADE) analyses to classify the evidence.

Muscular dystrophies description

Dystrophinopathies

This classification includes *Becker muscular dystrophy* and *Duchenne muscular dystrophy*. They are the same disease in

terms of their genetic origin: the dystrophy gene; however, they differ in terms of the dystrophin deficit which is almost complete in Duchenne's disease, but only partial in Becker's disease. This is why they have a very different clinical presentation.

Duchenne's disease is the most common and severe muscular dystrophy; the mean age of diagnosis is 3 to 5 years for Duchenne's dystrophy, whereas for Becker's dystrophy is adulthood.³ It presents mostly in males; however, some women carriers of the gene may present muscular or cardiac pathology.⁴⁻⁶

The clinical sign in Duchenne's disease is severe progressive muscular weakness that begins during childhood (approximately around 18 months of age), leading to a definite loss of gait at around 10 years of age, due to a pathological muscular reorganization with fatty infiltration and increased fibrous tissue that replaces the muscular tissue.³

The progressive course of Duchenne's dystrophy compromises the cardiac and respiratory function due to the involvement of the respiratory muscles. The overall survival of these patients is 20 to 30 years, and they die because of ventilatory failure in 90% of the cases and 10% due to heart failure.^{5,7,8} After 30 years, over 90% of the patients with Duchenne present cardiac involvement.⁵ The characteristic clinical findings are progressive weakness of the lower extremities, pseudohypertrophy of the gastrocnemius muscles (evident between 2 and 6 years of age), high levels of creatine kinase, chronic pulmonary disease featuring a restrictive pattern due to involvement of the respiratory and laryngeal muscles. During adolescence, there are signs of cardiomyopathy.^{5,8,9} These patients need frequent surgical procedures such as correction of neuromuscular scoliosis, orthopedic surgeries, muscular biopsies, and, in advanced stages, gastrostomies and tracheostomies.

Becker's dystrophy is characterized by muscular weakness of the lower extremities and the pelvis; its progression is slower than Duchenne's dystrophy as the dystrophin deficit is partial. Symptoms usually present during adolescence and patients may develop dilated cardiomyopathy at age 30 (never before 16 years old).⁹ The survival is longer, between 30 and 60 years, and although the patient experience less respiratory comorbidities,^{5,10} they present alterations in the electrocardiogram (EKG) in up to 75% of the cases, with a higher risk of developing heart failure.^{8,11}

The muscle contracture test with caffeine-halothane may be positive (sensitivity 95%–97% and specificity 80%–90%) for malignant hyperthermia. Nevertheless, this test yields abnormal contractures in patients with Becker and Duchenne muscular dystrophy, with higher incidence of false positives as the compromised myocytes are voltage dependent.⁶ Up to date, there are no other diagnostic methods to establish the genuine susceptibility of these patients to malignant hyperthermia.

Table 1. Search criteria for each disease

Disease	Search criteria	Result		
		Orphan anesthesia	PubMed	Google Scholar
Becker and Duchenne muscular dystrophy	(Muscular Dystrophy, Duchenne[MeSH Terms]) OR Cardiomyopathy, Dilated, X-Linked) OR Childhood Pseudohypertrophic Muscular Dystrophy) OR Duchenne-Type Progressive Muscular Dystrophy) OR Muscular Dystrophy, Pseudohypertrophic Progressive, Duchenne Type) OR Progressive Muscular Dystrophy, Duchenne Type) OR Pseudohypertrophic Childhood Muscular Dystrophy) OR Cardiomyopathy, Dilated, 3B) OR (Muscular Dystrophy, Duchenne and Becker Types)) OR Muscular Dystrophy, Pseudohypertrophic Progressive, Becker Type) OR Muscular Dystrophy, Becker Type) AND Anesthesia[MeSH Terms]	1	18	4
Steinert myotonic dystrophy	(((((((((Myotonic Dystrophy[MeSH Terms]) OR Dystrophies, Myotonic) OR Dystrophia Myotonica 1) OR Myotonia Atrophica) OR Steinert's Disease) OR Steinert Myotonic Dystrophy) OR Dystrophica, Myotonia) OR Myotonic Dystrophy, Congenital) OR PROMM (Proximal Myotonic Myopathy)) OR Myotonic Myopathy, Proximal) AND Anesthesia[MeSH Terms]	1	14	0
Ullrich muscular dystrophy	(((((((((Scleroatonic muscular dystrophy[MeSH Terms]) OR Ullrich scleroatonic muscular dystrophy) OR Ullrich congenital muscular dystrophy 1) OR Late onset scleroatonic familial myopathy) OR Muscular Dystrophy, Scleroatonic) OR Ullrich disease) OR Ullrich congenital muscular dystrophy) AND Anesthesia[MeSH Terms]	1	6	3
Limb-girdle muscular dystrophy	(((((((((Muscular Dystrophies, Limb-Girdle[MeSH Terms]) OR Myopathic Limb-Girdle Syndrome) OR Myopathic Limb-Girdle Syndrome) OR Limb-Girdle Syndrome) OR Limb-Girdle Muscular Dystrophies) AND Anesthesia[MeSH Terms]	1	6	0
Emery-Dreifuss dystrophy	((((((((((((((Muscular Dystrophy, Emery- Dreifuss[MeSH Terms]) OR Emery-Dreifuss Syndrome) OR Muscular Dystrophy, Emery- Dreifuss Type) OR X-Linked Emery-Dreifuss Muscular Dystrophy) OR Emery-Dreifuss Muscular Dystrophy, 1) OR Scapuloperoneal Syndrome, X Linked) OR X-Linked Scapuloperoneal Syndrome) OR Muscular Dystrophy, Scapuloperoneal) OR MYH7-Related Scapuloperoneal Myopathy) OR Benign Scapuloperoneal Muscular Dystrophy with Early Contractures) OR Autosomal Dominant Emery-Dreifuss Muscular Dystrophy) OR Scapuloilioperoneal Atrophy with Cardiopathy) OR (Muscular Dystrophy With Early Contractures And Cardiomyopathy, Autosomal Dominant)) OR Emery-Dreifuss Muscular Dystrophy 2) OR Hauptmann Thannhauser Muscular Dystrophy) OR Muscular Dystrophy, Emery-Dreifuss, Autosomal Recessive) AND Anesthesia[MeSH Terms]	1	6	0
Merosin-deficient congenital muscular dystrophy	(((((Muscular dystrophy congenital, merosin negative [MeSH Terms]) OR Muscular Dystrophy, Congenital Merosin-Deficient, 1A) OR Muscular Dystrophy, Congenital Merosin-Deficient) OR Merosin-deficient congenital muscular dystrophy) AND Anesthesia[MeSH Terms]	1	2	0

PROMM=proximal myotonic myopathy.

Source: Authors.

Table 2. Classification of the selected articles in accordance with the type of publication

Disease	Type of article					Total
	CR	CS	SR	RA	Other	
Becker and Duchenne muscular dystrophy	7	3	1	6	7	24
Steinert myotonic dystrophy	6	3	0	4	2	15
Ullrich congenital muscular dystrophy	4	3	0	2	1	10
Limb-girdle muscular dystrophy	3	0	0	1	2	6
Emery-Dreifus dystrophy	5	0	0	1	1	7
Merosin-deficient congenital muscular dystrophy	1	1	0	1	0	3

CR=case report; CS=case series; Other=consensus, expert recommendations, editorials, letters to the editor or correspondence; RA=review article' RS=systematic review.

Source: Authors.

Steinert myotonic dystrophy

This neuromuscular and multisystemic disease is characterized by abnormal sodium and chloride channels, produces distal, axial, pharyngeal, and respiratory muscle weakness associated with cardiac arrhythmias, cardiomyopathy, diabetes mellitus, thyroid dysfunction, and cognitive disorders.¹

Steinert myotonic dystrophy is classified into 2 types: muscular dystrophy type 1 (MD1) or classical muscular dystrophy (Steinert disease) of congenital nature due to alteration of the transcription of the genes encoding for chloride channels, insulin receptors, troponins, and N-methyl

De Aspartate (NMDA) receptors. It has a widely variable onset in life, with a very diverse presentation that may manifest between 10 and 40 years of age¹; and type 2 muscular dystrophy (MD2) or proximal myotonic myopathy, that usually presents in adults and has a lower anesthetic risk than type 1. Cognitive dysfunction, cardiomyopathy, and sudden death are more common in type 1 merosin-deficient.¹²⁻¹⁵

Myopathies associated with collagen type VI

Ullrich's congenital muscular dystrophy and limb-girdle muscular dystrophy belong in this group of pathologies.

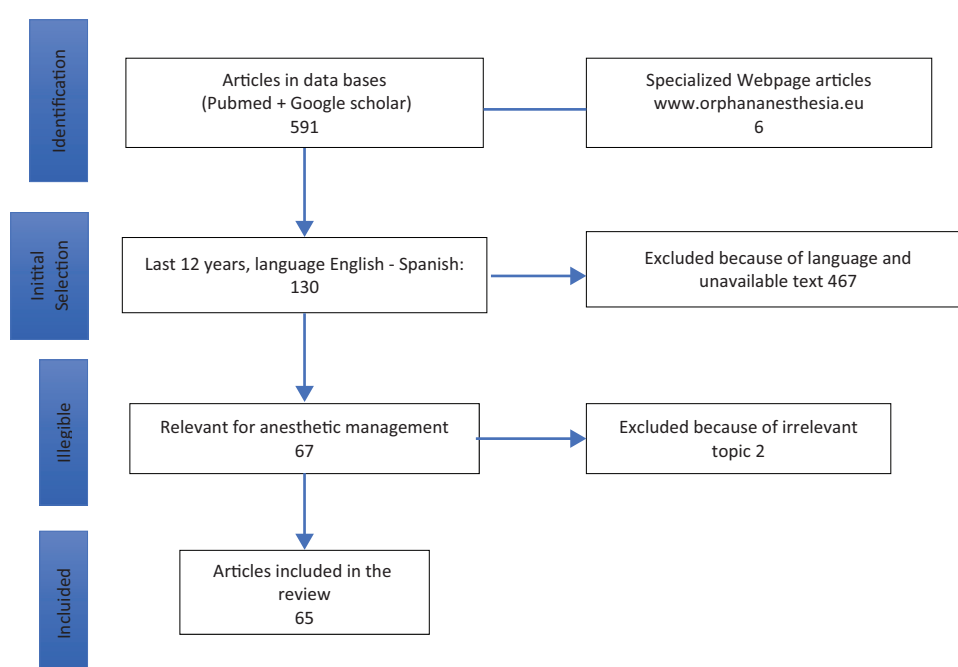

Figure 1. Algorithm for the selection of the articles included in the review.
Source: Authors.

Ulrich's disease is a severe neuromuscular disorder caused by mutations in the genes encoding for collagen VI, which is a fundamental glycoprotein of the extracellular matrix responsible for maintaining tissue integrity and provides a structural network to support cells in all tissues.^{16,17} It manifests since the neonatal period with congenital hypotony, and many patients are unable to walk, presenting proximal joint contractures, distal hyperlaxity with rapidly progressing scoliosis and normal intelligence, normal cardiac function, and normal or slightly elevated levels of creatinases.¹⁷⁻¹⁹ The usual survival extends to the second decade of life, and death occurs because of respiratory failure.²⁰⁻²² There is a more benign form of the disease called Bethlem myopathy or slowly progressive muscular dystrophy.

Limb-girdle muscular dystrophy

This is neuromuscular disease characterized by a maladjustment between the rupture of the muscle fiber and its repair. Its incidence is 1 case per 1500 life births. It manifests as proximal muscle weakness involving the pelvic girdle and the progressive scapular girdle, elevation of the creatinase levels and has a widely variable onset as it may present from infancy to adulthood.^{23,24} The diagnosis is difficult to make as the age of onset and the clinical presentation are very variable. The final diagnosis is determined with electromyography, clinical suspicion, muscle biopsy, immunohistochemistry, and genetics. Based on its genetic origin, it is classified into limb-girdle MD1 with autosomal dominant transmission and MD2 with autosomal recessive transmission. It is also classified based on the proteins involved, such as myotilin, lamina A/C, caveolin 3, calpain, dysferlin, sarcoglycans, inter alia.²⁴ Type 1 dystrophy exhibits cardiac manifestations such as malignant arrhythmias that require the implantation of cardiac defibrillators or pacemakers, and type 2, in which 50% of the cases develop dilated cardiomyopathy.²⁵

Emery-Dreifus muscular dystrophy

Characterized by a genetic mutation affecting the production of a 34-kDa protein in the A/C lamina, which is part of the nuclear membrane.²⁶⁻²⁸ The condition presents with joint contractures, particularly the Achilles tendon, the elbow, and the spine; subsequently, there is neck and lower back involvement, leading to spinal stiffness. In addition, there are cardiac conduction alterations and dilated cardiomyopathy, although the extent of the cardiac lesions does not correlate with the extent of the muscular lesion.²⁹ Flexure contractures develop around 4 to 5 years of age and gait may be preserved assisted with braces.^{26,27,30,31} Life expectancy is approximately 46 years and 12% of the patients die due to heart failure, whereas 46% present with sudden cardiac death.³¹

Although it has been reported that the in vitro muscle contracture test is negative for the risk of malignant hyperthermia, there are some publications in favor of the use of safe techniques such as total intravenous anesthesia (TIVA).³² Difficulties for intubation and for regional epidural and spinal anesthesia have been reported in these patients.

Merosin-deficient congenital muscular dystrophy

Merosin-deficient congenital muscular dystrophy belongs to the group of congenital muscular dystrophies and is the result of a merosin protein defect. Merosin protein surrounds the muscle fibers. The condition is characterized by progressive, severe muscle weakness with hypotony since birth, multiple contractures, deglutition disorders, scoliosis, severe restrictive lung disease, cardiac involvement ranging from branch blocks to dilated cardiomyopathy, in addition to elevated creatinase.^{2,33,34}

The most salient clinical characteristics of muscular dystrophies are described in Table 3.³⁵⁻⁴⁰

Anesthetic implications of muscular dystrophies

Pre-anesthetic evaluation

Patients with muscular dystrophy usually require orthopedic surgeries early in life, scoliosis correction, muscle biopsies, tendon release, or tendon transfers.^{3,41} In case of dystrophies affecting the heart, such as Steinert myotonic dystrophy, Emery-Dreifus, and limb-girdle, the patients will require anesthesia for implanting cardio defibrillators and pacemakers^{1,30,31,36,42} because of the high risk of sudden death caused by ventricular fibrillation, ventricular tachycardia, or complete heart block²⁶; in advanced stages, patients require tracheostomies, gastrostomies, and therapeutic or diagnostic procedures such as computerized tomography-scans and magnetic resonance image.²

The recommendation is a comprehensive evaluation of the patient's functional condition, with emphasis on the most affected organs based on the type of dystrophy. The difficult airway criteria should be assessed as these are frequently present in this type of patients, and any pressure ulcers due to chronic positions should be ruled out.

Table 4 describes the pre-surgical laboratory examinations and complementary tests that should be ordered to patients with muscular dystrophy undergoing surgery. The most frequent recommended tests are creatinase levels, Complete Blood Count (CBC) coagulation tests, echocardiogram, EKG, and lung function tests.

The forced vital capacity (FVC) and the forced expiratory volume in both supine decubitus and seating position should be evaluated. If FVC is below 50% of the expected

Table 3. Clinical characteristics of muscular dystrophies

Disease	Incidence and genetic origin	Diagnosis	Treatment
Dystrophinopathies: Duchene and Becker muscular dystrophy	1 in 3000, with a male prevalence Mutation in the dystrophin gene localized in chromosome Xp21 Up to 90% of the cases have a family history Duchenne's muscular dystrophy is the most frequent MD and currently the most severe	Clinical suspicion. Very high levels of creatin kinase, muscle biopsy, and genetic study	There is no curative treatment. Steroids are used to reduce the progression, supportive management, wheel chairs, and non-invasive ventilator support at home Patients require orthopedic surgeries, neuromuscular scoliosis correction, muscle biopsies, tracheostomy, gastrostomy
Diseases resulting from trinucleotide expansion: Steinert myotonic dystrophy or type 1 Type 3 muscular dystrophy or proximal myotonic myopathy	Autosomal dominant inheritance occurs because of repetition of CTG amino acids in the DMPK gene of chromosome 19q13 in type 1; or because of repetitions of the CCTG amino acids interfering with the synthesis or splicing of the ZNF9 gene of chromosome 3q21 in DM type 2 Affects both males and females Type 1 is more severe	Clinical suspicion confirmed with DNA analysis	Pacemaker or cardiac defibrillator. Multisystem disease that affects the heart, the endocrine system, the muscle system, and cataracts. Treatment is support and symptoms relief
Collagen type IV- associated myopathies: Ullrich congenital muscular dystrophy	Homozygous autosomal-recessive inheritance and heterozygous mutations of the COL6A1, COL6A2, and COL6A3 genes encoding for the alpha chains of collagen type VI in chromosome 21q22.3 and chromosome 2q37. Is one of rarer dystrophies. The most benign dystrophy known as Bethlem myopathy	Clinical suspicion, normal creatinkinase levels, or mildly elevated, muscle biopsy with immunohistochemistry showing the absence of collagen VI, and it is confirmed with a genetic study	Support therapy to improve the symptoms of the joint contractures with physical therapy, surgical release of joint contractures, gastrostomy for feeding, and non-invasive ventilation support Some cases receive cyclosporine A with partial improvement
Limb-girdle muscular dystrophy	Incidence of 1 per 15,000 births. Belongs to a heterogeneous group of muscular dystrophy with a large phenotypic variability. The anomaly is found in chromosome 15 with 15 genes responsible for the disease It has 2 types of inheritance: Autosomal recessive (LGMD 2) Autosomal dominant—(LGMD 1): 10% of the cases. Based on the proteins involved, the disease can be sub-classified: LGMD 1A h(myotilin) to (LGMD2L) (anoctamin 5), etc.	Electromyography, muscle biopsy, immunohistochemistry, and genetic testing	The treatment is supportive. Muscle contractures shall be prevented with physical therapy and some times with surgery
Emery-Dreifus dystrophy	Two types of inheritance variations: Recessive linked to X: Gen STA in chromosome Xq28, that encodes for protein lamina A/C, and autosomal dominant inheritance. Both types mainly affect males and causes defects in the proteins surrounding the nucleus of the muscle cell	Immunohistochemistry of the skin fibroblasts or of the cells of the oral mucosa is used	Betablockers, diuretics, vitamin supplements for managing cardiac symptoms Require the implantation of cardiac defibrillators and/or pace makers
Merosin-deficient congenital dystrophy	Autosomal recessive, due to mutation in the laminine Alpha 2 gene in chromosome 6q22-23, which results in absence of the Alpha 2 chain of laminin or merosin around the muscle cells. This is the most frequent congenital muscular dystrophy; although it belongs to the group of rare diseases, with an incidence of 1 per 21,500 life births	Elevated creatin kinase (CPK) levels, electromyography, and the confirmation is done with muscle biopsy	Support therapy. The prognosis is poor, with a very short survival during childhood

CBC=Complete Blood Count; CCTG=cytidine, cytidine, guanine, thymine; CPK=Creatin Phosphokinase; CTG=cytidine, thymine, guanine; DM=dystrophy myotonic; DMPK=dystrophia myotonia protein kinase; LGMD=Limb-Girdle Muscular Dystrophy; STA=Emerin was identified as a small gene: the STA gene in chromosome Xq28; VA=ventricular atrium; MD=merosin-deficient.

Source: Authors.

Table 4. Laboratory examinations and complementary tests recommended for the pre-anesthetic evaluation of patients with muscular dystrophies programmed for surgery

Lab tests required based on the system affected	Type of muscular dystrophy					
	Becker and Duchenne	Steinert	Ullrich	Limb-girdle	Emery-Dreifuss	Merosin deficiency
Respiratory Spirometry Arterial gases Chest X-ray	✓	✓ Plus: polysomnography	✓ Plus: polysomnography	✓	✓	✓
Cardiac Echocardiogram Electrocardiogram	✓	✓ Plus: electrophysiological study	✓	✓ Plus: physiological study	✓	✓ Plus: physiological study
Metabolic: Basal CPK Glycemia Electrolytes	✓	✓ Plus: thyroid function	✓	✓	✓	✓
Hematologic: CBC Coagulation tests Crossed-testing if major surgery	✓	✓	✓	✓	✓	✓

Source: Authors.

level, the patient is at high risk of requiring postoperative non-invasive ventilation.^{17,19,20,38,39} Occasionally, there may be a need to do additional tests to assess the diaphragmatic function; a dysfunctional diaphragmatic function requires non-invasive mechanical ventilation support before surgery.

The severity and high perioperative risk criteria are as follows:

PEP: peak expiratory pressure, LVEF: left ventricular ejection fraction.³⁹

Due to the incidence of malignant arrhythmia and sudden death in these patients, it is recommended to conduct electrophysiological studies, in particular for limb-girdle dystrophies, Steinert disease and Emery-Dreifuss.¹²

Anesthetic management

The anesthetic management of patients with muscular dystrophies is particularly difficult because of the risk of rhabdomyolysis leading to hyperkalemia and cardiac arrest, malignant arrhythmias, increased muscle weakness, airway management problems, and exacerbation of the respiratory failure. It is important to stress that the anesthetic risk depends on the type of surgery, the clinical condition of the individual patient, and the progression of

the disease; the following recommendations are general but sound clinical judgment should prevail for each particular patient.

Complete monitoring of these patients will require EKG, non-invasive blood pressure, capnography, pulse oximetry, temperature, diuresis, ventilation parameters, and neuromuscular relaxation.

The administration of glucose solutions is recommended to lower the risk of rhabdomyolysis and acute hyperkalemia⁴³; extended fasting shall be avoided and consideration of bronchoaspiration prophylaxis with H₂ antagonists, metoclopramide, and sodium citrate shall be considered.⁴⁴⁻⁴⁶

TIVA is beneficial for these patients.³ Propofol is the most commonly used hypnotic for the induction and maintenance of anesthesia in patients with Duchenne muscular dystrophy.⁴⁷ If the heart is affected, other options may be used, including etomidate and thiopental which have been successfully used in patients with myotonic dystrophies.⁴⁶ Volatile anesthetic agents are not used in most case reports, as these may trigger myotonia and crisis of rhabdomyolysis; nitrous oxide is the only inhaled agent used in around 34% to 78% of these reports.^{3,48} However, the use of sevoflurane has been reported for anesthetic induction in patients with muscular dystrophy with no associated complications. The reported events of rhabdomyolysis associated with expo-

sure to inhaled agents have 2 situations in common: first, the onset of the adverse event presents in the recovery area when patients are moved, and second, it is more frequent in children less than 8 years old, in whom the disease is less severe, but the muscular cell membrane is more instable and vulnerable to the development of rhabdomyolysis, even with normal muscular activity.^{45,48,49} For this reason, some authors conclude that the evidence is not strong enough to associate inhaled agents with adverse events such as rhabdomyolysis and that association is multifactorial, but there are safer anesthetic techniques.^{48,49} In myotonic dystrophy, halogenated agents are not contraindicated, but may increase the muscular weakness.^{1,12,50} Based on the author's experience, the recommendation is to use inhaled induction to facilitate catheterization of an intravenous access and immediately change to TIVA or regional anesthesia-associated sedation. This strategy shortens the time of exposure to anesthetics which theoretically lowers the probability of muscular contractures and rhabdomyolysis.

Opioids such as remifentanyl and fentanyl have proven to be safe in these patients.¹

Low-dose ketamine and midazolam have been reported as safe options for sedation-analgesia associated with regional techniques (spinal or epidural) in these patients.^{47,51,52} It should be highlighted that the onset of action of non-depolarizing muscle relaxants is faster, their behavior is erratic, with longer duration and a high risk of residual paralysis; hence, monitoring of the neuromuscular function is critical.^{9,53}

The most frequently used non-depolarizing muscle relaxant is rocuronium,^{47,48} which is able to neutralize its pharmacological action using a specific reversal agent. Although the use of sugamadex in patients with neuromuscular disorders has not been fully established and its role in patients with dystrophies and dilated cardiomyopathy is not totally clear; sugamadex use has been reported in patients with dystrophies and dilated cardiomyopathy,¹⁰ at a dose of 4 mg/kg (dose described for adults) with 100% recovery of the neuromuscular function, and minimal adverse cardiovascular events.⁵⁴ In contrast, neostigmine may trigger acute myotony, rhabdomyolysis, malignant arrhythmias, and heart failure.^{10,54} The risk of malignant hyperthermia is similar to that of the general population.⁵⁵

Regional caudal or epidural spinal anesthesia may be reliably and successfully used in these patients, although cases of myotonic contractures have been described in incomplete neuraxial block, and technically, it can be more challenging because of the spinal abnormalities.^{3,42,55-58}

Patients programmed for major surgery should receive anti-fibrinolytic therapy with tranexamic acid and blood-sparing techniques, as well as warming strategies with hot fluids and electric blankets to prevent hypothermia that may lead to myoclonic contractures and increased bleeding.^{47,58} These patients require complete monitoring,

including non-invasive blood pressure monitoring, capnography, cardioscope, pulse oximeter, airway pressure, temperature, urinary catheter, central venous catheter, and arterial line.^{3,59} It should be highlighted that fluid therapy in these patients should be done with potassium-free crystalloids, and there are no absolute contraindications to the use of colloids.⁶⁰

Special warnings for the anesthetic management of patients with muscular dystrophies

Patients with muscular dystrophy have an absolute contraindication to receive depolarizing muscle relaxants such as succinylcholine and care should be exercised with the use of inhaled anesthetics that may trigger a rhabdomyolysis crisis.^{8,47,55} The Food and Drug Administration in 1992 issued an alert to avoid succinylcholine in patients with a history of myopathies or unclear congenital hypotony. Inhaled anesthetics may be used with care in children with dystrophies and the pre-surgical potassium and creatine kinase levels must be monitored, in addition to cardiac function.⁹

Postoperative management and perioperative complications

Patients with muscular dystrophies must have an anesthetic recovery in intensive monitoring units, particularly in symptomatic patients following major abdominal surgery or when the muscle dysfunction is severe.⁵⁷ Good analgesia is a must as it reduces any respiratory complications. However, keep in mind that these patients are more sensitive to the effects of opiates (systemic and neuraxial) and therefore present a higher risk of respiratory depression, exacerbated gastrointestinal paresis, and increased risk of reflux, aspiration, and ventilation dysfunction. In case of respiratory depression following reversal of the neuromuscular relaxation, consider deferring the extubation 24 to 48 hours, or consider the use of non-invasive mechanical ventilation.⁵⁵

Non-steroidal anti-inflammatory drugs should be used with care as these may also trigger crises of rhabdomyolysis.⁴³ The use of intravenous or rectal paracetamol has been reported,^{61,62} regional epidural anesthesia, and ultrasound-guided plexus nerve block, as well as paravertebral blocks for thoracic procedures.^{61,63,64}

Patients with muscular dystrophy have a high risk of apnea and death following extubation, over the next 24 hours after surgery.⁵⁵

In the initial stages of the disease with mild involvement and preserved gait, sedation and analgesia with low-dose benzodiazepines and opioids may be used; however, in patients in advanced stages and with compromised respiratory function, the use of opioids and sedatives during the postoperative period should be avoided.^{3,45} If required, use them with care and keep the patient under strict surveillance in the intensive care unit.^{11,64}

Table 5. MIRS (muscular impairment rating scale) to classify muscular involvement in muscular dystrophy⁶⁵

Grade	Description
1	No muscular involvement
2	Minimal signs: Myotony, mandibular, and temporal weakness, facial weakness, weakness of the flexor muscles of the neck, lid ptosis, nasal voice, no distal weakness, except for the digital flexor of the hand
3	Distal weakness: No proximal weakness, except for the extensor of the elbow
4	Mild-to-moderate proximal weakness
5	Severe proximal weakness

Source: Authors.

For extubation, the recommendation is to do it with the patient awake, and if non-depolarizing muscle relaxants need to be used, complete reversal must be ensured to avoid residual relaxation.^{4,10,44,64}

Regardless of the anesthetic agent used, patients with dystrophies have a high risk of complications including respiratory failure, rhabdomyolysis, arrhythmias, cardiac arrest, and reactions similar to malignant hyperthermia that need acute symptomatic treatment, but fail to resolve with dantrolene.^{44,46,55,63,64} Patients with dystrophies may be classified based on the perioperative risk, in accordance with MIRS (muscular impairment rating scale); the risk is intermediate in grade MIRS 3, and very high in grades 4 and 5 (Table 5).⁶⁵ The surgical risk also increases in major surgery and in patients who were administered muscle relaxant. Table 6 describes the most frequent perioperative complications for each muscular dystrophy.

Table 6. The most frequent perioperative complications in dystrophies

Perioperative complications of patients with muscular dystrophies					
Type of dystrophy	Cardiac	Respiratory	Risk of rhabdomyolysis (produces hyperkalemia that results in cardiac arrest and death)	Prolonged awakening	Others
Becker and Duchene	Arrhythmias Cardiac arrest	Postoperative respiratory failure	✓	Associated with muscle relaxants	Hyperkalemia
Steinert	Arrhythmias Complete AV block Sudden death	Respiratory failure which is the cause of death in 40% of the cases	✓		
Ullrich		Respiratory failure and more often if the vital capacity is <40%	✓	✓	Airway problems Pressure ulcers or nerve lesions
Limb-girdle	Complete AV block Atrial fibrillation Pacemaker dysfunction		✓	✓	Adrenal insufficiency due to poor steroid management in the perioperative period
Emery-Dreifus	Complete AV block Cardiac failure Arrhythmias		✓	✓	
Merosine deficiency			✓		Difficult airway

Source: Authors.

Limitations

The purpose of this article is to do a review of the anesthetic implications in the most frequent dystrophies, based on a systematic literature review. However, due to the quality of the evidence—which is based on case reports, case series, and subject reviews—the information is presented as a descriptive review. Further studies are needed to contribute with a higher level of evidence, although probably this may be difficult due to the low frequency of this type of pathology, to show the safest anesthetic strategies in patients with muscular dystrophies. Up to now, we just have the shared experience of the authors and of the institutions devoted to care for patients with rare diseases; it must be highlighted that most of the available studies are case series in pediatric patients.

Conclusion

Muscular dystrophies are a group of congenital, heterogeneous diseases, with a different genetic origin and with widely variable clinical manifestations. All of them have significant anesthetic implications that represent a very high perioperative risk for patients, and require accurate knowledge to anticipate and provide specific management in each case. The main complications of muscular dystrophies are ventilator failure, malignant cardiac arrhythmias, hyperkalemia, rhabdomyolysis, cardiovascular instability, and sudden death. Although these diseases are apparently unrelated to malignant hyperthermia, they do share the need to avoid the use of depolarizing muscle relaxants and prefer the use of intravenous anesthetic techniques or regional anesthesia to reduce the risk of these complications, that could be associated with the use inhaled anesthetics. A careful pre-surgical evaluation is recommended to identify the general condition of each patient, the surgical risk, and to adopt a multidisciplinary approach that ensures the best perioperative care and reduces the complications associated with the disease and the management of anesthesia. It is mandatory to assess the risk/benefit of any surgical and anesthetic procedure in patients with muscular dystrophy, before an intervention.

Ethical disclosures

Protection of human and animal subjects. The authors declare that no experiments were performed on humans or animals for this study.

Right to privacy and informed consent. The authors declare that no patient data appear in this article.

Funding

The current article was financed with the author's personal resources.

Conflicts of interest

There are no conflicts of interests to disclose.

References

- Hoppe K, Reyher C, Jurkatt-Rott K, et al. Distrofia miotónica 1 y 2. 2014; [Cited 2017 Feb 6]. Available at: http://www.orphananesthesia.eu/en/component/docman/doc_download/186-distrofia-miotonica-1-y-2.html.
- Jimenez N, Linston D. Distrofia muscular congénita por deficiencia de merosina. 2013; [Cited 2017 Feb 6]. Available at: http://www.orphananesthesia.eu/en/component/docman/doc_download/132-distrofia-muscular-congenita-por-deficiencia-de-merosina.html.
- Munster T. Distrofia muscular de Duchenne. 2011; [Cited 2017 Feb 6]. Available at: http://www.orphananesthesia.eu/en/component/docman/doc_download/131-distrofia-muscular-de-duchenne.html.
- De Boer HD, Van Esmond J, Booij L, et al. Reversal of rocuronium-induced profound neuromuscular block by sugammadex in Duchenne muscular dystrophy. *Paediatr Anaesth* 2009;19:1226–1228.
- Gurnaney H, Brown A, Litman RS. Malignant hyperthermia and muscular dystrophies. *Anesth Analg* 2009;109:1043–1048.
- Hayes J, Veyckemans F, Bissonnette B. Duchenne muscular dystrophy: an old anesthesia problem revisited. *Paediatr Anaesth* 2008;18:100–106.
- Cheuk DK, Wong V, Wraige E, et al. Surgery for scoliosis in Duchenne muscular dystrophy. *Cochrane Database Syst Rev* 2007;24 1:CD005375.
- Segura LG, Lorenz JD, Weingarten TN, et al. Anesthesia and Duchenne or Becker muscular dystrophy: review of 117 anesthetic exposures. *Paediatr Anaesth* 2013;23:855–864.
- Driessen JJ. Neuromuscular and mitochondrial disorders: what is relevant to the anaesthesiologist? *Curr Opin Anaesthesiol* 2008;21:350.
- Shimauchi T, Yamaura K, Sugibe S, et al. Usefulness of sugammadex in a patient with Becker muscular dystrophy and dilated cardiomyopathy. *Acta Anaesthesiol Taiwan* 2014;52:146–148.
- Lerman J. Perioperative management of the paediatric patient with coexisting neuromuscular disease. *Br J Anaesth* 2011;107 (suppl 1):i79–i89.
- Veyckemans F, Scholtes JL. Myotonic dystrophies type 1 and 2: anesthetic care. *Paediatr Anaesth* 2013;23:794–803.
- Catena V, Del Monte DD, Rubini A, et al. Anesthesia and myotonic dystrophy (Steinert's syndrome). The role of total intravenous anesthesia with propofol, cisatracurium and remifentanyl. Case report. *Minerva Anestesiologica* 2007;73:475–479.
- Kirzinger L, Schmidt A, Kornblum C, et al. Side effects of anesthesia in DM2 as compared to DM1: a comparative retrospective study. *Eur J Neurol* 2010;17:842–845.
- Weingarten TN, Hofer RE, Milone M, et al. Anesthesia and myotonic dystrophy type 2: a case series. *Can J Anaesth* 2010; 57:248–255.
- Haliloglu G, Topaloglu H. Ullrich congenital muscular dystrophy. *Iran J Child Neurol* 2011;5:1–13.
- Yonekawa T, Nishino I. Ullrich congenital muscular dystrophy: clinicopathological features, natural history and pathomechanism(s). *J Neurol Neurosurg Psychiatry* 2015;86:280–287.
- Bozorgmehr B, Kariminejad A, Nafissi S, et al. Ullrich congenital muscular dystrophy (UCMD): clinical and genetic correlations. *Iran J Child Neurol* 2013;7:15–22.
- Park Y, Park MS, Sung DH, et al. Ullrich congenital muscular dystrophy possibly related with COL6A1 p.Gly302Arg variant. *Ann Rehabil Med* 2014;38:292–296.
- Prottengeier J, Shammass K, Smith J. Collagen VI-related myopathy. 2015; [Cited 2017 Feb 6]. Available at: http://www.orphananesthesia.eu/en/component/docman/doc_download/231-collagen-vi-related-myopathy.html.
- Miscione MT, Bruno F, Ripamonti C, et al. Body composition, muscle strength, and physical function of patients with Bethlem

- myopathy and Ullrich congenital muscular dystrophy. *Sci World J* 2013;2013:152684.
22. Kang PB, Morrison L, Iannaccone ST, et al. Evidence-based guideline summary: evaluation, diagnosis, and management of congenital muscular dystrophy Report of the Guideline Development Subcommittee of the American Academy of Neurology and the Practice Issues Review Panel of the American Association of Neuromuscular & Electrodiagnostic Medicine. *Neurology* 2015; 84:1369–1378.
 23. Lopez-Alvarez A, Roman-Fernandez A. Limb-girdle muscular dystrophy. 2015; [Cited 2017 Feb 6]. Available at: http://www.orphananesthesia.eu/en/component/docman/doc_download/200-limb-girdle-muscular-dystrophy.html.
 24. Allen T, Maguire S. Anaesthetic management of a woman with autosomal recessive limb-girdle muscular dystrophy for emergency caesarean section. *Int J Obstet Anesth* 2007;16:370–374.
 25. Richa FC. Anaesthetic management of a patient with limb-girdle muscular dystrophy for laparoscopic cholecystectomy. *Eur J Anaesthesiol* 2011;28:72–73.
 26. Kim OM, Elliott D. Elective caesarean section for a woman with Emery-Dreifuss muscular dystrophy. *Anaesth Intensive Care* 2010;38:744–747.
 27. Shende D, Agarwal R. Anaesthetic management of a patient with Emery-Dreifuss muscular dystrophy. *Anaesth Intensive Care* 2002;30:372–375.
 28. Ozer Y, Medical A. An anaesthetic approach to a case with Emery-Dreifuss muscular dystrophy. *J Neurol Sci Turk* 2005;22: 195–199. 26.
 29. Funnell A. Recomendaciones para anestesia en pacientes que sufren de Distrofia muscular de Emery-Dreifuss (DMED). 2014; [Cited 2017 Feb 6]. Available at: http://www.orphananesthesia.eu/en/component/docman/doc_download/129-distrofia-muscular-de-emery-dreifuss-dmed.html.
 30. Aldwinckle RJ, Carr AS. The anaesthetic management of a patient with Emery-Dreifuss muscular dystrophy for orthopedic surgery. *Can J Anaesth* 2002;49:467–470.
 31. Funnell A, Morgan J, McFadzean W. Anaesthesia and orphan disease: management of cardiac and perioperative risks in a patient with Emery-Dreifuss muscular dystrophy. *Euro J Anaesthesiol* 2012;29:593–604.
 32. Schuster F, Wessig C, Schimmer C, et al. In vitro contracture test results and anaesthetic management of a patient with Emery-Dreifuss muscular dystrophy for cardiac transplantation. *Case Rep Anesthesiol* 2015;2012:349046.
 33. Jimenez N, Song K, Lynn AM. Hemodynamic instability during prone spine surgery in a patient with merosin-deficient congenital muscular dystrophy. *Paediatr Anaesth* 2013;23:294–296.
 34. Scrivener TA, Ross SM, Street NE, et al. A case series of general anesthesia in children with laminin alpha2 (merosin)-deficient congenital muscular dystrophy. *Paediatr Anaesth* 2014;24: 464–465.
 35. Apiliogullari S, Oc B, Kara I, et al. Unilateral spinal anesthesia in a pediatric patient with Duchenne muscular dystrophy: a case report. *Paediatr Anaesth* 2013;23:1106–1107.
 36. Pickard A, Lobo C, Stoddard PA. The effect of rocuronium and sugammadex on neuromuscular blockade in a child with congenital myotonic dystrophy type 1. *Paediatr Anaesth* 2013; 23:871–873.
 37. Vandenberghe W, Jacobs TF, Plasschaert FS, et al. Anesthesia and perioperative management for a patient with Ullrich syndrome undergoing surgery for scoliosis. *Acta Anaesthesiol Belg* 2010; 61:43–47.
 38. Carrasco-Marina ML, Quijano-Roy S, Iglesias-Escalera G, et al. Ullrich congenital muscular dystrophy. The usefulness of muscular magnetic resonance imaging in its diagnosis. *Rev Neurol* 2015;61:44–46.
 39. Khirani S, Dabai I, Amadeo A, et al. The value of respiratory muscle testing in a child with congenital muscular dystrophy. *Respirol Case Rep* 2014;2:95–98.
 40. Anta Redondo D, Ruiz Lopez JJ, Gredilla Diaz E, et al. Anesthesia for cesarean section in a patient with limb-girdle muscular dystrophy. *Rev Esp Anesthesiol Reanim* 2008;55:651–652.
 41. Miles F, Dare T. Scoliosis repair in a teenager with Duchenne's muscular dystrophy: who calls the shots? *Paediatr Anaesth* 2009;19:1022–1024.
 42. Bisinotto FM, Fabri DC, Calçado MS, et al. Anesthesia for video-laparoscopic cholecystectomy in a patient with Steinert disease. Case report and review of the literature. *Rev Bras Anesthesiol* 2010;60:105–110.
 43. Hopkins PM. Anaesthesia and the sex-linked dystrophies: between a rock and a hard place. *Br J Anaesth* 2010;104: 397–400.
 44. Caliskan E, Sener M, Kocum A, et al. Duchenne muscular dystrophy: how I do it? Regional or general anesthesia? *Paediatr Anaesth* 2009;19:624–625.
 45. Van Obbergh LJ, Corteel J, Papadopoulos J, et al. Anesthesia for a child suffering from a deletion in the Xp21 loci resulting in Duchenne disease, glycerol kinase deficiency and congenital adrenal hypoplasia. *Paediatr Anaesth* 2011;21:1085–1087.
 46. Ferschl M, Moxley R, Day JW, et al. Practical suggestions for the anesthetic management of a myotonic dystrophy patient. Myotonic dystrophy foundation toolkit. 2013;73–80. [Cited 2017 Feb 6]. Available at: www.mda.org.nz/media/2496/Anesthesia_Guidelines_2015.pdf.
 47. Muenster T, Mueller C, Forst J, et al. Anaesthetic management in patients with Duchenne muscular dystrophy undergoing orthopaedic surgery: a review of 232 cases. *Eur J Anaesthesiol* 2012;29:489–494.
 48. Schwartz D. Regarding: muscular dystrophy and the safety of inhalational agents. *Paediatr Anaesth* 2007;17:96author reply 96–97.
 49. Yemen TA, McClain C. Muscular dystrophy, anesthesia and the safety of inhalational agents revisited; again. *Pediatr Anesth* 2006;16:105–108.
 50. Veyckemans F. Can inhalation agents be used in the presence of a child with myopathy? *Curr Opin Anaesthesiol* 2010;23:348–355.
 51. Baticon Escudero PM, Marcos Vidal JM, Ramos Fernandez R. Incomplete axillary block and sedation with ketamine in a patient with myotonic dystrophy. *Rev Esp Anesthesiol Reanim* 2008;55: 60–61.
 52. El-Dawlatly A, Aldohayan A, Nawaz S, et al. Anesthetic management of a patient with myotonic dystrophy for laparoscopic cholecystectomy: a case report. *Middle East J Anaesthesiol* 2008;19:1135–1140.
 53. Muenster T, Schmidt J, Wick S, et al. Rocuronium 0.3mgkg⁻¹ (ED95) induces a normal peak effect but an altered time course of neuromuscular block in patients with Duchenne's muscular dystrophy. *Paediatr Anaesth* 2006;16:840–845.
 54. Stourac P, Krikava I, Seidlova J, et al. Sugammadex in a parturient with myotonic dystrophy. *Br J Anaesth* 2013;110:657–658.
 55. Birnkrant DJ, Panitch HB, Benditt JO, et al. American College of Chest Physicians consensus statement on the respiratory and related management of patients with Duchenne muscular dystrophy undergoing anesthesia or sedation. *Chest* 2007;132: 1977–1986.
 56. Sivathondan D. Myotonic dystrophy and pain management of a patient undergoing total abdominal hysterectomy in a metropolitan general hospital. *Anaesth Intensive Care* 2006; 34:506–509.
 57. Chuang MC, Duggan LV, Van Heest RD, et al. Laparoscopic cholecystectomy under spinal anesthesia in a patient with limb-girdle muscular dystrophy. *Can J Anaesth* 2013;60:1276–1277.
 58. Klompé L, Lance M, Van der Woerd D, et al. Anaesthesiological and ventilatory precautions during cardiac surgery in Steinert's disease. *J Card Surg* 2007;22:74–75.
 59. Kocabas S, Yedincoklu D, Askar F, et al. Anesthetic management of a child with Duchenne muscular dystrophy undergoing correction of Fallot's Tetralogy. *Paediatr Anaesth* 2008;18:448–450.
 60. Vieito M, Plaja I, Vilaplana J, et al. Anesthesia with sevoflurane for tonsillectomy in a boy with Duchenne muscular dystrophy. *Rev Esp Anesthesiol Reanim* 2006;53:437–441.
 61. Vandepitte C, Gautier P, Bellen P, et al. Use of ultrasound-guided intercostal nerve block as a sole anaesthetic technique in a high-risk patient with Duchenne muscular dystrophy. *Acta Anaesthesiol Belg* 2013;64:91–94.

62. Errando CL, Perez-Caballero P. Anaesthetic management in patients with Duchenne muscular dystrophy. *Eur J Anaesthesiol* 2013;30:257.
63. Sinclair JL, Reed PW. Risk factors for perioperative adverse events in children with myotonic dystrophy. *Paediatr Anaesth* 2009;19:740-747.
64. Kocum A, Sener M, Caliskan E, et al. Anesthetic management for a child with unknown type of limb-girdle muscular dystrophy. *Pediatr Int* 2010;52:e37-e38.
65. Mathieu J, Boivin H, Meunier D, et al. Assessment of a disease-specific muscular impairment rating scale in myotonic dystrophy. *Neurology* 2001;56:336-340.