



CES Medicina  
ISSN: 0120-8705  
ISSN: 2215-9177  
Universidad CES

Reina, Carlos Eduardo; Concha, Sandra Patricia; Lasso, Rubén Eduardo; Bermúdez, Fernando; Agudelo, María Teresa  
Diffuse alveolar hemorrhage syndrome secondary to bocavirus and rhinovirus infection in a pediatric patient  
CES Medicina, vol. 32, no. 1, 2018, January-April, pp. 53-60  
Universidad CES

DOI: <https://doi.org/10.21615/cesmedicina.32.1.6>

Available in: <https://www.redalyc.org/articulo.oa?id=261157133007>

- How to cite
- Complete issue
- More information about this article
- Journal's webpage in [redalyc.org](https://www.redalyc.org)



Scientific Information System Redalyc  
Network of Scientific Journals from Latin America and the Caribbean, Spain and Portugal

Project academic non-profit, developed under the open access initiative

## Case report

# Diffuse alveolar hemorrhage syndrome secondary to bocavirus and rhinovirus infection in a pediatric patient

*Síndrome de hemorragia alveolar difusa secundaria a coinfección por Rhinovirus y Bocavirus en un paciente pediátrico*

**Carlos Eduardo Reina<sup>1✉</sup>, Sandra Patricia Concha<sup>2</sup>, Rubén Eduardo Lasso<sup>2</sup>, Fernando Bermúdez<sup>2</sup>, María Teresa Agudelo<sup>3</sup>**

## Date correspondence:

Received: February 20, 2015.

Revised: September 11, 2017.

Accepted: October 31, 2017.

## How to cite:

Reina CE, Concha SP, Lasso RE, Bermudez F, Agudelo MT. Diffuse alveolar hemorrhage syndrome secondary to Rhinovirus and Bocavirus coinfection in a pediatric patient. Rev CES Medicina. 2018; 32(1): 53-60.

[Open access](#)

[© Derecho de autor](#)

[Licencia creative commons](#)

[Ética de publicaciones](#)

[Revisión por pares](#)

[Gestión por Open Journal System](#)

DOI: [http://dx.doi.org/10.21615/](http://dx.doi.org/10.21615/cesmedicina.32.1.6)

[cesmedicina.32.1.6](#)

ISSN 0120-8705

e-ISSN 2215-9177

[Comparte](#)



## Abstract

The diffuse alveolar hemorrhage syndrome is characterized by the presence of blood in the pulmonary alveolus from arterioles, venules and pulmonary capillaries, as a consequence of the lesion of the alveolar wall and without an endobronchial alteration. Its presentation includes a classic triad of hemoptysis, anemia and diffuse alveolar infiltrates. It's a rare but potentially fatal entity and there are no clear data on its real incidence in the pediatric population. We present the case of a previously healthy pediatric patient, immunocompetent, who presented diffuse alveolar hemorrhage syndrome with secondary ventilatory failure. After discarding all possible etiologies, coinfection by Rhinovirus and human Bocavirus was detected through the polymerase chain reaction, determining them as causal factors of the event. Recently, viral infections have been postulated as causing serious lung disease, especially coinfection in immunocompromised patients, in this case Rhinovirus and human Bocavirus; however there are no reports on the syndrome caused by these viruses.

**Keywords:** Diffuse alveolar hemorrhage; Respiratory failure; Rhinovirus; Human Bocavirus.

## Resumen

El síndrome de hemorragia alveolar difusa se caracteriza por la presencia de sangre los alveolos pulmonar procedente de arteriolas, vénulas y capilares pulmonares, como consecuencia de la lesión de la pared alveolar y sin identificársele una alteración endobronquial. Su presentación incluye una triada clásica de hemoptisis, anemia e infiltrados alveolares difusos. Es una entidad poco frecuente aunque potencialmente fatal y no hay datos claros de su real incidencia en la población pediátrica. Se presenta el caso de un paciente pediátrico previamente sano, inmunocompetente, quien presentó síndrome de hemorragia alveolar difusa con falla ventilatoria secundaria. Después de descartar todas las posibles etiologías, se detectó, a través de reacción en cadena de polimerasa, coinfección por Rhinovirus y

**About the authors:**

1 Fellow de cuidado crítico pediátrico – Universidad CES.

2 Pediatra intensivista, Clínica Valle del Lili. Cali-Colombia.

3 Jefe Unidad de cuidado intensivo pediátrico Clínica Valle del Lili. Cali-Colombia.

Diffuse alveolar hemorrhage syndrome is characterized by the presence of blood in the pulmonary alveolus from arterioles, venules and pulmonary capillaries, as a consequence of a lesion of the alveolar wall and without an endobronchial alteration.

Bocavirus humano, determinándolos como causales del evento. Recientemente se postula las infecciones virales como causantes de enfermedad pulmonar grave, en especial la coinfección en pacientes inmunocomprometidos, en este caso Rhinovirus y Bocavirus humano, sin embargo no existen reportes sobre el síndrome causada por estos virus.

**Palabras clave:** Hemorragia alveolar difusa; Falla respiratoria; Rhinovirus; Bocavirus humano.

**Introduction**

Diffuse alveolar hemorrhage syndrome is characterized by the presence of blood in the pulmonary alveolus from arterioles, venules and pulmonary capillaries, as a consequence of a lesion of the alveolar wall and without an endobronchial alteration. Its presentation includes a classic triad of hemoptysis, anemia and diffuse alveolar infiltrates. It's a rare but potentially fatal entity and there are no clear data on its real incidence in the pediatric population.

Recently, Rhinovirus infection has been postulated as a cause of severe respiratory infection, mainly in patients older than one year and the severity of the disease seems to be related to viral coinfection. In 70% of the cases the infection by human Bocavirus presents coinfection with Rhinovirus; some studies suggest that this coinfection is associated with serious infections of the lower respiratory tract, especially in immunocompromised patients; however, there are no reports in the literature as causal agents of diffuse alveolar hemorrhage syndrome in children, except in immunocompetent patients (1-3).

We report the case of a pediatric patient, immunocompetent, with diffuse alveolar hemorrhage syndrome. For the presentation of this case, the written consent was requested from the patient's mother who authorized the publication of the clinical history data and the relevant paraclinical findings.

**Clinical case**

She was a four-year-old girl, previously healthy and without significant clinical history, with five days of respiratory symptoms: hyaline rhinorrhea, productive cough and fever of 38.5 ° C. At 48 hours, she was admitted to a hospital with signs of respiratory distress and a presumptive diagnosis of community-acquired pneumonia.

The chest radiograph showed signs of pneumonic consolidation in the right middle and upper lobes. Oxygen therapy and treatment with ceftriaxone and clindamycin were started.

Due to her respiratory deterioration she was transferred to a center of higher level of complexity (level 3), entering to the pediatric critical care unit in ventilatory failure (arterial oxygen saturation -SatO<sub>2</sub>- of 75% with inspired fraction of oxygen -FiO<sub>2</sub>- at 100%), requiring oro-tracheal intubation and mechanical ventilation was initiated (assisted / controlled mode, respiratory rate: 20, PEEP: 8, PIP: 25, FiO<sub>2</sub>: 50%). The paraclinics reported: normal blood count, C-reactive protein 16 mg/dL (normal value 0 - 0.5), renal function and uroanalysis were normal.

A new chest X-ray showed progression of the opacities, so were performed blood cultures and nasopharyngeal swab for the detection by immunofluorescence of respiratory syncytial virus and influenza A and B viruses, whose results were negative. A computed tomography of the thorax was requested, showing generalized ground-

glass lesions with parenchymal consolidation of multifocal pulmonary appearance, suggestive of alveolar hemorrhage associated with a possible infectious process ([Figure 1](#)).

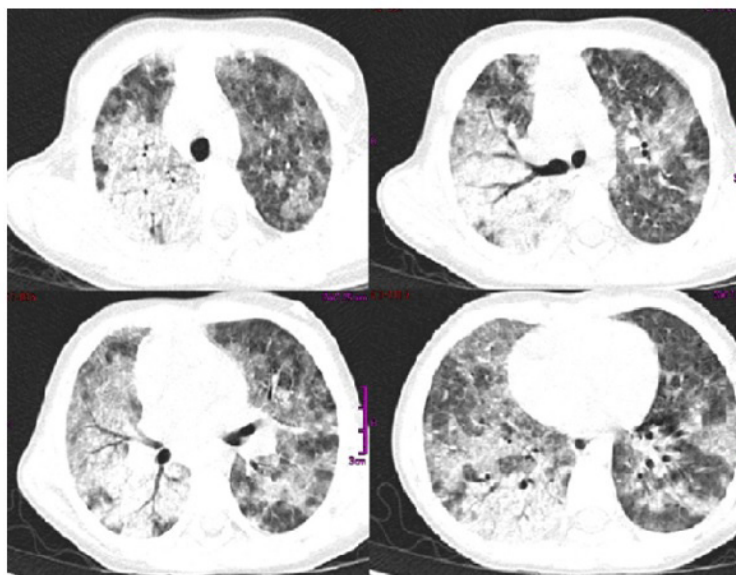

**Figure 1.** Chest CT scan. Bilateral multifocal frosted glass pattern. Pneumonic parenchymal consolidation in the right lung

Neumology service performed a fibrobronchoscopy that reported: normality in the anatomy of the bronchial tree, with hyperemic mucosa and diffuse mild bleeding, coming from all the lung segments.

The patient presented rutilant bleeding by tracheal tube with hemoglobin drop of 4 gr/dL in relation to the admission value, severe respiratory acidosis (pH: 7.2, pCO<sub>2</sub>: 68, pO<sub>2</sub>: 123, HCO<sub>3</sub>: 21, satO<sub>2</sub>: 94%; be: -5). Before clinical decompensation, she was sedated and relaxed with protective ventilatory management and antibiotic therapy was scaled with vancomycin and piperacillin tazobactam, as well as oseltamivir. An immunological profile was requested, initiating empirically pulses with methylprednisolone and referred to a more complex level of care (level 4).

In this new institution she entered in regular conditions, with conventional ventilatory support, compensated gasometry, normal coagulation times; repeated infectious tests and immunological profile and echocardiogram was performed that was reported normal; also kidney and liver functions were normal.

Neumology service performed a fibrobronchoscopy that reported: normality in the anatomy of the bronchial tree, with hyperemic mucosa and diffuse mild bleeding, coming from all the lung segments. Samples were taken in the bronchoalveolar lavage for microbiological studies ([Table 1](#)). Given the findings, a syndrome of diffuse alveolar hemorrhage with an infectious cause to be defined was considered as the first etiological possibility.

In the evaluation performed by pediatric rheumatology no skin lesions, vasculitic lesions or joint alterations were found and the immune profile was negative for all tests (anti-cardiolipins, rheumatoid factor, antiphospholipid antibodies, antinuclear antibodies, total extractable antinuclear antibodies, anti-DNA, anti-cytoplasmic antibodies of neutrophils -ANCAS-, anti-basal membrane antibodies and human immunodeficiency virus). However, they indicated five-day treatment of methylprednisolone in pulses.

Diagnostic support was requested from the microbiological laboratory in order to discard possible infectious agents: blood cultures, urine test, bronchoalveolar lavage, purified protein derivative, which were all negative; while the polymerase chain reaction in pharyngeal swab was positive for Rhinovirus and human Bocavirus ([Table 1](#)).

**Table 1.** Microbiological diagnosis

<i><b>Prueba</b></i>	<i><b>Resultado</b></i>
Blood cultures and urine cultures	Negative
Bacillus acid resistant alcohol	Negative
Nasopharyngeal swab	RSV and Influenza A and B
Nasopharyngeal swab: CPR for human RV	Positive
Nasopharyngeal swab: CPR for human HBoV	Positive
Rhinovirus and Bocavirus viral load:	Not available
PCR for Mycobacterium tuberculosis	Negative
Stains: Silver methanamine, Ouramine, Ziehl-Neelsen, Ramanosky Wright, KOH, Galactomannan antigen Aspergillus, Hemosiderophagous	Negative
bacteria Culture	Negative

Studies by Immunopediatrics (immune profile, cytometry and lymphocyte subpopulation) ruled out immunodeficiency. The patient had marked improvement allowing extubation at 72 hours, leaving the intensive care unit on the fifth day, discontinuing vancomycin and completing seven days of piperacillin / tazobactam and was discharged without apparent sequelae.

## Review of the literature

In this report, a four-year-old girl, immunocompetent, who presented alveolar hemorrhage with clinical criteria and images such as chest CT, fibrobronchoscopy and bronchial-alveolar lavage confirmatory of the disease. The etiological search ruled out an immune cause and the results of microbiological laboratory and molecular biology led to conclude that the presentation of the syndrome was secondary to coinfection by Rhinovirus and human Bocavirus.

The syndrome of diffuse alveolar hemorrhage is characterized by the presence of blood in the alveolar space, coming from arterioles, venules and pulmonary capillaries, as a consequence of the lesion of the wall of the alveoli (1). It is an uncommon but potentially lethal entity in children, although there is no clear data on its actual epidemiological behavior ([1-3](#)).

It is manifested as the association of hemoptysis, pulmonary opacities on chest radiography, cough of acute or subacute onset, anemia and hypoxemic respiratory distress, because of the accumulation of intra-alveolar red blood cells, from the alveolar capillaries and, less frequently, of the pre-capillary arterioles or of the post-capillary veins ([4-6](#)). Up to 40% of cases might occur without hemoptysis and with mortality of 20 to 30%.

In immunocompetent patients have been found more than 100 causes of the syndrome. They might be grouped into three large groups (autoimmune, cardiovascular and of unknown origin). However, occasionally the etiology remains unknown ([Table 2](#)) ([7-9](#)).

It is manifested as the association of hemoptysis, pulmonary opacities on chest radiography, cough of acute or subacute onset, anemia and hypoxemic respiratory distress, because of the accumulation of intra-alveolar red blood cells.

**Table 2.** Differential diagnosis of diffuse alveolar hemorrhage syndrome

Mediación inmune	No inmune
Vasculitis associated neutrophil cytoplasmic antibodies (ANCA)	Heart disease - Left ventricular dysfunction - Valvular disease
Granulomatosis with polyangiitis	
- Microscopic polyangiitis	Infection
- Eosinophilic granulomatosis	
- Capillaritis isolated lung	
Anti-glomerular basement membrane antibodies syndrome	Drugs
Connective tissue diseases	
- Lupus erythematosus	Acute respiratory distress syndrome
- Rheumatoid arthritis	
- Inflammatory myopathy	
Sd. Antiphospholipid antibodies Sd	Idiopathic pulmonary hemosiderosis
Henoch Shönlein purple	Coagulopathy
Immunoglobulin A vasculitis	Exposure to radiation
Cryoglobulinemic vasculitis	Occupational exposure
Behcet's disease	Crack / cocaine inhalation
Pulmonary graft reject	Hypocomplementemic vasculitis
Drug-induced vasculitis	Bone marrow transplant

To confirm the diagnosis, early bronchoscopy with bronchoalveolar lavage is indicated, finding hemosiderin in the alveolar macrophages; however, the sensitivity is low to define the cause of the hemorrhage ([1,9-11](#)).

To confirm the diagnosis, early bronchoscopy with bronchoalveolar lavage is indicated, finding hemosiderin in the alveolar macrophages; however, the sensitivity is low to define the cause of the hemorrhage.

In immunocompetent patients, pulmonary infection is rarely associated with the syndrome; however, there are more reports of infectious diseases that trigger severe disease and alveolar hemorrhage, with worse outcomes ([4,5](#)).

*Cytomegalovirus*, *Adenovirus*, *Aspergillus spp*, *Mycoplasma spp*, *Legionella spp*, *Hantavirus*, *Mycobacterium tuberculosis* and *Strongyloides spp*. Infections are more frequent in immunodeficient patients; whereas in immunocompetent patients the most associated infectious etiology is *Influenza A / H1N1 Virus*, *Dengue Virus*, *Leptospira spp*, *Plasmodium spp* and *Staphylococcus aureus*, in addition to sometimes undetected viral infections behaving as a serious and rare complication ([8,12-14](#)).

Recent advances in molecular techniques have allowed the diagnosis of emerging viral pathogens such as *Rhinovirus*, *Metapneumovirus*, *Influenza A / H1N1*, *HBoV*, *Polyomavirus* and *Parechovirus*, among others, in severe respiratory disease ([3,15-16](#)).

The human Rhinovirus is one of the most important causes of respiratory infections, mostly associated with common cold, especially in children, with those over one year more susceptible and with more severe affection ([14](#), [16](#), [17](#)).

Also, human Bocavirus infections, due to their ability to persist long time in the mucosa of the respiratory tract, seem to have a more aggressive behavior when it is associated with another virus, especially with Rhinovirus, reaching co-infection rates of up to 83%, acting as exacerbating factor and increased the severity of respiratory infection by other pathogens ([18,19,21](#)).

Having as factors of serious illness elevated levels of viral load, coinfection with other viruses, children older than one year and hospitalized patients or suffering a chronic disease; although studies have detected a high rate of carriers, which makes it difficult to conclude that this alone, would have a preponderant role in the etiology of acute respiratory disease ([20,21](#)).

No reports of diffuse alveolar hemorrhage syndrome were found due to coinfection by these viruses, but more and more reports confirm the generation of severe disease by these emerging viral pathogens.

Hemoptysis is the major clinical sign, which might develop acutely or over a period of days to weeks; however, it may be initially absent up to 33%. Some patients have anemia secondary to bleeding, acute respiratory failure requiring mechanical ventilation. The severity of the disease is variable and, in some cases, fatal ([1,5-7](#)).

No reports of diffuse alveolar hemorrhage syndrome were found due to coinfection by these viruses, but more and more reports confirm the generation of severe disease by these emerging viral pathogens.

Chest radiography may show diffuse alveolar opacities of alveolar occupation and acute onset. Chest tomography may show nonspecific findings; however, it is common to see different degrees of frosted glass pattern occupying much of the lung fields. Histopathology is characterized by intralveolar red blood cells and fibrin, with accumulation of hemosiderin within the macrophages (siderophagia) ([4-6](#)).

Once the diagnosis is made, the cause must be established to begin immediate treatment and improve outcomes. Recurrent episodes of diffuse alveolar hemorrhage syndrome produce pulmonary interstitial fibrosis and restrictive functional changes ([4,5](#)).

Lung biopsy will clarify the etiological cause, immunofluorescence can provide information about immune deposits and the polymerase chain reaction will define the infectious etiology ([1, 7,15](#)).

The treatment is aimed at establishing the basic diagnosis, providing respiratory support and preventing the progression of microcirculatory damage, typically with steroids and different immunosuppressive agents ([11](#)). In some cases, advanced therapies such as rituximab and plasmapheresis will be required, especially in cases with associated vasculitis and there is no response to steroid management ([19](#)).

## Conclusion

The diffuse alveolar hemorrhage syndrome is an entity with high Morbi-mortality and although the main etiology is due to autoimmune diseases, reports of non-immune causes are becoming more common, specifically due to respiratory infectious processes, where viruses take great relevance. There are no reports in the literature of diffuse alveolar hemorrhage syndrome due to Rhinovirus and Human Bocavirus, alone or in coinfection, much less in immunocompetent patients.



## Bibliography

1. Susarla SC, Fan LL. Diffuse alveolar hemorrhage syndromes in children. *Curr Opin Pediatr*. 2007 Jun;19(3):314-20.
2. Greenwood B. A global action plan for the prevention and control of pneumonia. *Bull World Health Organ*. 2008 May;86(5):322.
3. Wang Y, González R, Zhou H, Li J, Li Y, Paranhos-Baccalà G, et al. Detection of human bocavirus 3 in China. *Eur J Clin Microbiol Infect Dis*. 2011;30(6):799-805.
4. Lee AS, Specks U. Pulmonary capillaritis. *Semin Respir Crit Care Med*. 2004 Oct;25(5):547-55.
5. von Ranke FM, Zanetti G, Hochegger B, Marchiori E. Infectious diseases causing diffuse alveolar hemorrhage in immunocompetent patients: a state-of-the-art review. *Lung*. 2013 Feb;191(1):9-18.
6. Wilfong EM, Seo P, Wilfong. Vasculitis in the intensive care unit . *Best Pract Res Clin Rheumatol*. 2013 Feb;27(1):95-106
7. Fullmer JJ, Langston C, Dishop MK, Fan LL. Pulmonary capillaritis in children: a review of eight cases with comparison to other alveolar hemorrhage syndromes. *J Pediatr*. 2005 Mar;146(3):376-81.
8. de Prost N, Parrot A, Cuquemelle E, Picard C, Antoine M, Fleury-Feith J, et al. Diffuse alveolar hemorrhage in immunocompetent patients: etiologies and prognosis revisited. *Respir Med*. 2012 Jul;106(7):1021-32.
9. Krause ML, Cartin-Ceba R, Specks U, Peikert T. Update on Diffuse alveolar hemorrhage and pulmonary vasculitis. *Immunology and Allergy Clinic of North America* 2012 Nov; 32(4) 587-600
10. Specks U. Diffuse alveolar hemorrhage syndromes. *Current Opinion in Rheumatology* 13(1):12-17
11. Maldonado F, Parambil JG, Yi ES, Decker PA, Ryu JH. Haemosiderin-laden macrophages in the bronchoalveolar lavage fluid of patients with diffuse alveolar damage. *Eur Respir J* 2009;33(6):1361-6.
12. Marchiori E, Zanetti G, Hochegger B. Diffuse alveolar hemorrhage in infectious diseases. *Chest*. 2011 Jan; 139(1):228.
13. Ruuskanen O, Lahti E, Jennings LC, Murdoch DR. Viral pneumonia. *Lancet*. 2011 Apr; 377(9773):1264-75.
14. Chu HY, Englund JA, Strelitz B, et al. Rhinovirus disease in children seeking care in a tertiary pediatric emergency department. *Journal of the Pediatric Infectious Diseases Society* 2016; 5(1):29-38



15. Kesebir D, Vazquez M, Weibel C, Shapiro ED, Ferguson D, Landry ML, Kahn JS. Human bocavirus infection in young children in the United States: molecular epidemiological profile and clinical characteristics of a newly emerging respiratory virus. *J Infect Dis.* 2006 Nov 1; 194(9):1276-82.
16. Costa LF, Queiróz DA, Lopes da Silveira H, Bernardino Neto M, de Paula NT, Oliveira TF. Human Rhinovirus and disease severity in children. *Pediatrics* 2014; 133(2):312-321.
17. Jartti T, Hedman K, Jartti L, Ruuskanen O, Allander T, Söderlund-Venermo M. Human bocavirus the first 5 years. *Rev Med Virol.* 2012 Jun; 22(1): 46-64.
18. Peltola V, Söderlund-Venermo M, Jartti T. Human Bocavirus Infections. *Pediatr Infect Dis J.* 2013 Feb; 32(2):178-9.
19. Klemmer PJ, Chalermkulrat W, Reif MS, Hogan SL, Henke DC, Falk RJ. Plasma-pheresis therapy for diffuse alveolar hemorrhage in patients with small-vessel vasculitis. *Am J Kidney Dis* 2003 Dec; 42(6):1149-53.
20. Louie JK, Roy-Burman A, Guardia-LaBar L, et al. Rhinovirus associated with severe lower respiratory tract infections in Children. *The Pediatric Infectious Disease Journal.* 2009 Apr; 28 (4): 337-339.
21. Broccolo F, Falcone V, Esposito S, Toniolo A. Human bocaviruses: Possible etiologic role in respiratory infection. *Journal of Clinical Virology* 2015 Nov 72: 75-81.