



Colombia Medica
ISSN: 1657-9534
Universidad del Valle

Lasso, Fabricio Andres; Zamora Bastidas, Tomas
Omar; Potosí García, Jorge Andrés; Díaz Idrobo, Bairon
Cryptococcal cerebellitis in no-VIH patient
Colombia Medica, vol. 48, no. 2, 2017, April-June, pp. 94-97
Universidad del Valle

Available in: <https://www.redalyc.org/articulo.oa?id=28354693010>

- How to cite
- Complete issue
- More information about this article
- Journal's webpage in redalyc.org

UDEM   redalyc.org

Scientific Information System Redalyc
Network of Scientific Journals from Latin America and the Caribbean, Spain and
Portugal

Project academic non-profit, developed under the open access initiative

Case report

Cryptococcal cerebellitis in no-VIH patient

Cerebelitis criptococócica en paciente VIH negativo

Fabricio Andres Lasso¹, Tomas Omar Zamora Bastidas², Jorge Andrés Potosí García¹, Bairon Díaz Idrobo¹

¹ Facultad de Medicina, Universidad del Cauca. Cauca, Colombia

² Medicina Interna. Facultad de Medicina. Universidad del Cauca. Cauca, Colombia

Lasso FA, Zamora BTO, Potosí GJA, Díaz IB. Cryptococcal cerebellitis in no-VIH patient. *Colomb Med (Cali)*. 2017; 48(2): 94-7.

© 2017 Universidad del Valle. This is an Open Access article distributed under the terms of the Creative Commons Attribution License, which permits unrestricted use, distribution and reproduction in any medium, provided that the original author and the source are credited.

Article history:

Received: 06 November 2016

Revised: 24 May 2017

Accepted: 05 June 2017

Keywords:

Cerebellar diseases, cryptococcal, meningitis, *Cryptococcus*, adult, age, Immunocompetence, Cryptococcosis, *Cryptococcus neoformans*

Palabras clave:

Enfermedades cerebelosas, criptococo, meningitis, *Cryptococcus*, adulto, edad, Immunocompetent, Cryptococcosis, *Cryptococcus neoformans*

Abstract

Introduction: Cryptococcosis is an opportunistic fungal infection whose etiology is *Cryptococcus neoformans*/*C. gattii*, complex which affects immunocompromised patients mainly. Meningeal infection is one of the most common presentations, but cerebellar affection is rare.

Case Description: Male patient with 65 old years, from an area of subtropical climate with chronic exposure to poultry, without pathological antecedents, who presented clinical picture consistent with headache, fever, seizures and altered mental status.

Clinical findings and diagnostic methods: Initially without meningeal signs or intracranial hypertension and normal neurological examination. Later, the patient developed ataxia, dysidiadochokinesia and limb loss. By lumbar puncture and image of nuclear magnetic resonance (NMR) cerebellitis cryptococcal was diagnosed.

Treatment: Antifungal therapy with amphotericin B and fluconazole was performed, however the patient died.

Clinical Relevance: The cryptococcosis has different presentations, it's a disease whose incidence has been increasing since the advent of the HIV / AIDS pandemic, however the commitment of the encephalic parenchyma and in particular the cerebellum is considered rare. In this way we are facing the first case of cryptococcal cerebellitis in our midst.

Resumen

Introducción: La Criptococosis es una infección micótica oportunista cuya etiología es el complejo *Cryptococcus neoformans*/*C. gattii*, el cual principalmente afecta pacientes inmunocomprometidos. La afección meníngea es una de las formas más frecuentes pero el compromiso cerebeloso es raro.

Descripción del Caso: Paciente masculino de 65 años, procedente de un área rural con exposición crónica a aves de corral, sin antecedentes patológicos, con cuadro clínico inicial consistente en cefalea crónica, fiebre, convulsiones y alteración del estado mental.

Hallazgos clínicos y métodos diagnósticos: Al principio sin signos de hipertensión intracraneana ni meníngeos y examen neurológico normal, con posterior desarrollo de ataxia, disidiadochocinesia y dismetría. Se diagnosticó Cerebelitis Criptococócica con ayuda de repetidos estudios de LCR y resonancia magnética nuclear.

Tratamiento: Se inició terapia antifúngica con Anfotericina B y Fluconazol, con respuesta tórpida y el paciente fallece.

Relevancia clínica: La Cerebelitis Criptococócica es una presentación clínica infrecuente que requiere sospecha clínica y recursos diagnósticos para definir el tratamiento de forma temprana. La inmunosupresión no es requisito para padecer esta infección.

Corresponding author:

Fabricio Andres Lasso. Cra 6ª #10N-72. Popayán, Cauca E-mail: fabriciolasso@gmail.com

Introduction

Cryptococcosis is a fungal infection, whose etiology is the complex *Cryptococcus neoformans*/*C. Gattii*. It is considered a sentinel disease, and Human immunodeficiency Virus (HIV) is the most common coinfection¹. This mycosis is acquired by inhalation of basidiospores found in bird excreta and tree detritus. The neurotropism characteristic of this fungus is attributed to urease and laccase enzymes, by which it synthesizes prostaglandin E and melanin, which allow it to survive inside the macrophages and through these cross the blood-brain barrier, mechanism known as the Trojan horse².

Global incidence varies between 0.04-12.0% annually and Sub-Saharan Africa is considered the region with the highest number of estimated cases in the world³. Cryptococcal meningitis is the most common clinical form, it has an incidence of more than 1 million cases and 600 thousand deaths annually. A significant proportion of patients with cerebral cryptococcosis are immunocompetent. In these cases, *C. gattii* infection is more frequent, which is considered to be highly adaptive to changes in ecological conditions⁴.

The following is a case of cryptococcus cerebellitis, in a patient without history of importance that presented a diagnostic challenge due to its nonspecific clinical manifestations.

Case presentation

A 65-year-old male, a farmer, from a subtropical area south of the department of Cauca, located in the Colombian Massif, with an average environmental temperature of 19° C. He works in continuous contact with poultry and has no previous history of importance. He consulted for intense holocranial headache of four months of evolution that yielded partially with NSAIDs. Forty-eight hours before admission he was exacerbated with nausea and generalized clonic seizures of the subintractant type. He was treated with a dose of intravenous loading of Valproic Acid, continued with 500 mg every 8 hours, which controlled the seizures during the time of hospitalization.

A neurological examination revealed an obscure, confused patient with normal fundoscopy, no signs of endocranial hypertension, nor meningeal, normal force in all four limbs. A determination of Reactive Protein C and Globular Sedimentation Velocity was performed, a hemogram with leukocytosis and neutrophilia. The ELISA test for HIV was negative. With a diagnostic impression of epileptic syndrome, a computerized axial tomography (CT) scan of the brain was requested and showed no signs of endocranial

Table 1. Behavior of the characteristics of the CSF on the time of hospitalization.

	Study day 1	Study day 4	Reference values
Appearance	Slightly turbid	Slightly turbid	Clear
Cell records (cells /mm ³)	Negative	13	0-5 mononuclear
Glucose (mg/dl)	11	5	40-80
Proteins (mg/dl)	112.8	73.0	15-45
Lactate (mmol/l)	10.2	9.1	1-2
Bacilloscopy	Negative	Negative	Negative
Chinese ink	Negative	Encapsulated blastoconidia compatible with <i>Cryptococcus</i> spp.	Negative
Staining papanicolaou		Positive	Negative
Intracranial pressure (cm/H2O)		25	10-15

hypertension, expansive lesions, or other relevant lesions. A lumbar puncture was performed demonstrating hypoglycemia and hyperproteinorraquia (Table 1), so it was decided to study as meningitis. On the third day of hospitalization, the patient persisted with altered state of consciousness, and presented dysmetria, dysarthria, dysdiadochokinesia, a positive Stewart-Holmes sign and a right hand drive without nystagmus, nor intentional tremor. For persisting without clinical improvement, another lumbar puncture was performed, which found that he found a high opening pressure, pleocytosis and hypoglycemia. The Chinese ink staining allowed to identify encapsulated blastoconidides compatible with *Cryptococcus* spp that were confirmed in cultures in blood agar, chocolate and Sabouraud, where *C. neoformans* var. *Grubii* NIV in the Laboratory of the National Institute of Health of Colombia. Antifungal therapy with Amphotericin B at 50 mg daily and Fluconazole at 400 mg every 12 hours was initiated, with improved mental status, decreased febrile episodes, headache, ataxia and dysmetria. On the ninth day of hospitalization, the results of the MRI were reported: in the T1 segment diffuse hypointense cerebellar lesion with contrast enhancement without evidence of nodule or abscess; In the T2 Flair sequence, a predominantly right bilateral diffuse hyperintense cerebellar lesion corresponding to inflammatory changes was evidenced. (Fig. 1A, B, C). The definitive diagnosis of Cryptococcal Cerebellum was made. The same antifungal therapy was continued for one week until epileptic status was reported for a period of approximately 12 min and died.

Discussion

Due to the relationship between this mycosis, HIV / AIDS infection and other forms of immunosuppression, cryptococcosis in immunocompetent patients can be considered exceptional¹. Another associated entity is the selective CD4 + idiopathic lymphocytopenia syndrome, described since the 80's, which predisposes the patient to present from lung infection by atypical mycobacteria to meningeal cryptococcosis, the latter caused mostly by *C. neoformans*^{5,6}.

In the presented case, the integrity of the patient's immune system could be affected by age (immunosenescence)⁷. During aging there are alterations in the functional and quantitative level of the components of the immune system that lead to a higher incidence of autoimmune diseases and infections mainly by encapsulated microorganisms, pathologies that indicate the presence of a poorly efficient immune system. Changes such as inversion of the lymphocyte ratio CD4 +: CD8 +; which is generally 2: 1 in healthy adults, due to the relative increase in CD8 + lymphocyte counts; In addition to decreased numbers of neutrophils and increased numbers of Natural Killer cells (NK); as well as

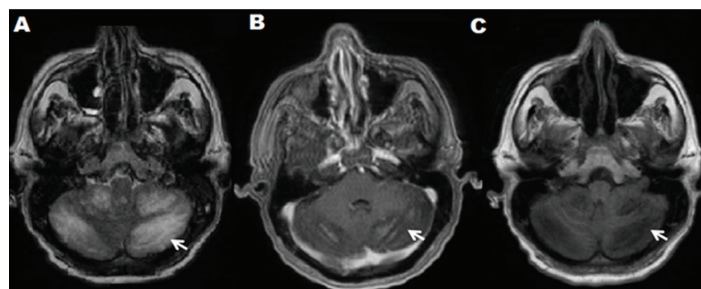

Figure 1. A-B-C: CONTRASTED NMR. A: Axial cut T2 Axial Flair; Bilateral predominantly right diffuse hyperintense cerebellar lesion. B: Diffuse hypointense cerebellar lesion with marked contrast enhancement, in Axial T1 cut plus contrast. C : Diffuse hypointense cerebellar lesion without evidence of nodule or abscess, in axial Axial T1 Flair.

functional changes such as reduced response of mononuclear cells, especially T-lymphocytes, and changes in the structure of Toll-like receptors, all favoring the onset of pathologies characteristic of immunocompromised patients^{7,8}. Due to the acute course of this patient, the measurement of parameters such as CD4 and CD8 counts was unrealizable.

In this case the infection occurred in a rare anatomical site, the cerebellum. This type of compromise is rare and poorly reported, despite this being the most frequent mycosis of the central nervous system. Compared with other reports this case has many similarities. Most were in immunocompetent patients, chronic and progressive headache associated with nausea and vomiting was the main symptom during the onset of the disease. One case had cerebellar symptoms such as ataxia and dysidiadochokinesia⁹; in another case the alteration of the state of consciousness was one of the first symptoms¹⁰, and in another no meningeal signs were reported¹¹.

The clinical presentation of this case differs, due to the absence of cryptococomas, which are solid lesions, mainly located in basal ganglia or cerebral white matter, corresponding to abscesses or granulomas, which can be detected by NMR¹², neoplasms of the central nervous system¹³, brain abscesses¹⁴ and even tuberculomas¹⁵ with diagnostic histopathological examination after surgical management.

Meningeal cryptococcosis is manifested clinically by headache, nausea, vomiting, fever and only one-third of those affected show signs of spinal root irritation, this is more frequent in immunocompetent patients. Neurological examination may include: alteration of the mental sphere, decreased strength in extremities, convulsions, involvement of cranial nerves (II, VI, VII, VIII). In the fundus of the eye you may see optic atrophy and often papilledema. The most frequent sequels are visual alterations such as blindness, which is the most common, besides deafness, paresis of extremities and language disorder. Meningeal signs such as occurred in our case are not very eloquent, this causes the diagnosis to be avoided and a clinical synergy is necessary with the contribution of neuroimaging, laboratory findings and epidemiological considerations. In this sense, authors such as Brizendine *et al.*¹⁶, Yi-Chien *et al.*¹⁷, Lizarazo *et al.*¹⁸, have compared the clinical presentation, CSF and radiological findings among immunocompetent and immunocompetent patients, agreeing that HIV positive patients tend to present more frequently CSF parameters such as glycemia, Proteinuria, and pleocytosis within normal ranges compared to HIV-negative patients. The clinical and radiological parameters are not consistent.

New molecular biology techniques such as the enzyme immunoassay (EIA) and Polymerase Chain Reaction (PCR) with sensitivity and specificity of 100% for both tests, which allow to classify 8 new serotypes of *Cryptococcus* spp., and also the subsequent typing of the therapeutic responses of each of these, which may contribute to improve the prognosis of this infection^{19,20}.

Infection by *Cryptococcus* spp. of the CNS has higher mortality than other presentations of this disease and being even higher by *C. gatti*. The factors most associated with poor prognosis are: altered mental status, CSF opening pressure greater than 25 cm of water, cryptococcal antigen in CSF greater than 1: 512, culture positive for cryptococcus in organs other than the CNS, and absence of meningeal enhancement⁶. The patient in this case presented three: altered mental state, persistently high opening pressure and absence of meningeal enhancement.

Conclusion

In this case, an immunocompetent patient presents with signs of cerebellar compromise. The lack of specificity of the clinical manifestations and the low detection rate of *Cryptococcus* in the CSF pose difficulties for its diagnosis, so it is necessary to perform multiple CSF studies for its identification, in addition to a radiological study, especially by magnetic resonance imaging, to make a definitive diagnosis.

Conflict of interest:

The authors refer not to present a conflict of interest.

References

1. Zamora TO, Agredo DK, Agredo JS. Criptococosis Cerebral Análisis de 12 casos. Medicina (BOGOTÁ) 2013; 35(101): 104-22.
2. Olszewski MA, Zhang Y, Huffnagle GB. Mechanisms of cryptococcal virulence and persistence. Future Microbiol. 2010; 5(8): 1269-88.
3. Park BJ, Wannemuehler KA, Marston BJ, Govender N, Pappas PG, Chiller TM. Estimation of the current global burden of cryptococcal meningitis among persons living with HIV/AIDS. AIDS. 2009; 23(4): 525-30.
4. Sloan DJ, Parris V. Cryptococcal meningitis epidemiology and therapeutic options. Clin Epidemiol. 2014; 6: 169-82.
5. Smith DK, Neal JJ, Holmberg SD. Unexplained opportunistic infections and CD4+ T-lymphocytopenia without HIV infection. N Engl J Med. 1993; 328: 373-9.
6. Chen SC, Slavin MA, Heath CH, Playford EG, Byth K, Marriott D. Clinical manifestations of *Cryptococcus gattii* infection: determinants of Neurological Sequelae and Death. Clin Infect Dis. 2012; 55(6): 789-98.
7. Bauer ME, Fuente Mde L. The role of oxidative and inflammatory stress and persistent viral infections in immunosenescence. Mech Ageing Dev. 2016; 158: 27-37.
8. Bauer ME, Fuente Mde L, Rahman I, Bagchi D. Inflammation, Advancing Age and Nutrition. Academic Press: San Diego; 2014. Chapter 4 - Oxidative Stress, Inflammation, and Immunosenescence; pp. 39-47.
9. da Silva RE, Galvão MdeL, Takatani M, Ribeiro CD, Pivoto JGA, de Araújo TM. Cerebelite aguda por *Cryptococcus* em paciente imunocompetente: relato de caso. Rev Bras Clin Med São Paulo. 2013; 11(4): 372.
10. Sillero-Filho VJ, Souza AB, Vaitsman RP, Morais RA, Coutinho Pde O, Lengruher R, *et al.* Cerebellar cryptococcoma simulating metastatic neoplasm. Arq Neuropsiquiatr; 2009; 67(2A): 290-2.
11. Kaya S, Köksal I, Tosun I, Sari A, Alioğlu Z. Cryptococcal meningitis with accompanying recurrent cerebellitis in an immunocompetent patient. Med Mycol Case Rep. 2012; 1(1): 127-9.
12. Gologorsky Y, Delamora P, Souweidane MM, Greenfield JP. Cerebellar cryptococcoma in an immunocompetent child. Case report. J Neurosurg. 2007; 107(4 Suppl): 314-7.

13. Bi-Xia Liu, Xi-Jian Dai, Heng Liu, Hong-Han Gong, Yi-Xiang J Wang, Lun-Li Zhang. Cerebellar cryptococcosis characterized by a space-occupying lesion in an immunocompetent non-HIV patient. *Neuropsychiatr Dis Treat*. 2015; 11:21–4.
14. Mukhopadhyay SL, Kumar M, Siddaiah N, Bahubali VKH, Bharath RD, Chickabasaviah YT, et al. Cerebellar cryptococcoma due to *Cryptococcus gattii* VGI; a rare and first report from India. *JMM Case Reports*. 2015 doi: 10.1099/jmmcr.0.000052.
15. Rai S, Marak RS, Jain S, Dhole TN. Posterior fossa midline cryptococcoma in a patient with idiopathic CD4 lymphocytopenia. *Indian J Med Microbiol*. 2012; 30(3): 367-70.
16. Brizendine KD, Baddley JW, Pappas PG. Predictors of mortality and differences in clinical features among patients with Cryptococcosis According to Immune Status. *PLoS One*. 2013; 8(3): e60431.
17. Lee Y-C, Wang J-T, Sun H-Y, Chen Y-C. Comparisons of clinical features and mortality of cryptococcal meningitis between patients with and without human immunodeficiency virus infection. *J Microbiol Immunol Infect*. 2011; 44(5): 338–45.
18. Lizarazo J, Chaves Ó, Agudelo CI, Castañeda E. Comparación de los hallazgos clínicos y de supervivencia entre pacientes VIH positivos y VIH negativos con criptococosis meníngea en un hospital de tercer nivel. *Acta Med Colomb*. 2012; 37(2): 49–61.
19. Saha DC, Xess I, Biswas A, Bhowmik DM, Padma MV. Detection of *Cryptococcus* by conventional, serological and molecular methods. *J Med Microbiol*. 2009; 58(Pt 8): 1098–105.
20. Trilles L, Meyer W, Wanke B, Guarro J, Lazéra M. Correlation of antifungal susceptibility and molecular type within the *Cryptococcus neoformans/C gattii* species complex. *Med Mycol*. 2012; 50(3): 328–32.