



CES Medicina Veterinaria y Zootecnia  
ISSN: 1900-9607  
Universidad CES

## Insights on the canine mitral valve in the course of myxomatous mitral valve disease

**Orozco, Sonia C; Olivera-Angel, Martha; Vargas-Pinto, Pedro**

Insights on the canine mitral valve in the course of myxomatous mitral valve disease

CES Medicina Veterinaria y Zootecnia, vol. 14, no. 1, 2019

Universidad CES

**Available in:** <http://www.redalyc.org/articulo.oa?id=321461742005>

**DOI:** 10.21615/cesmvz.14.1.4

# Insights on the canine mitral valve in the course of myxomatous mitral valve disease

Información sobre la válvula mitral canina en el curso de la degeneración mixomatosa valvular mitral

Percepções sobre a válvula mitral canina no curso da doença mitral mixomatosa

Sonia C Orozco \* orozco@udea.edu.co

*Universidad de Antioquia, Colombia*

Martha Olivera-Angel \*\*

*Universidad de Antioquia, Colombia*

Pedro Vargas-Pinto \*\*\*

*Universidad de la Salle, Colombia*

CES Medicina Veterinaria y Zootecnia,  
vol. 14, no. 1, 2019

Universidad CES

Received: 15 August 2018

Accepted: 12 March 2019

DOI: 10.21615/cesmvz.14.1.4

CC BY-NC-ND

**Abstract:** Myxomatous mitral valve disease (MMVD) is the most common heart alteration in dogs. A vast extent of research has been focused on echocardiographic tissue Doppler and strain indices and the medical treatment of this condition, which are beyond the scope of this article. This review intends to include less known information of the mitral valve, acknowledge the American College of Veterinary Internal Medicine (ACVIM) consensus on MMVD and state different surgical approaches and devices, all valuable information for small animal clinicians and cardiologists. Also, during the last decade studies have been oriented towards to understand valve's mechanical structure and function, genes involved in the etiology and molecular signaling pathways. Advances have been made in understanding the mitral valve, but more assessment and efforts are needed in this specific area.

**Keywords:** atrioventricular valve, cardiology, dog, heart.

**Resumen:** La degeneración mixomatosa valvular mitral (MMVD) es la alteración cardíaca más común en perros. Una gran parte de la investigación se ha centrado en índices ecocardiográficos de doppler tisular y strain y la terapéutica médica de esta afección, aspectos que están más allá del alcance de este artículo. Esta revisión pretende incluir información menos difundida de la válvula mitral, señalar el consenso del Colegio Americano de Medicina Interna Veterinaria (ACVIM) sobre el MMVD y conocer diferentes métodos y dispositivos quirúrgicos, toda información valiosa para clínicos de caninos y felinos y cardiólogos. Adicionalmente, durante la última década, los estudios se han orientado a comprender la biomecánica y la función de las válvulas, los genes involucrados en la etiología y las vías de señalización molecular. Se ha avanzado en el entendimiento de la válvula mitral, pero más revisiones y esfuerzos son necesarios en esta área específica.

**Palabras clave:** cardiología, corazón, perro, válvula atrioventricular.

**Resumo :** A doença valvar mitral mixomatosa (DMVM) é a alteração cardíaca mais comum em cães. Uma vasta extensão da pesquisa tem sido focada nos índices de Doppler tecidual e de strain ecocardiográfico e no tratamento médico dessa condição, que estão além do escopo deste artigo. Esta revisão pretende incluir informações menos conhecidas sobre a válvula mitral, reconhecer o Consenso do Colégio Americano de Medicina Interna Veterinária (ACVIM) sobre MMVD e indicar diferentes abordagens e dispositivos cirúrgicos, todas informações valiosas para clínicos e cardiologistas de

pequenos animais. Além disso, durante a última década, os estudos foram orientados para entender a estrutura mecânica e a função da válvula, genes envolvidos nas vias de etiologia e sinalização molecular. Avanços foram feitos no entendimento da valva mitral, mas mais avaliações e esforços são necessários nessa área específica.

**Palavras-chave:** cão, cardiologia, coração, válvula atrioventricular.

## Introduction

### *Structural anatomy of the canine mitral valve*

The mitral valve apparatus is composed of valve leaflets, mitral annulus, *chordae ten-dineae* (CT), papillary muscles, left ventricular and atrial walls (Figure 1). The apparatus has a complex and dynamic form of functioning, each element acts individually and synergistically to maintain valve competence<sup>11,15</sup>.

The mitral annulus is the hinge point of the valve leaflets; it is located at the confluence of the left atrial and ventricular wall. It is a dynamic structure; whose size and shape change during the cardiac cycle<sup>15,20</sup>. The shape of the annulus narrows eccentrically through its lateral and dorsal aspects. Systolic changes decrease more the annular length, and not the width, by modifying the posterior portion of the ring. The annulus moves towards the ventricular apex during systole and towards the atrium in diastole<sup>3,15</sup>. Under normal filling pressure, the average area of the canine mitral valve orifice at end-systole was reported to be 28% less than at end-diastole, but when challenged by volume load, the mitral valve orifice increased 30% favoring the development of mitral regurgitation. Three-dimensional models constructed to evaluate the effect of annulus dilation on valve leaflet and chordal dynamics demonstrated that the dilation can contribute to exacerbate valvular insufficiency<sup>15,42</sup>. In advanced stages (C and D) of MMVD annulus dilation can be present contributing to the existing mitral insufficiency<sup>9</sup>.

CT control the forces of the ventricular contraction and optimizes left ventricular systolic performance<sup>11,15</sup>. CT and leaflets manage the tensile and compressive load<sup>11,20,42</sup>. The mitral CT generally branch and are of variable thickness. The classification according to their insertion sites are: first order, the chordae are thin, arise from the papillary muscle, insert on the free edges of the leaflets, and are most common<sup>15</sup>. They are stiffer, are submitted to higher stress, and reinforce leaflet motion during valve closure to prevent prolapse<sup>15,28</sup>. Second order chordae also arise from the papillary muscle, but are larger than first order, they insert just beyond on the ventricular aspect of valve leaflets<sup>15,28</sup>. These are more elastic, bear less stress, and promote mechanical coupling between the anterior mitral valve leaflets and left ventricular wall. They have collagen bundles that radiate from the insertion site to the mitral annulus, acting as a tendon. Sectioning these chordae does not produce mitral regurgitation, but can impact ventricular geometry and systolic function, ruptured chordae can be incidental echocardiographic finding, but is a potential complication of

this disease causing acute pulmonary edema in advanced stages of MMVD<sup>15,45</sup>. Both first and second order chordae can originate from a common, bifurcating chordae. Third order chordae arise from the septal wall, insert towards the attached border of the valve, and are uncommon in dogs<sup>15</sup>.

Each mitral leaflet receives CT from both the anterior and posterior papillary muscles. On average, two to five branches originate from each CT. However, a significantly higher number of second order chordae are attached to the anterior leaflet. Different functional roles have been proposed for first and second order CT. First order anterior mitral valve leaflet chordae prevent leaflet prolapse and insufficiency. During the cardiac cycle, CT interconnect with the leaflets, papillary muscles, and indirectly with the ventricular wall. The CT modulate the transference of mechanical strain to the valves and ventricular wall, reduces annulus radial deformation with less circumferential stretch throughout the cardiac cycle<sup>42</sup>.

Vessels are present in papillary muscles and mitral valves. Arteries exist from the base to the papillary tip. Atrioventricular valves and myocardium have drainage vessels and lymphatic capillaries, the latter are also in the sinoatrial node and papillary muscles. Lymphatic's are more prevalent in the ventricles than atria and are distributed in dense networks that simulate a fishnet-like arrangement. It is possible that lymphatic's may play a role in the development mitral valve dysfunction<sup>15</sup>, hypothesis not yet proven.

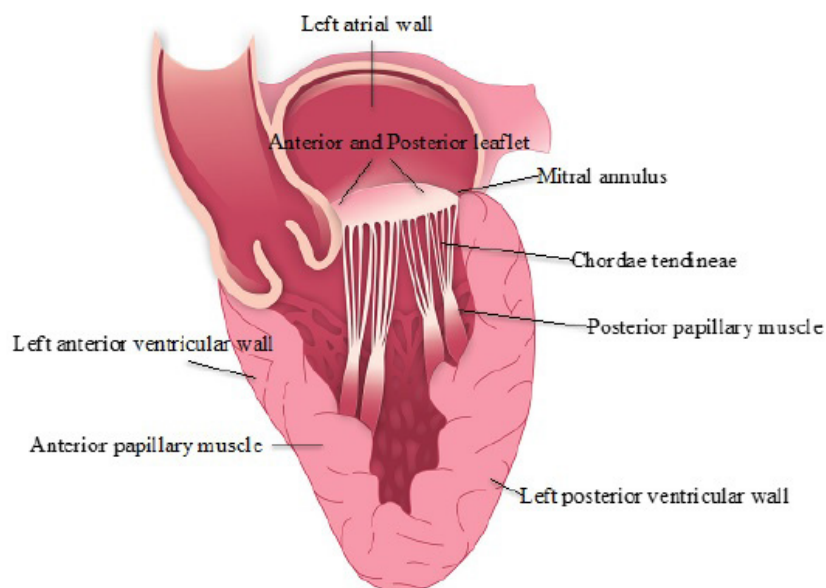

**Figure 1**

Mitral valve apparatus. Valve leaflets, mitral annulus, *chordae tendineae*, papillary muscles, left ventricular and atrial walls form the mitral valve apparatus. The mitral annulus is a discontinuous fibrous ring that has elastin, dense collagen fibers, and sparse cartilage. It reinforces the myocardium internally, anchors the valve leaflets, prevents excessive dilation of valvular orifices; serves as an insertion point for atrial and ventricular myocyte bundles, and delays conduction of electrical impulses between atria and ventricles. It is a dynamic structure, whose size and shape change during the cardiac cycle.

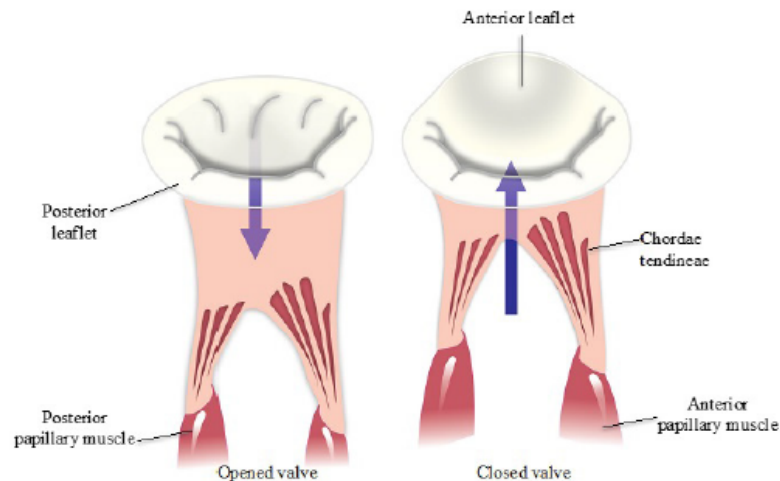

**Figure 2**

Mitral annulus, *chordae tendineae* and papillary muscle during the cardiac cycle. The posterior leaflet is smaller, thinner, but more compliant, with more *chordae tendineae* attachments providing more mechanical support compensating its delicate structure, but permitting it to tolerate a higher compressive load. The anterior leaflet has a higher modulus of elasticity due to a thicker fibrosa layer. Leaflets have a curvature that reduces peak leaflet stress. This mechanical advantage is important during left atrial and ventricular contractility and atrial ventricular pressure differential, which generate leaflet stress. Papillary muscle dynamics may play a role to facilitate leaflet apposition. Shortening of the papillary muscle throughout left ventricular isovolumic relaxation may contribute to mitral valve opening, while elongation of the papillary muscle during late diastole permits closure of the mitral valve leaflet.

Effective closure of the mitral valve requires complex, temporal and geometric coordination of each component. The valve leaflets are adjoined to the anterior or posterior papillary muscles or occasionally, directly to the ventricular wall by CT. Together these structures work in a coordinated manner to prevent mitral valve prolapse and regurgitation (Figure 2) <sup>6,15</sup>.

### *Biomechanics of the histological layers*

Leaflets are heterogeneous, laminated, structures composed of four distinct layers. From the atrial to ventricular aspect, the order is *atrialis* located on the inflow side, *spongiosa*, *fibrosa* and *ventricularis* (Figure 3) <sup>15,36</sup>.

The *spongiosa* is thought to manage the mechanical compressive forces of the closed leaflets <sup>11</sup>, allowing the other 3 layers to move towards each other during valve flexure and provides nutritional support by promoting fluid movement during flexure <sup>36</sup>. The *fibrosa* withstands tensile forces of the closed valves and contributes to the flexibility during opening and closing of the leaflet <sup>15,36</sup>. The *ventricularis* is similar to the *atrialis* but without smooth muscle cells, it is the thinnest of the layers <sup>11</sup>.

Physiologically the mitral valve undergoes constant cyclic bending, hemodynamic shear stress, and heterogeneous strain<sup>20,42</sup>. Extracellular matrix (ECM) of the mitral valve reflect the mechanical forces each layer sustains during the cardiac cycle: elasticity of the *atrialis*, stability of the *fibrosa* and flexibility of the *spongiosa* 3. Recent study has focused on the biomechanics of the mitral valve, and the possible implications of myxomatous degeneration<sup>20,42</sup>.

## Myxomatous mitral valve degeneration

Myxomatous mitral valve degeneration (MMVD) is the most common heart disease in dogs<sup>5,29,41</sup> accounting for approximately two thirds of the cardiac caseload seen in small animal practice<sup>1,2,38</sup>. MMVD is the most accepted term because it describes the degenerative and pathologic features of this disease<sup>1,2,15</sup>.

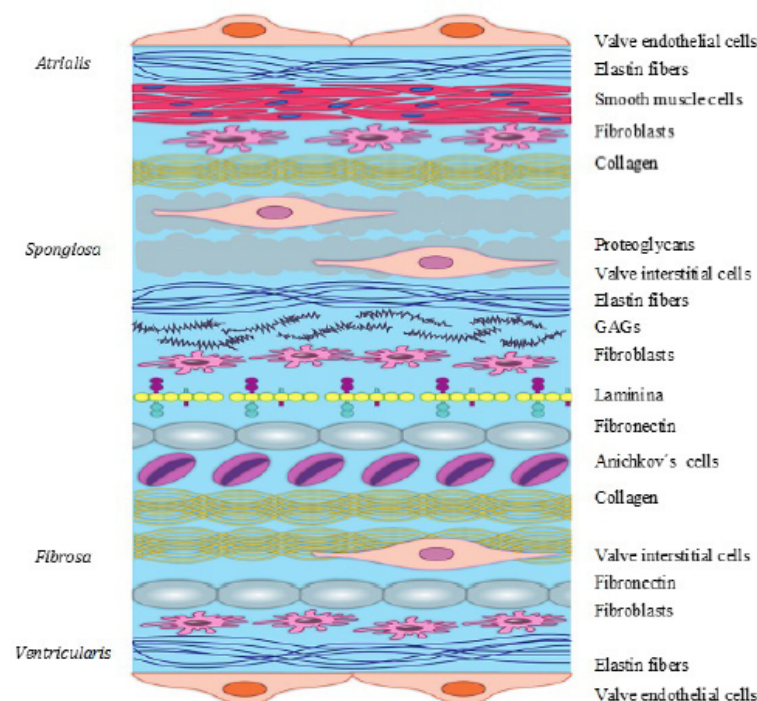

**Figure 3**

Histological layers of the mitral valve. The *atrialis* comprises a thin layer of endothelial cells supported by radially-oriented elastin fibers that minimize the shear forces on the flow side of the leaflet, allowing them to undergo significant stretch and recoil back; there are also fibroblasts, smooth muscle and collagen I, III, and VI fibers. The *spongiosa* is rich in proteoglycans and glycosaminoglycan (GAGs), elastin fibers, fibroblasts, Anichkov's cells, laminin, fibronectin and collagen I, III, and VI fibers. In the anterior leaflet there are adipose cells. The *fibrosa* is a dense and thick layer of compact collagen I, III, VI fibers, and fibronectin, with scattered amount of fibroblasts. The *ventricularis* has elastin fibers thru out the valve and circumferentially oriented and small quantities collagen fibers.

MMVD has been reported as early as 1817, when Delabere Blaine noticed that some dogs had a palpable thrill on the chest, different from



the beating of the heart of a healthy dog <sup>6</sup>. In 1935, a study in 100 dogs confirmed a chronic valve disease, mainly affecting the mitral valve, often in combination with the tricuspid valve <sup>4,5,6</sup>. The incidence and progression of MMVD is strongly associated with age, breed, body size <sup>6,34,36</sup> and gender <sup>15,30,41</sup>. It is particularly evident in small size breeds <sup>3,29,37</sup>, frequent in medium size dogs <sup>3,4,30</sup> but could also occur in large breeds dogs <sup>15,17,30</sup> where it could develop concurrently with dilated cardiomyopathy, but often overlooked <sup>15</sup>. It is frequent in older dogs, and males develop MMVD earlier than females <sup>3,15,29</sup>. Cavalier King Charles spaniel (CKCS) <sup>4,11,29</sup> and bull terrier breeds can have MMVD from an early age <sup>15</sup>. In some breeds MMVD incidence can approach 90-100% <sup>6,30,37</sup>.

The mitral valve is most affected, but all cardiac valves could be involved. The proportion of myxomatous changes in the mitral valve is highest <sup>1,21,38</sup>, tricuspid and mitral valve in second place and sole tricuspid involvement is least frequent <sup>1,11,15</sup>. In older dogs mild aortic insufficiency associated with myxomatous changes can be detected by echocardiography <sup>15</sup>. Valve degeneration is the principal feature of this disease <sup>4,5,17</sup>, however myocardial intramural arteriosclerosis and fibrosis have been recognized <sup>44,48,39</sup>.

MMVD progress over the years and the morbidity is directly related with the degree of valvular insufficiency and volumen overload <sup>5,24,34</sup>. It could be relatively benign in mildly affected dogs, with a 1-6 grade murmur intensity which helps predict disease status <sup>4,24</sup>. A variety of clinical signs can be present <sup>38,39,41</sup>, in advanced cases congestive heart failure (CHF) can develop due to valvular insufficiency and volume overload, which confers a poor long-term prognosis <sup>1,38,39</sup>.

Severe MMVD can generate high velocity jets of regurgitation that could reach the atrium causing injury to the endocardium, which results in focal, thickened, fibrotic, endocardial lesions or tears (Figure 4) <sup>15,44</sup>. When the left atrial ruptures, endocardial and endomyocardial splits could perforate the atrial septum, generating an acquired atrial septal defect, leading to right heart failure. Left atrial rupture is a major complication of MMVD in dogs (Figure 4) leading to hemopericardium <sup>6,44</sup>.



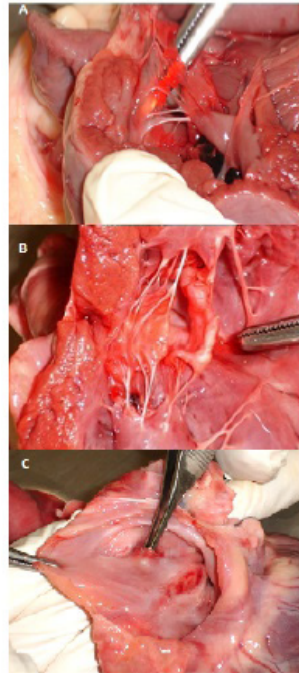

**Figure 4**

Normal mitral valve, macroscopic MMVD changes and atrial rupture. A. Normal mitral valve, from the atrial aspect appears smooth and transparent. From the ventricular aspect it is fasciculated and irregular, associated with *chordae tendineae* attachments. B. White nodules of variable sizes often starting at the margin of the leaflet. Thickening of the mitral leaflets, large grayish-white nodules and diffuse opacity and the *chordae tendineae* elongated decreasing extensibility. C. Focal, thickened, fibrotic, left atrial endocardial lesion caused by high velocity jet of regurgitation that caused a tear.

A consensus in 2009 established guidelines and a new classification for the diagnosis and treatment of MMVD based on the disease stage and clinical status. The classification is as continue: Stage A, dogs at high risk of developing CHF but without any structural abnormality. Stage B are patients with a structural irregularity of MMVD but without clinical signs of CHF, generally having a heart murmur. This stage is divided into B1 and B2. Stage B1 are dogs that have hemodynamically insignificant mitral murmur without cardiac remodeling, and B2 have a hemodynamically significant murmur and cardiac remodeling is present. C1 are patients with structural heart changes that have had or have currently clinical signs of CHF with require acute hospital-based therapy. C2 patients can have a home-based treatment. D1 are patients with clinical signs of CHF refractory to standard therapy that require acute hospital based therapy, D2 are patients that can be managed with home based therapy<sup>1,2,21</sup>.

MMVD has a long asymptomatic period (stages B1 and B2)<sup>1,7,10</sup>. A study by Borgarelli *et al.*, (2012) revealed a median survival time of 27.6 months in 256 dogs with Stages B1 y B2<sup>7</sup>. Recent studies revealed that most cardiac enlargement occurs in the year preceding the onset of CHF<sup>5,6,7</sup>.

In the last couple of decades a lot of pharmacological studies have undergone, with big advances in this area <sup>9,10,17</sup> the guidelines were updated in 2017 (unpublished) based on the results of the multicenter clinical trial with pimobendan <sup>9,17</sup>. Pimobendan is a benzimidazole-pyridazinone derivative that functions as an arteriodilator, venodilator, and positive inotrope, and is therefore classified as an inodilator <sup>9, 17, 21</sup>. The main focus is to treat the symptoms and clinical signs of this disease, by blocking the effects of the neurohumoral <sup>9,10,21</sup> and prolonging the asymptomatic period previous to CHF <sup>1,2,32</sup>.

Surgical options for dogs are different from those in humans <sup>46</sup>, the procedures mostly used in persons are mitral valve repair, valve replacement with a mechanical valve or bioprosthetic valve <sup>33,35,45</sup>. There are very few comparative studies of veterinary patients that have undergone valve surgery, so there is not a clear criteria for which techniques have the best outcome <sup>45,46,47</sup>. Recent reports reveal that the surgical option of mitral valve repair has a better outcome in dogs, using the mitral chordal replacement, with mitral annuloplasty <sup>33,45,46</sup>, valvuloplasty <sup>47</sup> or resection of the prolapsed segment <sup>8</sup>. Current pilot studies are focused on devices that repair mitral valve percutaneously or transapically <sup>33,35,47</sup> without the need of extracorporeal circulation and cardioplegic cardiac arrest <sup>8</sup>. Costs and availability are still an issue, but hopefully these devices promise a new therapeutic approach <sup>8,35,45</sup>.

### *Etiology*

Etiology hasn't been completely understood, a heritable basis suggests a polygenic mode of inheritance <sup>3,4,16</sup>. In the CKCS two loci have been recently associated with MMVD <sup>4,32,37</sup>. This might indicate that morphologic changes associated with diminutive size could alter the heart valves <sup>34</sup> or that miniaturization genes carry the MMVD mutation <sup>37</sup>. Breeds are in general closed populations, so a genetical disease perpetuates easily in lineage <sup>16, 37</sup>. Interestingly MMVD affects a variety of small breeds inclusive crossbreeds <sup>29, 30, 37</sup>. It is possible that small dogs with MMVD have inherited the same mutations from a common ancestor, but this is not the sole reason of this disease <sup>16,32,37</sup>. Recent data, could not identify a genetic cause in the genes associated with the human form of MMVD in the genes of CKCS and Dachshund studied <sup>32</sup>.

Insulin-like growth factor 1 gene (IGF1) is a major determinant of small size in dogs, and it is also involved in cardiac development. In a IGF1 negative mice experiment, their body size was reduced to a third but heart size reduced by less than half. It is possible that this gene regulated improperly could lead to valve malformations. There are other genes linked to body size that possibly could be associated with canine heart development: high mobility group AT-hook 2 (HMGA2), insulin-like growth factor 2 mRNA binding protein 2 (IGF2BP2), Obscurin Like 1

(OBSL1), Stanniocalcin-2 (STC2), Suppressor Of Cytokine Signalling 2 (SOCS2) and Mothers Against Decapentaplegic homolog (SMAD2) (TGFB) <sup>37</sup>, but this still is not clear.

### *Pathophysiological changes*

Affected dog valves with MMVD have greyish-white nodules of variable sizes often starting at the margin of leaflet <sup>11,15,28</sup>. As MMVD advances the leaflets thicken and roll inward, protruding towards the atrial aspect, the nodules coalesce involving a larger portion of the leaflet <sup>15,28</sup> possible valve lengthening <sup>18</sup>.

Pathological changes associated with MMVD involve progressive expansion of the *spongiosa* layer and disruption of the *fibrosa* layer <sup>15,18</sup>. The *spongiosa* becomes thickened with increased extracellular matrix composed of glycosaminoglycan (GAGs) and PG, and proliferation of the extracellular matrix (ECM). In the *fibrosa* collagen becomes disrupted and attenuated <sup>15,28,34</sup>. In advance stages, it is difficult to recognize distinct *spongiosa* and *fibrosa* layers <sup>15,28</sup>.

Moderate MMVD is characterized by a moderate increase of GAGs and proteoglycan deposition in the distal half of the *spongiosa*, mild degeneration of collagen bundles in the *fibrosa*, but normal structure in the proximal half of the valve <sup>3, 15</sup>. Severe MMVD is characterized by severe increase of GAGs and proteoglycan deposition resulting in complete displacement of the *fibrosa* <sup>25</sup>, disrupted collagen bundles in the valve, and fibroblastic proliferation in the *atrialis* and *fibrosa* <sup>3, 15</sup>.

Whitney in 1965 classified MMVD into 4 types based upon the degree of valve nodularity, thickening, and deformity <sup>15</sup>. Types 1 have few small nodules with areas of diffuse opacity in the proximal valve. Types 2 have thickening of the mitral leaflets, larger grayish-white nodules and diffuse opacity but the CT are unchanged. In Type 3, the nodular thickening is severe which tend to coalesce and extend to the CT, valvular incompetence could be present (Figure 4) <sup>15</sup>. Type 4 the valves have a ballooning disposition, the CT are thickened and occasionally ruptured, valvular incompetence is present <sup>6,11,15</sup>. A mitral valve can have different stages at once <sup>15</sup>.

Pathologic changes that alter the mitral apparatus restrain valve mechanics, affect fluid dynamics, and promote valvular insufficiency. Tethering and coapting forces act on the leaflets, as well as forces that affect annular size, papillary muscle position, and transvalvular pressure <sup>15</sup>. In some dogs CT is elongated <sup>3, 15, 18</sup>, which is not clear if it is a morphologic variation or a initial pathologic change of MMVD <sup>15</sup>. Data reported previously showed that an increase in stiffness can increase stress in the CT and leaflets, reducing the probability of valve coaptation <sup>42</sup>. When a CT is ruptured left ventricular geometry can change altering the pressure volume relation <sup>15</sup>.

The mechanical strength of the leaflets and CT depends generally on collagen, which is deranged losing their ability to maintain mechanical stability and flexibility. Overall collagen content is not reduced significantly, but there is a reduction in organized collagen fibers. The form of collagen organization defines the distribution and magnitude of strain of the valve during the cardiac cycle <sup>42</sup>. Mechanical studies of MMVD indicate tensile weakening of the valve apparatus, being a consequence of increased matrix catabolic enzymes <sup>20,28</sup>.

Mitral valve innervation is altered in aged dogs and in dogs with MMVD <sup>11,15</sup>. Significant loss of innervation was detected in association with reduction in myocytes with an increase in adipocytes within mitral valvular leaflets as a senile feature. MMVD may develop before reduced innervation with advanced age. It is uncertain whether muscle loss occurs secondary to loss of innervation, or whether reduced innervation density was caused by muscle loss due to MMVD <sup>11</sup>.

While much is known about the structural and cellular changes in canine MMVD, less is known about the molecular mechanisms and biochemical changes <sup>28,42,43</sup>. It is necessary to understand the signalling pathways and discern the mechanisms involved, which in the future could possibly lead to reduce the presentation of the most frequent cardiac disease in dogs.

## Signalling pathways for MMVD

In heart valves the extracellular matrix (ECM) is a complex dynamic physical and chemical network consisting of collagen, elastin, fibronectin, laminin, but mainly of GAGs and PG <sup>3,11,36</sup>. ECM is constantly being remodeled, keeping a balance of synthesis and degradation to ensure a normal valve <sup>3,11,22</sup>. ECM is produced by valve endothelial cells (VECs) and valve interstitial cells (VICs), although they have different phenotype post-natal, they share a common embryonic origin <sup>11,36</sup>.

A single layer of VECs cover the surface of the valves continuing to the endocardium <sup>11</sup> and perform similar functions as the endothelial vascular cells <sup>3,19,34</sup>. Damage to this layer can induce synthesis of endothelin, a potent vasoconstrictor, which stimulates proliferation of fibroblasts and collagen <sup>11,19</sup>.

VICs are fibroblastic mesenchymal cells that help neutralize biomechanical forces of the valve: tension (prevents reversal of blood flow), shear (blood passing), compression and flexure (opening and closing) <sup>11,20,34</sup>. VICs are present in all the valve layers <sup>3</sup>. Because of their function, VICs are proposed to be the mechanical stimuli of valve degeneration <sup>26</sup>. Increased numbers have been reported in MMVD, mainly in the atrial layer. VICs can undergo phenotypic transformation turning into alpha smooth muscle actin ( $\alpha$ SMA), which are thought to mediate degeneration producing catabolic enzymes <sup>3,22,28</sup> which generates

an inappropriate remodeling of the valve <sup>20,22,25</sup>. It seems that the mechanisms are the activation of the endothelial or damage which activates Transforming growth factor  $\beta$  signalling (TGF $\beta$ )/Serotonin (5-hydroxytryptamine, 5HT) signalling pathway, enabling transformation to a VICs phenotype (Figure 5) <sup>3,26,28</sup>.

TGF $\beta$  action is mediated through two serine/threonine kinase receptors, TGF $\beta$  receptor I (RI) and receptor II (RII), increased levels of both receptors has been reported in dogs with MMVD <sup>23,34</sup>. In porcine cultured aortic valve, serotonin induced TGF $\beta$  1 mRNA expression. This data suggest a strong relation between serotonin signalling, TGF $\beta$  signalling, and expression of myxomatous effector genes and proteins <sup>23,34</sup>. It is hypothesized that local serotonin synthesis plays a role in arresting osteogenesis and encouraging chondrogenesis (Figure 5) <sup>20,23,34</sup>.

Endothelial to mesenchymal transition (EndoMT) and an increase expression of the genes actin alpha 2 smooth muscle aorta (ACTA2), CTNBN1 ( $\beta$ -catenin), Snail Family Transcriptional Repressor 1 (SNAIL) and hyaluronan synthase (HAS2) has been determined in canine MMVD valves. It also seems that EndoMT is an alternative pathway, justified on that not all of the  $\alpha$ SMA positive cells, are derived from VICs <sup>25,28,36</sup>.

Han *et al.*, (2013) documented reduction in total VECs numbers and morphology alteration, and increased number of VICs in MMVD valves <sup>19</sup>. It is still not clear the role of VECs in the pathogenesis of MMVD, VICs have been documented to some degree, or even if these changes are due to myxomatous degeneration or reflect long-term valve remodeling <sup>19,28</sup>.

Serotonin (5-hydroxytryptamine, 5HT) is involved in the embryogenesis, valvular and myocardial function. The majority of 5HT is synthesized in the enterochromaffin cells of the intestine <sup>24,27</sup>. Almost all circulating 5HT is contained within platelets and re-released into serum during platelet aggregation and activation. Serotonin has a rapid metabolism by platelet uptake and liver and lung clearance <sup>13,24</sup>.

In humans high levels of 5HT induced by serotonergic drugs can cause carcinoid valvulopathy <sup>13,24,34</sup>. This valvulopathy has gross and histologic similarities with MMVD <sup>23,24,27</sup>. It is also possible that local 5HT is an initiating chemical stimuli, which correlates with an increase in tryptophan hydroxylase (TPH1) expression, enzyme involved in serotonin synthesis in dogs with MMVD <sup>12,20,34</sup> making tensile strain a plausible initiating mechanism <sup>20,34</sup>, which is a known risk factor for MMVD in humans <sup>20</sup>. MMVD alters the mechanical ability of the affected valve, and the change on the mechanics have an important impact on the degeneration <sup>22,28,42</sup>. 5HT is a possible initiating chemical stimuli for MMVD <sup>13,20,34</sup> it is associated with PG/GAGs deposition <sup>34</sup>.

Cremer *et al.*, (2015) reported an increased presence of alpha smooth muscle actin ( $\alpha$ SMA) positive cells in the marginal zone of myxomatous nodules and in papillary muscle, demonstrating a positive association

between gene expression of 5HT<sub>2B</sub>R (Receptor 2B, 2BR)<sup>12</sup>. This finding associated with increased concentrations of 5HT in the mitral valve and myocardium with MMVD, may indicate 5HT signalling in clinically affected dog with MMVD<sup>13,12</sup>. Dogs with MMVD and unaffected CKCS have been identified to have high serum levels of platelet-5HT, also mitral valve leaflets and left ventricular myocardium in dogs with MMVD<sup>13</sup>. Ljungvall *et al.*, (2014) found higher serum 5HT levels in CKCS compared to other breeds<sup>24</sup>, serum 5HT concentrations related to severity of MMVD<sup>12</sup>. While Mangklabrunks and Disatian (2014), found no difference in platelet 5HT, plasma 5HT in healthy predisposed small breeds and MMVD dogs<sup>27</sup>.

With age the valve increases its stiffness in the radial and circumferential direction, and extensibility decreases and stress relaxation increases. Basically this is explained by the thickening of the fibrosa layer and an increase in collagen production<sup>11</sup>. Changes of ECM composition in MMVD diminish the ability of the cells to communicate contributing to the dysregulation of the cellular synthesis and alter the strain distribution in the valve<sup>42</sup>. Progressive deterioration of ECM age related could be the relationship between age and MMVD<sup>18,34</sup>.

Lacerda *et al.*, (2012) described that in cultured canine mitral valves subjected to static or tensile strain displayed increased expression of  $\alpha$ SMA, Embryonic smooth muscle myosin heavy chain (SMemb), matrix metalloproteinases (MMP)-1, MMP-13, cathepsin K, xylosyl transferase, and decorin (PG core) in comparison to control mitral valves<sup>20,34</sup>. An *in vivo* sheep experiment concluded that a turbulent flow proximal to a mitral leaflet can cause myxomatous pathology, being possible that abnormal shear forces may have an important role in initiating and propagating MMVD<sup>34</sup>.



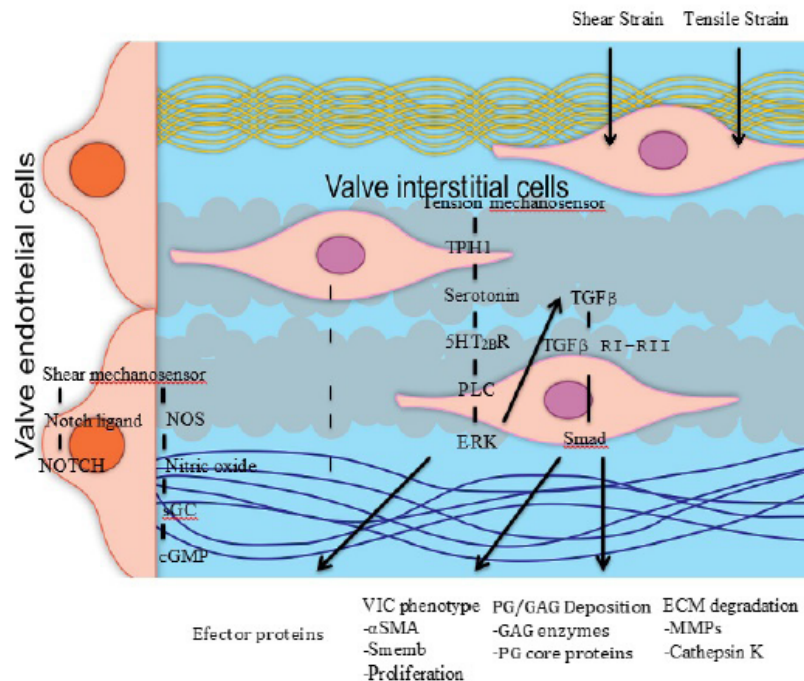

**Figure 5**

Signalling pathways of MMVD. Abbreviations. Neurogenic locus notch homolog protein (NOTCH), nitric oxide synthetase (NOS), soluble guanylate cyclase (sGC), Cyclic guanosine monophosphate (cGMP), tryptophan hydroxylase 1 (TPH 1), serotonin type 2B receptor (5HT2BR), phospholipase C (PLC), extracellular-signal regulated kinase (ERK), transforming growth factor  $\beta$  (TGF $\beta$ ), Receptor I (RI), Receptor II (RII), mother against decapentaplegic homolog (Smad), smooth muscle actin ( $\alpha$ SMA), non-muscle embryonic myosin (Smemb), glycosaminoglycan (GAG), proteoglycan (PG), matrix metalloproteinases (MMPs).

Endothelial cells in addition to the immune system also express cytokines<sup>31,40</sup>. In a research of dogs with heart failure due to MMVD, elevated circulating concentrations of monocyte chemoattractant protein 1 (MCP-1) (proinflammatory cytokine and key attractant for mononuclear cells) was found in comparison to healthy control dogs, correlating to the finding of increased transcriptional expression in MMVD tissue<sup>40,48</sup>. Myocardial fibrosis and arterial luminal narrowing is speculated to be caused by locally produced MCP-1. Also decreases of interleukin (IL)-2 and IL-7 as MMVD increased in severity, and IL-8 decreased with increasing severity of left ventricular function, could indicate decreased immunological activation in this disease<sup>31,40,48</sup>. Mavropoulou *et al.*, (2016) found IL-8 increased with severity of MMVD, and  $\beta$ TGF was higher in asymptomatic MMVD dogs, suggesting involvement of cytokines at different stages of the disease<sup>31</sup>.

Nitric oxide (NO) is involved in a variety of biological functions<sup>14</sup>. Increased NO activity is associated with MMVD<sup>14,28,34</sup> and with increased endothelin (ET) receptor expression, with a strong correlation in the areas of greatest pathologic change<sup>14,43</sup>. It is uncertain the role of NO and ET in MMVD, as a mediator of pathologic gene expression



or denotes a ECM response<sup>28,34</sup>. Also increased Galectin 3 in plasma concentrations and in cardiac muscle, a biomarker for cardiac fibrosis, was found in dogs with MMVD when compared to normal dogs<sup>43</sup>.

Gene ontology and network analysis identified relevant biological functional clusters related to MMVD: cell movement, ECM organization and EndoMT, cardiovascular development, and inflammation. The gene families that have been detected to be relevant to MMVD are collagens, ADAMTS, PGs, MMPs, TIMPs, cathepsin S, basement membrane, integrins, tight junction cell adhesion proteins, cadherins, and members of the serotonin (5-HT)/transforming growth factor  $\beta$  signalling pathway. Three canonical pathways have been recognized: caveolar mediated endocytosis, which controls endothelial cell growth and migration; remodeling of epithelial adherens junctions, which can affect cell proliferation and migration; endothelin signalling which can cause ECM remodeling<sup>26,28</sup>.

It is yet not clear the specific initial stimuli for the pathologic protein expression in MMVD, it could be chemical and mechanical stimuli that triggers signal pathways which through transcription factor control gene expression<sup>20, 34</sup>. Advances in specific canine molecular tools have been made, making possible research in the signalling pathways of canine MMVD. These efforts are currently being made. It is necessary to understand the pathobiology of this disease and reveal the changes at the levels of gene and protein expression, to possibly develop ways to block these mechanisms.

## Final thoughts

In 2012, the Journal of Veterinary Cardiology dedicated an entire issue to this disease that determined more research in this field. It is evident that investigators dedicated to this area have not agreed on the same term for this disease. Terms like “chronic mitral regurgitation”, “degenerative mitral valve disease” and “mitral valve disease” are used as synonyms. This alone makes it harder to look up the latest studies on this disease. It is necessary to unify a term for MMVD. Based on the definitions the authors agree and recommend the term MMVD because it describes the degenerative and pathologic features of this disease. Most of the research has been centered on the mitral valve, and some on the tricuspid valve, but few is known about the myxomatous pulmonary and aortic valve disease.

It is important that veterinarians acknowledge the ACVIM Consensus, which provides a guideline to diagnosis the stage and stage-specific recommended treatment of MMVD. The statements of the Consensus stand on the foundation of evidence-based medicine; some non-consensus treatments are stated due to the lack of clinical drug efficacy and safety trials in this patient population. The consensus classification of the clinical stages of MMVD is more adequate than the adapted New York Heart Association (NYHA) and International Small Animal Cardiac Health Council (ISACHC), which are based

on functional classification. The newer classification aims to categorize patients objectively in the course of their heart disease and to link the severity of signs to adequate treatments at each stage.

The focus on different factors that could alter the biomechanics of the valve, as possible concurrent initiation mechanisms of valve degeneration, discloses processes that could have an important impact on the degeneration. Also initiating chemical stimuli, as serotonin, cytokines, nitric oxide and endothelin still have a strong basis for contributing to this disease.

The main characteristics of canine MMVD are increased cellularity, disorganization of the valve structure and phenotype transformation of VIC and VEC cells<sup>3</sup>. It is uncertain the role of biomechanical overload and aging in the pathogenesis of MMVD<sup>20,34</sup>. It is unclear that the same pathologic process is equal in the different breeds of dogs, or if the predisposed breed like CKCS have specific features<sup>15</sup>. It is relevant to identify the molecular biology, signalling pathways, and gene activation sequences to comprehend the pathobiology and possible aim to developed effective diagnostic and therapeutic strategies for MMVD.

Current therapies are aimed to slow down the preclinical period and to minimize clinical signs and symptoms, but not to its underlying pathology. The couple of last decades the focus has been on developing effective treatments and improving diagnostics. But the last five years have been dedicated to pursue canine molecular biology, so new advances hopefully will be made in MMVD.

## References

1. Atkins, C., Bonagura, J., Ettinger, S., Fox, P., Gordon, S., Haggstrom, S., ... Stepien, R. (2009). Guidelines for the Diagnosis and Treatment of Canine Chronic Valvular Heart Disease, 23, 1142-1150. <https://doi.org/10.1111/jvim.13834>
2. Atkins, C. E., & Häggström, J. (2012). Pharmacologic management of myxomatous mitral valve disease in dogs. *Journal of Veterinary Cardiology*, 14(1), 165-184. <https://doi.org/10.1016/j.jvc.2012.02.002>
3. Aupperle, H., & Disatian, S. (2012). Pathology, protein expression and signaling in myxomatous mitral valve degeneration: Comparison of dogs and humans. *Journal of Veterinary Cardiology*, 14(1), 59-71. <https://doi.org/10.1016/j.jvc.2012.01.005>
4. Birkegård, A. C., Reimann, M. J., Martinussen, T., Häggström, J., Pedersen, H. D., & Olsen, L. H. (2016). Breeding Restrictions Decrease the Prevalence of Myxomatous Mitral Valve Disease in Cavalier King Charles Spaniels over an 8- to 10-Year Period. *Journal of Veterinary Internal Medicine*, 30(1). <https://doi.org/10.1111/jvim.13663>
5. Borgarelli, M., Abbott, J., Braz-Ruivo, L., Chiavegato, D., Crosara, S., Lamb, K., ... Haggstrom, J. (2015). Prevalence and Prognostic Importance of Pulmonary Hypertension in Dogs with Myxomatous Mitral Valve Disease. *Journal of Veterinary Internal Medicine*, 29(2), 569-574. <https://doi.org/10.1111/jvim.12564>

6. Borgarelli, M., & Buchanan, J. W. (2012). Historical review, epidemiology and natural history of degenerative mitral valve disease. *Journal of Veterinary Cardiology*, 14(1), 93-101. <https://doi.org/10.1016/j.jvc.2012.01.011>
7. Borgarelli, M., Crosara, S., Lamb, K., Savarino, P., La Rosa, G., Tarducci, A., & Haggstrom, J. (2012). Survival characteristics and prognostic variables of dogs with preclinical chronic degenerative mitral valve disease attributable to myxomatous degeneration. *Journal of Veterinary Internal Medicine*, 26(1), 69-75. <https://doi.org/10.1111/j.1939-1676.2011.00860.x>
8. Boswood, A., Häggström, J., Gordon, S. G., Wess, G., Stepien, R. L., Oyama, M. A., ... Watson, P. (2016). Effect of Pimobendan in Dogs with Preclinical Myxomatous Mitral Valve Disease and Cardiomegaly: The EPIC Study. A Randomized Clinical Trial. *Journal of Veterinary Internal Medicine*, 30(6), 1765-1779. <https://doi.org/10.1111/jvim.14586>
9. Chompoosan, C., Buranakarl, C., Chaiyabutr, N., & Chansaisakorn, W. (2014). De-creased sympathetic tone after short-term treatment with enalapril in dogs with mild chronic mitral valve disease. *Research in Veterinary Science*, 96(2), 347-354. <https://doi.org/10.1016/j.rvsc.2014.01.006>
10. Connell, P. S., Han, R. I., & Grande-Allen, K. J. (2012). Differentiating the aging of the mitral valve from human and canine myxomatous degeneration. *Journal of Veterinary Cardiology*, 14(1), 31-45. <https://doi.org/10.1016/j.jvc.2011.11.003>
11. Cremer, S. E., Moesgaard, S. G., Rasmussen, C. E., Zois, N. E., Falk, T., Reimann, M. J., ... Olsen, L. H. (2015). Alpha-smooth muscle actin and serotonin receptors 2A and 2B in dogs with myxomatous mitral valve disease. *Research in Veterinary Science*, 100, 197-206. <https://doi.org/10.1016/j.rvsc.2015.03.020>
12. Cremer, S. E., Singletary, G. E., Olsen, L. H., Wallace, K., Häggström, J., Ljungvall, I., ... Oyama, M. A. (2014). Serotonin Concentrations in Platelets, Plasma, Mitral Valve Leaflet, and Left Ventricular Myocardial Tissue in Dogs with Myxomatous Mitral Valve Disease. *Journal of Veterinary Internal Medicine*, 28(5). <https://doi.org/10.1111/jvim.12420>
13. Eriksson, A. S., Häggström, J., Pedersen, H. D., Hansson, K., Järvinen, A. K., Haukka, J., & Kvart, C. (2014). Increased NT-pro ANP predicts risk of congestive heart failure in Cavalier King Charles spaniels with mitral regurgitation caused by myxomatous valve disease. *Journal of Veterinary Cardiology*, 16(3). <https://doi.org/10.1016/j.jvc.2014.05.001>
14. Fox, P. R. (2012). Pathology of myxomatous mitral valve disease in the dog. *Journal of Veterinary Cardiology*, 14(1), 103-126. <https://doi.org/10.1016/j.jvc.2012.02.001>
15. French, A. T., Ogden, R., Eland, C., Hemani, G., Pong-Wong, R., Corcoran, B., & Summers, K. M. (2012). Genome-wide analysis of mitral valve disease in Cavalier King Charles Spaniels. *Veterinary Journal*, 193(1), 283-286. <https://doi.org/10.1016/j.tvjl.2011.09.011>
16. Häggström, J., Boswood, A., O'Grady, M., Jöns, O., Smith, S., Swift, S., ... Difruscia, R. (2013). Longitudinal analysis of quality of life, clinical, radiographic, echocar-diographic, and laboratory variables in dogs with myxomatous mitral valve di-sease receiving pimobendan or benazepril:

- The QUEST study. *Journal of Veterinary Internal Medicine*, 27(6). <https://doi.org/10.1111/jvim.12181>
17. Han, R. I., Black, A., Culshaw, G., French, A. T., & Corcoran, B. M. (2010a). Structural and cellular changes in canine myxomatous mitral valve disease: an image analysis study. *The Journal of Heart Valve Disease*.
18. Han, R. I., Black, A., Culshaw, G., French, A. T., & Corcoran, B. M. (2010b). Structural and cellular changes in canine myxomatous mitral valve disease: an image analysis study. *The Journal of Heart Valve Disease*, 19(1), 60-70.
19. Han, R. I., Clark, C. H., Black, A., French, A., Culshaw, G. J., Kempson, S. A., & Corcoran, B. M. (2013). Morphological changes to endothelial and interstitial cells and to the extra-cellular matrix in canine myxomatous mitral valve disease (endocardiosis). *Veterinary Journal*, 197(2), 388-394. <https://doi.org/10.1016/j.tvjl.2013.01.027>
20. Lacerda, C. M. R., MacLea, H. B., Kisiday, J. D., & Orton, E. C. (2012). Static and cyclic tensile strain induce myxomatous effector proteins and serotonin in canine mitral valves. *Journal of Veterinary Cardiology*, 14(1), 223-230. <https://doi.org/10.1016/j.jvc.2011.12.002>
21. Lake-Bakaar, G. A., Singh, M. K., Kass, P. H., & Griffiths, L. G. (2015). Effect of pimobendan on the incidence of arrhythmias in small breed dogs with myxomatous mitral valve degeneration. *Journal of Veterinary Cardiology*, 17(2), 120-128. <https://doi.org/10.1016/j.jvc.2015.01.005>
22. Liu, M. M., Flanagan, T. C., Lu, C. C., French, A. T., Argyle, D. J., & Corcoran, B. M. (2015). Culture and characterisation of canine mitral valve interstitial and endothelial cells. *Veterinary Journal*, 204(1), 32-39. <https://doi.org/10.1016/j.tvjl.2015.01.011>
23. Ljungvall, I., Höglund, K., Lilliehöök, I., Oyama, M. A., Tidholm, A., Tvedten, H., & Häggström, J. (2013). Serum serotonin concentration is associated with severity of myxomatous mitral valve disease in dogs. *Journal of Veterinary Internal Medicine*, 27(5). <https://doi.org/10.1111/jvim.12137>
24. Ljungvall, I., Rishniw, M., Porciello, F., Ferasin, L., & Ohad, D. G. (2014). Murmur intensity in small-breed dogs with myxomatous mitral valve disease reflects disease severity. *Journal of Small Animal Practice*, 55(November), 545-550. <https://doi.org/10.1111/jsap.12265>
25. Lu, C. C., Liu, M. M., Clinton, M., Culshaw, G., Argyle, D. J., & Corcoran, B. M. (2015). Developmental pathways and endothelial to mesenchymal transition in canine myxomatous mitral valve disease. *Veterinary Journal*, 206(3), 377-384. <https://doi.org/10.1016/j.tvjl.2015.08.011>
26. Lu, C. C., Liu, M. M., Culshaw, G., Clinton, M., Argyle, D. J., & Corcoran, B. M. (2015). Gene network and canonical pathway analysis in canine myxomatous mitral valve disease: A microarray study. *Veterinary Journal*, 204(1), 23-31. <https://doi.org/10.1016/j.tvjl.2015.02.021>
27. Manglabruks, T., & Surachetpong, S. D. (2014). Plasma and platelet serotonin concentrations in healthy dogs and dogs with myxomatous mitral valve disease. *Journal of Veterinary Cardiology*, 16(3), 155-162. <https://doi.org/10.1016/j.jvc.2014.05.003>
28. Markby, G., Summers, K. M., MacRae, V. E., Del-Pozo, J., & Corcoran, B. M. (2017). Myxomatous Degeneration of the Canine Mitral Valve: From Gross Changes to Molecular Events. *Journal of Comparative Pathology*, 156(4), 371-383. <https://doi.org/10.1016/j.jcpa.2017.01.009>

29. Mattin, M. J., Boswood, A., Church, D. B., López-Alvarez, J., McGreevy, P. D., O'Neill, D. G., ... Brodbelt, D. C. (2015). Prevalence of and Risk Factors for Degenerative Mi-tral Valve Disease in Dogs Attending Primary-care Veterinary Practices in England. *Journal of Veterinary Internal Medicine*, 29(3), 847-854. <https://doi.org/10.1111/jvim.12591>
30. Mattin, M. J., Boswood, A., Church, D. B., McGreevy, P. D., O'Neill, D. G., Thomson, P. C., & Brodbelt, D. C. (2015). Degenerative mitral valve disease: Survival of dogs attending primary-care practice in England. *Preventive Veterinary Medicine*, 122(4), 436-442. <https://doi.org/10.1016/j.prevetmed.2015.05.007>
31. Mavropoulou, A., Guazzetti, S., Borghetti, P., De Angelis, E., & Quintavalla, C. (2016). Cytokine expression in peripheral blood mononuclear cells of dogs with mitral valve disease. *Veterinary Journal (London, England : 1997)*, 211, 45-51. <https://doi.org/10.1016/j.tvjl.2016.03.002>
32. Meurs, K. M., Friedenberg, S. G., Williams, B., Keene, B. W., Atkins, C. E., Adin, D., ... Mackay, T. (2018). Evaluation of genes associated with human myxomatous mi-tral valve disease in dogs with familial myxomatous mitral valve degeneration. *Veterinary Journal*, 232, 16-19. <https://doi.org/10.1016/j.tvjl.2017.12.002>
33. Nishida, M., Kagawa, Y., Mizukoshi, T., Mizuno, M., Mizuno, T., Harada, K., & Uechi, M. (2012). Post-mortem evaluation of expanded polytetrafluoroethylene (ePTFE) used in mitral valve repair in dogs. *Journal of Veterinary Cardiology*, 14(1), 307-312. <https://doi.org/10.1016/j.jvc.2011.11.004>
34. Orton, E. C. (2012). Mitral valve degeneration: Still more questions than answers. *Journal of Veterinary Cardiology*, 14(1), 3-5. <https://doi.org/10.1016/j.jvc.2012.02.003>
35. Orton, E. C. (2015). Transcatheter Mitral Valve Therapies, 547-555.
36. Orton, E. C., Lacerda, C. M. R., & MacLea, H. B. (2012). Signaling pathways in mitral valve degeneration. *Journal of Veterinary Cardiology*, 14(1), 7-17. <https://doi.org/10.1016/j.jvc.2011.12.001>
37. Parker, H. G., & Kilroy-Glynn, P. (2012). Myxomatous mitral valve disease in dogs: Does size matter? *Journal of Veterinary Cardiology*, 14(1), 19-29. <https://doi.org/10.1016/j.jvc.2012.01.006>
38. Petit, A. M., Gouni, V., Tissier, R., Trehieu-Sechi, E., Misbach, C., Pouchelon, J. L., ... Chetboul, V. (2013). Systolic arterial blood pressure in small-breed dogs with degenerative mitral valve disease: A prospective study of 103 cases (2007-2012). *Veterinary Journal*, 197(3), 830-835. <https://doi.org/10.1016/j.tvjl.2013.05.040>
39. Rasmussen, C. E., Falk, T., Domanjko Petric, A., Schaldemose, M., Zois, N. E., Moes-gaard, S. G., ... Olsen, L. H. (2014). Holter monitoring of small breed dogs with ad-vanced myxomatous mitral valve disease with and without a history of syncope. *Journal of Veterinary Internal Medicine*, 28(2). <https://doi.org/10.1111/jvim.12290>
40. Reimann, M. J., Ljungvall, I., Hillström, A., Møller, J. E., Hagman, R., Falk, T., ... Olsen, L. H. (2016). Increased serum C-reactive protein concentrations in dogs with congestive heart failure due to myxomatous mitral valve disease. *Veterinary Journal (London, England : 1997)*, 209, 113-118. <https://doi.org/10.1016/j.tvjl.2015.12.006>



41. Reimann, M. J., Møller, J. E., Häggström, J., Markussen, B., Holen, A. E. W., Falk, T., & Olsen, L. H. (2014). R-R interval variations influence the degree of mitral regurgitation in dogs with myxomatous mitral valve disease. *Veterinary Journal*, 199(3), 348-354. <https://doi.org/10.1016/j.tvjl.2014.01.001>
42. Richards, J. M., Farrar, E. J., Kornreich, B. G., Mose, N. S., & Butcher, J. T. (2012). The mechanobiology of mitral valve function, degeneration, and repair. *Journal of Veterinary Cardiology*, 14(1), 47-58. <https://doi.org/10.1016/j.jvc.2012.01.002>
43. Sakarin, S., Rungsipipat, A., & Surachetpong, S. D. (2016). Galectin-3 in cardiac muscle and circulation of dogs with degenerative mitral valve disease. *Journal of Veterinary Cardiology*, 18(1), 34-46. <https://doi.org/10.1016/j.jvc.2015.10.007>
44. Sleeper, M. M., Maczuzak, M. E., & Bender, S. J. (2015). Myocardial infarct associated with a partial thickness left atrial tear in a dog with mitral insufficiency. *Journal of Veterinary Cardiology*, 17(3), 229-236. <https://doi.org/10.1016/j.jvc.2015.04.003>
45. Uechi, M. (2012). Mitral valve repair in dogs. *Journal of Veterinary Cardiology*, 14(1), 185-192. <https://doi.org/10.1016/j.jvc.2012.01.004>
46. Uechi, M., Mizukoshi, T., Mizuno, T., Mizuno, M., Harada, K., Ebisawa, T., ... Nakamura, T. (2012). Mitral valve repair under cardiopulmonary bypass in small-breed dogs: 48 cases (2006-2009). *Journal of the American Veterinary Medical Association*, 240(10), 1194-1201. <https://doi.org/10.2460/javma.240.10.1194>
47. Yokoyama, S., Kanemoto, I., Mihara, K., Ando, T., Kawase, K., Sahashi, Y., & Iguchi, K. (2017). Treatment of severe mitral regurgitation caused by lesions in both leaflets using multiple mitral valve plasty techniques in a small dog. *Open Veterinary Journal*, 7(4), 328. <https://doi.org/10.4314/ovj.v7i4.7>
48. Zois, N. E., Moesgaard, S. G., Kjelgaard-Hansen, M., Rasmussen, C. E., Falk, T., Fossing, C., ... Olsen, L. H. (2012). Circulating cytokine concentrations in dogs with different degrees of myxomatous mitral valve disease. *Veterinary Journal*, 192(1), 106-111. <https://doi.org/10.1016/j.tvjl.2011.05.009>

## Notes

**Forma de citar:** Orozco SC, Olivera-Angel M, Vargas-Pinto P. Insights on the canine mitral valve in the course of myxomatous mitral valve disease. *Rev. CES Med. Zootec.* 2019; Vol 14 (1): 40-56.