

# Intestinal Obstruction Secondary to Gallstone Ileus in a Patient with Cholangitis: Case Report

Julián David Castelblanco-Pérez,<sup>1\*</sup> César Augusto Turca-Cruz,<sup>2</sup> Lady Stefani Bautista-Rodríguez,<sup>3</sup> Alexis René Manrique-Mendoza.<sup>4</sup>

## OPEN ACCESS

### Citation:

Castelblanco-Pérez JD, Turca-Cruz CA, Bautista-Rodríguez LE, Manrique-Mendoza AR. Intestinal Obstruction Secondary to Gallstone Ileus in a Patient with Cholangitis: Case Report. *Revista colomb. Gastroenterol.* 2023;38(3):360-363. <https://doi.org/10.22516/25007440.977>

<sup>1</sup> General practitioner, specialist clinic, Universidad Pedagógica y Tecnológica de Colombia (UPTC). Sogamoso, Colombia.

<sup>2</sup> General practitioner, EPS Sanitas Tunja, Colombia.

<sup>3</sup> Emergency physician, Clínica San José de Cúcuta. Cúcuta, Colombia.

<sup>4</sup> General and advanced laparoscopic/bariatric surgery specialist, Hospital Universitario San Rafael de Tunja. Tunja, Colombia.

\*Correspondence: Julián David Castelblanco Pérez.  
[castelblancoperezjuliandavid@gmail.com](mailto:castelblancoperezjuliandavid@gmail.com)

Received: 28/09/2022

Accepted: 08/11/2022



## Abstract

Gallstone ileus manifests as intestinal obstruction. It occurs due to the passage of a stone and its subsequent lodging in the lumen of the digestive tract. The diagnosis is confirmed by imaging; the gold standard is abdominal tomography. Management is based on the extraction of the intraluminal calculus in one or more surgical times, depending on the patient's condition. We present the case of a patient with multiple comorbidities who showed a picture of cholangitis complicated by gallstone ileus and successfully treated with enterolithotomy. Surgical management is controversial since the optimal approach for these patients has not been established.

## Keywords

Cholangitis, gallstone ileus, intestinal obstruction.

## INTRODUCTION

Gallstone ileus manifests as a mechanical obstruction of the gastrointestinal tract, frequently preceded by cholecystitis. It is responsible for 1%-3% of total cases of obstruction, occurring in 0.3% to 0.5% of all patients with cholelithiasis<sup>(1)</sup>.

It is caused by the passage of a stone and its subsequent accommodation in the lumen of the GI tract<sup>(2)</sup> due to the formation of fistulas between the gallbladder and the intestine. The most common fistulas are cholecystoduodenal fistulas, followed by cholecystojejunal, cholecystocolonic, and cholecystogastric fistulas. Gallstone ileus is less common due to the passage of stones >2 cm from the ampulla of Vater to the GI tract. When the stone lodges in the duo-

denum and obstructs the gastric outlet, it is called *Bouveret syndrome*. In contrast, when it hits the ileocecal valve, it is called *Barnard syndrome*<sup>(3)</sup>, and the most common sites of obstruction are the ileum, jejunum, duodenum, colon, and stomach<sup>(4)</sup>.

The clinical picture manifests in acute, subacute, and chronic forms. In the formers, there is a sudden intestinal obstruction with nausea, vomiting, abdominal pain, distension, absence of feces, and flatus. In the subacute form, symptoms of intestinal obstruction occur, but flatus is present. In the chronic form (called *Karewsky syndrome*), there are intermittent periods of obstruction followed by asymptomatic periods caused by the passage of the stone through the intestinal lumen until its expulsion in the feces or final

impaction. In older patients, the Mordor triad (intestinal obstruction, history of biliary disease, and signs of cholecystitis) occurs<sup>(5)</sup>.

## CLINICAL CASE

This is an 86-year-old male patient with a history of cerebrovascular disease, atrial fibrillation, and a pacemaker. He presented with a 24-hour clinical picture of abdominal pain in the right upper quadrant, associated with fever and emesis of bile content. On physical examination, he was found to be dehydrated, jaundiced, and with a positive Murphy's sign. Paraclinical tests showed leukocytosis, neutrophilia, and altered hepatobiliary biochemistry. A diagnosis of Tokyo 2 cholangitis with intermediate risk for choledocholithiasis was made, and antibiotics were started according to management guidelines. An ultrasound of the bile ducts was taken, reporting a gallbladder with gas interposition and a significant acoustic shadow suggestive of a gallbladder calculus mold corresponding to a positive Wes sign. Due to the history of pacemaker use, cholangioresonance was ruled out, indicating an abdominal tomography with double contrast.

During hospitalization, his general condition deteriorated, and sepsis of biliary origin was suspected, so they decided to take him for management in the intensive care unit (ICU). The abdominal tomography report did not allow an adequate definition of the gallbladder; it showed target-and string of pearls-like images, suggestive of mechanical intestinal obstruction, associated with intussusception and intestinal ischemia with significant distention of thin loops (**Figure 1**). Additionally, an image of intrahepatic pneumobilia was observed (**Figure 2**), for which an exploratory laparotomy was performed. An intestinal obstruction was

found 170 cm from the angle of Treitz due to an ogival gallstone measuring 6 \* 4 cm (**Figure 3**). An enterolithotomy was performed without correction of the cholecystoenteric fistula in the first surgical stage, requiring the placement of the vacuum-assisted closure (VAC) system secondary to evisceration due to significant distention of intestinal loops.

In the second surgical stage, the dysfunctional VAC system, kinking of the enterorrhaphy, and an intraluminal clot proximal to it that obstructed the intestinal lumen were found, so the second plane of enterorrhaphy was removed with permeabilization of the intestinal lumen and skin closure.

A flap closed the fascia and the skin in the third surgical stage. During the procedure, no leakage through the enterorrhaphy was observed. Subsequently, the patient was discharged without post-surgical complications.

## DISCUSSION

The diagnosis is made by X-ray, ultrasound, or abdominal tomography imaging. The X-ray showed pneumobilia or Gotta-Mentschler sign, distention of the intestinal loops, and radiopaque stone (Rigler's triad) pathognomonic of the disease when at least two criteria are present. However, it is only found in 15-53% of cases. It becomes Rigler's tetrad when a change in stone position is located on serial X-rays. Additionally, if an X-ray with contrast medium is performed, Forchet's sign (intestine with a snake-shaped silhouette surrounded by a halo of radiolucent stones) and Petren's sign (passage of contrast medium into the gallbladder through the fistula) are described<sup>(3,6,7)</sup>. Abdominal ultrasound has better diagnostic performance in detecting radiopaque stones, pneumobilia, and the fistula site; however, it is operator-dependent, and the patient's clinical status



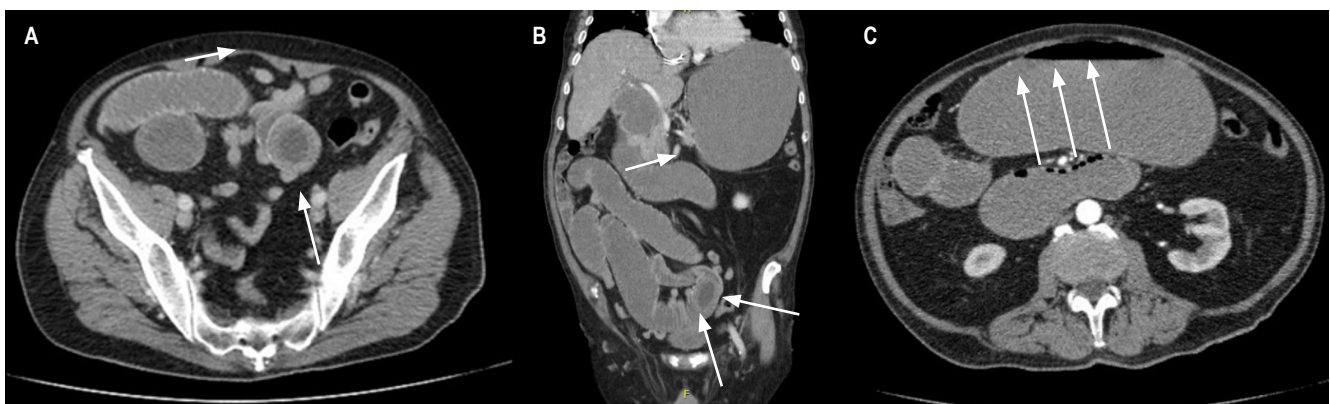

**Figure 1.** A and B. Target-like image from abdominal tomography suggestive of intestinal obstruction due to intussusception. C. String of pearls-like image suggestive of intestinal obstruction. Images owned by the authors.



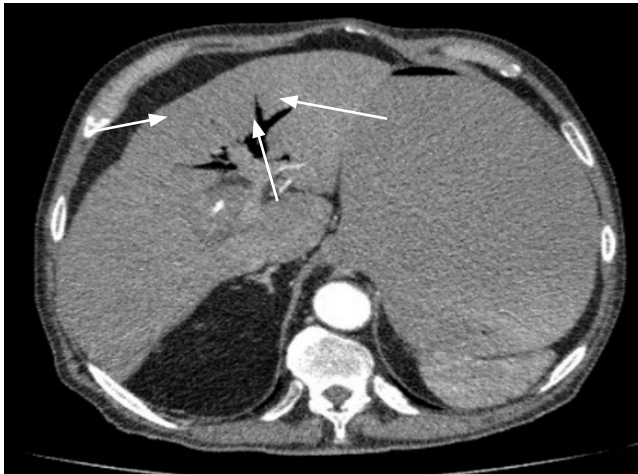

**Figure 2.** Image of intrahepatic pneumobilia. Image owned by the authors.

may alter the examination results. Abdominal tomography is considered the gold standard for diagnosis since it has a sensitivity of 93% and a specificity of 100%, in addition to determining the viability of the intestinal segments<sup>(8,9)</sup>.

Initial management involves intestinal rest, decompression of the GI tract using a nasogastric tube, volumetric resuscitation with crystalloids, and electrolyte replacement<sup>(10)</sup>, followed by surgical management for deobstruc-

tion by removing the stone<sup>(1)</sup>. The procedure is performed with a clipping of the affected intestine, a longitudinal cut at the antimesenteric border, stone extraction, and transverse closure of the intestinal wall to prevent stenosis<sup>(6)</sup>.

The optimal management in these patients is discussed, describing three types of procedures: enterolithotomy, enterolithotomy plus fistula closure in a single surgical stage, or enterolithotomy plus delayed fistula closure<sup>(8)</sup>. The procedure is chosen individually according to the patient's condition: in critically ill patients, only enterolithotomy is performed, while in patients with less severe forms of the disease, the fistula is closed in a single surgical stage. Delayed fistula closure is chosen in patients with a persistent clinical picture in whom only enterolithotomy was performed since the risk of recurrence is 5% to 33%, and spontaneous fistula closure occurs in up to 50% of cases<sup>(5,9)</sup>. It has been reported that the obstruction is managed by removing the stone by open and laparoscopic means in cases of stone enclavation at the small and large intestine levels or less commonly by endoscopic means when the obstruction occurs in the sigmoid colon<sup>(8,11)</sup>.

## CONCLUSIONS

We presented a clinical case of intestinal obstruction secondary to gallstone ileus with the typical characteristics of intestinal obstruction preceded by cholecystitis, successfu-



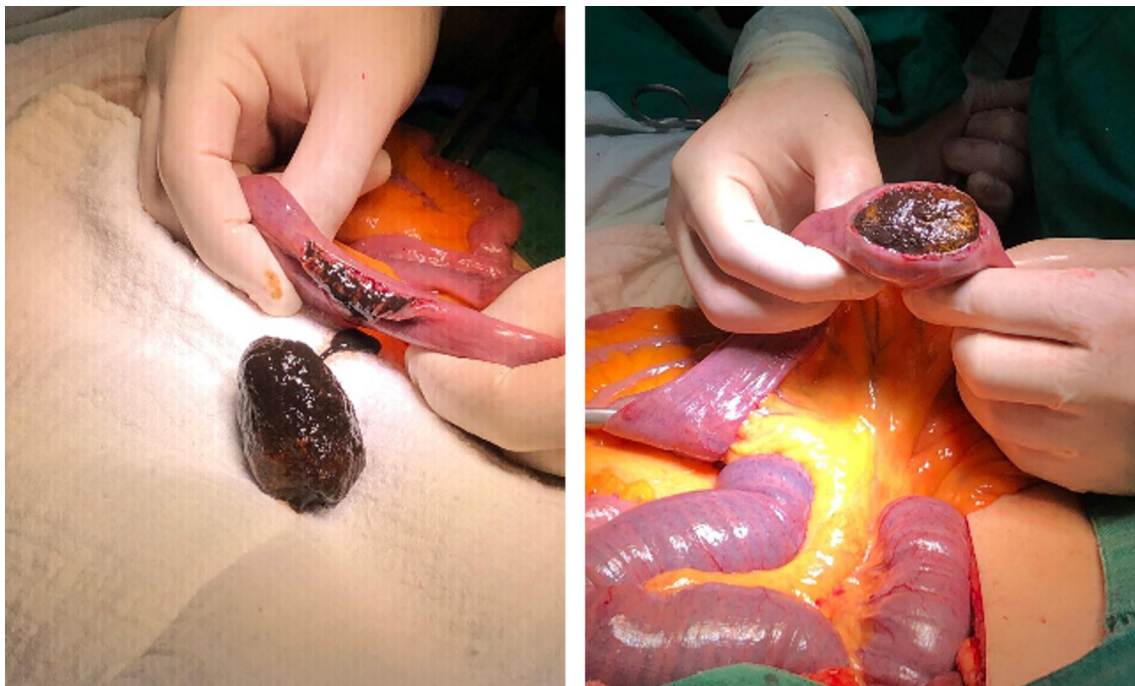

**Figure 3.** Removal of gallstone by enterolithotomy. Image owned by the authors.

lly managed with enterolithotomy in the first surgical stage without closure of the cholecystoenteric fistula. Subsequently, he required multiple surgical reinterventions secondary to bleeding and kinking of the enterorrhaphy. However, he had a favorable outcome on discharge. The findings of the clinical picture are compatible with what has been reported in the literature. The surgical approach is controversial since a consensus has yet to be reached on the surgical technique of choice due to the small number of reported cases.

## Funding source

This article was financed with resources from the research team.

## Conflicts of interest

The research team has no conflicts of interest.

## REFERENCES

1. Chung AYA, Duke MC. Acute Biliary Disease. *Surgical Clinics of North America*. 2018;98(5):877-94. <https://doi.org/10.1016/j.suc.2018.05.003>
2. Salazar-Jiménez MI, Alvarado-Durán J, Fermín-Contreras MR, Rivero-Yáñez F, Lupian-Angulo AI, Herrera-González A. Íleo biliar, revisión del manejo quirúrgico. *Cir Cir*. 2018;86(2):182-6. <https://doi.org/10.24875/CIRU.M18000032>
3. Ploneda-Valencia CF, Gallo-Morales M, Rinchon C, Navarro-Muñiz E, Bautista-López CA, de la Cerda-Trujillo LF, et al. Gallstone ileus: An overview of the literature. *Rev Gastroenterol Mex*. 2017;82(3):248-54. <http://dx.doi.org/10.1016/j.rgm.2016.07.006>
4. Inukai K, Uehara S, Miyai H, Takashima N, Yamamoto M, Kobayashi K, et al. Sigmoid gallstone ileus: A case report and literature review in Japan. *Int J Surg Case Rep*. 2018;49:51-4. <https://doi.org/10.1016/j.ijscr.2018.06.015>
5. Nuño-Guzmán CM. Gallstone ileus, clinical presentation, diagnostic and treatment approach. *World J Gastrointest Surg*. 2016;8(1):65-76. <https://doi.org/10.4240/wjgs.v8.i1.65>
6. Mirza Gari MK, Eldamati A, Foula MS, Al-Mulhim AM, Abdulmomen AA. Laparoscopic management for gallstone ileus, case report. *International Journal of Surgery Case Rep*. 2018;51:268-71. <https://doi.org/10.1016/j.ijscr.2018.09.004>
7. Jakubauskas M, Luksaite R, Sileikis A, Strupas K, Poskus T. Gallstone ileus: Management and clinical outcomes. *Medicina (Kaunas)*. 2019;55(9):598. <https://doi.org/10.3390/medicina55090598>
8. Hussain J, Alrashed AM, Alkhadher T, Wood S, Behbehani AD, Termos S. Gall stone ileus: Unfamiliar cause of bowel obstruction. Case report and literature review. *Int J Surg Case Rep*. 2018;49:44-50. <https://doi.org/10.1016/j.ijscr.2018.06.010>
9. Stagnitti F, Stagnitti A, Tarcoveanu E. Spontaneous Biliary-Enteric Fistulas and Associated Complications: An Overview. *Chirurgia (Bucur)*. 2021;116(6 Suppl):S28-S35.
10. Ferretti C, Fuks D, Wind P, Zarzavadjian Le Bian A. Laparoscopic management of sigmoid colon gallstone ileus. *Techniques in Coloproctology*. 2018;22(8):605-6. <http://doi.org/10.1007/s10151-018-1818-x>
11. Hajjar R, Létourneau A, Henri M, Heyen F, Latulippe J-F, Poirier M, et al. Cholecystocolonic fistula with a giant colonic gallstone: the mainstay of treatment in an acute setting. *J Surg Case Rep*. 2018;2018(10):rjy278. <http://doi.org/10.1093/jscr/rjy278>





**Available in:**

<https://www.redalyc.org/articulo.oa?id=337782275015>

How to cite

Complete issue

More information about this article

Journal's webpage in redalyc.org

Scientific Information System Redalyc  
Diamond Open Access scientific journal network  
Non-commercial open infrastructure owned by academia

Julián David Castelblanco-Pérez, César Augusto Turca-Cruz,  
Lady Stefani Bautista-Rodríguez,  
Alexis René Manrique-Mendoza

**Intestinal Obstruction Secondary to Gallstone Ileus in a  
Patient with Cholangitis: Case Report**  
**Obstrucción intestinal secundaria a fleo biliar en paciente  
con colangitis: reporte de caso**

*Revista colombiana de Gastroenterología*  
vol. 38, no. 3, p. 360 - 363, 2023  
Asociación Colombiana de Gastroenterología,  
**ISSN:** 0120-9957  
**ISSN-E:** 2500-7440

**DOI:** <https://doi.org/10.22516/25007440.977>