



Brazilian Journal of Cardiovascular Surgery

ISSN: 0102-7638

ISSN: 1678-9741

Sociedade Brasileira de Cirurgia Cardiovascular

Coşkun, Elif; Altınay, Levent; Tutun, Ufuk; Tekin, Anıl
Off-pump Coronary Artery Bypass Grafting in Moyamoya Disease: a Case Report
Brazilian Journal of Cardiovascular Surgery, vol. 33, no. 3, 2018, May-June, pp. 309-311
Sociedade Brasileira de Cirurgia Cardiovascular

DOI: 10.21470/1678-9741-2017-0219

Available in: <http://www.redalyc.org/articulo.oa?id=398956091017>

- How to cite
- Complete issue
- More information about this article
- Journal's webpage in redalyc.org

UABM
redalyc.org

Scientific Information System Redalyc
Network of Scientific Journals from Latin America and the Caribbean, Spain and
Portugal

Project academic non-profit, developed under the open access initiative

Off-pump Coronary Artery Bypass Grafting in Moyamoya Disease: a Case Report

Elif Coşkun¹, MD; Levent Altınay¹, MD; Ufuk Tutun¹, MD; Anıl Tekin¹, MD

DOI: 10.21470/1678-9741-2017-0219

Abstract

Moyamoya disease is a rare, idiopathic, progressive, occlusive disease of the internal carotid artery characterized by the development of collateral vasculature in the brain base. In patients with accompanying coronary artery disease, cardiopulmonary bypass poses a potential risk for perioperative cerebral ischemic

complication. Herein, we report a 53-year-old male case of Moyamoya disease and coronary artery disease who was treated with off-pump coronary artery bypass grafting.

Keywords: Moyamoya Disease. Coronary Artery Bypass, Off-Pump. Coronary Artery Bypass. Coronary Stenosis/Complications/Surgery.

Abbreviations, acronyms & symbols

CABG	= Coronary artery bypass grafting
DSA	= Digital subtraction angiographic
IABP	= Intra-aortic balloon pump
MCA	= Middle cerebral artery

INTRODUCTION

Moyamoya disease is characterized by the occlusion or spontaneous bilateral stenosis of the terminal portion of the internal carotid artery^[1]. There is a limited number of reports on extracranial vessel involvement and accompanying ischemic events in Moyamoya disease^[2].

We report a 53-year-old male case of Moyamoya disease having coronary ischemia treated with off-pump coronary artery bypass grafting (CABG).

CASE REPORT

A 53-year-old male patient was referred to our emergency department due to a sudden-onset chest pain. In his medical history he had coronary artery disease for five years and a CABG

surgery was recommended for him in another healthcare centre one year before. The stenosis in the right internal carotid artery was observed in the preoperative carotid Doppler ultrasonography. The patient was then diagnosed with Moyamoya disease based on subsequent cranial computed tomography and cerebral digital subtraction angiographic (DSA) images (Figure 1). In the DSA scans obtained from the previous institution, the stenosis of the right internal carotid artery extended to the distal ophthalmic branch was observed. Due to the low blood flow in the right middle cerebral artery (MCA), CABG was considered risky for causing cerebral hypoperfusion so their treatment plan was revised to the placement of a coronary stent into the main circumflex artery.

During his evaluation in our center, the ejection fraction was calculated as 48% and the basal, mid-basal posterior and anterior segments of the interventricular septum were hypokinetic. Emergent coronary angiography showed 100% stenosis in the left anterior descending artery and the stent previously placed was patent in the main circumflex artery, while 50% stenosis was observed in the second obtuse marginal artery, followed by 100% stenosis in the main circumflex artery (Figure 2). We decided to perform an elective CABG surgery as a treatment option for the patient, according to the results of the previous examinations. Preoperative written informed consent was obtained from the patient for open heart surgery.

¹Department of Cardiovascular Surgery, Medical Faculty, Zonguldak Bulent Ecevit University, Zonguldak, Turkey.

This study was carried out at Department of Cardiovascular Surgery, Medical Faculty, Zonguldak Bulent Ecevit University, Zonguldak, Turkey.

No financial support.
No conflict of interest.

Correspondence Address:

Elif Coşkun
Department of Cardiovascular Surgery, Medical Faculty, Zonguldak Bulent Ecevit University
Kozlu 67600, Zonguldak, Turkey
E-mail: drelfco@gmail.com

Article received on November 27th, 2017.
Article accepted on February 26th, 2018.

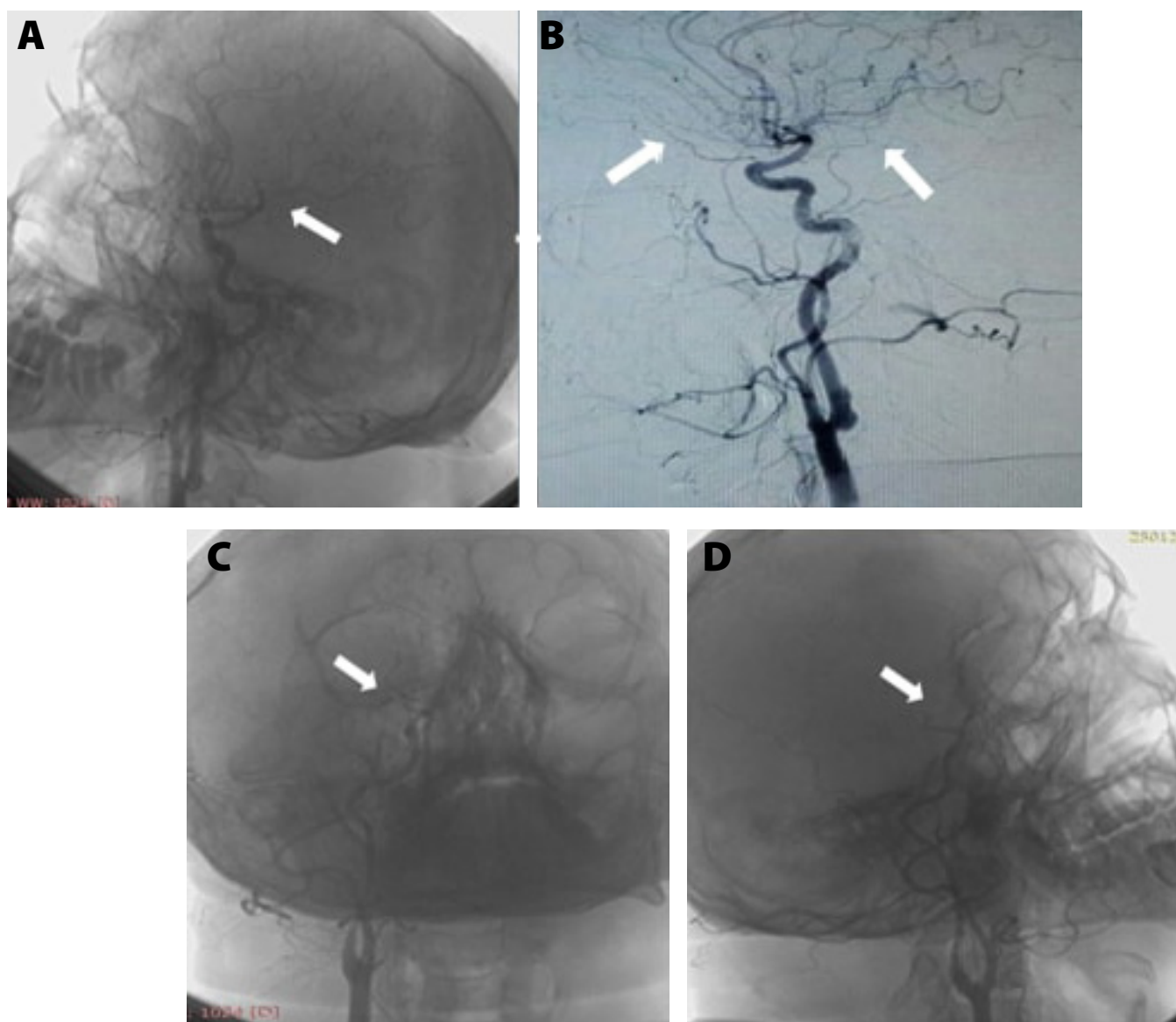

Fig. 1 - Cerebral Artery Digital Subtraction Angiography (DSA). A e B) Left internal carotid arterial injection revealed a normal middle and anterior cerebral arterial blood flow. C e D) Right internal carotid arterial injection revealed a stenosis involving the distal ophthalmic branch without any blood flow in the right middle and anterior cerebral arteries.

Under general anesthesia, the patient received continuous esmolol infusion (50 µg/kg/min). The surgery was performed with off-pump beating heart technique and the heart was stabilized using Octopus® (Medtronic Inc, Minneapolis, USA) tissue stabilizers. The left internal mammary graft was anastomosed to the left anterior descending artery and a saphenous vein graft was anastomosed sequentially to the second obtuse marginal artery without any intraoperative complication. The patient was transferred to the cardiovascular intensive care unit under positive inotropic support (5 µg/kg/min Dopamine). The patient was, then, successfully extubated and discharged on the sixth day after the surgery.

DISCUSSION

Moyamoya disease is a progressive, occlusive cerebrovascular disease without any known etiology which is mostly seen in the Northeast Asian countries^[1].

The disease is characterized by the occlusion or spontaneous bilateral stenosis of the terminal portion of the internal carotid artery^[1]. Transient or permanent cerebral ischemic conditions are typically seen in the childhood, while hemorrhagic diseases are seen in the adulthood^[1]. As a result, Moyamoya disease may present with distinct clinical presentations according to the age of the affected individual^[1].

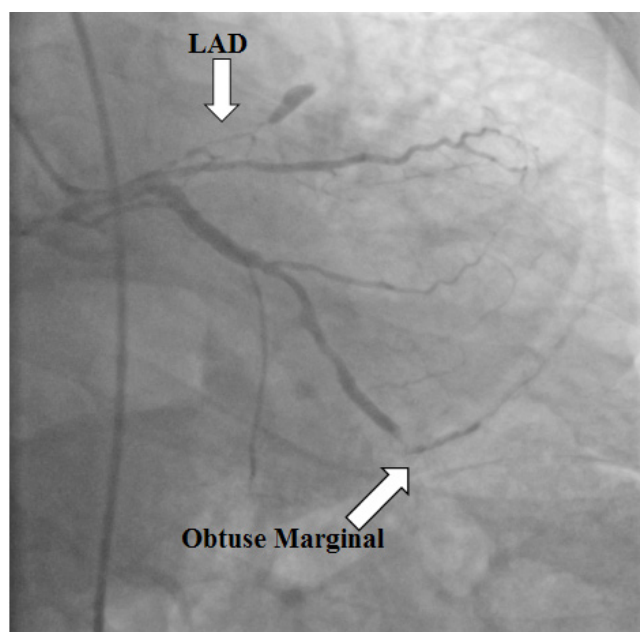

Fig. 2 - Coronary angiography showing 100% stenosis in the left anterior descending artery (LAD) and 50% stenosis in the second obtuse marginal artery, followed by 100% stenosis.

To the best of our knowledge, there are three cases of Moyamoya disease operated with off-pump CABG technique. One of these cases was a 51-year-old Japanese female patient in whom angioplasty was performed for the left anterior descending artery stenosis, followed by elective left anterior mini thoracotomy and minimally invasive direct CABG due to the heart ischemia as assessed by the exercise stress test at 28 weeks of follow-up^[1]. The other cases were a 56-year-old Korean female patient in whom off-pump three-vessel CABG was performed one year before the diagnosis of Moyamoya disease^[3] and a 48-year-old Japanese female patient in whom off-pump CABG was performed with the support of intra-aortic balloon pump (IABP) due to the left main coronary lesion^[4]. Due to the low number of cases and limited intraoperative data, it is challenging to discuss the prevention methods for cerebral ischemia in Moyamoya disease. Prevention of cerebral ischemia in off-pump technique can be achieved by maintaining the systemic blood

pressure over 80 mmHg. In addition, some authors reported the use of IABP to prevent cerebral diseases in patients with Moyamoya disease undergoing CABG^[4].

In the present case of Moyamoya disease, we believe off-pump two-vessel CABG provided a safe approach most probably by preventing CPB-related hypotensive cerebral ischemia. We think this type of management may provide effective prevention of intraoperative and postoperative complications.

Authors' roles & responsibilities

EC	Substantial contributions to the conception or design of the work; or the acquisition, analysis, or interpretation of data for the work; drafting the work or revising it critically for important intellectual content; final approval of the version to be published
LA	Substantial contributions to the conception or design of the work; or the acquisition, analysis, or interpretation of data for the work; final approval of the version to be published
UT	Drafting the work or revising it critically for important intellectual content; final approval of the version to be published
AT	Substantial contributions to the conception or design of the work; or the acquisition, analysis, or interpretation of data for the work; final approval of the version to be published

REFERENCES

1. Komiyama M, Ishikawa T, Takanashi S, Shimizu Y. Minimal invasive direct coronary artery bypass in Moyamoya disease. *Interact Cardiovascular Thorac Surg*. 2003;2(1):65-7.
2. Komiyama M, Nishikawa M, Yasui T, Otsuka M, Haze K. Moyamoya disease and coronary artery disease: case report. *Neurol Med Chir (Tokyo)*. 2001;41(1):37-41.
3. Kim DK, Yoo KJ. Off-pump coronary artery bypass grafting in Moyamoya disease. *Yonsei Med J*. 2007;48(5):876-8.
4. Okamoto Y, Minakata K, Katsu M. Off-pump coronary artery bypass grafting supported by intra-aortic balloon pumping in a patient with Moyamoya disease. *Kyobu Geka*. 2010;63(12):1057-60.



This is an open-access article distributed under the terms of the Creative Commons Attribution License.