



Revista de Biología Tropical

ISSN: 0034-7744

ISSN: 2215-2075

Universidad de Costa Rica

Sánchez-Ferreira, Arantxa; Rincón-Barón, Edgar-Javier; Rueda-Solano, Luis-Alberto
Histology and structure of the testicles in three species of *Ateopus* frogs
(Anura: Bufonidae) endemic to the Sierra Nevada de Santa Marta, Colombia
Revista de Biología Tropical, vol. 69, no. 3, 2021, July-September, pp. 811-828
Universidad de Costa Rica

DOI: <https://doi.org/10.15517/rbt.v69i3.44727>

Available in: <https://www.redalyc.org/articulo.oa?id=44969404003>

- How to cite
- Complete issue
- More information about this article
- Journal's webpage in redalyc.org

UAEH
redalyc.org

Scientific Information System Redalyc
Network of Scientific Journals from Latin America and the Caribbean, Spain and
Portugal

Project academic non-profit, developed under the open access initiative

Sánchez-Ferreira, A., Rincón-Barón, E. J., & Rueda-Solano, L. A. (2021). Histology and structure of the testicles in three species of *Atelopus* frogs (Anura: Bufonidae) endemic to the Sierra Nevada de Santa Marta, Colombia. *Revista de Biología Tropical*, 69(3), 811-828. <https://doi.org/10.15517/rbt.v69i3.44727>

<https://doi.org/10.15517/rbt.v69i3.44727>

Histology and structure of the testicles in three species of *Atelopus* frogs (Anura: Bufonidae) endemic to the Sierra Nevada de Santa Marta, Colombia

Arantxa Sánchez-Ferreira^{1*};  <https://orcid.org/0000-0001-7571-7952>

Edgar Javier Rincón-Barón²;  <https://orcid.org/0000-0003-1347-171X>

Luis Alberto Rueda-Solano^{1,3};  <https://orcid.org/0000-0001-6968-0719>

1. Universidad del Magdalena, Facultad de Ciencias Básicas, Grupo de Investigación en Biodiversidad y Ecología Aplicada, calle 32 No 22-08, Santa Marta, Colombia; biologaaarantxasanchez@gmail.com (Correspondence*)
2. Universidad de Santander, Facultad de Ciencias de la Salud, Grupo de Investigación Agroambiente y Salud-MICROBIOTA, calle 70 No 55-210, Campus Universitario Lagos del Cacique, Bucaramanga, Colombia; ed.rincon@mail.udes.edu.co
3. Departamento de Ciencias Biológicas, Universidad de los Andes, Bogotá, Colombia; biologoluisrueda@gmail.com

Received 19-XI-2020. Corrected 11-V-2021. Accepted 20-VII-2021.

ABSTRACT

Introduction: Testicular histology constitutes one of the least explored aspects in frogs of the genus *Atelopus*. This taxonomic group shows an alarming population decline; therefore, its reproductive biology is one of the greatest topics of interest for its conservation.

Objective: To describe the testicular morphology and the spermatogenic lineage cells in adult males of *Atelopus laetissimus*, *Atelopus nahumae*, and *Atelopus carrikeri* in the Sierra Nevada de Santa Marta, Colombia.

Methods: During June – July 2017 and 2018, sampling was conducted in the localities of San Lorenzo and Páramo Cebolletas, Sierra Nevada de Santa Marta (SNSM), to collect 15 adult males, 5 per species. Testes samples were fixed in Bouin to be processed by the standard paraffin-embedding technique. Histological sections (3 µm) were stained with Hematoxylin-eosin and Mallory-Heidenhain-Azan-Gomori's. For the description and photographic register of the germ cells, the photonic microscopy technique was used with the differential interference contrast system.

Results: The testes are oval organs, compact, light yellow color, and with little vascularization. Externally, they are surrounded by a thin albuginea tunic constituted by regular dense connective tissue. Inside this layer, they are composed of numerous seminiferous tubules of hexagonal contour, in which germ cell cysts are distinguished at different stages of spermatogenesis (spermatogonia I and II, spermatocyte I and II, and early and late spermatids) and spermiogenesis (spermatozoa in fascicles and free spermatozoa). Separating the seminiferous structures is the interstitial tissue in which Leydig cells and blood vessels stand out. Additionally, in the cranial part of the testis, the Bidder's organ was found, formed by two distinguishable regions, the cortex and the medulla. In the cortex, there are previtellogenic oocytes of different sizes surrounded by a monolayer of flat follicular cells. For its part, the medullary region is the connective tissue that nourishes the oocytes and is constituted by blood capillaries.

Conclusions: The gonads of the three species analyzed present a cystic cellular organization similar to other anurans, where all stages of spermatogenesis and spermiogenesis were identified, possibly indicating a continuous reproductive activity. Likewise, the Bidder's organ is reported for the first time in the three *Atelopus* species, which allows suggesting a possible sexual reversion in case of a population decrease of females as a reproductive strategy.

Key words: spermatogenic cells; histology; bidder's organ; sexual reversal; testes.



In anurans, the male reproductive system is made up of the testes and a group of ducts that conduct spermatozoa to the outside (Oliveira et al., 2002). The testes are paired organs with an ovoid shape that are located in the abdominal cavity (Oliveira & Vicentini, 1998; Pierantoni et al., 2002). Internally they present two compartments, the germinal and the interstitial. In the first, they are organized by seminiferous tubules (Duellman & Trueb, 1994) where in turn there are cysts of spermatogonia, spermatocytes, spermatids, and spermatozoa morphofunctionally associated with Sertoli cells (Chavadej et al., 2000; Oliveira et al., 2002). For its part, the interstitium is the tissue between the seminiferous structures formed by collagen fibers, blood vessels, Leydig cells, and other connective tissue elements (Pudney, 1995; Yoshida, 2016). There are several findings related to the morphophysiology of the reproductive system in anurans. Among these, some have focused on aspects such as sperm cell morphology (Carezzano & Cabrera, 2010; Carezzano et al., 2013), the reproductive cycle (Ortiz & Díaz-Páez, 2001), plasma androgen level (Delgado et al., 1989), hormonal stimulants (Aguilar-Miguel et al., 2009), and their relationship with the development of secondary sexual characteristics (Rastogi et al., 1986; Kaptan & Murathanoğlu, 2008).

The morphology of spermatogenic cells is widely described within the order Anura and has been found to be similar (Delgado et al., 1989; Ko et al., 1998; Oliveira & Zieri, 2005). For the Neotropics, little has been studied about the processes of spermatogenesis and spermiogenesis in this group of organisms (Carezzano et al., 2013). It has been evidenced that the majority of anurans present a testis with cystic cellular organization, although with differences in aspects such as pigmentation and thickness of the albuginea tunic (Carlos & Matta, 2009; Guillama et al., 2014). Dark pigmentation in the testes has been described in some species and is caused by cells called melanocytes that are randomly distributed in the albuginea tunic and the interstitium (Aoki et al., 1969; Oliveira et al., 2002; Guillama et al., 2014). These cells

present association with some organs and structures mainly of the vascular system and the reproductive system, which generates intra- and inter-specific differences, for this reason, little is known to date about the function and role of these pigments at the gonadal level (Oliveira & Zieri, 2005; Franco-Belussi et al., 2009).

A unique aspect of the family Bufonidae is the presence of Bidder's organ (BO) in the cranial part of the testis (Vitale-Calpe, 1969; Petrini & Zaccanti, 1998), whose existence has led to think of males as possible hermaphrodites (Ponse, 1927). This structure has been described in several species of neotropical distribution (King, 1907; Ponse, 1927; Alexander, 1932; Brown et al., 2002; Farias et al., 2002; Calisi, 2005). Historically this organ has been considered a rudimentary ovary (Petrini & Zaccanti, 1998) in which only previtellogenic oocytes are formed under natural conditions; on the contrary, laboratory experiments have shown that oocytes can reach mature vitellogenic stages (Pancak-Roessler & Norris, 1991; Tanimura & Iwasawa, 1992; Scaia et al., 2011). The BO has been reported in males and females of the same species with a similar histological morphology (Pancak-Roessler & Norris, 1991; Tanimura & Iwasawa, 1992; Duellman & Trueb, 1994; Farias et al., 2002); in the case of females, it is lost during the early phase of development while in males it remains throughout their life (King, 1908; Ponse, 1927; McDiarmid, 1971). Likewise, it is indicated that it is better developed in juveniles than in adults, where in some species it can degenerate during sexual maturity (McDiarmid, 1971). Although Bidder's organ has been extensively studied, little is known about its functionality (Caroli, 1925; Brown et al., 2002; Silberschmidt-Freitas et al., 2015).

The genus *Atelopus* (Duméril & Bibron, 1841), toads, or harlequin frogs, include about 100 species distributed in moist lowland and highland forests, from Costa Rica to Bolivia (Frost, 2021). In Colombia there are about 45 spp, which are mostly endemic, being the country with the greatest number and diversity of this taxon (Frost, 2021). In Latin America,

previous studies within the genus focus on distribution patterns (La Marca et al., 2005; Cusi et al., 2017), population dynamics (Tarvin et al., 2014), and aspects of its natural history such as ecology (Lötters, 1996), reproductive biology (Lynch, 1986), territoriality (Crump, 1988), and emerging diseases (Lampo et al., 2017). In addition, some works on phylogenetic relationships and biogeography have included this genus (Lötters, 1996; Pramuk et al., 2008; Lötters et al., 2011). In Colombia, the issues addressed in the genus *Atelopus* have focused on ecological aspects such as foraging behavior (Rueda-Solano & Warkentin, 2016), substrate use (Granda-Rodríguez & Del Portillo-Mozo, 2007), thermal ecology (Rueda-Solano et al., 2016a), coloration type (Rueda-Solano, 2008; Rueda-Solano, 2012), tadpole morphology (Rueda-Solano et al., 2015; Pérez-González et al., 2020), monitoring (Gómez-Hoyos et al., 2014), and diseases caused by the chytrid fungus (Rueda-Solano et al., 2016b; Flechas et al., 2017). Several authors have studied important aspects of reproductive biology associated mainly with the breeding season, reproductive effort, and the interspecific amplexus (Pérez-González et al., 2017; Rocha-Usuga et al., 2017). However, other issues such as gonadal morphology (McDiarmid, 1971; Siqueira et al., 2013), sexual maturity (La Marca et al., 1989), and mating patterns (Barrantes-Cartín, 1986; Crump, 1988; Lötters, 1996; Karraker et al., 2006) are still unknown to most representatives of the genus. This group of harlequin frogs is one of the most endangered in the world (La Marca et al., 2005), whose populations have decreased in high mountain habitats, including areas with little intervention (Pounds & Crump, 1994; Pounds et al., 2006). Turning the five endemic frog species that inhabit the Sierra Nevada de Santa Marta (SNMS) into objectives of great interest for the conservation of the genus (IUCN, 2021), among which are the three species under study.

This investigation describes for the first time the testicular morphology in adult males of *Atelopus laetissimus* Ruiz-Carranza et al., 1994, *Atelopus nahumae* Ruiz-Carranza et al.,

1994, and *Atelopus carrikeri* Ruthven, 1916 to know part of their reproductive cycle, providing information on the histological and structural characteristics of the spermatogenic cells. Additionally, possible intersexuality is suggested by the presence of Bidder's organ in the cranial part of the testis. It is necessary to highlight that currently, these species are at threat of extinction that is why knowing part of its reproductive biology will contribute to its conservation.

MATERIALS AND METHODS

Study area: Three sites were sampled at different altitudes in the SNSM in the department of Magdalena in Northern Colombia (Fig. 1A).

Initially the locality of *A. carrikeri* which corresponds to the Páramo de Cebolletas (3 500 m.a.s.l.) located on the Sevilla River to the West of the SNSM (10°54'03" N & 73°55'05" W) and to the East in the San Pedro de la Sierra district in Ciénaga-Magdalena (Fig. 1A, Fig. 1B). The population of *A. laetissimus*, located in the Pascual stream (2 100 - 2 200 m.a.s.l.), San Pedro de la Sierra, SNSM (10°54'3.70" N & 73°55'4.50" W) (Fig. 1A, Fig. 1C). Finally, the *A. nahumae* specimens that occur at the headwaters of the Gaira river (1 560 m.a.s.l.), Serranía de San Lorenzo, SNSM (11°10'2.0" N & 74°10'41.5" W) (Fig. 1A, Fig. 1D).

Field sampling and specimen data: Five field studies were carried out during June-July 2017 and 2018 according to the reproductive season of the species (Carvajalino-Fernández et al., 2008; Granda-Rodríguez et al., 2008; Rocha-Usuga et al., 2017), locating adult males by body size, vocalizations, and the presence of nuptial pad (Sinsch, 1988; Duellman & Trueb, 1994; Carezzano et al., 2013). To find the organisms, the active search method and the recording by visual encounter were applied (Crump & Scott, 1994), with an exploration time that ranged from 6 pm to 11 pm for 3 days in the San Lorenzo sector and 4 days in the Cebolletas sector. The capture was carried

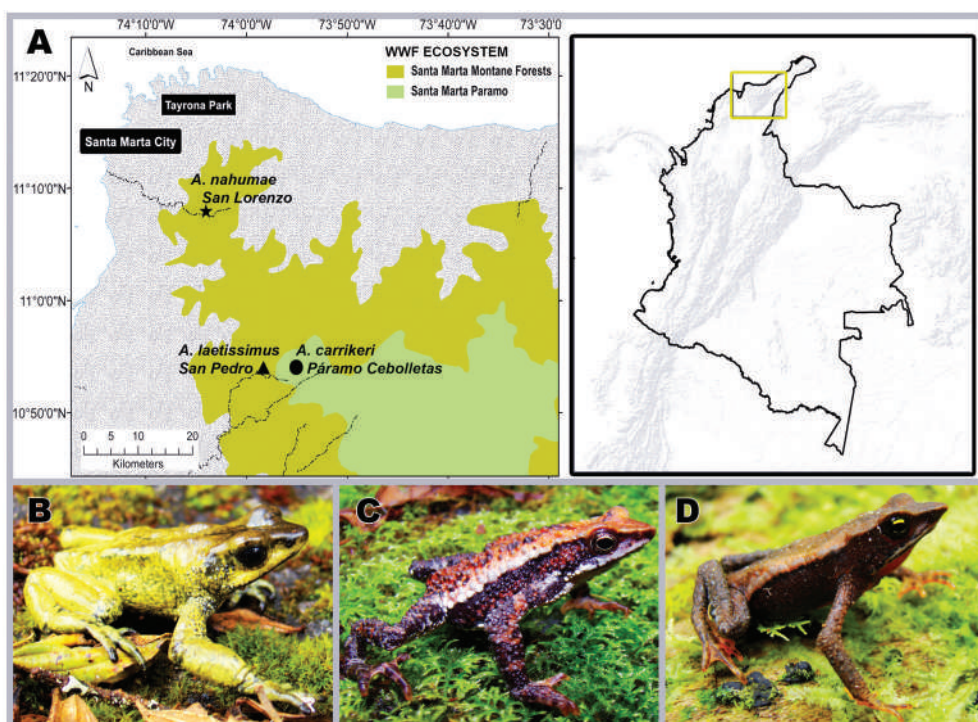

Fig. 1. Geographical location of the sampled localities in the Sierra Nevada de Santa Marta- Magdalena, Northern Colombia, and images of the study species. **A.** Altitudinal distribution of the localities: San Lorenzo-location of *Atelopus nahumae*, San Pedro-location of *Atelopus laetissimus* and Páramo Cebolletas-location of *Atelopus carrikeri*. **B.** *Atelopus carrikeri*. **C.** *Atelopus laetissimus*. **D.** *Atelopus nahumae*.

out manually with the permission of the Corporación Autónoma Regional del Magdalena, resolution No 0425 of 2015. The 15 adult males collected (*Atelopus laetissimus* N = 5; *Atelopus nahumae* N = 5, and *Atelopus carrikeri* N = 5) were transported to the laboratory in plastic containers with little water to avoid desiccation (Carezzano et al., 2013). The sacrifice of the organisms occurred by anesthesia, through abdominal rubbing with Garhocaine gel (based on 20 % Benzocaine) (Phuge & Gramapurohit, 2013). Subsequently, an incision was made in the abdominal wall to remove the gonads for anatomical and morphological analysis. It is worth mentioning that each specimen was treated as established by the Ethics Committee for the correct handling of organisms, approval CICUAL No C.FUA. 17_006 of 2017, Universidad de los Andes, Bogotá-Colombia. The supporting vouchers were deposited at the

Universidad del Magdalena in Santa Marta-Colombia with catalogue number CBUMAG: ANF:01019 - CBUMAG: ANF:01023, CBU-MAG: ANF:01028, CBUMAG: ANF:01036.

Histological analysis: Testes were removed and fixed in Bouin's solution for 48 h at room temperature (Phuge & Gramapurohit, 2013); subsequently preserving them in 70 % ethyl alcohol. After this period, they were washed in distilled water to remove the excess Boiun. They were then dehydrated in the gradual series of ethanols (70 %, 80 %, 90 %, 96 %) for 4 hours at each step and two final steps in 100 % ethanol, a 4-hour change, and a 12-hour change (Hopwood, 1990; Pikle et al., 2017). Rinsing was carried out in two steps by xylol also at 4 h and 12 h (Guillama et al., 2014). The infiltration-inclusion was performed in Paraplast plus (Mc Cormick ®) for 12 h at

55 °C (Asenjo et al., 2011) and from this, cross-sections were obtained with LEICA RM 2125 ® rotary microtome, of 3 µm-thick. The sections were stained with Hematoxylin-Eosin (Luna, 1968) and Mallory-Heidenhain-Azan-Gomori's (Gomori, 1939; Clark, 1973). The sections obtained were examined with a Nikon 80i eclipse® and Nikon eclipse Ni photonic microscope equipped with a differential interference contrast (DIC) system. Also, some sections were analyzed with fluorescence, using the DAPI-FITC-Texas triple band excitation filter which incorporates an excitation filter with narrow band pass windows in the violet (395 to 410 nm), blue (490 to 505 nm), and green (560 to 580 nm) spectral regions. The images were digitized with a Nikon DS-Fi1® camera using the NIS-Elements software version 4.30.02. In the course of the study, it was found that the processes of spermatogenesis and spermiogenesis occurred similarly in the three *Atelopus* species analyzed, therefore, for the detailed description of the germ cells the species that provided the best illustrations were chosen.

RESULTS

The testes are located in the abdominal cavity, ventral to the kidneys joined to them

by a membrane, the gonadal mesenterium or mesorchium. In general, they are oval-shaped, compact, light yellow organs, and with little vascularization (Fig. 2A). Fatty bodies are found in their cranial extremity, with several thin extensions of color yellowish and slightly translucent (Fig. 2B).

Histologically, the testes are lined by the albuginea tunic, a thin layer of regular dense connective tissue in which collagen fibers and blood vessels predominate. The tunic is thin and has no pigment cells. Inside this layer, numerous seminiferous tubules of hexagonal contour are distinguished in which germ cell cysts can be observed at different times of spermatogenesis and spermiogenesis (Fig. 3, Fig. 4). In cysts, cells unite in the same state of differentiation, indicating that they have synchrony of development (Fig. 3A, Fig 4A). Surrounding the seminiferous tubules is the interstitial tissue consisting of loose connective tissue formed by Leydig cells (testosterone-producing) and loose blood capillaries (Fig. 3B). Leydig cells have a rounded or oval-contour nucleus and the chromatin is slightly condensed; at the same time, they can be seen separately or in groups near the blood vessels (Fig. 3B).

Germ cells were identified according to morphology, degrees of nuclear material

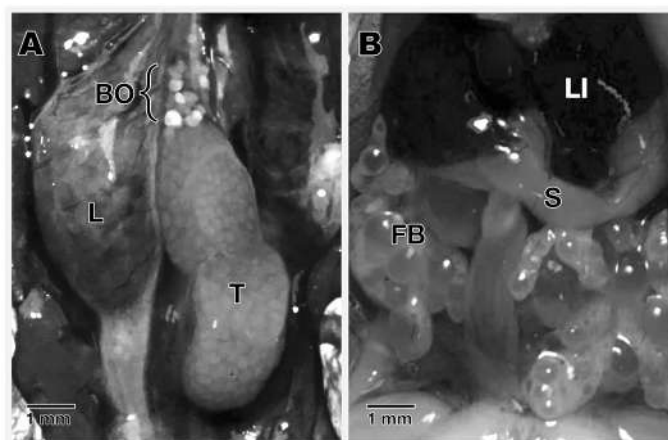

Fig. 2. Anatomical aspect of the testis and Bidder's organ in *Atelopus laetissimus*. **A.** Location of the testicle and Bidder's organ. **B.** Association with other organs present in the abdominal cavity. BO: bidder's organ; FB: fatty bodies; L: lung; LI: liver; S: stomach; T: Testicle.

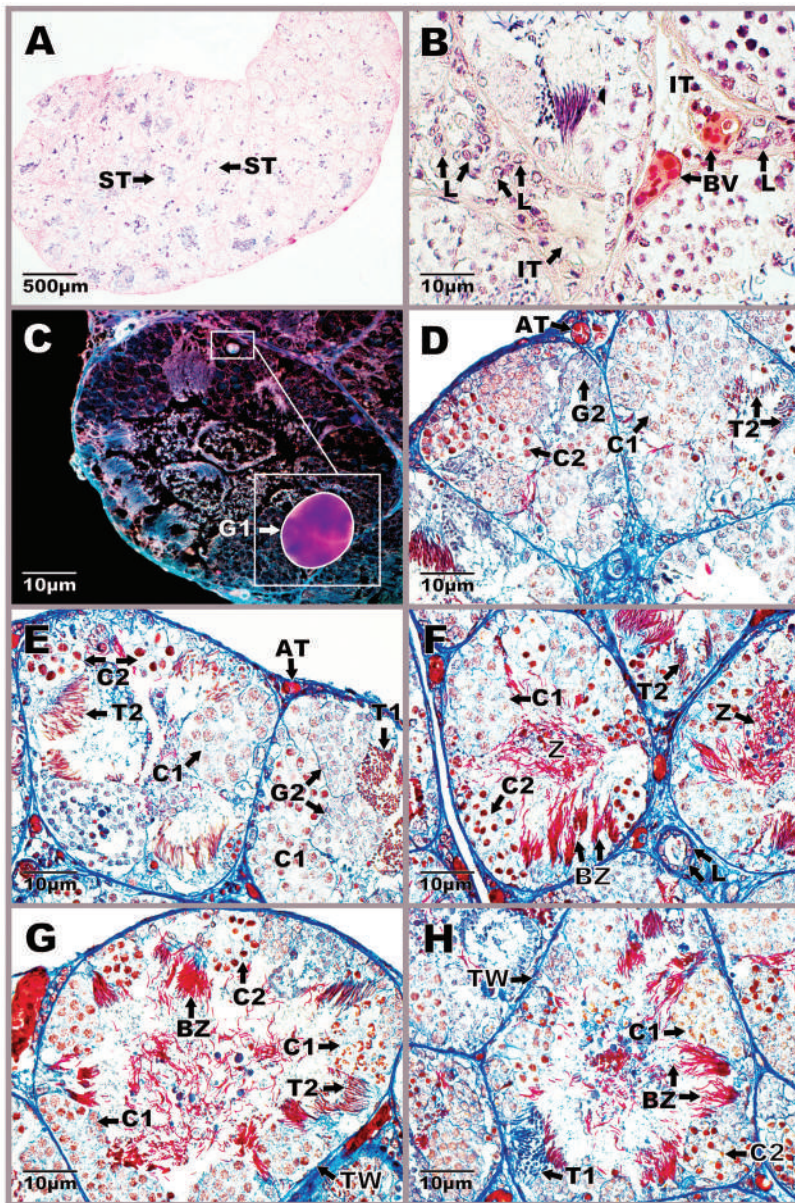

Fig. 3. Aspect of the testicular anatomy in *Atelopus carrikeri* during the breeding season **A.** General view of the male gonad with abundant seminiferous tubules **B.** Detail of the interstitial tissue between two seminiferous tubules showing Leydig cells and blood capillaries. Figures A and B stained with Hemtaoxilin-eosin (photon microscopy with the differential interference contrast-DIC system). **C.** Primary spermatogonia, in the field with a DAPI-FITC-Texas triple band excitation filter. One per cyst is seen near the wall of the seminiferous tubule. **D-H.** Seminiferous tubules with spermatogenic cell cysts at different stages of development. Mallory-Heidenhain-Azan-Gomori's stain (photon microscopy with the differential interference contrast-DIC system). AT: albuginea tunic; BV: blood vessels; BZ: bundle of spermatozoas; C1: primary spermatocytes; C2: secondary spermatocytes; G1: primary spermatogonia; G2: secondary spermatogonia; IT: interstitial tissue; L: leydig cells; ST: seminiferous tubule; T1: early spermatids; T2: late spermatids; TW: tubular wall; Z: spermatozoa in the lumen.

condensation, and cystic arrangement (Fig. 3C, Fig. 3D, Fig. 3E, Fig. 3F, Fig. 3G, Fig. 3H, Fig. 4A, Fig. 4B, Fig. 4C, Fig. 4D, Fig. 4E, Fig. 4F, Fig. 4G, Fig. 4H). Spermatogonia are the cells that initiate the spermatogenic process and undergo multiple mitotic divisions that give rise to a large clonal population of germ cells. Of these, two types were identified: primary spermatogonia (I) and secondary spermatogonia (II). The former are the largest cells with a rounded contour, large polymorphic nucleus, and mostly euchromatic (Fig. 3C). They are usually very close to the seminiferous tubule wall and are arranged one per cyst (Fig. 3C). From their mitotic division, secondary spermatogonia originate, cells that do form cysts and are smaller than the primary. Regarding their morphocytological characteristics, they present the basophilic cytoplasm, small spherical nuclei, and scarcely heterochromatic (Fig. 3D, Fig. 3E, Fig. 4G, Fig. 4H).

In relation to the next stage of development, two classes of spermatocytes were identified: primary spermatocytes (I) and secondary spermatocytes (II). Primary spermatocytes originate from the mitotic differentiation of secondary spermatogonia and constitute the most abundant phase during the spermatogenesis process. These are cells with oval contour, large euchromatic nucleus, without nucleolus, and abundant cytoplasm (Fig. 3D, Fig. 3E, Fig. 3F, Fig. 3G, Fig. 3H, Fig. 4B, Fig. 4C, Fig. 4D, Fig. 4E, Fig. 4F, Fig. 4H). Generally, they are observed in different phases of the first meiotic division, presenting various degrees of condensation in the chromatin. These cells differ from spermatogonia II because they are larger and the cysts are larger. For their part, secondary spermatocytes are haploid cells that are distinguished by being smaller than their predecessors (spermatocytes I). They have basophilic nuclei, with a rounded contour, condensed chromatin, and the cytoplasm is translucent without any granulations (Fig. 3D, Fig. 3E, Fig. 3F, Fig. 3G, Fig. 3H, Fig. 4B, Fig. 4C, Fig. 4D, Fig. 4E, Fig. 4F, Fig. 4G, Fig. 4H).

Continuing with the development phases, spermatids are the result of the second meiotic

division and their cell population has a wide variety of shapes ranging from spherical to elongated (Fig. 3E, Fig. 4D). In the analyzed species were found in two stages: early spermatids (I) and late spermatids (II). Early spermatids have a round shape, spherical nucleus, slightly compressed, and condensed chromatin (Fig. 3E, Fig. 3H, Fig. 4D). These differ from spermatocytes II because they are smaller and with denser chromatin. Late spermatids are elongated cells with an elongated nucleus and condensed chromatin (Fig. 3D, Fig. 3E, Fig. 3F, Fig. 3G, Fig. 4D, Fig. 4E, Fig. 4G). In some preparations, they are seen to have weakly stained flagella (Fig. 3E, Fig. 4D). Spermatids undergo the spermiogenesis process to give rise to spermatozoa, which are the most elongated and basophilic cells of the germ lineage; their characteristics include a compact nucleus and reduced cytoplasm. These were observed at two moments of spermiogenesis, in the first phase, they form compact groups like fascicles due to their association with Sertoli cells, in such that the proximal part that contains the nucleus is associated with these nourishing cells and the distal part that corresponds mainly to the flagellum is located towards the lumen of the cyst (Fig. 3F, Fig. 3G, Fig. 3H, Fig. 4B, Fig. 4C, Fig. 4D, Fig. 4E, Fig. 4F). In the second stage, they completely lose the fascicular arrangement and are free towards the lumen of the seminiferous tubules (Fig. 3F, Fig. 4B, Fig. 4F, Fig. 4G).

Additionally, the specimens of the three analyzed species presented a Bidder's organ in the cranial part of the testis (Fig. 5A, Fig. 5B).

This organ *in vivo* appears yellow and slightly translucent (data not illustrated). Histologically, it is made up of two regions: the cortex and the medulla (Fig. 5C, Fig. 5D). The medulla is the intermediate tissue that nourishes the oocytes, which constitutes a loose irregular connective tissue with numerous blood capillaries (Fig. 5D). In the cortex, there are abundant previtellogenic oocytes of different sizes, surrounded by a layer of follicular cells (Fig. 5C). Follicular cells form a simple flat epithelium (Fig. 5E). For their part, oocytes

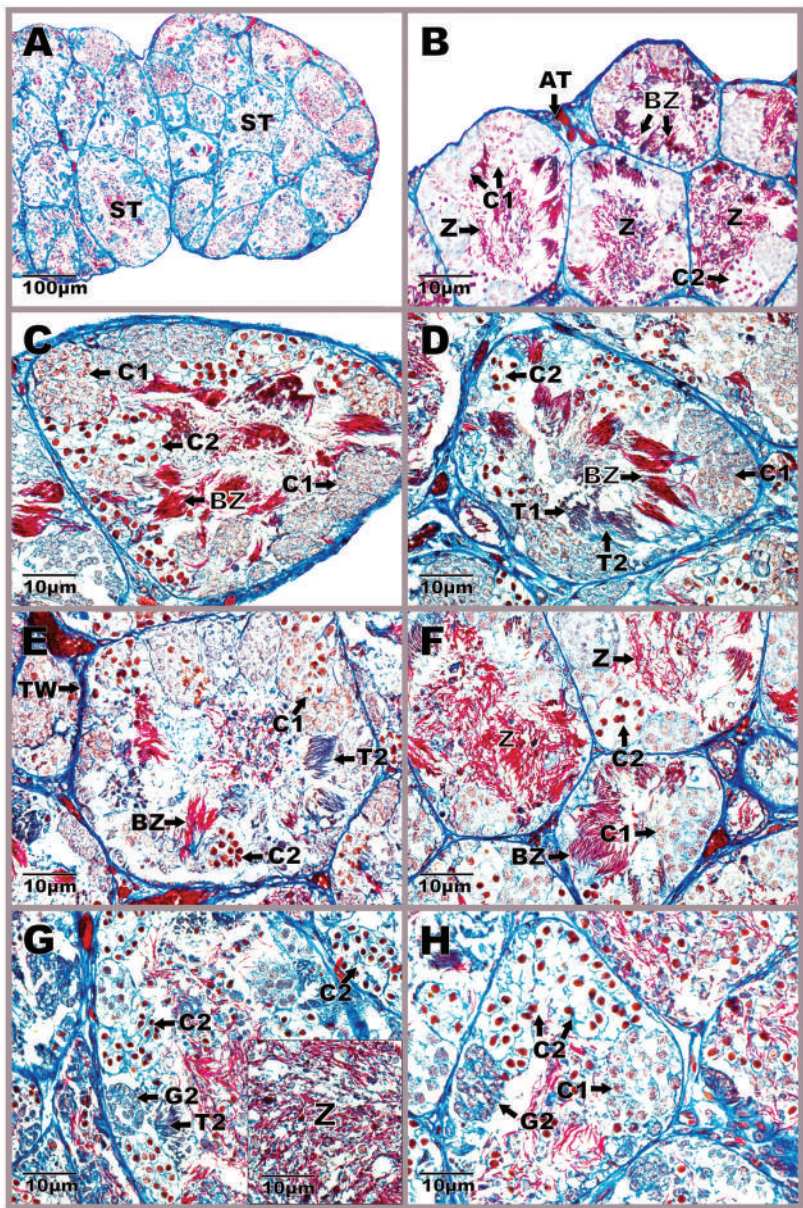

Fig. 4. Aspect of the testicular anatomy in *Atelopus nahumae* during the breeding season. **A.** General view of the male gonad with abundant seminiferous tubules. **B-H.** Seminiferous tubules with spermatogenic cell cysts at different stages of development. Photomicrographs stained with Mallory-Heidenhain-Azan-Gomori's (photon microscopy with the differential interference contrast-DIC system). AT: albuginea tunic; BZ: bundle of spermatozoas; C1: primary spermatocytes; C2: secondary spermatocytes; G2: secondary spermatogonia; ST: seminiferous tubule; T1: early spermatids; T2: late spermatids; TW: tubular wall; Z: spermatozoa in the lumen.

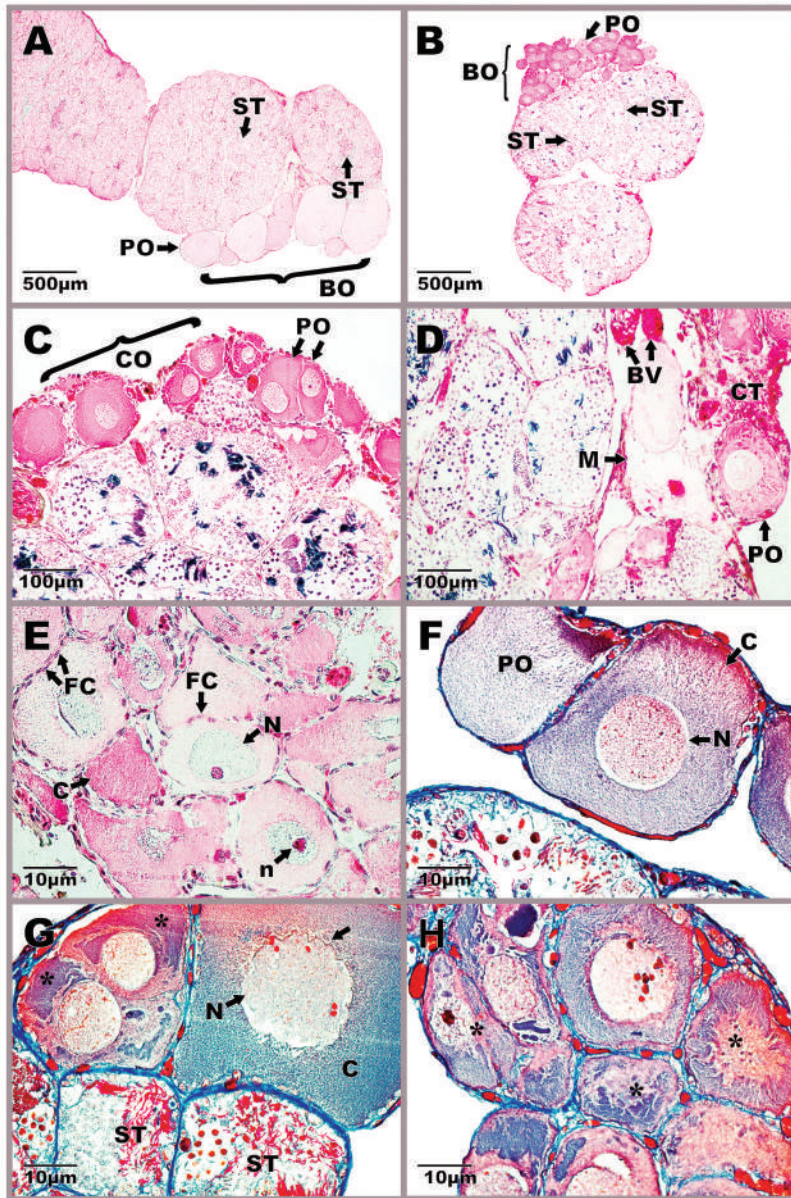

Fig. 5. Morphophysiology of Bidder's organ in *Atelopus carrikeri* and *Atelopus nahumae*. **A-B.** Location of the Bidder's organ in the cranial portion of the testis. **C.** Cortex region with previtellogenic oocytes. **D.** Region of the medulla formed by connective tissue and blood capillaries. **E-F.** Different-sized previtellogenic oocytes surrounded by a simple flat epithelium. **G-H.** Atretic oocytes with nuclear and cytoplasmic disintegration (*). Sections stained with Mallory-Heidenhain-Azan-Gomori's and Hematoxylin-eosin staining (photon microscopy with the differential interference contrast-DIC system). Photomicrographs A, F-H of *A. carrikeri* individuals and images B-E of *A. nahumae* specimens. BO: bidder's organ; BV: blood vessels; C: cytoplasm; CO: cortex; CT: connective tissue; FC: follicular cells; M: medulla; N: nucleus; n: nucleolus; PO: previtellogenic oocytes; ST: seminiferous tubule. The scalloped nuclear envelope of atretic oocytes (↓).



are large cells, with an acidophilic nucleus and prominent nucleoli (Fig. 5C, Fig. 5D, Fig. 5G, Fig. 5H). There were also abundant atretic oocytes with nuclear and cytoplasmic disintegration (Fig. 5G, Fig. 5H). The nuclear membrane of oocytes in the atresia process appears undulating and the nucleus loses its oval shape (Fig. 5G, Fig. 5H). In general, the absence of some type of specialized tissue that separates the Bidder's organ from the testicular region is appreciated, beyond the connective tissue that nourishes them. Therefore, bidderian oocytes are close to the seminiferous tubules with cysts in different spermatogenic stages.

DISCUSSION

The testicular architecture of *A. laetissimus*, *A. nahumae*, and *A. carrikeri* presented great similarity with the descriptions of other species of the same family such as *Rhinella arenarum* (Cavicchia & Moviglia, 1983), *Anaxyrus woodhousii* (Atherton, 1974), and *Bufo bufo* (Falconi et al., 2004). Germline cells exhibited intense spermatogenic activity and cyst arrangement, being a common appearance in anurans and a predictive property of anamniotic testicular evolution (Atherton, 1974; Lofts, 1974). Cysts form a hematotesticular barrier that provides an optimal microenvironment for germ cell maturity and is a diagnostic feature of the Anura order (Cavicchia & Moviglia, 1983). In general, all stages of spermatogenesis were identified, although there was a predominance of spermatids (early and late) and spermatozoa (in fascicles and free), which confirmed sexual maturity and reproductive activity of the organisms (Iturriaga et al., 2012; Pacheco-Florez & Ramírez-Pinilla, 2014). This suggests that the analyzed species may present continuous spermatogenic activity (Burgos & Mancini, 1948; Oliveira et al., 2002), as occurs in most species of neotropical distribution where all cell stages are present throughout the year (Rastogi, 1976; Lofts, 1987; Oliveira et al., 2002). However, to corroborate this hypothesis, it would be necessary to carry out samplings in non-reproductive seasons.

The morphocytological characteristics of the primary spermatogonia analyzed in this work are similar to those reported in the literature for various groups of anurans (King, 1907; Cavicchia & Moviglia, 1983; Oliveira & Vicentini, 1998). In contrast, for some species like *Peltophryne fustiger*, *Pelophylax ridibunda*, and *Dendropsophus minutus* primary spermatocytes constitute the largest cells (Kaplan & Murathanoglu, 2008; Sanz-Ochotorena et al., 2008; Ferreira & Mehanna, 2012). In relation, to the next stage of development that includes secondary spermatogonia, a phase of intense cell division that remains until the formation of early spermatids (Lofts, 1974; Rastogi et al., 1988) it was possible to verify great similarity with the descriptions of other species including *Pseudis limellum* (Ferreira et al., 2008). These are generally more basophilic cells than primary spermatogonia (Jamieson, 2003), which contrasts with what was observed in *R. arenarum* (Burgos & Fawcett, 1956; Cavicchia & Moviglia, 1983) and *D. minutus* (De Souza-Santos & De Oliveira, 2008). At the same time, secondary spermatogonia were one of the scarcest cell types in the sections analyzed and even in the testes of some species it has not been found (Asenjo et al., 2011; Iturriaga et al., 2012).

In this research, it was observed that primary spermatocytes were commonly larger than secondary spermatogonia, which is due to the growth phase they experience during prophase I (Salas & Martino, 2008). In this period, chromatin presents a variation in the degree of condensation, being a common aspect with our observations and in the descriptions of other anurans (Ortiz & Díaz-Páez, 2001; Villagra et al., 2014). Additionally, they were distinguished in greater numbers than secondary spermatocytes as reported in other taxonomic groups (Ferreira et al., 2008). On the other hand, the secondary spermatocytes were observed smaller and with denser chromatin than their congeners, the primary spermatocytes. These cytological characteristics are similar to some representatives of the family Bufonidae (Echeverría & Maggese, 1987) and

other species like *Calyptocephalella gayi* (Hermosilla et al., 1983) and *Ceratophrys cultripes* (Báo et al., 1991).

In this work, two stages are described for spermatids in a manner consistent with what some authors have found (Ortiz & Díaz-Páez, 2001; Oliveira et al., 2002). Initially, they were rounded cells that lengthened as they matured, once in the late spermatid phase, they no longer form cysts but are organized into fascicles as observed in this study (Lofts, 1974; Oliveira et al., 2002). However, in other taxa such as *P. ridibunda* three stages of development have been described, which includes an intermediate phase (Kaptan & Murathanoğlu, 2008). The morphological and histological characteristics of the spermatozoa and their arrangement in the seminiferous tubules did not vary in relation to that described in other works (Taboga & Dolder, 1991; Scheltinga et al., 2002). In this investigation, the Sertoli cells could not be observed, perhaps due to the lack of detail in the sections or of more histological sections, a fact that contrasts with most studies where they have been described morphofunctionally associated with spermatogenic cells (Carezzano et al., 2013). Nevertheless, late spermatid bundles were observed in the analyzed preparations, which indicates the presence of these nourishing cells.

The albuginea tunic did not present pigment cells in a common way with most anurans (Duellman & Trueb, 1986; Franco-Belussi et al., 2009). However, the presence of pigments has been recorded in several species including some of the genus *Atelopus* like *A. varius*, *A. longirostris*, and *A. senex* (McDiarmid, 1971; Franco-Belussi et al., 2009; Guillama et al., 2014). Sanz-Ochotorena et al. (2011) describe pigments in the testes of four Cuban anurans and attribute them a protective function against anthropogenic contamination and solar radiation. Additionally, McDiarmid (1971) suggests that they could be associated with the reproductive condition or with protection from ultraviolet light. On the other hand, it is considered that the melanin present in testicular melanocytes can protect male gametes from oxidative stress

(Galván et al., 2011). However, this type of hypothesis would need more studies, given the testes are located in the abdominal cavity protected by other tissues, which would not imply the need to develop pigments to protect themselves from some cytotoxic effect caused by ultraviolet radiation. Other findings in anurans relate these pigments to an extracutaneous pigmentation system that is present in several organs in addition to the primary sexual characteristics, where the mode of appearance and the number of melanocytes is highly variable among species (Oliveira & Zieri, 2005). Accordingly, Franco-Belussi et al. (2009) studied the testes of seventeen species of the Lepidodactylidae, finding that the distribution of melanocytes was variable, and therefore there were differences in the degree of pigmentation of the gonads, proposing that it could be an intrinsic characteristic of the species or physiological response. Therefore, the role of these testicular pigments is still unknown, and more exhaustive investigations are required taking into account ecological, histological, and phylogenetic aspects in the genus *Atelopus*.

The presence of the Bidder's organ is registered for the first time in the analyzed species, which has been reported in other species of the genus *Atelopus* (Griffiths, 1954; Griffiths, 1959; McDiarmid, 1971). Likewise, it is present in most lineages of the family Bufonidae (Ponse & Guyénot, 1927; Alexander, 1932; Brown et al., 2002; Falconi et al., 2007) excluding *Melanophryniscus* (Echeverría, 1997; Peloso et al., 2012) and *Truebella* (Graybeal & Cannatella, 1995). Although certain authors consider the Bidder's organ a synapomorphy of the clades derived from bufonids, the findings in the species *A. laetissimus*, *A. nahumae*, and *A. carrikeri* are contradictory since the genus *Atelopus* constitutes an early divergent lineage of bufonids (Pramuk et al., 2008). So, it is a character shared only by part of the family (Frost et al., 2006). *Atelopus* is a monophyletic group (Lötters et al., 2011), related to other genera of the family in which BO has been described, such as *Osornophryne*, *Peltophryne*, *Bufo*, and *Rhinella* (Graybeal & Cannatella,



1995; Pramuk, 2006; Pyron & Wiens, 2011; Pereyra et al., 2021). Therefore, the anatomical, morphological, and histological characteristics seen in BO are similar to those recorded in other investigations where the presence of this structure has been detected (Griffiths, 1954; Griffiths, 1959; Silberschmidt-Freitas et al., 2015; Copa, 2019). Our findings indicate that the BO does not reach the formation of viable oocytes and, on the contrary, they enter atresia and are reabsorbed, which is similar to that registered in *Bufo bufo*, *Rhinella icterica*, *Rhinella marina*, and *Peltophryne empusa* (Zaccanti & Gardenghi, 1968; Farias et al., 2002; Abramyan et al., 2010; Copa, 2019). However, some authors described the presence of vitellogenic oocytes in the BO of some bufonids as *R. marina* and *R. arenarum* during the breeding season (McCoy et al., 2008; Scaia et al., 2011). Additionally, Lambert et al. (2019) reported that some adult males of the *Rana clamitans* changed sex and another group of organisms presented oocytes in their testes (inter-sex) in pristine conditions, despite this, the factors that can cause this sexual reversal is unknown.

In the Bidder's organ, abundant degenerated and atretic oocytes were identified similarly with other bufonids, such as *R. marina* and *R. arenarum* (Brown et al., 2002; Scaia et al., 2011). This could be due to the lack of stimuli to continue its development or to the absence of a specialized tissue that separates the BO from the testicles (Silberschmidt-Freitas et al., 2015). The latter would be explained by the hormonal regulation of some androgens that can cause oocyte degeneration and at the same time inhibit the uptake of estradiol for vitellogenesis to occurs (Calisi, 2005). Despite this, different studies consensus that oogenesis is not completed in males under natural conditions (Silberschmidt-Freitas et al., 2015). Our findings on the presence of the Bidder's organ in the three *Atelopus* species studied, allow us to suggest that males may possibly present sexual reversion because this organ could be used in the case of a population decrease in females as a possible strategy reproductive. Considering that this taxonomic group is highly threatened,

further research in this direction could contribute to understanding the stability of their populations and their current conservation status. Additionally, research on the morphohistology of the testis is important to have a broader understanding of the reproductive biology of the genus *Atelopus* and of neotropical anurans in general, for which literature is scarce.

Ethical statement: authors declare that they all agree with this publication and made significant contributions; that there is no conflict of interest of any kind; and that we followed all pertinent ethical and legal procedures and requirements. All financial sources are fully and clearly stated in the acknowledgements section. A signed document has been filed in the journal archives.

ACKNOWLEDGMENTS

We thank the Universidad de Santander (UDES), the Biotechnology Laboratory of the University Research Headquarters -SIU- of the Universidad de Antioquia (UdeA), and the Biodiversity and Applied Ecology Research Group (GIBEA) of the Universidad del Magdalena. Thanks to Universidad de los Andes (Colombia) internal scholarship INV-2018-34-1281 and Colciencias Grant/Convocatoria 757 of 2016 for providing financial support to the project "Adaptive Implications of the Mating System and Female-Guarding in Harlequin Frogs (Bufonidae: *Atelopus*)". This study was part of Arantxa Sánchez-Ferreira's Bachelor's thesis in Biological Sciences, directed by Luis Alberto Rueda-Solano (Beto Rueda).

RESUMEN

Histología y estructura de los testículos en tres especies de ranas *Atelopus* (Anura: Bufonidae) endémicas de la Sierra Nevada de Santa Marta, Colombia

Introducción: La histología testicular constituye uno de los aspectos menos explorados en las ranas del género *Atelopus*. Este grupo taxonómico ostenta un declive poblacional alarmante, es por ello, que su biología reproductiva resulta uno de los temas de mayor interés para su conservación.

Objetivo: Describir la morfología testicular y las células del linaje espermatogénico en machos adultos de *Atelopus laeissimus*, *Atelopus nahumae* y *Atelopus carrikeri* en la Sierra Nevada de Santa Marta, Colombia.

Métodos: Durante Junio - Julio de 2017 y 2018 se realizaron muestreos en las localidades de San Lorenzo y Páramo Cebolletas, Sierra Nevada de Santa Marta (SNSM), para recolectar 15 machos adultos, 5 por especie. Las muestras de testículo se fijaron en Bouin para ser procesadas mediante la técnica estándar de inclusión en parafina. Las secciones histológicas (3 µm) se tiñeron con Hematoxilina-eosina y Mallory-Heidenhain-Azan-Gomori's. Para la descripción y registro fotográfico de las células germinales, se utilizó la técnica de microscopía fotónica con el sistema de contraste diferencial de interferencia.

Resultados: Los testículos son órganos ovalados, compactos, de color amarillo claro y con poca vascularización. Externamente, están rodeados por una delgada túnica albugínea constituida por tejido conectivo denso regular. Al interior de esta capa se componen por numerosos túbulos seminíferos de contorno hexagonal, en los que se distinguen quistes de células germinativas en diferentes etapas de la espermatogénesis (espermatogonia I y II, espermatocono I y II y espermátidas tempranas y tardías) y espermiogénesis (espermatozoides en fascículos y espermatozoides libres). Separando las estructuras seminíferas se halla el tejido intersticial en el que se destacan las células de Leydig y los vasos sanguíneos. Adicionalmente, en la parte craneal del testículo se encontró el órgano de bidder formado por dos regiones diferenciadas, la corteza y la médula. En la corteza se aprecian ovocitos previtelogénicos en diferente tamaño rodeados por una monocapa de células foliculares planas. Por su parte, la región medular es el tejido conectivo que nutre los ovocitos y está constituido por capilares sanguíneos.

Conclusiones: Las gónadas de las tres especies analizadas presentan una organización celular quística de manera similar con otros anuros, donde se identificó todos los estadios de la espermatogénesis y espermiogénesis indicando posiblemente una actividad reproductiva continua. Así mismo, se reporta por primera vez el órgano de bidder en las tres especies de *Atelopus*, lo cual permite sugerir una posible reversión sexual en caso de una disminución poblacional de las hembras como una estrategia reproductiva.

Palabras clave: células espermatogénicas; histología; órgano de bidder; reversión sexual; testículos.

REFERENCES

- Abramyan, J., Wilhelm, D., & Koopman, P. (2010). Molecular characterization of the Bidder's organ in the cane toad (*Bufo marinus*). *Journal of Experimental Zoology Part B: Molecular and Developmental Evolution*, 314(6), 503–513.
- Aguilar-Miguel, X., Legorreta, G., & Casas-Andreu, G. (2009). Reproducción ex situ en *Ambystoma granulosum* y *Ambystoma lemaense* (Amphibia: Ambystomatidae). *Acta Zoológica Mexicana*, 25(3), 443–454.
- Alexander, G. (1932). Bidder's organ in *Bufo melanostictus* Schneider. *Copeia*, 1932(2), 78–80.
- Aoki, A., Vitale-Calpe, R., & Pisano, A. (1969). The testicular interstitial tissue of the amphibian *Physalaemus fuscumaculatus*. *Zeitschrift für Zellforschung und Mikroskopische Anatomie*, 98(1), 9–16.
- Asenjo, A., Siu-Ting, K., & Pino, J. (2011). Morfometría de testículos y células germinales de *Allobates femoralis* (Boulenger 1883) (Dendrobatidae: Anura: Amphibia). *The Biologist*, 9(2), 167–175.
- Atherton, R. W. (1974). A gradient analysis of spermatogenesis in the toad *Bufo woodhousei* Girard (1854). *Herpetologica*, 30(3), 240–244.
- Bão, S. N., Dalton, G. C., & de Oliveira, S. F. (1991). Spermiogenesis in *Odontophrynus cultripes* (Amphibia, Anura, Leptodactylidae): Ultrastructural and cytochemical studies of proteins using E-PTA. *Journal of Morphology*, 207(3), 303–314.
- Barrantes-Carrión, U. (1986). *Observaciones de campo del comportamiento reproductivo de Atelopus senex (Anura: Bufonidae) (No. 597.87 B2680)* (Tesis de Licenciatura). Universidad de Costa Rica, Costa Rica.
- Brown, F. D., Del Pino, E. M., & Krohne, G. (2002). Bidder's organ in the toad *Bufo marinus*: effects of orchidectomy on the morphology and expression of lamina-associated polypeptide 2. *Development, Growth & Differentiation*, 44(6), 527–535.
- Burgos, M. H., & Fawcett, D. W. (1956). An electron microscope study of spermatid differentiation in the toad, *Bufo arenarum* Hensel. *The Journal of Biophysical and Biochemical Cytology*, 2(3), 223–240.
- Burgos, M. H., & Mancini, R. E. (1948). Ciclo espermatogénico anual del *Bufo arenarum* Hensel. *Revista de la Sociedad Argentina de Biología*, 24(3), 328–36.
- Calisi, R. M. (2005). Variation in Bidder's Organ volume is attributable to reproductive status in *Bufo woodhousei*. *Journal of Herpetology*, 39(4), 656–660.
- Carezzano, F. J., & Cabrera, M. R. (2010). Morfohistología del testículo de *Physalaemus biligonigerus* (Amphibia, Leiuperidae) en un ecosistema agrícola. *Boletín de la Asociación Herpetológica Española*, 21, 39–42.
- Carezzano, F., Urquiza, S. P., Dorfliker, K., & Alonso, M. (2013). Testicular morphohistology of *Odontophrynus americanus* (Dumeril & Bibron, 1841) (Anura, Odontophrynidae) of Argentina. *The Biologist*, 11(1), 119–129.



- Carlos, J., & Matta, S. L. P. D. (2009). Microscopic morphology and testis morphometry of captivity-bred Adult bullfrogs (*Lithobates catesbeianus* Shaw, 1802). *Brazilian Archives of Biology and Technology*, 52(6), 1461–1472.
- Caroli, A. (1925). Variaciones y anomalías del órgano Bidder como contribución al hermafroditismo de la gónada anuribiana. *Atti Accademia dei Fisiocritici di Siena*, 9, 555–581.
- Carvajalino-Fernández, J. M., Cuadrado-Peña, B., & Ramírez-Pinilla, M. P. (2008). Additional records of *Ateolopus nahumae* and *Ateolopus laetissimus* from Sierra Nevada de Santa Marta, Colombia. *Actualidades Biológicas*, 30(88), 97–103.
- Cavicchia, J. C., & Moviglia, G. A. (1983). The blood-testis barrier in the toad (*Bufo arenarum* hensel): A freeze-fracture and lanthanum tracer study. *The Anatomical Record*, 205(4), 387–396.
- Chavadej, J., Jerareungrattana, A., Sretarugsa, P., & Sobhon, P. (2000). Structure and development of the testis of bullfrog *Rana catesbeiana*, and their changes during seasonal variation. *Science Asia*, 26, 69–80.
- Clark, G. (1973). *Staining procedures: used by the Biological stain commission* (3rd Ed.). Williams and Wilkins.
- Copa, J. P. (2019). *Comparación del estado gonadal de ambos sexos de Peltophryne empusa (Anura: Bufonidae) en dos estaciones del año* (Tesis de Bachillerato). Universidad de la Habana de Cuba, Cuba.
- Crump, M. L. (1988). Aggression in harlequin frogs: male-male competition and a possible conflict of interest between the sexes. *Animal Behaviour*, 36(4), 1064–1077.
- Crump, M. L., & Scott, N. J. (1994). Visual encounter surveys. In W. R. Heyer, M. A. Donnelly, R. W. McDiarmid, L. C. Hayek, & M. S. Foster (Eds.), *Measuring and Monitoring Biological Diversity, Standard Methods for Amphibians* (pp. 84–92). Smithsonian Institution Press.
- Cusi, J. C., Barboza, A. C., Vredenburg, V. T., & von May, R. (2017). New distribution records and conservation status of *Ateolopus seminiferus* Cope, 1874: A Critically Endangered harlequin frog from Northern Peru. *Amphibian & Reptile Conservation*, 11(1), 17–24.
- De Souza-Santos, L. R., & De Oliveira, C. (2008). Histological aspects and structural characteristics of the testes of *Dendropsophus minutus* (Anura, Hylidae). *Micron*, 39(8), 1266–1270.
- Delgado, M. J., Gutierrez, P., & Alonso-Bedate, M. (1989). Seasonal cycles in testicular activity in the frog, *Rana perezi*. *General and Comparative Endocrinology*, 73(1), 1–11.
- Duellman, W. E., & Trueb, L. (1986). *Biology of Amphibians*. Johns Hopkins University Press.
- Duellman, W. E., & Trueb, L. (1994). *Biology of Amphibians*. Johns Hopkins University Press.
- Echeverría, D. D. (1997). Aspectos de la reproducción in-vitro y del desarrollo larval de *Melanophryniscus stelzneri* (Weyenbergh, 1875) (Anura, Bufonidae), con comentarios acerca del órgano de Bidder. *Alytes*, 15(4), 158–170.
- Echeverría, D. D., & Maggese, M. C. (1987). Desarrollo del testículo en *Bufo arenarum* (Anura, Bufonidae). Ciclos espermatogénicos y variaciones estacionales en los sapos juveniles. *Revista del Museo Argentino de Ciencias Naturales Bernardino Rivadavia*, 14(9), 125–138.
- Falconi, R., Dalpiaz, D., & Zaccanti, F. (2004). Ultrastructural aspects of gonadal morphogenesis in *Bufo bufo* (Amphibia Anura) 1. Sex differentiation. *Journal of Experimental Zoology Part A: Comparative Experimental Biology*, 301(5), 378–388.
- Falconi, R., Dalpiaz, D., & Zaccanti, F. (2007). Morphological Aspects of Gonadal Morphogenesis in *Bufo bufo* (Amphibia anura): Bidder's Organ Differentiation. *The Anatomical Record: Advances in Integrative Anatomy and Evolutionary Biology*, 290(7), 801–813.
- Farias, C. F., Carvalho-e-Silva, S. P., & de Brito-Gitirana, L. (2002). Bidder's organ of *Bufo ictericus*: a light and electron microscopy analysis. *Micron*, 33(7-8), 673–679.
- Ferreira, A., & Mehanna, M. (2012). Seasonal testicular changes in *Dendropsophus minutus* peters, 1872 (Anura, hylidae). *Biocell*, 35(2), 57–62.
- Ferreira, A., Mehanna, M., & Prado, C. (2008). Morphologic and morphometric analysis of testis of *Pseudis limellum* (Cope, 1862) (Anura, Hylidae) during the reproductive cycle in the Pantanal, Brazil. *Biocell*, 32(2), 185–194.
- Flechas, S. V., Paz, A., Crawford, A. J., Sarmiento, C., Acevedo, A. A., Arboleda, A., Bolívar-García, W., Echeverry-Sandoval, C. L., Franco, R., Mojica, C., Muñoz, A., Palacios-Rodríguez, P., Posso-Terranova, A. M., Quintero-Marin, P., Rueda-Solano, L. A., Castro-Herrera, F., & Amézquita, A. (2017). Current and predicted distribution of the pathogenic fungus *Batrachochytrium dendrobatidis* in Colombia, a hotspot of amphibian biodiversity. *Biotropica*, 49(5), 685–69.
- Franco-Belussi, L., Zieri, R., De Souza Santos, L. R., Moresco, R. M., & De Oliveira, C. (2009). Pigmentation in anuran testes: anatomical pattern and variation. *The Anatomical Record: Advances in Integrative Anatomy and Evolutionary Biology*, 292(2), 178–182.

- Frost, D. R. (2021). *Amphibian Species of the World: an Online Reference* (Version 6.1, Electronic Database). American Museum of Natural History. <https://amphibiansoftheworld.amnh.org/index.php>.
- Frost, D. R., Grant, T., Faivovich, J., Bain, R. H., Haas, A., Haddad, C. F., De Sá, R. O., Channing, A., Wilkinson, M., Donnellan, S. C., Raxworthy, C. J., Campbell, J. A., Blotto, B. L., Moler, P., Drewes, R. C., Nussbaum, R. A., Lynch, J. D., Green, D. M., & Wheeler, W. C. (2006). The amphibian tree of life. *Bulletin of the American Museum of Natural History*, 2006(297), 1–370.
- Galván, I., Møller, A. P., & Erritzøe, J. (2011). Testicular melanization has evolved in birds with high mtDNA mutation rates. *Journal of Evolutionary Biology*, 24(5), 988–998.
- Gómez-Hoyos, D. A., Bolívar-García, W., Burbano-Yandi, C. E., & García, J. L. (2014). Evaluación poblacional y estrategia de monitoreo para *Atelopus spurrelli* en el Parque Nacional Natural Utría, Colombia. *Revista de Biodiversidad Neotropical*, 4(2), 104–12.
- Gomori, G. (1939). Studies on the cells of the pancreatic islets. *The Anatomical Record*, 74(4), 439–459.
- Granda-Rodríguez, H. D., & Del Portillo-Mozo, A. G. (2007). *Evaluación poblacional de Atelopus laetissimus y Atelopus nahumae (anura: bufonidae) del sector San Lorenzo, Sierra Nevada De Santa Marta* (Tesis de pregrado). Universidad del Magdalena de Colombia, Colombia.
- Granda-Rodríguez, H. D., Del Portillo-Mozo, A. G., & Renjifo, J. M. (2008). Uso de habitat en *Atelopus laetissimus* (Anura: Bufonidae) en una localidad de la Sierra Nevada de Santa Marta, Colombia. *Herpetotropicos*, 4(2), 87–93.
- Graybeal, A., & Cannatella, D. C. (1995). A new taxon of Bufonidae from Peru, with descriptions of two new species and a review of the phylogenetic status of supraspecific bufonid taxa. *Herpetologica*, 105–131.
- Griffiths, I. (1954). On the otic element in Amphibia, Salientia. *Proceedings of the Zoological Society of London*, 124(1), 35–50.
- Griffiths, I. (1959). La filogenia de *Sminthillus limbatus* y el estado de Brachycephalidae (Amphibia Salientia). *Proceedings of the Zoological Society of London*, 132(3), 457–487.
- Guillama, L. C., Reyes, Y., Ochotorena, A. S., Lara, R., Segura-Valdés, M. D. L., & Jiménez, L. F. (2014). Descripción morfológica de gónadas y células sexuales de dos especies de ranas cubanas del género *Eleutherodactylus* (Anura: Eleutherodactylidae). *Revista Cubana de Ciencias Biológicas*, 3(3), 38–47.
- Hermosilla, I. B., Urbina, A. P., & Cabrera, J. C. P. (1983). Espermatogénesis en la rana chilena *Caudiverbera caudiverbera* (Linne, 1758) (Anura, Leptodactylidae). *Boletín de la Sociedad de Biología de Concepción*, 54, 103–115.
- Hopwood, D. (1990). Fixation e fixatives. In J. D. Bancroft, A. Stevens, & R. T. David (Eds.), *Theory and Practice of Histological Techniques* (3rd ed., pp. 21–42). Churchill Livingstone.
- IUCN (International Union for Conservation of Nature). (2021). *The IUCN Red List of Threatened Species. Version 2021-1*. <https://www.iucnredlist.org>
- Iturriaga, M., Rodríguez-Gómez, Y., & Sanz-Ochotorena, A. (2012). Structural and ultrastructural description of the gonads of *Eleutherodactylus planirostris* (Anura: Eleutherodactylidae). *Herpetology Notes*, 5, 281–290.
- Jamieson, B. G. M. (2003). Reproductive Biology and Phylogeny of Anura. In B. G. M. Jamieson (Ed.), *Spermatogenesis and the Mature Spermatozoon: Form, Function and Phylogenetic Implications* (Vol. 2, pp. 119–251). Science Publishers.
- Kaptan, E., & Murathanoglu, O. (2008). Annual morphological cycles of testis and thumb pad of the male frog (*Rana ridibunda*). *The Anatomical Record*, 291(9), 1106–1114.
- Karraker, N. E., Richards, C. L., & Ross, H. L. (2006). Reproductive ecology of *Atelopus zeteki* and comparisons to other members of the genus. *Herpetological Review*, 37(3), 284–288.
- King, H. D. (1907). The spermatogenesis of *Bufo lentiginosus*. *American Journal of Anatomy*, 7(3), 345–387.
- King, H. D. (1908). The structure and development of Bidder's organ in *Bufo lentiginosus*. *Journal of Morphology*, 19(2), 439–468.
- Ko, S. K., Kang, H. M., Im, W. B., & Kwon, H. B. (1998). Testicular Cycles in Three Species of Korean Frogs: *Rana nigromaculata*, *Rana rugosa*, and *Rana dybowskii*. *General and Comparative Endocrinology*, 111(3), 347–358.
- La Marca, E., García-Pérez, J. E., & Renjifo, J. M. (1989). Una nueva especie de *Atelopus* (Amphibia: Anura: Bufonidae) del Páramo de Tamá, Estado Apure, Venezuela. *Caldasia*, 16(76), 97–104.
- La Marca, E., Lips, K. R., Lötters, S., Puschendorf, R., Ibáñez, R., Rueda-Almonacid, J. V., Schulte, R., Marty, C., Castro, F., Manzanilla-Puppo, J., García-Pérez, J. E., Bolaños, F., Chaves, G., Pounds, J. A., Toral, A., & Young, B. E. (2005). Catastrophic population declines and extinctions in Neotropical harlequin frogs (Bufonidae: *Atelopus*) I. *Biotropica: The Journal of Biology and Conservation*, 37(2), 190–201.
- Lambert, M. R., Tran, T., Kilian, A., Ezaz, T., & Skelly, D. K. (2019). Molecular evidence for sex reversal



- in wild populations of green frogs (*Rana clamitans*). *PeerJ*, 7, e6449.
- Lampo, M., Señaris, C., & García, C. Z. (2017). Population dynamics of the critically endangered toad *Atelopus cruciger* and the fungal disease chytridiomycosis. *PLoS one*, 12(6), e0179007.
- Lofts, B. (1974). Reproduction. In B. Lofts (Ed.), *Physiology of the Amphibia* (1st ed., pp. 107–218). Academic Press.
- Lofts, B. (1987). Testicular function. In D. O. Norris, & R. E. Jones (Eds.), *Hormones and reproduction in fishes, amphibians, and reptiles* (pp. 283–325). Springer.
- Lötters, S. (1996). The neotropical toad genus *Atelopus*: Checklist, Biology, Distribution. Frank Glaw and Miguel Vences.
- Lötters, S., Van der Meijden, A., Coloma, L. A., Boistel, R., Cloetens, P., Ernst, R., Lehr, E., & Veith, M. (2011). Assessing the molecular phylogeny of a near extinct group of vertebrates: the Neotropical harlequin frogs (Bufonidae; *Atelopus*). *Systematics and Biodiversity*, 9(1), 45–57.
- Luna, L. (1968). *Manual of Histologic Staining Methods of the Armed Forces Institute of Pathology*. McGraw–Hill Book Company.
- Lynch, J. D. (1986). Notes on the reproductive biology of *Atelopus subornatus*. *Journal of Herpetology*, 20(1), 126–129.
- McCoy, K. A., Bortnick, L. J., Campbell, C. M., Hamlin, H. J., Guillette Jr, L. J., & St. Mary, C. M. (2008). Agriculture alters gonadal form and function in the toad *Bufo marinus*. *Environmental Health Perspectives*, 116(11), 1526–1532.
- McDiarmid, R. W. (1971). Comparative morphology and evolution of frogs of the neotropical genera *Atelopus*, *Dendrophryniscus*, *Melanophryniscus* and *Oreophrynella*. *Bulletin of the Los Angeles County Museum of Natural History*, 12, 1–66.
- Oliveira, C., & Vicentini, C. A. (1998). Anatomical description of the *Scinax fuscovarius* fat bodies and testes (Anura, Hylidae). *Biociências*, 6, 79–88.
- Oliveira, C., Zanetoni, C., & Zieri, R. (2002). Morphological observations on the testes of *Physalaemus cuvieri* (Amphibia, Anura). *Revista Chilena de Anatomía*, 20(3), 263–268.
- Oliveira, C., & Zieri, R. (2005). Pigmentação testicular em *Physalaemus nattereri* (Steindachner) (Amphibia, Anura) com observações anatômicas sobre o sistema pigmentar extracutâneo. *Revista Brasileira de Zootecia*, 22(2), 454–460.
- Ortiz, J. C., & Díaz-Páez, H. (2001). The reproductive cycle of *Pleurodema thaul* (Anura, Leptodactylidae) in central Chile. *Amphibia-Reptilia*, 22(4), 431–445.
- Pacheco-Florez, V., & Ramírez-Pinilla, M. P. (2014). Reproductive ecology of *Geobatrachus walkeri* (Anura: Strabomantidae). *Revista de Biología Tropical*, 62(1), 194–210.
- Pancak-Roessler, M. K., & Norris, D. O. (1991). The effects of orchidectomy and gonadotropins on steroidogenesis and oogenesis in Bidder's organs of the toad *Bufo woodhousii*. *Journal of Experimental Zoology*, 260(3), 323–336.
- Peloso, P. L., Faivovich, J., Grant, T., Gasparini, J. L., & Haddad, C. F. (2012). An extraordinary new species of *Melanophryniscus* (Anura, Bufonidae) from southeastern Brazil. *American Museum Novitates*, 3762, 1–32.
- Pereyra, M. O., Blotto, B. L., Baldo, D., Chaparro, J. C., Ron, S. R., Elias-Costa, A. J., Iglesias, P. P., Venegas, P. J., Thomé, M. T. C., Ospina-Sarria, J. J., Maciel, N. M., Rada, M., Kolenc, F., Borteiro, C., Rivera-Correa, M., Rojas-Runjaic, F. J. M., Moravec, J., De La Riva, I., Wheeler, W. C., ... Faivovich, J. (2021). Evolution in the Genus *Rhinella*: A Total Evidence Phylogenetic Analysis of Neotropical True Toads (Anura: Bufonidae). *Bulletin of the American Museum of Natural History*, 447(1), 1–156.
- Pérez-Gonzalez, J. L., Rada, M., Vargas Salinas, F., & Rueda-Solano, L. A. (2020). The tadpoles of two *Atelopus* species (Anura: Bufonidae) from Sierra Nevada of Santa Marta, Colombia, and comments on relevant morphological characters in their neotropical congeners. *South American Journal of Herpetology*, 15(1), 47–62.
- Pérez-Gonzalez, J. L., Roach, N., & Rueda-Solano, L. A. (2017). *Atelopus carikeri* (Guajira Stubfoot Toad) and *Atelopus laetissimus* (Santa Marta Harlequin Frog). Interspecific Amplexus. *Natural History Notes Herpetological Review*, 48(3), 596–687.
- Petrini, S., & Zaccanti, F. (1998). The effects of aromatase and 5 α -reductase inhibitors, antiandrogen, and sex steroids on Bidder's organs development and gonadal differentiation in *Bufo bufo* tadpoles. *Journal of Experimental Zoology*, 280(3), 245–259.
- Phuge, S. K., & Gramapurohit, N. P. (2013). Gonadal sex differentiation, development up to sexual maturity and steroidogenesis in the skipper frog, *Euphlyctis cyanophlyctis*. *General and Comparative Endocrinology*, 181, 65–71.
- Pierantoni, R., Cobellis, G., Meccariello, R., Palmiero, C., Fienga, G., Minucci, S., & Fasano, S. (2002). The amphibian testis as model to study germ cell progression during spermatogenesis. *Comparative Biochemistry and Physiology Part B: Biochemistry and Molecular Biology*, 132(1), 131–139.

- Pikle, R. P., Jatiger, R. M., & Ganesh, C. B. (2017). Food-deprivation-induced suppression of pituitary–testicular-axis in the tilapia *Oreochromis mossambicus*. *International Aquatic Research*, 9(3), 203–213.
- Ponse, K. (1927). Les potencialités de l'organe de Bidder des Crapauds femelles. *Société de Biologie et de ses Filiales Paris*, 96, 595–596.
- Ponse, K., & Guyénol, E. (1927). Les hypotheses concernant la signification de l'organe de Bidder du Crapaud. *Comptes Rendus des Séances et Mémoires de la Société de Biologie Paris*, 96, 777–778.
- Pounds, J. A., Bustamante, M. R., Coloma, L. A., Con-suegra, J. A., Fogden, M. P., Foster, P. N., La Marca, E., Masters, K. L., Merino-Viteri, A., Puschendorf, R., Ron, S. R., Sánchez-Azofeifa, G. A., Still, C. J., & Young, B. E. (2006). Widespread amphibian extinctions from epidemic disease driven by global warming. *Nature*, 439(7073), 161–167.
- Pounds, J. A., & Crump, M. L. (1994). Amphibian declines and climate disturbance: the case of the golden toad and the harlequin frog. *Conservation Biology*, 8(1), 72–85.
- Pramuk, J. B. (2006). Phylogeny of south American *Bufo* (Anura: Bufonidae) inferred from combined evidence. *Zoological Journal of the Linnean Society*, 146(3), 407–452.
- Pramuk, J. B., Robertson, T., Sites Jr, J. W., & Noonan, B. P. (2008). Around the world in 10 million years: biogeography of the nearly cosmopolitan true toads (Anura: Bufonidae). *Global Ecology and Biogeography*, 17(1), 72–83.
- Pudney, J. (1995). Spermatogenesis in nonmammalian vertebrates. *Microscopy Research and Technique*, 32(6), 459–497.
- Pyron, R. A., & Wiens, J. J. (2011). A large-scale phylogeny of Amphibia including over 2800 species, and a revised classification of extant frogs, salamanders, and caecilians. *Molecular Phylogenetics and Evolution*, 61(2), 543–583.
- Rastogi, R. K. (1976). Seasonal cycle in anuran (Amphibia) testis: the endocrine and environmental controls. *Italian Journal of Zoology*, 43(1-2), 151–172.
- Rastogi, R. K., Bagnara, J. T., Iela, L., & Krasovich, M. A. (1988). Reproduction in the mexican leaf frog, *Pachymedusa dacnicolor*: IV. Spermatogenesis: A light and ultrasonic study. *Journal of Morphology*, 197(3), 277–302.
- Rastogi, R. K., Iela, L., Delrio, G., & Bagnara, J. T. (1986). Reproduction in the Mexican leaf frog, *Pachymedusa dacnicolor*: II. The male. *General and Comparative Endocrinology*, 62(1), 23–35.
- Rocha-Usuga, A. A., Vargas-Salinas, F., & Rueda-Solano, L. A. (2017). Not every drought is bad: quantifying reproductive effort in the harlequin frog *Atelopus laetissimus* (Anura: Bufonidae). *Journal of Natural History*, 51(31-32), 1913–1928.
- Rueda-Solano, L. A. (2008). Colorful harlequin frog re-discovered in Colombia. *FrogLog, Newsletters of the UICN/SSC Amphibian Specialist Group*, 86(1), 1–2.
- Rueda-Solano, L. A. (2012). *Atelopus carrikeri* Ruthven, 1916 (Anura: Bufonidae) una especie policromatica. *Herpetotropicos: Tropical Amphibians & Reptiles*, 8(1-2), 61–67.
- Rueda-Solano, L. A., Navas, C. A., Carvajalino-Fernández, J. M., & Amézquita, A. (2016a). Thermal ecology of montane *Atelopus* (Anura: Bufonidae): A study of intrageneric diversity. *Journal of Thermal Biology*, 58, 91–98.
- Rueda-Solano, L. A., Flechas, S. V., Galvis-Aparicio, M., Rocha-Usuga, A. A., Rincón-Barón, E. J., Cuadrado-Peña, B., & Franke-Ante, R. (2016b). Epidemiological surveillance and amphibian assemblage status at the Estación Experimental de San Lorenzo, Sierra Nevada de Santa Marta, Colombia. *Amphibian & Reptile Conservation*, 10(1), 7–19.
- Rueda-Solano, L. A., Vargas-Salinas, F., & Rivera-Correa, M. (2015). The highland tadpole of the harlequin frog *Atelopus carrikeri* (Anura: Bufonidae) with an analysis of its microhabitat preference. *Salamandra*, 51(1), 25–32.
- Rueda-Solano, L. A., & Warkentin, K. M. (2016). Foraging behavior with possible use of substrate-borne vibrational cues for prey localization in *Atelopus laetissimus* (Ruiz-Carranza, Ardila-Robayo, and Hernández-Camacho, 1994). *Herpetology Notes*, 9, 191–195.
- Salas, N., & Martino, A. L. (2008). Patrones de configuraciones meióticas en poblaciones de *Odontophrynus cordobae* y *O. americanus* (Anura: Cycloramphidae), en el área central de Argentina. *BAG. Journal of Basic and Applied Genetics*, 19(2), 27–32.
- Sanz-Ochotorena, A., Segura-Valdés, M. D. L., Rodríguez-Gómez, Y., Lara-Martínez, R., & Jiménez-García, L. F. (2008). Estructura y ultraestructura de la gónada de los machos de *Bufo fustiger* (Anura: Bufonidae). *TIP. Revista Especializada en Ciencias Químico-Biológicas*, 11(2), 81–86.
- Sanz-Ochotorena, A., Segura-Valdés, M. D. L., Rodríguez-Gómez, Y., Lara-Martínez, R., & Jiménez-García, L. F. (2011). Pigmentos en los testículos de cinco anfibios endémicos de Cuba (*Eleutherodactylus turquinensis*, *E. cuneatus*, *E. glamyrus*, *Bufo longinasus longinasus* y *B. longinasus cajalbanensis*). *Revista Especializada en Ciencias Químico-Biológicas*, 14(1), 48–55.



- Scaia, M. F., Regueira, E., Sassone, A. G., Volonteri, M. C., & Ceballos, N. R. (2011). The Bidder's organ of the toad *Rhinella arenarum* (Amphibia, Anura). Presence of steroidogenic enzymes. *Journal of Experimental Zoology Part A: Ecological Genetics and Physiology*, 315(8), 439–446.
- Scheltinga, D. M., Jamieson, B. G., Bickford, D. P., Garda, A. A., Bão, S. N., & McDonald, K. R. (2002). Morphology of the spermatozoa of the Microhylidae (Anura, Amphibia). *Acta Zoologica*, 83(4), 263–275.
- Silberschmidt-Freitas, J., Franco-Belussi, L., & De Oliveira, C. (2015). Morphological and histochemical studies of Bidder's organ in *Rhinella schneideri* (Amphibia: Anura) males. *Italian Journal of Zoology*, 82(4), 479–488.
- Sinsch, U. (1988). El Sapo Andino *Bufo spinulosus*: Análisis Preliminar de su orientación hacia sus lugares de reproducción. *Boletín de Lima*, 10(57), 83–91.
- Siqueira, S., Aguiar-Junior, O., Lima, A. P., & Recco-Pimentel, S. M. (2013). Cytogenetics and sperm ultrastructure of *Atelopus spumarius* (Anura, Bufonidae) from the Brazilian Amazon. *Genetics and Molecular Biology*, 36(4), 528–532.
- Taboga, S. R., & Dolder, M. A. H. (1991). Análise histológica da espermatogênese de *Hyla ranki* (Amphibia, Anura, Hylidae). *Revista Brasileira de Ciências Morfológicas*, 8(2), 66–71.
- Tanimura, A., & Iwasawa, H. (1992). Observaciones ultraestructurales del ovario y el órgano de Bidder en un sapo joven, *Bufo japonicus formosus*. *Science Reports of Niigata University: Biology*, 29, 27–33.
- Tarvin, R. D., Peña, P., & Ron, S. R. (2014). Changes in population size and survival in *Atelopus spumarius* (Anura: Bufonidae) are not correlated with chytrid prevalence. *Journal of Herpetology*, 48(3), 291–297.
- Villagra, A. L. I., Cisint, S. B., Crespo, C. A., Medina, M. F., Ramos, I., & Fernández, S. N. (2014). Spermatogenesis in *Leptodactylus chaquensis*. Histological study. *Zygote*, 22(3), 291–299.
- Vitale-Calpe, R. (1969). The fine structure of the organ of bidder in the newly differentiate male of *Bufo arenarum*. *Zeitschrift für Anatomie und Entwicklungsgeschichte*, 129(1), 1–13.
- Yoshida, S. (2016). From cyst to tubule: innovations in vertebrate spermatogenesis. *Wiley Interdisciplinary Reviews: Developmental Biology*, 5(1), 119–131.
- Zaccanti, F., & Gardenghi, G. (1968). Osservazioni citometriche su ovociti ovarici e bidderiani di *Bufo bufo* (L.) durante il ciclo sessuale annuale. *Italian Journal of Zoology*, 35(3), 165–175.