



Case reports

ISSN: 2462-8522

Universidad Nacional de Colombia (Sede Bogotá),
Facultad de Medicina

Macías-Jara, Lúver Alexi; Palacios-Silva, Kelly; Polit-Zambranoc,
Fernando; Gagliardo-Cadena, Enrique; Macías-Jara, Betsy
GIANT CELL TUMOR OF THE DORSAL VERTEBRAE. CASE REPORT
Case reports, vol. 5, no. 1, 2019, January-June, pp. 46-53
Universidad Nacional de Colombia (Sede Bogotá), Facultad de Medicina

DOI: 10.15446/cr.v5nl.75276

Available in: <http://www.redalyc.org/articulo.oa?id=560962359007>

- How to cite
- Complete issue
- More information about this article
- Journal's webpage in redalyc.org

UNAM  redalyc.org

Scientific Information System Redalyc
Network of Scientific Journals from Latin America and the Caribbean, Spain and
Portugal

Project academic non-profit, developed under the open access initiative



<https://doi.org/10.15446/cr.v5n1.75276>

GIANT CELL TUMOR OF THE DORSAL VERTEBRAE. CASE REPORT

Keywords: Carcinoma; Giant Cell; Dyspnea; Thorax; Lung Neoplasms.

Palabras clave: Células gigantes; Disnea; Tórax; Neoplasias pulmonares.

Lúver Alexi Macías-Jara

Hospital Especializado Mariana de Jesús
- General Surgery Service - Guayaquil -
Ecuador.

Kelly Palacios-Silva

Junta de Beneficencia de Guayaquil
- Hospital Luis Vernaza - General Surgery
Service - Guayaquil - Ecuador.

Fernando Polit-Zambrano

Enrique Gagliardo-Cadena

Junta de Beneficencia de Guayaquil -
Hospital Luis Vernaza - General Surgery
Service - Guayaquil - Ecuador.

Betsy Macías-Jara

Hospital General de Chone Dr. Napoleón
Dávila Córdova - General Surgery Service
- Chone - Ecuador.

Corresponding author:

Lúver Alexi Macías-Jara. Servicio de Cirugía General,
Hospital Especializado Mariana de Jesús. Guayaquil.
Ecuador. Email: luver16mj@hotmail.com.

ABSTRACT

Introduction: Giant cell tumors are rarely observed in the thoracic vertebrae. They appear between the ages of 20 and 50, more often in women. The purpose of this case report is to make known the clinical characteristics, the presentation and the treatment used to solve this pathology.

Case presentation: 37-year-old female patient who presented a clinical picture of seven days of dyspnea, cough with white expectoration, high temperature, paraparesis, loss of control in the sphincters and weight loss. High-resolution computed tomography of the thorax showed a right paraspinal mass located in posterior mediastinum at T8-T9 level. Surgical excision of the tumor was decided by right posterolateral thoracotomy at the seventh intercostal space and free surgical margins. The histopathology report described giant cell tumor grade II. The patient did not require chemotherapy and had a satisfactory evolution.

Discussion: This case has a non-specific presentation, as it shows evidence of pain, tumor and functional impotence of the involved region. Surgery is the best treatment and consists of tumor excision, leaving wide margins to prevent recurrences.

Conclusions: Giant cell tumors involving the lungs and thoracic vertebrae are underdiagnosed due to their nonspecific symptoms and the limited literature currently available.

RESUMEN

Introducción. Los tumores de células gigantes son de presentación rara en las vértebras torácicas: ocurren entre los 20 y 50 años y con más frecuencia en mujeres. La presentación

de este caso tiene por objeto dar a conocer las características clínicas, la presentación y el tratamiento que se tomó para la resolución de esta patología.

Presentación del caso. Paciente femenino de 37 años quien presentó cuadro clínico de siete días de disnea, tos con expectoración blanquecina, alza térmica, paraparesia, pérdida de control en esfínteres y pérdida de peso. En la tomografía computarizada de tórax de alta resolución se evidenció masa localizada en el mediastino posterior, paravertebral derecha, a la altura de T8-T9. Se decidió resección quirúrgica del tumor por toracotomía posterolateral mayor derecha a nivel de séptimo espacio intercostal y márgenes quirúrgicos libres. El estudio histopatológico reportó tumor de células gigantes grado 2. La paciente no requirió de quimioterapia y tuvo evolución satisfactoria.

Discusión. La presentación de este caso es inespecífica: se evidencia dolor, tumor e impotencia funcional de la región comprometida. El tratamiento óptimo es el quirúrgico, que consiste en la resección del tumor dejando amplios márgenes para evitar las recurrencias.

Conclusiones. Los tumores de células gigantes con afectación en pulmón y vértebras torácicas son sub diagnosticados por la sintomatología inespecífica que presenta y por la poca literatura que existe en la actualidad.

INTRODUCTION

Although locally aggressive, unpredictable and rare in bone tissue, giant cell tumors (GCT) are increasingly common today, mostly affecting young adults, especially women, between 20 and 50 years of age, with a higher incidence in the Eastern population. GCTs account for 3-5%

of bone tumors and 20% of benign tumors. (1-3) In Latin America they are more common in women and are more frequently located in the epiphyseal regions of long bones; however, they can also affect small bones of the hands and feet or, rarely, flat bones such as the skull. (4) This type of neoplasm involves mainly femoral condyles, tibial plateau, humerus head and distal radius but it could also be found in the vertebrae. If it manifests, the lumbar and sacral regions are involved. (5)

X-rays show eccentric osteolytic metaphyseal lesion, whose edges may be either limited by sclerotic margin or ill-defined with destruction of the cortex and invasion of neighboring structures. GCT do not usually lead to periosteal reaction nor show trabeculation inside.

Other diagnostic methods, such as nuclear magnetic resonance, may be used to assess the tumor and possible soft tissue involvement. (6) Surgical treatment is necessary in all cases due to a possible metastatic disease depending on several risk factors still under study (7), but its high rate of recurrence, influenced both by the expression of certain genes and the neoplastic grading on the Campanacci scale (8), means that there is no consensus about its management. Incomplete resection of the tumor when the cortex is destroyed with invasion of nearby tissues causes recurrence in 2% to 25% of cases. People with GCT rarely develop lung metastases. (9)

CASE PRESENTATION

37 year-old female patient, mestizo, from Quevedo (Ecuador) and low socioeconomic level who entered the emergency service after being transferred from another health center of less complexity. Relevant medical history includes a spinal tumor six months earlier.

The patient presented with a clinical picture of seven days of evolution characterized by

dyspnea during moderate efforts, cough with white expectoration, unquantified fever, loss of sensitivity in lower limbs (paraparesis), loss of sphincter control and weight loss. Physical examination revealed blood pressure of 110/60 mmHg, heart rate of 104 beats per minute, respiratory rate of 20 per minute, temperature of 38°C and oxygen saturation of 95%. Pale fascies, dry mucous membranes, symmetrical thorax, lung fields with abolished sounds in right pulmonary base, rhythmic and tachycardic heart sounds, atrophy of the muscles in the lower limbs, loss of sensitivity and soft, depressible and not painful abdomen on palpation were also observed. Complementary blood tests, tumor markers —considering her six-month history of spine tumor— and diagnostic imaging were requested (Table 1).

Table 1. Blood tests on admission.

Blood tests	Results
Leucocytes	7.04
Neutrophils	74%
Lymphocytes	16.5%
Red blood cells	3.20 M/uL
Hemoglobin	9 g/dL
Hematocrits	27.2%
Platelets	381
CA 72-4	5.18 UI
CA 19-9	4.05 U/mL
CA 125	20.64 U/mL
Alpha-fetoprotein	2.94 ng/mL
Carcinoembryonic antigen	1.32 ng/mL

Source: Own elaboration.

All blood tests were within normal parameters. Diagnostic imaging (Figure 1) showed a right paraspinal tumor in posterior mediastinum at the level of the eighth and ninth thoracic vertebra,

with calcifications involving bone structures, posterior arch and expansive osteolytic lesions; a decrease in the vertebral bodies of T8-T9 was observed in bone window.

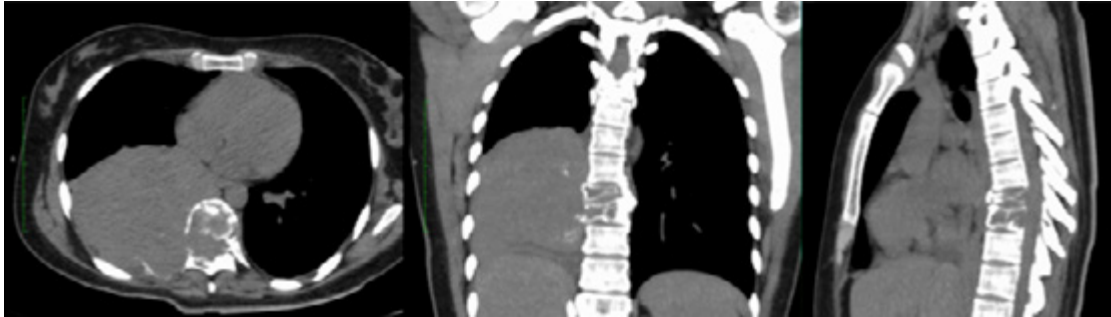

Figure 1. High resolution computed tomography (CT) of the thorax in axial, coronal and sagittal planes.

Source: Document obtained during the study.

A magnetic resonance (MRI) of the dorsal spine was requested (Figure 2), revealing a right paravertebral mass of 9.9x10x9.4 cm that caused an osteolytic lesion in the vertebral body and lateral antlers of T8 and T9 topography, infiltrating through an intervertebral foramen into the medullary canal, and expansive lytic lesion in the topography of the posterior region of the ninth costal arch diaphysis.

Based on the above data, the patient was scheduled for surgery, and entered the operating room for thoracotomy. During the

perioperative period, right posterolateral thoracotomy was performed at the level of the seventh intercostal space; dissection was performed by planes until reaching the pleural space where a tumor was observed in the lower right pulmonary lobe with limited edges that involved the posterior part of the seventh to the tenth rib and T8-T9 vertebral bodies. A right inferior lobectomy plus partial resection of the costal wall, which includes the ribs mentioned above, was performed (Figure 3).

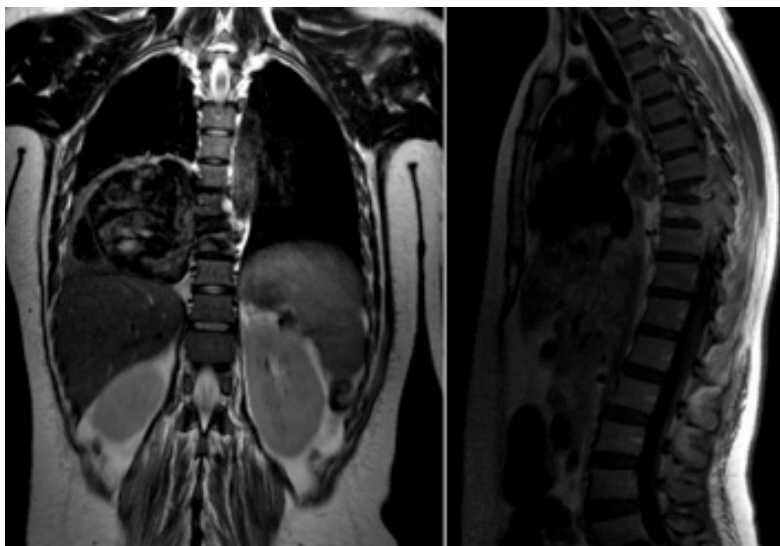

Figure 2. MRI of the dorsal spine, T2-weighted coronal plane and T1-weighted sagittal plane.

Source: Document obtained during the study.

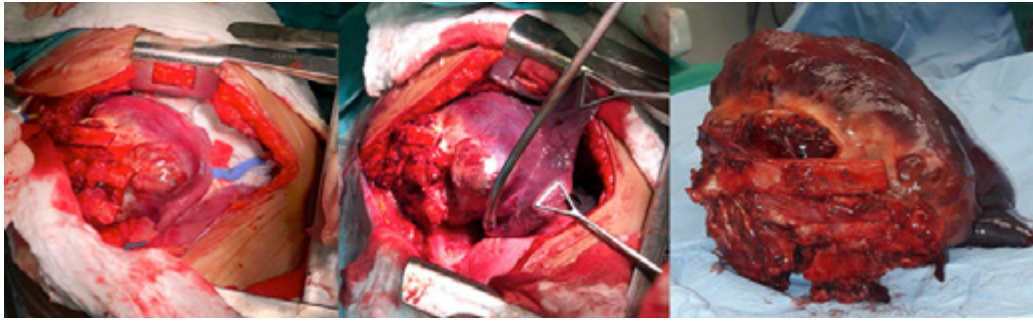

Figure 3. Resection of the seventh, eighth and ninth rib plus right inferior lobectomy.

Source: Document obtained during the study.

Skeletonization of vertebral bodies T8-T9, lower vertebral endplate of T7 and upper vertebral endplate of T10 was performed, revealing the involvement of the T8-T9 vertebral bodies and disc space. Resection of vertebral bodies T8-T9, disectomy in T7, T8 and T9, mesh placement with bone substitute over corpectomy space, closing of thoracic wall by planes and placement of polypropylene mesh (Figure 4) at the level of wall defect by costal resections were also performed.

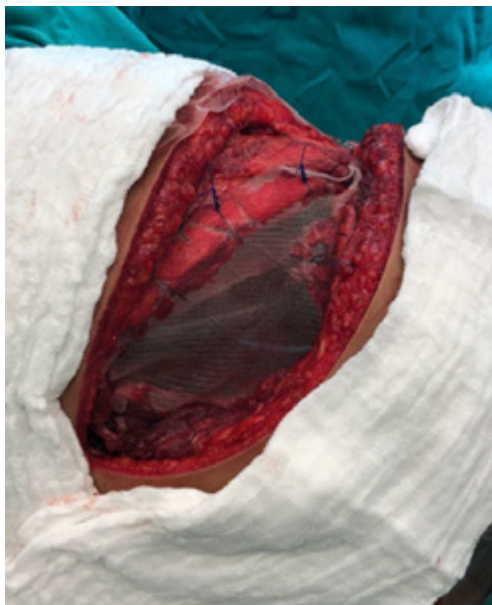

Figure 4. Placement of polypropylene mesh on wall defect after costal resections.

Source: Document obtained during the study.

After the procedure, the woman entered the intensive care unit hemodynamically unstable and with vasopressor support, no evidence of bleeding and mechanical ventilation with PaO₂/FiO₂ ratio of 350 and metabolic acidosis. On the fourth post-operative day, the patient was extubated; she woke up without vasopressor support, although she did not move actively her limbs and sat with assistance. The histopathology report described neoplastic proliferation characterized by mononuclear stromal cells, some with atypia, low mitotic count in stroma and multinucleated giant cells with 10 to 50 nuclei, reactive metaplastic bone and lymphovascular invasion. Immunostaining was positive for Ki-67 in 5% of stromal cells; CD 68 immunostaining was positive in giant cells. Vimentin was positive in stromal cells and giant cells; the histopathological diagnosis was locally aggressive GCT grade II.

On the tenth post-operative day, the patient was taken to intermediate care, where she remained calm, awake, with symmetrical thorax, surgical wound in good condition, hypoventilated pulmonary fields in right pulmonary base, paraparesis in lower limbs, muscle strength 2/4, and bilateral and hyporeflexive anesthesia. A control CT was taken (Figure 5) showing pulmonary expansion and small amounts of pleural fluid with elevation of the right hemidiaphragm.

Furthermore, 14 days after inpatient surgery, a chest x-ray was performed (Figure 6), showing

expanded right lung, small pleura effusion and adequate ossification process in the corpectomy space where the mesh was located. After six months, at the time of this publication, the patient fully recovered her strength, had full sensitivity and performed her daily activities.

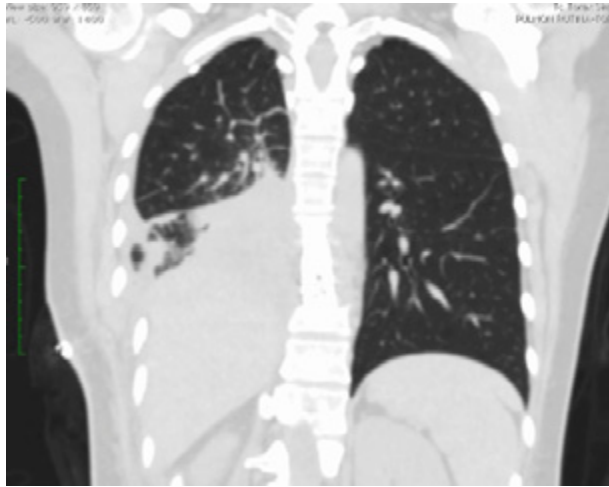

Figure 5. Control CT scan that shows lung parenchyma window 10 days after surgery.

Source: Document obtained during the study.

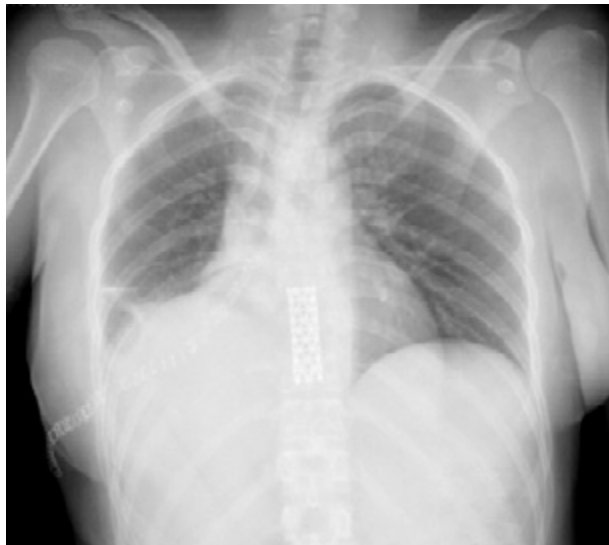

Figure 6. Anteroposterior chest x-ray 14 days after surgery.

Source: Document obtained during the study.

DISCUSSION

GCTs of bone are rare and aggressive lesions (10) that mainly affect the metaphysis of long bones; they may involve the lumbar and sacral vertebrae on specific and infrequent occasions. According to sex and regarding the contextual approach in Latin America, this type of tumors affects more frequently women between 30 and 40 years of age. When the cortical bone is involved, it can also affect the soft tissues near the lesion due to continuity (11), and cause possible metastasis in <2% of the cases. (12,13)

This was the case of a 37-year-old patient with a tumor mass in the thoracic vertebral bodies 8 and 9 of six month evolution, with invasion to the lower lobe of the right lung and to the diaphysis of the ninth rib. In this case, tumor activity is still under study considering that there is still pain in the area and rare consequences such as alterations in the functional performance of the affected limb. (14) Predominant symptomatology may include pain or neurologic deficit, which were observed in this patient as she suffered from back pain and lower limb paraparesis. However, as stated in other studies, it is evident that pain may last for a long time, even up to a year later. (15) The approaches reported in the literature describe total tumor resections (16), based on the Capanacci system, as the most frequently implemented. It consists of identifying and performing 1) intralesional curettage of intramedullary lesion confined to the bones, 2) wide excision of the cortex and 3) rupture of cortical bone.

This classification is necessary because treatment consists of intralesional excision by curettage plus bone graft and cement at stages I and II, and en bloc resection and reconstruction at stage III. (17) According to Sanerkin, GCTs are classified as follows:

Grade – I. Benign. Normal mitotic count, less than 5 mitoses per field, little or no nuclear atypia, no neoformed or scarce vascular tissue and no sarcomatoid cells are evident.

Grade II. Benign. Some abnormal mitoses, more than 5 mitoses per field of greatest increase, moderate nuclear atypia, moderate vascularization and absence of sarcomatoid cells.

Grade III. Malign. Abundant abnormal mitosis and nuclear atypia, great vascularization and presence of sarcomatoid cells.

Finally, the reported patient was diagnosed with GCT grade II according to the histological classification scale, identifying moderate benignity, vascularization and absence of sarcomatoid bodies. (18)

For the case described here, based on CT findings, this was a stage III tumor with ruptured cortical cells, so radical corpectomy was performed with complementary stabilizations plus en bloc resection of the tumor. Refai *et al.* (19) published a similar case in which the patient was treated for the first time with arterial embolization of the hypervascular region observed in angiography. Then, the patient underwent a transthoracic corpectomy in T7 in one stage, followed by reconstruction and stabilization of the anterior spine. According to the pathology report, this was a GCT grade II according to the Sanerkin classification, so the decision taken was the best for this case; in addition, radiotherapy was not required because the sample yielded a benign result.

On the other hand, it is worth mentioning that intervention variables were analyzed taking into account a series of GCT in adults treated with surgery plus radiotherapy and surgery alone, showing better prognosis. (20) Complementary radiotherapy should be considered,

since the possibility of recurrence is 46% in patients who use this technique compared to 45% with radiotherapy only. There is a report with favorable results in which the lesion was treated with cryosurgery combined with radiotherapy. (21)

CONCLUSIONS

GCTs are rare in the dorsal vertebrae. In some cases, when there is cortical involvement, metastasis can develop and complicate the patient's prognosis; therefore, a timely diagnosis is required to improve it.

The treatment for GCT should be determined based on the patient's clinic and the radiological study according to the Campanacci classification and also to the histological study according to the Sanerkin classification. Recommendations are en bloc resection for benign tumors, and resection plus radiotherapy for malignant tumors.

CONFLICT OF INTEREST

None stated by the authors.

FUNDING

None stated by the authors.

REFERENCES

1. **Valladares-Vijil LD, Silva-Cárcamo H, Armando-Domínguez R.** Tumor de células gigantes de Hueso: Diagnostico incidental en un paciente con artralgia de larga evolución. *Archivos de Medicina.* 2015;11(4):1.
2. **Jiang N, Qin CH, Tan CX, Wen SF, Ma YF, Dong F, et al.** A retrospective analysis of 140 patients with giant cell tumor in the extremity: a multicenter study based on four hospitals in Sou-

- th China. *Cancer Epidemiol.* 2013;37(3):294-9. <http://doi.org/f4xfsm>.
3. **Niu X, Xu H, Inwards CY, Li Y, Ding Y, Letson GD, et al.** Primary Bone Tumors: Epidemiologic comparison of 9200 patients treated at Beijing Ji Shui Tan Hospital, Beijing, China, with 10165 patients at Mayo Clinic, Rochester, Minnesota. *Arch Pathol Lab Med.* 2015;139(9):1149-55. <http://doi.org/czkw>.
 4. **Zhang Z, Xu J, Yao Y, Chu S, Cheng H, Chen D, et al.** Giant cell tumors of the skull: a series of 18 cases and review of the literature. *J Neurooncol.* 2013;115(3):437-44. <http://doi.org/f5hfwx>.
 5. **Ramos-Trujillo A, Miranda-González A, Míreles-Cano JN, Picado-Baca ML, Rodríguez-Messina AF.** Tumor de células gigantes en la unión cervicotorácica: reporte de caso. *Rev Esp Méd Quir.* 2015;20(1):94-9.
 6. **Pereira HM, Marchiori E, Severo A.** Magnetic resonance imaging aspects of giant-cell tumours of bone. *J Med Imaging Radiat Oncol.* 2014;58(6):674-8. <http://doi.org/czqx>.
 7. **Chan CM, Adler Z, Reith JD, Gibbs CP.** Risk factors for pulmonary metastases from giant cell tumor of bone. *J Bone Joint Surg Am.* 2015;4(97):420-8. <http://doi.org/czkz>.
 8. **Cheng DD, Hu T, Zhang HZ, Huang J, Yang QC.** Factors affecting the recurrence of giant cell tumor of bone after surgery: A clinicopathological study of 80 cases from a single center. *Cell Physiol Biochem.* 2015;36(5):1961-70. <http://doi.org/f7kxzn>.
 9. **Aponte-Barrios WO.** Caracterización clínica y radiológica del tumor óseo de células gigantes [tesis de doctorado]. Bogotá D.C.: Facultad de Medicina, Universidad Nacional de Colombia; 2014.
 10. **Dahlin DC, Cupps RE, Johnson EW.** Giant-cell tumor: a study of 195 cases. *Cancer.* 1970;25(5):1061-70.
 11. **Goldblum J, Weiss S, Folpe AL.** Enzinger and Weiss's Soft Tissue Tumors. 6th ed. 1994.
 12. **Leggon RE, Zlotecki R, Reith J, Scarborough MT.** Giant cell tumor of the pelvis and sacrum: 17 cases and analysis of the literature. *Clin Orthop, Relat Res.* 2004;(423):196-207. <http://doi.org/fsb5wk>.
 13. **Siebenrock KA, Unni KK, Rock MG.** Giant cell tumors of bone metastasizing to the lung. Along term follow up. *J Bone Joint Surg Br.* 1998;80(1):43-7.
 14. **Zúniga C.** Tumor de células gigantes. *Rev Méd Hondur.* 1953:347-53.
 15. **Ozaki T, Liljenqvist U, Hillmann A, Halm H, Lindner N, Goshgerger G, et al.** Osteoid osteoma and osteoblastoma of the spine: experiences with 22 patients. *Clin Orthop Relat Res.* 2002;(397):394-402.
 16. **González-Domingo ME, González-San Segundo C, Muñoz-Fernández de la Legaria M.** Papel de la radioterapia en tumores óseos benignos de células gigantes. *REEMO.* 2009;18(4):65-92. <http://doi.org/crwq4d>.
 17. **López-Pousa A, Martín-Brotó J, Garrido T, Vázquez J.** Giant cell tumor of bone: new treatments in development. *Clin Transl Oncol.* 2015;17(6):419-30. <http://doi.org/czk2>.
 18. **Sanerkin NG.** Malignancy, aggressiveness, and recurrence in giant cell tumor of bone. *Cancer.* 1980;46(7):1641-9.
 19. **Refai D, Dunn GP, Santiago P.** Giant cell tumor of the thoracic spine: Case report and review of the literature. *Surg Neurol.* 2009;71(2):228-33. <http://doi.org/cfjb9f>.
 20. **Arciniegas-Benites OD, Calcagni E, Tello C, Noel M, Francheri A, Galaretto E, et al.** Tumor de células gigantes espinal en niños, reporte de dos casos. *Rev Asoc Argent Ortop Traumatol.* 2018;83(3):197-204. <http://doi.org/czk3>.
 21. **Mirra JM, Rand F, Rand R, Calcaterra T, Dawson E.** Giant-cell tumor of the second cervical vertebra treated by cryosurgery and irradiation. *Clin Orthop Relat Res.* 1981;(154):229-33.