



Autopsy and Case Reports

ISSN: 2236-1960

São Paulo, SP: Universidade de São Paulo, Hospital
Universitário

Balasubiramaniyan, Vigneshwaran; Muduly, Dillip; Samal, Swagatika; Kar,
Madhabananda; Sultania, Mahesh; Patra, Susama; Das, Prasanta Kumar
Pleomorphic hyalinizing angiectatic tumor of the mesorectum: a rare case and review of literature
Autopsy and Case Reports, vol. 9, no. 3, e2019097, 2019, July-September
São Paulo, SP: Universidade de São Paulo, Hospital Universitário

DOI: 10.4322/acr.2019.097

Available in: <http://www.redalyc.org/articulo.oa?id=576062230015>

- How to cite
- Complete issue
- More information about this article
- Journal's webpage in redalyc.org

UABM [redalyc.org](http://www.redalyc.org)

Scientific Information System Redalyc

Network of Scientific Journals from Latin America and the Caribbean, Spain and
Portugal

Project academic non-profit, developed under the open access initiative

Pleomorphic hyalinizing angiectatic tumor of the mesorectum: a rare case and review of literature

Vigneshwaran Balasubiramanian^a , Dillip Muduly^a , Swagatika Samal^b ,
Madhabananda Kar^a , Mahesh Sultania^a , Susama Patra^b ,
Prasanta Kumar Das^c 

How to cite: Balasubiramanian V, Muduly D, Samal S, et al. Pleomorphic hyalinizing angiectatic tumor of the mesorectum: a rare case and review of literature. Autops Case Rep [Internet]. 2019 Jul-Sep;9(3):e2019097. <https://doi.org/10.4322/acr.2019.097>

ABSTRACT

Pleomorphic hyalinizing angiectatic tumor (PHAT) is a rare tumor of uncertain tissue origin. Although it has been classified as a benign tumor under the WHO classification, it is locally aggressive, and multiple recurrences have been reported. PHAT commonly involves the lower extremities; however, various unusual sites of origin have been reported. We present the case of a 30-year-old female with dysmenorrhea, who presented a presacral mass on imaging. The core biopsy confirmed the diagnosis of PHAT. She underwent laparotomy and excision. Histopathology confirmed the presence of a tumor comprised of aggregates of ectatic vessels with perivascular hyalinization. An immunohistochemical study showed diffuse CD34 positivity, but S100, MDM2, and smooth muscle actin negativity. After surgical procedures, the patient is disease free as at the 12-month follow-up. Only 120 cases have been published in the English literature to date. Our study is only the third case of PHAT arising from the pelvis to be reported. Though considered to be a rare condition, the diagnosis of PHAT should always be considered in the differential diagnosis of well-defined hypervascular soft tissue mass in the pelvis. The typical histopathological findings along with immunohistochemistry should clinch the diagnosis.

Keywords:

Pelvic Neoplasms; Vascular Malformation; Soft Tissue Sarcoma; Pelvic neoplasm; Chronic pelvic pain

CASE REPORT

A 30-year-old female presented complaining of dysmenorrhea for 1 year. She had normal bladder and bowel habits. A pelvic examination revealed an extra-rectal mass on the right para-rectal space, pushing the uterus towards the left side. The rectal mucosa was normal. Contrast-enhanced computed tomography of the abdomen and pelvis showed the presence of a well-defined mass with heterogenous

contrast-enhancement in the left presacral area abutting the left lateral wall of the rectum (Figure 1).

A guided core needle biopsy confirmed PHAT. An exploratory laparotomy was performed, followed by a wide excision of the mass, and hysterectomy and bilateral salpingo-oophorectomy. At the 12-month follow-up the patient was well with no evidence of relapsed disease.

^aAll India Institute of Medical Sciences, Department of Surgical Oncology. Bhubaneswar, Orissa, India.

^bAll India Institute of Medical Sciences, Department of Pathology. Bhubaneswar, Orissa, India.

^cAll India Institute of Medical Sciences, Department of Anesthesiology. Bhubaneswar, Orissa, India.



On gross examination, a globular and capsulated mass measuring $7.5 \times 6 \times 4.5$ cm was identified. The cut surface was solid with small cystic spaces and large areas of hemorrhage without any necrosis or calcification (Figure 2).

Microscopic examination revealed the presence of a well-encapsulated tumor composed of numerous ecstatic vascular channels with fibrin deposition,

myxoid change, and hyaline degeneration (Figure 3). On immunohistochemistry, the stromal cells were diffusely positive for CD34, but negative for S100, smooth muscle actin, and MDM2 (Figure 4A,4B). The MIB1 labeling index was approximately 1%–2% in the highest proliferating areas (Figure 4C). Perl Prussian blue staining demonstrated iron deposits in the lesion (Figure 4D). With these findings, the final diagnosis of PHAT was made.

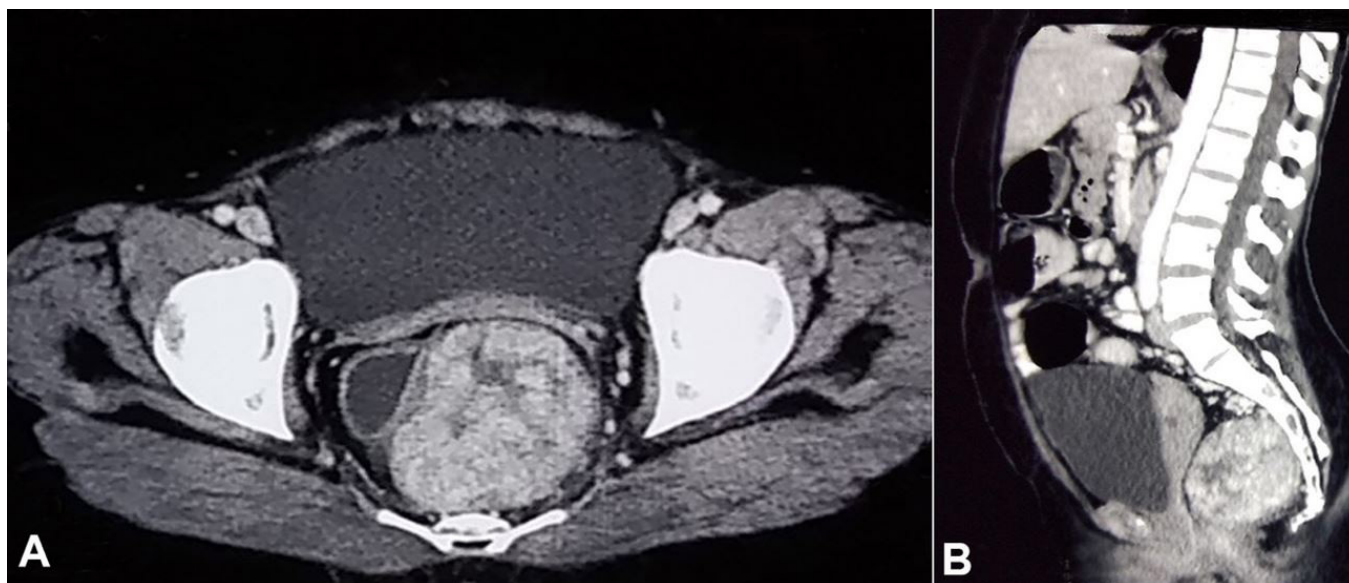

Figure 1. A and B – Pelvic computed tomography after contrast medium injection revealing heterogeneously enhancing mass in the pelvis abutting the lateral wall of rectum with clear fat planes with uterus.

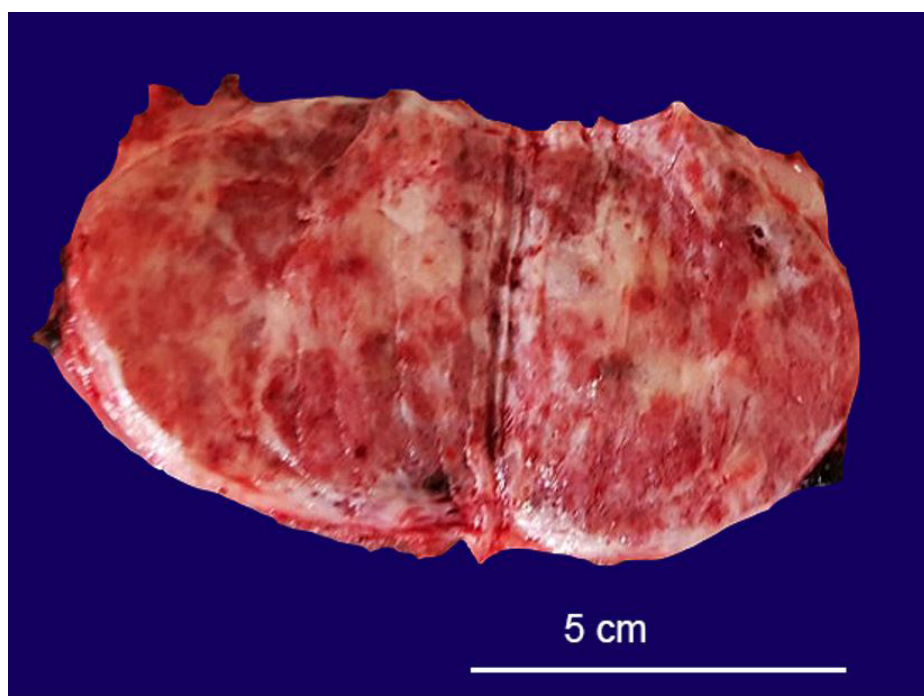

Figure 2. Gross examination of the tumor revealing a globular encapsulated mass measuring 7.6×4.5 cm. The cut surface shows predominantly a solid mass with small cystic spaces and areas of hemorrhage.

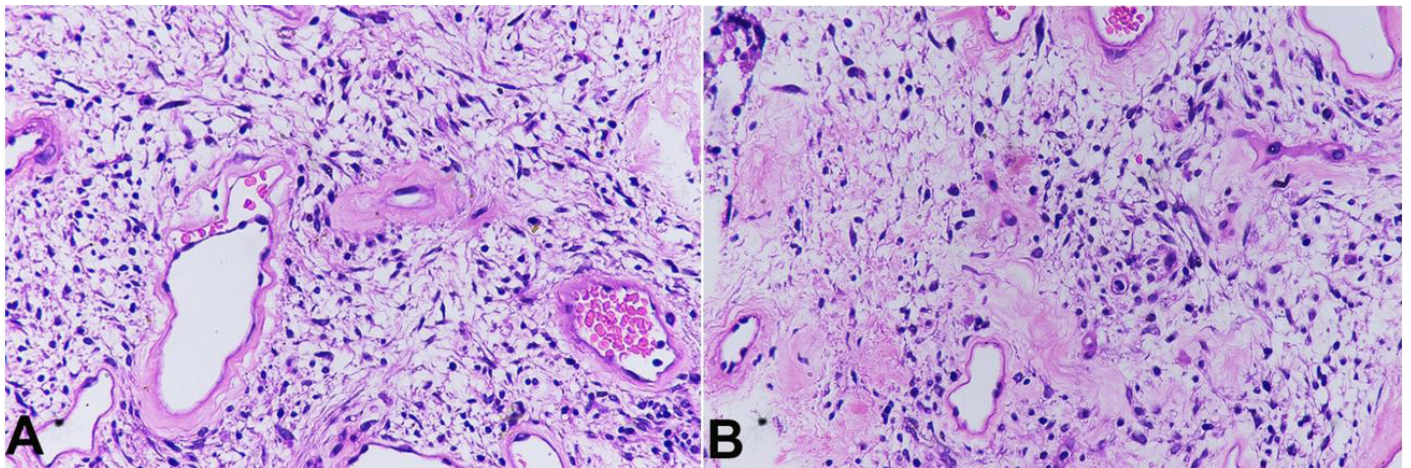

Figure 3. Photomicrographs of the tumor. **A** – Ectatic hyalinized vessels and intervening spindle shaped stromal cells (H&E, 40X). **B** – Infiltration of mixed inflammatory cells into the stroma (H&E, 40X).

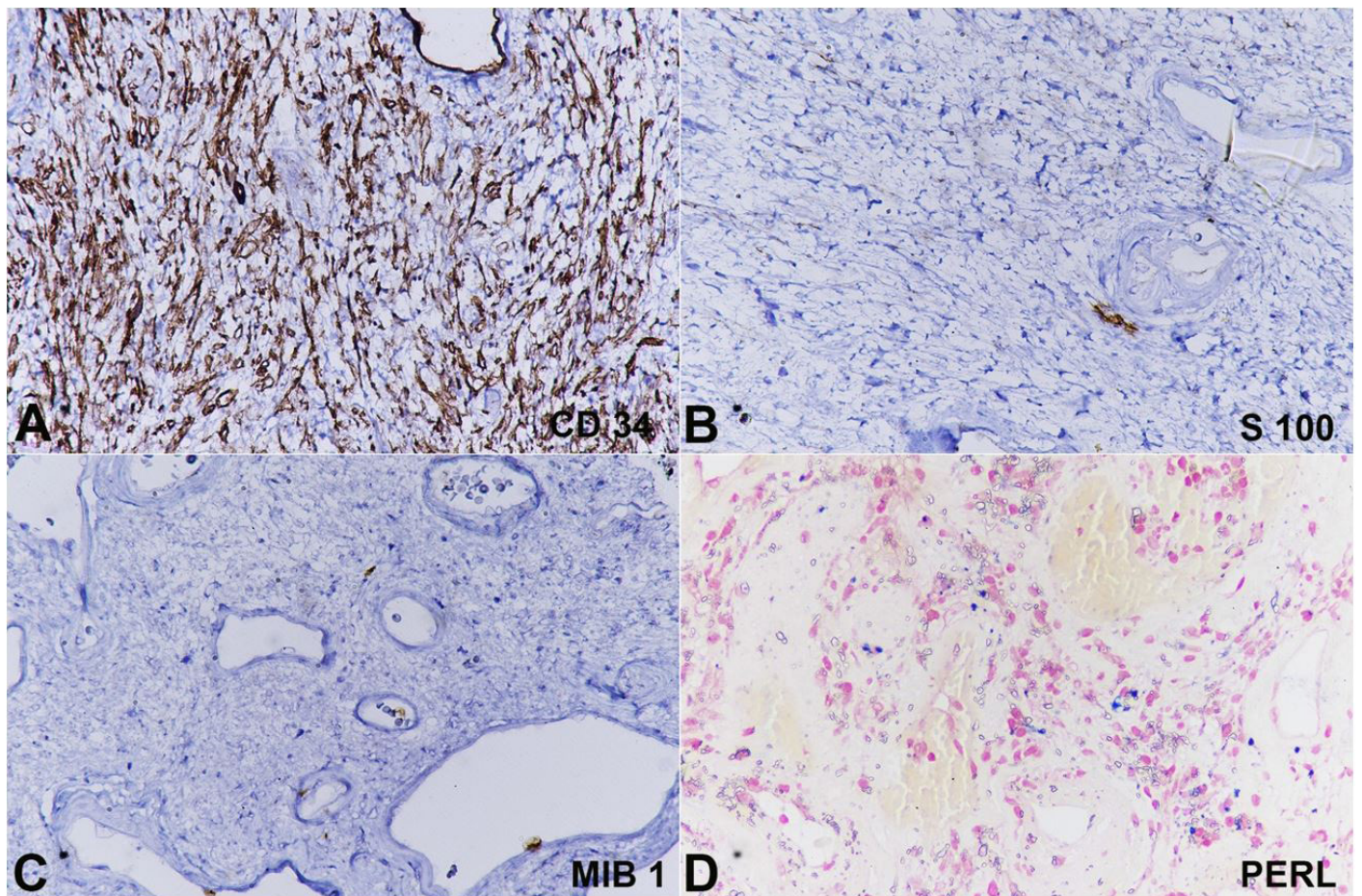

Figure 4. Photomicrographs of the tumor showing the stromal cells diffusely and strongly positive for CD34 (**A**), while negative for S100 (**B**). **C** – The MIB1 with 1%-2% of positivity. **D** – Perl Prussian blue staining demonstrates intracytoplasmic and extra cellular iron deposition.

DISCUSSION

Pleomorphic hyalinizing angiectatic tumor (PHAT) is a rare spindle cell neoplasm with an uncertain cell of origin. PHAT has a predilection for involving

subcutaneous tissues, most commonly those of the extremities. However, there are case reports describing PHAT arising from buccal mucosa, perineum, scrotum, and renal hilum.^{1,2} To date, this is the third PHAT to be described in the pelvic region.

PHAT has been classified as a benign tumor with uncertain tissue of differentiation according to the latest WHO classification of soft tissue tumors.³ Since its first description, approximately 120 cases of PHAT have been described in the English literature.⁴ The largest series, to date, was described by Folpe and Weiss⁵ and included 41 cases. The median age of onset is 53 years, ranging from 10 to 83 years. There is a female to male preponderance (4:3) with subcutaneous tissue the most common area, and the lower extremity the most common location. Other less frequently affected sites include the trunk, upper extremities, axilla, inguinal region, perineum, buttock, back, oral cavity, and scrotum.⁶ Various studies have shown local recurrence rates of 30%-50% on long-term follow-up. However, no metastases have been documented. Previously, only two cases of PHAT arising from the pelvic cavity have been described (Table 1).

The most striking feature of this tumor is the hyalinizing angioectatic vasculature. Smith et al.⁹ had proposed two theories regarding the formation of hyalinized vessels. The first mechanism suggests that tissue injury caused by tumor infiltration may lead to the release of vasoactive mast cell products with subsequent increased vascular permeability within the tumor. The second mechanism postulates that the encroachment of the advancing tumor on normal vessels may cause endothelial damage and exudation of plasma contents with subsequent organization, leading to the formation of perivascular hyaline deposits. Folpe and Weiss⁵ proposed that the vascular changes occur very early even without significant spindle cell proliferation. Further, the characteristic pleomorphism of classic PHAT is a late, time-dependent, degenerative phenomenon.

Studies have shown that PHAT tumor cells consistently express vimentin, CD34, and vascular endothelial growth factor.¹⁰ Less frequently, CD99

and Factor XIIIa are expressed. The tumor cells were consistently negative for CD68, actin, desmin, and S100. Differentiation from Schwannoma is based on S100 negativity. Immunostaining for vimentin, CD34, and CD99 has failed to suggest a clear cell of origin. In the present case, on immunostaining the tumor cells were diffusely positive for CD34 and negative for S100, SMA, and MDM2.

Our imaging finding of a well-defined mass with heterogeneous contrast enhancement and many surrounding dilated vessels is similar to other published reports^{8,11} (Figure 1). This may be considered as a common imaging feature of PHAT. The presence of high-density areas on non-contrast computed tomography (CT), which did not show any enhancement, was probably due to hemorrhage within the lesion, and was confirmed by the histopathologic study.

Chu et al.¹² reported the magnetic resonance imaging features as a well-defined mass showing isointense and slight hypointense on T1-weighted images, and isointense and hyperintense on T2 weighted images. Contrast enhanced images showed heterogeneous enhancement with large vessels showing flow void sign. Positron emission tomography-CT revealed a well-defined mass with no FDG uptake correlating with the low mitotic rate.

Though PHAT has a low mitotic rate and an absence of documented metastases, aggressive recurrences can lead to significant morbidity. Therefore, it is considered to be a borderline (intermediate grade) soft tissue sarcoma rather than a benign one. A high recurrence rate of 30%–50% has been documented with the majority of cases being marginally resected.¹⁰ Folpe and Weiss⁵ described a case of PHAT recurring as a case of myxoid pleomorphic sarcoma 4 years later in the same location.

Table 1. Case reports of pelvic PHAT

Case report	Location	Age/sex	Presentation	Treatment	Follow-up
Iacone ⁷	Mesorectum	53/F	Asymptomatic	Laparotomy and excision	Recurrence-free at 58 months
Chu et al. ⁸	Pelvic retroperitoneum	26/F	Incidental	Excision	Recurrence-free at 18 months
Index case	Mesorectum	30/F	Dysmenorrhea	Laparotomy and excision + hysterectomy + BL SPO	Recurrence-free at 12 months

BL SPO = bilateral salpingo-oophorectomy; F = female; PHAT = pleomorphic hyalinizing angiectatic tumor.

Currently, the standard treatment for extremity PHAT is wide local excision with a tumor-free margin. In pelvic PHAT, a tumor-free margin can be considered adequate. Due to the small number of cases, there is no robust evidence of the role of adjuvant therapy in PHAT. Adjuvant radiotherapy has been used in various case series to decrease the local recurrence rate, but further evidence is required before advocating its use.⁸ Chemotherapy has no role in view of the absence of any distant metastases.

CONCLUSION

Although PHAT in the pelvis is a rare diagnosis, the increasing number of reported cases should prompt the surgeon to consider PHAT as a differential diagnosis with characteristic pathological findings. Wide excision of the tumor with adequate margins is the mainstay of the treatment. The role of any adjuvant treatment has not been proven. Further research on the topic has been stagnant due to the rarity of this tumor.

REFERENCES

1. Labanaris AP, Zugor V, Witt JH, Kühn R. Pleomorphic hyalinizing angiectatic tumor of the scrotum. *Urol J*. 2011;8(3):248-50. PMID:21910109.
2. Idrees MT, Kieffer T, Badve S. Pleomorphic hyalinizing angiectatic tumor of renal hilum. *Ann Diagn Pathol*. 2012;16(6):489-93. <http://dx.doi.org/10.1016/j.anndiagpath.2011.03.010>. PMID:21724433.
3. Vilanova JC. WHO Classification of Soft Tissue Tumors. In: Vanhoenacker F, Parizel P, Gielen J, editors. *Imaging of soft tissue tumors*. Cham: Springer; 2017. p. 187-96. http://dx.doi.org/10.1007/978-3-319-46679-8_11.
4. Schepper D, Parizel PM, Vanhoenacker F. *Imaging of Soft Tissue Tumors*. Cham: Springer; 2006. <http://dx.doi.org/10.1007/3-540-30792-3>.
5. Folpe AL, Weiss SW. Pleomorphic hyalinizing angiectatic tumor: Analysis of 41 cases supporting evolution from a distinctive precursor lesion. *Am J Surg Pathol*. 2004;28(11):1417-25. <http://dx.doi.org/10.1097/01.pas.0000141406.02581.fb>. PMID:15489645.
6. Raghavan V, Shivaprashanth K, Ramesh Rao K. Pleomorphic Hyalinizing Angiectatic Tumor: Immunohistochemical Study with Review of Literature. *IJSS Case Reports Rev*. 2015;1:46-9.
7. Iascone C, Sadighi A, Ruperto M, Paliotta A, Borriani F, Mingazzini P. Pleomorphic hyalinizing angiectatic tumour of the mesorectal soft tissue. A case report and review of the literature. *Chir Ital*. 2008;60(1):159-63. PMID:18389762.
8. Suzuki K, Yasuda T, Hori T, et al. Pleomorphic hyalinizing angiectatic tumor arising in the thigh: A case report. *Oncol Lett*. 2014;7(4):1249-52. <http://dx.doi.org/10.3892/ol.2014.1883>. PMID:24944701.
9. Smith MEF, Fisher C, Weiss SW. Pleomorphic hyalinizing angiectatic tumor of soft parts: A low-grade neoplasm resembling neurilemoma. *Am J Surg Pathol*. 1996;20(1):21-9. <http://dx.doi.org/10.1097/00000478-199601000-00002>. PMID:8540605.
10. Tallarigo F, Squillaci S, Putrino I, Zizzi N, Bisceglia M. Pleomorphic hyalinizing angiectatic tumor of the male breast : A heretofore unreported occurrence. *Pathol Res Path*. 2009;205(1):69-73. <http://dx.doi.org/10.1016/j.prp.2008.07.010>. PMID:18789606.
11. Subhawong TK, Subhawong AP, Montgomery EA, Fayad LM. Pleomorphic hyalinizing angiectatic tumor: Imaging findings. *Skeletal Radiol*. 2012;41(12):1621-6. <http://dx.doi.org/10.1007/s00256-012-1443-0>. PMID:22660836.
12. Chu ZG, Liu MQ, Zhu ZY, Lv FJ, Ouyang Y. Pelvic retroperitoneal Pleomorphic Hyalinizing Angiectatic Tumor (PHAT) of soft tissue: A case report. *BMC Med Imaging*. 2016;16(1):1-5. <http://dx.doi.org/10.1186/s12880-016-0130-3>. PMID:27044420.

Authors contributions: Balasubiramaniyan V, Muduly D, Das PK, Patra S, and Samal S retrieved the data and wrote the manuscript. Kar M and Sultania M reviewed the manuscript. All authors collectively proofread the final version and approved it for publication.

Written informed consent has been taken from the patient and her relatives for reporting this case for academic purposes. The manuscript is in accordance with the institutional Ethics committee.

Conflict of interest: None

Financial support: None

Submitted on: April 4th, 2019

Accepted on: May 25th, 2019

Correspondence

Vigneshwaran Balasubiramanian

Department of Surgical Oncology - All India Institute of Medical Sciences, Bhubaneswar

Sijua, Orissa, India - 751019

Phone: +91 9080138843 / +91 9717786671

drvicky89@gmail.com