



Autopsy and Case Reports

ISSN: 2236-1960

Hospital Universitário da Universidade de São Paulo

Chaturvedi, Madhu; Shende, Ankita
Intrauterine bony fragments - An unexpected finding in the hysterectomy specimen
Autopsy and Case Reports, vol. 10, no. 4, 2020
Hospital Universitário da Universidade de São Paulo

DOI: 10.4322/acr.2020.182

Available in: <http://www.redalyc.org/articulo.oa?id=576065839004>

- How to cite
- Complete issue
- More information about this article
- Journal's webpage in redalyc.org

UNEM The logo for redalyc.org, featuring the text "redalyc.org" in a stylized font with a red dot above the "i".

Scientific Information System Redalyc
Network of Scientific Journals from Latin America and the Caribbean, Spain and
Portugal

Project academic non-profit, developed under the open access initiative

Intrauterine bony fragments - An unexpected finding in the hysterectomy specimen

Madhu Chaturvedi^a , Ankita Shende^a

How to cite: Chaturvedi M, Shende A. Intrauterine bony fragments - An unexpected finding in the hysterectomy specimen. Autops Case Rep [Internet]. 2020;10(4):e2020182. <https://doi.org/10.4322/acr.2020.182>

ABSTRACT

Intrauterine bony fragments (IUBF) are an unusual finding in hysterectomy specimen received in a histopathology laboratory. Females harboring IUBF may present non-specific symptoms like vaginal bleeding, leukorrhea, chronic pelvic pain, and secondary infertility. Herein we report the case of a 35-year-old female who presented vaginal discharge and bleeding for two years, since when she had an abortion. Later, hysterectomy specimen revealed bone pieces in the uterine cavity.

Keywords

Abortion, Incomplete; Dilatation and Curettage; Hysteroscopy; Ultrasonography

CASE REPORT

We received an endometrial biopsy of a 35-year-old female with a parity index of G4P3L3A1. The patient complained of polymenorrhea and leucorrhea for 2 years. Her medical history included an abortion two years ago. Her first delivery was by lower segment cesarean section because of a breech presentation, and the last delivery was full-term normal delivery seven years ago. A recent pelvic ultrasonography depicted heterogeneous and hyperechoic contents within the uterine cavity, along with multiple calcific deposits suggestive of osseous metaplasia of the endometrium (Figure 1).

The histopathology of the endometrial biopsy showed an endometrium with bony remnants (Figure 2A). The bony remnants showed mature degenerated osteocytes, bone tissue, and calcification (Figure 2B).

The endometrial stroma showed a florid chronic inflammation predominantly composed of plasma cells and a few lymphocytes. Therefore, the report of chronic endometritis with osseous metaplasia was rendered. After a few days, we received the same patient's hysterectomy specimen, which showed intrauterine bones in the endometrial cavity (Figure 3).

^a Lokmanya Tilak Municipal Medical College and Lokmanya Tilak Municipal General Hospital (LTMGH), Pathology Department. Mumbai, Maharashtra, India



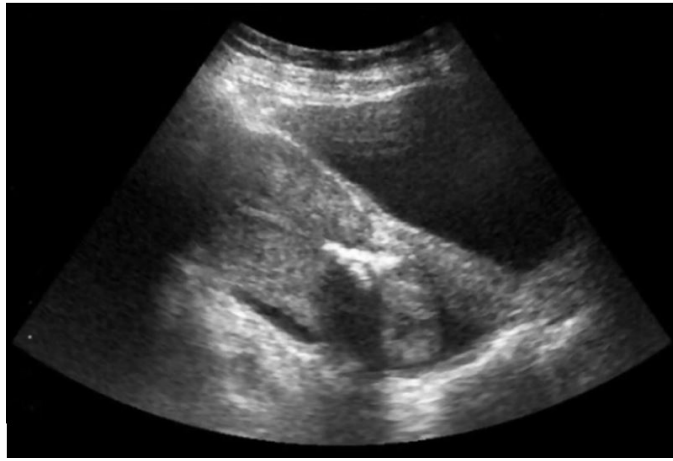

Figure 1. Pelvic Ultrasound showing heterogenous & hyperechoic content with multiple calcific foci within the endometrial cavity.

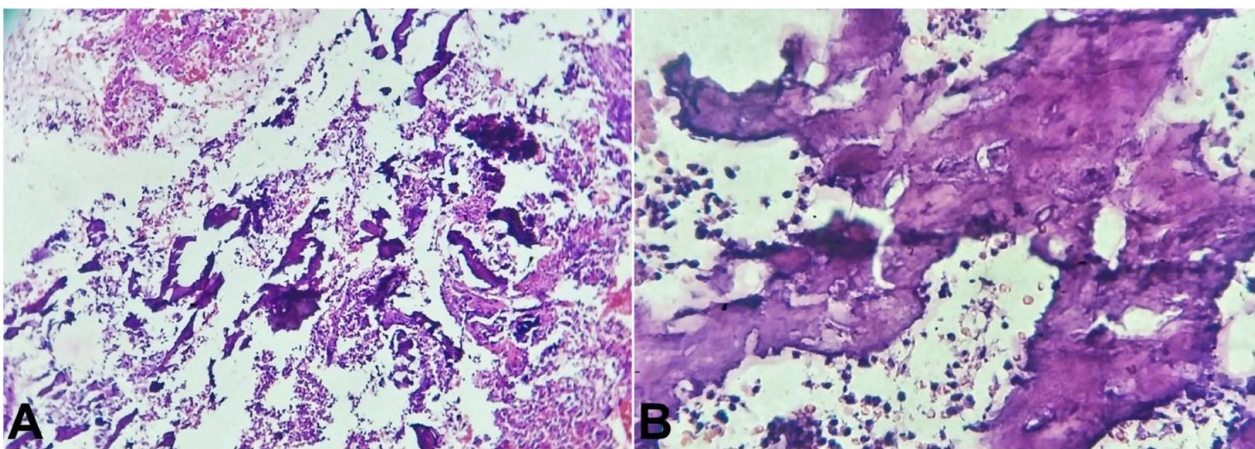

Figure 2. Photomicrograph of the endometrial biopsy (**A** and **B**) shows stroma and bone tissue and calcification, (H& E, 40X).

DISCUSSION

Intrauterine bone fragments are an unexpected finding in a hysterectomy specimen received in the Pathology Department for morphological examination. The clinical presentation of IUBF is non-specific and includes vaginal discharge, bleeding, leucorrhoea, secondary infertility, chronic pelvic pain, and dysmenorrhea.¹ Makris et al.² reported the incidence of 0.15% in 2000 diagnostic hysteroscopies, while this incidence was 0.26% in 1002 hysteroscopies in the study of Okohue,³ in Nigeria (where abortion laws are highly restrictive). Gainder S et al.⁴ reported the incidence of IUBF of 0.28% in 144 women with infertility. These women were diagnosed to have retained fetal bones on the pelvic sonogram, which was later confirmed and removed by hysteroscopy.

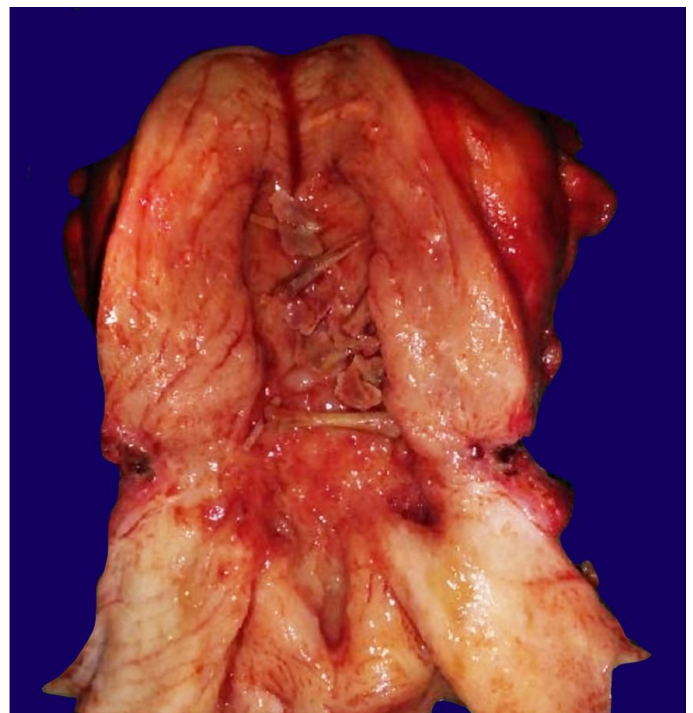

Figure 3. Gross view of the surgical specimen showing a simple hysterectomy with retained fetal bones in the endometrial cavity.

In all these studies and many other single case reports,⁵⁻⁷ most of the females presented with infertility and had a history of prior abortion. Other cases presented with pelvic pain, vaginal discharge and, abnormal uterine bleeding.⁸⁻¹⁰

In their global, comprehensive, and systematic review on IUBF, Khan et al.¹¹ reviewed 293 cases reported between the years 1928 and 2013. In this study, the mean \pm SD age at presentation was 32.7 ± 8.9 . Approximately 88% of patients had at least one prior surgical uterine evacuation related to pregnancy termination or loss at a median gestational age of 14 weeks (range of 4-41 weeks). The most common presenting symptom was infertility (56.2%) followed by irregular bleeding (19.8%), and vaginal discharge was reported in 6.4% of cases. Out of the 293 patients, 7.4% were from the Indian subcontinent, and of 155 reviewed articles, only 5.8% were reported from India. The main diagnostic modality was ultrasonography (65.4%), and the treatment modality was hysteroscopic excision (67.4%). In contrast, non-hysteroscopic approach, namely (i) biopsy, (ii) forceps, (iii) dilation and curettage, and (iv) hysterectomy occurred in 32.2% patients. Hysterectomy was performed in 12 cases. All these women were perimenopausal and completed childbearing. Symptom resolution was reported in 52 of 64 (81.3%) patients who did not present with infertility, while failure to resolve the symptom was reported in 3 (4.7%), and 9 patients (14.1%) were lost to follow up. In 188 cases (64.2%), the information of the willingness or not to get pregnant was available; out of them, 124 women (66.0%) attempted to get pregnant, and 90 (72.6%) achieved pregnancy.

The finding of bone within the uterus or endometrium has been described as ossification of the endometrium, osseous metaplasia of endometrium, ectopic intrauterine bone, and heterotopic intrauterine bone. Some pathogenic theories of bone in the endometrium have been proposed in the literature. Heterotopia, dystrophic calcification, ossification of post-abortive endometritis, metastatic calcification, and prolonged estrogen therapy after abortion, genital tuberculosis, and retained fetal bone are the commonly proposed theories. The two most accepted

mechanisms involve either dystrophic calcification of residual ovular tissue after abortion or termination of pregnancy or can be secondary to the transformation of endometrial stromal cells into osteoblasts following chronic endometritis.^{12,13}

The main sonographic finding of endometrial osseous metaplasia is the presence of a strongly echogenic endometrial plate. Other possible diagnoses include the presence of foreign bodies, Asherman's syndrome, calcified submucosal fibrosis, and Mullerian tumor. However, the diagnosis of endometrial osseous metaplasia should be taken into consideration in cases where strongly echogenic endometrial plates are detected in patients with a history of miscarriage and chronic endometritis.¹³

In the present case, the correlation between the history of antecedent abortion and the pelvic sonogram showed hyperechoic contents allowed the diagnosis of osseous metaplasia. Later, it was confirmed by histopathology of endometrium collected by means of dilatation curettage and presence of bone pieces in the endometrial cavity in hysterectomy specimen.

Published literature shows that it is treatable by non-invasive hysteroscopy.^{3,6,13} In the present case, the hysterectomy was performed because the female had completed childbearing.

CONCLUSION

Intrauterine bone fragments are an unusual entity. It becomes an odd cause of morbidity in females. The surgical pathologist should be aware of this condition. It is a combined clinical, pathological, and radiological diagnosis. On histopathology, whenever an endometrial biopsy is received, and endometrial osseous metaplasia is suspected, it is prudent to ask for a detailed history including past obstetric history, especially abortion (legal or illegal) and post-abortion ultrasonography report.

ACKNOWLEDGEMENTS

Radiology Department for providing ultrasonography pictures.

REFERENCES

1. Wohlmuth CT, Myers T. Retained fetal bones two years after midtrimester dilation and evacuation: a case report. *J Reprod Med*. 2011;56(9-10):444-55. PMID:22010531.
2. Makris N, Stefanidis K, Loutradis D, Anastasiadou K, Hatjipappas G, Antsaklis A. The incidence of retained fetal bone revealed in 2000 diagnostic hysteroscopy. *JSLs*. 2006;10(1):76-7. PMID:16709364.
3. Okohue J. The incidence of retained fetal bones after 1,002 hysteroscopies in an environment with restrictive abortion laws. *J Obstet Gynaecol*. 2019;36:249-51.
4. Gainer S, Arora P, Dhaliwal LK. Retained intrauterine bony fragments as a cause of secondary infertility in a tertiary level Indian hospital. *J Hum Reprod Sci*. 2018;11(3):286-90. http://dx.doi.org/10.4103/jhrs.JHRS_33_18. PMID:30568360.
5. Singla A, Gupta B, Guleria K. First trimester abortion: a rare cause of intrauterine bony spicules. *Case Rep Obstet Gynecol*. 2012(2012):701021. <http://dx.doi.org/10.1155/2012/701021>.
6. Bakhshi PS, Allahbadia GN, Kaur K, Virk SPS. Hysteroscopic removal of intrauterine retained fetal bones. *Gynecol Surg*. 2004;1(3):159-66. <http://dx.doi.org/10.1007/s10397-004-0033-0>.
7. Goldberg JM, Roberts S. Restoration of fertility after hysteroscopic removal of intrauterine bone fragments. *Obstet Gynecol*. 2008;112(2 Pt 2):470-2. <http://dx.doi.org/10.1097/AOG.0b013e318173fd4c>. PMID:18669768.
8. Salvi M, Chauhan M. Pelvic pain due to intrauterine retention of fetal bone after second trimester medical termination of pregnancy (MTP): a rare case report. *Int J Reprod Contracept Obstet Gynecol*. 2017;6(12):5646-7. <http://dx.doi.org/10.18203/2320-1770.ijrcog20175300>.
9. Samarth V, Pandey D, Inukollu P, Shetty J, Sardesai I. Retained foetal bones with recurrent vaginal discharge: a case report. *J Clin Diagn Res*. 2017;11(11):4-5.
10. Hameed F, Shuja S. Retained fetal bones: rare cause of abnormal uterine bleeding. *Pak J Med Sci*. 2020;36(1):S91-3. <http://dx.doi.org/10.12669/pjms.36.ICON-Suppl.1719>.
11. Khan SN, Modi M, Hoyos LR, Imudia AN, Awonuga AO. Bone in the endometrium: a review. *Int J Fertil Steril*. 2016;10(2):154-61. PMID:27441047.
12. Umashankar T, Patted S, Handigund RS. Endometrial osseous metaplasia: clinicopathological study of a case and literature review. *J Hum Reprod Sci*. 2010;3(2):102-4. <http://dx.doi.org/10.4103/0974-1208.69329>. PMID:21209755.
13. Guerra LFA, Pessanha LB, Oliveira GA, Melo AMF, Braga FS, Souza RSM. Endometrial osseous metaplasia: sonographic, radiological and histopathological findings. *Radiol Bras*. 2016;49(1):62-3. <http://dx.doi.org/10.1590/0100-3984.2015.0032>. PMID:26929468.

Authors' contributions: All authors equally contributed to the manuscript conception, and collectively proofread and approved the final version for publication.

The authors retain informed consent signed by the patient authorizing the data publication.

Conflict of interest: None

Financial support: None

Submitted on: April 8th, 2020

Accepted on: May 9th, 2020

Correspondence

Madhu Chaturvedi

Pathology Department - Lokmanya Tilak Municipal Medical College and Lokmanya Tilak Municipal General Hospital (LTMGH)

College building, Second floor, Room, 215 – Sion – Mumbai/Maharashtra – India

Pin code: 400022

Phone: +91 (022) 982032-2802

madhu30071961@gmail.com