



Autopsy and Case Reports

ISSN: 2236-1960

Hospital Universitário da Universidade de São Paulo

Verma, Rahul; Gowda, Vinay Nagaraja; Singh, Ashok;  
Priya, Madhu; Kishore, Sanjeev; Joshi, Prashant Pranesh  
Epistaxis: the cause found beyond the nose  
Autopsy and Case Reports, vol. 11, e2020207, 2021  
Hospital Universitário da Universidade de São Paulo

DOI: <https://doi.org/10.4322/acr.2020.207>

Available in: <https://www.redalyc.org/articulo.oa?id=576067146009>

- How to cite
- Complete issue
- More information about this article
- Journal's webpage in [redalyc.org](https://www.redalyc.org)

The Redalyc logo consists of the word "redalyc" in a lowercase sans-serif font, with a red stylized graphic element resembling a lowercase 'r' or a flame to its right.

Scientific Information System Redalyc  
Network of Scientific Journals from Latin America and the Caribbean, Spain and  
Portugal

Project academic non-profit, developed under the open access initiative

### Epistaxis: the cause found beyond the nose

Rahul Verma<sup>1</sup> , Vinay Nagaraja Gowda<sup>1</sup> , Ashok Singh<sup>1</sup> , Madhu Priya<sup>2</sup> ,  
Sanjeev Kishore<sup>1</sup> , Prashant Pranesh Joshi<sup>1</sup> 

**How to cite:** Verma R, Gowda VN, Singh A, Priya M, Kishore S, Joshi PP. Epistaxis: the cause found beyond the nose. Autops Case Rep [Internet]. 2021;11:e2020207. <https://doi.org/10.4322/acr.2020.207>

### ABSTRACT

Renal cell carcinoma (RCC) is a malignant disease that is often diagnosed at a metastatic stage. The head and neck represent up to 3% of the metastatic RCC, and the paranasal sinus area is one of the least involved sites. Here, we introduce the case of a 74-year-old female patient who presented with a history of traumatic nasal bleed. A cranial computed tomography scan and magnetic resonance imaging showed a fronto-ethmoidal mass with pachymeningeal involvement. A nasal biopsy from the paranasal sinuses was taken. On histopathological examination, metastatic clear cell carcinoma was the main hypothesis, which later was confirmed to be RCC on immunohistochemistry. On further radiological examination, an exophytic mass was depicted in the kidney's upper and middle pole. The patient had no renal complaints and was asymptomatic. Fronto-ethmoidal sinus is a rare site for metastatic RCC, especially in cases where the patient is asymptomatic. Early detection by keeping RCC metastasis as the differential diagnosis in such cases can lead to early treatment and improve the overall survival of the patient.

### Keywords:

Carcinoma, Renal Cell; Epistaxis; Paranasal Sinuses.

### INTRODUCTION

Renal cell carcinoma (RCC) accounts for 90% of all renal malignancies<sup>1</sup> and is more common among middle-aged and elderly men.<sup>2</sup> The most common sites are the lung (76%), regional lymph nodes (66%), bone (42%), and liver (41%).<sup>3</sup> Paranasal sinuses are a rare site for RCC to metastasize.<sup>4</sup> Thus, metastatic carcinoma to the paranasal sinuses of the primary site in the kidney is a rare diagnosis that should be raised in asymptomatic middle-aged patients presenting with a unilateral paranasal sinus mass and epistaxis. We report the case of fronto-ethmoidal sinus involvement by metastatic RCC in an asymptomatic and undiagnosed RCC patient.

### CASE REPORT

A 74-year-old female patient presented with complaints of nasal bleeding after a road traffic accident. On clinical examination, a growth in the nasal cavity was visualized using a zero-degree endoscope. Contrast-enhanced magnetic resonance imaging depicted irregular soft tissue in the frontal and ethmoid sinuses projecting into the left nasal cavity, and the left orbital apex. A breach of the frontal sinus bony walls and intracranial extension with thickening of the pachymeninges was also noted. A punch biopsy was undertaken from the left intranasal growth under general anesthesia after decongesting the nasal cavity with adrenaline and saline (1:4). The biopsy was sent

<sup>1</sup> All Institute of Medical Science Rishikesh, Department of Pathology. Rishikesh, Uttarakhand, India

<sup>2</sup> All Institute of Medical Science Rishikesh, Department of Ear, Nose and Throat. Rishikesh, Uttarakhand, India



for histopathological examination, which revealed a neoplasia composed of clear vacuolated cells arranged in sheets, cords, and trabeculae, highly vascular, with numerous interspersed thin-walled blood vessels. No distinct cell borders, cell membrane thickening, or any raisin-like nuclei were seen (Figure 1A). On immunohistochemical examination, the tumor cells were strongly positive for RCC antigen (Figure 1B), vimentin (Figure 1C), panCK and EMA (Figure 1D), but showed negativity for smooth muscle actin, CD34, CD 31, CD10, HMB-45, and S-100, PAX-8 and CK 7.

Based on the patient's morphology and immunohistochemistry, the possibility of metastatic RCC was indicated. On further evaluation, the computed tomography (CT) urography revealed an exophytic and necrotic lesion measuring 7 cm in its longest axis over the upper and mid pole of the left kidney. Also, the imaging study showed tumor infiltration of the left renal vein with a thrombus formation. Meanwhile,

the patient had an episode of massive epistaxis followed by a myocardial infarction (MI), but with a good outcome. After clinical stabilization, the patient was referred to medical oncology and was started on pazopanib 800 mg once daily for 30 days. Currently, she is doing well and is asymptomatic.

## DISCUSSION

RCC is most commonly seen in the age group of 30–60 years and is routinely present with flank pain, palpable mass, and gross hematuria.<sup>5</sup> It shows a variable growth rate, and metastases may be found anywhere in the body. The most common sites are the lung (76%), regional lymph nodes (66%), bone (42%), and liver (41%).<sup>3</sup> RCC metastasis to the head and neck—specifically in the paranasal sinuses—is rare.<sup>6,7</sup> Only 100 cases have been reported so far to our knowledge. In these cases, ethmoid sinus

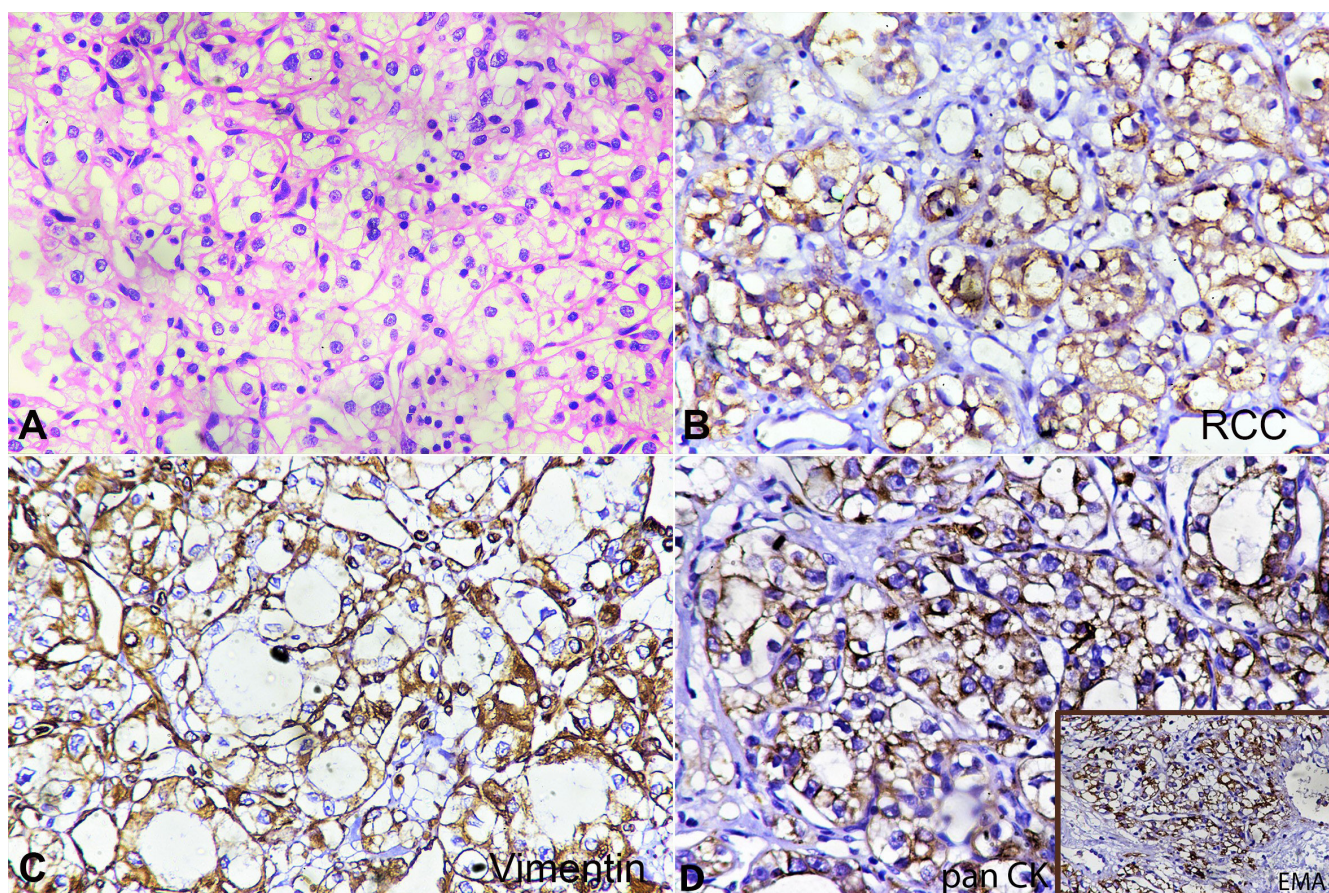

**Figure 1.** **A** – A tumor comprised of clear cells arranged in clusters. The cells have abundant clear-to-vacuolated cytoplasm and a central round nucleus showing mild pleomorphism. Nucleoli are inconspicuous (H&E 400X). **B** – Tumor cells showing strong membranous staining with RCC antigen (400X). **C** – Tumor cells showing strong membranous staining with vimentin. **D** – Tumor cells showing no staining with SMA (400X). RCC = renal cell carcinoma; SMA = smooth muscle actin.



(50%) was the most common site for metastasis, followed by maxillary sinus (39%), sphenoid sinus (19%), and frontal sinus. In 21 cases, the diagnosis of metastasis was made before the primary tumor was diagnosed.<sup>6</sup> The most common route for distant metastasis is by the bloodstream, especially through the renal vein.<sup>8</sup> The maxillary sinuses are more frequently affected by the RCC metastatic tumor, followed by the ethmoid sinus, frontal and sphenoid.<sup>9</sup> The paranasal sinuses are a rare location of metastasis; however, the most frequent primary tumor to metastasize to paranasal sinuses is RCC.<sup>2</sup> Tumors great than 3 cm are more prone to cause metastasis and microvascular thrombi formation, which may lead to increased incidence of MI.<sup>10</sup>

As our patient was stable with no cardiovascular impairment, the episode of MI could have been due to atherosclerosis considering her age; however, in view of the distant metastasis to the paranasal sinuses and the size of the tumor, tumor thromboembolism should be ruled out. RCC with paranasal sinus metastasis as the first presenting sign is rare. Clinically, RCC metastasis to the fronto-ethmoidal sinuses may present with nasal bleeding; this raised the suspicion in our case along with the mass.<sup>11</sup> A concomitant history of trauma may lead to the wrong approach; therefore, detailed clinical and histopathological examinations were of vital importance. Histological features should be complemented with the immunohistochemical markers. RCC is positive for panCK, RCC antigen, and vimentin. CK7 is positive in papillary renal cell carcinoma but negative in clear cell carcinoma<sup>12</sup> In the case of metastatic RCC it is crucial to confirm the renal origin of the tumor by using PAX-8. In our case, tumor cells' morphology favored clear cell carcinoma with strong immunopositivity for RCC antigen, vimentin, panCK, and EMA. Tumor cells were negative for CK7, thus ruling out the papillary renal cell carcinoma. In our case PAX-8 lost its expression at the metastatic site, and thus was negative. Although PAX-8 expression is frequently positive in most of the clear cell RCC, loss of its expression does not rule out the renal origin of the tumor.<sup>13</sup> Thus, in such cases, the morphology as well as immunohistochemical findings, should be contemplated with the clinic-radiological findings.

## CONCLUSION

RCC metastasis presenting as epistaxis is rare, and a detailed examination via urinalysis, intravenous pyelogram, and CT is required in case of suspicion. In these cases, epistaxis is usually present. The precise diagnosis will always depend on the histopathological examination along with ancillary techniques.

## REFERENCES

1. Landis SH, Murray T, Bolden S, Wingo PA. Cancer statistics, 1999. *CA Cancer J Clin*. 1999;49(1):8-31, 1. <http://dx.doi.org/10.3322/canjclin.49.1.8>. PMID:10200775.
2. Lim RY, Bastug DF, Caldwell BL. Metastatic renal cell carcinoma of the nasal septum. *W Va Med J [Internet]*. 1989[cited 2020 July 8];85(4):143-5. Available from: <http://europepmc.org/abstract/MED/2718466>
3. Pritchik KM, Schiff BA, Newkirk KA, Krowiak E, Deeb ZE. Metastatic renal cell carcinoma to the head and neck. *Laryngoscope*. 2002;112(9):1598-602. <http://dx.doi.org/10.1097/00005537-200209000-00012>. PMID:12352670.
4. Bastier P-L, Dunion D, de Bonnecaze G, Serrano E, de Gabory L. Renal cell carcinoma metastatic to the sinonasal cavity: A review and report of 8 cases. *Ear Nose Throat J*. 2018;97(9):E6-12. <http://dx.doi.org/10.1177/014556131809700902>. PMID:30273434.
5. Skinner DG, Colvin RB, Vermillion CD, Pfister RC, Leadbetter WF. Diagnosis and management of renal cell carcinoma. A clinical and pathologic study of 309 cases. *Cancer*. 1971;28(5):1165-77. [http://dx.doi.org/10.1002/1097-0142\(1971\)28:5<1165::AID-CNCR2820280513>3.0.CO;2-G](http://dx.doi.org/10.1002/1097-0142(1971)28:5<1165::AID-CNCR2820280513>3.0.CO;2-G). PMID:5125665.
6. Petruzzelli G, Shook T, Campbell W, et al. Paranasal sinus metastases of renal cell carcinoma: a case report and comprehensive literature review. *Ann Clin Case Rep [Internet]*. 2019 [cited 2020 July 8];4:1642. Available from: <http://anncaserep.com/>
7. Gottlieb MD, Roland JT Jr. Paradoxical spread of renal cell carcinoma to the head and neck. *Laryngoscope*. 1998;108(9):1301-5. <http://dx.doi.org/10.1097/00005537-199809000-00007>. PMID:9738745.
8. McDougal WS, Wein AJ, Kavoussi LR, et al. *Campbell-walsh urology* 10<sup>th</sup> ed. Amsterdam: Elsevier; 2011. 667 p.
9. Duque-Fisher CS, Casiano R, Vélez-Hoyos A, Londoño-Bustamente AF. Metástasis a la región nasosinusal. *Acta Otorrinolaringol Esp*. 2009;60(6):428-31. <http://dx.doi.org/10.1016/j.otorri.2009.06.003>. PMID:19909719.

10. Thompson RH, Hill JR, Babayev Y, et al. Metastatic renal cell carcinoma risk according to tumor size. *J Urol*. 2009;182(1):41-5. <http://dx.doi.org/10.1016/j.juro.2009.02.128>. PMID:19450840.
11. Lee SM, Kim YM, Kim BM. Epistaxis as the first manifestation of silent renal cell carcinoma: A case report with relevant literature review. *Iran J Radiol*. 2016;13(1):e31208. <http://dx.doi.org/10.5812/iranradiol.31208>. PMID:27110343.
12. Skinnider BF, Folpe AL, Hennigar RA, et al. Distribution of cytokeratins and vimentin in adult renal neoplasms and normal renal tissue: potential utility of a cytokeratin antibody panel in the differential diagnosis of renal tumors. *Am J Surg Pathol*. 2005;29(6):747-54. <http://dx.doi.org/10.1097/01.pas.0000163362.78475.63>. PMID:15897741.
13. Barr ML, Jilaveanu LB, Camp RL, Adeniran AJ, Kluger HM, Shuch B. PAX-8 expression in renal tumours and distant sites: a useful marker of primary and metastatic renal cell carcinoma. *J Clin Pathol*. 2015;68(1):12-7. <http://dx.doi.org/10.1136/jclinpath-2014-202259>. PMID:25315900.

This study carried out at the All India Institute of Medical Sciences, Rishikesh, India.

**Authors' contributions:** The authors collectively contributed in drafting, manuscript preparation, editing and data analysis respectively. All authors proofread the final version and approved for publication

The authors retained informed consent signed by the patient authorizing the data publication.

**Conflict of interest:** The authors have no conflict of interest to declare.

**Financial support:** he authors declare that no financial support was received.

**Submitted on:** April 24<sup>th</sup>, 2020

**Accepted on:** July 8<sup>th</sup>, 2020

### Correspondence

Sanjeev Kishore

AIIMS Rishikesh, Department of Pathology

Second floor, Medical college block, AIIMS Rishikesh.

Veer Bhadra road, Rishikesh, Uttarakhand. 249203

Phone: 01352462977

[sanjeev.path@aiimsrishikesh.edu.in](mailto:sanjeev.path@aiimsrishikesh.edu.in)