



Autopsy and Case Reports

ISSN: 2236-1960

Hospital Universitário da Universidade de São Paulo

Leal, Matheus Coelho; Alexander, João Gabriel; Beber,
Eduardo Henrique; Baptista, Josemberg da Silva

The absence of piriformis muscle, combined muscular
fusion, and neurovascular variation in the gluteal region

Autopsy and Case Reports, vol. 11, e2020239, 2021

Hospital Universitário da Universidade de São Paulo

DOI: <https://doi.org/10.4322/acr.2020.239>

Available in: <https://www.redalyc.org/articulo.oa?id=576067146051>

- How to cite
- Complete issue
- More information about this article
- Journal's webpage in redalyc.org

UABM [redalyc.org](https://www.redalyc.org)

Scientific Information System Redalyc

Network of Scientific Journals from Latin America and the Caribbean, Spain and
Portugal

Project academic non-profit, developed under the open access initiative

The absence of piriformis muscle, combined muscular fusion, and neurovascular variation in the gluteal region

Matheus Coelho Leal¹ , João Gabriel Alexander¹ , Eduardo Henrique Beber¹ , Josemberg da Silva Baptista¹ 

How to cite: Leal MC, Alexander JG, Beber EH, Baptista JS. The absence of piriformis muscle, combined muscular fusion, and neuro-vascular variation in the gluteal region. *Autops Case Rep* [Internet]. 2021;11:e2020239. <https://doi.org/10.4322/acr.2020.239>

ABSTRACT

The gluteal region contains important neurovascular and muscular structures with diverse clinical and surgical implications. This paper aims to describe and discuss the clinical importance of a unique variation involving not only the piriformis, gluteus medius, gluteus minimus, obturator internus, and superior gemellus muscles, but also the superior gluteal neurovascular bundle, and sciatic nerve. A routine dissection of a right hemipelvis and its gluteal region of a male cadaver fixed in 10% formalin was performed. During dissection, it was observed a rare presentation of the absence of the piriformis muscle, associated with a tendon fusion between gluteus and obturator internus, and a fusion between gluteus minimus and superior gemellus muscles, along with an unusual topography with the sciatic nerve, which passed through these group of fused muscles. This rare variation stands out with clinical manifestations that are not fully established. Knowing this anatomy is essential to avoid surgical iatrogeny.

Keywords

Anatomic Variation; Anatomy; Buttocks; Muscle; Piriformis Muscle Syndrome.

INTRODUCTION

The gluteal region contains important neurovascular and muscular structures that may impose diverse clinical and surgical approaches. Many studies have described and classified the anatomical variations in this region regarding the piriformis muscle (PM), sciatic nerve (SN), gluteus maximus (Gmax), medius (Gmed) and minimus (Gmin) muscles, and the regional neurovasculature. The prevalence of PM and SN variation is 16.9% in cadavers and 16.2% in surgical cases.¹ The main reported findings are related to muscle fusions and the topography of the SN, which lead to clinical and surgical debate, especially on the piriformis syndrome (PS).²⁻⁴

Over the years, these variations have been classified and distributed into different groups. Beaton and Anson², in 1937, classically described the relationship between PM and SN into 6 types. More recently, Windisch et al.³ developed two ways to classify the PM presentation: three types depending on its morphology, and in four types depending on its fusion and different insertion areas.

In a routine dissection, we have found an unusual topography of the gluteal region with combined variations. In this paper, we aim to describe this unique variation and discuss the clinical implications, highlighting the need to recognize the possibility

¹ Universidade Federal do Espírito Santo (Ufes), Departamento de Morfologia, Laboratório de Estudo em Morfologia Aplicada (LEMA), Vitória, ES, Brasil

of such variations during diagnosis and therapeutic approach.

CASE REPORT

The routine dissection of a right hemipelvis and its gluteal region of a male cadaver with approximately 35-50 years of age, fixed in 10% formalin, was performed at the Laboratório de Estudos em Morfologia Aplicada (LEMA) of our institution. The body was donated by the Coroner's Department of Espírito Santo State, according to the law 8.501/1992. The limb was previously disarticulated from the body and in the spine and the midline of the pelvis. The dissection was conducted from superficial to deep planes. Firstly, the skin and subcutaneous tissue were removed; the Gmax muscle was exposed. Secondly, a perpendicular section of the Gmax muscle fibers was made to expose the neurovascular structures and deep muscles. At the end of that procedure, we faced an unusual topography of

the region. Thus, meticulous dissection was carried out to study the region with photographic documentation. To determine the anatomy variation, an additional perpendicular section was performed in the Gmed fibers, the pelvic floor and organs were dissected, and registration was made to present as results.

AUTOPSY FINDINGS

The Gmax exhibited a usual aspect (Figure 1A). After his section and bending, we noticed the absence of a distinct PM. The Gmed was identified extending his attach inferiorly, in the lateral crest and margin of the sacrum beyond its usual extension. The superior gluteal vessels and nerve (SGVN) were seen passing through the Gmed and its extension to reach the Gmax. In this path, the SGVN seems to be fastened by a "ring-like" condensed connective tissue in the Gmed fascia (Figure 1B).

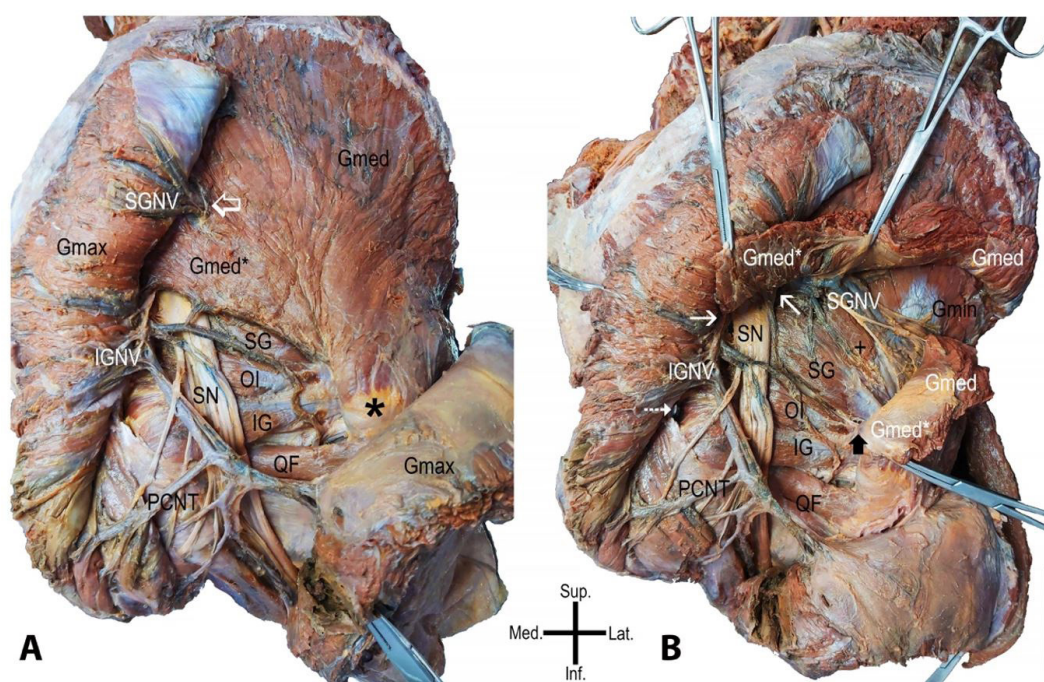

Figure 1. Photographs of the case. Gluteus maximus muscle is sectioned in **A**, and the gluteus medius muscle is sectioned in **B** – gluteus maximus muscle (Gmax); gluteus medius muscle (Gmed); extension part of the gluteus medius muscle (Gmed*); inferior gluteal neurovascular structures (IGNV); superior neurovascular gluteal structures (SGNV); superior gemellus muscle (SG); obturator internus muscle (OI); inferior gemellus muscle (IG); quadratus femoris muscle (QF); sciatica nerve (SN); posterior cutaneous nerve of the thigh (PCNT); gluteus minimum muscle (Gmin); fusion point between superior gemellus muscle and Gmin (+). The empty white arrow indicates the "ring-like" condensed connective tissue in the gluteus medius muscle. The asterisk refers to the greater trochanter. The thin white arrow indicates the greater sciatica foramen. The dotted white arrow points out the lesser sciatica foramen. The black arrow indicates the tendon fusion between Gmed* and obturator internus muscle. Scale bar 5cm.

The SN and inferior gluteal vessels and nerve (IGVN) were identified after crossing the inferior margin of the Gmed extending part. Both the neurovascular structures were visualized running through the greater sciatic foramen and with regular distribution in the gluteal region. At this moment, the triceps coxae muscles and the quadratus femoris muscle shows usual characteristics (Figure 1B).

After sectioning the Gmed and its extension, we observed that his extended part attached with obturator internus muscle tendon (OI), no muscle was seen passing through the greater sciatic foramina, and the Gmin was fused with superior gemellus muscle (SG) (Figure 1B). The SN was found passing between the extending and overlapping parts of the Gmed and the muscle fusion between SG and Gmin, deep to the IGVN, and with the posterior cutaneous nerve of the thigh.

To ensure the PM variation, his proximal fixation was investigated in the inner face of the pelvis: pelvic floor fascia, organs, and neurovascular structures of the region were removed. The coccygeus muscle and the proximal insertion of the obturator internus muscles were visualized; however, no muscle insertion was found in the anterior surface of the sacrum.

In summary, we found an abnormal extension of the Gmed, an absence of a muscle passing through the greater sciatic foramen, a tendon fusion between the Gmed extended part and the OI, a muscle fusion between SG and Gmin, a variation in the neurovascular topography and the absence of a distinct PM. Thus, we decided to document the case with photographs and review the literature to discuss it.

DISCUSSION

Considering the well-established studies describing the topography between PM and SN,^{2,5-7} and the modern ones describing detailed morphology of PM,^{3,4,8} the present case does not match their classification and description, which allows us to infer that it is unique. Although the extension part of the Gmed could be compared to what occurs in *Babirusas* (deer-pigs), which can observe a complete fusion between Gmed and PM,⁹ the origin of PM in the anterior surface of the sacrum is a well-established feature in hominoids,¹⁰ which lead us to define that it is a PM absence case.

Even though the absence of PM has been previously described - one case by Macalister⁷ and one case by Brenner et al.,⁴ with another doubtful reference of 2 cases in 6 specimens by Brenner et al.,⁴ Duda et al.¹¹, Nicholson et al.¹² - in this case, when associating the absence of PM with the muscles fusions - we observe that such combination was not described in the literature. For example, Windisch et al.³ described the absence of PM associated with the absence of the inferior gemellus muscle, while SG was fused to OI.

Muscular fusions in the human gluteal region have been reported in the literature; Nicholson et al.¹² documented fusions between OI and other tendons are common; Windisch et al.³ described as type 3 of their classification the merge between PM, Gmed, and OI. Regarding Gmin and SG, their fusion is also well established.¹² Nevertheless, to the author's knowledge, there is no description in the English language, a case that gathered the absence of PM, the tendon fusion between Gmed and OI, and the muscular fusion between SG and Gmin. On the functional behalf, those muscle fusion do not affect the hip range of motion in a health situation or an eventual muscle variation finding.³

Such variations can be justified through embryonic development. We believe that in our case, the close contact of the mesenchymal cells (ventral and dorsal) during the condensation (4th to 8th weeks of gestation) led to a union of their fibers or tendons.³

The anatomical variation in the topography of the PM and SN is among the causes of primary piriformis syndrome (PS). Although in the present specimen, we could not define the Gmed and Gmin extension as PM, the anomalous path of the SN through those structures had to be considered in cases where the patient has undetermined gluteal pain extended to the posterior part of the thigh.^{3,13}

The ultrasound (US) and magnetic resonance imaging (MRI) are the main imaging diagnosis applied to the gluteal region, especially for invasive procedures. The US usually serves as a guide to invasive procedures in the deep gluteal region, like nerve blocks and posteriors surgical approaches.⁴ A routine MRI exhibits 12-20% of PM and SN variation, corroborating with the prevalence published in the meta-analysis by Smoll,¹ and seems to be useful in optimal treatment planning.^{13,14}

The knowledge of variations in the gluteal region has several clinical applications: hip trauma, PS, hip arthroplasty, buttocks reshaping, and anesthesia. In all of those, it needs to consider the possibility of overstretching the nerve in the entrapped areas causing or worsening symptoms, even leading to permanent nerve damage.¹⁵ Considering the high presence of variation in this region, clinicians and surgeons should be aware of the potential complications of medical or surgical interventions. Even though the prevalence of the piriformis variation in PS patients is not significantly different from the normal population - suggesting that this variation may not be as important in the pathogenesis of PS - a combined neurovascular and muscle variation, especially the presence of another PM tendon located inferiorly or deeply to the former, raises the need for attention in procedures in this area.^{1,15,16}

CONCLUSION

In conclusion, knowing the anatomy of the region and its variations is essential for a successful approach, good prognosis, and avoid possible iatrogeny. Thus, the unique variation presented in this article stands out, with clinical and surgical implications that were not fully established.

ACKNOWLEDGEMENTS

The authors greatly appreciate the technicians of the Departamento de Morfologia (Universidade Federal do Espírito Santo) for their assistance with the materials. We acknowledge and thank the anonymous individual who generously donated his body so that this study could be carried out.

REFERENCES

1. Smoll NR. Variations of the piriformis and sciatic nerve with clinical consequence: a review. *Clin Anat*. 2010;23(1):8-17. <http://dx.doi.org/10.1002/ca.20893>. PMID:19998490.
2. Beaton LE, Anson BJ. The relation of the sciatic nerve and of its subdivisions to the piriformis muscle. *Anat Rec*. 1937;70(1):1-5. <http://dx.doi.org/10.1002/ar.1090700102>.
3. Windisch G, Braun EM, Anderhuber F. Piriformis muscle: clinical anatomy and consideration of the piriformis syndrome. *Surg Radiol Anat*. 2007;29(1):37-45. <http://dx.doi.org/10.1007/s00276-006-0169-x>. PMID:17216293.
4. Brenner E, Tripoli M, Scavo E, Cordova A. Case report: absence of the right piriformis muscle in a woman. *Surg Radiol Anat*. 2019;41(7):845-8. <http://dx.doi.org/10.1007/s00276-018-02176-6>. PMID:30758526.
5. Frazer JE. The insertion of the pyiformis and obturator internus, and formation of the posterior circular capsular fibres and upper retinaculum of weitzbrecht. *J Anat Physiol*. 1904;38(Pt 2):170-85. PMID:17232598.
6. Knott J. Muscular anomalies, including those of the diaphragm, and subdiaphragmatic if the human body. *Proc R Ir Acad*. 1883;3:627-41.
7. Macalister A. Additional observations on the muscular anomalies in human anatomy. (Third Series) with a Catalogue of the Principal Muscular Variations Hitherto Publisher. *Trans Roy Irish Acad Sci*. 1875;25:1-134.
8. Chang C, Jeno SH, Varacallo M. Anatomy, bony pelvis and lower limb, piriformis muscle. In: *StatPearls*. StatPearls [Internet] [Internet]. Treasure Island (FL): StatPearls Publishing; 2020 [cited 2020 Jul 1]. Available from: <http://www.ncbi.nlm.nih.gov/books/NBK519497/>
9. Macdonald AA, Kneepkens AFLM. Descriptive and comparative myology of the hindlimb of the babirusa (*Babirusa babirusa* L. 1758). *Anat Histol Embryol*. 1995;24(3):197-207. <http://dx.doi.org/10.1111/j.1439-0264.1995.tb00035.x>. PMID:8546328.
10. Ferrero EM, Pastor JF, Fernandez FP, Cachorro MB, Diogo R, Wood B. Comparative anatomy of the lower limb muscles of hominoids: attachments, relative weights, innervation and functional morphology. In: Hughes EF, Hill ME. *Primates: classification, evolution and behaviour*. Hauppauge: Nova Science Publishers; 2012. p. 1-70.
11. Duda GN, Brand D, Freitag S, Lierse W, Schneider E. Variability of femoral muscle attachments. *J Biomech*. 1996;29(9):1185-90. [http://dx.doi.org/10.1016/0021-9290\(96\)00025-5](http://dx.doi.org/10.1016/0021-9290(96)00025-5). PMID:8872275.
12. Nicholson H, Woodley S, Flack N. Gluteal muscles and lateral rotators of the hip. In: Tubbs RS, Shoja MM, Loukas M, editors. *Bergman's comprehensive encyclopedia of human anatomic variation*. Hoboken: John Wiley & Sons, Ltd; 2016. p. 386-409. <http://dx.doi.org/10.1002/9781118430309.ch39>.
13. Caetano AP, Seeger LL. A rare anatomical variant of unilateral piriformis muscle agenesis: a case report. *Cureus [Internet]*. 2019; [cited 2020 Oct 20];11(6):e4887. Available from: <https://www.cureus.com/articles/20622-a-rare-anatomical-variant-of-unilateral-piriformis-muscle-agenesis-a-case-report>

14. Varenika V, Lutz AM, Beaulieu CF, Bucknor MD. Detection and prevalence of variant sciatic nerve anatomy in relation to the piriformis muscle on MRI. *Skeletal Radiol.* 2017;46(6):751-7. <http://dx.doi.org/10.1007/s00256-017-2597-6>. PMID:28280851.
15. Pokorný D, Jahoda D, Veigl D, Pinskerová V, Sosna A. Topographic variations of the relationship of the sciatic nerve and the piriformis muscle and its relevance to palsy after total hip arthroplasty. *Surg Radiol Anat.* 2006;28(1):88-91. <http://dx.doi.org/10.1007/s00276-005-0056-x>. PMID:16311716.
16. Natsis K, Totlis T, Konstantinidis GA, Paraskevas G, Piagkou M, Koebeke J. Anatomical variations between the sciatic nerve and the piriformis muscle: a contribution to surgical anatomy in piriformis syndrome. *Surg Radiol Anat.* 2014;36(3):273-80. <http://dx.doi.org/10.1007/s00276-013-1180-7>. PMID:23900507.

This work was carried out at the Laboratory of Applied Morphology (LEMA), Universidade Federal do Espírito Santo, Brazil.

Authors' contributions: All authors contributed to the study conception, design, and approved the final manuscript. MCL performed material preparation, dissection and wrote the first draft of the manuscript. EHB and JSB carry out the data collection, data interpretation, and supervised the work. JGA reviewed the literature, contributed to data analysis and wrote the manuscript.

Ethics statement: The body was donated by the Coroner's Office from the Civil Police at Espírito Santo, as "unclaimed cadaver" without any other specifications (age, family name). The donation is regular by the law 8.501/1992 – Brasil. Thus, we can suppose an age range based on the physical characteristic of the body, as mentioned in the text. We add some of these arguments in the text. In the FAQ of the Committee for Human Research (approved meeting in 2008) and National Statement on Ethical Conduct in Human Research (updated in 2018) was stated that case reports do not always require approval from the ethics committee, and establish waiving conditions for consent, which we believe that is the present case. The statement: The cadaver used in this study belongs to the collection of the Department of Morphology of the Federal University of Espírito Santo, and the study was authorized by the Department-in-chief and associate professor.

Conflict of interest: The authors declare that they have no conflict of interest.

Financial support: The authors declare no financial support

Submitted on: September 3rd, 2020

Accepted on: October 24th, 2020

Correspondence

Josemberg da Silva Baptista

Universidade Federal do Espírito Santo (Ufes), Laboratório de Estudo em Morfologia Aplicada (LEMA)

Av. Marechal Campos, 1468, Maruípe, CEP 29043-900, Vitória, ES, Brasil

Phone: +55 (27) 3335-7358

josemberg.baptista@ufes.br