



Autopsy and Case Reports

ISSN: 2236-1960

Hospital Universitário da Universidade de São Paulo

Santos, Joana dos; Cabrebra, Rafael; Neves, Beatriz; Silva, Eduardo; Polónia, António

Squamous cell carcinoma with sarcomatous transformation of the penis

Autopsy and Case Reports, vol. 11, e2021303, 2021

Hospital Universitário da Universidade de São Paulo

DOI: <https://doi.org/10.4322/acr.2021.303>

Available in: <https://www.redalyc.org/articulo.oa?id=576067146085>

- How to cite
- Complete issue
- More information about this article
- Journal's webpage in [redalyc.org](https://www.redalyc.org)

The Redalyc logo consists of the word "redalyc" in a lowercase, sans-serif font, with a red stylized graphic element resembling a lowercase 'r' or a flame to its right.

Scientific Information System Redalyc

Network of Scientific Journals from Latin America and the Caribbean, Spain and Portugal

Project academic non-profit, developed under the open access initiative

## Squamous cell carcinoma with sarcomatous transformation of the penis

Joana dos Santos<sup>1</sup> , Rafael Cabrebra<sup>2</sup> , Beatriz Neves<sup>3,4</sup> ,  
Eduardo Silva<sup>5</sup> , António Polónia<sup>3,4</sup> 

How to cite: Dos Santos J, Cabrebra R, Neves B, Silva E, Polónia A. Squamous cell carcinoma with sarcomatous transformation of the penis. *Autops Case Rep* [Internet]. 2021;11:e2021303. <https://doi.org/10.4322/acr.2021.303>

### ABSTRACT

Malignant tumors of the penis are rare, most of them being squamous cell carcinomas (SCCs). We report the case of a 75-year-old man with a large penile mass submitted to partial penectomy. The specimen showed an exophytic mass involving the glans, coronal sulcus, and prepuce. Microscopic examination showed a carcinoma with two distinct areas: a mixed SCC and a sarcomatoid carcinoma. The SCC component had areas of verrucous carcinoma and areas of classical invasive SCC. The tumor cells expressed p63 with the absence of p16 expression. Vimentin and p53 were positive in the sarcomatous component. The morphology and immunohistochemistry were compatible with mixed SCC (verrucous hybrid-sarcomatoid carcinoma). Additionally, the tumor cells also expressed 3 different clones of PDL1 (22C3, SP263, and SP142). Two months later, the patient presented local recurrence with multiple lymph nodes and lung metastases, dying 7 weeks later. Mixed tumors represent diagnostic challenges. The correct identification of adverse prognostic factors can be the first step to implement the treatment with a higher probability of success.

### Keywords

squamous cell carcinoma; verrucous carcinoma; sarcomatoid carcinoma; penile neoplasms

### INTRODUCTION

Malignant tumors of the penis are rare, although incidence rates are variable amongst different countries, probably related to environmental factors such as socioeconomic deprivation, poor hygiene, phimosis, lichen sclerosus, and human papillomavirus (HPV) infection.<sup>1,2,3</sup>

Most penile cancers are squamous cell carcinomas (SCCs) arising in the glans, foreskin, and coronal

sulcus, in this order of frequency. It usually presents as an exophytic mass or a non-ulcerated lesion, mainly affecting patients in their fifth and sixth decade of life.<sup>1,2</sup> There are several subtypes of penile SCC which are important to recognize since they have different clinical, morphological, and prognostic features.<sup>2,4</sup> The verrucous, papillary, and warty, usual and mixed are low-risk morphological variants. On the contrary,

<sup>1</sup> Unidade Local de Saúde de Matosinhos (ULSM), Department of Pathology, Matosinhos, Porto, Portugal

<sup>2</sup> Instituto Português de Oncologia de Lisboa (IPO Lisboa), Department of Pathology, Lisboa, Lisboa, Portugal

<sup>3</sup> Universidade do Porto (U. Porto), Institute of Molecular Pathology and Immunology (IPATIMUP), Ipatimup Diagnostics, Porto, Porto, Portugal

<sup>4</sup> Instituto de Investigação e Inovação em Saúde (I3S), University of Porto, Porto, Porto, Portugal

<sup>5</sup> Instituto Português de Oncologia de Lisboa (IPO Lisboa), Department of Urology, Lisboa, Lisboa, Portugal



sarcomatoid, basaloid, and adenosquamous are considered high-risk.<sup>2,4</sup>

These subtypes are also divided by two pathogenic pathways: one is related to high-risk HPV, and the other has non-HPV-related pathogenesis.<sup>1,2</sup>

For that reason, WHO subclassification of SCCs is based on the relation with HPV infection and clinicopathological features. Furthermore, the non-HPV-related tumors can be divided into two groups: one with TP53 mutation (usually aggressive) and another with high chromosomal instability.<sup>2</sup>

A minority of these tumors can show a mixed pattern. The most frequent association is of warty and basaloid tumors.<sup>2,4</sup>

Penile cancer demands aggressive treatment with partial/total penectomy.<sup>6</sup> The most important prognostic factors are the clinical stage, histological subtype and grade, pattern of invasion, peri-neural/vascular invasion and lymph node metastasis. Most recurrences develop in the first five years after surgery.<sup>7,8</sup>

## CASE REPORT

A 75-year-old man underwent partial penectomy as a consequence of a large penile mass. Grossly, an exophytic and gray mass with 9.0x8.2x7.5cm was identified, involving the glans. The cut surface was gray and white with congestive areas (Figure 1).

On the microscopic examination, the lesion showed two distinct areas. One area showed papillomatosis, with papillae of variable length without prominent fibrovascular cores. This component was well-differentiated, with cells showing bland, small, and round nuclei. The cells did not show koilocytosis. There was extensive hyperparakeratosis and acanthosis. The tumor front was regular, broad, and pushing with a small focus of invasion (usual SCC type), consistent with verrucous hybrid carcinoma (Figure 2).

The other component was composed of atypical spindle cells arranged in vascularized bundles, mostly discohesive (Figure 3). These cells had enlarged and pleomorphic nuclei with conspicuous nucleoli and amphophilic cytoplasm. Mitoses were frequent, sometimes atypical, as well as areas of necrosis. The lymphovascular invasion was observed without perineural invasion. An inflammatory infiltrate with polymorphonuclear leukocytes and lymphocytes was also observed within the tumor. There was no mesenchymal differentiation. The morphologic features were consistent with a penile mixed SCC (verrucous hybrid-sarcomatoid carcinoma). The tumor compromised the cavernosum and spongiosum corpus. Surgical margins were free from tumor.

Immunohistochemistry staining showed a strong expression of p63 with the absence of p16 expression in both components. Vimentin and p53 were positive only in the sarcomatous component as well as loss of E-cadherin expression (Figure 4).

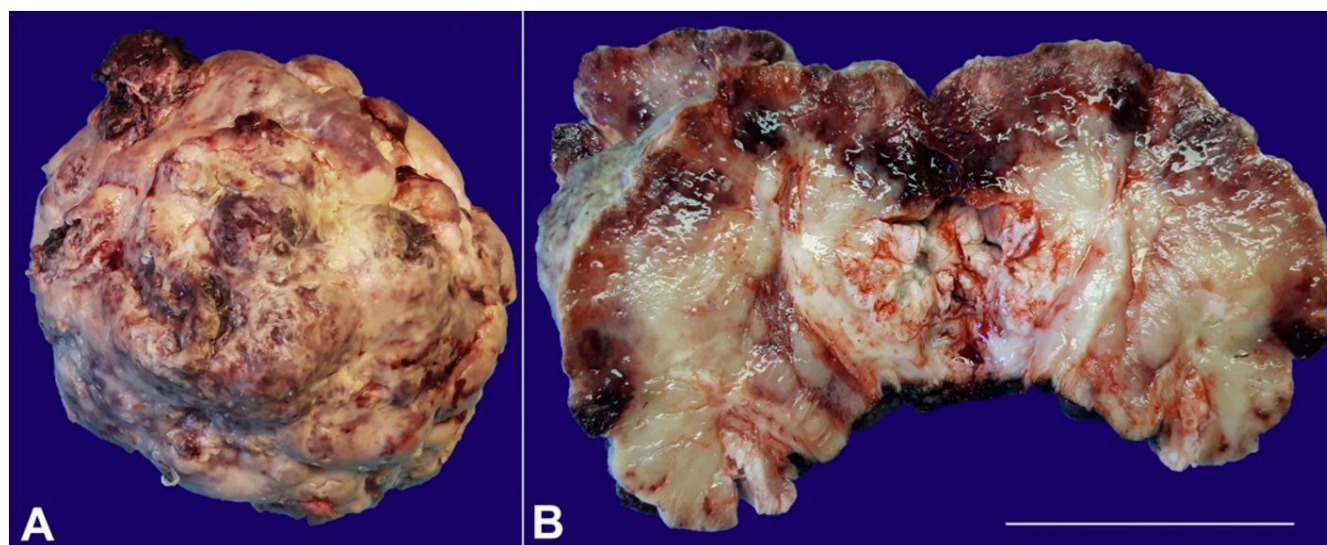

**Figure 1.** **A** – Macroscopic feature of the partial penectomy showing a large exophytic mass with an irregular surface; **B** – Macroscopic cross-section of the partial penectomy showing a gray, white and congestive tissue. Scale bar = 70mm.

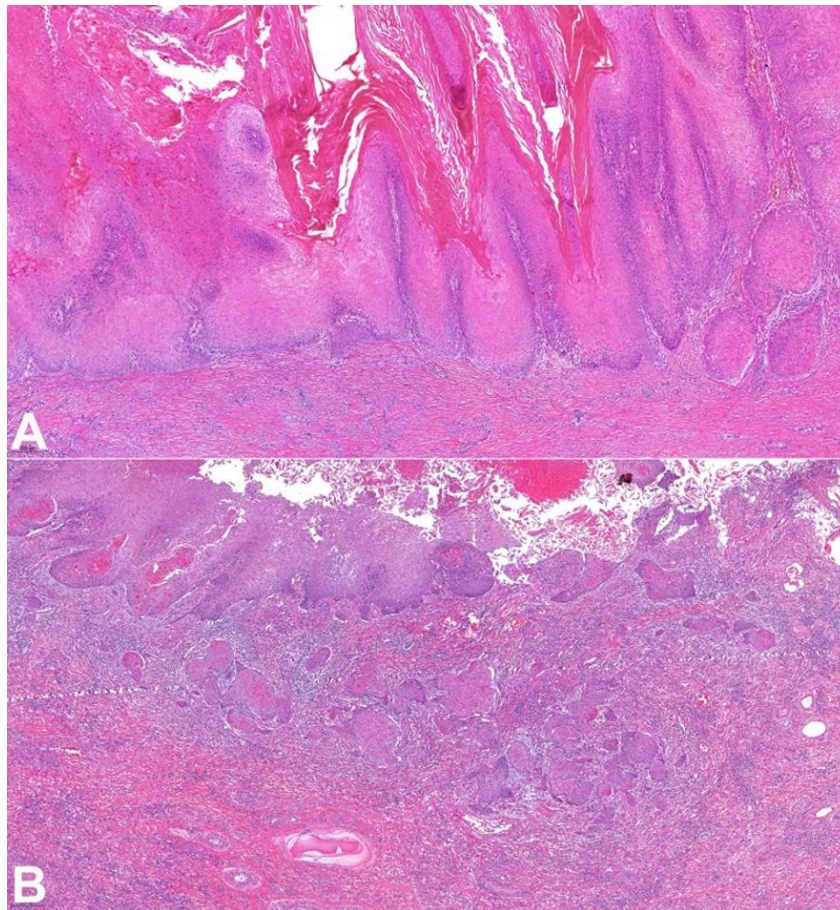

**Figure 2.** Photomicrographs of the tumor. **A** – Pure verrucous carcinoma component (HE 100x); **B** - Focus of usual invasive squamous cell carcinoma (verrucous hybrid carcinoma) (HE 100x)

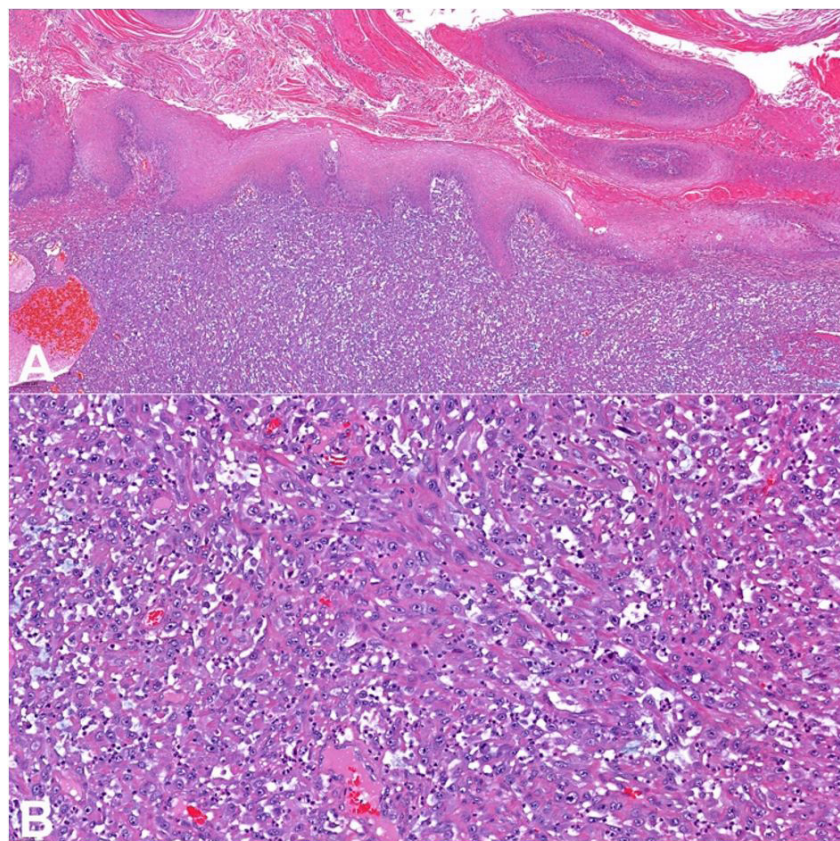

**Figure 3.** Photomicrographs of the tumor. **A** – Sarcomatous component adjacent to verrucous carcinoma (HE 100x); **B** – Sarcomatous component (HE 200x).

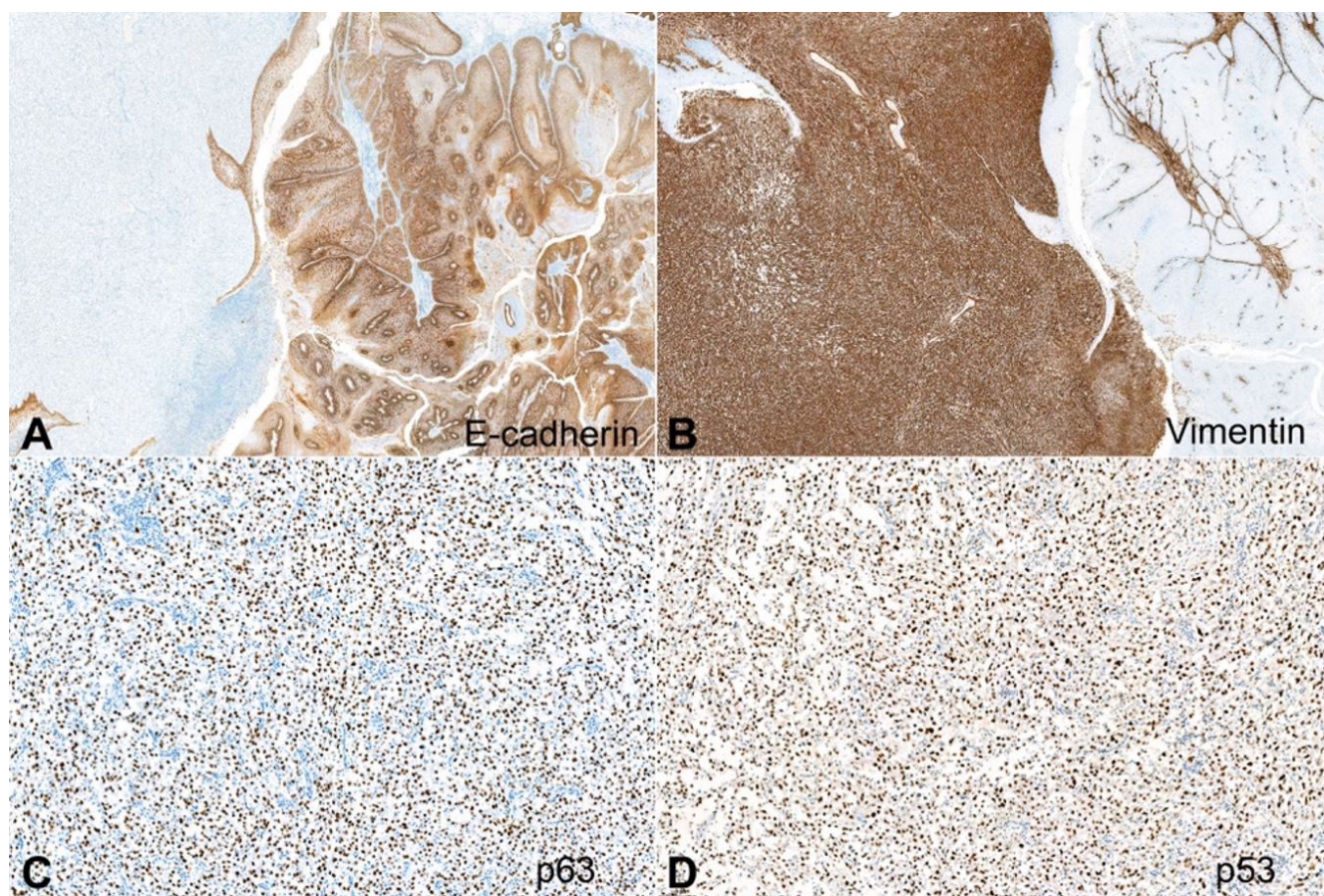

**Figure 4.** Photomicrographs of the tumor. **A** – Positive E-cadherin expression in the verrucous carcinoma component (right) and negative in the sarcomatous component (left) (100x); **B** – Positive vimentin expression in the sarcomatous component (100x); **C** – Positive p63 expression in the sarcomatous component (100x); **D** – Positive p53 expression in the sarcomatous component (100x).

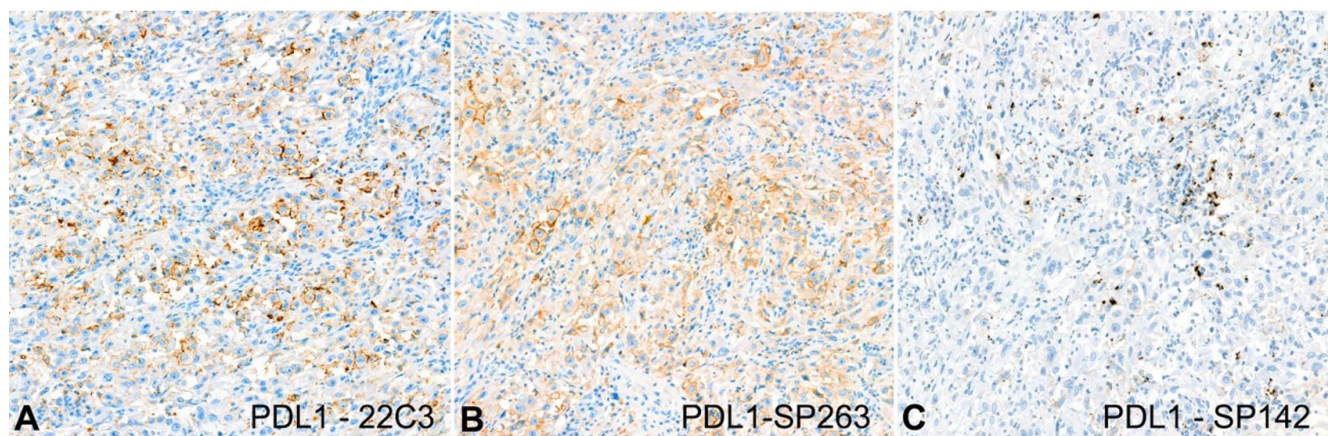

**Figure 5.** Photomicrographs of the tumor. PDL1 expression **A** – Positive expression for 22C3 (200x); **B** – Positive expression for SP263 (200x); **C** – Positive expression for SP142 (200x).

Additionally, we evaluated the expression of PD-L1 with 3 different clones of antibodies (22C3, SP263, and SP142). The combined positive score (CPS) was 30% and 15% for the 22C3 and SP263 clones, respectively, and the inflammatory score (IC)

was 5% for the SP142 clone (Figure 5). There was no pan-TRK staining in either component.

Two months later, the patient was admitted with sepsis and a voluminous lesion on the remaining penis. Imaging studies showed multiple nodules in the

lungs as well as lymphadenopathies in the inguinal, mediastinal, and iliac regions. Total penectomy with perineal urethrostomy was performed one month later. The gross examination of the remaining penectomy revealed a mass with extensive necrosis and involvement of corpus cavernosum. Histologically, a sarcomatoid squamous cell carcinoma was observed with vascular and perineural invasion, and involvement of surgical margins. The patient died 21 days after the total penectomy.

## DISCUSSION

Mixed carcinomas are defined by the presence of two or more variants of SCC in the same tumor, generally affecting older patients in the seventh decade of life.<sup>2</sup>

Verrucous carcinoma is a rare tumor. HPV is usually absent, and koilocytosis is not present.<sup>1</sup> Microscopically, verrucous carcinoma is well-differentiated, showing minimal atypia, papillomatosis, hyperkeratosis, acanthosis, and a broad-based interface between the tumor and stroma.<sup>1</sup> There may be a dense lymphocytic infiltrate in the stroma. Squamous hyperplasia, differentiated penile intraepithelial neoplasia, and lichen sclerosus are frequently found at the lesion's periphery.<sup>1-5</sup> Verrucous carcinomas may be associated with other variants, most frequently with usual SCC, as well as the sarcomatoid variant, especially after radiation therapy.<sup>1</sup> In this case, there was no previous exposure to radiation therapy. Verrucous carcinomas require thorough sectioning to exclude foci of higher-grade SCC since these components will drive the patient's prognosis.<sup>5</sup>

On the other hand, sarcomatoid SCC is an aggressive, rare, and non-HPV-related neoplasm composed predominantly of spindled cells, sometimes with heterologous focal elements (muscle, bone, or cartilage). Regional metastases are very frequent, and this tumor is associated with high mortality.<sup>1,5</sup>

Regarding immunotherapy, recent studies have found the expression of PD-L1 in 40% of the penile SCC. This finding shows a potential therapeutic advantage since there is evidence that the use of anti-PD-1/PD-L1 agents may be beneficial in metastatic penile SCC treatment. However, further investigation is needed to clarify this therapeutic potential.<sup>5,9,10,11</sup>

First-generation TRK inhibitors show high response rates in NTRK fusion-positive cancers regardless of tumor histology, although there are no studies regarding penile SCC specifically.<sup>12</sup>

The epithelial–mesenchymal transition (EMT) is associated with aggressive penile SCC subtypes, but not with the presence of HPV. During this process, the epithelial cells lose membranous E-cadherin and gain vimentin expression.<sup>13,14</sup> Therefore, vimentin and E-cadherin could be used as prognostic markers. HPV infection is also associated with loss of membranous E-cadherin.<sup>13-16</sup>

Our case presented two opposing elements, an extremely well-differentiated carcinoma, and a sarcomatous component. Despite the adequate surgical margins obtained in the initial partial penectomy specimen, the vascular invasions as well as cavernosum and spongiosum corpora invasion, loss of E-cadherin expression, vimentin, and p53 positivity in the sarcomatous component was indicative of an aggressive tumor, which is associated with high-risk of nodal and distant metastasis as well as high-rate mortality.<sup>4,5,17</sup> The sarcomatous component was responsible for the clinical behavior of the disease, as shown by the exclusive presence of this component in the recurrence.

## CONCLUSION

Mixed tumors represent a diagnostic challenge since it may be difficult to identify the coexistence of more than one histological pattern. Importantly, proper tumor sampling and strict morphological criteria should aid in the histologic evaluation. The identification of adverse prognostic factors should be the basis for an aggressive initial therapy to prevent recurrence.<sup>5,6</sup>

## REFERENCES

1. Calonje JE, Brenn T, Lazar A, Billings S. McKee's Pathology of the Skin. 5th ed. London: Elsevier; 2019.
2. Moch H, Humphrey PA, Ulbright TM, Reuter VE. WHO Classification of tumors of the urinary system and male genital organs. 4th ed. Lyon: International Agency for Research on Cancer; 2016.
3. Dillner J, Krogh G, Horenblas S, Meijer CJ. Etiology of squamous cell carcinoma of the penis. *Scand J Urol*

- Nephrol Suppl. 2000;34(205):189-93. <http://dx.doi.org/10.1080/00365590050509913>. PMID:11144896.
4. Bovolim G, Costa WH, Guimaraes GC, Soares FA, Cunha IW. Mixed papillary-sarcomatoid carcinoma of the penis: report of an aggressive subtype. *Virchows Arch*. 2017;471(6):815-8. <http://dx.doi.org/10.1007/s00428-017-2191-2>. PMID:28689224.
  5. Chaux A, Reuter V, Lezcano C, Velazquez EF, Torres J, Cubilla AL. Comparison of morphologic features and outcome of resected recurrent and nonrecurrent squamous cell carcinoma of the penis: a study of 81 cases. *Am J Surg Pathol*. 2009;33(9):1299-306. <http://dx.doi.org/10.1097/PAS.0b013e3181a418ae>. PMID:19471153.
  6. Deem S, Keane T, Bhavsar R, El-Zawahary A, Savage S. Contemporary diagnosis and management of squamous cell carcinoma (SCC) of the penis. *BJU Int*. 2011;108(9):1378-92. <http://dx.doi.org/10.1111/j.1464-410X.2011.10647.x>. PMID:22023060.
  7. Olesen TB, Sand FL, Rasmussen CL, et al. Prevalence of human papillomavirus DNA and p16INK4a in penile cancer and penile intraepithelial neoplasia: a systematic review and meta-analysis. *Lancet Oncol*. 2019;20(1):145-58. [http://dx.doi.org/10.1016/S1470-2045\(18\)30682-X](http://dx.doi.org/10.1016/S1470-2045(18)30682-X). PMID:30573285.
  8. Morse DC, Tschen JA, Silapunt S. A rare variant of penile squamous cell carcinoma in a man with Paraplegia. *Cureus*. 2018;10(9):e3244. <http://dx.doi.org/10.7759/cureus.3244>. PMID:30416897.
  9. Hui G, Ghafouri SN, Shen J, Liu S, Drakaki A. Treating penile cancer in the immunotherapy and targeted therapy era. *Case Rep Oncol Med*. 2019;2019:8349793. <http://dx.doi.org/10.1155/2019/8349793>. PMID:31019822.
  10. Cocks M, Taheri D, Ball MW, et al. Immune-checkpoint status in penile squamous cell carcinoma: a North American cohort. *Hum Pathol*. 2017;59:55-61. <http://dx.doi.org/10.1016/j.humpath.2016.09.003>. PMID:27663086.
  11. Trafalis DT, Alifieris CE, Kalantzis A, Verigos KE, Vergadis C, Sauvage S. evidence for efficacy of treatment with the Anti-PD-1 Mab Nivolumab in radiation and multichemorefractory advanced penile squamous cell carcinoma. *J Immunother*. 2018;41(6):300-5. <http://dx.doi.org/10.1097/CJI.0000000000000221>. PMID:29642086.
  12. Cocco E, Scaltriti M, Drilon A. NTRK fusion-positive cancers and TRK inhibitor therapy. *Nat Rev Clin Oncol*. 2018;15(12):731-47. <http://dx.doi.org/10.1038/s41571-018-0113-0>. PMID:30333516.
  13. Masferrer E, Ferrándiz-Pulido C, Masferrer-Niubò M, et al. Epithelial-to-mesenchymal transition in penile squamous cell carcinoma. *J Urol*. 2015;193(2):699-705. <http://dx.doi.org/10.1016/j.juro.2014.07.083>. PMID:25063494.
  14. May M, Brookman-May S, Burger M, et al. A switch from epithelial to mesenchymal properties correlates with lymphovascular invasion in squamous cell carcinoma of the penis. *Pathol Res Pract*. 2015;211(9):641-5. <http://dx.doi.org/10.1016/j.prp.2015.05.007>. PMID:26092595.
  15. Cunha IW, Souza MJL, Costa WH, et al. Epithelial-mesenchymal transition (EMT) phenotype at invasion front of squamous cell carcinoma of the penis influences oncological outcomes. *Urol Oncol*. 2016;34(10):433.e19-26. <http://dx.doi.org/10.1016/j.urolonc.2016.05.015>. PMID:27381894.
  16. Campos RSM, Lopes A, Guimarães GC, Carvalho AL, Soares FA. E-cadherin, MMP-2, and MMP-9 as prognostic markers in penile cancer: analysis of 125 patients. *Urology*. 2006;67(4):797-802. <http://dx.doi.org/10.1016/j.urology.2005.10.026>. PMID:16566971.
  17. Guimarães GC, Cunha IW, Soares FA, et al. Penile squamous cell carcinoma clinicopathological features, nodal metastasis and outcome in 333 cases. *J Urol*. 2009;182(2):528-34. <http://dx.doi.org/10.1016/j.juro.2009.04.028>. PMID:19524964.

This study was carried out at the Institute of Molecular Pathology and Immunology, Department of Pathology, Ipatimup Diagnosis. Porto, Portugal

**Authors' contributions:** Joana dos Santos was responsible for reviewing the literature and writing the paper. Rafael Cabreira was responsible for pathological diagnosis. Beatriz Neves was responsible for the immunohistochemical analysis. Eduardo Silva contributed with clinical data. António Polónia was responsible for the pathological diagnosis and supervised all the work.

**Ethics Statement:** This study has been performed according to the national regulative law for the handling of biological specimens from tumor banks, being the samples exclusively available for research purposes in retrospective studies, and under the international Helsinki declaration. Ethical approval and informed consent were not required for this study.

**Conflict of interest:** The authors have no conflict of interest to declare.

**Financial support:** The authors declare that no financial support was received.

**Submitted on:** May 1<sup>st</sup>, 2021

**Accepted on:** June 5<sup>th</sup>, 2021

**Correspondence**

Joana dos Santos

Unidade Local de Saúde de Matosinhos (ULSM), Department of Pathology

Rua Dr. Eduardo Torres 4464-513, Matosinhos, Porto, Portugal

Phone: +351 912809644

joanasofiasantos@gmail.com