



Autopsy and Case Reports

ISSN: 2236-1960

Hospital Universitário da Universidade de São Paulo

Basinger, Janet Marie; Tucci, Jonathan; Kapp, Meghan Elizabeth  
A fatal case of metastatic gastric adenocarcinoma mimicking cirrhosis  
Autopsy and Case Reports, vol. 11, e2021325, 2021  
Hospital Universitário da Universidade de São Paulo

DOI: <https://doi.org/10.4322/acr.2021.325>

Available in: <https://www.redalyc.org/articulo.oa?id=576067146111>

- How to cite
- Complete issue
- More information about this article
- Journal's webpage in redalyc.org

UABM [redalyc.org](https://www.redalyc.org)

Scientific Information System Redalyc

Network of Scientific Journals from Latin America and the Caribbean, Spain and Portugal

Project academic non-profit, developed under the open access initiative

## A fatal case of metastatic gastric adenocarcinoma mimicking cirrhosis

Janet Marie Basinger<sup>1</sup> , Jonathan Tucci<sup>1</sup> , Meghan Elizabeth Kapp<sup>1</sup> 

**How to cite:** Basinger JM, Tucci J, Kapp ME. A fatal case of metastatic gastric adenocarcinoma mimicking cirrhosis. Autops Case Rep [Internet]. 00;11:e2021325. <https://doi.org/10.4322/acr.2021.325>

### Keywords:

Pseudocirrhosis; Adenocarcinoma, Gastric.

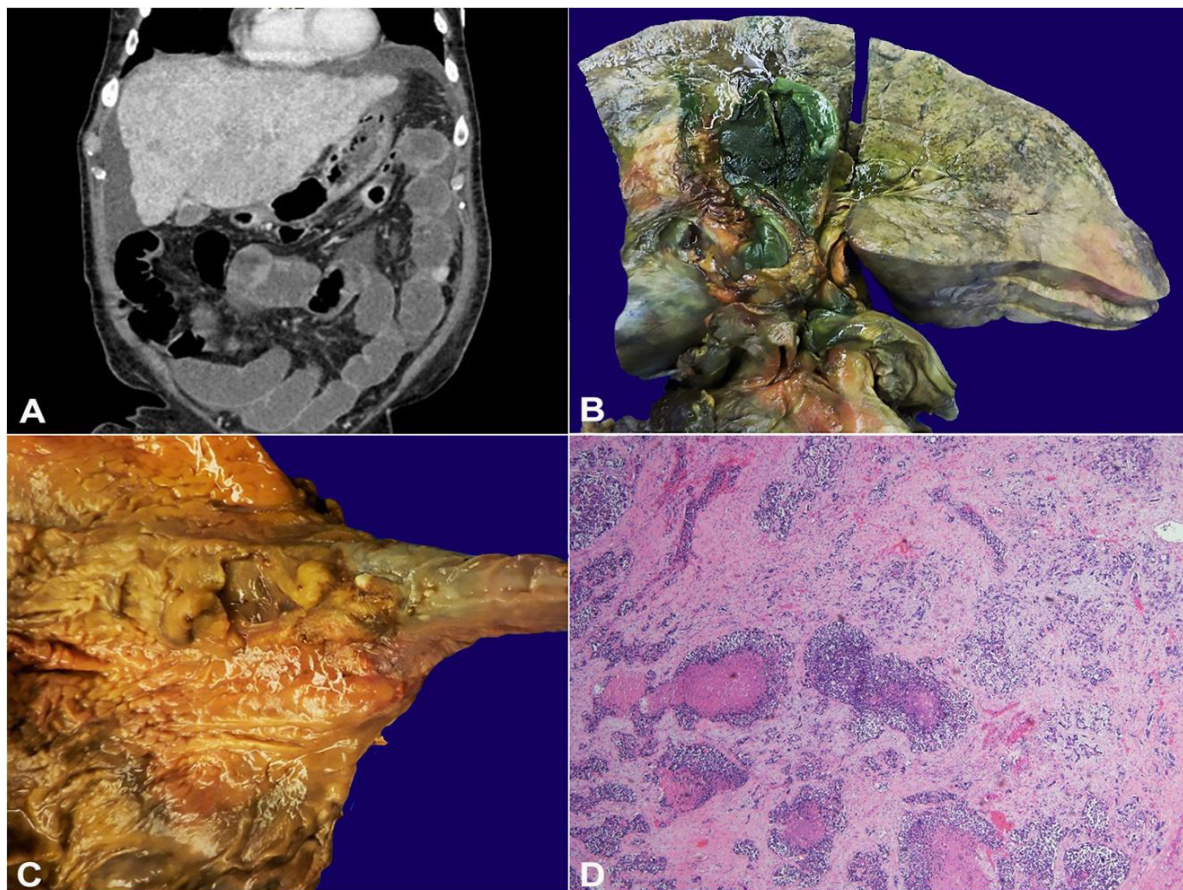

**Figure 1.** **A** – Non-contrast enhanced CT of the abdomen and pelvis demonstrates cirrhotic morphology of the liver with hypoenhancing lesions and large volume ascites; **B** – Posterior aspect of the liver, cut surface, showing replacement of the normal liver parenchyma by tan-white, ill-defined, fibrotic nodules, and gallbladder with a slightly thickened wall; **C** – Esophagus and stomach with indurated plaque-like mass centered below the gastroesophageal junction; **D** – Photomicrograph of the liver demonstrating replacement of normal parenchyma by metastatic adenocarcinoma with necrosis and desmoplasia without evidence of background fibrosis or hepatitis (H&E, 400x).

<sup>1</sup>Vanderbilt University Medical Center, Department of Pathology, Microbiology and Immunology, Nashville, TN, USA

Pseudocirrhosis is a rare entity that closely mimics cirrhosis clinically and radiographically but lacks the histopathologic features of cirrhosis.<sup>1,2</sup> It is most commonly described in metastatic breast carcinoma and associated chemotherapeutic regimens; however, it has been reported with metastatic carcinoma of other origins, including metastatic esophageal squamous cell carcinoma and gastric adenocarcinoma following chemotherapy.<sup>3,4</sup> It is associated with significant morbidity and mortality, even after initiation of appropriate treatment.<sup>1</sup> The macroscopic findings differ from classic macronodular cirrhosis, as is demonstrated by lesional, desmoplastic nodules rather than abnormal liver parenchyma with surrounding bridging fibrosis forming nodules. The microscopic findings vary, but generally present as one of two variations. The first is a pattern of nodular regenerative hyperplasia with capsular retraction and is associated with chemotherapy regimens or possibly chemotherapeutic response to metastatic tumor.<sup>2</sup> The second histopathologic pattern is infiltration by metastatic carcinoma with a desmoplastic response to the tumor cells, as seen in this case.

The pictures belong to a 71-year-old man who presented with decompensated cirrhosis of unknown etiology. Cirrhosis and sequelae of portal hypertension were originally diagnosed by computed tomography (Figure 1A). His clinical course was complicated by hepatic encephalopathy and large volume ascites with concern for spontaneous bacterial peritonitis, and he passed away shortly after transition to palliative care.

Consent for a full autopsy was obtained and the findings are shared with IRB approval (VUMC IRB 211285). Postmortem examination revealed an

enlarged liver with capsular nodularity and marked replacement of hepatic parenchyma by dense fibrotic nodules on cut surface (Figure 1B). Additionally, there was a 2.5 cm indurated, plaque-like mass centered below the gastroesophageal (GE) junction (Figure 1C). Microscopic sections of the GE junction mass showed poorly differentiated adenocarcinoma with neuroendocrine and signet-ring features. Histologic examination of the liver showed marked replacement of the liver parenchyma by metastatic adenocarcinoma without evidence of background fibrosis or hepatitis (Figure 1D). Furthermore, metastatic adenocarcinoma was present in the lungs, thoracic and abdominal lymph nodes, and gallbladder wall. Thus, the cause of death was liver failure due to metastatic gastric adenocarcinoma.

## REFERENCES

1. Adike A, Karlin N, Menias C, Carey EJ. Pseudocirrhosis: a case series and literature review. *Case Rep Gastroenterol*. 2016;10(2):381-91. <http://dx.doi.org/10.1159/000448066>. PMID:27721722.
2. Young ST, Paulson EK, Washington K, Gulliver DJ, Vredenburgh JJ, Baker ME. CT of the liver in patients with metastatic breast carcinoma treated by chemotherapy: findings simulating cirrhosis. *AJR Am J Roentgenol*. 1994;163(6):1385-8. <http://dx.doi.org/10.2214/ajr.163.6.7992734>. PMID:7992734.
3. Kobashigawa C, Nakamoto M, Hokama A, Hirata T, Kinjo F, Fujita J. Pseudocirrhosis in metastatic esophageal cancer. *South Med J*. 2010;103(5):488-9. <http://dx.doi.org/10.1097/SMJ.0b013e3181d82d50>. PMID:20375937.
4. Mitani S, Kadowaki S, Taniguchi H, Muto H, Muro K. Pseudocirrhosis in gastric cancer with diffuse liver metastases after a dramatic response to chemotherapy. *Case Rep Oncol*. 2016;9(1):106-11. <http://dx.doi.org/10.1159/000443876>. PMID:27293396.

This study was carried out at the Vanderbilt University Medical Center, Nashville, TN, USA.

**Authors' contributions:** Janet Marie Basinger was responsible for manuscript preparation and histologic image. Jonathan Tucci was responsible for the prosection, gross photographs, and manuscript revision. Meghan Elizabeth Kapp was responsible for prosection, diagnosis, and manuscript revision.

**Ethics Statement:** The study has the IRB approval (VUMC IRB 211285).

**Conflict of interest:** The authors have no conflict of interest to declare.

**Financial Support:** The authors declare that no financial support was received.

**Submitted on:** July 2<sup>nd</sup>, 2021

**Approved on:** July 21<sup>st</sup>, 2021

**Correspondence**

Meghan Elizabeth Kapp

Vanderbilt University Medical Center, Division of Renal Pathology

C-2318C Medical Center North, Nashville, TN, 37232, USA

Phone: +1 (615) 875-1790

meghan.e.kapp@vanderbilt.edu