



Autopsy and Case Reports

ISSN: 2236-1960

Hospital Universitário da Universidade de São Paulo

Souza, Pedro Mansueto Melo de; Santos, Adriele Machado dos; Paulino, Eurides Martins; Hirth, Carlos Gustavo; Dornelas, Conceição Aparecida
"Bread and butter" fibrinous pericarditis
Autopsy and Case Reports, vol. 6, no. 4, 2016, October-December, pp. 5-7
Hospital Universitário da Universidade de São Paulo

DOI: <https://doi.org/10.4322/acr.2016.050>

Available in: <https://www.redalyc.org/articulo.oa?id=576068116002>

- How to cite
- Complete issue
- More information about this article
- Journal's webpage in redalyc.org

UABEM
redalyc.org

Scientific Information System Redalyc

Network of Scientific Journals from Latin America and the Caribbean, Spain and Portugal

Project academic non-profit, developed under the open access initiative

“Bread and butter” fibrinous pericarditis

Pedro Mansueto Melo de Souza^a, Adriele Machado dos Santos^a,
Eurides Martins Paulino^b, Carlos Gustavo Hirth^{a,c}, Conceição Aparecida Dornelas^a

Souza PMM, Santos AM, Paulino EM, Hirth CG, Dornelas CA. “Bread and butter” fibrinous pericarditis. Autopsy Case Rep [Internet]. 2016;6(4):5-7. <http://dx.doi.org/10.4322/acr.2016.050>

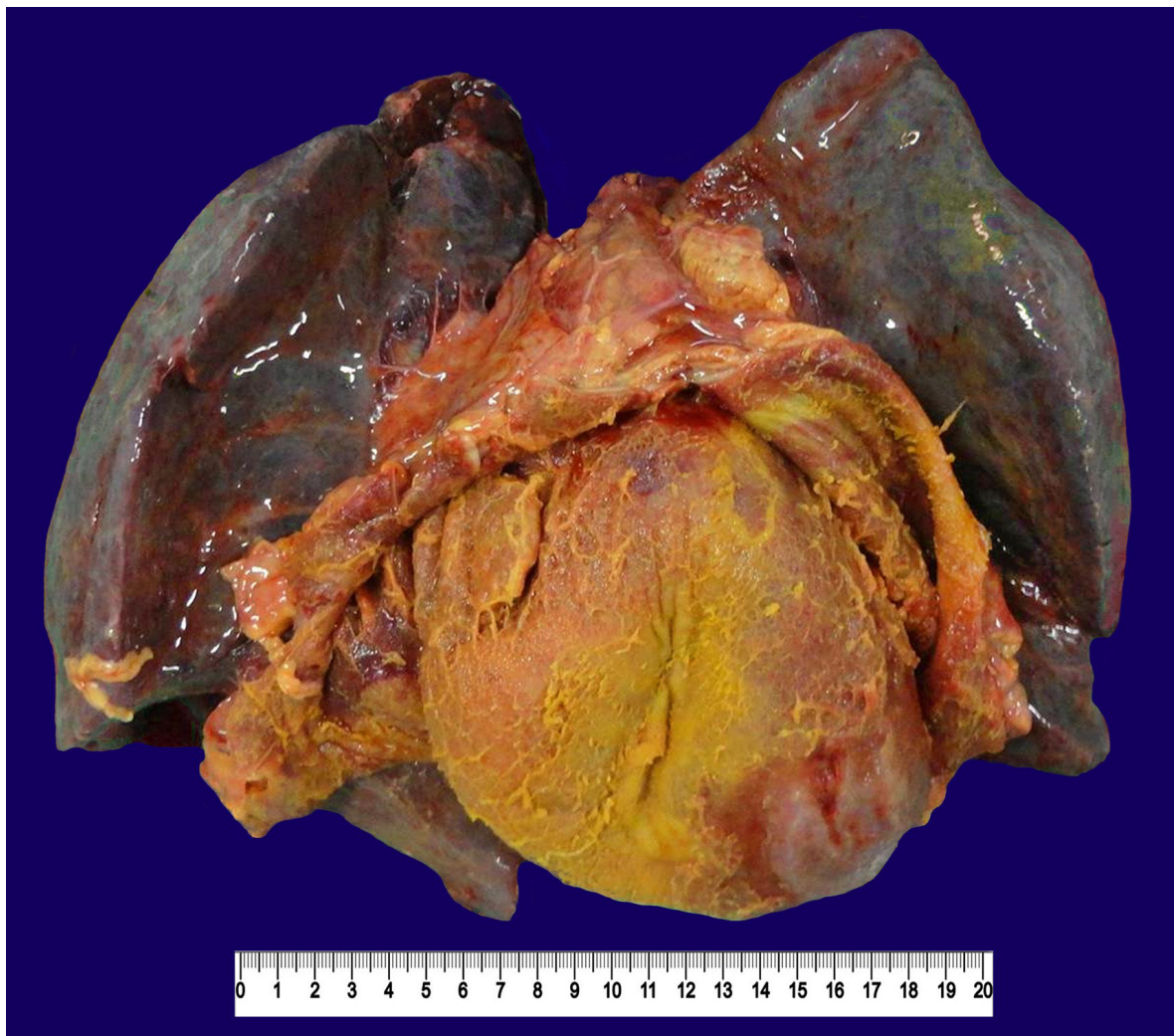

Image courtesy Dr. Pedro Mansueto Melo de Souza and Dra. Conceição Aparecida Dornelas

Figure 1. Gross view of the block of the thoracic organs showing the anatomic relationship between the lungs with “beefy red consolidation” and the heart recovered by bright yellow fibrin in a “bread and butter” pattern

^a Department of Pathology and Forensic Medicine - Faculty of Medicine - Universidade Federal do Ceará, Fortaleza/CE – Brazil.

^b Faculty of Medicine of Sobral - Universidade Federal do Ceará, Sobral/CE – Brazil.

^c Cancer Institute of Ceará, Fortaleza/CE – Brazil.

Pericarditis is the inflammatory process involving the pericardium as a result of a systemic disease or a primary pericardium disorder.¹ The actual incidence of pericarditis is difficult to ascertain,² most probably because of under-reported or misdiagnosed cases. In the 19th century, Sir William Osler stated that pericarditis was one of the most serious diseases overlooked by practitioners.³ Even so, the rate of hospitalization by this diagnosis is estimated in 3.32 cases per 100,000 person-years, which corresponds to 0.2% of all causes of hospitalization in cardiology centers,⁴ with an incidence of 1.06% found in autopsy case series.⁵

Didactically, pericarditis can be morphologically classified in five types: (i) fibrinous; (ii) serous; (iii) purulent; (iv) hemorrhagic; or (v) caseous.⁶ The image presented herein refers to a typical fibrinous pericarditis, also known as "bread and butter" pericarditis.⁷ In such an entity, the pericardium, which is regularly smooth and bright, becomes opaque and granular, and macroscopically resembles two pieces of buttered bread pressed together then pulled apart. The histology shows the deposition of fibrin and leukocytic exudate involving the pericardial leaflets.⁸

Antonio Benivieni (1443-1502), a Florentine physician and a contemporary of Leonardo da Vinci, was assigned the first description of fibrinous pericarditis. However, René Laennec (1781-1826), also known for creating the stethoscope, was the first to register the analogy of this type of pericarditis with "buttered bread"⁹ in his book, *A Treatise on the Diseases of the Chest and on Mediate Auscultation*.¹⁰

The image presented in Figure 1 was obtained during the autopsy of a 25-year-old man who presented a 5-day history of high-grade fever, odynophagia, chest pain, and bloody sputum. He was hospitalized presenting marked leukocytosis with blasts in the peripheral blood smear and died 14 days later due to multiple organ failure. The autopsy revealed fibrinous pericarditis with a brighter yellow exudate than usual (probably due to hyperbilirubinemia, with direct and indirect bilirubin levels of 4.61 mg/dL and 2.07 mg/dL, respectively), lungs with "beefy red consolidation" due to alveolar edema, hemorrhage, hyaline membrane, and diffuse neutrophilic infiltrate. The patient's bone marrow was hypercellular at the expense of immature myeloid cells with areas of necrosis. The immunohistochemical study evidenced

diffuse positivity for myeloperoxidase; CD117-positivity for 30% of the viable cells; CD34-positivity for 1% of the viable cells; and negativity for the terminal deoxynucleotidyl transferase—all of which were consistent with the diagnosis of M3 acute myeloid leukemia (French-American-British classification).¹¹

Acute myocardial infarction, trauma/surgery, infection, uremia, systemic diseases, and neoplasia are among the most common causes of fibrinous pericarditis. Among the neoplasia, lung and breast malignancies stand out, followed by lymphomas and leukemia,¹² although pericardial infiltration by nonlymphocytic leukemia is rarer.¹³ In a large case series of 420 postmortem examinations of the heart in acute leukemia,¹⁴ only 20 patients had symptoms of heart disease in life, and 9 of them had pericarditis at autopsy. In only 2 of the 9 patients, the pericarditis was the result of leukemic cell infiltrates into the pericardium; in 4 patients it was hemorrhagic; and in 2 it was pyogenic. Only 1 case remained with uncertain etiology, being fibrinous and unassociated with pericardial leukemic infiltrates, hemorrhages, or organisms, which also occurred in our case. The histopathologic study of the pericardium failed to reveal neoplastic cells, microorganisms, and viral inclusion; therefore, the precise etiology of the pericardial disease was not disclosed.

Keywords: Pericarditis; Leukemia; History of Medicine

REFERENCES

1. Imazio M, Gaita F, LeWinter M. Evaluation and treatment of pericarditis: a systematic review. *JAMA*. 2015;314(14):1498-506. PMID:26461998. <http://dx.doi.org/10.1001/jama.2015.12763>.
2. Troughton RW, Asher CR, Klein AL. Pericarditis. *Lancet*. 2004;363(9410):717-27. PMID:15001332. [http://dx.doi.org/10.1016/S0140-6736\(04\)15648-1](http://dx.doi.org/10.1016/S0140-6736(04)15648-1).
3. Osler W. The principles and practice of medicine: designed for the use of practitioners and students of medicine. 3th ed. New York: D. Appleton and Company; 1898 [cited 2016 Sept 9]. 694 p. Available from: <https://archive.org/stream/principlespracti00osleuoft>
4. Kyto V, Sipila J, Rautava P. Clinical profile and influences on outcomes in patients hospitalized for acute pericarditis. *Circulation*. 2014;130(18):1601-6. PMID:25205801. <http://dx.doi.org/10.1161/CIRCULATIONAHA.114.010376>.

5. Friman G, Fohlman J. The epidemiology of viral heart disease. *Scand J Infect Dis.* 1993;88(Suppl):7-10. PMID:8516667.
6. Kumar V, Abbas AK, Aster JC. Robbins & Cotran pathologic basis of disease. 9th ed. Philadelphia: Elsevier Saunders; 2015.
7. Waller BF, Taliercio CP, Howard J, Green F, Orr CM, Slack JD. Morphologic aspects of pericardial heart disease: part II. *Clin Cardiol.* 1992;15(4):291-8. PMID:1563133. <http://dx.doi.org/10.1002/clc.4960150413>.
8. Klatt EC. Robbins & Cotran atlas of pathology. 3rd ed. Philadelphia: Elsevier Saunders; 2015.
9. Cohen MB. Cross your heart: some historical comments about fibrinous pericarditis. *Hum Pathol.* 2004;35(2):147-9. PMID:14991530. <http://dx.doi.org/10.1016/j.humpath.2003.08.029>.
10. Laennec RTH. A treatise on the diseases of the chest and on mediate auscultation. London: R. Gilbert; 1824 [cited 2016 Aug 2]. 671 p. Available from: <https://archive.org/details/treatiseondiseas1829laen>
11. Bennett JM, Catovsky D, Daniel MT, et al. Proposed revised criteria for the classification of acute myeloid leukemia: a report of the French-American-British Cooperative Group. *Ann Intern Med.* 1985;103(4):620-5. PMID:3862359. <http://dx.doi.org/10.7326/0003-4819-103-4-620>.
12. Roberts WC. Pericardial heart disease: its morphologic features and its causes. *Proc Bayl Univ Med Cent.* 2005;18(1):38-55. PMID:16200146.
13. Chu J, Demello D, O'Connor DM, Chen S, Gale GB. Pericarditis as presenting manifestation of acute nonlymphocytic leukemia in a young child. *Cancer.* 1983;52(2):322-4. PMID:6574803. [http://dx.doi.org/10.1002/1097-0142\(19830715\)52:2<322::AID-CNCR2820520222>3.0.CO;2-U](http://dx.doi.org/10.1002/1097-0142(19830715)52:2<322::AID-CNCR2820520222>3.0.CO;2-U).
14. Roberts WC, Bodey GP, Wertlake PT. The heart in acute leukemia: a study of 420 autopsy cases. *Am J Cardiol.* 1968;21(3):388-412. PMID:4295426. [http://dx.doi.org/10.1016/0002-9149\(68\)90143-4](http://dx.doi.org/10.1016/0002-9149(68)90143-4).

Conflict of interest: None

Correspondence

Pedro Mansueto Melo de Souza

Department of Pathology and Forensic Medicine - Faculty of Medicine - Universidade Federal do Ceará (UFC)

Rua Monsenhor Furtado, s/n – Rodolfo Teófilo – Fortaleza/CE – Brazil

CEP: 60441-750

Phone: +55 (85) 988489581

pedro.mansueto.m.s@gmail.com