



Autopsy and Case Reports

ISSN: 2236-1960

Hospital Universitário da Universidade de São Paulo

Custódio, Marcos; Araujo, Juliane Piráquine; Gallo, Camila de Barros; Trierveiler, Marília
Gingival complex odontoma: a rare case report with a review of the literature
Autopsy and Case Reports, vol. 8, no. 1, e2018009, 2018, January-March
Hospital Universitário da Universidade de São Paulo

DOI: <https://doi.org/10.4322/acr.2018.009>

Available in: <https://www.redalyc.org/articulo.oa?id=576068168014>

- How to cite
- Complete issue
- More information about this article
- Journal's webpage in [redalyc.org](https://www.redalyc.org)

The Redalyc logo consists of the word "redalyc" in a lowercase, sans-serif font, with a red stylized graphic element resembling a lowercase "r" or a flame to its right.

Scientific Information System Redalyc
Network of Scientific Journals from Latin America and the Caribbean, Spain and
Portugal

Project academic non-profit, developed under the open access initiative

Gingival complex odontoma: a rare case report with a review of the literature

Marcos Custódio^a, Juliane Piráguine Araujo^b, Camila de Barros Gallo^b, Marília Trierveiler^a

How to cite: Custódio M, Araujo JP, Gallo CB, Trierveiler M. Gingival complex odontoma: a rare case report with a review of the literature. *Autops Case Rep* [Internet]. 2018;8(1):e2018009. <http://dx.doi.org/10.4322/acr.2018.009>

ABSTRACT

Odontomas are odontogenic tumors composed of a mixture of dental tissues. They are very common hamartomas of the jaws. However, their peripheral or gingival counterparts are extremely uncommon. The objective of this article is to report a rare case of gingival complex odontoma in an 11-year-old patient, and also to review all published cases of this type of lesion.

Keywords

Diagnosis, Oral; Odontogenic Tumors; Gingival, Odontoma.

INTRODUCTION

Odontomas are odontogenic tumors/hamartomas composed of dental tissue in a variable proportion. They are classically divided into compound or complex types, and are much more common in children and young adults. In most cases, odontomas are intraosseous and disturb the eruption of both permanent and deciduous teeth.¹ In a few cases, they may erupt in the oral cavity.² However, such lesions rarely develop completely within tooth-bearing soft tissues, but, in this case, they may be called gingival or peripheral odontomas.³

Gingival odontoma is almost never diagnosed as such when making a differential diagnosis of peripheral lesions. Given its rare occurrence, we thought it important to report the case of a gingival complex odontoma, and also considered it pertinent to review all published cases since the first report of this type of odontoma in 1989.

CASE REPORT

An 11-year-old white female patient was referred to the Stomatology clinic of the University of São Paulo, because of a painless nodular lesion on the palatal gingiva close to the incisive papilla. The nodule was sessile, smooth-surfaced, covered with normal colored mucosa, firm upon palpation and measured approximately 1.5 cm (Figure 1).

The patient reported that the lesion had grown slowly over 2 years. The clinical hypothesis included peripheral ossifying fibroma and peripheral giant cell granuloma, and the patient was submitted to an excisional biopsy. The absence of bone erosion was confirmed through radiographic examination and during surgery.

In the course of gross examination, a hard consistency was noticed and the specimen was sent to be decalcified. The microscopic analysis revealed the presence of a rounded lesion within the lamina

^a University of São Paulo (USP), School of Dentistry, Department of Oral and Maxillofacial Pathology. São Paulo, SP, Brazil.

^b University of São Paulo (USP), School of Dentistry, Department of Stomatology. São Paulo, SP, Brazil.



propria composed of randomly arranged dental tissues (Figure 2A). The tissues were mostly young, and composed of tubular dentin, cementum-like material and loosely arranged mesenchymal cells resembling dental papilla. The mass contained odontoblast-like cells adjacent to the dentin, small islands of odontogenic epithelium and few basophilic areas interpreted as enamel matrix. Foci of ghost cells were also observed (Figure 2B). The final diagnosis was peripheral complex odontoma.

The surgery site healed uneventfully, and the patient remains lesion-free after one year.

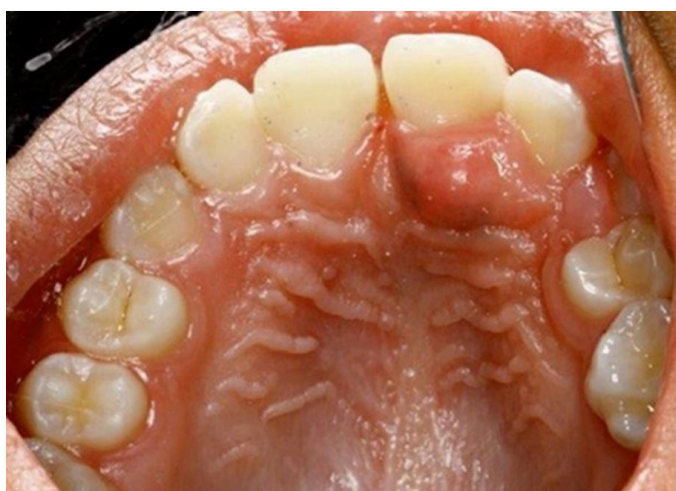

Figure 1. Clinical presentation showing a nodular lesion on the palatal aspect between maxillary left permanent central and lateral incisors.

DISCUSSION

Odontogenic tumors make up a large group of neoplastic and developmental lesions originating from the odontogenic epithelium, the ectomesenchyme or both. Because tooth formation takes place within the jaw bones, it is reasonable to expect that the tumors developing there will be only intraosseous. Nevertheless, occasionally rests of dental lamina (rests of Serres) entrapped within gingival tissues may give rise to peripheral odontogenic tumors.⁴ There is still no consensus regarding what stimuli could activate the rests of dental lamina and initiate formation of a gingival odontoma.⁵ As the intraosseous counterpart of peripheral odontogenic tumors, gingival odontomas are also divided into compound or complex types, based upon their histopathological features.⁶⁻¹¹ Some authors prefer to classify them as peripheral developing odontomas instead,¹²⁻¹⁴ a misused term since the lesion is hamartomatous by definition.

Microscopic analysis of our case revealed different amounts of dental tissue within the palatal gingiva, without any connection to underlying bone or overlying epithelium. Some pathologists may not feel very comfortable in distinguishing an epithelium-rich odontoma from an ameloblastic fibro-odontoma, due to their histological similarities. Indeed, most authors believe these lesions are different parts of the same spectrum that comprises a hamartomatous variant and

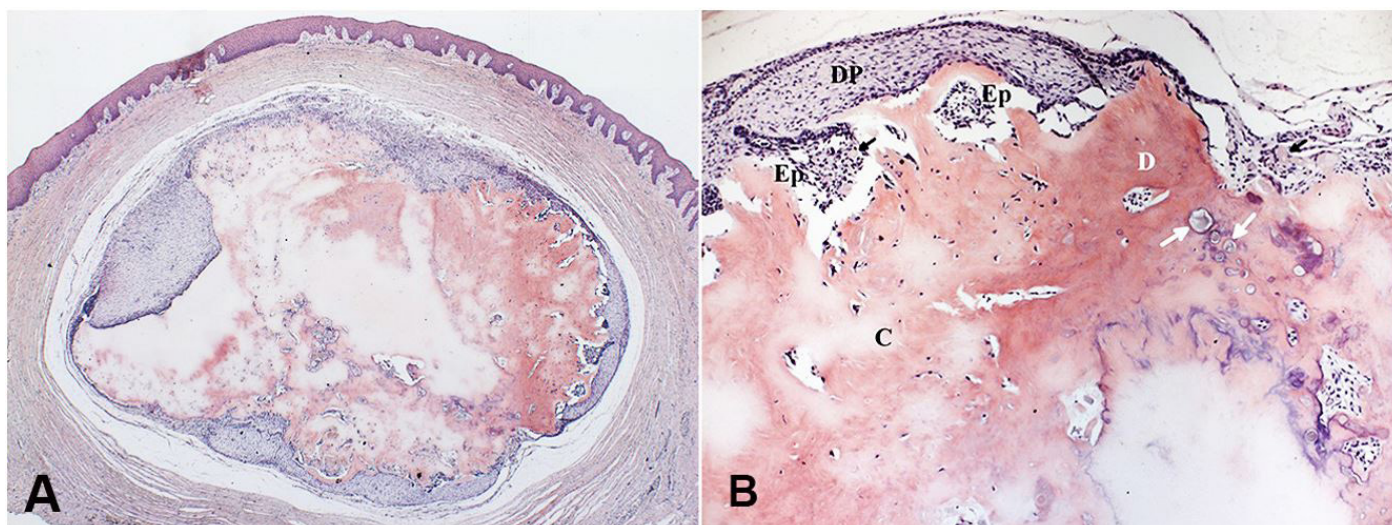

Figure 2. Photomicrograph of the excisional biopsy showing in **A** – a tumor composed of dental tissues within the lamina propria (H&E, 25X), and in **B** – mesenchymal cells loosely arranged resembling dental papilla (DP), odontogenic epithelium (Ep), cementum-like material (C), tubular dentin (D), enamel matrix (white arrows), and ghost cells (black arrows) (H&E, 100X).

a truly neoplastic ameloblastic fibroma.¹⁵ In this case, the dental tissues appeared well circumscribed and ball-shaped, closely resembling an intraosseous tumor. This arrangement served as strong evidence to establish the diagnosis as that of a peripheral odontoma, and not an ameloblastic fibro-odontoma.¹⁶ Moreover, our case failed to demonstrate enamel organ-like islands typically seen in fibro-odontoma.

Some authors also consider a supernumerary tooth as a different expression of the same pathological process that leads to odontoma.^{14,17} This histological appearance of a disorganized developing dental germ observed in both lesions could support such a hypothesis. However, even though this idea may be applicable to some situations, supernumeraries do not

cause a slow growing mass, as was observed in this case report.

Gingival odontoma may also erupt in the oral cavity if left untreated.¹⁸ It is unclear if eruption is a trend for all cases, but it may be related to tumor growth over time or to local bone resorption.¹⁸ The absence of resorption noted during the surgery, and the distance between the tumor in relation to the surface epithelium strongly suggests that eruption would hardly come about in this patient.

Table 1 presents all the previously published diagnosed cases of this tumor. The research included the terms “peripheral odontoma”, “gingival odontoma” and “soft tissue odontoma” as key words in PUBMED, MEDLINE, COCHRANE and GOOGLE SCHOLAR

Table 1. Data from previously reported and present cases of gingival odontoma arranged by age

Age*	Gender	Location (Tooth-bearing regions)**	Country	Histopathology	Reference
5 months	M	Maxilla, palatal aspect of F	Guatemala	Developing odontoma	Silva et al. ¹⁴
8 months	M	Maxilla, anterior alveolar mucosa	Brazil	Developing odontoma	Silva et al. ¹⁴
9 months	M	Maxilla, palatal aspect between 8-9	Japan	Developing odontoma	Mikami et al. ¹⁹
2 years	F	Maxilla, posterior alveolar mucosa	USA	Complex odontoma	Ilief-Ala et al. ¹⁰
3 years	F	Mandible, lingual aspect between M-L	México	Compound odontoma	Ledesma-Montes et al. ⁶
3 years	M	Maxilla, palatal aspect between A-B	Germany	Developing odontoma	Friedrich et al. ¹³
5 years	F	Maxilla, palatal aspect of J	USA	Compound odontoma	Giunta and Kaplan ⁷
6 years	M	Mandible, lingual aspect of K	USA	Compound odontoma	Castro et al. ⁸
7 years	M	Maxilla, labial aspect of 7	India	Complex odontoma	Siar and Nor ⁹
7 years	F	Mandible, lingual aspect of 26	Japan	Developing odontoma	Ide et al. ¹²
11 years	F	Maxilla, lingual aspect between 9-10	Brazil	Complex odontoma	Present case
12 years	M	Maxilla, labial aspect of 10	Brazil	Compound odontoma	Bernardes et al. ⁴
13 years	F	Maxilla, palatal aspect between 7-8	Thailand	Developing odontoma	Kintarak et al. ³
15 years	F	Maxilla, labial aspect between 10-11	Brazil	Compound odontoma	Hanemann et al. ¹⁸
15 years	M	Maxilla, labial aspect between 9-10	India	Complex odontoma	Koneru et al. ¹¹
21 years	M	Mandible, buccal aspect between 30-31	USA	Compound odontoma	Giunta and Kaplan ⁷
39 years	M	Maxilla, labial aspect between 10-11	Japan	Complex odontoma	Ide et al. ²⁰

*Age at the first dental visit; **Tooth identification number follows the Universal Numbering System.

databases, and resulted in 15 papers dating from 1989 to 2014. Four of them were available only at the public library of the University of São Paulo.⁶⁻⁹ We excluded one article from the list because its authors were unable to decide whether the tumor was a peripheral ameloblastic fibro-odontoma or an odontoma, even though they did present some evidence pointing to the latter.¹⁶ This article reflected how hard is to distinguish between these lesions, as discussed earlier.

Similar to the descriptions of most reports, the present case was asymptomatic and showed no recurrence after surgical removal. The patient's age at the time of diagnosis was approximately two years older than the average age for gingival odontoma. Some of the listed tumors showed unusual characteristics, such as ghost cells seen during histopathological examination,⁴ adult involvement and association with a congenital teratomatous tumor.^{19,20} Foci of ghost cells were detected in these cases but their origin remains uncertain since these cells may appear in a variety of odontogenic tumors.

This is the fourth case reported in a Brazilian patient and the seventeenth case worldwide. We considered it relevant to report the present case, because it was an extremely rare odontogenic tumor, and enabled us to broaden our understanding of the clinicopathological features of this tumor.

INFORMED CONSENT

The informed consent was signed by the patient's guardian.

REFERENCES

1. Cohen DM, Bhattacharyya I. Ameloblastic fibroma, ameloblastic fibro-odontoma, and odontoma. *Oral Maxillofac Surg Clin North Am.* 2004;16(3):375-84. PMID:18088738. <http://dx.doi.org/10.1016/j.coms.2004.03.005>.
2. Raval N, Mehta D, Vachhrajani K, Nimavat A. Erupted odontoma: a case report. *J Clin Diagn Res.* 2014;8(7):10-1. PMID:25177649.
3. Kintarak S, Kumplanont P, Kietthubthaw S, Chungpanich S. A nodular mass of the anterior palatal gingiva. *Oral Surg Oral Med Oral Pathol Oral Radiol Endod.* 2006;102(1):3-6. PMID:16831665. <http://dx.doi.org/10.1016/j.tripleo.2006.01.018>.
4. Bernardes VF, Cota LOM, Costa FO, Mesquita RA, Gomez RS. Gingival peripheral odontoma in a child: case report of an uncommon lesion. *Brazilian J Oral Sci.* 2008;7(26):1624-6.
5. Ide F, Obara K, Mishima K, et al. Peripheral odontogenic tumor: a clinicopathologic study of 30 cases: general features and hamartomatous lesions. *J Oral Pathol Med.* 2005;34(9):552-7. PMID:16138894. <http://dx.doi.org/10.1111/j.1600-0714.2005.00355.x>.
6. Ledesma-Montes C, Perez-Bache A, Garcés-Ortiz M. Gingival compound odontoma. *Int J Oral Maxillofac Surg.* 1996;25(4):296-7. PMID:8910117. [http://dx.doi.org/10.1016/S0901-5027\(06\)80061-5](http://dx.doi.org/10.1016/S0901-5027(06)80061-5).
7. Giunta JL, Kaplan MA. Peripheral, soft tissue odontomas: two case reports. *Oral Surg Oral Med Oral Pathol.* 1990;69(3):406-11. PMID:2314871. [http://dx.doi.org/10.1016/0030-4220\(90\)90312-G](http://dx.doi.org/10.1016/0030-4220(90)90312-G).
8. Castro GW, Houston G, Weyrauch C. Peripheral odontoma: report of case and review of literature. *ASDC J Dent Child.* 1994;61(3):209-13. PMID:8089351.
9. Siar CH, Nor GM. Peripheral complex odontome with ghost cell epithelium: a case report. *Ann Dent.* 1989;48(2):6-7. PMID:2604374.
10. Ilief-Ala MA, Eisenberg E, Mathieu G. Peripheral complex odontoma in a pediatric dental patient: a case report. *J Mass Dent Soc.* 2008;56(4):24-6. PMID:18459673.
11. Koneru A, Surekha R, Vanishree M, Hamsini A, Hunasgi S. Rare gingival odontoma: report of a case and review of literature. *J Dr NTR Univ Heal Sci.* 2014;3(2):133-5. <http://dx.doi.org/10.4103/2277-8632.134889>.
12. Ide F, Mishima K, Saito I, Kusama K. Rare peripheral odontogenic tumors: report of 5 cases and comprehensive review of the literature. *Oral Surg Oral Med Oral Pathol Oral Radiol Endod.* 2008;106(4):e22-8. PMID:18718792. <http://dx.doi.org/10.1016/j.tripleo.2008.05.064>.
13. Friedrich RE, Fuhrmann A, Scheuer HA, Zustin J. Small peripheral developing odontoma of the maxilla in a 3-year-old patient depicted on cone-beam tomograms. *In Vivo.* 2010;24(6):895-8. PMID:21164051.
14. Silva AR, Carlos-Bregni R, Vargas PA, Almeida OP, Lopes MA. Peripheral developing odontoma in newborn: report of two cases and literature review. *Med Oral Patol Oral Cir Bucal.* 2009;14(11):e612-5. PMID:19680201. <http://dx.doi.org/10.4317/medoral.14.e612>.
15. Buchner A, Vered M. Ameloblastic fibroma: a stage in the development of a hamartomatous odontoma or a true neoplasm? Critical analysis of 162 previously reported cases plus 10 new cases. *Oral Surg Oral Med Oral Pathol Oral Radiol.* 2013;116(5):598-606. PMID:24055148. <http://dx.doi.org/10.1016/j.oooo.2013.06.039>.

16. Reibel J, Grønbaek AB, Poulsen S. Peripheral ameloblastic fibro-odontoma or peripheral developing complex odontoma: report of a case. *Int J Paediatr Dent.* 2011;21(6):468-70. PMID:21689175. <http://dx.doi.org/10.1111/j.1365-263X.2011.01144.x>.
17. Pippi R. Odontomas and supernumerary teeth: is there a common origin? *Int J Med Sci.* 2014;11(12):1282-97. PMID:25419174. <http://dx.doi.org/10.7150/ijms.10501>.
18. Hanemann JAC, Oliveira DT, Garcia NG, Santos MRG, Pereira AAC. Peripheral compound odontoma erupting in the gingiva. *Head Face Med.* 2013;9(1):15. PMID:23758697. <http://dx.doi.org/10.1186/1746-160X-9-15>.
19. Mikami T, Yagi M, Mizuki H, Takeda Y. Congenital peripheral developing odontoma accompanied by congenital teratomatous fibroma in a 9-month-old boy: a case report. *J Oral Sci.* 2013;55(1):89-91. PMID:23485607. <http://dx.doi.org/10.2334/josnusd.55.89>.
20. Ide F, Shimoyama T, Horie N. Gingival peripheral odontoma in an adult: case report. *J Periodontol.* 2000;71(5):830-2. PMID:10872967. <http://dx.doi.org/10.1902/jop.2000.71.5.830>.

Author contributions: All the authors contributed significantly to and are in agreement with the contents of this manuscript. Custódio M designed and wrote the manuscript after collecting available data. Araujo JP collected the clinical information and contributed to the literature review. Gallo CB also collected clinical information and contributed to the discussion section. Trierweiler M also contributed to the discussion and critically revised the final version of the manuscript.

Conflict of interest: None

Financial support: None

Submitted on: April 11th, 2017

Accepted on: August 21st, 2017

Correspondence

Marcos Custódio

Department of Oral and Maxillofacial Pathology - School of Dentistry - University of São Paulo (USP)

Av. Prof. Lineu Prestes, 2227 – São Paulo/SP – Brazil

CEP: 05508-000

Phone: +55 (11) 3091-7902

marcosjcustodio@usp.br