



Autopsy and Case Reports

ISSN: 2236-1960

Hospital Universitário da Universidade de São Paulo

Oliveira, Samanta Vicente; Rocha, Andre Caroli; Cecchetti,
Marcelo Minharro; Gallo, Camila de Barros; Alves, Fábio Abreu
Odontogenic myxoma in a child treated with enucleation and curettage
Autopsy and Case Reports, vol. 8, no. 3, e2018042, 2018, July-September
Hospital Universitário da Universidade de São Paulo

DOI: <https://doi.org/10.4322/acr.2018.042>

Available in: <https://www.redalyc.org/articulo.oa?id=576068170015>

- How to cite
- Complete issue
- More information about this article
- Journal's webpage in [redalyc.org](https://www.redalyc.org)

The Redalyc logo consists of the word 'redalyc' in a lowercase sans-serif font, with a red stylized graphic element resembling a lowercase 'r' or a network node.

Scientific Information System Redalyc

Network of Scientific Journals from Latin America and the Caribbean, Spain and
Portugal

Project academic non-profit, developed under the open access initiative

Odontogenic myxoma in a child treated with enucleation and curettage

Samanta Vicente Oliveira^a, Andre Caroli Rocha^{b,c}, Marcelo Minharro Cecchetti^b,
Camila de Barros Gallo^a, Fábio Abreu Alves^{a,c}

How to cite: Oliveira SV, Rocha AC, Cecchetti MM, Gallo CB, Alves FA. Odontogenic myxoma in a child treated with enucleation and curettage. *Autops Case Rep* [Internet]. 2018;8(3):e2018042. <https://doi.org/10.4322/acr.2018.042>

ABSTRACT

Odontogenic myxoma is an aggressive benign odontogenic tumor, accounting for 3-6% of all the odontogenic tumors in adults. The incidence among children is lower. Due to its clinical behavior, there is no consensus on the best treatment. In this paper, the authors report the case of a 9-year-old girl with the diagnosis of odontogenic myxoma. The panoramic X-ray showed an extensive radiolucent lesion involving the left mandibular body causing teeth displacement. The treatment consisted of tumor enucleation followed by vigorous curettage of the bone walls. Both the base of the mandible and the inferior alveolar nerve were preserved. The patient is asymptomatic after 6 months of surgery. The age of the patient and the radiographic features were taken into account when deciding in favor of the conservative treatment.

Keywords

Myxoma; Odontogenic Tumors; Pediatric Dentistry; Diagnosis, Oral.

INTRODUCTION

Odontogenic myxoma (OM) is an uncommon benign odontogenic tumor of mesenchymal origin, which affects the maxillary bones without gender predilection. OM is mostly incident in the third decade of life, accounting for about 3-6% of all the odontogenic tumors in adults and is even rarer in children. It is a locally aggressive tumor with a recurrence rate of 25%. Radiographically, OM presents as a well-delimited unilocular or multilocular osteolytic lesion, in which the appearance of “soap bubble” or “honeycomb” can be observed. Expansion of

the cortical bone and teeth displacement are also common findings. The ameloblastoma is the main clinical-radiographic differential diagnosis.¹⁻³

The surgical approach to OM treatment currently ranges from conservative tumor enucleation to aggressive resections such as segmental mandibulectomy or maxillectomy. The best therapeutic option for pediatric patients is another matter of debate in the literature.^{3,4}

The objective of the present study was to report a case of OM in a child and discuss the advantages of the treatment modalities.

^a Universidade de São Paulo (USP), School of Dentistry, Stomatology Department. São Paulo, SP, Brazil.

^b Universidade de São Paulo (USP), Hospital das Clínicas, Medical School, Department of Oral and Maxillofacial Surgery. São Paulo, SP, Brazil.

^c A.C. Camargo Cancer Center, Stomatology Department. São Paulo, SP, Brazil.



CASE REPORT

A 9-year-old girl attended our clinic complaining of painless growth of her mandible over the previous year, which caused mild facial asymmetry. On intraoral examination, the vestibular bone of the left mandibular body was expanded. The panoramic X-ray showed an extensive radiolucent lesion involving the left mandibular body. Not only did the tumor cause teeth displacement, but some thin bony septa were also observed within the lesion (Figure 1).

The computed tomography images showed a hypodense and well-delimited lesion in the left mandible. Large expansion of the buccal and lingual plates was observed, but no perforation of the cortical bones was present (Figure 2).

The diagnostic hypotheses were ameloblastic fibroma, OM, and ameloblastoma. An incisional biopsy was performed, and a yellowish gelatinous tissue was obtained for laboratory analysis (Figure 3).

The histopathological aspect showed a myxomatous tissue with fusiform cells interspersed by thin collagen fibers (Figure 4). According to clinical, imaging and histopathological features, the final diagnosis was OM.

Before the surgery, endodontic treatment of the left lateral incisor and first premolar was performed because of the periapical involvement of both teeth. The surgical treatment consisted of total enucleation and vigorous curettage of the bone walls. The inferior alveolar nerve and the lower mandibular cortex were preserved. The healing of the surgical wound occurred by secondary intention due to dehiscence. However, no signs of infection were observed. The panoramic

radiograph on the 4th month of follow-up showed adequate bone formation without signs of recurrence (Figure 5). The patient is asymptomatic after 6 months of treatment.

DISCUSSION

OM arises from the odontogenic mesenchymal tissue, histologically resembling the follicle and dental papilla. It is characterized by stellate and



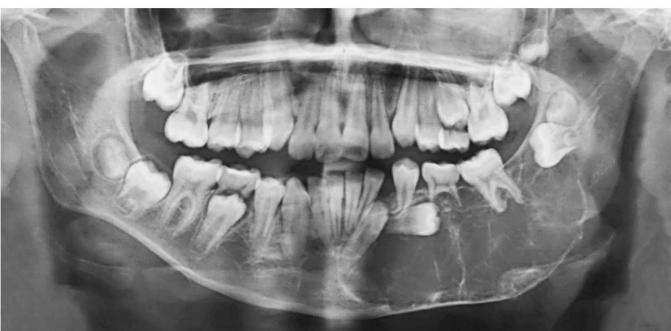

Figure 1. Panoramic radiograph showing an extensive unilocular radiolucent lesion in the left mandibular body exhibiting thin bone septa with "honeycomb" aspect and tooth displacements.



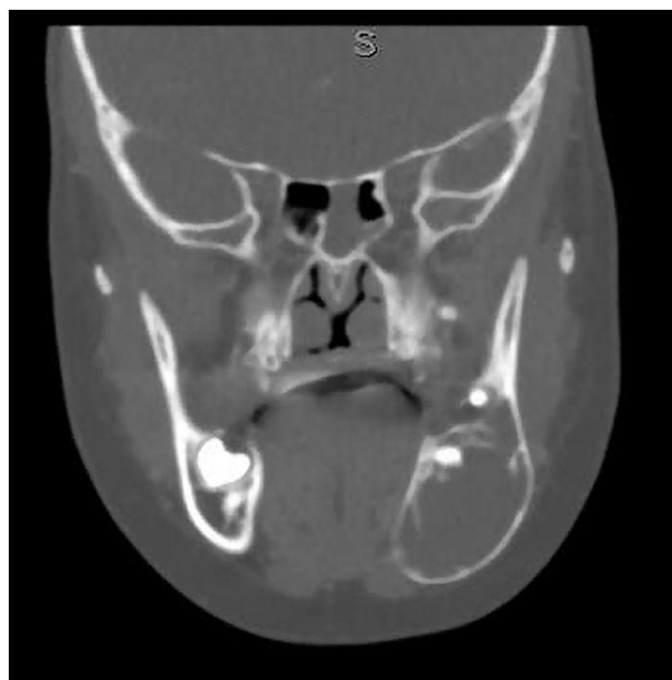

Figure 2. Computed tomography (coronal section - bone window) presenting a hypodense lesion in the left mandibular body, which expands the cortical bones without perforation.



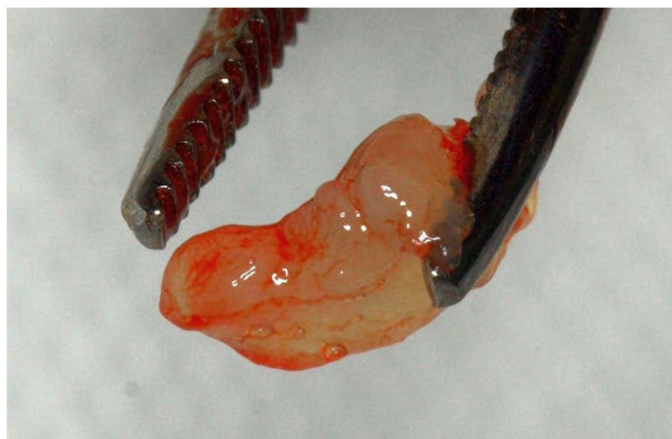

Figure 3. Gross examination of the biopsy specimen showing a gelatinous and yellowish tissue (measuring 0.5 cm in its longest axis).

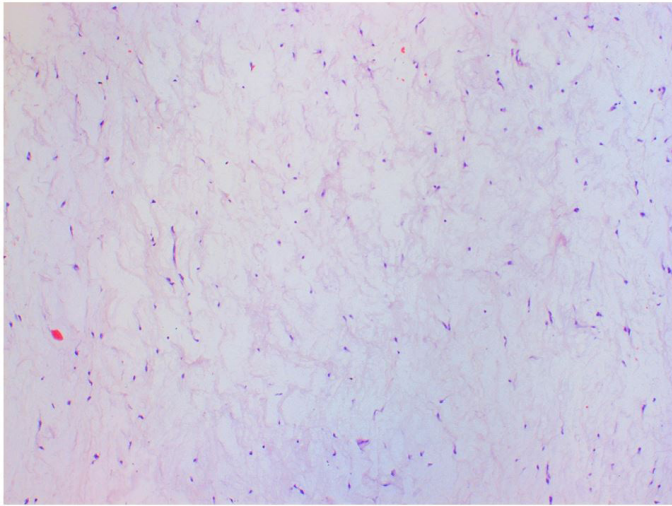

Figure 4. The myxomatous tissue with fusiform cells interspersed by thin collagen fibers (H&E, 100X).

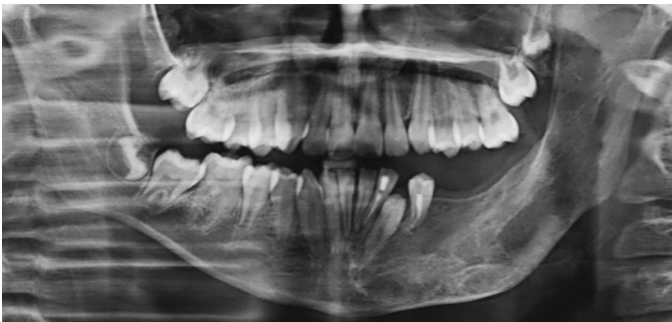

Figure 5. Panoramic radiograph after 4 months of the treatment. Bone formation can be observed in the posterior region of the mandible.

spindle-shaped cells dispersed in an abundant myxoid extracellular matrix. Clinically, it is locally aggressive and infiltrates the adjacent structures. The maxillary lesions usually extend to the maxillary sinus, and the mandibular ones surround the mandibular canal. Such a tumor is sporadic in children under 12 years old, being more common between 20 and 40 years of age. Radiographically, OM presents as a well-delimited osteolytic lesion. The “soap-bubble, honeycomb or tennis-racket trabeculation” appearance can be observed.^{1-3,5-8} The case presented herein shows an OM affecting the mandible of a 9yo girl. The tumor caused a mild facial asymmetry on the left side of the face due to the enlargement of the left mandibular body, but there was no alteration of the oral mucosa.

Due to the OM biological behavior, some benign or even malignant odontogenic tumors and other maxillary lesions such as central giant cell granuloma

are included as differential diagnoses.³ In the present case, ameloblastic fibroma (AF) was one of the hypotheses due to the patient’s age. Such a tumor is more frequent in young patients, presents slow and painless growth, and the posterior region of the mandible is mostly affected. The AF radiographic images vary from well-defined and small unilocular radiolucent lesions to a multilocular pattern. Impacted teeth (usually the first or the second permanent molar) are present in 80% of cases, and root resorption and cortical perforation are uncommon.⁵ Ameloblastoma (AB) was another highly-considered hypothesis, which occurs more frequently in the posterior region of the mandible, and the “soap bubble” and “honeycomb” radiographic patterns are also usually present. However, the age of our patient was out of the ameloblastoma epidemiologic features. Moreover, root reabsorption, which is common in large ameloblastoma, was not observed in our case.^{5,9} During the incisional biopsy, a bright-yellowish and gelatinous tissue was removed, which indicates a striking macroscopic feature of OM (Figure 2). This finding associated with radiographic features led us to consider OM as the main diagnostic hypothesis.

The therapeutic option for odontogenic tumors in children should consider aesthetic and functional aspects, especially for OM, which is a locally aggressive benign tumor. The surgical approach ranges from conservative enucleation to radical resection with adequate surgical margins to avoid recurrences.^{4,7} Kansy et al.³ performed a literature review of OM and added 4 cases affecting the maxilla. These authors showed a trend to perform radical surgeries in adults, while conservative approaches such as enucleation and curettage of the lesion are recommended for children. The recurrence rates were similar comparing enucleation and partial maxillectomy.³ Subramaniam et al.⁴ warned surgeons of the impact on both the growth and the function of the jaw bones and surrounding structures when radical procedures are performed in children.

Also, conservative management may result in acceptable recurrence rates with less morbidity. In this case, however, a long-term close follow-up is mandatory, as the presence of cortical (lingual and basal) remnants allowed the conservative approach represented by enucleation and vigorous curettage. After 6 months, a satisfactory bone formation was

observed, including the height of the mandible bone (Figure 5). The patient is currently under a close follow-up.

In conclusion, OM exhibits aggressive local behavior, and large resections are more frequently indicated. However, in exceptional cases such as the subject of this case report, a conservative approach (enucleation and vigorous curettage) can be an option to avoid facial and functional deformities. A close follow-up is mandatory to diagnose possible recurrences.

The patient's father signed an informed consent authorizing the publication of this report as well as the images. The present case report is exempt from approval from an ethics committee.

REFERENCES

1. Toro MDC, Barreto IS, Amstalden EM, Chone CT, Pfeilsticker LN. Odontogenic myxoma in children: a case report and literature review. *Case Rep Oncol Med*. 2016;2016:9017421. PMID:27064694.
2. Kawase-Koga Y, Saijo H, Hoshi K, Takato T, Mori Y. Surgical management of odontogenic myxoma: a case report and review of the literature. *BMC Res Notes*. 2014;7(1):214. <http://dx.doi.org/10.1186/1756-0500-7-214>. PMID:24708884.
3. Kansy K, Juergens P, Krol Z, et al. Odontogenic myxoma: diagnostic and therapeutic challenges in paediatric and adult patients: a case series and review of the literature. *J Craniomaxillofac Surg*. 2012;40(3):271-6. <http://dx.doi.org/10.1016/j.jcms.2011.04.009>. PMID:21624835.
4. Subramaniam SS, Heggie AA, Kumar R, Shand JM. Odontogenic myxoma in the paediatric patient: a review of eight cases. *Int J Oral Maxillofac Surg*. 2016;45(12):1614-7. <http://dx.doi.org/10.1016/j.ijom.2016.07.007>. PMID:27515849.
5. Takata T, Slootweg PJ. Odontogenic and maxillofacial bone tumours. In: El-Naggar AK, Chan JK, Grandis JR, Takata T, Slootweg PJ, editors. *WHO classification of head and neck tumours*. 4th ed. Lyon: IARC Press; 2017. p. 215-230.
6. Wang K, Guo W, You M, Liu L, Tang B, Zheng G. Characteristic features of the odontogenic myxoma on cone beam computed tomography. *Dentomaxillofac Radiol*. 2017;46(2):20160232. <http://dx.doi.org/10.1259/dmfr.20160232>. PMID:27936914.
7. King TJ 3rd, Lewis J, Orvidas L, Kademani D. Pediatric maxillary odontogenic myxoma: a report of 2 cases and review of management. *J Oral Maxillofac Surg*. 2008;66(5):1057-62. <http://dx.doi.org/10.1016/j.joms.2008.01.023>. PMID:18423302.
8. Leiser Y, Abu-El-Naaj I, Peled M. Odontogenic myxoma: a case series and review of the surgical management. *J Craniomaxillofac Surg*. 2009;37(4):206-9. <http://dx.doi.org/10.1016/j.jcms.2008.10.001>. PMID:19027311.
9. Kim J, Nam E, Yoon S. Conservative management (marsupialization) of unicystic ameloblastoma: literature review and a case report. *Maxillofac Plast Reconstr Surg*. 2017;39(1):38. <http://dx.doi.org/10.1186/s40902-017-0134-0>. PMID:29302587.

Author contributions: Oliveira SV, Alves FA and Gallo CB were in charge of the patient's care and wrote the manuscript. Rocha AC and Cecchetti MM. performed the surgical procedure and follow-up the patient. All authors collectively proofread and approved the manuscript for publication.

Conflict of interest: None

Financial support: None

Submitted on: June 11th, 2018

Accepted on: August 6th, 2018

Correspondence

Fábio Abreu Alves

Stomatology Department - A.C. Camargo Câncer Center

Rua Prof. Antônio Prudente, 211 – Liberdade – São Paulo/SP – Brazil

CEP: 01509-010

Phone: +55 (11) 2189-5129/Fax: +55 (11) 2189-5133

falves@accamargo.org.br