



Autopsy and Case Reports

ISSN: 2236-1960

Hospital Universitário da Universidade de São Paulo

Singh, Vikram; Gupta, Kirti; Salunke, Pravin
Monostotic craniofacial fibrous dysplasia: report of two cases with interesting histology
Autopsy and Case Reports, vol. 9, no. 2, e2018092, 2019, April-June
Hospital Universitário da Universidade de São Paulo

DOI: <https://doi.org/10.4322/acr.2018.092>

Available in: <https://www.redalyc.org/articulo.oa?id=576068275010>

- How to cite
- Complete issue
- More information about this article
- Journal's webpage in redalyc.org

UABM [redalyc.org](https://www.redalyc.org)

Scientific Information System Redalyc
Network of Scientific Journals from Latin America and the Caribbean, Spain and Portugal

Project academic non-profit, developed under the open access initiative

Monostotic craniofacial fibrous dysplasia: report of two cases with interesting histology

Vikram Singh^a , Kirti Gupta^a , Pravin Salunke^b 

How to cite: Singh V, Gupta K, Salunke P. Monostotic craniofacial fibrous dysplasia: report of two cases with interesting histology. 2019;9(2):e2018092. <https://doi.org/10.4322/acr.2018.092>

ABSTRACT

Fibrous dysplasia (FD) is a relatively rare osseous disease of unknown etiology, wherein the normal bone is replaced by collagen-rich tissue, comprising of fibroblasts and variably abundant immature woven bone. Clinically, it may involve a single bone or multiple bones. It commonly arises in the jaw bone, skull, rib, and proximal femur. Those arising in the skull and the jaw are together termed “craniofacial fibrous dysplasia.” The differential diagnosis at this location includes meningioma and metastatic carcinoma. In this report, we highlight two diagnostically challenging cases presenting with orbital swelling and headache as the main complaints. Our first case was misinterpreted as meningioma on intraoperative squash smear, and paraffin sections revealed characteristic features of FD. The second case highlights the morphological feature of non-specific cystic degeneration occurring in FD. Radiographs in such cases show cystic swelling, which is indicative of a secondary aneurysmal bone cyst.

Keywords: Fibrous Dysplasia, Monostotic; Meningioma; Bone Cysts, Aneurysmal.

INTRODUCTION

Fibrous dysplasia (FD) is a benign intramedullary fibro-osseous lesion, which is regarded as a bone developmental anomaly characterized by replacement of normal bone and its marrow by variably abundant immature woven bone.^{1,2} Clinically, it may involve single bone (monostotic disease) or multiple bones (polyostotic disease).³ It commonly arises in the jaw bone, skull, rib, and proximal femur. Those arising in the skull and jaw are together termed “craniofacial fibrous dysplasia.”³ The associated clinical symptoms depend upon the affected bone or bones.⁴

In this report, we highlight the two diagnostically challenging cases presenting with orbital swelling and the history of headache. Our first case was misinterpreted as meningioma on intraoperative squash smear and paraffin sections revealed characteristic features of FD. The second case highlights the rare morphological feature of cystic degeneration occurring in FD. Radiographs in such case show cystic swelling, which is indicative of a secondary aneurysmal bone cyst.⁵ Cortical destruction with soft tissue extension is usually indicative of malignant transformation and thus needs a thorough histological assessment.⁶

^a Postgraduate Institute of Medical Education and Research (PGIMER), Departments of Histopathology. Chandigarh, India.

^b Postgraduate Institute of Medical Education and Research (PGIMER), Departments of Neurosurgery. Chandigarh, India.



CASE REPORT

Case #1

A 35-year-old female presented with left fronto-orbital swelling of 10 years' duration. She had progressive deterioration of vision in the left eye for 1.5 years, and could barely perceive hand movements close to face. The proptosis increased over the last month. The left eye was displaced inferiorly and medially. No endocrine abnormalities were detected. Radiology revealed a lesion involving the orbital roof, the frontal bone, and the sphenoid wing (Figures 1A and 1B).

The patient was operated on through a twin-piece craniotomy. Intraoperatively, the lesion was found to be of variable consistency with fibrous, fleshy, and cystic areas. The morphological features at the time of the intraoperative frozen section suggested a meningioma (Figures 2A and 2B).

However, the paraffin sections revealed a cellular lesion characterized by sheets of fibroblastic cells on a low magnification, which closely resembled a meningioma (Figure 2C). Intimately admixed within these fibroblast-rich islands were small trabeculae of irregularly shaped immature woven bone devoid of osteoblastic rimming, which were noted on a higher magnification (Figure 2D). The central portion in some of these small trabeculae revealed calcification

that mimicked psammoma bodies of meningioma, which perhaps are a diagnostic pitfall. Mitosis was extremely rare. Postoperatively the patient improved cosmetically, and her vision improved marginally. The histological features are characteristic as encountered in craniofacial FD.

Case #2

A 16-year-old male presented with a history of headache and swelling over the right supraorbital region of 25 days' duration. There was no history of diplopia, nystagmus, or blurred vision. On examination, there was a fixed, non-tender, hard, bony bulge present over the right supraorbital region.

Computed tomography showed a bony expansion and the presence of multiloculated cystic swelling in the orbital part of the right frontal bone, suggestive of an aneurysmal bone cyst (Figures 3A and 3B). With the working diagnosis of a right supra-orbital aneurysmal bone cyst, a right fronto temporoparietal craniotomy with right orbital roof and lateral wall removal were performed.

Sections examined from the excised part of the frontal bone showed a normal cortical bone at the periphery, while a lesional tissue was identified in the center (Figure 4A). This center lesion revealed numerous irregular-shaped trabeculae of immature woven bone without osteoblastic rimming (Figures 4B and 4C). Large areas of cystic degeneration were also identified (Figure 4D).

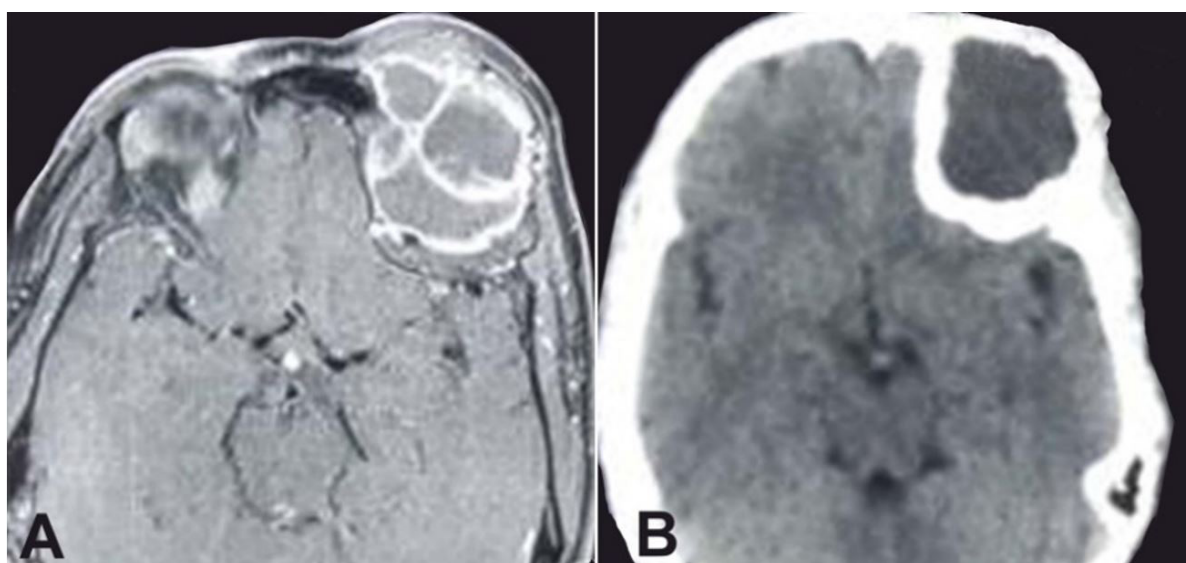

Figure 1. Radiological findings of case #1. **A** – Brain axial magnetic resonance image after injection of medium contrast showing heterogeneous enhancing of an orbital mass displacing the globe anteriorly and inferolaterally; **B** – Axial brain computed tomography image showing expansive lytic bony lesion involving the superior and lateral walls of the orbit.

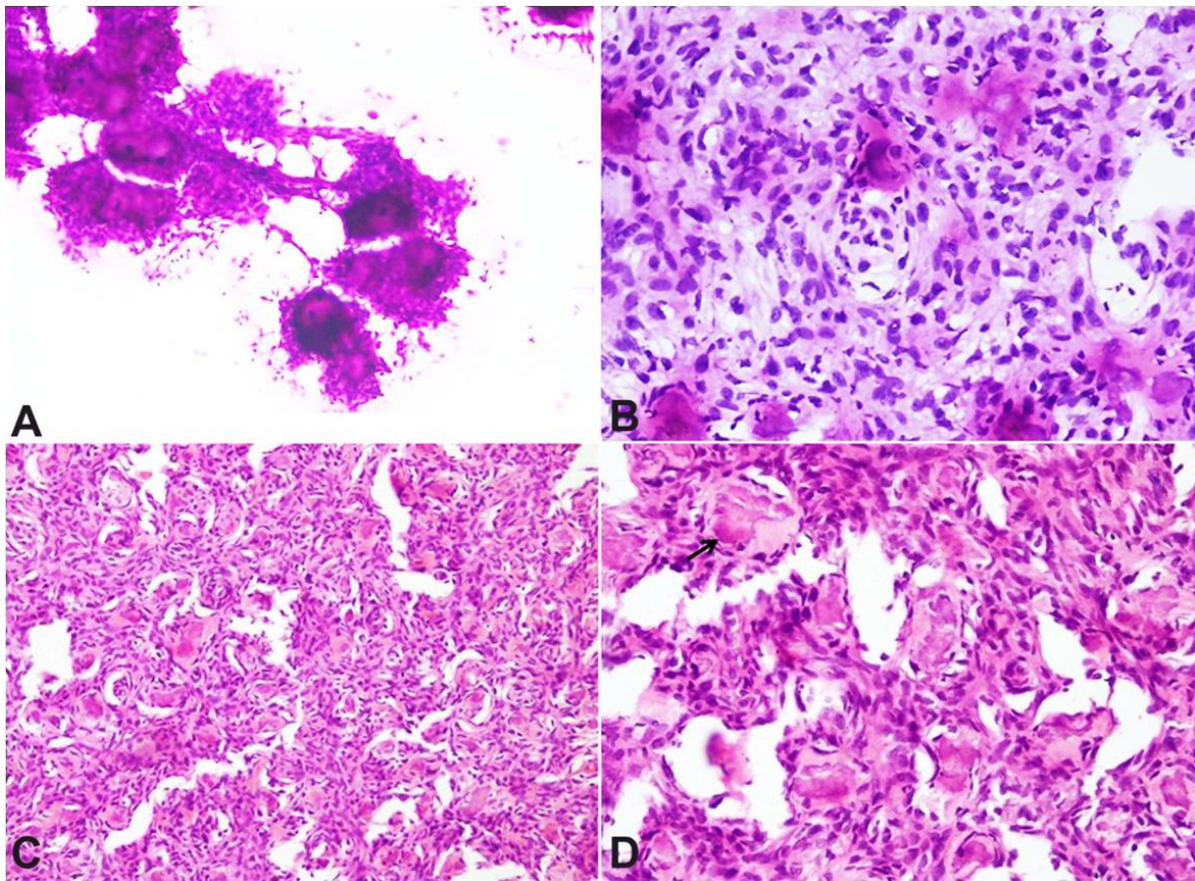

Figure 2. Photomicrographs of the surgical specimen. **A** – Intra-operative squash smear demonstrating trabeculae of woven bone resembling psammoma bodies of meningioma (H&E; 20X); **B** – Frozen section demonstrating fibroblastic islands with interspersed trabeculae of woven bone interpreted as meningioma; **C** – Low magnification depicting fibroblast-rich islands interrupted by osseous tissue closely mimicking meningioma (H&E; 10X); **D** – Irregularly shaped trabeculae of woven bone constituting the osseous element on high magnification. Calcification is seen within some of the trabeculae (arrow) resembling psammoma bodies of meningioma (H&E; 40X).

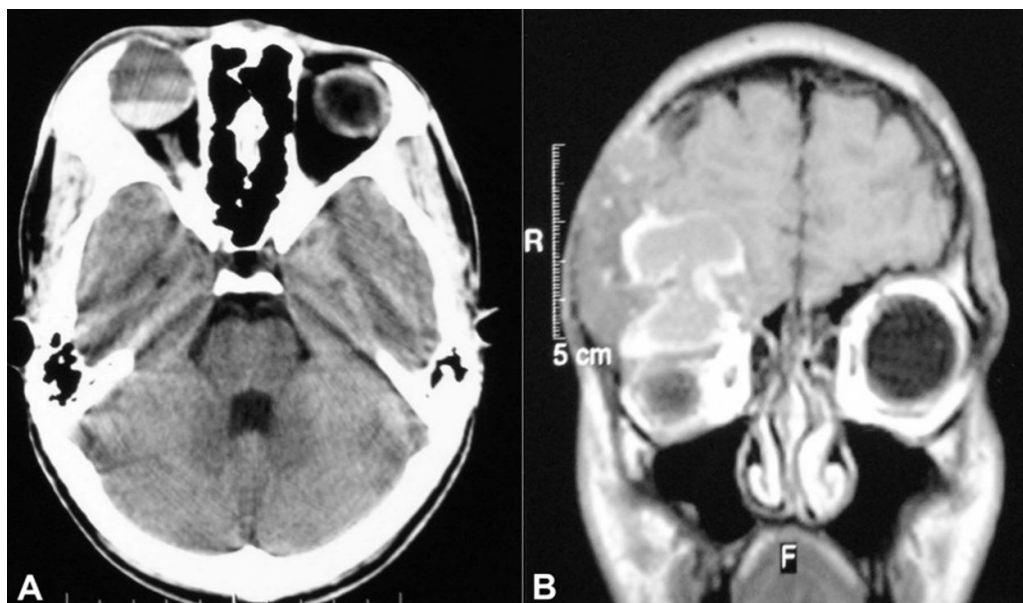

Figure 3. Radiological findings of case study #2. **A** – Brain axial computed tomography image showing a bony expansion of the right greater wing of the sphenoid and lateral wall of orbit; **B** – Post gadolinium magnetic resonance imaging showing expansion of the orbital roof and lateral wall with a lesion partially enhanced after the contrast injection, expanding into the orbital cavity and the sub-frontal region. R: right; F: Front.

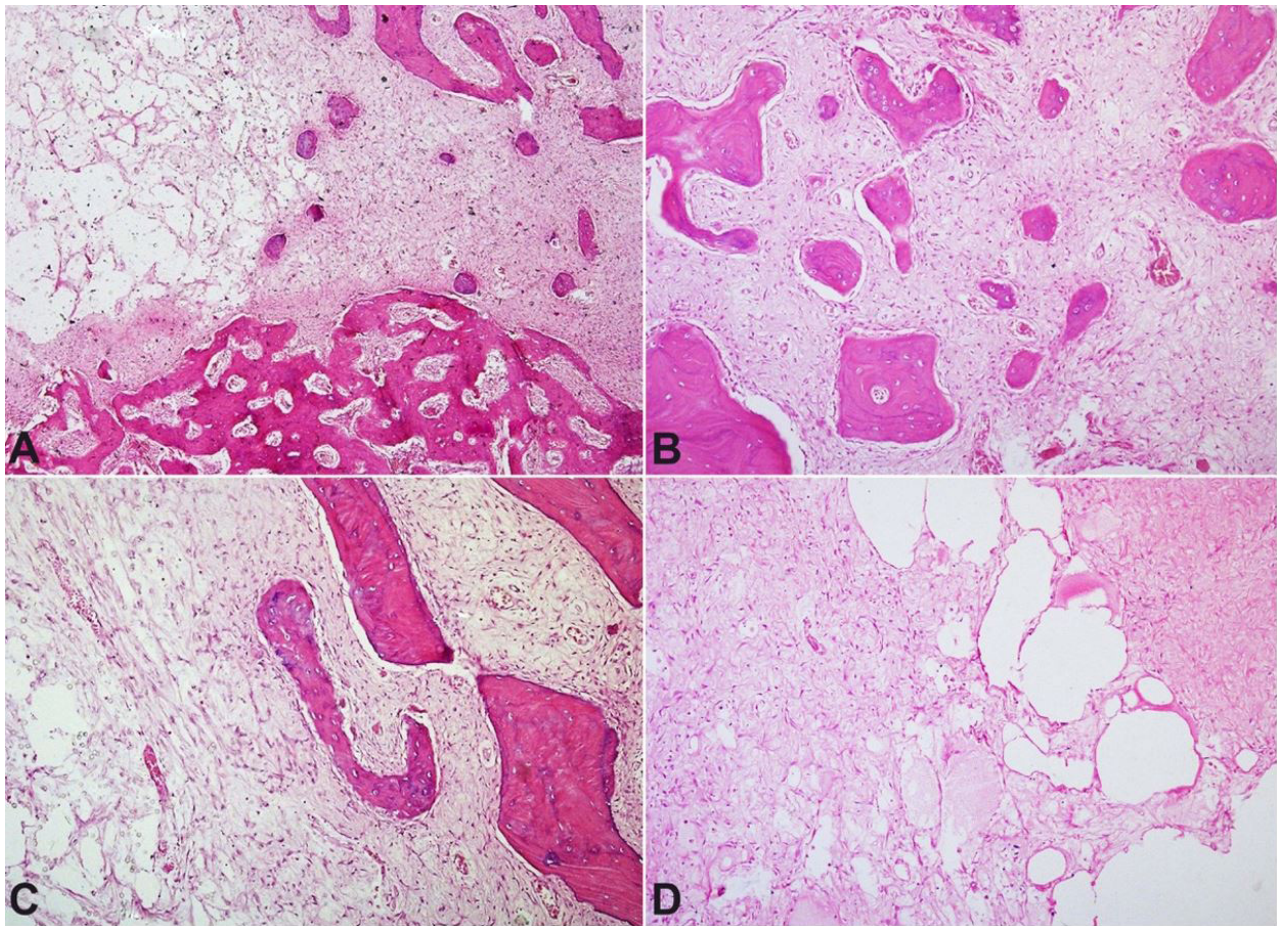

Figure 4. Photomicrograph showing histological findings of case study #2. **A** – Scanner view magnification showing three distinct areas within the lesion (H&E; 2X); **B** – Irregularly shaped trabeculae of woven bone constituting the osseous element (H&E; 20X); **C** – Bone trabeculae are devoid of osteoblastic rimming, on high magnification (H&E; 40X); **D** – Large areas of cystic degeneration are evident (H&E; 20X).

There were no features to suggest an aneurysmal bone cyst, such as blood-filled cystic spaces separated by a spindle cell and multinucleated giant cells.

Based on the histomorphological features, diagnosis of fibrous dysplasia with secondary cystic change was made. Postoperatively, the patient presented a cosmetic improvement and has been symptom-free for the year following surgery.

DISCUSSION

FD is a developmental tumor-like condition and still remains as a clinicopathologic challenge for many reasons. This is because it may present with clinical and radiographic features that border with other benign fibro-osseous lesions of the skeleton, and occasionally it may be confused with certain elusive types of malignancies.⁷

The radiological presence of cortical destruction is a harbinger of malignant transformation in patients with FD. This is particularly noted in patients with craniognathic disease who undergo radiotherapy of the affected area. Osteosarcoma accounts for more than half of all the malignant neoplasms in FD, followed by fibrosarcoma and chondrosarcoma, secondary angiosarcomas, and a malignant fibrous histiocytoma.^{8,9} Secondary cystic degeneration within FD rarely occurs, and is radiologically interpreted as a secondary aneurysmal bone cyst.⁵

Intraosseous sphenoid wing meningioma can closely mimic FD both clinically and radiologically.¹⁰ The microscopy at a low magnification closely mimics a meningioma and is easy to misdiagnose; however, the characteristic features of meningioma—such as a whorling pattern, a syncytial arrangement, and bland nuclear features—are typically absent. The

key morphological features of FD include trabeculae of immature woven bone without osteoblastic rimming, which sometimes closely mimics whorls and psammoma bodies of meningioma.¹⁰

The metastatic carcinoma is another close differential at this site. However, the epithelial nature of neoplastic cells encountered in a metastatic carcinoma is the distinguishing factor.

Non-epithelial-lined cysts occasionally occur in association with various benign and malignant bone lesions; including FD, giant cell tumor, chondroblastoma, ossifying fibroma, benign osteoblastoma, cemento-osseous dysplasia, and osteosarcoma. These cysts vary in nature; some are aneurysmal bone cysts, while others include simple bone cysts or non-specific cystic degenerations. Non-specific cystic degeneration within FD have been occasionally described in earlier reports.¹¹ In the second case study, FD with non-specific cystic degeneration presented as a rapidly growing scalp mass and mimicked an aneurysmal bone cyst on radiology.

Complete surgical resection is recommended for patients with rapidly expanding FD or with lesions that encroach on the orbit as noticed in case study #1. The growth of FD often tends to stabilize, and occasionally stops when skeletal maturity is attained; hence, surgical intervention in children and adolescents with more extensive lesions should be delayed as long as possible. Radiation therapy is contraindicated owing to the increased risk of malignant transformation. Long-term clinical and radiographic follow-up is recommended in patients with FD.¹²

CONCLUSION

FD presenting as fronto-orbital swelling requires careful evaluation by an experienced team of clinicians, radiologists, and pathologists to ensure that it is not overtreated as a malignancy, or misdiagnosed as an aneurysmal bone cyst or meningioma.

REFERENCES

1. Waldron CA, Giansanti JS. Benign fibro-osseous lesions of the jaws: a clinical-radiologic-histologic review of sixty-five cases. II. Benign fibro-osseous lesions of periodontal ligament origin. *Oral Surg Oral Med Oral Pathol.* 1973;35(3):340-50. [http://dx.doi.org/10.1016/0030-4220\(73\)90072-8](http://dx.doi.org/10.1016/0030-4220(73)90072-8). PMID:4510606.
2. Waldron CA, Giansanti JS, Browand BC. Sclerotic cemental masses of the jaws (so-called chronic sclerosing osteomyelitis, sclerosing osteitis, multiple enostosis, and gigantiformcementoma. *Oral Surg Oral Med Oral Pathol.* 1975;39(4):590-604. [http://dx.doi.org/10.1016/0030-4220\(75\)90201-7](http://dx.doi.org/10.1016/0030-4220(75)90201-7). PMID:1054467.
3. Alawi F. benign fibro-osseous diseases of the maxillofacial bones. a review and differential diagnosis. *Am J Clin Pathol.* 2002;118(1, Suppl):S50-70. PMID:14569813.
4. Feller L, Wood NH, Khammissa RA, Lemmer J, Raubenheimer EJ. The nature of fibrous dysplasia. *Head Face Med.* 2009;5(1):22-7. <http://dx.doi.org/10.1186/1746-160X-5-22>. PMID:19895712.
5. Lee HS, Koh YC, Roh HG, Park HK, Kim SY. Secondary aneurysmal bone cyst in a craniofacial fibrous dysplasia: case report. *Brain Tumor Res Treat.* 2018;6(2):86-91. <http://dx.doi.org/10.14791/btrt.2018.6.e15>. PMID:30381923.
6. Muthusamy S, Subhawong T, Conway SA, Temple HT. Locally aggressive fibrous dysplasia mimicking malignancy: a report of four cases and review of the literature. *Clin Orthop Relat Res.* 2015;473(2):742-50. <http://dx.doi.org/10.1007/s11999-014-3926-x>. PMID:25212962.
7. Ippolito E, Bray EW, Corsi A, et al. Natural history and treatment of fibrous dysplasia of bone: a multicenter clinicopathologic study promoted by the European Pediatric Orthopaedic Society. *J Pediatr Orthop B.* 2003;12(3):155-77. PMID:12703030.
8. Doganavsargil B, Argin M, Keceli B, Sezak M, Sanli UA, Oztop F. Secondary osteosarcoma arising in fibrous dysplasia, case report. *Arch Orthop Trauma Surg.* 2009;129(4):439-44. <http://dx.doi.org/10.1007/s00402-008-0669-8>. PMID:18560851.
9. DeMers Riddle NM, Yamauchi H, Caracciolo JT, et al. Chondrosarcoma arising in fibrous dysplasia: a case report and review of the current literature. *Pathol Lab Med Int.* 2009;1:1-6. <http://dx.doi.org/10.2147/PLMI.S5930>.
10. Shaftel SS, Alameddine RM, Oh SR, et al. Intraosseous meningioma masquerading as fibrous dysplasia. *Diagn Pathol: Open Access.* 2016;1(1):104.
11. Nadaf A, Radhika M, Paremala K, Srinath N. Monostotic fibrous dysplasia with nonspecific cystic degeneration: a case report and review of literature. *J Oral Maxillofac Pathol.* 2013;17(2):274-80. <http://dx.doi.org/10.4103/0973-029X.119765>. PMID:24250093.
12. Waldron CA. Fibro-osseous lesions of the jaws. *J Oral Maxillofac Surg.* 1993;51(8):828-35. [http://dx.doi.org/10.1016/S0278-2391\(10\)80097-7](http://dx.doi.org/10.1016/S0278-2391(10)80097-7). PMID:8336219.

Author contributions: Singh V and Gupta K were the pathologists that conceptualized and prepared the manuscript. Salunke P was the treating surgeon. All authors collectively proofread the manuscript and approved it for publication.

The authors retain an informed consent signed by the patients and the manuscript is approved by the Institutional Ethics Committee.

Conflict of interest: None

Financial support: None

Submitted on: January 26th, 2019

Accepted on: March 31st, 2019

Correspondence

Kirti Gupta

Department of Histopathology - Postgraduate Institute of Medical Education and Research (PGIMER)

Sector 12, Chandigarh, India

CEP: 160012

Phone: +91 (172) 2755105 / Fax: 0172-2744401

kirtigupta10@yahoo.co.in