



Autopsy and Case Reports

ISSN: 2236-1960

Hospital Universitário da Universidade de São Paulo

Guha, Priyadarshini; Chowdhury, Zachariah  
Metastasis of mucinous breast carcinoma to the lower  
alveolus as initial presentation: a diagnostic dilemma  
Autopsy and Case Reports, vol. 12, e2021407, 2022  
Hospital Universitário da Universidade de São Paulo

DOI: <https://doi.org/10.4322/acr.2021.407>

Available in: <https://www.redalyc.org/articulo.oa?id=576069818057>

- How to cite
- Complete issue
- More information about this article
- Journal's webpage in [redalyc.org](https://www.redalyc.org)

The Redalyc logo consists of the word "redalyc" in a lowercase sans-serif font, with a red stylized graphic element resembling a lowercase 'r' or a flame to its right.

Scientific Information System Redalyc  
Network of Scientific Journals from Latin America and the Caribbean, Spain and  
Portugal

Project academic non-profit, developed under the open access initiative

## Metastasis of mucinous breast carcinoma to the lower alveolus as initial presentation: a diagnostic dilemma

Priyadarshini Guha<sup>1</sup> , Zachariah Chowdhury<sup>2</sup> 

**How to cite:** Guha P, Chowdhury Z. Metastasis of mucinous breast carcinoma to the lower alveolus as initial presentation: a diagnostic dilemma. Autops Case Rep [Internet]. 2022;12:e2021407. <https://doi.org/10.4322/acr.2021.407>

### ABSTRACT

Metastases in the oral cavity are rare and comprise approximately 1% of all oral malignancies. They usually involve the jaws but may also be found in the soft tissues and salivary glands. Women's most common metastatic malignancies are from primary breast cancers. However, metastasis of mucinous breast carcinoma to the lower alveolus mimicking an aggressive primary malignancy as the initial presentation is exceptionally uncommon. We describe the case of a 66-year-old lady with an ulceroproliferative growth in the right lower alveolus. The lesion eroded the mandible and involved the adjacent soft tissues with no prior history of lesion anywhere else. The lesion clinically mimicked a squamous cell carcinoma and masqueraded as a salivary gland mucinous adenocarcinoma on histopathology. The possibility of a metastatic lesion from the breast rather than a primary of the alveolus was also entertained, aided by the immunohistochemical findings of positivity of the tumor cells for GATA3. A positron emission tomography (PET) scan was undertaken to ascertain the primary site. It detected a hypermetabolic lesion in the left breast, which biopsy revealed mucinous breast carcinoma on histopathological evaluation. Metastasis of breast mucinous carcinoma by the hematogenous route is extremely rare; very few cases have been reported. This case illustrates the diagnostic challenges such a lesion can pose to the surgeon and the pathologist. In the advent of such lesions being the initial clinical presentation, a vigilant clinicopathological and radiological assessment is essential to detect the primary.

### Keywords

Adenocarcinoma, Mucinous; Breast; GATA3 Transcription Factor; Gingival; Jaw.

### INTRODUCTION

Mucinous breast cancer is a rare neoplasm of the breast, accounting for approximately 2% of all breast carcinomas.<sup>1</sup> It is a type of invasive breast carcinoma characterized by clusters of epithelial tumor cells floating in pools of extracellular mucin.<sup>2</sup> The initial presentation of such a neoplasm as a metastatic lesion in the lower alveolus is sporadic and can present as a

diagnostic peril. No prior history of any primary lesion elsewhere and negative findings on clinical examination confounds the diagnosis. The authors report this case to highlight and emphasize the role of histopathology, pathological awareness, and immunohistochemistry in resolving such situations and guide subsequent investigations to detect the primary.

<sup>1</sup> Superspeciality Cancer Institute, Department of Pathology, Lucknow, Uttar Pradesh, India

<sup>2</sup> Mahamana Pandit Madanmohan Malaviya Cancer Centre & Homi Bhaba Cancer Hospital, Department of Pathology, Varanasi, Uttar Pradesh, India



## CASE REPORT

A 66-year-old lady presented to our institute with chief complaints of non-healing ulcer, pain, and swelling in the right lower alveolus for one month. An ulceroproliferative growth measuring approximately 5cm x 3cm was seen on the right lower alveolus, extending from the right first premolar to the retromolar trigone. The lesion was firm in consistency, indurated, and not associated with bleeding. No palpable lymph nodes were identified. A contrast-enhanced computed tomography (CT) scan of the head and neck showed a destructive lytic lesion involving the ramus and the coronoid process of the mandible with soft tissue component involving masseter, masticator space, and medial pterygoid along with compressed D3 vertebrae and no significant lymph nodes. Clinically suspecting it to be a squamous cell carcinoma eroding the mandible, an incisional biopsy of the lesion was performed. The histopathological examination (HPE) revealed a tissue partly lined by hyperplastic mature stratified squamous epithelium, with the underlying

subepithelium exhibiting extracellular pools of mucin admixed with neoplastic cells in cohesive syncytial aggregates and glandular formations. The cells were round to oval and displayed regular nuclei and a moderate amount of cytoplasm. Marked nuclear pleomorphism was not identified (Figure 1).

The initial impression on the Hematoxylin and Eosin (H&E) stained slides was a mucinous adenocarcinoma. The IHC disclosed the neoplastic cells to be positive for CK7 and GATA3 and negative for CK20, CDX2, and TTF1 (Figure 2). Based on the histopathological findings and the immunophenotype, two possibilities were considered; the first was a primary mucinous adenocarcinoma of the minor salivary glands, and the second was a metastatic adenocarcinoma, probably of breast origin. A guiding remark in the HPE report mentioned a thorough investigation of the primary site.

The patient was then subjected to Fluorodeoxyglucose (FDG) Positron Emission Tomography (PET) scan for possible primary and initial staging. Apart from an FDG avid enhancing destructive lytic lesion involving

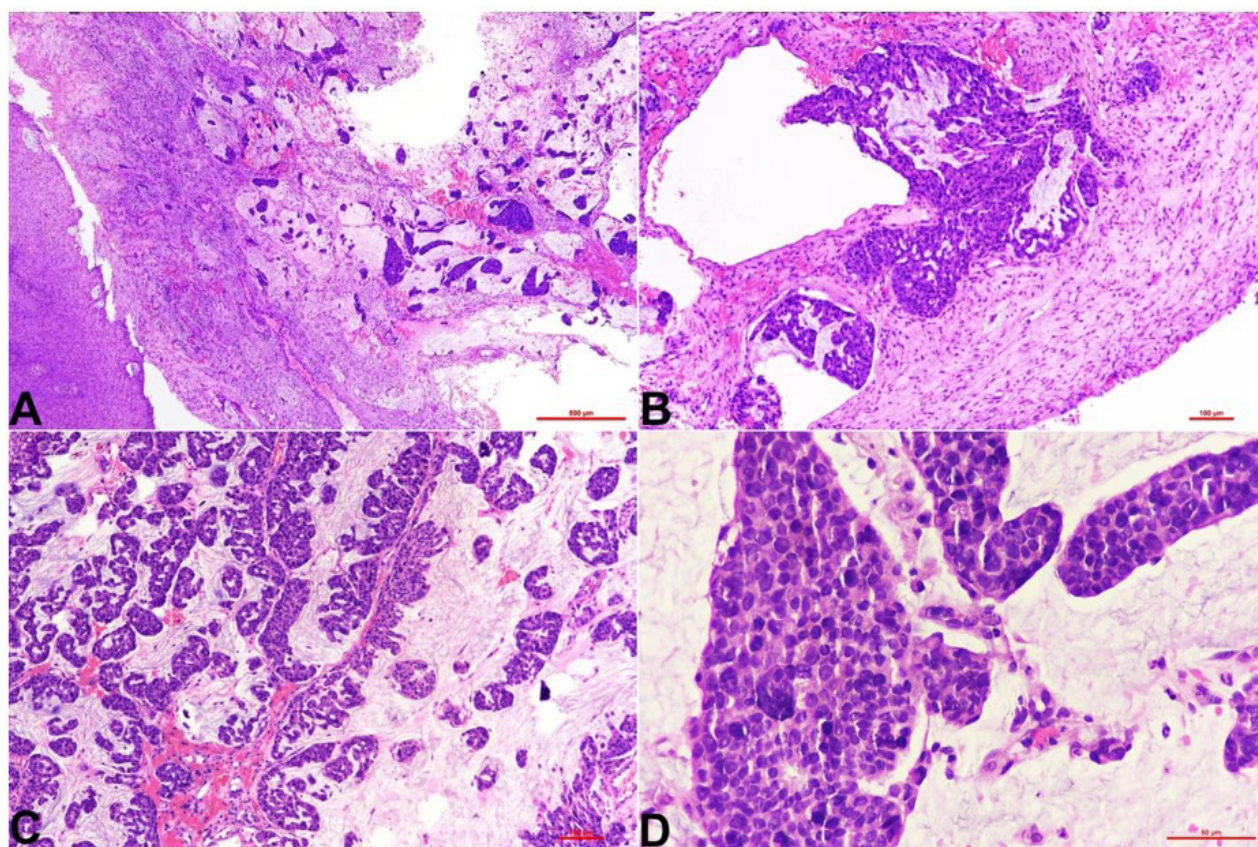

**Figure 1.** Photomicrographs of the histopathology of gingival soft tissue exhibiting hyperplastic uninvolved squamous mucosa with the subepithelial infiltration by tumor cells arranged in papillae and clusters embedded in pools of mucin; H&E stain, **A** - 4X, **B** and **C** - 10X, and **D** - 40X.



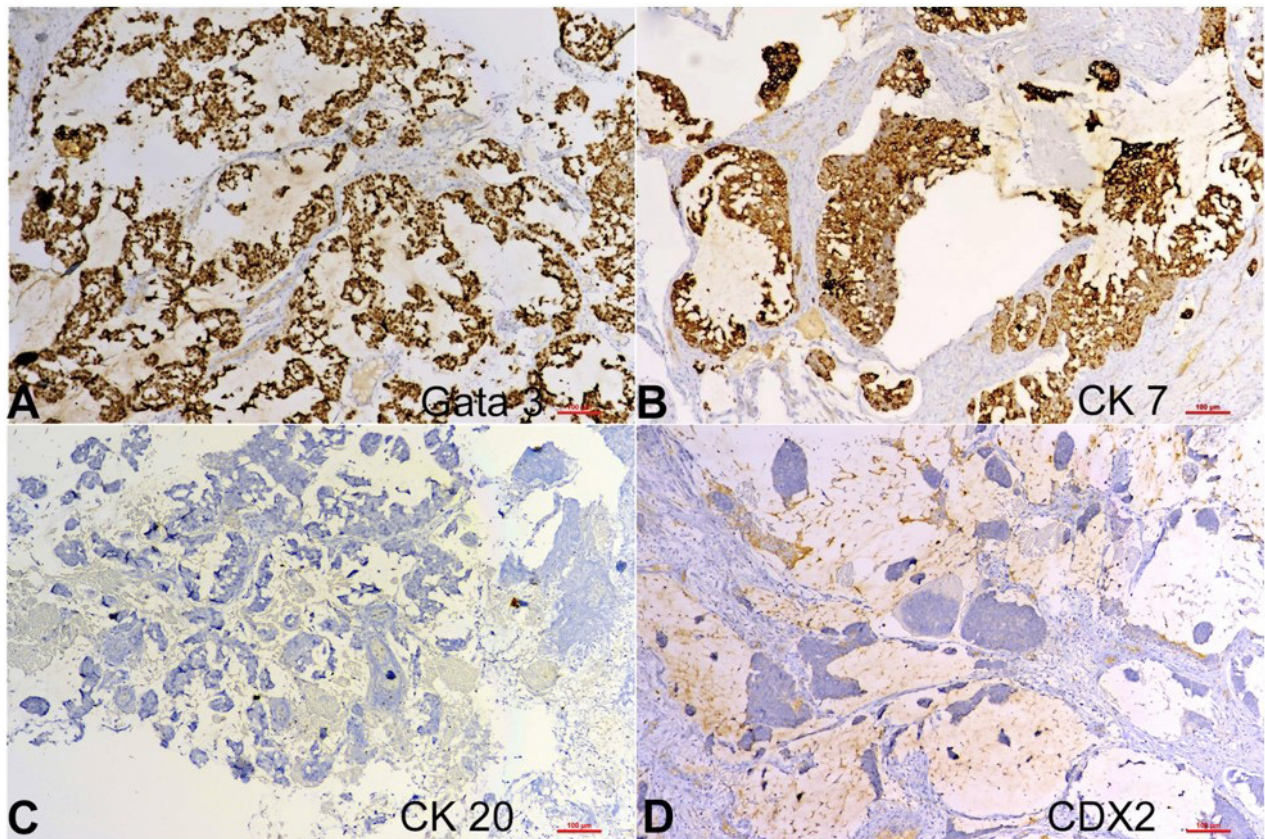

**Figure 2.** Photomicrographs of the tumor in Figure 1 displaying immunohistochemical positivity for **A** - GATA3 and **B** - CK7 and negativity for **C** - CK20 and **D** - CDX2; (**A, B, C, D**) 10X.

ramus and coronoid process of the right mandible with associated soft tissue component involving right masticator space, right masseter, medial pterygoid muscle, measuring 50 x 40 mm with SUVmax 7.78, the imaging modality also divulged an FDG avid heterogeneously enhancing mass in the outer quadrant of the left breast, measuring 45 x 40 mm with SUVmax 7.06. Hypermetabolic left axillary nodes and skeletal metastases involving lamina of C7, D1, and D3 vertebra, left acetabulum, bilateral iliac bones, sacrum, and right scapula with associated soft tissue components were also identified (Figure 3).

Subsequently, a core biopsy from the left breast mass was performed, HPE displayed extracellular mucin (> 90%) with few invasive tumor cells correlating with a diagnosis of mucinous breast carcinoma, grade 2. The tumor cells were diffusely positive for GATA3 on IHC (Figure 4).

The biomarker profile was both Estrogen receptor (ER) and Progesterone Receptor (PR) positive, with Her2/neu negativity. Thus, the patient was confirmed to suffer from mucinous carcinoma, grade 2 of the left breast, with metastasis to the right lower alveolus

and other sites. Given the widespread malignancy and unresectability of the alveolus lesion reaching above the zygoma and the retromandibular area, the treatment plan was modified to palliative chemotherapy and palliative radiotherapy to the mandible. A follow-up PET-CT scan done for evaluation of disease status after treating the patient with fulvestrant and anastrozole showed significantly reduced metabolic activity compared to the baseline parameters, exhibiting low-grade FDG uptake in the left breast mass - SUVmax 2.41 (previous SUVmax 7.06), low-grade FDG uptake in the lytic lesion of the mandible - SUVmax 3.92 (previous SUVmax 7.78) and low-grade FDG uptake in the left axillary nodes - SUVmax 2.35 (previous SUVmax 3.82).

## DISCUSSION

Pure mucinous carcinoma is an uncommon variant of breast carcinomas, characterized by clusters of generally small and uniform cells floating in large amounts of extracellular mucin. The mucinous component must constitute > 90% of the entire tumor for it to be termed a mucinous carcinoma; otherwise, the better terminology

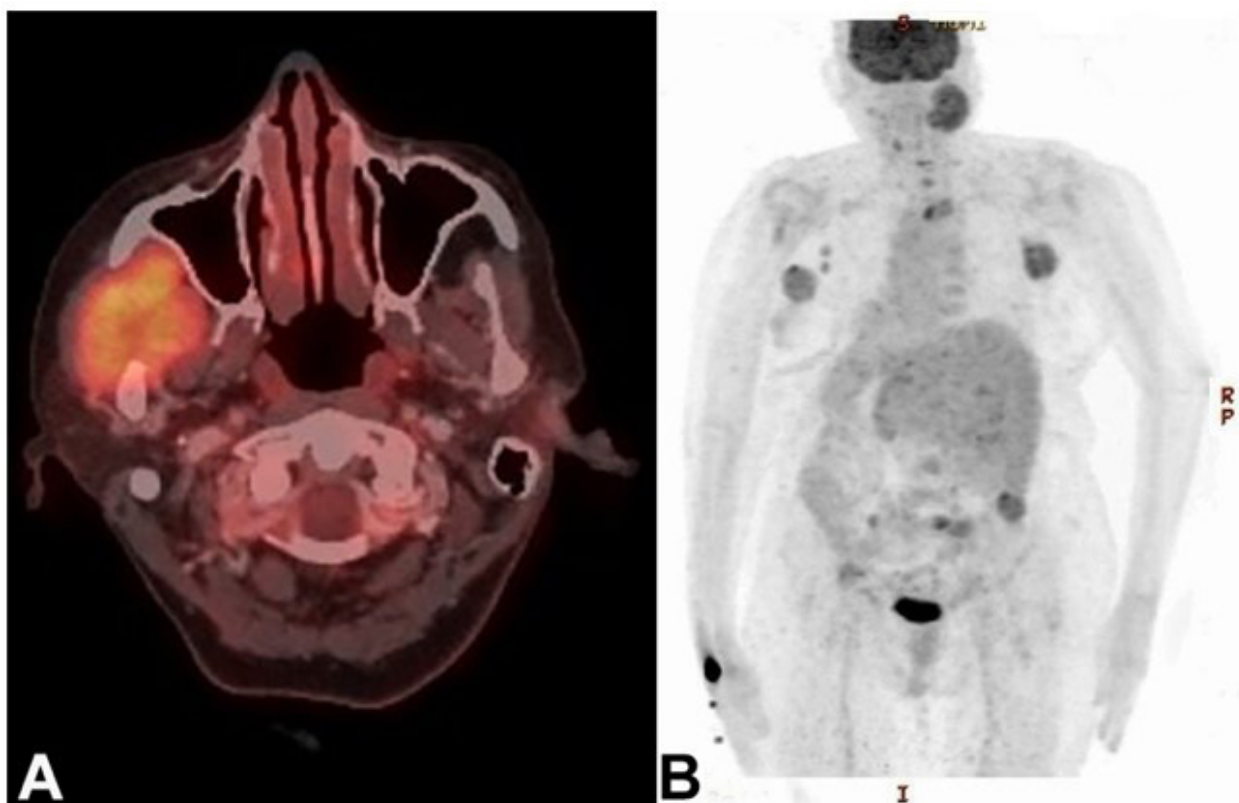

**Figure 3.** Positron emission tomography (PET) scan demonstrating: **A** - enhancing destructive lytic lesion involving ramus and coronoid process of the right mandible and adjacent soft tissues, and **B** - hypermetabolic left axillary nodes and skeletal metastases involving lamina of C7, D1, and D3 vertebra, left acetabulum, bilateral iliac bones, sacrum, and right scapula with associated soft tissue components.

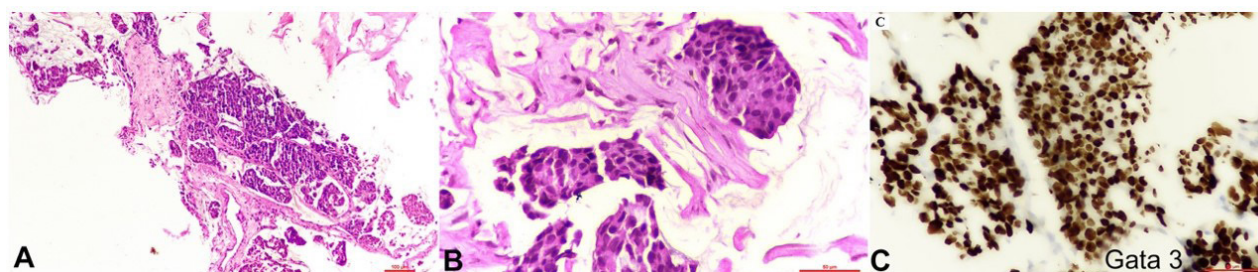

**Figure 4.** Photomicrographs of the histopathology of mucinous breast carcinoma showing **A** and **B** - tumor cells in extracellular pools of mucin (10X and 40X respectively); **B** - positive reaction for GATA3 on immunohistochemistry (40X).

is mixed or mucinous variant of invasive breast carcinoma. It mainly occurs in older women, with the median age of presentation being 71 years. Pathogenesis of mucinous carcinoma has revealed that it is a luminal A molecular subtype.<sup>3</sup> Grossly the tumor presents as a gelatinous nodule with pushing margins and viscous consistency. The size ranges from < 1 cm to > 20 cm. Histopathology has revealed mucinous carcinoma consisting of clusters of neoplastic cells floating in pools of extracellular mucin, partitioned by delicate fibrous septa containing capillary blood vessels. Individual tumor cells generally have low

to intermediate nuclear grades. As per the recent WHO classification of tumors of the breast, two morphological types are discerned, type-A (hypocellular) and type-B (hypercellular).<sup>4</sup> On IHC, mucinous carcinoma breast is positive for ER, PR, and Androgen Receptor in 80% of cases. Her2/neu overexpression is rare in mucinous carcinoma but is found in > 10% of mucinous carcinoma with micropapillary pattern.<sup>5</sup> The tumor in the present study satisfied the criteria for mucinous carcinoma and demonstrated positivity for ER, PR, and negativity for Her2/neu.



Involvement of the oral cavity by malignant metastatic tumors has been infrequently reported, only in 1% of all oral malignancies.<sup>6-8</sup> Soft tissues of the oral cavity are less frequently involved by metastatic malignant tumors as compared with the bone, and metastasis to the gingiva is very rare.<sup>9,10</sup> Metastasis to the oral cavity from the upper respiratory and upper gastrointestinal tracts are the most common.<sup>11</sup> Invasive breast carcinoma, regardless the type, is the most common type of breast malignancy reported in literature metastasizing to the gingival.<sup>10,11</sup> An extensive English literature review did not find gingival metastasis of mucinous breast carcinoma. Metastasis in mucinous breast carcinoma occurs at a lower frequency than other invasive carcinoma breast types.<sup>12</sup> Radiological evaluation of the gingival lesion helps assess the tumor's benign or malignant nature, location, and extent. However, imaging criteria are unable to distinguish a primary malignant tumor from a metastasis.<sup>13</sup> For accurate diagnosis the pathologist should be aware of the metastatic tumor that can mimic primary mucinous carcinoma of the salivary gland. All the criteria for the diagnosis of a metastatic tumor,<sup>14,15</sup> such as histological proof of the primary malignancy, the similarity of the histological type of the metastatic tumor with the primary neoplasm, and no direct extension from the primary tumor, are fulfilled by our case. The confusing aspect, in this case, was the primary presentation as a gingival ulceroproliferative lesion. No history of any breast lesion was known nor were any symptoms/signs related to a breast lesion from the patient registered. The diagnostic dilemma was confounded in such a scenario, with a histologic picture of mucinous carcinoma. The pathologist was, however aware enough to consider metastasis from the breast as one of the differential diagnoses, and consequently, IHC was taken help of. While encountering mucinous neoplasm at unusual sites, the possibility of metastasis should not be ignored. Though GATA3 was positive on IHC, it did not conclusively rule out salivary gland malignancy, although favoring the notion of metastasis from the breast. The case was discussed with the head and neck surgeon, and the importance of further imaging investigation, such as PET-CT, was emphasized for delineation of the nature of the lesion as a metastatic/primary. Thus, the role of histopathology and the awareness of the pathologist cannot be understated.

Mucinous carcinoma otherwise has a favorable prognosis with an excellent 5-year disease-free survival.<sup>16</sup> For the patients with metastatic lesions of the

oral cavity, the prognosis is usually poor mainly because of the delay in detecting the lesions. The survival time for patients with oral metastatic tumors is six to seven months on average, with about 70% of patients succumbing within one year of diagnosis.<sup>17</sup> In our case, the patient was treated with palliative chemotherapy and palliative radiotherapy, and a follow-up PET-CT scan was done for the disease evaluation, and evinced significantly reduced metabolic activity compared to pretreatment values.

To conclude, the authors wish to highlight the sporadic phenomenon of gingival metastasis of breast mucinous carcinoma as the initial presentation and the inherent diagnostic quandaries. It is to be remembered that an oral lesion may be the first sign of a distant malignancy. In the conservative Indian scenario, sometimes a history of breast lesion may not be forthcoming due to various non-medical reasons. In such a situation, it is pertinent that a meticulous examination is not missed by the clinician. Even in the setting of a negative prior history, pathological awareness and acumen are of paramount importance to apprehend such an unusual diagnosis, either on HPE or cytopathology. Metastasis should be in the differential diagnosis of an oral lesion if not conforming to conventional histology. It should be borne in mind that a breast primary may masquerade pathologically as a salivary gland neoplasm and take everyone for a ride. Therein lies the significance of a vigilant clinico-radio-pathological assessment.

## REFERENCES

1. Dumitru A, Procop A, Iliesiu A, et al. Mucinous breast cancer: a review study of 5 year experience from a hospital-based series of cases. *Maedica*. 2015;10(1):14-8. PMID:26225144.
2. Budzik MP, Fudalej MM, Badowska-Kozakiewicz AM. Histopathological analysis of mucinous breast cancer subtypes and comparison with invasive carcinoma of no special type. *Sci Rep*. 2021;11(1):5770. <http://dx.doi.org/10.1038/s41598-021-85309-z>. PMID:33707745.
3. Weigelt B, Horlings HM, Kreike B, et al. Refinement of breast cancer classification by molecular characterization of histological special types. *J Pathol*. 2008;216(2):141-50. <http://dx.doi.org/10.1002/path.2407>. PMID:18720457.
4. Bae SY, Choi MY, Cho DH, Lee JE, Nam SJ, Yang JH. Mucinous carcinoma of the breast in comparison with invasive ductal carcinoma: clinicopathologic characteristics and prognosis. *J Breast Cancer*. 2011;14(4):308-13. <http://dx.doi.org/10.4048/jbc.2011.14.4.308>. PMID:22323918.

5. Natal RA, Derchain SF, Pavanello M, Paiva GR, Sarian LO, Vassallo J. Expression of unusual immunohistochemical markers in mucinous breast carcinoma. *Acta Histochem.* 2017;119(3):327-36. <http://dx.doi.org/10.1016/j.acthis.2017.03.002>. PMID:28336164.
6. Wu Z, Tang J, Li Y, Lu H, Xu J, Lv D. Successful management of rare gingival metastasis from gastric adenocarcinoma: a case report and literature review. *World J Surg Oncol.* 2017;15(1):141. <http://dx.doi.org/10.1186/s12957-017-1215-3>. PMID:28764790.
7. Murillo J, Bagan JV, Hens E, Diaz JM, Leopoldo M. Tumors metastasizing to the oral cavity: a study of 16 cases. *J Oral Maxillofac Surg.* 2013;71(9):1545-51. <http://dx.doi.org/10.1016/j.joms.2013.03.017>. PMID:23800673.
8. Owosho AA, Xu B, Kadempour A, et al. Metastatic solid tumors to the jaw and oral soft tissue: a retrospective clinical analysis of 44 patients from a single institution. *J Craniomaxillofac Surg.* 2016;44(8):1047-53. <http://dx.doi.org/10.1016/j.jcms.2016.05.013>. PMID:27270028.
9. Alath P, Kapila K, Hussein S, et al. Parotid gland metastasis of breast cancer diagnosed on fine needle aspiration cytology: case report and review of literature. *Cytopathology.* 2014;25(5):346-8. PMID:24138676.
10. Varghese G, Singh SP, Sreela LS. A rare case of breast carcinoma metastasis to mandible and vertebrae. *Natl J Maxillofac Surg.* 2014;5(2):184-7. <http://dx.doi.org/10.4103/0975-5950.154832>. PMID:25937731.
11. Kechagias N, Ntomouchtsis A, Patrikidou A, Christoforidou B, Andreadis C, Vahtsevanos K. Metastasis of a ductal breast carcinoma to the buccal mucosa of the mandible with tooth involvement. *Oral Maxillofac Surg.* 2012;16(4):377-81. <http://dx.doi.org/10.1007/s10006-011-0300-y>. PMID:22083239.
12. Ha KY, Deleon P, Deleon W. Invasive mucinous carcinoma of the breast. *Proc Bayl Univ Med Cent.* 2013;26(3):295-7. <http://dx.doi.org/10.1080/08998280.2013.11928989>. PMID:23814397.
13. Spreafico R, Nicoletti G, Ferrario F, Scanziani R, Grasso M. Parotid metastasis from renal cell carcinoma: a case report and review of the literature. *Acta Otorhinolaryngol Ital.* 2008;28(5):266-8. PMID:19186459.
14. Pozzi EC, Altermatt HJ, Rees TD, Bornstein MM. Exophytic mass of the gingiva as the first manifestation of metastatic pulmonary adenocarcinoma. *J Periodontol.* 2008;79(1):187-91. <http://dx.doi.org/10.1902/jop.2008.070246>. PMID:18166110.
15. Baum SH, Mohr C. Metastases from distant primary tumours on the head and neck: clinical manifestation and diagnostics of 91 cases. *Oral Maxillofac Surg.* 2018;22(2):119-28. <http://dx.doi.org/10.1007/s10006-018-0677-y>. PMID:29344820.
16. Gök M, Topal U, Öz B, Akgün H, Akcan AC, Sözüer EM. Comparison of clinical features and treatment results of mix mucinous carcinomas and other atypical carcinomas of the breast. *Eur J Breast Health.* 2019;15(4):222-8. <http://dx.doi.org/10.5152/ejbh.2019.5032>. PMID:31620680.
17. Poulias E, Melakopoulos I, Tosios K. Metastatic breast carcinoma in the mandible presenting as a periodontal abscess: a case report. *J Med Case Rep.* 2011;5(1):265. <http://dx.doi.org/10.1186/1752-1947-5-265>. PMID:21722359.

This study was carried out at Mahamana Pandit Madanmohan Malaviya Cancer Centre & Homi Bhabha Cancer Hospital, Varanasi.

**Authors' contributions:** Priyadarshini Guha collected the information and prepared the manuscript. Zachariah Chowdhury collected the clinical information and gave inputs on the treatment options. All the authors reviewed the final draft of the manuscript.

**Ethics statement:** Written informed consent has been taken from the patient for publication of this case report.

**Conflict of interest:** None.

**Financial support:** None.

**Submitted on:** August 13<sup>th</sup>, 2021

**Accepted on:** October 15<sup>th</sup>, 2022

### Correspondence

Zachariah Chowdhury

Mahamana Pandit Madanmohan Malaviya Cancer Centre & Homi Bhabha Cancer Hospital, Department of Pathology

Sunder Bagiya, 221005, Varanasi, Uttar Pradesh, India

Phone: +919435031459

chowdhury.zachariah@gmail.com