



Autopsy and Case Reports

ISSN: 2236-1960

Hospital Universitário da Universidade de São Paulo

Quach, Priscilla; Hamza, Ameer
Juxtaglomerular cell tumor: report of a case with unusual presentation
Autopsy and Case Reports, vol. 12, e2021406, 2022
Hospital Universitário da Universidade de São Paulo

DOI: <https://doi.org/10.4322/acr.2021.406>

Available in: <https://www.redalyc.org/articulo.oa?id=576069818058>

- How to cite
- Complete issue
- More information about this article
- Journal's webpage in redalyc.org

UABM [redalyc.org](https://www.redalyc.org)

Scientific Information System Redalyc

Network of Scientific Journals from Latin America and the Caribbean, Spain and Portugal

Project academic non-profit, developed under the open access initiative

Juxtaglomerular cell tumor: report of a case with unusual presentation

Priscilla Quach¹ , Ameer Hamza¹ 

How to cite: Quach P, Hamza A. Juxtaglomerular cell tumor: report of a case with unusual presentation. Autops Case Rep [Internet]. 2022;12:e2021406. <https://doi.org/10.4322/acr.2021.406>

ABSTRACT

Juxtaglomerular cell tumor is a benign, renin-secreting neoplasm. The tumor arises from the juxtaglomerular apparatus cells of the kidney. Because the tumor is hormonally active, patients usually suffer from hypokalemia, hyperaldosteronism, and hypertension. Herein, we describe a case of a 19-year-old Asian female with a somewhat unusual presentation. A 19-year-old Asian female presented with upper extremity weakness, numbness, and tingling. On physical examination, the only notable finding was hypertension. Extensive workup revealed elevated aldosterone level and plasma renin activity. CT scan of the abdomen revealed a 2.2 cm mass in the lower pole of the left kidney. The mass was resected by partial nephrectomy. On microscopic evaluation, the tumor had glomoid appearance with sheets of uniform, round to polygonal cells with clear to eosinophilic cytoplasm. Immunohistochemical stains showed the tumor cells to be positive for CD117, CD34 and CD10 and negative for ER, PR, CK7, PAX-8, pan-cytokeratin, EMA, S100, Melan-A, HMB45, SMA and CAIX. Diagnosis of Juxtaglomerular cell tumor was rendered. This case highlights the importance of a regular physical exam and a high index of suspicion in patients presenting with unusual complaints.

Keywords

Glomus tumor; Renin; Aldosterone; Juxtaglomerular apparatus; Hypertension

INTRODUCTION

Juxtaglomerular cell tumor (JGCT) is a benign, renin-secreting neoplasm.¹ The tumor arises from the juxtaglomerular apparatus cells of the kidney.¹ Because the tumor is hormonally active, patients usually suffer from hypokalemia, hyperaldosteronism, and hypertension.¹⁻⁴ The typical patient population is adolescents and young adults, with a slight predominance in females.¹⁻⁴ The most common clinical presentation is that of a young adult with severe hypertension refractory to medical therapy. Elevated levels of aldosterone and renin coupled with a renal mass on imaging are the mainstay of diagnosis, which is eventually confirmed histologically following

resection of the mass.²⁻⁴ Herein, we describe a case of a 19-year-old Asian female with a somewhat atypical presentation. This case highlights the importance of a regular physical exam and having a high index of suspicion in patients presenting with unusual complaints.

CASE REPORT

A 19-year-old Asian female presented with upper extremity weakness, numbness, and tingling. On physical examination, the only notable finding was hypertension (blood pressure 150/90), which the patient

¹ University of Kansas Medical Center, Department of Pathology & Laboratory Medicine, Kansas City, Kansas, USA

was not aware of. Other physical exam, including neurologic exam and indirect ophthalmoscopic exam, showed no abnormalities. Electrocardiogram revealed normal sinus rhythm and no abnormalities. Because hypertension is unusual in young adults, a systematic investigation was initiated. The patient was mildly anemic with hemoglobin of 11.7 gm/dL (Normal range: 12-15 gm/dL), all other complete blood count values were within normal limits. Comprehensive metabolic panel was also within normal limits, although serum potassium was at the lower end of the normal range at 3.5 mmol/L (Normal range: 3.5-5.1 mmol/L). Plasma and urinary metanephrines and catecholamines were also within the normal range. Additional hormonal workup revealed an aldosterone level of 71 ng/dL (Normal range: 3-24 ng/dL) and plasma renin activity of 6.25 ng/mL/hr (Normal range: 0.6 to 4.3 ng/mL/hr). Thyroid hormone levels were within normal limits. A CT scan of the abdomen revealed a 2.2 cm mass in the lower pole of the left kidney (Figure 1). There was no retroperitoneal adenopathy or evidence of metastatic disease. Clinically, the mass was suspected to be hormonally active and the underlying cause of patient's hypertension. The mass was surgically resected by partial nephrectomy.

The surgical pathology specimen consisted of a left partial nephrectomy (4.0 x 3.2 x 2.2 cm), including a scant amount of perinephric adipose tissue. There was a 2.4 x 1.8 x 1.7 cm well-circumscribed, encapsulated tumor in the kidney. The tumor was located less than 0.1 cm from the closest parenchymal resection margin and was confined to the kidney.

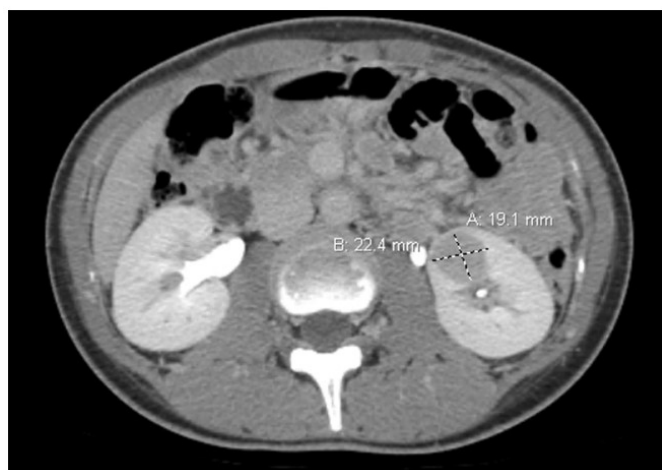

Figure 1. Abdominal CT scan, axial plane, demonstrating the left renal mass.

On microscopic evaluation, the tumor had glomoid appearance with sheets of uniform, round to polygonal cells with clear to eosinophilic cytoplasm and a dispersed lymphoplasmacytic infiltrate. The stroma was scant, mitoses were rare, and necrosis was not identified (Figure 2).

Immunohistochemical stains showed the tumor cells to be positive for CD117, CD34 and CD10 (Figure 3). They were negative for ER, PR, CK7, PAX-8, pan-cytokeratin, EMA, S100, Melan-A, HMB45, SMA and CAIX.

Based on the morphology and immunohistochemical profile, diagnosis of Juxtaglomerular cell tumor was rendered.

The patient was alive and well and without signs of recurrence 14 months after surgery.

DISCUSSION

Juxtaglomerular cell tumor is a rare, benign, renin-secreting renal neoplasm. It results from dysfunction of the juxtaglomerular cells of the kidney, leading to over-expression of renin which in turn increases aldosterone levels. This hyperaldosteronism causes the typical symptoms seen with this entity, including hypertension and hypokalemia. Other reported symptoms include headache, vomiting, dizziness, nocturia, and polyuria.²⁻⁴ Data from published cases and reviews suggest that the tumor frequently affects adolescents and young adults with a mean age 27 years at diagnosis and is twice as common in women as in men. Although the tumor mainly affects young adults, cases have been reported in children and the elderly with an age range of 6-69 years.^{1,4-6} The prototypical presentation of a young female with unexplained hypertension was also seen in our case. However, the presenting symptoms of upper extremity weakness, numbness, and tingling were somewhat unusual. Although these symptoms can be explained by hypokalemia, most previous studies have not reported these symptoms.²⁻⁴

Workup of hypertension in a young patient always begins with a comprehensive history and physical exam. The finding of persistent hypertension requires blood work and imaging studies. The most common cause of secondary hypertension in young adults, especially females, is renal artery stenosis caused by

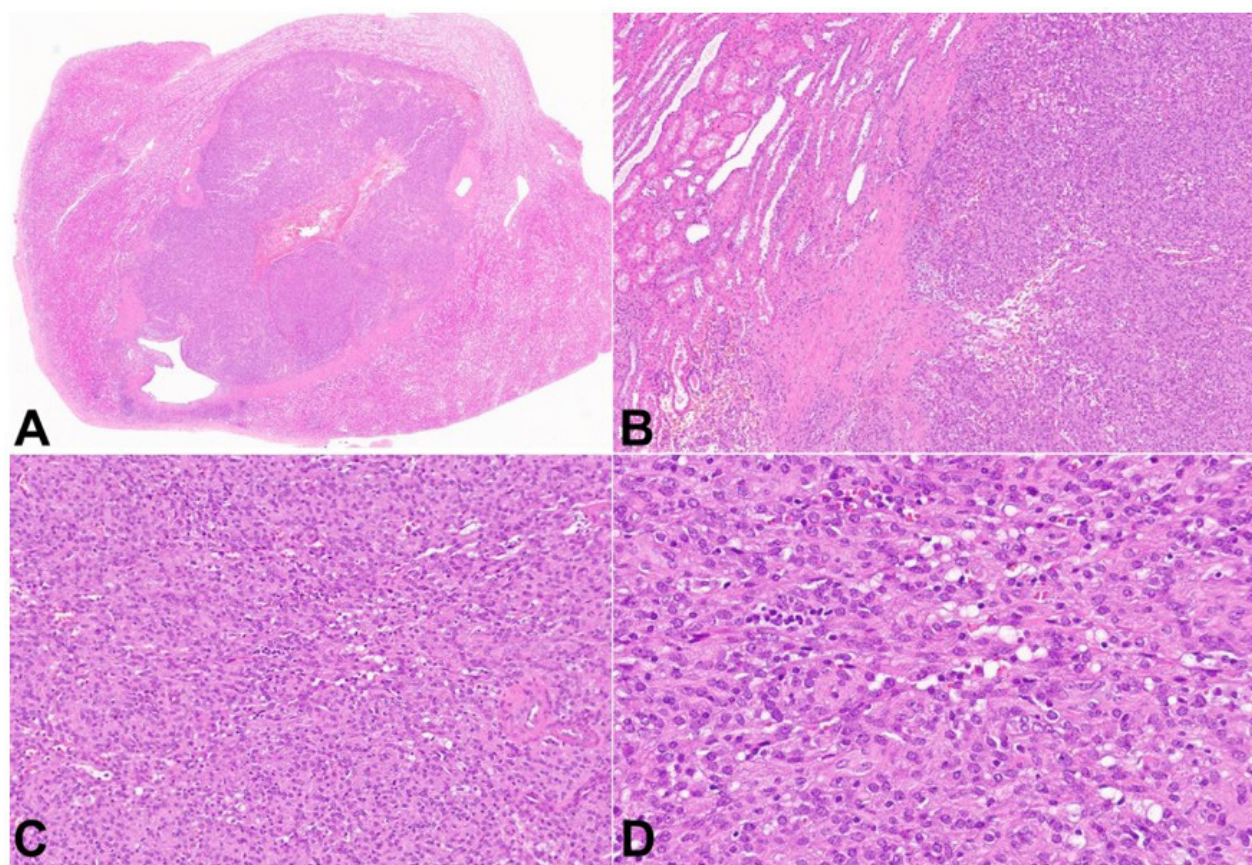

Figure 2. Photomicrographs of the tumor. **A** – Wholemount showing cross-section of the tumor (H&E 4x); **B** – Tumor in relation to renal parenchyma (H&E 40x); **C** – Medium power photomicrograph showing cytologic details (H&E 100x); **D** – Tumor composed of uniform, round to polygonal cells with clear to eosinophilic cytoplasm (H&E 200x).

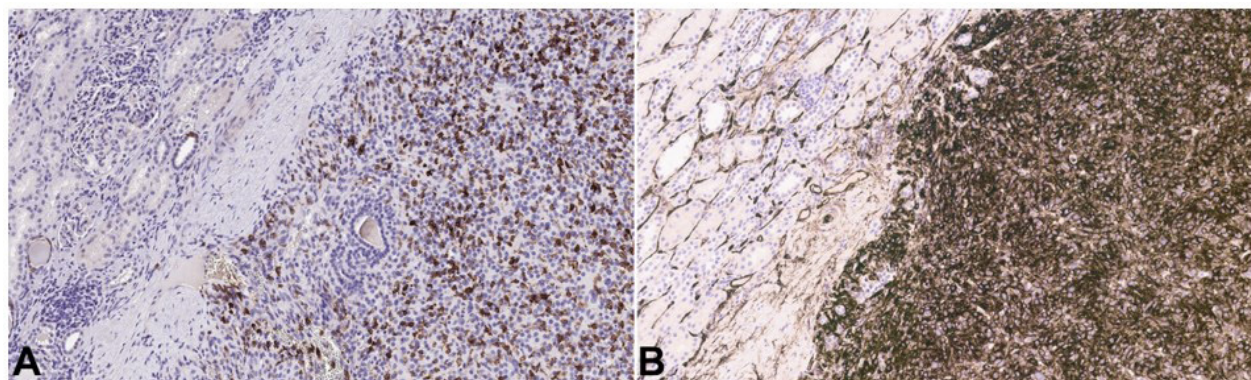

Figure 3. Photomicrographs of the tumor. **A** – Tumor cells are positive for CD117 (100x) and; **B** – CD34 (100x).

fibromuscular dysplasia.⁷ This is best investigated using ultrasonography or CT imaging. In regard to diagnosing JGCT, both of these modalities may also be used. Of the two, CT is the more sensitive choice.^{4,7} While the findings are non-specific (small solitary tumor confined to the kidney), it's still the preferred modality for detecting a JGCT. Enhanced CT studies are preferred as iso-dense tumors may be missed on unenhanced imaging.⁸ MRI imaging has also

been utilized in JGCT. The reported features include iso-intensity or mild hyperintensity on T2-weighted imaging, heterogeneous hyperintensity on diffusion-weighted imaging, and a degree of enhancement <200% in the corticomedullary phase.⁹ The tumor size typically ranges from 2-5 cm as was seen in our case with the tumor measuring 2.4 cm in greatest dimension, but larger sizes have been reported. Imaging results demonstrating a renal mass in younger

individuals usually prompts testing of aldosterone and renin levels if these are not tested in the early stages of the workup.⁷

Grossly the tumors are well-encapsulated, unilateral, and solitary. Histologically, the tumor cells have a glomoid appearance being composed of sheets of round to polygonal cells with slightly eosinophilic cytoplasm.^{1,4} Rarely, the tumors may have a papillary growth pattern¹⁰. Mitoses are infrequent, and focal necrosis can also be identified in some cases. Most tumors also demonstrate a prominent vasculature consisting of thin- and thick-walled capillaries along with branching blood vessels and sinusoids reminiscent of hemangiopericytoma. In fact, juxtaglomerular cell tumors were originally classified as hemangiopericytomas because of their prominent vascular network¹¹⁻¹³. Mast cells in varying numbers and a lymphoplasmacytic infiltrate may also be seen.^{2,3} Our case showed the glomoid appearance, lymphoplasmacytic infiltrate, and rare mitoses. Immunohistochemically these tumors are frequently positive for CD34 and SMA.^{2,4} Additionally, they are immunoreactive to renin and CD117.³ It is noteworthy that, unlike many other renal tumors, JGCTs are negative for PAX-8.

From a pathologic standpoint, the most important differential considerations include glomus tumor, solitary fibrous tumor, and epithelioid angiomyolipoma. Distinction from glomus tumors is extremely challenging because of the considerable morphologic overlap between the two entities; however, immunohistochemistry is very helpful. JGCTs are frequently positive for renin, CD34, and CD117, whereas glomus tumors are negative or only focally positive for CD34 and are negative for renin and CD117.¹⁴⁻¹⁶

In solitary fibrous tumor, the cells are usually more spindle. Additionally, the tumor cells are immunoreactive to CD99, Bcl-2, and STAT6, and negative for renin.¹⁴

Although JGCT can show variable positivity for SMA they are negative for melanocytic markers including HMB45 and Melan-A, unlike epithelioid angiomyolipoma.^{17,18}

Like other renal tumors, surgery is the primary treatment modality and is usually done with curative intent. Depending on several factors, including tumor

size and location, either partial or radical nephrectomy can be performed. Patients usually report improvement in the symptoms, including hypertension, after the surgery; however, a small subset may continue to have hypertension following resection.⁴

Most JGCTs follow an indolent course with an excellent prognosis; however, a rare case with metastasis has been reported in the literature.¹⁹

REFERENCES

1. Moch H, Humphrey PA, Ulbright TM, Reuter VE. WHO classification of tumours of the urinary system and male genital organs. Lyon: IARC; 2016.
2. Martin SA, Mynderse LA, Lager DJ, Cheville JC. Juxtaglomerular cell tumor: a clinicopathologic study of four cases and review of the literature. *Am J Clin Pathol*. 2001;116(6):854-63. <http://dx.doi.org/10.1309/B10J-FKQ5-J7P8-WKU4>. PMID:11764074.
3. Kim HJ, Kim CH, Choi YJ, Ayala AG, Amirikachi M, Ro JY. Juxtaglomerular cell tumor of kidney with CD34 and CD117 immunoreactivity: report of 5 cases. *Arch Pathol Lab Med*. 2006;130(5):707-11. <http://dx.doi.org/10.5858/2006-130-707-JCTOKW>. PMID:16683889.
4. Jiang S, Yang Y, Wu R, et al. Characterization and management of juxtaglomerular cell tumor: analysis of 9 cases and literature review. *Balkan Med J*. 2020;37(5):287-90. <http://dx.doi.org/10.4274/balkanmedj.galenos.2020.2019.12.79>. PMID:32441904.
5. Shera AH, Baba AA, Bakshi IH, Lone IA. Recurrent malignant juxtaglomerular cell tumor: a rare cause of malignant hypertension in a child. *J Indian Assoc Pediatr Surg*. 2011;16(4):152-4. <http://dx.doi.org/10.4103/0971-9261.86876>. PMID:22121315.
6. Shao L, Manalang M, Cooley L. Juxtaglomerular cell tumor in an 8-year-old girl. *Pediatr Blood Cancer*. 2008;50(2):406-9. <http://dx.doi.org/10.1002/pbc.21048>. PMID:16972237.
7. Viera AJ, Neutze D. Diagnosis of secondary hypertension: an age-based approach. *Am Fam Physician*. 2010;82(12):1471-8. PMID:21166367.
8. Tanabe A, Naruse M, Ogawa T, et al. Dynamic computer tomography is useful in the differential diagnosis of juxtaglomerular cell tumor and renal cell carcinoma. *Hypertens Res*. 2001;24(4):331-6. <http://dx.doi.org/10.1291/hypres.24.331>. PMID:11510743.
9. Kang S, Guo A, Wang H, et al. Magnetic resonance imaging features of a juxtaglomerular cell tumor. *J Clin Imaging Sci*. 2015;5:68. <http://dx.doi.org/10.4103/2156-7514.172976>. PMID:26900492.

10. Têtu B, Vaillancourt L, Camilleri JP, Bruneval P, Bernier L, Tourigny R. Juxtaglomerular cell tumor of the kidney: report of two cases with a papillary pattern. *Hum Pathol*. 1993;24(11):1168-74. [http://dx.doi.org/10.1016/0046-8177\(93\)90211-X](http://dx.doi.org/10.1016/0046-8177(93)90211-X). PMID:8244316.
11. Endoh Y, Motoyama T, Hayami S, Kihara I. Juxtaglomerular cell tumor of the kidney: report of a non-functioning variant. *Pathol Int*. 1997;47(6):393-6. <http://dx.doi.org/10.1111/j.1440-1827.1997.tb04513.x>. PMID:9211527.
12. Kodet R, Taylor M, Váchalová H, Pýcha K. Juxtaglomerular cell tumor: an immunohistochemical, electron-microscopic, and in situ hybridization study. *Am J Surg Pathol*. 1994;18(8):837-42. <http://dx.doi.org/10.1097/00000478-199408000-00011>. PMID:8037298.
13. López G-Asenjo JA, Blanco González J, Ortega Medina L, Sanz Esponera J. Juxtaglomerular cell tumor of the kidney: morphological, immunohistochemical and ultrastructural studies of a new case. *Pathol Res Pract*. 1991;187(2-3):354-61, discussion 360-1. [http://dx.doi.org/10.1016/S0344-0338\(11\)80804-6](http://dx.doi.org/10.1016/S0344-0338(11)80804-6). PMID:2068020.
14. Kuroda N, Maris S, Monzon FA, et al. Juxtaglomerular cell tumor: a morphological, immunohistochemical and genetic study of six cases. *Hum Pathol*. 2013;44(1):47-54. <http://dx.doi.org/10.1016/j.humpath.2012.04.006>. PMID:22939575.
15. Al-Ahmadie HA, Yilmaz A, Olgac S, Reuter VE. Glomus tumor of the kidney: a report of 3 cases involving renal parenchyma and review of the literature. *Am J Surg Pathol*. 2007;31(4):585-91. <http://dx.doi.org/10.1097/01.pas.0000213373.64053.41>. PMID:17414106.
16. Wang F, Shi C, Cui Y, Li C, Tong A. Juxtaglomerular cell tumor: clinical and immunohistochemical features. *J Clin Hypertens (Greenwich)*. 2017;19(8):807-12. <http://dx.doi.org/10.1111/jch.12997>. PMID:28317244.
17. Park HK, Zhang S, Wong MK, Kim HL. Clinical presentation of epithelioid angiomyolipoma. *Int J Urol*. 2007;14(1):21-5. <http://dx.doi.org/10.1111/j.1442-2042.2006.01665.x>. PMID:17199855.
18. Martignoni G, Bonetti F, Chilosi M, et al. Cathepsin K expression in the spectrum of perivascular epithelioid cell (PEC) lesions of the kidney. *Mod Pathol*. 2012;25(1):100-11. <http://dx.doi.org/10.1038/modpathol.2011.136>. PMID:21874011.
19. Duan X, Bruneval P, Hammadeh R, et al. Metastatic juxtaglomerular cell tumor in a 52-year-old man. *Am J Surg Pathol*. 2004;28(8):1098-102. <http://dx.doi.org/10.1097/01.pas.0000126722.29212.a7>. PMID:15252319.

This study was carried out at the University of Kansas Medical Center, Kansas City, Kansas, USA.

Authors' contributions: Priscilla Quach drafted the case report and performed literature review. Ameer Hamza added additional details to the discussion, revised and finalized the manuscript.

Ethics statement: The manuscript is in accordance with the recommendations of institutional review board at University of Kansas Medical Center.

Conflict of interest: None.

Financial support: None.

Submitted on: August 25th, 2022

Accepted on: October 12th, 2022

Correspondence:

Ameer Hamza

University of Kansas Medical Center, Department of Pathology & Laboratory Medicine

3901 Rainbow Boulevard, Kansas City, KS 66160

Phone: 913-588-1183

Ahamza@kumc.edu