



Revista de la Facultad de Medicina

ISSN: 2357-3848

ISSN: 0120-0011

Universidad Nacional de Colombia

Cedeño-Burbano, Anuar Alonso; Galeano-Triviño, Gerardo Alfonso;
Manquillo-Arias, William Andrés; Muñoz-García, David Andrés
Salmonella enteritidis meningitis in an infant: Case report and literature review
Revista de la Facultad de Medicina, vol. 64, no. 3, 2016, July-September, pp. 575-580
Universidad Nacional de Colombia

DOI: 10.15446/revfacmed.v64n3.54613

Available in: <http://www.redalyc.org/articulo.oa?id=576364352029>

- How to cite
- Complete issue
- More information about this article
- Journal's webpage in redalyc.org

UNEM  redalyc.org

Scientific Information System Redalyc

Network of Scientific Journals from Latin America and the Caribbean, Spain and Portugal

Project academic non-profit, developed under the open access initiative

CASE REPORT

DOI: <http://dx.doi.org/10.15446/revfacmed.v64n3.54613>***Salmonella enteritidis* meningitis in an infant:
Case report and literature review***Meningitis por Salmonella enteritidis en un lactante menor:
reporte de un caso y revisión de la literatura*

Received: 11/12/2015. Accepted: 10/02/2016.

**Anuar Alonso Cedeño-Burbano¹ • Gerardo Alfonso Galeano-Triviño² • William Andrés Manquillo-Arias²
• David Andrés Muñoz-García²**¹ Universidad del Cauca - Faculty of Health Sciences - Department of Anesthesiology - Popayán - Colombia.² Universidad del Cauca - Faculty of Health Sciences - Popayán - Colombia.Corresponding author: Anuar Alonso Cedeño-Burbano. Calle 61 No. 15-71. Phone number: +57 3105287152. Popayán, Colombia.
Email: anuarcedeno@outlook.com.**| Abstract |**

Salmonella meningitis is an entity with relatively low incidence. In developed countries, it represents 1% of meningitis cases while in developing countries it may occur in up to 13%. Its treatment is difficult and there is no consensus about it.

This article presents the case of an infant with a clinical picture consisting of coughing, runny nose, fever, tachycardia, tachypnea, hyporexia and hypoactivity, with cerebrospinal fluid (CSF) test compatible with bacterial meningitis and common germs culture positive for *Salmonella spp*, which was finally typified as *Salmonella Enteritidis*. The patient was mainly treated with meropenem showing favorable results.

This case evidences the difficulty of antibiotic treatment for *Salmonella spp* meningitis, especially if it is taken into account that its management is based on case reports and expert recommendations due to the lack of randomized clinical trials.

Keywords: Meningitis; Salmonella; Therapeutic; Antibiotics (MeSH).

Cedeno-Burbano AA, Galeano-Trivino GA, Manquillo-Arias WA, Muñoz-García DA. *Salmonella enteritidis* meningitis in an infant: Case report and literature review. Rev. Fac. Med. 2016;64(3):575-80. English. doi: <http://dx.doi.org/10.15446/revfacmed.v64n3.54613>.

| Resumen |

La meningitis por *Salmonella* es una entidad de incidencia relativamente baja; en los países desarrollados apenas alcanza el 1% del total de los casos, mientras que en los países en vías de desarrollo puede llegar hasta 13%. Su tratamiento es difícil y no existe consenso al respecto.

El presente artículo presenta el caso de una lactante menor con cuadro clínico consistente en tos, rinorrea, fiebre, taquicardia, taquipnea, hiporexia e hipoactividad; con estudio de líquido cefalorraquídeo (LCR) compatible con meningitis bacteriana y cultivo para gérmenes comunes compatible con *Salmonella spp*, la cual se tipificó finalmente

como *Salmonella enteritidis*. La paciente fue tratada principalmente con meropenem con resultados favorables.

El caso pone en consideración lo difícil que resulta el tratamiento antibiótico de la meningitis por *Salmonella spp*, en especial si se tiene en cuenta que, en ausencia de ensayos clínicos aleatorizados, las pautas para su manejo se basan en reportes de caso y recomendaciones de expertos.

Palabras clave: Meningitis; *Salmonella*; Terapéutica; Antibacterianos (DeCS).

Cedeno-Burbano AA, Galeano-Triviño GA, Manquillo-Arias WA, Muñoz-García DA. [Meningitis por *Salmonella enteritidis* en un lactante menor: reporte de un caso y revisión de la literatura]. Rev. Fac. Med. 2016;64(3):575-80. English. doi: <http://dx.doi.org/10.15446/revfacmed.v64n3.54613>.

Introduction

Salmonella genus microorganisms are gram-negative bacilli of the Enterobacteriaceae family. The most recent classification of *Salmonella* includes only two species: *Salmonella enterica* and *Salmonella bongori*. *S. enterica* consists of six subspecies subdivided into different serotypes based on somatic antigenic factors O, flagellar H and capsular Vi. According to the Kauffmann-White scheme, recommended by the Collaborating Centre of the World Health Organization for Reference and Research on *Salmonella*, there are plenty of somatic and flagellar antigens, so serovars can be classified into serogroups based on the type of antiserum-O which causes agglutination in the laboratory. In this regard, *Salmonella enteritidis* belongs to serogroup D and corresponds to *S. enterica*, subspecies *enterica*, serovar *enteritidis*, a name that is ignored for practical purposes.

Salmonellosis is a global public health problem (1,2); it is an infection acquired orally and the following are considered risk factors for the development of the gastrointestinal infection in children: contact with another household member infected with the

bacteria, consumption of infant formula, visits to health centers and consumption of untreated water (3). Breast milk decreases the risk of sporadic salmonellosis in infants (4,5), although there are reports that suggest that this may favor the transmission of some serovars of *Salmonella* that colonize the mammary glands (6).

The incubation period for the gastrointestinal infection is 6-72 hours (7) and, despite the usual self-limitation of the infection, between 1% and 5.7% of patients may develop bacteremia, which is mostly benign, although occasional osteoarticular or meningeal secondary outbreaks (8,9) may appear. Invasive infection occurs due to the distortion of local enteric immunity and is particularly seen in the extremes of life or in individuals with predisposing conditions, particularly in immunosuppressed patients. The disseminated form is frequent in infants under two years of age and is much more common in the neonatal period, becoming an important cause of morbidity and mortality in this age group (11-14).

In developed countries, *Salmonella* meningitis represents less than 1% of cases of bacterial meningitis confirmed in infants and children. In contrast, the incidence reported in developing countries reaches 13% (15-21). The clinical implications of *Salmonella* meningitis are serious, with a mortality rate that can reach up to 89% in underdeveloped countries (22-24). In an observational study, 13% of the patients died, 75% had at least one complication during the acute phase —hydrocephalus 50%, subdural collection 42%, stroke 33%, ventriculitis 25%, empyema cerebral 13%, and brain abscess 8 %— and 71% of patients developed motor sequelae, epilepsy, language delay or cognitive delay in long-term follow-up (25). The prognosis is poor, especially, due to complications inherent to the infection, so early diagnosis is crucial to achieve a favorable outcome (26-28).

Gastrointestinal infections are usually self-limiting diseases and rarely require antibiotic treatment (29,30). A meta-analysis proved that there are no benefits in using antibiotics to treat gastrointestinal infections caused by *Salmonella* (31); however, this is mandatory for invasive complications such as sepsis and meningitis. Broad-spectrum cephalosporins, such as cefotaxime and ceftriaxone, are preferably used in the treatment of salmonellosis in children, since fluoroquinolones are not clearly marked and the evidence for carbapenems is still insufficient (1,32).

This paper aims to present the clinical case of an infant with *Salmonella enteritidis* meningitis successfully treated with meropenem.

Case presentation

The patient was a two month-old infant, admitted in the pediatric emergency department of a level III hospital in Popayán, Cauca, who came from the rural area, daughter of a 31 year-old mother as a result of a second pregnancy, born by Caesarean section at 37 weeks due to hypertensive disorder during pregnancy and weight of 2 550g at birth.

At birth, the patient received BCG and hepatitis b vaccines, but was not administered rotavirus, polio, pneumococcus nor pentavalent (DPT, *haemophilus influenzae* type b and hepatitis b) vaccines at two months of age, which are included in the expanded immunization program for Colombia; until then, she had been fed exclusively on breast milk.

The infant had a clinical picture that started the same day of admission, consisting of a runny nose, coughing without cyanosis nor associated vomiting, fever, hyporexia and hypoactivity; she entered in the hospital in poor general condition, with 4.2kg weight, afebrile, heart rate of 145 beats/min and respiratory rate of 45 breaths/min, peripheral oxygen saturation equal to 88%, intercostal runs, pushing and staring episodes that suggested absences. No aggregated noises were found in lung auscultation and, apart from what has been described, the rest of the physical examination was

normal, including fontanelar tone and consciousness. Paraclinical studies documented at admission are detailed in Table 1.

Table 1. Paraclinical results of studies on admission to the emergency room.

Paraclinical		Result
Hemogram	Leucocytes	3 300 /mm ³
	Neutrophils	1 800 /mm ³
	Lymphocytes	1 300 /mm ³
	Hemoglobin	9.6 g/dl
	Hematocrit	29.9%
	Platelet count	330 000 /mm ³
	Band neutrophils	2%
	Metamyelocytes	2%
ABG		Severe metabolic acidosis
Prothrombin time		10.6 seconds
Thromboplastin time		35 seconds
Creatinine		0.3 mg/dl
BUN		6 mg/dl
Serum electrolytes (sodium, chlorine, potassium, magnesium, phosphorus, calcium)		Normal
Glycemia		92 mg/dl
Urinalysis		Negative for urinary tract infection
Viral panel	Type A	Negative
	Type B	Negative
	A H ₁ N ₁	Negative
Chest X-ray		No positive findings for pneumonic infection

Source: Own elaboration based on the data obtained in the study.

Based on these findings, diagnosis of unknown origin sepsis was established; empirical antibiotic treatment with ceftriaxone was initiated at a dose of 100 mg/kg/day and urine and blood cultures 1 and 2 were ordered, as well as a lumbar puncture for cerebrospinal fluid studies (CSF). The CSF cytochemical reported hypoglycorrhachia, hyperproteinorrhachia and neutrophilic pleocytosis, which suggested bacterial meningitis. The Gram staining showed moderate gram-negative bacilli and scarce gram-negative coccobacillary, confirming the diagnosis (Table 2); for this reason, suspending ceftriaxone was determined and meropenem antibiotic treatment was started at a dose of 120 mg/kg/day and the patient was admitted in the Pediatric Intensive Care Unit. Preliminary reports from blood cultures 1 and 2 confirmed the presence of concomitant gram-negative bacilli in blood.

In the critical care unit, evolution was torpid since a septic shock requiring inotropic support with milrinone at a maintenance dose of 0.4 mcg/kg/min was documented. After a CSF study report, a stool culture was performed, in which enteric pathogens compatible with *Salmonella* or *Shigella* were not isolated. However, two days later, isolation of *Salmonella* spp was reported in cultures of cerebrospinal fluid and blood, of a strain sensitive to ampicillin, ceftriaxone, imipenem, meropenem and trimethoprim-sulfamethoxazole, so meropenem was suspended after two days of treatment and antibiotic treatment was readjusted to ceftriaxone dose of 100 mg/kg/day.

Table 2. CSF diagnostic and control analysis.

Parameter		Diagnostic studies	Follow-up 1	Follow-up 2	Follow-up 3
Physical exam	Color	Yellow	Colorless	Amber	Colorless
	Aspect	Turbid	Transparent	Slightly turbid	Transparent
Cell count	Red blood cells	275 /mm ³	43 /mm ³	730 /mm ³	30 /mm ³
	White blood cells	327 /mm ³	10 /mm ³	0 /mm ³	127 /mm ³
	Neutrophils	255 /mm ³	5 /mm ³	0 /mm ³	25 /mm ³
	Lymphocytes	72 /mm ³	5 /mm ³	0 /mm ³	102 /mm ³
Chemical test	Glucose	2 mg/dl	25 mg/dl	5 mg/dl	13 mg/dl
	Proteins	513.5 mg/dl	114.4 mg/dl	416.9 mg/dl	236.9 mg/dl
	LDH	189 UI/L	66 UI/L	--	--
Microbiological examination	Gram	Moderate gram-negative bacilli Moderate PMN leukocytes	Scarce PMN leukocytes No bacteria observed	PMN leukocytes No bacteria observed	Scarce PMN leukocytes No bacteria observed
	Cultures	<i>Salmonella spp</i> was isolated	Negative after 72 hours of incubation	Negative after 72 hours of incubation.	Negative after 72 hours of incubation.
<i>Salmonella spp</i> classification.		<i>Salmonella enterica</i> , subspecies <i>enterica</i> , serovar <i>enteritidis</i>			

Source: Own elaboration based on the data obtained in the study.

In the critical care unit, evolution was torpid since a septic shock requiring inotropic support with milrinone at a maintenance dose of 0.4 mcg/kg/min was documented. After a CSF study report, a stool culture was performed, in which enteric pathogens compatible with *Salmonella* or *Shigella* were not isolated. However, two days later, isolation of *Salmonella spp* was reported in cultures of cerebrospinal fluid and blood, of a strain sensitive to ampicillin, ceftriaxone, imipenem, meropenem and trimethoprim-sulfamethoxazole, so meropenem was suspended after two days of treatment and antibiotic treatment was readjusted to ceftriaxone dose of 100 mg/kg/day.

Isolated *Salmonella spp.* was sent to an external laboratory for classification and was reported as *Salmonella enteritidis*. Meanwhile, a first simple and contrasting computerized axial tomography (CAT) was performed, concluding that it was normal. The patient remained hypotensive, with inotropic, tachycardia and tachypnea requirement, with metabolic acidosis evidenced in arterial blood gases and fever peaks; a five day course of antibiotic treatment with ceftriaxone was concluded with stationary evolution, period in which the patient also had seizures characterized by isolated episodes of gaze deviation, tachycardia and associated peripheral oxygen desaturation, initially managed with phenobarbital at a dose of 7 mg/kg/day without adequate clinical response.

Based on this situation, concomitant treatment with phenytoin at a dose of 5 mg/kg/day was indicated; meropenem was restarted and control cultures in blood, CSF and urine were taken. CSF control studies reported hypoglycorrhachia and hyperproteinorrhachia within the ranges of bacterial meningitis, with fluctuating values of polymorphonuclear and leukocytes (Table 2). After 10 days of antibiotic treatment, a control simple and contrasted brain CT was performed, which reported meningeal vascular reinforcement and right frontotemporal and left frontal subdural effusions, consistent with clinical findings of acute meningitis (Figure 1). Nevertheless, due to clinical deterioration, the possibility of nosocomial gram-positive bacterial coinfection by germs was considered, so vancomycin was added to the antibiotic treatment

at a dose of 60 mg/kg/day. Vancomycin was suspended five days later, after 72 hours without fever, within the context of negative control blood cultures, urine culture and CSF culture.

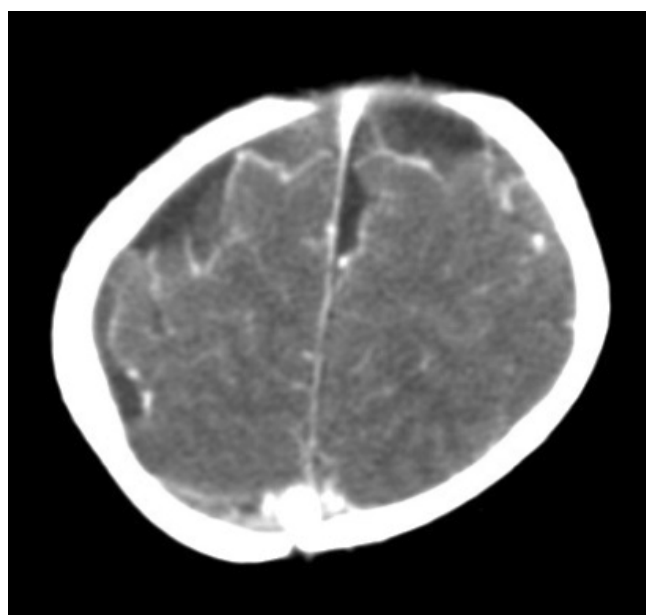

Figure 1. Simple and contrasting control CAT scan on the 10th day of antibiotic treatment. Source: Own elaboration based on the data obtained in the study.

Another simple and contrasting control brain CT scan performed at day 12 of treatment reported bilateral frontoparietal subdural collections, which suggested subdural empyema (Figure 2). A transfontanelar ultrasound was performed and then reported as normal. For this reason, performing a transfontanelar puncture was suggested by neurosurgery, but it was not performed due to favorable evolution.

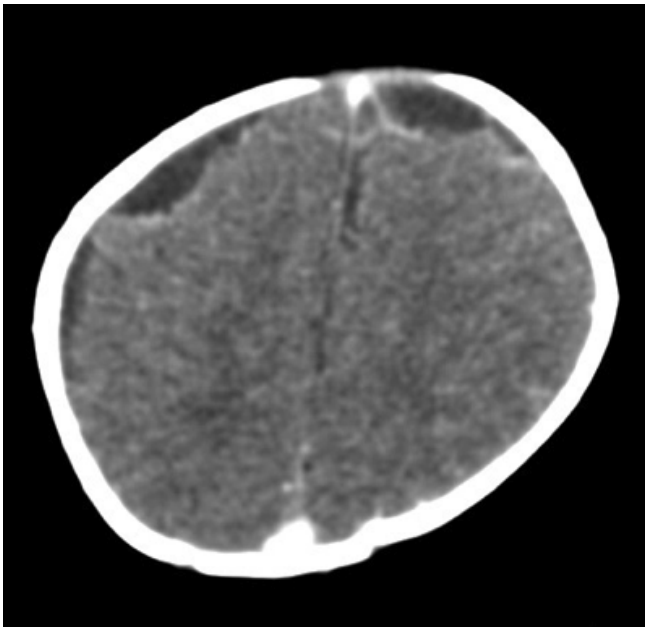

Figure 2. Simple and contrasting control CAT scan on the 12th day of antibiotic treatment. Source: Own elaboration based on the data obtained in the study.

After 19 days of combined antibiotic treatment that included ceftriaxone, meropenem and vancomycin, the infant gained clinical improvement obtained by limiting the convulsive episodes, as well as reaching hemodynamic and ventilatory compensation, and was transferred from the critical care unit to pediatrics hospitalization rooms with the aim of completing 21 days of antibiotic treatment with meropenem, which ended satisfactorily, without recurrence until discharge or after it. Three months after the acute event was solved, the patient returned to neurodevelopmental physical therapy and psychomotor prognosis was reserved, therefore, if neurodevelopmental goals are reached or if, instead, definitive neurologic sequelae are in place, can only be determined in the long-term.

Discussion

There are no case reports about *Salmonella* meningitis in the department of Cauca; epidemiological data are inconclusive and may be underreported. This clinical case is about a patient from the countryside, where pigs and chickens are raised in her home. It is known that *Salmonella enteritidis* colonizes the gastrointestinal tract of poultry and can be found on the surface of their eggs, so it is presumed that the transmission occurred through contact of the child with their caregivers. It should also be noted that the patient had no prior gastrointestinal conditions and the microorganism was not isolated in any stool sample. The literature has emphatically mentioned that the enteric picture precedes disseminated forms, so there are no reports about primary meningitis caused by *Salmonella* spp.

Given the difficulty in the design, there are no controlled clinical trials to consider antibiotic treatment of meningitis by *Salmonella* spp. and a consensus about treatment has not been reached (33), in consequence, its management is based on information documented by case reports or expert recommendations (8,34).

In the past, ampicillin, chloramphenicol and cotrimoxazole were used alone or combined for treatment, with not always favorable outcomes and a reported mortality rate associated to the treatment with ampicillin and/or chloramphenicol of up to 30% (6,35,39). With the arrival of third-generation cephalosporins, mortality rates and

relapse of *Salmonella meningitis* have considerably decreased taking into account that *Salmonella* spp. meningitis resistance to these drugs is uncommon (35), but are occasionally reported (16,40).

Although ceftriaxone is an antibiotic with poor intracellular fluid penetration, its concentration in the cell is directly related to the concentration on the outside, so the effectiveness of the treatment depends on the time and the dose employed. Therefore, an intravenous treatment at high doses for at least four weeks must be assured (35). Currently, the American Academy of Pediatrics recommends the use of ceftriaxone or cefotaxime for four weeks or more, as lower courses of treatment have been associated with higher recurrence rates (16,41,42).

The resistance of *Salmonella* spp. to third-generation cephalosporins is rare, but the general resistance of *Salmonella* to antimicrobial begins to be a global problem in public health (43).

A descriptive study, which evaluated the susceptibility of 739 strains of *Salmonella* showed that serogroups A and D were sensitive to all drugs used (ampicillin, cotrimoxazole, chloramphenicol, ofloxacin, pefloxacin, norfloxacin, ciprofloxacin, ceftriaxone and cefotaxime). Serogroup B was sensitive to quinolones but resistant to ampicillin, chloramphenicol and trimethoprim-sulfamethoxazole in 78%, 83% and 54% of cases, respectively. Serogroup C had a resistance sensitivity profile similar to that of serogroup B. Finally, serogroup E was 100% sensitive to quinolones, but less sensitive to ampicillin, cotrimoxazole, ceftriaxone and cefotaxime at a 67-82% range (44). In this case report, although *Salmonella* strain was sensitive to third-generation cephalosporins in the antibiogram, clinical response using ceftriaxone was erratic, therefore, antibiotic treatment with meropenem was preferred.

On the other hand, the combination of third-generation cephalosporins with gentamicin, used in the initial treatment of gram-negative meningitis, may not be appropriate when it comes to intracellular facultative as *Salmonella* because gentamicin has poor penetration into intracellular fluids and does not penetrate the blood brain barrier well enough (16,45). The evidence of the use of carbapenems is insufficient, although satisfactory results have been reported in individual cases (16,38,39,41).

In the absence of pharmacological alternatives, the combination of ceftriaxone and ciprofloxacin, or ceftriaxone plus cefotaxime (if ciprofloxacin is contraindicated as in cases of newborn jaundice) can be considered for a minimum period of three weeks (16), even though that association has not been correlated to clear indications. This combination is not synergistic, but there is no evidence that pharmacological antagonism occurs between molecules (16,46). While the use of ciprofloxacin in children has been limited due to the possibility of arthropathy, the overall experience indicates that this is a rare event (47-49). There are reports that indicate the successful use of ciprofloxacin as monotherapy for *Salmonella* meningitis, but its combined use is suggested given the likelihood of resistance (16,40,50).

Conclusions

There is no consensus about antibiotic treatment of *Salmonella* meningitis. In the absence of clinical trials, cohort studies, and cases and controls, all recommendations come from case reports or advice from experts, models that have very low levels of evidence. Despite this, it is well recognized that ceftriaxone and cefotaxime are suitable alternatives, since the doses used have good penetration into the central nervous system and *Salmonella* resistance to these drugs is uncommon; therefore, they should be considered as the first choice of management.

The evidence on carbapenems is even more insufficient to recommend routine use; nonetheless, the case presented here suggests that meropenem can be an alternative to third-generation cephalosporins for the treatment of *Salmonella* spp meningitis.

Albeit with a low level of evidence, the available literature suggests that ampicillin should not be used empirically given the high rate of treatment failure. Similarly, fluoroquinolones, with no clear indication in the pediatric population, can be considered as pharmacological alternatives, especially in patients who do not have favorable clinical response or in relapse cases, but more studies with appropriate epidemiological design to support such recommendation are needed.

Finally, all isolation of *Salmonella* spp. in the cerebrospinal fluid requires antibiotic sensitivity studies that allow an adequate treatment.

Conflict of interests

None stated by the authors.

Funding

None stated by the authors.

Acknowledgements

To Uriel Alfonso Palta Velasco.

References

- Menezes GA, Harish BN, Parija SC. A case of fatal acute pyogenic meningitis in a neonate caused by extended-spectrum beta-lactamase producing *Salmonella* group B. *Jpn. J. Infect. Dis.* 2008;61(3):234-5.
- Mead PS, Slutsker L, Dietz V, McCaig LF, Bresse JS, Shapiro C, et al. Food-related illness and death in the United States. *Emerg. Infect. Dis.* 1999;5(5):607-25. <http://doi.org/fkfh2d>.
- Chen CJ, Wu FT, Hsiung CA, Chang WC, Wu HS, Wu CY, et al. Risk factors for salmonella gastroenteritis in children less than five years of age in Taiwan. *Pediatr. Infect. Dis. J.* 2012;31(12):e239-43. <http://doi.org/bjq5>.
- Nimir AR, Ibrahim R, Ibrahim IA. *Salmonella* meningitis in a paediatric patient caused by *Salmonella* enterica serotype Houtenae. *BMJ Case Rep.* 2011;2011: bcr04201114096. <http://doi.org/cbfsns>.
- Rowe SY, Rocourt JR, Shiferaw B, Kassenborg HD, Segler SD, Marcus R, et al. Breast-feeding decreases the risk of sporadic salmonellosis among infants in FoodNet sites. *Clin. Infect. Dis.* 2004;38(Suppl 3):S262-70. <http://doi.org/cwrqfk>.
- Chen TL, Thien PF, Liaw SC, Fung CP, Siu LK. First report of *Salmonella* enterica serotype panama meningitis associated with consumption of contaminated breast milk by a neonate. *J. Clin. Microbiol.* 2005;43(10):5400-2. <http://doi.org/fpcthq>.
- Bowe AC, Fischer M, Waggoner-Fountain LA, Heinan KC, Goodkin HP, Zanelli SA. *Salmonella* berta meningitis in a term neonate. *J. Perinatol.* 2014;34(10):798-9. <http://doi.org/bjq7>.
- Peromingo-Matute E, Quecuty-Vela S, Obando-Santaella I, Camacho-Lovillo MS, León-Leal JA. Recaída de meningitis por *Salmonella* tras tratamiento con cefotaxima. *An. Pediatr.* 2005;63(4):375-6. <http://doi.org/cwq53h>.
- Van Meervenne E, Botteldoorn N, Lokietek S, Vatlet M, Cupa A, Naranjo M, et al. Turtle-associated *Salmonella* septicaemia and meningitis in a 2-month-old baby. *J. Med. Microbiol.* 2009;58(Pt 10):1379-81. <http://doi.org/dk8jbt>.
- Hammack T. *Salmonella* species. In: Lampel KA, Al-Khaldi S, Cahill SM, editors. *Bad Bug Book, Foodborne Pathogenic Microorganisms and Natural Toxins Handbook*. 2nd ed. Washington DC: Food and Drug Administration; 2012 [cited 2015 Oct 25]. p. 9-13. Available from: <http://goo.gl/ORleed>.
- Choudhury SA, Berthaud V, Weitkamp JH. Meningitis caused by *Salmonella* panama in infants. *J. Natl. Med. Assoc.* 2006;98(2):219-22.
- Olsen SJ, Bishop R, Brenner FW, Roels TH, Bean N, Tauxe RV, et al. The changing epidemiology of *Salmonella*: trends in serotypes isolated from humans in the United States, 1987-1997. *J. Infect. Dis.* 2001; 183(5): 753-61. <http://doi.org/bm8kr5>.
- Chen HM, Wang Y, Su LH, Chiu CH. Nontyphoid salmonella infection: microbiology, clinical features, and antimicrobial therapy. *Pediatr. Neonatol.* 2013;54(3):147-52. <http://doi.org/bjq9>.
- Furyk JS, Swann O, Molyneux E. Systematic review: neonatal meningitis in the developing world. *Trop. Med. Int. Health.* 2011;16(6):672-9. <http://doi.org/bzwqq5>.
- Synnott MB, Morse DL, Hall SM. Neonatal Meningitis In England And Wales: A Review Of Routine National Data. *Arch. Dis. Child.* 1994;71(2):F75-80. <http://doi.org/d65vq7>.
- Price EH, de Louvois J, Workman MR. Antibiotics for *Salmonella* meningitis in children. *J. Antimicrob. Chemother.* 2000;46(5):653-5. <http://doi.org/fk88bz>.
- Wu HM, Huang WY, Lee ML, Yang AD, Chaou KP, Hsieh LY. Clinical features, acute complications, and outcome of *Salmonella* meningitis in children under one year of age in Taiwan. *BMC Infect. Dis.* 2011;11:30. <http://doi.org/bjqfbj>.
- Salaun P, Saraux A, Lepage P, Van Goethem C, Hitimana DG, Bazubagira A, et al. [Septic meningitis in children in Rwanda from 1983 to 1990. Retrospective study at the Kigali Hospital Center]. *Med. Trop. (Mars).* 1995;55(1):41-5. French.
- Molyneux EM, Walsh AL, Malenga G, Rogerson S, Molyneux ME. *Salmonella* meningitis in children in Blantyre, Malawi, 1996-1999. *Ann. Trop. Paediatr.* 2000;20(1):41-4. <http://doi.org/bfmpk3>.
- Molyneux EM, Walsh AL, Forsyth H, Tembo M, Mwenchanya J, Kayira K, et al. Dexamethasone treatment in childhood bacterial meningitis in Malawi: a randomized controlled trial. *Lancet.* 2002;360(9328):211-8. <http://doi.org/fb279v>.
- Chotpitayasunondh T. Bacterial meningitis in children: etiology and clinical features, an 11-year review of 618 cases. *Southeast Asian J. Trop. Med. Public Health.* 1994;25(1):107-15.
- Molyneux E, Walsh A, Phiri A, Molyneux M. Acute bacterial meningitis in children admitted to the Queen Elizabeth Central Hospital, Blantyre, Malawi in 1996-97. *Trop. Med. Int. Health.* 1998;3(8):610-8. <http://doi.org/bcgvgf>.
- Milledge J, Calis JC, Graham SM, Phiri A, Wilson LK, Soko D, et al. Aetiology of neonatal sepsis in Blantyre, Malawi: 1996-2001. *Ann. Trop. Paediatr.* 2005;25(2):101-10. <http://doi.org/ddkxpt>.
- Swann O, Everett DB, Furyk JS, Harrison EM, Msukwa MT, Heyderman RS, et al. Bacterial meningitis in Malawian infants <2 months of age: etiology and susceptibility to World Health Organization first-line antibiotics. *Pediatr. Infect. Dis. J.* 2014;33(6):560-5. <http://doi.org/bjrb>.
- Costa-Orvay JA, Hervás A, Hurtado A, Bonet B. Meningitis por *Salmonella* tras toxoinfección alimentaria en lactante alimentado con lactancia artificial. *An. Pediatr.* 2013;79(4):270-1. <http://doi.org/f2htfv>.
- Molyneux EM, Mankhambo LA, Phiri A, Graham SM, Forsyth H, Phiri A, et al. The outcome of non-typhoidal salmonella meningitis in Malawian children, 1997-2006. *Ann. Trop. Paediatr.* 2009;29(1):13-22. <http://doi.org/bcqvwv>.
- Parry CM, Hien TT, Dougan G, White NJ, Farrar JJ. Typhoid fever. *N. Engl. J. Med.* 2002;28;347(22):1770-82. <http://doi.org/dg57dd>.
- Mittal S, Saxena A, Garg P. Unusual presentations of *Salmonella* Typhi infections in children. *Trop. Doct.* 2009;39(1):27-8. <http://doi.org/fd5x45>.

29. Nelson JD, Kusmiesz H, Jackson LH, Woodman E. Treatment of Salmonella gastroenteritis with ampicillin, amoxicillin, or placebo. *Pediatrics*. 1980;65(6):1125-30.
30. Chiu CH, Chu C, Su LH, Wu WY, Wu TL. Characterization of a laboratory-derived, high-level ampicillin-resistant Salmonella enterica serovar Typhimurium strain that caused meningitis in an infant. *Antimicrob. Agents Chemother*. 2002;46(5):1604-6. <http://doi.org/dn3rv6>.
31. Sirinavin S, Garner P. Antibiotics for treating salmonella gut infections. *Cochrane Database Syst. Rev*. 1999;(1):CD001167. <http://doi.org/cbsnvc>.
32. Threlfall EJ. Antimicrobial drug resistance in Salmonella: problems and perspectives in food- and water-borne infections. *FEMS Microbiol. Rev*. 2002;26(2):141-8. <http://doi.org/dnw5xj>.
33. Owusu-Ofori A, Scheld WM. Treatment of Salmonella meningitis: two case reports and a review of the literature. *Int. J. Infect. Dis*. 2003;7(1):53-60. <http://doi.org/cgzd77>.
34. Chiu CH, Ou JT. Persistence of Salmonella species in cerebrospinal fluid of patients with meningitis following ceftriaxone therapy. *Clin. Infect. Dis*. 1999;28(5):1174-5. <http://doi.org/d2bw6m>.
35. Fomda BA, Charoo BA, Bhat JA, Reyaz N, Maroof P, Naik MI. Recurrent meningitis due to Salmonella enteritidis: a case report from Kashmir India. *Indian J. Med. Microbiol*. 2012;30(4):474-6. <http://doi.org/bjrc>.
36. Huang LT, Ko SF, Lui CC. Salmonella Meningitis: Clinical Experience Of Third-Generation Cephalosporins. *Acta Paediatr*. 1997;86(10):1056-8. <http://doi.org/fpcv67>.
37. Visudhiphan P, Chiemchanya S, Visutibhan A. Salmonella Meningitis In Thai Infants: Clinical Case Reports. *Trans. R. Soc. Trop. Med. Hyg*. 1998;92(2):181-4. <http://doi.org/ct74dh>.
38. Paton JH, Mirfattahi MB. Salmonella meningitis acquired from pet snakes. *Arch. Dis. Child*. 1997;77(1):93. <http://doi.org/d48dtv>.
39. Koç E, Turkyilmaz C, Atalay Y, Sen E. Imipenem for treatment of relapsing Salmonella meningitis in a newborn infant. *Acta Paediatr. Jpn*. 1997;39(5):624-5. <http://doi.org/b4f329>.
40. Bhutta ZA. Quinolone-resistant salmonella paratyphi B meningitis in a newborn: a case report. *J. Infect*. 1997;35(3):308-10. <http://doi.org/bkkwvx>.
41. American Academy of Pediatrics. Salmonella infections. In: Pickering LK, Baker CJ, Kimberlin DW, Long SS, eds. Red Book: 2009 Report of the Committee on Infectious Diseases. 28th ed. Elk Grove Village: American Academy of Pediatrics; 2009 [cited 2015 Nov 29]. p. 584-9. Available from: <https://goo.gl/UyJo9g>.
42. Kinsella TR, Yogev R, Shulman ST, Gilmore R, Chadwick EG. Treatment of Salmonella meningitis and brain abscess with the new cephalosporins: two case reports and a review of the literature. *Pediatr. Infect. Dis. J*. 1987;6(5):476-80. <http://doi.org/crq2w>.
43. Su LH, Chiu CH, Chu C, Ou JT. Antimicrobial resistance in non-typhoid Salmonella serotypes: a global challenge. *Clin. Infect. Dis*. 2004;39(4):546-51. <http://doi.org/cxvvrn>.
44. Srifuengfung S, Chokephaibulkit K, Yungyuen T, Tribuddharat C. Salmonella meningitis and antimicrobial susceptibilities. *Southeast Asian J. Trop. Med. Public Health*. 2005;36(2):312-6.
45. McCracken GH Jr, Mize SG, Threlkeld N. Intraventricular gentamicin therapy in gram-negative bacillary meningitis of infancy. Report of the Second Neonatal Meningitis Cooperative Study Group. *Lancet*. 1980;1(8172):787-91. <http://doi.org/ddvpnc>.
46. Eliopoulos GM, Eliopoulos CT. Ciprofloxacin in combination with other antibiotics. *Am J Med*. 1989;87(5A):17S-22S. <http://doi.org/dxpxkb>.
47. Hampel B, Hullmann R, Schmidt H. Ciprofloxacin in pediatrics: worldwide clinical experience based on compassionate use safety report. *Pediatr. Infect. Dis. J*. 1997;16(1):127-9. <http://doi.org/dzp8dd>.
48. Jick S. Ciprofloxacin safety in a pediatric population. *Pediatr. Infect. Dis. J*. 1997;16(1):130-4. <http://doi.org/bpmh2w>.
49. Workman MR, Price EH, Bullock P. Salmonella meningitis and multiple cerebral abscesses in an infant. *Int. J. Antimicrob. Agents*. 1999;13(2):131-2. <http://doi.org/dtfngx>.
50. Threlfall EJ, Ward LR, Rowe B. Resistance to ciprofloxacin in non-typhoidal salmonellas from humans in England and Wales-the current situation. *Clin. Microbiol. Infect*. 1999;5(3):130-4. <http://doi.org/cmm5p>.