



Iberoamerican Journal of Medicine

ISSN: 2695-5075

ISSN-L: 2695-5075

iberoamericanjm@gmail.com

Hospital San Pedro

España

de la Parte-Serna, Alejandro Carlos; Ortega-Soria, Ricardo; Oliván-Gonzalvo, Gonzalo
Rubinstein-Taybi syndrome: principal oral and dental disorders and literature update
Iberoamerican Journal of Medicine, vol. 3, núm. 2, 2021, pp. 169-172
Hospital San Pedro
España

DOI: <https://doi.org/10.5281/zenodo.4483765>

Disponible en: <https://www.redalyc.org/articulo.oa?id=692072542010>

- Cómo citar el artículo
- Número completo
- Más información del artículo
- Página de la revista en [redalyc.org](https://www.redalyc.org)

[redalyc.org](https://www.redalyc.org)

Sistema de Información Científica Redalyc

Red de Revistas Científicas de América Latina y el Caribe, España y Portugal
Proyecto académico sin fines de lucro, desarrollado bajo la iniciativa de acceso
abierto



**IBEROAMERICAN
JOURNAL OF
MEDICINE**

iberoamericanjm

Journal homepage: www.iberoamericanjm.tk

Case Report

Rubinstein-Taybi syndrome: principal oral and dental disorders and literature update

Alejandro Carlos de la Parte-Serna ^{a,*}  , Ricardo Ortega-Soria ^b  , Gonzalo Oliván-Gonzalvo ^c 

^a Faculty of Health and Sports Sciences, University of Zaragoza, Huesca, Spain

^b Pediatrics Emergency Service, HLA Hospital Montpellier, Zaragoza, Spain

^c Social Services Institute of Aragón, Zaragoza, Spain

ARTICLE INFO

Article history:

Received 5 January 2021

Received in revised form 19 January 2021

Accepted 22 January 2021

Keywords:

Rubinstein-Taybi syndrome
Odontostomatology disorders
Pediatric dentistry
Disabled persons
Determination of healthcare needs
Special patients
Talon cuspis

ABSTRACT

Introduction: Oral and dental (OD) disorders in children with Rubinstein-Taybi syndrome (RTS) are frequent but not well-known by dentists and pediatricians due to the syndrome being extremely rare.

Objective: To describe the OD findings observed in a 5-year-old girl with RTS and to update the literature.

Clinical case: The patient presented the following OD manifestations: prominent lower lip, narrow mouth opening, narrow and arched palate, history of angular cheilitis, micrognathia, poor lingual motility, plaque and tartar, bleeding from gingival areas due to poor dental prophylaxis, and malocclusion in the form of an anterior open bite. These OD manifestations are seen in more than 40-60% of patients with RTS.

Conclusions: Professionals who treat children with RTS should become aware of the advisability of referring them to the pediatric dentist from 1 year of age and performing check-ups every 6 months. Dental management is often difficult so collaboration with anesthesiologists is recommended in order to carry out a safe and effective treatment.

© 2021 The Authors. Published by Iberoamerican Journal of Medicine. This is an open access article under the CC BY license (<http://creativecommons.org/licenses/by/4.0/>).

HOW TO CITE THIS ARTICLE: de la Parte-Serna AC, Ortega-Soria R, Oliván-Gonzalvo G. Rubinstein-Taybi syndrome: principal oral and dental disorders and literature update. *Iberoam J Med.* 2021;3(2):169-172. doi: 10.5281/zenodo.4483765.

1. INTRODUCTION

Rubinstein-Taybi syndrome (RTS) is a genetic disorder, passed down through families in an autosomal dominant

fashion, originated from abnormalities in CREBBP (locus cromosoma 16p13.3) or EP300 (locus cromosoma 22q13.2) genes. RTS estimated prevalence varies from 1:100.000 to 1:300.000 births, with no observed differences related to gender. RTS is clinically characterised by distinctive facial

* Corresponding author.

E-mail address: alejandro.delaparte@gmail.com

ISSN: 2695-5075 / © 2021 The Authors. Published by Iberoamerican Journal of Medicine. This is an open access article under the CC BY license

(<http://creativecommons.org/licenses/by/4.0/>).

<http://doi.org/10.5281/zenodo.4483765>

features, broad and radially deviated thumbs and first toes, short stature, microcephaly and moderate to severe intellectual disability. Additional features include ocular abnormalities, hearing loss, respiratory difficulties, heart and kidney congenital defects, cryptorchidism, feeding problems, recurrent infections, severe constipation, odontostomatology disorders and a higher risk of malignancies [1, 2].

Odontostomatology disorders in patients with RTS are quite frequent but not so well-known by odontology and paediatrics professionals due to the syndrome being extremely rare. In 1990 Hennekam et al. [3] underwent the largest case study and compared it with the existing literature. In their work they observed in the jaws a high frequency of two or more talon cusps in patients with RTS. This finding, rarely appearing in the healthy population or in relation to other syndromes, strongly helped in the field of dysmorphology to link the presence of talon cusps with the diagnosis in suspected RTS patients.

In this work we describe the odontostomatologic findings in a child patient with RTS and we update the existing literature.

2. CLINICAL CASE

A 5-year-old child diagnosed with RTS after a genetic study, visits the dental practice in Health Center Seminario in Saragossa, Spain, for her first OD evaluation. The initial OD exploration is quite limited due to the reticence of the patient to be examined. Nevertheless, we observe first-phase mixed dentition with deciduous teeth cohabiting with the first permanent molar. We highlight the presence of tartar in the lower incisors, both in the buccal/labial (Figure 1) and the lingual (Figure 2) regions. There is no presence of cavities. We also observe macroglossia and lingual interposition in the anterior area (Figure 3) that produced anterior open bite. The patient's mother refers to her habit to stick out her tongue, especially during the night that we link with the latter OD manifestation.

The patient is derived for therapy to the oral and dental unit for patients with special needs in Hospital San Juan de Dios in Saragossa, due to the special requirement to sedate these patients for OD assistance in order to evaluate and treat them appropriately. Eliminating the lingual interposition habit is desirable, but given the special circumstances of the patient, the use of some equipment that prevents this habit should be considered. This could help eliminating the presence of anterior open bite. Similarly, dental prophylaxis is advisable to sanitize the oral cavity and allow a more detailed inspection of the

dental pieces. Once sedated, a professional cleaning was performed, removing all the tartar from the oral cavity. The occlusion is kept under surveillance.



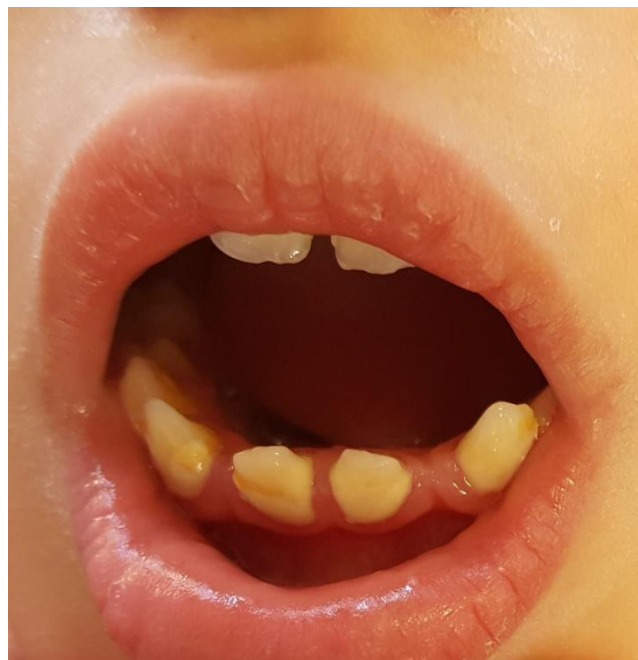

Figure 1: Tartar in the lower incisors in first-phase mixed dentition with deciduous teeth cohabiting with the first permanent molar.



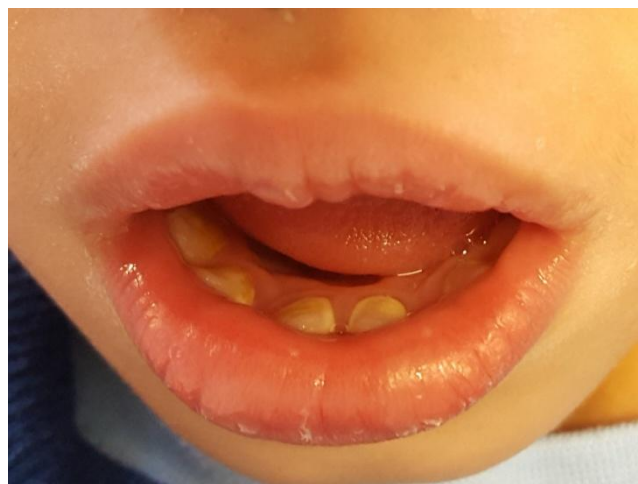

Figure 2: Tartar in the lower incisors in the buccal/labial zone in first-phase mixed dentition with deciduous teeth cohabiting with the first permanent molar.

3. DISCUSSION

RTS can be linked with a variety of oral and dental disorders. In Table 1 we describe the OD manifestations, more frequently described in recent literature for the last 15 years [4-14]. The patient of this clinical case exhibited the

Table 1. Oral and dental manifestations included in the Rubinstein-Taybi syndrome

Oral manifestations	Dental manifestations
Thin upper lip *	Multiple cavities due to poor dental hygiene *
Prominent lower lip **	Plaque and tartar *
Angular cheilitis	Periodontal disease due to poor oral hygiene and immunological deficiencies *
Narrow mouth opening **	Supragingival calculus
Retro/micrognathia *	Talon cusps in permanent upper incisors **
Narrow and arched palate **	Dental crowding, malposition **
Bifid uvula	Malocclusion, cross-bite
Cleft palate/upper lip	Hypomineralization of primary molar teeth
Poor lingual motility	Hypomineralization of incisors and molars
	Hypodontia, hyperdontia
	Persistent primary teeth
	Retained supernumerary teeth
	Congenital teeth

* Present in more than 40% of the patients. ** Present in more than 60% of the patients.

following oral manifestations: prominent lower lip, narrow mouth opening, narrow and arched palate, history of



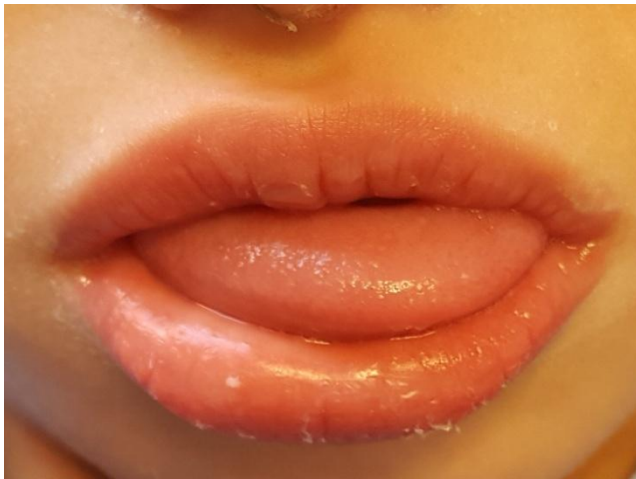

Figure 3: Macroglossia and lingual interposition in the anterior area.

angular cheilitis, micrognathia and poor lingual motility. On the other hand, the dental manifestations included the presence of plaque and tartar, bleeding from gingival areas due to poor dental prophylaxis, and malocclusion in the form of an anterior open bite. All of these OD findings are observed in 40-60% of patients diagnosed with RTS.

Dental treatments for pathologies in children with RTS, given the complexity and lack of cooperation due to their age and mental disability often require a variety of sedation techniques including in some cases, general anesthesia. Previous reports show that, due to the anatomical characteristics of the oral cavities of children with RTS and their frequent gastroesophageal reflux, the process of intubation can be difficult and present risks of aspiration in the tracheobronchial tract [15].

All in all, pediatric patients with RTS frequently exhibit certain OD disorders and so we consider essential to raise

awareness and educate professionals of the importance of referring them to the pediatric dentist from 1 year of age and performing check-ups every 6 months. Dental treatment can often become difficult due to the need of different sedation techniques. We recommend collaboration with anesthesiologists in order to carry out a safe and effective treatment.

4. REFERENCES

1. Stevens CA. Rubinstein-Taybi Syndrome. 2002 Aug 30 [updated 2019 Aug 22]. In: Adam MP, Ardinger HH, Pagon RA, Wallace SE, Bean LJH, Mirzaa G, et al, editors. *GeneReviews®* [Internet]. Seattle (WA): University of Washington, Seattle; 1993–2021.
2. Tekendo-Ngongang C, Owosela B, Fleischer N, Addissie YA, Malonga B, Badoe E, et al. Rubinstein-Taybi syndrome in diverse populations. *Am J Med Genet A*. 2020;182(12):2939-50. doi: 10.1002/ajmg.a.61888.
3. Hennekam RC, Van Doorne JM. Oral aspects of Rubinstein-Taybi syndrome. *Am J Med Genet Suppl*. 1990;6:42-7. doi: 10.1002/ajmg.1320370607.
4. Davidovich E, Eimerl D, Peretz B. Dental treatment of a child with Rubinstein-Taybi syndrome. *Pediatr Dent*. 2005;27(5):385-8.
5. Freitas NM, Imbronito AV, La Scala CS, Lotufo RF, Pustiglioni FE. Periodontal disease in a Rubinstein-Taybi syndrome patient: case report. *Int J Paediatr Dent*. 2006;16(4):292-6. doi: 10.1111/j.1365-263X.2006.00721.x.
6. Stalin A, Varma BR, Jayanthi. Rubinstein Taybi syndrome. *J Indian Soc Pedod Prev Dent*. 2006;24 Suppl 1:S27-30.
7. Bloch-Zupan A, Stachtou J, Emmanouil D, Arveiler B, Griffiths D, Lacombe D. Oro-dental features as useful diagnostic tool in Rubinstein-Taybi syndrome. *Am J Med Genet A*. 2007;143A(6):570-3. doi: 10.1002/ajmg.a.31622.
8. Morales-Chávez MC. Dental management of a patient with Rubinstein-Taybi syndrome. *Spec Care Dentist*. 2010;30(3):124-6. doi: 10.1111/j.1754-4505.2010.00137.x.
9. Münevveroglu AP, Akgöl BB. Rubinstein-taybi syndrome: a case report. *Case Rep Dent*. 2012;2012:483867. doi: 10.1155/2012/483867.
10. Gunashekhar M, Hameed MS, Bokhari SK. Oral and dental manifestations in Rubinstein-Taybi syndrome: report of a rare case. *Prim Dent Care*. 2012;19(1):35-8. doi: 10.1308/135576112798990773.
11. Tiralí RE, Sar C, Cehreli SB. Oro-facio-dental findings of rubinstein-taybi syndrome as a useful diagnostic feature. *J Clin Diagn Res*. 2014;8(1):276-8. doi: 10.7860/JCDR/2014/6710.3929.
12. Roberts TS, Chetty M, Stephen L, Urban M, Fieggen K, Beighton P. Rubinstein-Taybi syndrome: Dental manifestations and management. *S Afr J Child Health*. 2014;8:28-30.
13. Saberbein JAR, Medina RPPS, Pucumucha RCP, Samaniego UMG. Rubinstein-Taybi syndrome, medical and dental care for special needs patients: clinical case report. *Rev Odont Mex*. 2016;20:196-201. doi: 10.1016/j.rodex.2016.08.017.
14. Cavalcanti Monteiro de Oliveira S, Campos Burigo R, Araujo de Lucena Lira G, Bissoto Calvo AF, Kerber Tedesco T, Pettorossi Imparato JC. Síndrome de Rubinstein-Taybi: Reporte de caso con 7 años de seguimiento. *Rev Odontopediatr Latinoam*. 2020;10:102-10.
15. Altintas F, Cakmakaya S. Anesthetic management of a child with Rubinstein-Taybi syndrome. *Paediatr Anaesth*. 2004;14(7):610-1. doi: 10.1111/j.1460-9592.2004.01314.x.