



Iberoamerican Journal of Medicine

ISSN: 2695-5075

ISSN-L: 2695-5075

iberoamericanjm@gmail.com

Hospital San Pedro

España

Covantev, Serghei; Uzdenov, Rasul; Zabudskaya, Kseniya; Belic, Olga
Posterior midline cleft of the atlas – a crucial anatomical variation in vertebral fractures
Iberoamerican Journal of Medicine, vol. 3, núm. 3, 2021, pp. 284-287
Hospital San Pedro
España

DOI: <https://doi.org/10.5281/zenodo.5034577>

Disponible en: <https://www.redalyc.org/articulo.oa?id=692072543017>

- Cómo citar el artículo
- Número completo
- Más información del artículo
- Página de la revista en [redalyc.org](https://www.redalyc.org)

[redalyc.org](https://www.redalyc.org)

Sistema de Información Científica Redalyc

Red de Revistas Científicas de América Latina y el Caribe, España y Portugal
Proyecto académico sin fines de lucro, desarrollado bajo la iniciativa de acceso
abierto



**IBEROAMERICAN
JOURNAL OF
MEDICINE**

iberoamericanjm

Journal homepage: www.iberoamericanjm.tk

Case Report

Posterior midline cleft of the atlas - a crucial anatomical variation in vertebral fractures

Serghei Covantev^{a,*}, **Rasul Uzdenov^b**, **Kseniya Zabudskaya^c**, **Olga Belic^a**

^aDepartment of Anatomy, State Medical and Pharmaceutical University "Nicolae Testemitanu", Chisinau, Republic of Moldova

^bDepartment of Hospital Surgery with the Course of Anesthesiology and Intensive Care, North Caucasian State Academy, Russian Federation

^cDepartment of Genetics, N.N. Blokhin National Medical Research Center of Oncology, Moscow, Russian Federation

ARTICLE INFO

Article history:

Received 15 June 2021

Received in revised form
22 June 2021

Accepted 26 June 2021

Keywords:

Developmental defect

First cervical vertebra

Anatomy

ABSTRACT

The anatomy of the first vertebra, namely atlas, has significant clinical implications. Atlas is situated between the occipital bone and the second cervical vertebra (axis) and is one of the main points of head movement. Most congenital anomalies of the vertebra are diagnosed incidentally during imaging investigations and can be associated with cervical spine anomalies. The neurological symptoms may include weakness in the four limbs, acute neurologic deficits such as transient quadriparesis, paraparesis, Lhermitte's sign, chronic neck pain, and headache. This anomaly is also commonly seen in gonadal dysgenesis, Klippel-Feil syndrome, Arnold-Chiari malformations, and Turner and Down syndrome. Unlike other variations, which arise due to disturbances of ossification posterior midline clefts of the atlas, are different since they are a developmental failure of chondrogenesis. We therefore present an anatomical case and analysis of the literature about posterior arch clefts of atlas.

© 2021 The Authors. Published by Iberoamerican Journal of Medicine. This is an open access article under the CC BY license (<http://creativecommons.org/licenses/by/4.0/>).

* Corresponding author.

E-mail address: kovantsev.s.d@gmail.com

ISSN: 2695-5075 / © 2021 The Authors. Published by Iberoamerican Journal of Medicine. This is an open access article under the CC BY license (<http://creativecommons.org/licenses/by/4.0/>).

<http://doi.org/10.5281/zenodo.5034577>

Hendidura posterior de la línea media del atlas - una variación anatómica crucial en las fracturas vertebrales

INFO. ARTÍCULO

Historia del artículo:

Recibido 15 Junio 2021

Recibido en forma

revisada 22 Junio 2021

Aceptado 26 Junio 2021

Palabras clave:

Defecto de desarrollo

Primera vértebra

cervical

Anatomía

RESUMEN

La anatomía de la primera vértebra, a saber, el atlas, tiene importantes implicaciones clínicas. Atlas está situado entre el hueso occipital y la segunda vértebra cervical (axis) y es uno de los principales puntos de movimiento de la cabeza. La mayoría de las anomalías congénitas de las vértebras se diagnostican de manera incidental durante las investigaciones por imágenes y pueden asociarse con anomalías de la columna cervical. Los síntomas neurológicos pueden incluir debilidad en las cuatro extremidades, déficits neurológicos agudos como cuadriparesia transitoria, paraparesia, signo de Lhermitte, dolor de cuello crónico y dolor de cabeza. Esta anomalía también se observa con frecuencia en la disgenesia gonadal, el síndrome de Klippel-Feil, las malformaciones de Arnold-Chiari y el síndrome de Turner y Down. A diferencia de otras variaciones, que surgen debido a alteraciones de la osificación, las hendiduras de la línea media posterior del atlas, son diferentes ya que son una falla en el desarrollo de la condrogénesis. Por tanto, presentamos un caso anatómico y un análisis de la literatura sobre las hendiduras del arco posterior del atlas.

© 2021 Los Autores. Publicado por Iberoamerican Journal of Medicine. Éste es un artículo en acceso abierto bajo licencia CC BY (<http://creativecommons.org/licenses/by/4.0/>).

HOW TO CITE THIS ARTICLE: Covantev S, Uzdenov R, Zabudskaya K, Belic O. Posterior midline cleft of the atlas – a crucial anatomical variation in vertebral fractures. Iberoam J Med. 2021;3(3):284-287. doi: 10.5281/zenodo.5034577.

1. INTRODUCTION

The anatomy of the first vertebra, namely atlas, has significant clinical implications [1]. Atlas is situated between the occipital bone and the second cervical vertebra (axis). It is one of the main points of head movement, due to joints, and serves as an attachment for several muscles [2]. Anatomically it is not a typical vertebra due to its shape and absence of body and spinous process. Nevertheless, its function and variations of development are important in clinical settings.

Most congenital anomalies of the vertebra are diagnosed incidentally during imaging investigations and are often associated with cervical spine anomalies. Congenital clefts and other developmental anomalies of the atlas vertebra are rare but may present as a diagnostic dilemma especially in neck pain, radiculopathy, neck mass, and after trauma [3, 4]. Particularly, differentiation of developmental variants of the atlas from the burst fracture of Jefferson (fracture into two, three or four segments) is essential to prevent unnecessary medical intervention [5].

We report an anatomical case and analysis of the literature about posterior arch clefts of atlas.

2. CASE REPORT

During routine examination of newly prepared osteology specimens for anatomical classes, we observed an unusual structure of the atlas. Only one case (1,82%) was encountered out of 55 first vertebrae. The anteroposterior length of the atlas was 40.2 mm and the anteroposterior length of the vertebral canal was 37.4 mm. The transverse dimension of the vertebra was 51.3 mm and of the vertebral canal 39.0 mm. The posterior hemiarches were

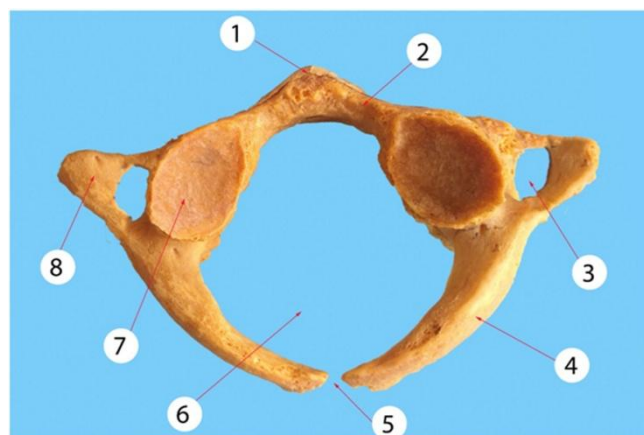

Figure 1: Posterior midline cleft. 1: anterior tubercle; 2: anterior arch; 3: foramen transversarium; 4: posterior arch; 5: posterior midline cleft; 6: vertebral foramen; 7: superior articular surface; 8: transverse process.

completely separated and had a 5 mm defect. Apart from the posterior midline cleft there were no other defects (Figure 1). The defect is classified as type A based on Currarino classification (Figure 2) [6].

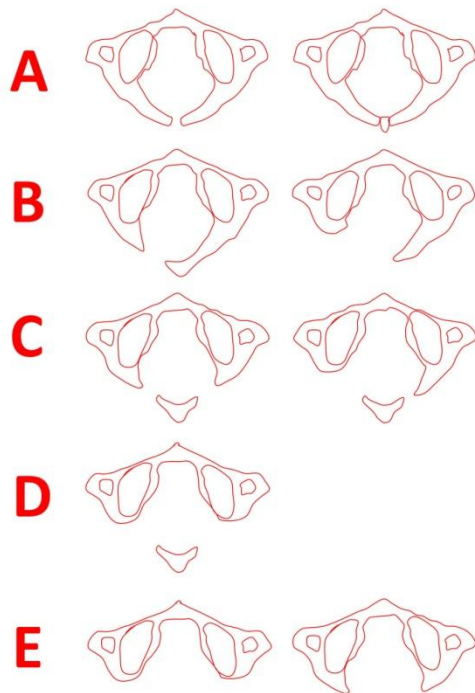

Figure 2: Currarino classification. Type A: failure of posterior midline fusion of the two hemiarches; type B: unilateral defect; type C: bilateral defects; type D: absence of the posterior arch, with persistent posterior tubercle; type E: absence of the entire arch, including the tubercle (based on Currarino and coworkers [6]).

3. DISCUSSION

Anatomical variations and defects of the skeletal system often arise due to disturbances of ossification. Posterior midline clefts of the atlas, rachischisis or spina bifida occulta, are different since they are a developmental failure of chondrogenesis. During dissection of 1613 atlases Geipel noticed that 4% had posterior midline cleft. The majority of his cases (97%) were median clefts. The remaining 3% of cases were located laterally at the level of the vertebral artery sulcus [7, 8].

In the embryological period atlas is formed from three primary ossification centers: an anterior center developing into the anterior tubercle and two lateral centers giving rise to the lateral masses and posterior arch. In approximately 2% of the population, an additional ossification center may arise in the posterior midline, therefore forming into a

posterior tubercle. Fusion of ossicles usually occurs during age 3 to 5 years. Incomplete posterior fusion may even be normal in children up to 10 years old [9].

Congenital anomalies of the posterior atlas arch can be classified according to a system proposed by Currarino and coworkers (figure 2). They can be asymptomatic or present with neck pain, stiffness, and various chronic and acute neurological symptoms [6].

Type A is the common (approximating 80% of cases) type of anomaly and is encountered in 4% of the general population. In contrast, all other morphological types (B to E) are encountered in only 0.69% of the population [9]. This case also reports a type A anomaly, which is the most common.

One of the major concerns regarding posterior clefts is the differential diagnosis with Jefferson burst fracture. This is important to proceed to definite management, which differs between the two conditions. In the case of the midline clefts, when ligamentous and bony injury has been excluded by imaging techniques, management is usually symptomatic with simple analgesics. On the other hand Jefferson fracture treatment consists of external immobilization of the cervical spine with a sternal occipital mandibular immobilization brace or Halo fixation vest for up to 16 weeks [10].

Differentiation of the developmental anomalies from burst fractures of the atlas can be made by inspection of the lateral cervical and open-mouth radiographs and confirmed by CT. On the lateral radiograph the cortical bone of the anterior arch may be absent or indistinct when a cleft is present [11]. Linear tomography may further reveal smooth corticated margins, which contrast with the sharp non-corticated appearance of a fracture [12].

Although, congenital anomalies are benign they frequently occur with various combinations of neural abnormalities, suggesting that an interrelationship may exist. The neurological symptoms may include weakness in the four limbs, acute neurologic deficits such as transient quadriparesis, paraparesis, Lhermitte's sign, chronic neck pain, and headache [13-15]. This anomaly is also commonly seen in gonadal dysgenesis, Klippel-Feil syndrome, Arnold-Chiari malformations, and Turner and Down syndrome [8].

Sometimes bony projections of the type A cleft defect may become symptomatic without exacerbating factors (degeneration, atlanto-axial instability, trauma). The possible explanation is that bony expansion of the posterior hemiarches is pulled by ligamentous and muscular structures that normally insert on the posterior tubercle of the atlas [16]. Surgery is the treatment of choice in

symptomatic cases by excision of the posterior arch. This is performed because a trivial trauma, such as a fall when walking, can precipitate severe neurologic deficits and even respiratory distress [17].

Hegazy stated that the defect in vertebral arch similar to found in our case could be due to developmental failure of fusion of the vertebral arch halves [18]. He added that it mostly affects the lumbosacral region. However, it is a rare anomaly in cervical vertebrae. It is called spina bifida. It is either not manifested called spina bifida occulta or associated with protrusion of meninges or neural tissue noticed seen as a bulge on the back of vertebral column. Moreover, the foramen transversarium found normally in cervical vertebrae represents a separation between the original transverse process and the costal element caused by presence of vertebral vessels.

4. CONCLUSIONS

Awareness of posterior midline clefts is important for proper differential diagnosis in cases of spinal trauma. When spinal trauma has been excluded the patient should be managed conservatively with the exception of symptomatic cases. It is important to consider that this anomaly can be associated with several genetic anomalies.

5. REFERENCES

1. Covantev S, Mazuruc N, Belic O. Kimmerle Anomaly – An Important Anatomical Variation. *Online J Health Allied Scs*. 2018;17(3):8.
2. Pacheco Fernandes RM, Sarmiento Pires LA, Martins Manaia JH, Cisne de Paula R, Babinski MA. Agenesis of the posterior arch of the atlas: an incidental finding in a polytraumatized patient. *Coluna/Columna*. 2019;18:81-3. doi: 10.1590/S1808-185120191801187278.
3. Kwon JK, Kim MS, Lee GJ. The incidence and clinical implications of congenital defects of atlantal arch. *J Korean Neurosurg Soc*. 2009;46(6):522-7. doi: 10.3340/jkns.2009.46.6.522.
4. Prempe RC, Gibson JC, Bhattacharya JJ. Mid-line clefts of the atlas: a diagnostic dilemma. *Spinal Cord*. 2002;40(2):92-3. doi: 10.1038/sj.sc.3101230.
5. Jefferson G. Fracture of the atlas vertebra. Report of four cases, and a review of those previously recorded. *Br J Surg*. 1919;7(27):407-22. doi: 10.1002/bjs.1800072713.
6. Currarino G, Rollins N, Diehl JT. Congenital defects of the posterior arch of the atlas: a report of seven cases including an affected mother and son. *AJNR Am J Neuroradiol*. 1994;15(2):249-54.
7. Geipel P. [Studies on the fissure formation of the atlas and epistropheus. IV]. *Zentralbl Allg Pathol*. 1955;94(1-2):19-84.
8. Schulze PJ, Buurman R. Absence of the posterior arch of the atlas. *AJR Am J Roentgenol*. 1980;134(1):178-80. doi: 10.2214/ajr.134.1.178.
9. Sabuncuoglu H, Ozdogan S, Karadag D, Kaynak ET. Congenital hypoplasia of the posterior arch of the atlas: case report and extensive review of the literature. *Turk Neurosurg*. 2011;21(1):97-103.
10. Hadley MN, Dickman CA, Browner CM, Sonntag VK. Acute traumatic atlas fractures: management and long term outcome. *Neurosurgery*. 1988;23(1):31-5. doi: 10.1227/00006123-198807000-00007.
11. Gehweiler JA Jr, Daffner RH, Roberts L Jr. Malformations of the atlas vertebra simulating the Jefferson fracture. *AJR Am J Roentgenol*. 1983;140(6):1083-6. doi: 10.2214/ajr.140.6.1083.
12. Chambers AA, Gaskill MF. Midline anterior atlas clefts: CT findings. *J Comput Assist Tomogr*. 1992;16(6):868-70. doi: 10.1097/00004728-199211000-00007.
13. Kumar R, Kalra SK, Vaid VK, Sahu RN, Mahapatra AK. Craniovertebral junction anomaly with atlas assimilation and reducible atlantoaxial dislocation: a rare constellation of bony abnormalities. *Pediatr Neurosurg*. 2008;44(5):402-5. doi: 10.1159/000149909.
14. Sharma A, Gaikwad SB, Deol PS, Mishra NK, Kale SS. Partial aplasia of the posterior arch of the atlas with an isolated posterior arch remnant: findings in three cases. *AJNR Am J Neuroradiol*. 2000;21(6):1167-71.
15. Sagiuchi T, Tachibana S, Sato K, Shimizu S, Kobayashi I, Oka H, et al. Lhermitte sign during yawning associated with congenital partial aplasia of the posterior arch of the atlas. *AJNR Am J Neuroradiol*. 2006;27(2):258-60.
16. Connor SE, Chandler C, Robinson S, Jarosz JM. Congenital midline cleft of the posterior arch of atlas: a rare cause of symptomatic cervical canal stenosis. *Eur Radiol*. 2001;11(9):1766-9. doi: 10.1007/s003300000755.
17. Devi BI, Shenoy SN, Panigrahi MK, Chandramouli BA, Das BS, Jayakumar PN. Anomaly of arch of atlas—a rare cause of symptomatic canal stenosis in children. *Pediatr Neurosurg*. 1997;26(4):214-7; discussion 217-8. doi: 10.1159/000121194.
18. Hegazy A. *Clinical embryology for medical students and postgraduate doctors*. Lap Lambert Academic Publishing; 2014.