



Acta medica Lituanica
ISSN: 2029-4174
rimantas.jankauskas@mf.vu.lt
Vilniaus Universitetas
Lituania

Squamous Vaginal Papillomatosis in Prepubertal Female Twins: A Case Report

Boreikait#, Evelina; Bilius, Vytautas; Bumbul-Mazurek, El#bieta; Bumbulien#, #ana

Squamous Vaginal Papillomatosis in Prepubertal Female Twins: A Case Report

Acta medica Lituanica, vol. 28, núm. 2, 2021

Vilniaus Universitetas, Lituania

Disponible en: <https://www.redalyc.org/articulo.oa?id=694072824021>

DOI: <https://doi.org/10.15388/Amed.2021.28.2.18>



Esta obra está bajo una Licencia Creative Commons Atribución 4.0 Internacional.

Squamous Vaginal Papillomatosis in Prepubertal Female Twins: A Case Report

Makšties plokščialąstelinės papilomos dvynėms iki lytinio brendimo: klinikinis atvejis

Evelina Boreikaitė * evelina.boreikaite@gmail.com

Vilnius University Hospital Santaros klinikos, Lithuania

Vytautas Bilius

Vilnius University Hospital Santaros klinikos, Lithuania

Elżbieta Bumbul-Mazurek

University of Warsaw, Polonia

Žana Bumbulienė

Vilnius University Hospital Santaros klinikos, Lithuania

Acta medica Lituanica, vol. 28, núm. 2, 2021

Vilniaus Universitetas, Lithuania

Recepción: 06 Julio 2021

Revisado: 01 Octubre 2021

Aprobación: 20 Octubre 2021

DOI: <https://doi.org/10.15388/Amed.2021.28.2.18>

Redalyc: <https://www.redalyc.org/articulo.oa?id=694072824021>

Abstract: This is the first case describing vaginal papillomatosis with a fibroepithelial polyp of the vulva in a prepubertal girl and vaginal papillomatosis in her twin sister. Parents contacted pediatric urologist regarding their eight-year-old daughter (twin A), who had a growth next to the external urethral meatus. The girl was referred to a pediatric surgeon. The exophytic 3 cm long structure with necrosis on top was found. After obtaining informed consent from girl parents, pediatric surgeon removed the exophytic structure and perform cystoscopy and vaginoscopy for possible changes in the bladder and vagina. Cystoscopy findings were normal. On vaginoscopy, numerous macroscopic papillomatous structures were identified on the cervix and vaginal walls. Vaginal biopsies were performed on the areas affected by papillomatosis. Histopathologic examination showed a fibroepithelial polyp with a central fibrovascular core covered by squamous epithelium and vaginal squamous papillomatosis. The decision was made to perform vaginoscopy on her twin sister (twin B), too. On vaginoscopy, solitary small vaginal papillomas were also found. In this case manifestation of vaginal papillomatosis in twins might have been influenced by inheritance and the same bacterial and viral environment.

Keywords: vaginal papillomatosis, vulvar fibroepithelial polyp, female twins, prepubertal girls.

Summary: Tai pirmasis klinikinis atvejis, kuriame aprašomos makšties plokščialąstelinės papilomos, diagnozuotos dvynėms iki lytinio brendimo, taip pat fibroepitelinis polipas nustatytas vienai iš dvynių. Tėvai kreipėsi į vaikų urologą dėl aštuonerių metų dukters (dvynės A), kuriai pastebėjo darinį šalia išorinės šlaplės angos. Mergaitė buvo nukreipta vaikų chirurgo konsultacijai. Nustatyta egzofitinė 3 cm struktūra su nekroze viršutinėje dalyje. Gavus informuotą mergaičių tėvų sutikimą, vaikų chirurgas pašalino egzofitinę struktūrą ir atliko cistoskopiją bei vaginoskopiją dėl galimų šlapimo pūslės ir makšties pakitimų. Cistoskopijos metu patologijos nerasta. Atliekant vaginoskopiją, ant gimdos kaklelio ir makšties sienelių pastebėta daug makroskopinių papilinių struktūrų, biopsijos ištirtos histologiškai. Histologinis tyrimas nustatė fibroepitelinį polipą, padengtą plokščiu daugiasluoksniu ragėjančiu epitelium, ir makšties plokščialąstelines papilomas. Nuspręsta vaginoskopiją atlikti ir jos dvynei seseriai (dvynė B), kuriai taip pat buvo rasta pavienių mažų makšties papilomų. Dvynių makšties plokščialąstelinės papilomatozės pasireiškimui galėjo turėti įtakos paveldimumas bei ta pati bakterinė ir virusinė infekcija.

Keywords: makšties papilomatozė, vulvos fibroepitelinis polipas, dvynės, mergaitės iki lytinio brendimo.

Introduction

This is the first case describing vaginal papillomatosis with a fibroepithelial polyp of the vulva in a prepubertal girl and vaginal papillomatosis in her twin sister. Papillomatosis is a rare pathology of the female genitals. In the literature, most cases are associated with vulvar papillomatosis. The prevalence of vulvar vestibular papillomatosis is from 1% to 5% and is higher among young women [1,2], while the prevalence of vaginal squamous papillomatosis is unknown. According to literature, described cases occur in women ranging from 24 to 46 years [2-6]. There are no case reports available of this pathology in prepubertal girls. Fibroepithelial polyps of the vulva are diagnosed in older women, commonly aged 40 years, and are rarely seen before menarche or after menopause [7,8]. In literature we have found only four cases of fibroepithelial polyps in female newborns [9-12].

Case report

Parents contacted pediatric urologist regarding their eight-year-old daughter (twin A), who had a growth next to the external urethral meatus. The girl was referred to a pediatric surgeon. The exophytic 3 cm long structure with necrosis on top was found next to the external urethral meatus (Figure 1). There were no other abnormal findings found on medical examination. Ultrasound imaging of the kidneys and pelvic organs also showed no pathology. After obtaining informed consent from the girl parents, during general anesthesia the pediatric surgeon removed the exophytic structure next to the external urethral meatus. It was also decided to perform cystoscopy and vaginoscopy for possible changes in the bladder and vagina. Cystoscopy findings were normal. On vaginoscopy, numerous macroscopic papillomatous structures were identified on the cervix and vaginal walls (Figure 2). Vaginal biopsies were performed in areas that were affected by papillomatosis. Histopathologic examination showed a fibroepithelial polyp with a central fibrovascular core covered by squamous epithelium and vaginal squamous papillomatosis. The specimens were analyzed for human papillomavirus DNA by real-time PCR assay (Anyplex II HPV28 Detection; Seegene) and were negative for 19 high risk HPV types (16,18,26,31,33,35,39,45,51,52,53,56,58,59,66,68,69,73,82) and 9 low risk HPV types (6,11,40,42,43,44,54,61,70).

Because the patient had a twin sister (twin B), the decision was made to perform vaginoscopy and cystoscopy for the second twin (twin B). Her cystoscopy was also normal. On vaginoscopy, solitary small vaginal papillomas were found (Fig. 3). The decision was made not to take a biopsy, and she was not analyzed for HPV DNA.

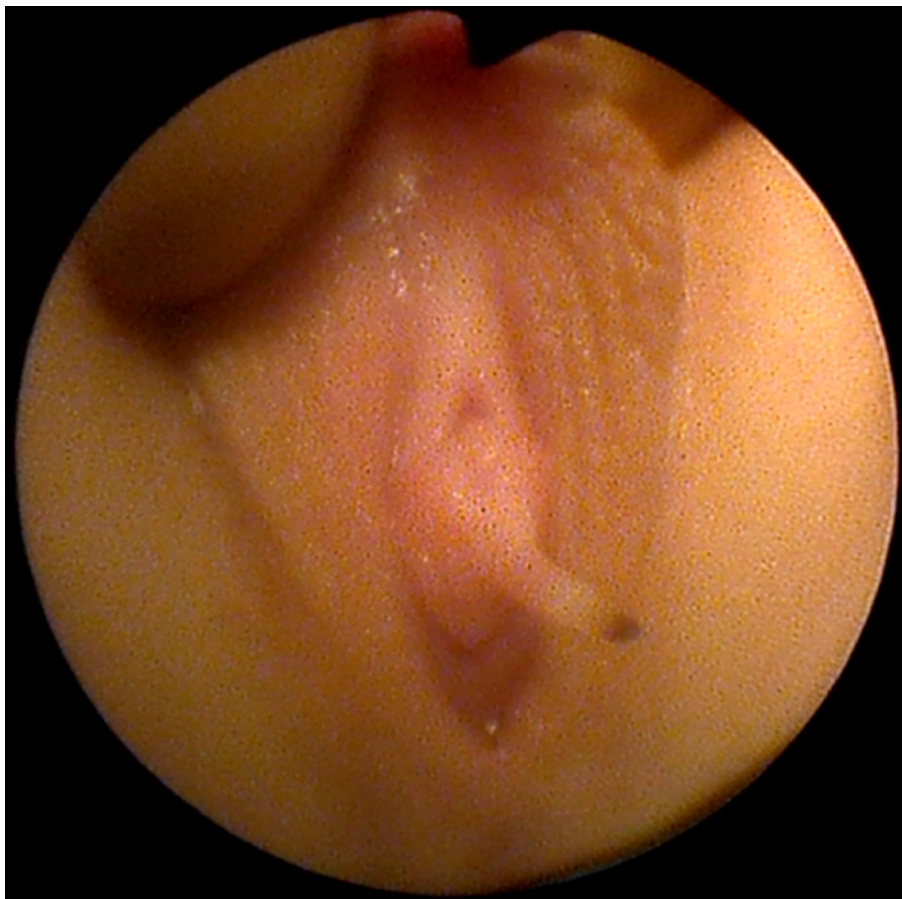

Figure 1.

Fibroepithelial vulvar polyp next to the external urethral meatus inferior part (twin A).

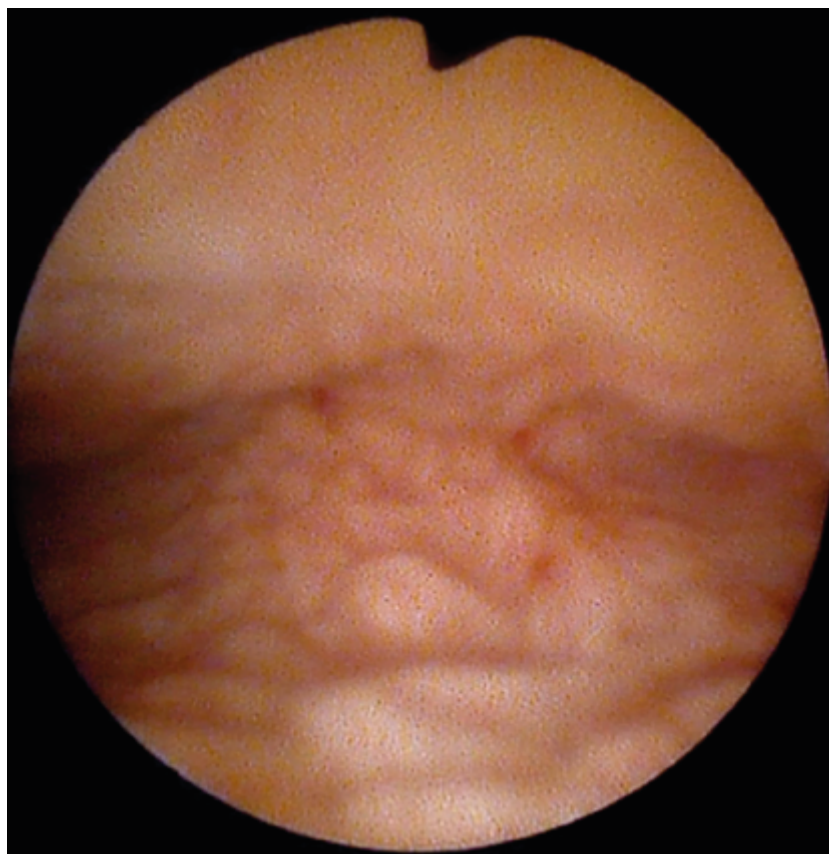

Figure 2.

Vaginoscopy of twin A: papillomatous structures on vaginal walls.

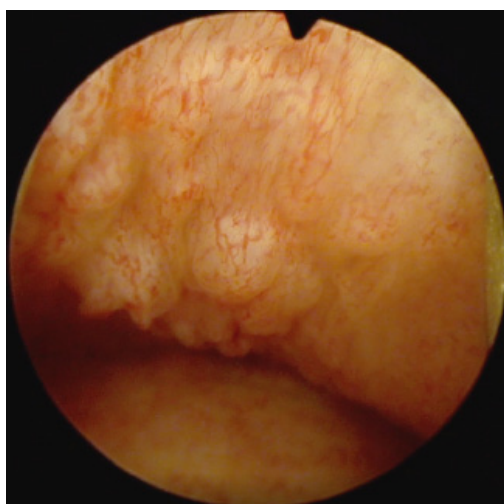

Fig. 3.

Vaginoscopy of twin B: solitary small vaginal papillomas.

Literature review

The majority of authors state that papillomatosis is a normal variant of the women genital mucosa [1,2,13,14]. In 1981, Altmeyer first described these lesions of the vulvar mucosa and named them pseudocondylomata of the vulva [15]. Up-to-date there are still many terminologies

being used such as micropapillomatosis, papillae, pseudocondylomata, squamous papillomatosis, pruritic squamous papillomatosis, and hirsutoid papillomatosis. This might explain the unclear etiology of genital papillomatosis [1,6,15,16].

The clinical similarity of genital papillomatosis to warts has caused a disagreement about its etiology [5]. Results of most studies have shown that HPV is not associated with papillomatosis [6,14,17]. Although some authors state that the lesions are HPV-associated, [18] it is challenging for specialists to differentiate genital warts from genital papillomatosis, resulting in the wrong treatment choice. Five clinical features (Table 1), presented by Moyal-Barranco et al. could be used to diagnose and differentiate genital papillomatosis from other pathologies thus making additional procedures such as biopsies and HPV tests unnecessary [17].

Clinical features	Genital papillae	Condylomata acuminata
Distribution	Symmetrical, linear array	Random
Palpation	Soft	Firm
Color	Pink, same as adjacent mucosa	Pink, white, and red lesions often associated
Base	Bases of individual projections remain separate	Superficial filiform projections coalesce in a common base
Acetic acid test	No circumscribed whitening	Whitening in most cases

Table 1.
Clinical features of genital papillae.

The majority of patients with genital papillomatosis are asymptomatic, whereas others might have complex symptoms (pruritus, pain or burning, dyspareunia) [6]. Growdon et al. noticed that HPV was diagnosed in symptomatic patients [18]. However, other authors have not determined this association [19].

Histology in cases of genital papillomatosis showed koilocytosis, which is a sign of HPV infection [20,21]. There are opinions that glycogen production has an impact on genital epithelium causing the formation of pales in the cell cytoplasm, which is easily misinterpreted as koilocytosis. Therefore, HPV can be over-diagnosed with histologic koilocytosis [6,16].

A fibroepithelial polyp of the vulva is a mucosal polypoid lesion, which consists of a connective tissue core and a cover of benign squamous epithelium [22]. It is known that the growth of these polyps is related to hormonal factors, hence it is important to ensure follow-up [8]. The treatment of vulvar polyps is excision, and its recurrence is rare [23]. Fibroepithelial polyps are benign lesions and, currently, there are no cases that have reported their transformation into malignant lesions [11].

Conclusions

Vaginal squamous papillomatosis and vulvar fibroepithelial polyps are rare conditions in young girls. According to the literature, this is the

first case of vaginal papillomatosis in twins. In our described case, the manifestation of papillomatosis in both girls might have been influenced by inheritance and the same bacterial and viral environment. There is a need for future studies confirming this relationship.

References

1. Welch JM, Nayagam M, Parry G, et al. What is vestibular papillomatosis? A study of its prevalence, aetiology and natural history. *Br J Obstet. Gynaecol.* 1993;100(10):939–942. doi: <https://doi.org/10.1111/j.1471-0528.1993.tb15112.x>.
2. Salvini C, De Magnis A. Multiple papillae on labia minora. *Cmaj.* 2008;179(8):799–800. doi: <https://doi.org/10.1503/cmaj.080196>.
3. Rodriguez Prieto MA, Vega Gutierrez J, Sanchez Sambucety P. Vestibular papillae of the vulva. *Int J Dermatol.* 2004;43(2):143–144. doi: <https://doi.org/10.1111/j.1365-4632.2004.01863.x>.
4. Wollina U, Verma S. Vulvar vestibular papillomatosis. *Indian J Dermatol Venereol Leprol.* 2010;76(3):270. doi: <https://doi.org/10.4103/0378-6323.62971>.
5. Ozkur E, Falay T, Turgut Erdemir AV, et al. Vestibular papillomatosis: an important differential diagnosis of vulvar papillomas. *Dermatol Online J.* 2016;22(3). doi: <https://doi.org/10.5070/d3223030368>.
6. Sarifakioglu E, Erdal E, Gunduz C. Vestibular papillomatosis: Case report and literature review. *Acta Derm Venereol.* 2006;86(2):177–178. doi: <https://doi.org/10.2340/00015555-0027>.
7. Smart VA, Roger EI, Ricca RL, et al. Fibroepithelial Vaginal Polyps in a Newborn Female. *Urology.* 2019;132:161–163. doi: <https://doi.org/10.1016/j.urology.2019.06.026>.
8. Sharma S, Albertazzi P, Richmond I. Vaginal polyps and hormones – is there a link? A case series. *Maturitas.* 2006;53(3):351–355. doi: <https://doi.org/10.1016/j.maturitas.2005.06.007>.
9. Alotay AA, Sarhan O, Alghanbar M, et al. Fibroepithelial vaginal polyp in a newborn. *Urol Ann.* 2015;7(2):277. doi: <https://doi.org/10.4103/0974-7796.152952>.
10. Pul M, Yilmaz N, Gurses N, et al. Vaginal polyp in a newborn - A case report and review of the literature. *Clin Pediatr (Phila).* 1990;29(6):346. doi: <https://doi.org/10.1177/000992289002900612>.
11. Jallouli M, Trigui L, Gargouri A, et al. Vaginal polyp in a newborn. *Eur J Pediatr.* 2008;167(5):599–600. doi: <https://doi.org/10.1007/s00431-007-0524-x>.
12. Thomas P, Rai P. Vaginal fibroepithelial polyp in a neonate: a rare case. *Eur J Obstet Gynecol Reprod Biol.* 2016;203:340. doi: <https://doi.org/10.1016/j.ejogrb.2016.05.052>.
13. Chan CC, Chiu HC. Images in clinical medicine. Vestibular papillomatosis. *N Engl J Med.* 2008;358(14):1495. doi: <https://doi.org/10.1056/nejmicm076056>.
14. Prieto MA, Gutiérrez JV, Sambucety PS. Vestibular papillae of the vulva. *Int J Dermatol.* 2004;43(2):143–144. doi: <https://doi.org/10.1111/j.1365-4632.2004.01863.x>.

15. Altmeyer P, Chliff GN, Holzman H. Pseudokondylome der vulva. Geburtshilfe Frauenheilkd. 1981;41(11):783–786. doi: <https://doi.org/10.1055/s-2008-1036990>.
16. Bergeron C, Ferenczy A, Richart RM, et al. Micropapillomatosis labialis appears unrelated to human papilloma- virus. Obstet Gynecol. 1990;76(2):281–286.
17. Moyal-Barracco M, Leibowitch M, Orth G. Vestibular papillae of the vulva: lack of evidence for human papillomavirus etiology. Arch Dermatol. 1990;126(12): 1594-1598. doi: <https://doi.org/10.1001/archderm.126.12.1594>.
18. Growdon WA, Fu YS, Lebherz TB, et al. Pruritic vulvar squamous papillomatosis: evidence for human papillomavirus infection. Obstet Gynecol. 1985;66(4):564–568.
19. Wang AC, Hsu JJ, Hsueh S, et al. Evidence of human papillomavirus deoxyribonucleic acid in vulvar squamous papillomatosis. Int J Gynecol Pathol. 1991;10(1):44–50. doi: <https://doi.org/10.1097/00004347-199101000-00005>.
20. Beznos G, Coates V, Focchi J, et al. Biomolecular study of the correlation between papillomatosis of the vulvar vestibule in adolescents and human papillomavirus. Scientific World Journal. 2006;6:628-636. doi: <https://doi.org/10.1100/tsw.2006.130>.
21. Hørding U, Rygaard C, Ruge S, et al. Cervical koilocytosis and high risk HPV types: the benefit of laser vaporization. Eur J Obstet Gynecol Reprod Biol. 1993;51(2):125-130. doi: [https://doi.org/10.1016/0028-2243\(93\)90024-7](https://doi.org/10.1016/0028-2243(93)90024-7).
22. Halvorsen TB, Johannesen E. Fibroepithelial polyps of the vagina: Are they old granulation tissue polyps? J Clin Pathol. 1992;45(3):235–240. doi: <https://doi.org/10.1136/jcp.45.3.235>.
23. Burt RL, Prichard RW, Kim BS. Fibroepithelial polyp of the vagina. A report of five cases. Obstet Gynecol. 1976; 47 (1) : 52S - 54S.

Notas de autor

- * Corresponding author: Evelina Boreikaitė, Vilnius University, Vilnius University Hospital Santaros klinikos, Clinic of Obstetrics and Gynaecology, Santariskiu st. 2, LT-08661, Vilnius, Lithuania. E-mail: evelina.boreikaite@gmail.com