



Revista Salud Uninorte

ISSN: 0120-5552

ISSN: 2011-7531

Fundación Universidad del Norte, División de Ciencias de la

Vergara Amador, Enrique; Hernandez Solano, Manuel A.
Flexor tendon injuries in children. About a series of cases
Revista Salud Uninorte, vol. 34, no. 2, 2018, May-August, pp. 253-262
Fundación Universidad del Norte, División de Ciencias de la

DOI: <https://doi.org/10.14482/sun.34.2.616.75>

Available in: <https://www.redalyc.org/articulo.oa?id=81759552002>

- How to cite
- Complete issue
- More information about this article
- Journal's webpage in redalyc.org

UNEN
redalyc.org

Scientific Information System Redalyc
Network of Scientific Journals from Latin America and the Caribbean, Spain and Portugal

Project academic non-profit, developed under the open access initiative

Flexor tendon injuries in children. About a series of cases

Lesiones de los tendones flexores en niños. A propósito de una serie de casos

Enrique Vergara Amador¹, Manuel A. Hernandez Solano²

Abstract

Objective: to describe the clinical characteristics of a series of pediatric patients with injuries of flexor tendons of the hand and their functional results..

Materials and methods: This is a retrospective study of patients with flexor tendon injuries over a two-year period. Variables analyzed were: age, sex, laterality, trauma mechanism, affected area, associated lesions and results with TAM scale.

Inclusion criteria: age 0-16 years, diagnosis of flexor lesion and minimum follow-up of 10 weeks.

Results: Twenty-one patients were found, 15 of them had a cutting injury. One case had bilateral involvement. Zone V was the most affected in all cases, followed by zone II. The most frequent associated lesions were collateral nerve and ulnar nerve injuries. Short-term results were good in most patients.

Conclusions: A high index of suspicion is necessary for the diagnosis of these lesions; in pediatric patients, surgical exploration is recommended in case of clinical suspicion of tendinous lesion. Primary repair is the gold standard of treatment and the results are good with an adequate follow-up and immobilization protocol.

Keywords: tendons, tendon injuries, hand injuries, child.

Fecha de recepción: 4 de julio de 2017
Fecha de aceptación: 10 de octubre de 2017

¹ Associate Professor. Orthopedics and Traumatology. Universidad Nacional de Colombia. E-mail: enrique-vergaramd@gmail.com

² Resident of Orthopedics and Traumatology. Universidad Nacional de Colombia. E-mail: manuelalejandrarama@gmail.com

Correspondencia: Enrique Vergara. Universidad Nacional de Colombia. Carrera 45 N° 26-85 - Edificio Uriel Gutiérrez Bogotá D.C., Colombia (+57 1) 316 5000

Resumen

Objetivo: describir las características clínicas de una serie de pacientes pediátricos con lesiones de tendones flexores de la mano y sus resultados funcionales.

Materiales y métodos: es un estudio retrospectivo de pacientes con lesiones de tendones flexores en un periodo de dos años. Variables analizadas fueron: edad, sexo, lateralidad, mecanismo de trauma, zona afectada, lesiones asociadas y resultados con escala TAM. Criterios de inclusión: edad 0 -16 años, diagnóstico de lesión de flexores y seguimiento mínimo de 10 semanas.

Resultados: Se encontraron 21 pacientes, 15 de ellos tuvieron lesión por objeto cortante. Un caso tuvo compromiso bilateral. La zona V fue la más afectada en todos los casos, seguida de la zona II. Las lesiones asociadas más frecuentes fueron lesiones de nervios colaterales y del nervio cubital. Los resultados a corto plazo fueron buenos en la mayoría de los pacientes.

Conclusiones: Es necesario un alto índice de sospecha para el diagnóstico de estas lesiones; en pacientes pediátricos se recomienda exploración quirúrgica en caso de sospecha clínica de lesión tendinosa. La reparación primaria es el estándar de oro de tratamiento y los resultados son buenos con un esquema de seguimiento e inmovilización adecuado.

Keywords: tendones, traumatismo de los tendones, traumatismos de la mano, niño.

INTRODUCTION

Flexor tendons injuries in children represent a diagnostic and therapeutic challenge for surgeons. These injuries can go unnoticed and rehabilitation is difficult, but good results are achieved after treatment.

The incidence of these lesions in children has been estimated at 3.6 / 100,000 children per year (1). Flexor zones II and V are the most commonly affected and it is very strange to see these lesions in children younger than two years old, although they have been described in newborns occurring during emergency caesarean deliveries (2). "Buds" or higher incidence peaks have also been observed in holidays times, in which children tend to manipulate sharp instruments (2).

The most common trauma mechanism is caused by cutting glass, followed by sharp object injuries (knives). Associated neurological injuries are commonly found in III and V flexor zones, and they are not frequently associated with

finger fractures or extensor tendon injuries (1). These injuries are more common in men than in women, and most commonly affect the right hand (1, 3).

The objective of this study is to describe the clinical features of a series of patients with flexor tendon injuries of the hand and their functional results in short term.

MATERIALS AND METHODS

This is a retrospective study of pediatric patients with flexor tendon injuries of the hand, during a period of two years from April 2015 to April 2017, in the hospital base of the study.

Inclusion criteria were age between 0 and 16 years, with a diagnosis of flexor tendon injury made by a specialist, and a minimum follow-up of 10 weeks.

The variables analyzed were: age, gender, laterality, trauma mechanism, affected flexor

zone, associated injuries and, in short term, the functional outcome were assessed with the Total Active Motion (TAM) scale of the American Society of Surgery of the Hand (ASSH).

The study was approved by the medical ethics committee of the Hospital.

RESULTS

Twenty-two (22) patients were included in the study. The average age was 7.28 years (1-16). Fifteen patients (71.4%) were men. The right limb was affected in twelve cases

(52.4%), and there was a case with bilateral involvement. The most common trauma mechanism corresponded to sharp trauma (15 cases, 71.4%), partly produced by broken glasses, glass windows or paintings. The sharp mechanism traumas were caused by knife (13%) in three cases, associated with neglected or aggressive acts. Table 1.

Affected flexor zones

Flexors zones of the hand are the same in adults and children. Figures 1-2. (4).

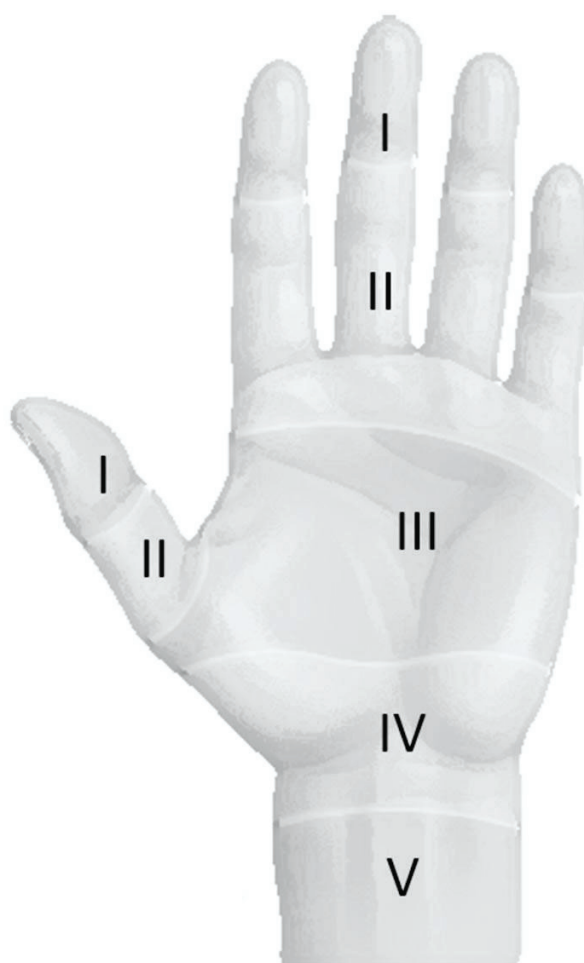

Figure 1. Flexor zones in the hand

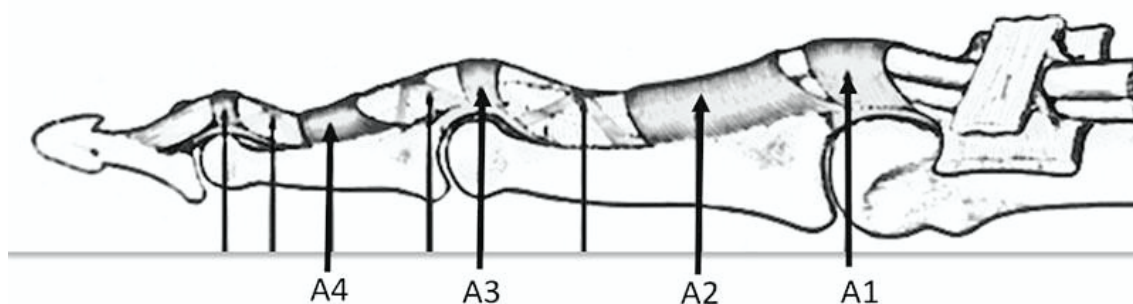

Fuente:

Figure 2. Diagram of the tendon sheath of the fingers and pulley system

The most affected flexor zone in this series was the V in eleven cases (52.3%). The biggest of these traumas were produced by a high-energy cutting mechanism, mainly accidentally broken pottery and glass. The zone II was the next most affected with a total

of 8 patients (38%). In these there were also accidental injuries for broken glass or ceramic. The lesions in zone III corresponded to 14.2% of the population -three cases-, in zone I and in IV only a case of each (Table 1).

Table 1. Characteristics of patients in the study

Patient	Age	Gender	Mechanism	Affected limb	Flexor zone	Injured flexor tendon (s)
1	7	F	Cutting wound, glass door	Left	V	FCR, partial injury of PL
2	6	M	Cutting wound, ceramics (sink)	Left	V	Digit 3-5: FDS, FDP
3	13	M	Cutting wound (bulb)	Right	III	Digit 3: FDS, FDP
4	3	F	Cutting wound, ceramics (sink)	Left	II-III	Digit 2,3: FDP
5	7	M	Cutting wound, glass	Right	IV	FCU
6	8	M	Cutting wound, glass (door)	Right	V-VI	Digit 2-5: FDS, FDP, FCU, PL
7	4	M	Cutting wound, glass bottle	Right	V	Digit 2-3: FDS, PL, FCR
8	11	M	Cutting wound, glass (picture)	Bilateral	V	Left: digit 3: FDS, digit 4,5: FCU, FDS. Right: partial injury FDS
9	15	M	Cutting wound, glass	Left	V	FCU
10	3	M	Blunt-force wound, iron door	Left	II	FDP
11	1	F	Cutting wound, edge tile	Right	II	FDP
12	8	M	Sharp wound, knife	Right	V	FCU
13	14	M	Sharp wound, knife	Left	V	FCU (90%)

Patient	Age	Gender	Mechanism	Affected limb	Flexor zone	Injured flexor tendon (s)
14	7	M	Cutting wound, glass	Right	I-II	FDP
15	9	F	Blunt-force wound, sinks	Right	II-III	Digit 5: Abductor digiti minimi, FDS
16	13	M	Sharp wound, glass	Right	II	Digit 3: FDS, FDP
17	7	M	Blunt-force, iron, fluorescent tubes	Right	V	Digit 2: FPL, FDS, FDP. PL
18	1	F	Sharp, knife	Left	II	2-4 digits: FDS, FDP
19	5	M	Cutting wound, glass	Right	II	FDS 2nd digit (30%)
20	6	F	Cutting wound, glass	Left	V	FCU, digit 2-4: FDC, FDP
21	5	M	Cutting wound, glass	Left	V	2,3 digit: FCR, FDS, FDP

M: male, F: female. FCR: flexor carpi radialis, PL: palmaris longus, FDS: flexor digitorum superficialis, FCU: flexor carpi ulnaris, FDP: flexor digitorum profundus, FPL flexor pollicis longus.

Injured flexors

There was a total of 65 documented lesions. More Injured tendons were the FDS and FDP. Regarding the FDS, there were 25 tendons injured in total (37%) in 12 patients. FDP was also injured 23 times in 11 patients. In 8 patients both tendons were found injured. Of the remaining patients who took only superficial or deep flexor tendon injury, these lesions were isolated or with other different injuries.

The most frequently injured tendon after previous was the FCU in 7 patients (10%). The other injured tendons PL-four cases-, FCR - three cases-, occurred sporadically. There were five cases of partial lesions (7.4%).

Primary repair of injured tendons was performed during admission. Lesions were repaired fully in 91% of patients. In one patient (case 19) only deep tendons were repaired due to age and the difficult reparation in the affected zone. In another patient (case 15) only muscle ADQ was repaired, leaving the superficial tendon injury unrepaired.

The most commonly used technique was Kessler knot in twelve patients (54%), followed by Adelaide knot in four patients (18%) and double Kessler in 4 cases (18%). Figure 3, 4.

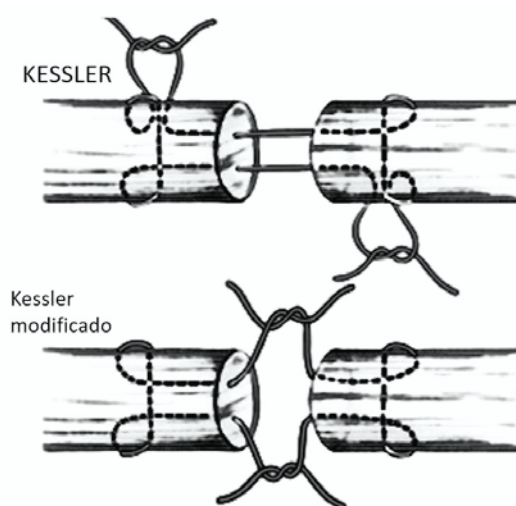

Image above shows the original classic description. Below, a modification is shown, leaving knots at the juncture of the tendons. In this diagram the suture is passed 2 times. It could be done with 4 steps.

Figure 3. Kessler type knot

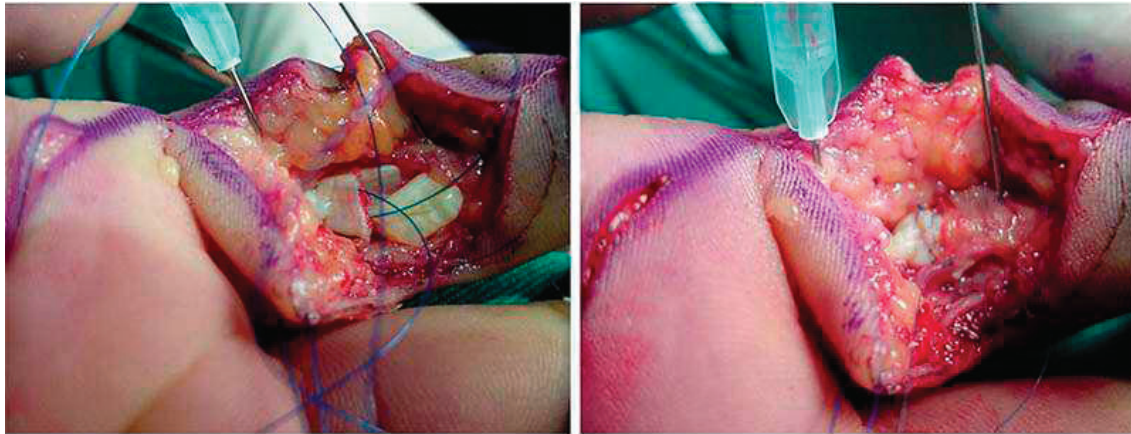

Fuente:

Figure 4. Design of modified Kessler suture in zone II of finger flexor with epitendinous suture

With the remaining patients, in one case (4%) nonabsorbable polypropylene (Prolene) was used to repair a myotendinous injury with simple points (12); in another patient, a crossed suture was used to repair an intrinsic muscle injury of the hand (case 15), and in another a single point was used in a partial tendon injury (case 20). There were two cases (9%) of tendinous reinsertion: one with pull-out through bone tunnels with button (case 14) and another case with suture to the palmar plate (case 19).

Epitendinous continuous suture was used in 7 cases (32%).

The most commonly used suture was Prolene® in 17 cases (81%), polydioxanone (PDS) in three (14%) and Vicryl (polyglactin 910) in a case (4%). The size of the suture varied

between 4-0 and 5-0, 5-0 being used in patients under 5 years with injuries in zone I-II.

Associated injuries

There were associated injuries in 19 patients (86%), most of them corresponding to nerve injury, followed by vascular lesions. There was a total of 27 nerve injuries, with ulnar nerve injury in 7 cases (26%), being complete in 6 cases (22%) in zones IV and V, and a case with partial injury of 80% in zone V. The median nerve had complete injury in 4 cases, all of them in zone V. There was a case of partial injury to the superficial branch of the radial nerve. The remaining fifteen nerve injuries were partial or complete digital collateral radial (case 9) and ulnar (case 6) injuries in zone I to the zone III. Figure 5, 6.

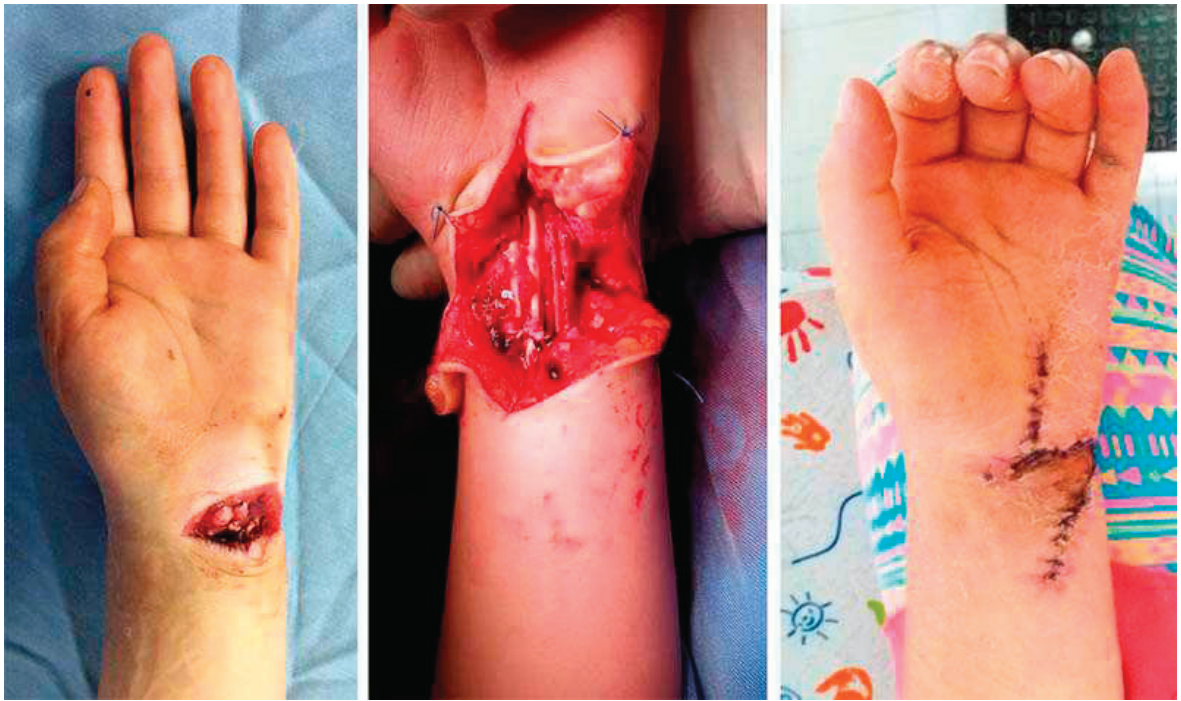

Center: repair of the artery, nerve and injured flexors. Right: clinical result at 15 days.

Figure 5. Flexor tendon injury in zone V in ulnar border of the wrist with ulnar artery and nerve injury

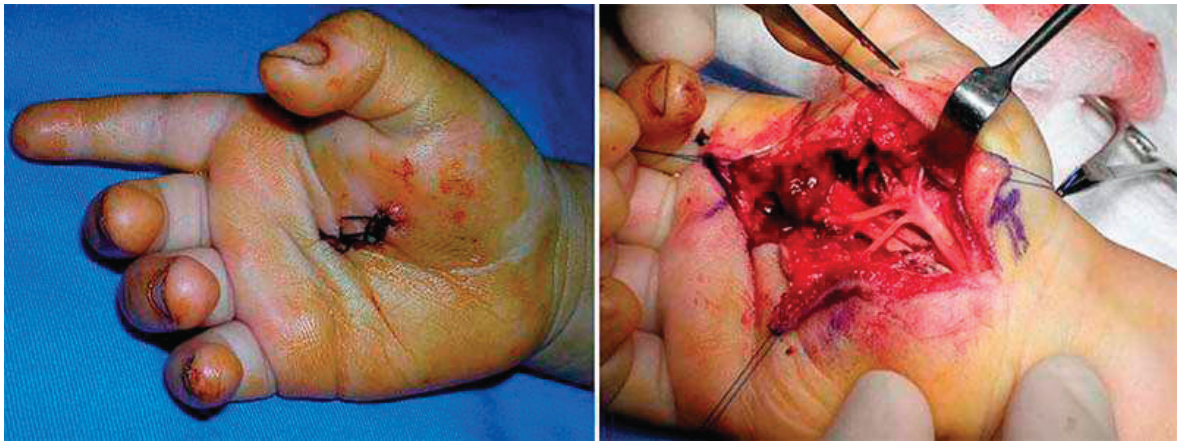

Right: repair of the flexor tendons in the 2nd finger, showing intact median nerve.

Figure 6. Zone III flexor injuries

Nerve repair was done in all patients with epineural technique using suture size between 7-0 and 9-0. Different types of suture were used: ethilon® **in 20 cases** and Prolene® **in 7 cases. There were vascular injuries** in 7 cases, six of them involving the ulnar artery. In four cases no vascular repair was done because there was found extensive arterial thrombosis and previous ligation of the artery. Arterial repair was performed in two cases with microsurgical techniques using Ethilon 8-0 and vascular Prolene 7-0.

The remaining case presented a digital artery injury that was repaired.

All patients were immobilized with a plaster splint with metacarpophalangeal (MCP) flexion and wrist in a neutral or slightly wrist flexion. One patient with a FPL injury was immobilized with a thumb spica. surgery.

Immobilization time averaged 4.7 weeks for all patients (3-7 weeks). Then physical therapy without immobilization was started. In two cases, children over 12 years old, the splint was continued night-only for 2 weeks more.

After removal of the splint emphasis was placed on improving the flexion and extension movement range with home therapy and physical therapy. No formal rehabilitation protocol was followed.

Functional results

TAM (Total Active Motion) score and the ASSH (American Society of Surgery of the Hand) were used to evaluate the functional outcome of the patients. The score considers the range of active mobility compared to contralateral –uninvolved side–, as a percentage. An excellent result is considered when

equivalent to the contralateral, good if greater than 75% of the contralateral, fair between 50 and 75%, poor below 50% and appalling if worse postoperatively.

Only 17 patients were evaluated with the minimum follow-up. The remaining five did not return to control. There was a good result in 14 patients (82.3%). Of the remaining three cases: one had an excellent result, one had a poor one and another an appalling one.

The poor result corresponded to a patient with injury to the fifth finger FDP, with little adherence to the immobilization, and who presented an inability to flexion, with a movement of 43% compared to the contralateral during follow-up at six weeks. He was scheduled for surgical exploration, but did not return to control. The appalling result corresponded to a 7-year old patient with an FDP injury of the second finger of the right hand in zone I. At three months, he had a flexion contracture of 70 degrees of DIP and PIP joint and a hypertrophic scar. Surgical exploration with likely tenolysis or graft tendon was decided, but the patient did not return to control.

DISCUSSION

Flexor tendon injuries in the pediatric population are produced generally by cutting instruments including glass separators used as doors (1, 5). In our series, more cases were produced by broken glasses, and also broken ceramic sink was the cause of injury in three cases. There was no correlation between patient age and the predominant trauma mechanism. For example, in three patients injured by sharp mechanisms, the younger was a one-year old and the oldest was 14 years. Causes in these cases were unintentional or accidental activities.

In general, these patients had the classic signs of flexor tendon injury with loss of biotenodesis in the affected region of the injured finger or hand. The diagnosis of associated injuries was made during the initial assessment, or suspicion as described by some authors (6), or during the surgical procedure.

In a patient with flexor injury in zone II only FDP was repaired. In the rest of the patients, all tendon injuries were repaired. Navali (7) reported that repair in zone II can be performed in both tendons regardless of age because, due to growth and rapid repair, adhesions and contractures are unlikely.

The repair technique used was double or single Kessler in most patients. One case with Adelaide knot was made. No direct relationship was found between the number of steps of the suture and increase of tendon rupture, which is consistent with other studies (7, 8). However, Muradian (9) found an inverse relationship between the type of suture -double or triple-, and increase in rupture incidence.

Other authors recommend simple techniques and the number of strands depends mainly on the axial surface of the tendon subject to repair (10). The epitendinous suture was used in seven cases, out of which three were in the zone V, being its use low respect to the existing literature (1, 5, 10). Four other patients had injuries in zone II; not finding postoperative adherence in any of them. In literature, the use of epitendinous suture is recommended in all flexor tendon repair (5). However, in cases where epitendinous suture was not made, only one rupture occurred, which cannot be attributed to lack of suture and probably was associated with poor adhesion to immobilization and rehabilitation. In other literature reports, the epitendinous suture is used in

less than 50% of the population (1, 3, 5). The importance of epitendinous repair in flexor zone 2 is extrapolated from adult injuries.

It is worth highlighting the high number of injuries found in this study. In other case series evaluated, the maximum found was a hundred injuries in 47 patients (5).

Associated lesions in all patients were repaired in the same surgical time. Thrombosed and poor-quality arterial injuries were not repaired. This work considered the associated injuries and they were repaired in most of the cases. In many cases, they go unnoticed and are not repaired (1). In this series we found a case of the A4 pulley repair without complications as rupture or tendinous adherence. Pulley repair is important because of its role in finger flexion biomechanics (11, 12).

There was a good result in most of the patients. Two cases had poor outcomes, one with adhesions and fibrosis postoperative and another who abandoned the immobilization. The overall results are consistent with the series published reporting good results in these patients (5, 10).

The postoperative scheme used consisted of initial immobilization with subsequent withdrawal and mobilization therapy, where parents played a very important role. About the scheme used, it is consistent with other authors in immobilization for a minimum of four weeks (6) to avoid activities not supervised that may lead to new tendon rupture.

Loss in follow up is common and lack of an effective and regular physical therapy service in our environment makes it very difficult to establish early-mobilization protocols despite early success reported with these activities

(13). A complete four-week immobilization protocol followed by rehabilitation is the most accepted and supported by the literature for pediatric patients (14).

CONCLUSION

Flexor tendon injuries in children require a high level of diagnostic suspicion. Surgical exploration under anesthesia and primary repair are recommended for a proper approach to these injuries. A non-absorbable and aged-sized suture is necessary for repair, and a 4 to 6 weeks of immobilization must be guaranteed. Rehabilitation can be started after immobilization and parents should be involved in this phase of the follow up. Good results are obtained in most patients.

Funding: Universidad Nacional de Colombia.
Conflict of interests: None to declare.

REFERENCES

1. Nietosvaara And Lindfors NC, Palmu S, S Rautakorpi, Ristaniemi N. Flexor Tendon injuries in pediatric patients. *J Hand Surg Am* 2007; 32 (10): 1549-1557.
2. Al-Qattan MM. Flexor tendon injuries in the child. *J Hand Surg Eur* 2013; 39 (1): 46-53.
3. S Sikora, M Lai, JS Arneja. flexor tendon injuries Pediatric: A 10-year outcome analysis. *Can J Plast Surg* 2013; 21 (3): 181-85.
4. Armstrong MB, Adeogun O. Tendon Injuries in the Pediatric Hand. *J Craniofac Surg* 2009; 20 (4): 1005-1010.
5. Cooper L, W Khor, Burr N, Sivakumar B. Flexor tendon repairs in children: Outcomes from a specialist tertiary center. *J Plast Reconstr Aesthet Surg* 2015; 68 (5): 717-23.
6. Havenhill TG, R. Birnie Pediatric flexor tendon injuries. *Hand Clinics* 2005; 21: 253-6.
7. Navali AM, Rouhani A. Zone 2 flexor tendon repair in young children: A comparative study of four-strand versus two-strand repair. *J Hand Surg Eur*. 2008; 33 (4): 424-9.
8. Kato H, Minami A, Suenaga N, Iwasaki N, Kimura T. Long term results after primary repairs of zone 2 flexor tendon lacerations in children younger than age 6 years. *J Pediatr Orthop*. 2002, 22 (6): 732-5.
9. Muradian AA. Repair of the flexor tendon injuries of the hand in children: analysis of the repair techniques and type of immobilization. *MJBU*. 2008; 26 (1): 65-7.
10. Grobbelaar AO, Hudson DA. Flexor tendon injuries in children. *J Hand Surg Br*. 1994; 19 (6): 696-8.
11. Doyle JR. Anatomy of the finger flexor tendon sheath and pulley system. *J Hand Surg [Am]* 1988; 13 (4): 473- 84.
12. Chow JC, Sensinger J, McNeal D, Chow B, Amirouche F, Gonzalez M. Importance of proximal A2 and A4 pulleys to Maintaining in the hand kinematics: a Biomechanical study. *HAND* (2014) 9: 105-111.
13. Moehrlen U, L Mazzone, Bieli C, Weber DM. Early mobilization after flexor tendon repair in children. *Eur J Pediatr Surg*. 2009; 19 (2): 83-6.
14. Von der Heyde R. Flexor tendon injuries in children: Rehabilitative options and confounding factors. *J Hand Ther*. 2015; 28 (2): 195-9.