



Biomédica
ISSN: 0120-4157
Instituto Nacional de Salud

Flórez, Ángel A.; Russo, James; Uribe, Nelson
First report of *Diectophyma renale* (Nematoda, Diectophymatidae) in Colombia
Biomédica, vol. 38, no. 2, 2018, pp. 13-18
Instituto Nacional de Salud

DOI: 10.7705/biomedica.v38i4.4042

Available in: <http://www.redalyc.org/articulo.oa?id=84359091003>

- How to cite
- Complete issue
- More information about this article
- Journal's homepage in redalyc.org

UAEM redalyc.org

Scientific Information System Redalyc
Network of Scientific Journals from Latin America and the Caribbean, Spain and Portugal
Project academic non-profit, developed under the open access initiative

CASE PRESENTATION

First report of *Diectophyma renale* (Nematoda, Diectophymatidae) in Colombia

Ángel A. Flórez¹, James Russo², Nelson Uribe³

¹ Facultad de Ciencias Exactas, Naturales y Agropecuarias, Programa de Medicina Veterinaria, Laboratorio de Parasitología, Universidad de Santander, Bucaramanga, Colombia

² Escuela de Medicina Veterinaria y Zootecnia, Instituto Universitario de la Paz (UNIPAZ), Barrancabermeja, Colombia

³ Línea de Parasitología Humana y Veterinaria, Grupo de Investigación en Inmunología y Epidemiología Molecular (GIEM), Facultad de Salud, Universidad Industrial de Santander, Bucaramanga, Colombia

Diectophymosis is a zoonotic parasitic disease caused by *Diectophyma renale* (Goeze, 1782). It is distributed worldwide and it affects a large number of wild and domestic mammals.

Here we report the first confirmed case of canine diectophymosis in Colombia. The animal was found dead in the streets of the municipality of Yondó, Antioquia, and its dead body was taken to the *Instituto Universitario de la Paz* (UNIPAZ) to carry out a necropsy.

A parasite worm was found in the right kidney and sent for identification to the *Laboratorio de Parasitología* of the *Universidad de Santander* (UDES). The specimen was identified as a male of *D. renale* upon observing the typical oval and transversely elongated bell-shaped bursa copulatrix with a spicule and no rays. Another important factor to confirm the diagnosis was the anatomical location in the kidney. This is the first time *D. renale* is reported in a stray dog in Colombia.

Key words: Diectophymatoidea; Enoplida infections; case studies; Colombia.

doi: <https://doi.org/10.7705/biomedica.v38i4.4042>

Primer reporte de *Diectophyma renale* (Nematoda, Diectophymatidae) en Colombia

La diectofimosis es una enfermedad parasitaria zoonótica causada por *Diectophyma renale* (Goeze, 1782), de amplia distribución mundial, que afecta a un gran número de mamíferos silvestres y domésticos. Se reporta el primer caso de diectofimosis canina en Colombia. El animal fue encontrado muerto en las calles del municipio de Yondó, Antioquia. Su cadáver fue llevado al Instituto Universitario de la Paz (UNIPAZ) donde se practicó la necropsia.

En el riñón derecho se encontró un parásito, el cual fue enviado al Laboratorio de Parasitología de la Universidad de Santander para su identificación. El espécimen se identificó como un macho de *D. renale* por la típica bursa copulatrix oval y alargada transversalmente en forma de campana, sin rayos y con una espícula. Otro factor importante para confirmar el diagnóstico fue la ubicación anatómica en el riñón. Se reporta por primera vez la presencia de *D. renale* en un perro mestizo callejero en Colombia.

Palabras clave: Diectophymatoidea; infecciones por Enoplida; estudios de casos; Colombia.

doi: <https://doi.org/10.7705/biomedica.v38i4.4042>

The nematode *Diectophyma renale* (Goeze, 1782) belongs to the order Enoplida, family Diectophymatidae (1); it can measure up to 100 cm long and 1.2 cm in diameter (2,3). It is commonly called giant kidney worm and is one of the largest nematodes which parasitizes vertebrates.

This nematode has been reported to infect domestic carnivorous and wild animals such as dogs, foxes, minks, coyotes, ferrets, otters, cats, pigs, horses, cattle, and even humans (4-7). The parasitism it causes has spread throughout many parts of the

world, with the possible exception of Africa and the Australian continent. In America, it has been reported in Argentina, Brazil, Canada, the United States, Paraguay and Uruguay (8).

Corresponding author:

Ángel A. Flórez, Laboratorio de Parasitología, campus universitario Lagos del Cacique, Universidad de Santander, Bucaramanga, Colombia
Teléfono: (577) 651 6500, extensión1395
angelflorezmzv@hotmail.com

Received: 24/08/17; accepted: 21/03/18

Author's contributions:

All authors contributed to the identification of the parasite, the discussion, the literature review and the drafting of the manuscript.

In the literature review we carried out for diotrophymosis in Colombia, we found only one study in a Neotropical otter population (*Lontra longicaudis*) that reports eggs with characteristics similar to *D. renale*, but no adult parasites were reported (9).

Dioctophyma renale is commonly described in dogs. Brazil and Argentina are the countries with the largest number of reported cases in mammals (5,10). In Brazil, cases have been reported in several states, including Rio Grande do Sul (3,11-20). Similarly, the canine diotrophymosis has been reported in various regions of Argentina (10,21-26) and Uruguay (27,28).

The life cycle of *D. renale* is indirect and it may involve different types of hosts until the parasite reaches maturity. The dog is defined as the definitive host (11,29). The aquatic annelid *Lumbriculus variegatus* is the specific intermediary host and fish from freshwater and *Chaunus ictericus* (Bufonidae) are considered paratenic hosts (13,29,30). The not-segmented egg is ingested by the intermediary host, hatches on the inside and the larva moves to reach the third stage that infects the definitive host or the paratenic host. The definitive hosts are infected by ingesting the intermediary host or the paratenic host. The third stage larva penetrates the wall of the stomach or duodenum, and then it migrates through the liver and peritoneal cavity until it reaches the kidney, predominantly the right one, but some parasites stay in the peritoneal cavity (8,31-33). However, the parasite has also been found in the left kidney, the abdominal cavity, the thoracic cavity, the ureters, the bladder and the subcutaneous tissue of dogs and other definitive hosts (11,13,34-36).

Normally the infection in dogs is subclinical (11,34), but the affected animals can present compressive atrophy of the parenchyma, dilation of the renal pelvis, and ureteral obstruction. The most striking lesion is the progressive destruction of the renal parenchyma, which, in the most severe cases, can reach a stage where only a thin capsule contains the parasite and hemorrhagic exudate (37,38).

The clinical presentation of diotrophymosis can be initially asymptomatic because the non-infected kidney is usually capable of assuming the functions of the infected one. Individuals typically present symptoms including renal colic, hematuria, and pyuria. If the parasite migrates to the ureter and the urethra, it blocks the flow of urine, which can lead to death by uremia and anuria.

The ectopic locations of the parasite in the liver, stomach, groin region, and mammary gland differentiate the clinical presentation, as well as the number of parasites in the definitive host (13,16-18).

The importance of these parasites for public health resides in their zoonotic potential demonstrated by the report of several human clinical cases (8,39-43).

Dioctrophymosis is a zoonotic disease in which humans can be the definitive host, although the location of the parasite in the kidney is not the most frequent feature, as the peritoneum and the skin are the most frequent locations in humans (38-42). Risk factors for human infection include a high prevalence of infected canines, a high level of surface contamination, the use of rivers as a means of transportation, recreation and food fishing (fish, frogs, and eels) (10).

Here we report the first case of *D. renale* in Colombia detected in the necropsy of a dog found in the municipality of Yondó, Antioquia, located near the Magdalena river where the dog possibly consumed food contaminated with the parasite. Our report describes the lesions found in the dog and discusses how it could have been infected with this important nematode not previously reported in the country.

Case presentation

In August, 2015, the body of a dead dog found in the streets of the municipality of Yondó (Antioquia) was taken to the Instituto Universitario de la Paz to carry out a necropsy. The dog was a male mongrel about 8 years old and its weight was 10 kg. A parasite was found in its right kidney and was sent to the *Laboratorio de Parasitología* of the *Universidad of Santander* (UDES) for identification.

Materials and methods

A complete post-mortem examination was performed for teaching purposes, giving special attention to the thoracic and abdominal cavities. The parasite was preserved in alcohol and sent to the *Laboratorio de Parasitología* at the *Universidad de Santander* (UDES) in Bucaramanga.

To identify the parasite, the morphological characteristics of the external genital structures of the genus, as well as the size and color of the nematode and its anatomical location, were taken into consideration (44,45). A definitive taxonomic key for the identification of this species is the presence in males of a bell-shaped copulatory bursa with no rays and a spicule measuring 0.5 to 0.6 cm long (46).

Discussion

The macroscopic features observed at the necropsy, such as the location of the parasite in the kidney and its red color, led to the identification of *D. renale* in almost a definitive way because of its large size, which makes this procedure an important diagnosis method. The final identification of the parasite as a male of *D. renale* was based on its morphological characteristics, mainly the typical bell-shaped bursa copulatrix with no rays and a protruding spicule of 0.5 to 0.6 cm in length (3,30,35,47,48), which are characteristic of this species (figure 1). The nematode measured 17 cm in length and 3 mm in diameter (figure 2). During the necropsy, no significant macroscopic lesions were observed.

In the literature review we carried out on diectophymosis in Colombia, we found only one study in a Neotropical otter population (*L. longicaudis*). Only eggs with characteristics similar to *D. renale* were reported, so there was no certainty about the presence of adult parasites or about eggs effectively corresponding to the parasite (9).

The dead body of the dog did not present significant lesions, and it did not show signs that it had been hit by a car either. The parenchyma of the right kidney was completely destroyed and only the organ capsule was left (figure 3).

In the necropsy, a male specimen of *D. renale* was found in the right kidney of the animal. This anatomical location of the specimen coincided with the majority of reports of this parasite (3,11,12,27,37,49-51) and is related to the anatomical position of this organ in front of the duodenum, where *D. renale* frequently leaves the intestine during its migratory route (52). The location of the parasite in the left kidney is less frequent, as it occurs when it crosses the stomach in the greater curvature or develops a cyst around the liver associated with its migration through the lower curvature of the stomach (11).

In a retrospective study of 16 cases of *D. renale* infection in dogs, all diagnoses were based on necropsy findings (11). In most of the cases, the parasitic infection by *D. renale* in these animals was found during the necropsy. Clinical diagnosis is difficult given that signs and symptoms have no specificity and many individuals are asymptomatic (11,34,37,38,53).

In some cases, canine diectophymosis can be diagnosed by parasitological examination of the urine (34,35), or during an exploratory laparotomy

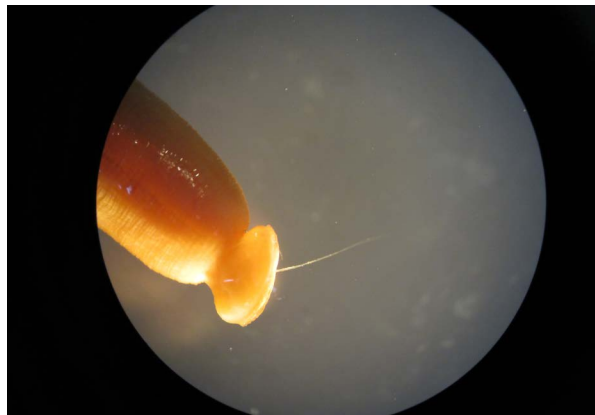

Figure 1. The large bell-shaped copulatrix bursa with a spicule that protrudes and no rays, characteristic of *Diectophyma renale*

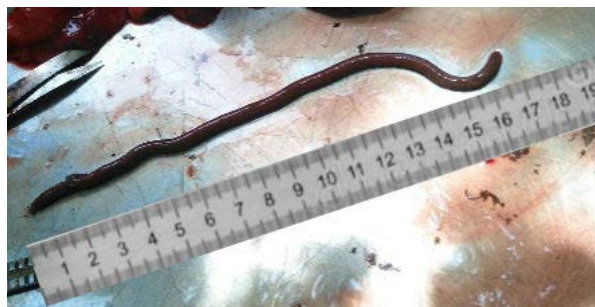

Figure 2. The parasite measured 17 cm in length and 3 mm in diameter; a reddish coloration was observed.

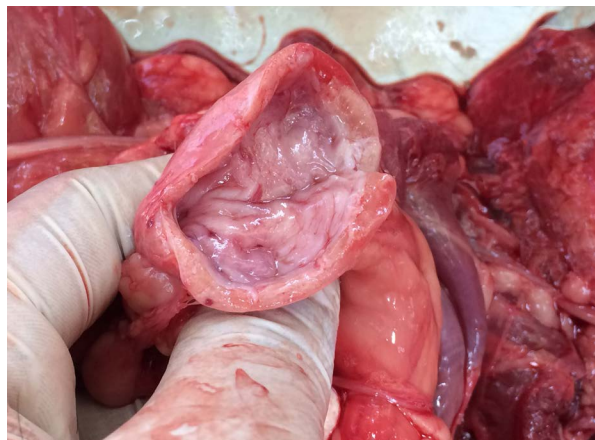

Figure 3. Parenchyma of the right kidney completely destroyed by the parasite after eating the insides of the kidney leaving only the renal capsule of the organ

of the abdominal cavity (38). In addition, in cases where there is a loss of renal parenchyma with concomitant hypertrophy of the non-parasitized kidney, the diagnosis can be done by performing an ultrasound (Oliveira LL, Attallah FA, Santos CL,

Wakofs TN, Rodrigues MC, Santos AE. O uso da ultrassonografia para o diagnóstico de *Diocotophyma renale* em cão—relato de caso. In: Annals V Conferência Sul-americana de Medicina Veterinária. Rio de Janeiro, Brazil, 2005) or a radiograph (54).

In the case we report, only one adult parasite was found in the dog's right kidney. However, an unusual case of canine diocotophymosis was reported in Brazil, in which 28 worms of both sexes were found in the abdominal cavity of a 2-year-old male canine, and a single parasite in the right kidney (3). This may be the case with the largest number of specimens of *D. renale* in dogs ever reported.

The dog in our report was found in the streets of the municipality of Yondó (Antioquia), with access to the Magdalena River. It is very likely that this dog spent all its life living on the streets, feeding of garbage and discarded food. Taking into account these risk factors, it may have ingested the intermediate host or the paratenic host of *D. renale*. This is consistent with other reports by different authors in which canine diocotophymosis was found predominantly in stray dogs (11,13,34) and it may suggest that stray dogs are more susceptible to the infection, but the definitive condition is associated with the type of food that such dogs eat, unlike purebred dogs or domestic pets that normally remain indoors and are fed with a healthy and balanced diet (11,13). In a report from southern Brazil, a stray dog was fed with fish and its viscera, which was considered the main source for the infection (3).

This first case of *D. renale* in a stray dog in Colombia indicates that the parasite may complete its biological cycle in the local conditions of the place where it was found and that, therefore, it could be circulating in this region. Thus, it is necessary to carry out epidemiological studies in the area to determine risk factors for the transmission of the infection and to investigate whether there are more cases of the disease in dogs and even in humans, bearing in mind that it is a zoonosis.

The present case report proves for the first time the presence of the nematode *D. renale* in a canine in Colombia, which may indicate that in similar environments it would be possible to find the intermediate or paratenic host of this giant kidney worm.

Acknowledgments

We would like to express our deep and sincere gratitude to the *Laboratorio de Parasitología* of the *Facultad de Salud* at *Universidad Industrial de*

Santander (UIS) and to Professor Jesús Antonio Betancourt-Echeverri for his support on identifying the parasite under study.

Conflicts of interest

None to declare

Funding

Universidad de Santander (UDES)

References

1. **Barriga O.** Las enfermedades parasitarias de los animales domésticos en la América Latina. Santiago: Editorial Germinal; 2002. p. 247.
2. **Kumar V, Vercruysse J, Vandesteene R.** Studies on two cases of *Diocotophyma renale* (Goeze, 1782) infection in *Chrysocyon brachyurus* (Illiger). Acta Zool Pathol Antwerp. 1972;56:83-98.
3. **Monteiro SG, Sallis LS, Stainki DR.** Infecção natural por trinta e quatro helmintos da espécie *Diocotophyma renale* (Goeze, 1782) em um cão. Revista da Faculdade de Zootecnia, Veterinária e Agronomia. 2002;9:95-9.
4. **Correa O, Bauer A.** Diocotofimose canina. Rev Fac Agron Vet UFRGS. 1967;5:37-41.
5. **Amato JF, Grisi L, Rosa VL.** Reunião dos casos brasileiros de diocotofimose canina, com registro de mais alta intensidade de infecção por *Diocotophyma renale* (Goeze, 1782). Revista Brasileira Biologica. 1976;36:117-22.
6. **Mech LD, Tracy ST.** Prevalence of giant kidney worm (*Diocotophyma renale*) in wild mink (*Mustela vison*) in Minnesota. Am Midl Nat. 2001;145:206-9. [https://doi.org/10.1674/0003-0031\(2001\)145\[0206:POGKWD\]2.0.CO;2](https://doi.org/10.1674/0003-0031(2001)145[0206:POGKWD]2.0.CO;2)
7. **Taylor MA, Coop RL, Wall RL.** Veterinary Parasitology. Third edition. Ames, Iowa: Blackwell Publishing; 2007. p. 430-1.
8. **Acha PN, Szyfres B.** Zoonosis y enfermedades transmisibles comunes al hombre y los animales. Third edition. Washington, D.C.: Organización Panamericana de la Salud; 2003. p. 806-9.
9. **Jaramillo L, Arias L, Soler Tovar D.** Helmintos en heces de una población de nutria neotropical (*Lontra longicaudis*) de vida libre en el bajo río Sinú, Córdoba, Colombia (tesis). Bogotá: Universidad de la Salle; 2015. p. 100.
10. **Burgos L, Acosta R, Domingo FR, Archelli SM, Gamboa M, Linzitto OR, et al.** Prevalence of a zoonotic parasite, *Diocotophyma renale* (Goeze, 1782), among male canines in a wild riverside area of La Plata river, province of Buenos Aires, Republic of Argentina. Rev Patol Trop. 2014;43:420-6. <https://doi.org/10.5216/rpt.v43i4.33603>
11. **Kommers GD, Ilha MR, Barros CL.** Diocotofimose em cães: 16 casos. Cienc Rural. 1999;29:517-22. <https://doi.org/10.1590/S010384781999000300023>
12. **Satiko KF, Shimada MT, Suzuki SN, Osaki SC, Bruno C, Vitto RF, et al.** Diocotophymosis occurrence in two dogs in Guarapuava city, Paraná State. Semin Cienc Agrar. 2003;24:177-80. <https://doi.org/10.5433/1679-0359.2003v24n1p177>

13. Nakagawa TL, Bracarense AP, Reis AC, Yamamura MH, Headley SA. Giant kidney worm (*Diectophyma renale*) infections in dogs from Northern Paraná, Brazil. Vet Parasitol. 2007;145:366-70. <https://doi.org/10.1016/j.vetpar.2006.10.027>
14. Colpo CB, Silva AS, Monteiro SG, Stainki DR, Camargo DG, Colpo ET. Ocorrência de *Diectophyma renale* em cães no município de Uruguaiana – RS. Rev FVZA. 2007;14:175-80.
15. Pedrassani D, Hoppe EG, Tebaldi JH, Nascimento AA. *Chaunus ictericus* (Spix, 1824) as paratenic host of the giant kidney worm *Diectophyma renale* (Goeze, 1782) (Nematoda: Enoplida) in São Cristóvão district, Três Barras county, Santa Catarina state, Brazil. Vet Parasitol. 2009;165:74-7. <https://doi.org/10.1016/j.vetpar.2009.07.017>
16. Lemos LS, Santos ASO, Rodrigues ABF, Goulart MLVS, Almeida LG, Silveira LS. Extrarenal lesion caused by *Diectophyma renale* eggs in an erratic cycle in a dog. Int J Morphol. 2010;28:1031-4. <https://doi.org/10.4067/S0717-95022010000400008>
17. Stainki DR, Pedrozo JC, Gaspar LF, Zanette RA, Silva AS, Monteiro SG. Urethral obstruction by *Diectophyma renale* in puppy. Comp Clin Path. 2011;20:535-7. <https://doi.org/10.1007/s00580-010-1169-0>
18. Sousa AA, de Sousa AA, Coelho MC, Quessada AM, de Freitas MV, Moraes RF. Diectophymosis in dogs. Acta Sci Vet. 2011;39:985.
19. Silveira CS, Diefenbach A, Mistieri ML, Machado IR, Anjos BL. *Diectophyma renale* em 28 cães: aspectos clinicopatológicos e ultrassonográficos. Pesqui Vet Bras. 2015;35:899-905. <https://doi.org/10.1590/S0100-736X2015001100005>
20. Silva RJ, Siqueira MC, Carra PS, Müller G, Borelli GF, Cerqueira SL, et al. *Diectophyma renale* (Nematoda: Enal. oplida) in domestic dogs and cats in the extreme south of Brazil. Braz J Vet Parasitol Jaboticabal. 2017;26:119-21. <https://doi.org/10.1590/s1984-29612016072>
21. Niño SL. Nueva observación de *D. renale* en perros de Buenos Aires. Rev Med Vet Parasit. 1948;7:1-4.
22. Ortega CF. Diectofimosis canina: descripción de un caso clínico. Analecta Vet. 1969;1:45-51.
23. Morini E, Grillo Torrado C. Pluriparasitismo abdominal en perro por *D. renale*. Asociación de Veterinarios Españoles Especialistas en Pequeños Animales. 1978;1:6-9.
24. Acosta WG, Burgos L, Radman NE. Evaluación de la presencia renal y extrarrenal de *Diectophyma renale* por ultrasonografía, en caninos y humanos de un área endémica. Reie. 2008;3:40.
25. Meyer SN, Rosso M, Maza YE. Hallazgo de *Diectophyma renale* en la cavidad torácica de un canino. Rev Vet. 2013;24:63-5.
26. Ruiz MF, Zimmermann RN, Aguirre FO, Stassi A, Forti MS. Diectofimosis: presentación de un caso clínico. Revista Veterinaria Argentina. 2014;31:315.
27. Bellini E, Ferreira C. *Diectophyma renale* en el perro. Primer hallazgo en Uruguay. Veterinaria. 2001;36:21-4.
28. Hernández Z, Supparo E, dos Santos C, Nan F. *Diectophyma renale* en caninos (*Canis familiaris*) de Uruguay. Neotrop Helminthol. 2014;8:123-30.
29. Pedrassani D. Aspectos morfológicos, imunológicos e epidemiológicos de *Diectophyma renale* em cães no distrito de São Cristóvão, Três Barras, Santa Catarina. Tese de Doutorado em Medicina Veterinária Preventiva. Jaboticabal, SP.: Faculdade de Ciências Agrárias e Veterinárias, Universidade Estadual Paulista; 2009. p. 118.
30. Alves GC, Silva DT, Neves MF. *Diectophyma renale*: o parasita gigante do rim. Revista Científica Eletrônica Medicina Veterinaria. 2007;4:1-6.
31. Woodhead AE. Life history cycle of the giant kidney worm, *Diectophyma renale* (Nematoda), of man and many other mammals. Trans Am Microsc Soc. 1950;69:21-46.
32. Hallberg CW. *Diectophyma renale* (Goeze, 1782) a study of the migration routes to the kidneys of mammals and resultant pathology. Trans Am Microsc Soc. 1953;72:351-63.
33. Bowman D. Georgis Parasitología para veterinarios. Ninth edition. España: Elsevier; 2011. p. 464.
34. Kano FS, Shimada MT, Suzuki SN, Osaki SC, Menarim BC, Ruthes FR, et al. Ocorrência da diectofimose em dois cães no município de Guarapuava/PR. Semin Cienc Agrar. 2003;24:177-80. <https://doi.org/10.5433/1679-0359.2003v24n1p177>
35. Leite LC, Cirio SM, Diniz JM, Luz E, Navarro-Silva MA, Silva AW, et al. Lesões anatomopatológicas presentes na infecção por *Diectophyma renale* (Goeze, 1782) em cães domésticos (*Canis familiaris* Linnaeus, 1758). Archives of Veterinary Science. 2005;10:95-101. <https://doi.org/10.5380/avs.v10i1.4091>
36. Verocai GG, Measures LN, Azevedo FD, Correia TR, Fernandes JI, Scott FB. *Diectophyma renale* (Goeze, 1782) in the abdominal cavity of a domestic cat from Brazil. Vet Parasitol. 2009;161:342-4. <https://doi.org/10.1016/j.vetpar.2009.01.032>
37. Soulsby EJ. Helminths, arthropods and protozoa of domestic animals. Sixth edition. London: Baillière, Tindall & Cassell; 1978. p. 326-7.
38. Maxie MG. The kidney. In: Jubb KV, Kennedy PC, Palmer N. The Pathology of Domestic Animals. Fourth edition. San Diego: Academic Press; 1993. p. 447-538.
39. Beaver PC, Khamboonruang C. Diectophyma-like larval nematode in a subcutaneous nodule from man in Northern Thailand. Am J Trop Med Hyg. 1984;33:1032-4. <https://doi.org/10.4269/ajtmh.1984.33.1032>
40. Vibe PP. Diectophyma infection in humans. Med Parazitol (Mosk). 1985;1:83-4.
41. Sun T, Turnbull A, Lieberman PH, Sternberg SS. Giant kidney worm (*Diectophyma renale*) infection mimicking retroperitoneal neoplasm. Am J Surg Pathol. 1986;10:508-12.
42. Urano Z, Hadçsegawa H, Katsumata T, Toriyam K, Aoki Y. Diectophymatid nematode larva found from human skin with creeping eruption. J Parasitol. 2001;87:462-5. [https://doi.org/10.1645/0022-3395\(2001\)087\[0462:DNLFHJ\]2.0.CO;2](https://doi.org/10.1645/0022-3395(2001)087[0462:DNLFHJ]2.0.CO;2)
43. Ignjatovic I, Stojkovic I, Kutlesic C, Tasic S. Infestation of the human kidney with *Diectophyma renale*. Urol Int. 2003;70:70-3. <https://doi.org/10.1159/000067695>
44. Lapage G. Parasitología Veterinaria. México, D.F.: Ed. Continental SA; 1979. p. 642.

45. **Soulsby EJ.** Parasitología y enfermedades parasitarias en los animales domésticos. Seventh edition. México: Interamericana; 1987. p. 823.
46. **Barriga O.** Dioctophymosis. En: Schultz MG, editor. Handbook series in zoonoses. Boca Ratón: CRC; 1982. p. 83-92.
47. **Anderson RC.** Nematode parasites of vertebrates: Their development and transmission. Second edition. Oxon, UK; CABI Publishing; 2000. p. 650.
48. **Measures LN.** Dioctophymatosis. In: Samuel WM, Pybus MJ, Kocan A, editors. Parasitic diseases of wild mammals. Second edition. Iowa: University Press; 2001. p. 357-64. <https://doi.org/10.1002/9780470377000>
49. **Silveira CS, Diefenbach A, Mistieri ML, Machado IR, Anjos BL.** *Dioctophyma renale* em 28 cães: aspectos clinicopatológicos e ultrassonográficos. Pesqui Vet Bras. 2015;35:899-905. <https://doi.org/10.1590/S0100-736X2015001100005>
50. **Freitas MG.** Helmintología veterinaria. Fourth edition. Belo Horizonte: Editora Rabelo & Brasil Ltda.; 1977. p. 267-70.
51. **Ferreira VL, Medeiros FP, July JR, Raso TF.** *Dioctophyma renale* in a dog: clinical diagnosis and surgical treatment. Vet Parasitol. 2010;168:151-5. <https://doi.org/10.1016/j.vetpar.2009.10.013>
52. **Olsen OW.** Parasitología Animal. Barcelona: Editora AEDOS; 1977. p. 715-9.
53. **Osborne CA, Stevens JB, Hanlon GF.** *Dioctophyma renale* in a dog. J Am Vet Med Assoc. 1969;155:605-20.
54. **Brun MV, Beck CA, Mariano MB, Antunes R, Pigatto JA.** Nefrectomia laparoscópica em cão parasitado por *Dioctophyma renale* - Relato de Caso. Arq Ciê Vet Zool UNIPAR. 2002;5:145-52. <https://doi.org/10.25110/arqvet.v5i1.2002.758>