



Revista Portuguesa de Pneumologia

ISSN: 0873-2159

sppneumologia@mail.telepac.pt

Sociedade Portuguesa de Pneumologia  
Portugal

El Ouazzani, H.; Jniene, A.; Bouchikh, M.; Achachi, L.; El ftouh, M.; Achir, A.; El fassy Fihry, M.T.

Well-differentiated fetal adenocarcinoma: A very uncommon malignant lung tumor

Revista Portuguesa de Pneumologia, vol. 18, núm. 1, enero-febrero, 2012, pp. 39-41

Sociedade Portuguesa de Pneumologia

Lisboa, Portugal

Available in: <http://www.redalyc.org/articulo.oa?id=169724478010>

- How to cite
- Complete issue
- More information about this article
- Journal's homepage in redalyc.org

redalyc.org

Scientific Information System

Network of Scientific Journals from Latin America, the Caribbean, Spain and Portugal

Non-profit academic project, developed under the open access initiative



## CASE REPORT

# Well-differentiated fetal adenocarcinoma: A very uncommon malignant lung tumor

H. El Ouazzani<sup>a</sup>, A. Jniene<sup>a,\*</sup>, M. Bouchikh<sup>b</sup>, L. Achachi<sup>a</sup>, M. El ftouh<sup>a</sup>,  
A. Achir<sup>b</sup>, M.T. El fassy Fihry<sup>a</sup>

<sup>a</sup> Department of pulmonology, Ibn Sina Hospital, Rabat, Morocco

<sup>b</sup> Department of Thoracic surgery, Ibn Sina Hospital, Rabat, Morocco

Received 19 January 2011; accepted 6 June 2011

### KEYWORDS

Well-differentiated  
fetal  
adenocarcinoma;  
Lung;  
Good prognosis

**Abstract** Well-differentiated fetal adenocarcinoma (WDFA) is a very uncommon malignant tumor originating in the lung. This report describes the case of a 38-year-old woman with a WDFA treated by surgery. The malignancy is low grade and associated with a good prognosis, and so it is important for clinicians to be aware of and to identify this rare variant of adenocarcinoma. © 2011 Sociedade Portuguesa de Pneumologia. Published by Elsevier España, S.L. All rights reserved.

### PALAVRAS-CHAVE

Adenocarcinoma fetal  
bem diferenciado;  
pulmão;  
bom prognóstico

**Adenocarcinoma fetal bem diferenciado: um tumor maligno no pulmão muito invulgar**

**Resumo** O adenocarcinoma fetal bem diferenciado (WDFA, de acordo com a sigla em inglês) é um tumor maligno no pulmão muito invulgar que tem origem no pulmão. Este relatório descreve o caso de uma mulher de 38 anos com WDFA tratada através de cirurgia. A malignidade é de baixo grau e está associada a um bom prognóstico e, por isso, é importante que os clínicos estejam atentos e identifiquem esta variante rara de adenocarcinoma.

© 2011 Sociedade Portuguesa de Pneumologia. Publicado por Elsevier España, S.L. Todos os direitos reservados.

## Introduction

Fetal Adenocarcinoma is a very uncommon malignant tumor originating in the lung, and was first described by Kradin et al.<sup>1</sup> as a subtype of pulmonary blastoma, which resembled

the epithelial component of the fetal lung without sarcomatous contingent.

In 1984, the term fetal adenocarcinoma was introduced by Kodama et al.<sup>2</sup> 14 years later Nakatani et al. identified 2 groups: well differentiated occurring in young women and with a good prognosis and poorly differentiated with a similar prognosis to classical non-small cell carcinoma.<sup>3</sup> Fetal adenocarcinoma has been considered in the WHO classification since 1999 as a solid adenocarcinoma with mucin

\* Corresponding author.

E-mail address: asmaajniene@gmail.com (A. Jniene).

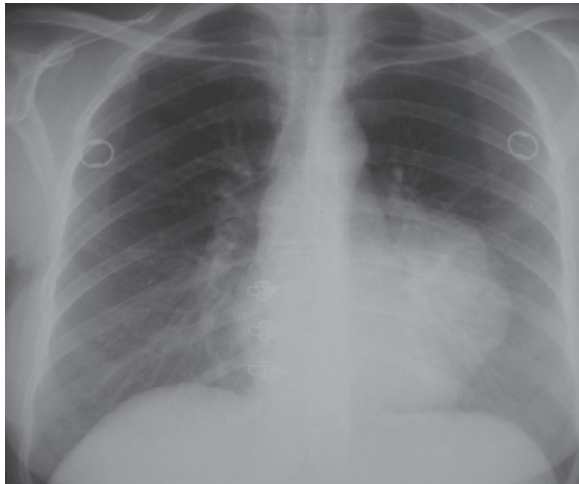

**Fig. 1** Chest X-ray demonstrating a hilar and paracardial left opacity.

production. However, a new international multidisciplinary classification, which focused on lung adenocarcinoma to standardize terminology and improve treatment and predict prognosis, does not consider fetal adenocarcinoma as a solid adenocarcinoma with mucin production but as a variant of invasive adenocarcinoma.<sup>4</sup>

We (The authors) report a case of a 38-year-old female patient with WDFA, and discuss the unusual features of this type of tumor.

## Case report

A 38 year old woman presented with a one year history of dyspnea for which she was put on a short-acting bronchodilator with no further testing, in particular no chest X-ray considering she was in the early stages of pregnancy. Two months after delivery, she reported an aggravation of her dyspnea with no other respiratory or extra respiratory signs and was examined two months later. She had no significant past medical history; she had no history of smoking. The physical examination was normal.

A chest X-ray (Fig. 1) showed a hilar and paracardial left opacity with a well defined border and internal margin which extended into the mediastinum.

A computed tomography scan (Figs. 2 and 3) revealed a partially cystic heterogeneous mass, forming at the lingular bronchi and then developing in intrathoracic without mediastinal lymphadenopathy or pleural effusion.

Bronchoscopy confirmed a whitish lingular lesion at the orifice, with total occlusion of the airway lumen.

Microscopic examination of an endobronchial biopsy (Figs. 4 and 5) showed an obviously malignant tumor process which was extensively ulcerated on the surface. It was made up of malignant glandular cells growing in tubules and papillary structures, sometimes reproducing endometrioid differentiation. These malignant cells had prominent clear cytoplasm, and squamoid morules were present. Some of the lumen of the glands were empty, others contained eosinophilic material. The dividing stroma was fibrous. Large areas of necrosis were observed.

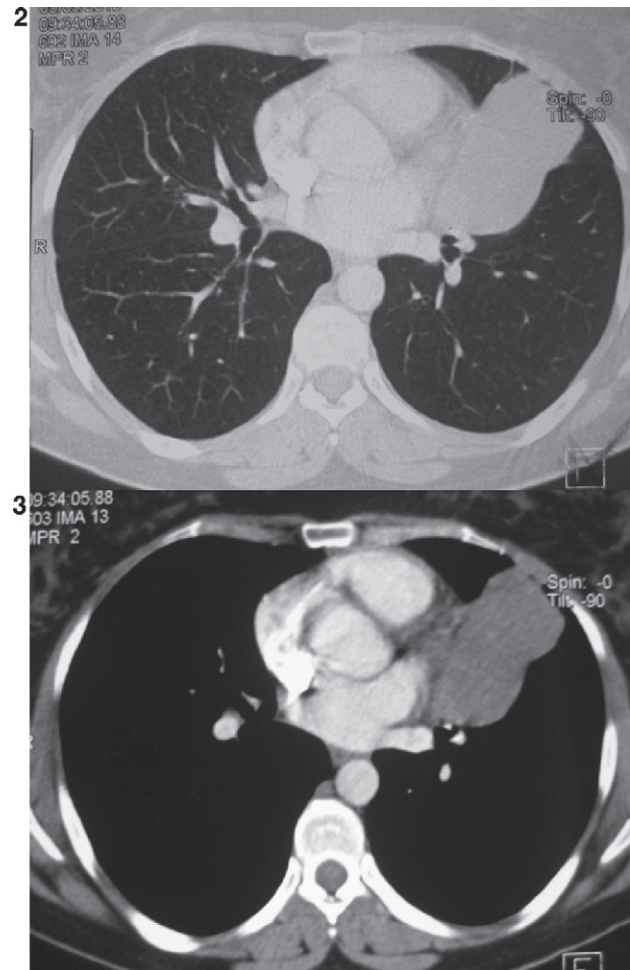

**Fig. 2, 3** A computed tomography scan showing an inhomogenous mass partially cystic, budding at the lingular bronchi and then develops in intrathoracic without mediastinal lymphadenopathy or pleural effusion.

The patient was assessed clinically at stage T3N0M0. Thoracotomy was performed and the patient underwent a superior left lobectomy with lymphadenectomy. The tumor measured 6 cm at the widest diameter. Microscopic examination confirmed the description above.

## Discussion

Lung tumors resembling the fetal lung are a very uncommon primitive malignant tumor originating in the lung. They include pulmonary blastoma and fetal adenocarcinoma.<sup>4</sup> The incidence of this malignant tumor has been estimated at 0.5% of all primary lung tumors.<sup>5</sup>

In the series of Kodama et al., all the patients were elderly males. The majority died of their tumor. Koss et al. reported a series with better survival where almost all the patients were female. In 1990, Natakatan et al. identified subcategories of fetal type adenocarcinoma where the prognosis was good, specifically occurring among woman.

In 1998 Natakatan et al. identified 2 groups of fetal adenocarcinoma: WDFA occurring in young women, generally non smokers, which had a good prognosis, also called

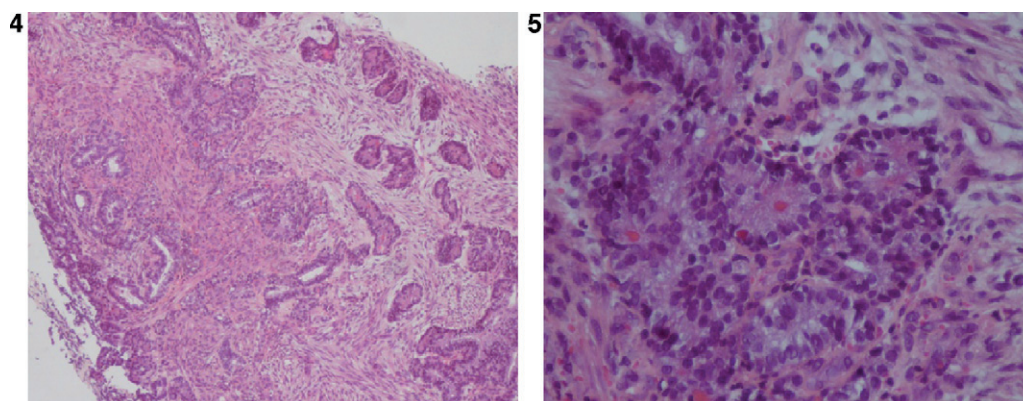

**Fig. 4, 5** Microscopic examination of an endobronchial biopsy showing malignant glandular cells growing in tubules and papillary structures, reproducing sometimes endometrioid differentiation. These malignant cells have prominent clear cytoplasm, and squamoid morules were present.

endodermal tumor resembling the fetal lung, and poorly differentiated fetal adenocarcinoma with a similar prognosis to classical non-small cell carcinoma.

Histologically, the WDFA element characteristically demonstrates glandular elements with tubules composed of glycogen-rich, non-ciliated cells that resemble fetal lung tubules and squamoid morules may be seen with clear nuclei within lumens. The immature mesenchyme and epithelium mimic the embryonic lung at 10–16 weeks gestation. The name WDFA is therefore derived from the histological appearances of the tumor.<sup>6,7</sup> Most are low grade with a favorable outcome. When mixtures occur with other histological subtypes, the tumor should be classified according to the predominant component.

A correct pre-operative diagnosis of endobronchial biopsies is difficult. Although a correct diagnosis may be achieved after resection, thorough sampling is essential, because the tumor may be heterogenic, with components characteristic of WDFA and pulmonary blastoma<sup>8</sup> or components of more conventional adenocarcinoma. In both cases the prognosis is worse. Indeed, the 10-year survival for WDFA is about 75% versus about 15% for pulmonary blastoma. In our case the presence of this latter was excluded by conventional microscopy.

The standard treatment is surgical resection, if technically possible.

## Conclusion

This case of well-differentiated fetal adenocarcinoma illustrates the importance of establishing an accurate diagnosis when a pregnant woman presents with respiratory symptoms by carrying out the necessary tests, obviously taking great care, especially when the symptomatic treatment does not

provide any improvement. However, report emphasizes how important it is for clinicians to consider and identify this rare variant of adenocarcinoma because of its low grade malignancy associated with good prognosis.

## References

1. Kradin RL, Kirkham SE, Young EJ, Dickersin GR. Pulmonary blastoma with argyrophil cells and lacking sarcomatous features (pulmonary endodermal tumor resembling fetal lung). *Am J Surg Pathol.* 1982;6:165–72.
2. Kodoma T, Koide T, Shimosato Y, Naruke T, Watanabe S, Shimase J. Six cases of well differentiated adenocarcinoma stimulating fetal lung tubules in pseudoglandular stage. *Am J Surg Pathol.* 1984;8:734–44.
3. Nakatani Y, Kitamura H, Inayama Y, Kamijo S, Nagashima Y, Shimoyama K, et al. Pulmonary adenocarcinomas of fetal lung type: a clinicopathologic study indicating differences in histology epidemiology and natural history of low-grade and high grade forms. *Am J Surg Pathol.* 1998;22:399–411.
4. Travis WD, Brambilla E, Noguchi M, Nicholson AG, Geisinger KR, Yatabe Y, et al. International Association for the Study of Lung Cancer/American Thoracic Society/European Respiratory Society International Multidisciplinary Classification of Lung Adenocarcinoma. *J Thorac Oncol.* 2011;6:244–85.
5. Amirat L, le Pimpec Barthes F, Danel C, Poulet B, Riquet M. Adénocarcinome pulmonaire bien différencié de type foetal: une tumeur de bon pronostic. *Rev Mal Respir.* 2003;20:429–32.
6. Sheehan KM, Curran J, Kay EW, Broe P, Grace A. Well differentiated fetal adenocarcinoma of the lung in a 29-year-old woman. *J Clin Pathol.* 2003;56:478–9.
7. Politiek MJ, Vrugt B, Aalbers R. A 49-year-old woman with well-differentiated fetal adenocarcinoma. *The Netherlands J Med.* 2001;58:177–80.
8. Thompson RJ, Hasleton PS, Taylor PM, Woodhead M, Byrd LM. Haemoptysis in pregnancy caused by a well-differentiated fetal adenocarcinoma: a case report. *J Med Case Rep.* 2010;4:17.