



Revista Portuguesa de Pneumologia

ISSN: 0873-2159

sppneumologia@mail.telepac.pt

Sociedade Portuguesa de Pneumologia  
Portugal

Blanco, M.; García-Fontán, E.; Ríos, J.; Rivo, J.E.; Fernández-Martín, R.; Cañizares, M.A.  
Pulmonar collision tumor: Metastatic adenoid cystic carcinoma and lung adenocarcinoma  
Revista Portuguesa de Pneumologia, vol. 18, núm. 1, enero-febrero, 2012, pp. 42-45  
Sociedade Portuguesa de Pneumologia  
Lisboa, Portugal

Available in: <http://www.redalyc.org/articulo.oa?id=169724478011>

- How to cite
- Complete issue
- More information about this article
- Journal's homepage in redalyc.org

redalyc.org

Scientific Information System  
Network of Scientific Journals from Latin America, the Caribbean, Spain and Portugal  
Non-profit academic project, developed under the open access initiative



## CASE REPORT

# Pulmonar collision tumor: Metastatic adenoid cystic carcinoma and lung adenocarcinoma

M. Blanco<sup>a,\*</sup>, E. García-Fontán<sup>a</sup>, J. Ríos<sup>b</sup>, J.E. Rivo<sup>a</sup>, R. Fernández-Martín<sup>a</sup>,  
M.A. Cañizares<sup>a</sup>

<sup>a</sup> Department of Thoracic Surgery, Vigo University Clinical Hospital, Vigo, Spain

<sup>b</sup> Department of Pathology, Vigo University Clinical Hospital, Vigo, Spain

Received 5 December 2010; accepted 26 May 2011

### KEYWORDS

Bronchogenic carcinoma;  
Collision tumor;  
Adenoid cystic carcinoma

**Summary** We report an extraordinary case of collision tumor consisting of a lung adenocarcinoma and a metastatic adenoid cystic carcinoma in a 56 year-old man. He was diagnosed with a pulmonary nodule 11 years after treatment of an adenoid cystic carcinoma of the right maxillary sinus. A non-small cell carcinoma was observed when a transbronchial biopsy was performed. The other component of the nodule was only diagnosed with pathological examination of the resection specimen.

© 2010 Sociedade Portuguesa de Pneumologia. Published by Elsevier España, S.L. All rights reserved.

### PALAVRAS-CHAVE

Carcinoma broncogénico;  
Tumor de colisão;  
Carcinoma adenóide cístico

**Tumor pulmonar de colisão: metástase de carcinoma adenóide cístico e adenocarcinoma pulmonar**

**Resumo** Descrevemos um caso único de tumor de colisão constituído por um adenocarcinoma de pulmão e uma metástase dum carcinoma adenóide cístico em um homem de 56 anos de idade. Ao doente foi diagnosticado um nódulo pulmonar 11 anos após o tratamento de um carcinoma adenóide cístico do seio maxilar direito. O carcinoma de pulmão de não pequenas células foi observado no momento da realização de uma biópsia transbrônquica. O outro componente do nódulo foi diagnosticado depois do exame histológico do material ressecado.

© 2010 Sociedade Portuguesa de Pneumologia. Publicado por Elsevier España, S.L. Todos os direitos reservados.

## Introduction

Collision tumors are a rare condition in which two histologically different malignant neoplasms, originating from two separate primary sites, intermix with one another.

\* Corresponding author.

E-mail address: montseblancoramos@hotmail.com (M. Blanco).



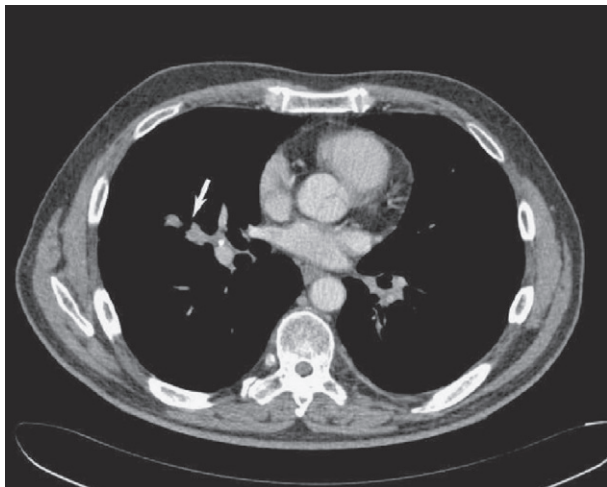

**Figure 1** CT image showing the nodule in the middle lobe.

The two malignancies may originate from the same organ or occur as metastases from other sites. There is no histological admixture or intermediate-transition cell population zone. These tumors are difficult to diagnose preoperatively and pathological identification of the dual components is often the only way to make a correct diagnosis.<sup>1</sup>

Adenoid cystic carcinoma (ACC) is a malignant tumor that is commonly classified with the salivary gland tumors, although it may arise at any site where mucous glands exist. This tumor exhibits a unique malignant profile, which is characterized by slow growth and high propensity to systemic metastases. The lung is the most common site of metastasis, as pulmonary metastases have been reported in more than 38% of patients with ACC of the head and neck. Most patients with metastatic disease are relatively asymptomatic and may remain so for long periods.<sup>2,3</sup>

Several case reports have been published in the literature, which describe a primary pulmonary collision tumor consisting of large-cell carcinoma and adenocarcinoma<sup>4</sup> or squamous cell carcinoma and T-cell lymphoma.<sup>5</sup> To our knowledge, this is the first report that describes a case of collision cancer in the lung consisting of a lung adenocarcinoma and a metastasis of an ACC diagnosed with immunohistochemical techniques performed after surgery.

## Case report

A 56-year-old man with a previous history of adenoid cystic carcinoma of the right maxillary sinus (pT4N0Mx) that had been treated by right radical hemimaxillectomy and radiotherapy 11 years earlier was admitted to our institution after referral from his oncologist. During the regular follow-up, a computed tomography (CT) scan showed a 2.5 cm diameter nodule, with irregular morphology in the middle lobe, which was in contact with the middle lobe bronchus and right inferior lobar artery (Fig. 1). A transbronchial biopsy with bronchoscopy was performed showing an epithelial neoplastic cell proliferation with large cytoplasm and hyperchromatic nuclei. Neoplastic cells expressed Cytokeratin AE1/AE3, Cytokeratin 7 and TTF-1. With these features, non-small cell carcinoma with immunohistochemical stigmas of adenocarcinoma was diagnosed. A

positron emission tomography (PET) demonstrated a focus of increased FDG uptake in the right hilum contacting with the middle lobe.

It was necessary to perform a middle-lower bilobectomy as the nodule was located in the hilum of the middle lobe and affected the major fissure. Mediastinal lymph node dissection was performed including stations 7, 8, 9 and 4R. The postoperative course was uneventful, and the patient was discharged on day 9 after the operation.

Histologically, the nodule located in the middle lobe was a collision tumor of 2.5 cm diameter formed by a lung adenocarcinoma with a poorly differentiated grade (1.1 cm × 1 cm) and a metastatic ACC (1.5 cm × 1 cm) 0.2 cm away from the primary tumor. We did not observe histological admixture or an intermediate cell population zone (Fig. 2a). A subpleural nodule of ACC was also observed in the right lower lobe (0.5 cm). There was no evidence of vascular invasive tumor, the resection bronchial margin was negative and all the lymph nodes were free (Fig. 2). In the immunohistochemical work-up, one area consisted of glandular neoplastic proliferation with poorly differentiated areas and large cells with severe cytologic atypia TTF-1 positive (Fig. 2b) and C-kit (CD117) negative (Fig. 2d). The other area was formed by basophil epithelial nests with the presence of mucoid material inside. These cells showed a moderate grade of cytologic atypia and were positive for C-kit (Fig. 2e) and negative for TTF-1 (Fig. 2c).

The patient is alive and disease-free without any further treatment 17 months following surgery.

## Discussion

The occurrence of multiple malignancies in the same anatomical site in organs such as the thyroid, breast and lymph nodes has been previously described.<sup>6</sup> In the lung, single cases of bronchogenic carcinoma have been unexpectedly found when pulmonary resection was performed for metastatic lung cancer.<sup>7</sup> Nevertheless, the occurrence of synchronous colliding tumors remains an extremely uncommon condition with a very limited number of cases having been published in the literature.

ACC is a rare form of malignant neoplasm that usually originates within the major and minor salivary glands of the head and neck. Clinically, this tumor presents insidiously and is generally advanced when diagnosed. ACC seldom metastasizes to regional lymph nodes. Nevertheless, a distant spread to the lungs and bones occurs frequently. The distant metastasis can cause death as long as 10–20 years after initial treatment.<sup>8</sup> In our case, as described in the literature, metastasis appeared in the lung 11 years after treatment. Nevertheless we did not suspect the existence of an ACC metastasis inside the nodule because there were no local recurrences during the follow-up period and we found a positive transbronchial biopsy for non-small cell carcinoma.

Immunohistochemical study was important for the final diagnosis; part of the nodule was negative for TTF-1 and positive for C-kit, which is a transmembrane type III receptor tyrosine kinase that has recently been reported to be expressed in ACC.<sup>9</sup> C-kit is activated by binding of its ligand, stem cell factor. Binding of stem cell factor initiates a phosphorylation cascade that ultimately leads to activation of various transcription factors that regulate apoptosis,





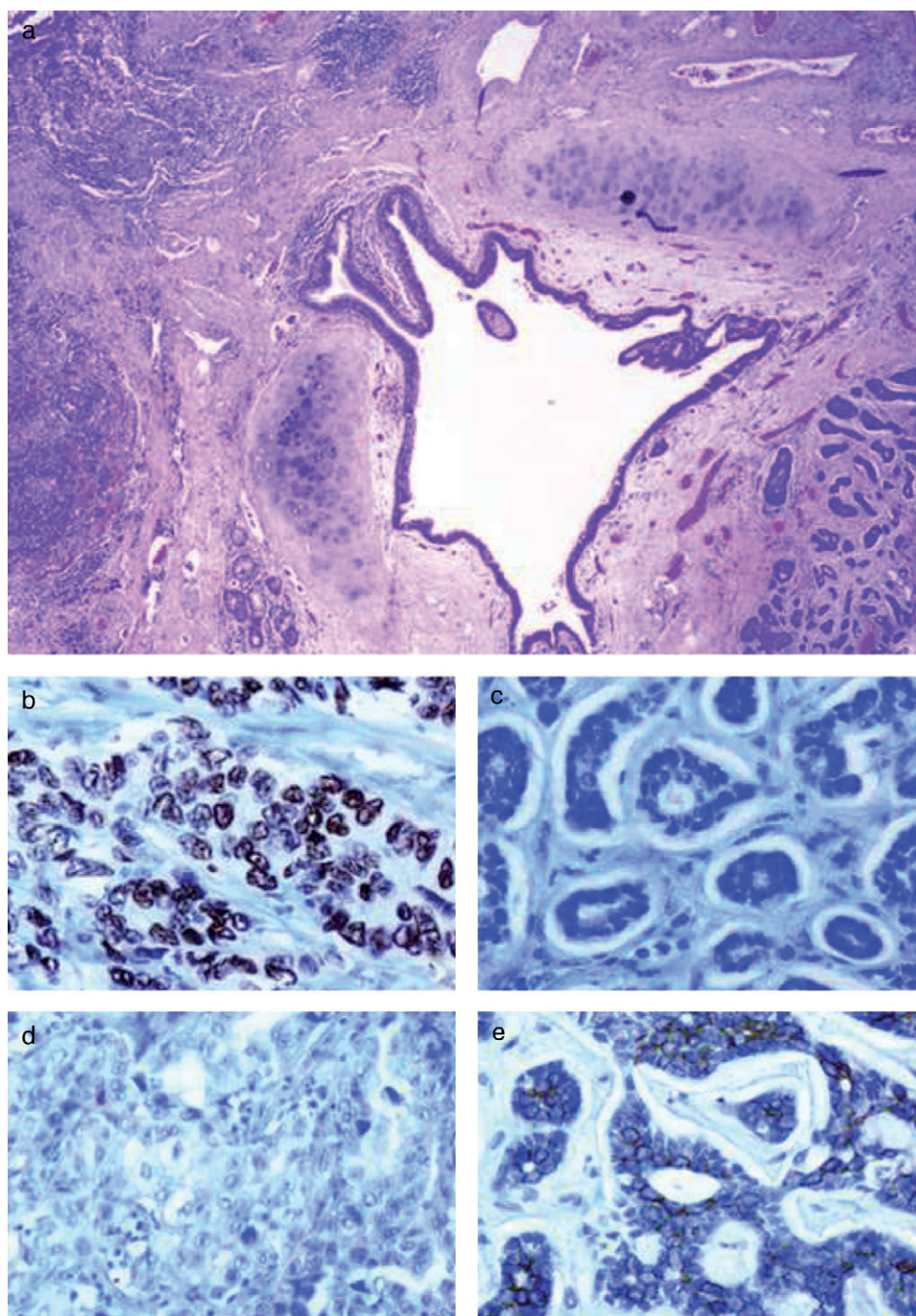

**Figure 2** (a) Section of the collision tumor stained with hematoxylin and eosin. We can observe the lung adenocarcinoma on the left side of the bronchial lumen and the adenoid cystic carcinoma on the right; objective magnification 20 $\times$ . (b) Immunohistochemical detection of TTF-1 was positive in the lung adenocarcinoma; objective magnification 400 $\times$ . (c) Immunostaining with TTF-1 in the adenoid cystic carcinoma was negative; objective magnification 400 $\times$ . (d) Immunohistochemical detection of C-kit was negative in the lung adenocarcinoma; objective magnification 400 $\times$ . (e) C-kit expression in the adenoid cystic carcinoma with a basal immunostaining; objective magnification 400 $\times$ .

cell differentiation and proliferation. Kit protein expression is important in the development of normal human tissues and in many human neoplasms including mastocytosis, gastrointestinal stromal cell tumors, melanoma, breast cancer, gynecologic cancers, thyroid neoplasms, etc.<sup>10,11</sup> Recently, Kit expression has been identified in several types of salivary

gland tumors. In these tumors, kit expression has been most extensively documented in adenoid cystic carcinomas with an expression frequency ranging from 67 to 100.<sup>12</sup>

If we consider the origin of ACC, we must distinguish metastatic ACC from primary ACC of the lung. Pulmonary ACC is a malignant tumor arising in the tracheobronchial glands

distributed in the airway submucosa, with a similar morphology to ACC arising in the salivary glands. Because of the site of origin, pulmonary ACC is more common in the central bronchi than in the segmental bronchi. Reports of ACC originating in the peripheral lung are rare. In addition, in cases of occurrence in the periphery, lung metastases from a salivary gland tumor must be ruled out.<sup>13</sup> In our case, the characteristics we observed gave us the final diagnosis of a metastatic ACC. These characteristics were: (1) The obvious difference in the histological pattern between the two tumors. Moreover, we did observe no histological admixture or an intermediate cell population zone between both tumors. (2) The different immunohistochemical expression of both tumors for C-kit and TTF-1. (3) The existence of another subpleural nodule in the right lower lobe. (4) The oncology history of the patient.

In conclusion metastasis in ACC can manifest itself very late, and thus, long-term follow-up and a high index of suspicion is necessary to diagnose them early. This was observed in the present case. We would like to emphasize the role of detailed histopathologic analysis and the use of immunohistochemistry in better identifying lung neoplasms.

### Conflict of interest

The authors have no conflicts of interest to declare.

### References

- Willis RA. Structure and growth of tumors. In: Pathology of tumors, vol. 167. 4th ed. London: Butterworth; 1967. p. 138.
- Fordice J, Kershaw C, el-Naggar A, Goepfert H. Adenoid cystic carcinoma of the head and neck. Predictors of morbidity and mortality. Arch Otolaryngol Head Neck Surg. 1999;125:149–52.
- Spiro RH. Distant metastases in adenoid cystic carcinoma of salivary origin. Am J Surg. 1997;174:495–8.
- Nakata S, Nagata Y, Sugaya M, Yasuda M, Yamashita T, Takenoyama M, et al. Primary pulmonary collision cancer consisting of large cell carcinoma and adenocarcinoma. Ann Thorac Surg. 2005;80:340–2.
- Kawashima O, Sakata S, Kamiyoshihara M, Maeshimab A, Ishikawac S, Morishita Y. Primary pulmonary collision tumor including squamous cell carcinoma and T-cell lymphoma. Lung Cancer. 1999;23:67–70.
- Pandey U, Naraynan M, Karnik U, Sinha B. Carcinoma metastasis to unexpected synchronous lymphoproliferative disorder: report of three cases and review of literature. J Clin Pathol. 2003;56:970–1.
- Kanemitsu S, Takao M, Shimamoto A, Shimpo H, Yada I. Synchronous primary lung carcinoma and lung metastasis from extrathoracic carcinoma. Ann Thorac Surg. 2001;72:270–2.
- Spier A, Esseltine D, Ruckdeschel JC, Davies JN, Horton J. Metastatic adenoid cystic carcinoma of salivary glands: case reports and review of the literature. Cancer Control. 1996;3:336–42.
- Ewards PC, Bhuiya T, Kelsch RD. C-kit expression in the salivary gland neoplasms: adenoid cystic carcinomas, polymorphous low-grade adenocarcinomas, and monomorphic adenoma. Oral Surg Oral Med Oral Path Oral Radiol Endod. 2003;95:586–93.
- Arber DA, Tamayo R, Weiss LM. Paraffin section detection of the c-kit gene product (CD117) in human tissues: value in the diagnosis of mast cell disorders. Hum Pathol. 1998;29:498–504.
- Chui X, Egami H, Yamashita J, Kurizaki T, Ohmachi H, Yamamoto S, et al. Immunohistochemical expression of the c-kit proto-oncogene product in human malignant and non-malignant breast tissues. Br J Cancer. 1996;73:1233–6.
- Azoulay S, Laé M, Fréneaux P, Merle S, Al Ghuzlan A, Chnecker C, et al. KIT is highly expressed in adenoid cystic carcinoma of the breast, a basal-like carcinoma associated with a favorable outcome. Mod Pathol. 2005;18:1623–31.
- Kitada M, Ozawa K, Sato, Hayashi S, Tokusashi Y, Miyokawa N, et al. Adenoid cystic carcinoma of the peripheral lung: a case report. World J Surg Oncol. 2010;8:74.