



Revista Portuguesa de Pneumologia

ISSN: 0873-2159

sppneumologia@mail.telepac.pt

Sociedade Portuguesa de Pneumologia  
Portugal

Peña, E.; Blanco, M.; Otero, T.

Left main bronchus rupture during video-assisted thoracoscopic surgery resection of a bronchogenic cyst

Revista Portuguesa de Pneumologia, vol. 19, núm. 6, noviembre-diciembre, 2013, pp. 284-286

Sociedade Portuguesa de Pneumologia  
Lisboa, Portugal

Available in: <http://www.redalyc.org/articulo.oa?id=169728915009>

- How to cite
- Complete issue
- More information about this article
- Journal's homepage in redalyc.org

redalyc.org

Scientific Information System

Network of Scientific Journals from Latin America, the Caribbean, Spain and Portugal

Non-profit academic project, developed under the open access initiative



## CASE REPORT

# Left main bronchus rupture during video-assisted thoracoscopic surgery resection of a bronchogenic cyst

E. Peña, M. Blanco\*, T. Otero

Vigo University, Clinical Hospital, Vigo, Spain

Received 26 February 2013; accepted 27 May 2013

Available online 27 July 2013

### KEYWORDS

Bronchogenic cyst;  
Complications;  
Thoracoscopy

**Abstract** Video-assisted thoracoscopic surgery (VATS) is an approach to resection of bronchogenic cysts (BC) which is effective and viable. There may be complications as a result of pericystic adhesions to neighboring structures during dissection. This report describes an unusual case of an operative complication, the rupture of the main left bronchus. The initial VATS approach was converted into a right thoracotomy to remove the cyst and suture the bronchus once adequate exposure was obtained. Bronchus reconstruction failed and a few hours later, it was necessary to perform a left thoracotomy. A left pneumonectomy was required after the attempt to reconstruct the anastomosis was ruled out. The conclusion is that great care should be taken when using VATS approach for BC with adhesions.

© 2013 Sociedade Portuguesa de Pneumologia. Published by Elsevier España, S.L. All rights reserved.

### PALAVRAS-CHAVE

Quisto broncogénico;  
Complicações;  
Toracoscopia

### Rutura do brônquio principal esquerdo durante a cirurgia torácica video-assistida de um quisto broncogénico

**Resumo** A cirurgia torácica vídeo-assistida (VATS) é uma abordagem eficaz e viável na ressecção de cistos broncogénicos (BC). As complicações durante a dissecação podem dever-se a aderências pericísticas a estruturas vizinhas. Este artigo descreve um caso pouco comum de uma complicação operatória que consiste na rutura do brônquio principal esquerdo. A abordagem inicial VATS foi convertida a uma toracotomia direita para remover o cisto e proceder a sutura do brônquio uma vez obtida a exposição adequada. A reconstrução bronquial fracassou e algumas horas mais tarde foi necessário realizar a toracotomia esquerda. A pneumonectomia esquerda foi inevitável após a tentativa de reconstruir a anastomose ter sido descartada. Em conclusão, a abordagem VATS para o BC com adesões deve ser realizada/planificada com extremo cuidado.

© 2013 Sociedade Portuguesa de Pneumologia. Publicado por Elsevier España, S.L. Todos os direitos reservados.

\* Corresponding author.

E-mail address: [montseblancoramos@hotmail.com](mailto:montseblancoramos@hotmail.com) (M. Blanco).

## Case report

A 42-year-old man with no significant medical history was admitted to our institution, having been referred by his pulmonologist. He presented progressive dyspnea and chest discomfort over the previous three months. Routine chest X-ray showed an enlarged mediastinum. A computed tomography (CT) scan showed a well-circumscribed cyst, of 7 cm × 5 cm × 10 cm, in the middle and posterior mediastinum, causing the displacement of neighboring structures (Fig. 1A). We performed a magnetic resonance imaging (MRI) which showed a smooth-contoured cystic subcarinal mass with displacement of trachea and main bronchi and reduced caliber of the left main bronchus. Preoperative bronchoscopy excluded any communication between the cyst and the tracheobronchial tree. The patient was considered eligible for surgical treatment by a minimally invasive technique in the right hemithorax. He was intubated with a left-sided double-lumen endotracheal tube (37ch) to obtain one-lung ventilation. We used two port incisions, one in the seventh intercostal space along the posterior axillary line for the camera, and another of 4 cm on the fifth intercostal space along the anterior axillary line. The lung was trapped with pleural adhesions which had to be released in order to expose the lesion. The cystic mass was firmly attached to the adjacent lung parenchyma and chest wall. Once the cystic lesion was exposed, the mediastinal pleura were opened. The azygos vein was sectioned and the esophagus, which had been anteriorly displaced, was separated from the cyst (Fig. 1B). Dissection at the subcarinal level resulted in a sudden, massive air leak. Difficulty in ventilating the patient necessitated conversion to a right thoracotomy. Once the cyst was aspirated and removed, we observed a rupture in the left main bronchus, the wall of which was very thin and had suffered loss of tissue. The rupture extended almost the whole distance from to the carina. We repaired the rupture and the patient was extubated. A fibrobronchoscopy was performed which showed that bronchus reconstruction was unsuccessful. There was a torsion in the suture with severe stenosis. A few hours later the patient presented hypoxemia and a chest X-ray showed left lung atelectasis.

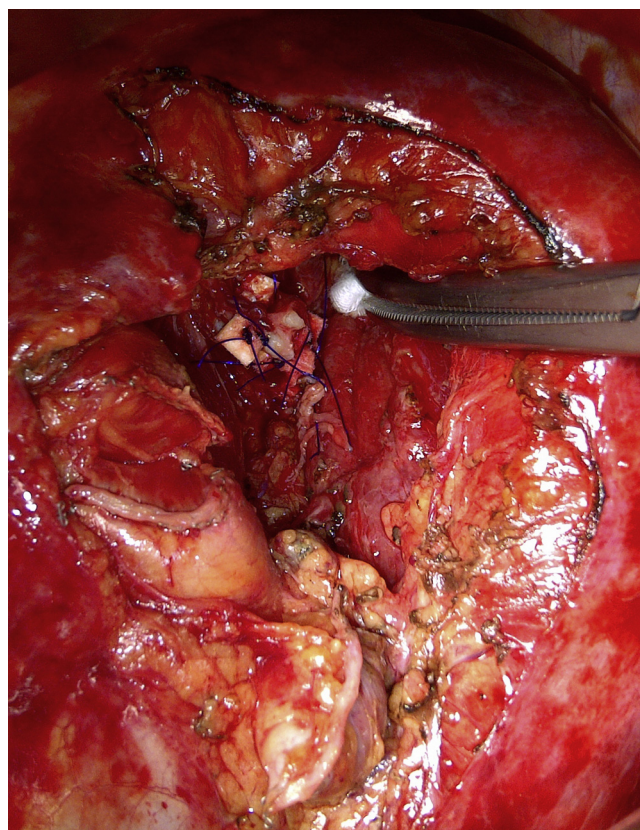

**Figure 2** Intraoperative image, were can be observed the bronchial stump reinforced with Teflon pledgets and aortic arch mobilized.

We decided to re-operate through a left thoracotomy to reconstruct the suture. The aortic arch was mobilized and the ductus arteriosus was sectioned to expose the left side of the carina. Despite all our efforts, a safe anastomosis could not be assured so we decided on a left pneumonectomy. The bronchial stump was reinforced with a Teflon pledget (Fig. 2) and the patient recovered uneventfully and was discharged on postoperative day 7.

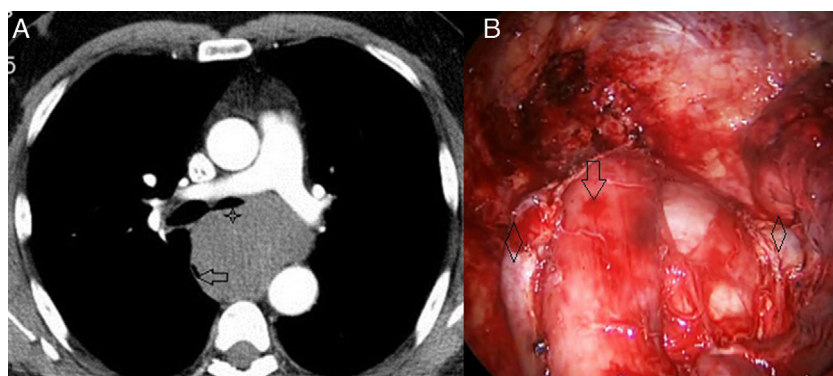

**Figure 1** (A) Computed tomography showing a large bronchogenic cyst located in the subcarinal region narrowing left main bronchus (asterisk) and displacing esophagus (arrow). (B) Intraoperative thoracoscopy image in which we can observe the correlation with the CT image. Anterior displacement of the esophagus is (arrow) and the azygos vein is sectioned (rhombus).

## Discussion

Bronchogenic cysts which are rare in the general population are among the most common cystic lesions of the pediatric mediastinum and lung. The term bronchogenic is applied to all cysts originating from or with physical connection to the bronchial tree. Pathologically, BC are lined by respiratory ciliated columnar or cuboidal epithelium containing mucus glands. The accumulation of mucus results in the gradual enlargement of non-communicating BC.<sup>1</sup> Although some BC are asymptomatic and diagnosed as incidental findings on radiographs, most are associated with clinical symptoms such as coughing, dyspnea, chest pain, and sputum.<sup>2</sup>

Surgery is usually the treatment of choice for BC.<sup>3</sup> There is a general consensus on the need for surgery in symptomatic patients, but there is still controversy as to what is the best course in asymptomatic cases.<sup>2,4</sup> In recent years, routine surgical procedures have evolved from thoracotomy to a thoracoscopic approach, with excellent results. This would seem to confirm that the appropriate treatment is resection of mediastinal cysts using thoracoscopic procedures.<sup>5–7</sup>

However, even though in some patients cysts may remain silent forever, once symptoms do arise, it has to be understood that surgery, although advocated, is definitely not an easy option due to the complicating anatomic factors.<sup>2</sup> Reports of intraoperative complications during removal of a BC show that these can include bleeding and bronchial rupture.<sup>8–10</sup> In our case, the patient presented chest pain and dyspnea and the cyst was associated with severe adhesions to adjacent organs like the esophagus, carina and lung parenchyma. The sharp dissection required led to bronchial damage. This bronchial damage was thought to be related to inflammation due to infection, which generated strong adhesions between the bronchial and cystic wall. The cyst content had not been evacuated prior to removal. Aspiration of mucoid liquid could have facilitated the exposure and the visualization of the cyst wall at the level of the bronchus rupture. At this stage, a portion of the cyst wall should have been left with ablation of the mucosal lining by electrocautery as reported by Read et al.<sup>11</sup>

In summary, this report represents an account of a serious complication during the removal of a BC. We would like to emphasize the importance of paying particular attention when resecting mediastinal BC, especially when they are symptomatic and present adhesions.

## Ethical disclosures

**Protection of human and animal subjects.** The authors declare that no experiments were performed on humans or animals for this study.

**Confidentiality of data.** The authors declare that they have followed the protocols of their work center on the publication of patient data and that all the patients included in the study received sufficient information and gave their written informed consent to participate in the study.

**Right to privacy and informed consent.** The authors have obtained the written informed consent of the patients or subjects mentioned in the article. The corresponding author is in possession of this document.

## Conflicts of interest

The authors have no conflicts of interest to declare.

## References

1. Chiu P, Langer J. Mediastinal cyst and duplications in infants and children. In: Patterson GA, Cooper JD, Deslauriers J, Lerut AMR, Luketich JD, Rice TW, editors. *Pearson's thoracic and esophageal surgery*, vol. 129, 3rd ed. Philadelphia: Churchill Livingstone/Elsevier; 2008. p. 1563.
2. St-Georges R, Deslauriers J, Duranceau A, Vaillancourt R, Deschamps C, Beauchamp G, et al. Clinical spectrum of bronchogenic cysts of the mediastinum and lung in the adult. *Ann Thorac Surg.* 1991;52:6–13.
3. Le Pimpec-Barthes F, Cazes A, Bagan P, Badia A, Vlas C, Hernigou A, et al. Mediastinal cysts: clinical approach and treatment. *Rev Pneumol Clin.* 2010;66:52–62.
4. Bolton JW, Shahian DM. Asymptomatic bronchogenic cysts: what is the best management? *Ann Thorac Surg.* 1992;53:1134–7.
5. Hazelrigg SR, Landreneau RJ, Mack MJ, Acuff TE. Thoracoscopic resection of mediastinal cysts. *Ann Thorac Surg.* 1993;56:659–60.
6. Muramatsu T, Shimamura M, Takeshita S, Morooka H, Tanaka Y, Yagasaki C, et al. Thoracoscopic resection of mediastinal bronchogenic cysts in adults. *Asian J Surg.* 2011;34:11–4.
7. Weber T, Roth TC, Beshay M, Hermann P, Stein R, Schmid RA. Video-assisted thoracoscopic surgery of mediastinal bronchogenic cysts in adults: a single-center experience. *Ann Thorac Surg.* 2004;78:987–91.
8. Barman AA, Moideen AS, Chaudhry SS, Reich D. Laceration of the left pulmonary artery during removal of a bronchogenic cyst by right thoracotomy. *Chest.* 1991;100:267–8.
9. Granato F, Voltolini L, Ghiribelli C, Luzzi L, Tenconi S, Gotti G. Surgery for bronchogenic cysts: always easy? *Asian Cardiovasc Thorac Ann.* 2009;17:467–71.
10. Cho DG, Kwack MS. Video-assisted thoracoscopic closure of the delayed bronchial rupture after thoracoscopic resection of mediastinal bronchogenic cyst. *Chest.* 1999; 257–9.
11. Read CA, Moront M, Carangelo R, Holt RW, Richardson M. Recurrent bronchogenic cyst. An argument for incomplete surgical excision. *Arch Surg.* 1991;126:1306–8.