



Revista Portuguesa de Pneumologia

ISSN: 0873-2159

sppneumologia@mail.telepac.pt

Sociedade Portuguesa de Pneumologia  
Portugal

Neves, I.; Sucena, M.; Magalhães, A.; Fernandes, G.

EBUS in pulmonary sarcoidosis: What to expect?

Revista Portuguesa de Pneumologia, vol. 20, núm. 4, julio-agosto, 2014, pp. 229-231

Sociedade Portuguesa de Pneumologia

Lisboa, Portugal

Disponível em: <http://www.redalyc.org/articulo.oa?id=169731333013>

- Cómo citar el artículo
- Número completo
- Más información del artículo
- Página de la revista en redalyc.org

redalyc.org

Sistema de Información Científica

Red de Revistas Científicas de América Latina, el Caribe, España y Portugal

Proyecto académico sin fines de lucro, desarrollado bajo la iniciativa de acceso abierto

**Table 1** Diagnostic parameters of different pleural fluid characteristics.

	40 U/L	40 U/L + >50%lymph.	74.6 U/L + >50%lymph.
Sensitivity (%; 95%CI)	95.24 (76.11–99.21)	95.00 (75.05–99.17)	75.00 (50.89–91.25)
Specificity (%; 95%CI)	91.95 (84.12–96.69)	95.40 (88.63–98.71)	98.85 (93.74–99.81)
PPV (%; 95% CI)	74.07 (53.71–88.84)	82.61 (61.20–94.94)	93.75 (69.69–98.86)
NPV (%; 95%CI)	98.77 (93.29–99.79)	98.81 (93.52–99.80)	94.51 (87.63–98.17)

PPV: positive predictive value; NPV: negative predictive value; lymph.: lymphocytes.

performance of the cutoff value of 40 U/L and the error rate of 4.5% (for ADA > 40 U/L and >50% lymphocytes) and 1.1% (for ADA < 74.6 U/L and >50% lymphocytes) is in line with other publications.<sup>2,5,6</sup> In our analysis, one patient with pleural TB had an ADA level < 40 U/L; however, in a sample collected just 3 days later, ADA level was now 90 U/L which reaffirms the diagnostic utility of ADA. Also, as we have shown, hematological malignancies are frequent causes of error, and they should be excluded by this analysis of the pleural lymphocyte populations.<sup>2,6</sup> However, the usefulness of ADA in the diagnosis of tuberculous effusions depends on the prevalence of the disease in the population.<sup>2</sup> If tuberculosis is highly prevalent, as in the African continent and Southeast Asia, then a high value of pleural ADA is more likely to be due to tuberculosis, thus increasing the PPV of pleural ADA in the diagnosis of pleural TB. If, however, the disease is less prevalent, the probability of a high ADA being due to other causes, such as cancer, increases, and PPV of pleural ADA is lower. This is most evident in countries with a low prevalence of tuberculosis and an aging population, as it is in old age that malignant effusions are more prevalent.

In conclusion, pleural ADA is a valuable tool in the diagnostic workup of pleural TB in Portugal and should routinely be used in the exclusion or confirmation of TB in the differential diagnosis of patients with a pleural effusion of unknown cause. Furthermore, in order to make a correct interpretation of its values, we have highlighted: potential false-positives; the usefulness of different ADA cutoffs for the exclusion or confirmation of TB; and the impact of TB prevalence on the predictive parameters of this tool.

## References

1. Trajman A, Pai M, Dheda K, van Zyl Smit R, Zwerling AA, Joshi R, et al. Novel tests for diagnosing tuberculous pleural effusion: what works and what does not? *Eur Respir J.* 2008;31:1098–106.
2. Porcel JM, Esquerda A, Bielsa S. Diagnostic performance of adenosine deaminase activity in pleural fluid: a single-center experience with over 2100 consecutive patients. *Eur J Intern Med.* 2010;21:419–23.
3. Antunes AF. Relatório para o dia mundial da tuberculose 2009. Direção Geral de Saúde, Ministério da Saúde; 2010.
4. Diacon AH, Van de Wal BW, Wyser C, Smedema JP, Bezuidenhout J, Bolliger CT, et al. Diagnostic tools in tuberculous pleurisy: a direct comparative study. *Eur Respir J.* 2003;22:589–91.
5. Liang QL, Shi HZ, Wang K, Qin SM, Qin XJ. Diagnostic accuracy of adenosine deaminase in tuberculous pleurisy: a meta-analysis. *Respir Med.* 2008;102:744–54.
6. Porcel JM, Vives M. Adenosine deaminase levels in nontuberculous lymphocytic pleural effusions. *Chest.* 2002;121:1379–80.

R. Reis<sup>a,\*</sup>, A.S. Costa<sup>b</sup>, B. Conde<sup>a</sup>

<sup>a</sup> Respiratory Department, Centro Hospitalar de Trás-os-Montes e Alto Douro, Vila Real, Portugal

<sup>b</sup> Respiratory Department, Centro Hospitalar do Alto Ave, Portugal

Corresponding author.

E-mail address: [ricardomcreis@gmail.com](mailto:ricardomcreis@gmail.com) (R. Reis).

<http://dx.doi.org/10.1016/j.rppneu.2014.03.005>

## EBUS in pulmonary sarcoidosis: What to expect?



### EBUS (ecografia endobrônquica) na sarcoidose pulmonar: o que esperar?

Dear Editor,

The utility of EBUS-TBNA in the diagnosis of sarcoidosis has recently been reported.<sup>1,2</sup> Studies published have shown a higher diagnostic yield in favour of EBUS-TBNA, compared to standard bronchoscopic diagnostic techniques, particularly for stage I sarcoidosis.<sup>3–6</sup> The main advantages identified, beside the high diagnostic yield, are the low complication rate and being able to avoid invasive procedures, like mediastinoscopy.

Several recent editorials reviewed the value of EBUS-TBNA in excluding other diagnoses in patients with suspected sarcoidosis. In a recent editorial published in the *Journal of Bronchology and Intervention Pulmonology*, Reich and colleagues estimated that 10,000 patients with stage I sarcoidosis would have to be submitted to an invasive diagnostic procedure to identify, at most, 5 people with an alternative pathology, and questioned the need for tissue confirmation in asymptomatic stage I sarcoidosis.<sup>7</sup>

Among the series published with patients in suspected stage I and II sarcoidosis that have undergone EBUS-TBNA, only 10% obtained an alternative diagnosis.<sup>8</sup> However, these alternative diagnoses should not be ignored. A delay in this context can be harmful to the patient.

What data exists that is available in relation to these questions?

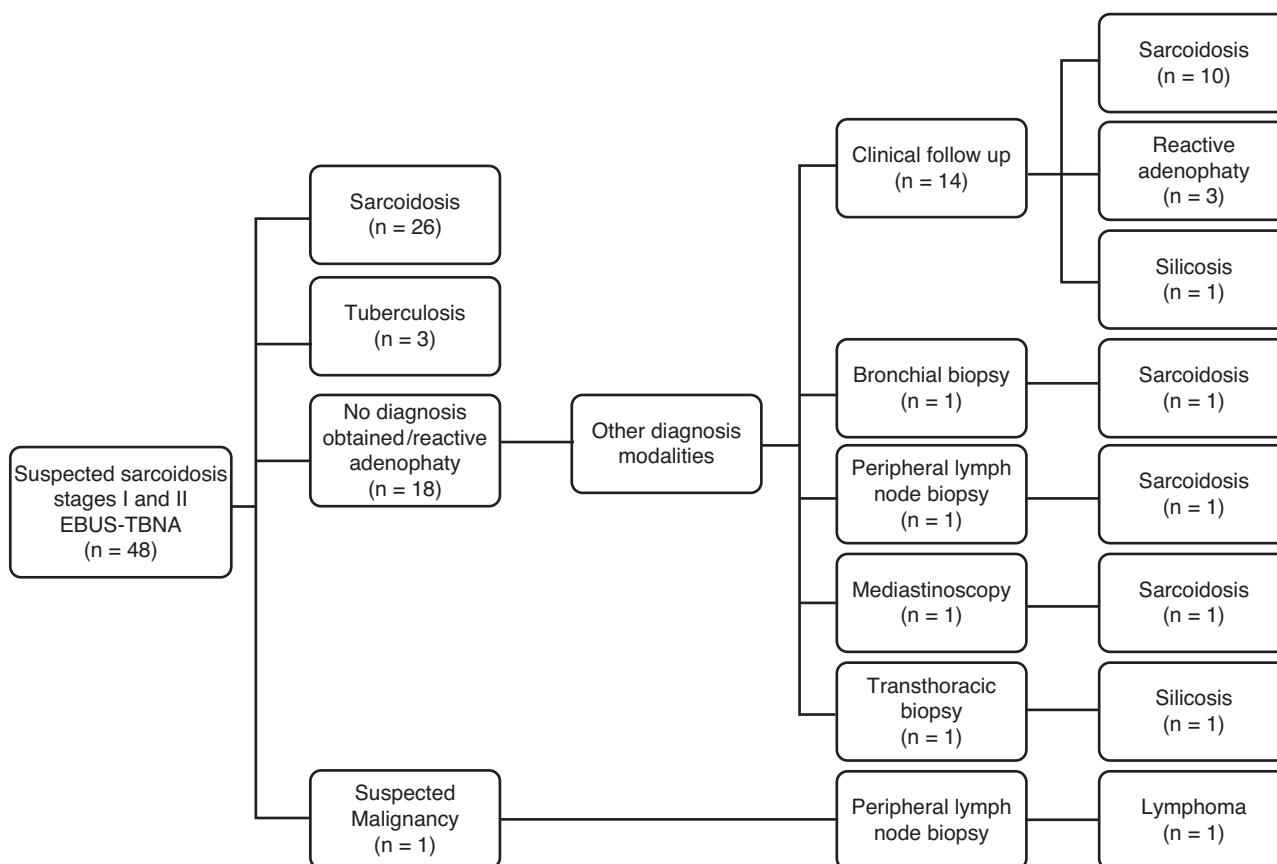

**Figure 1** Flowchart showing confirmation of diagnosis in 48 patients with suspected stage I and II sarcoidosis.

In our experience, 48 patients with clinical and radiological findings suggestive of sarcoidosis underwent EBUS-TBNA (74% stage I and 26% stage II; mean age 45 years). Final diagnosis of sarcoidosis was established in 81% of the patients (39 of 48 patients). The diagnostic yield of EBUS-TBNA for sarcoidosis was 73%, with a sensitivity and specificity of 67% and 100%, respectively. The negative predictive value was 41%. Nine different diagnoses were found: silicosis ( $n=2$ ), tuberculosis ( $n=3$ ), non-Hodgkin lymphoma ( $n=1$ ) and reactive adenopathy ( $n=3$ ). Thirteen patients received the final diagnosis of sarcoidosis after a negative EBUS-TBNA result. Among them, an additional histological biopsy was only performed in 3 patients (bronchial biopsy, peripheral lymph node biopsy (found after whole-body gallium scan) and surgical lung biopsy). In the remaining 10 patients, 9 had stage I sarcoidosis and 1 had asymptomatic stage II sarcoidosis, the diagnosis was supported by bronchoalveolar lavage ( $CD4+/CD8+$  ratio  $> 3.5$ ), radiologic criteria and at least a minimum 6 months follow-up (mean  $19 \pm 5.7$  months) (Figure 1).

Tournoy et al.<sup>9</sup> published the results of large diagnostic algorithm implementation trial for sarcoidosis. A total of 137 patients were included (75% stage I). Bronchoscopy was done in 121 patients establishing the definite diagnosis of sarcoidosis in 57 cases (42%). The sensitivity of endoscopic ultrasound following non-diagnostic standard bronchoscopic techniques was 71% and endoscopic ultrasound prevented a surgical procedure in 47 of the 80 patients. The author found that by adding EBUS+EUS to prior nondiagnostic

bronchoscopy, three patients had to be investigated in order to avoid one surgical diagnostic procedure. Of the 33 patients left without pathological confirmation, 22 underwent a surgical procedure and an alternative diagnosis was found in only 6 patients. The other 11 patients were submitted to clinical surveillance.

Garwood et al. included<sup>1</sup> 50 patients with suspected sarcoidosis and a final diagnosis of sarcoidosis was confirmed in 48 patients (one patient was lost to follow-up). The diagnostic yield of EBUS-TBNA was 85% (41 of 48 patients) and was highest in stage I, followed by stage II disease (94% vs. 80% respectively). When EBUS-TBNA result was negative a further histological biopsy was performed in 5 patients (EBUS-targeted TBNA, transbronchial lung biopsy (TBLB) or supraclavicular lymph node biopsy) and 2 were followed up clinically. No patient was submitted to mediastinoscopy and no alternative diagnosis was found.

Wong et al.<sup>2</sup> included 65 patients with clinical and radiological findings suggestive of sarcoidosis (74% stage I). The decision to proceed to TBLB was left to the discretion of the operators. In 61 patients the final diagnosis of sarcoidosis was obtained, 56 by EBUS-TBNA and 5 by mediastinoscopy. Three patients with indefinite diagnosis were followed up for  $\geq 18$  months and showed no clinical or radiological deterioration. One patient underwent video-assisted thoracoscopic surgery (VATS), after an inadequate EBUS-TBNA specimen, which showed Wegener's granulomatosis.

In the Granuloma clinical trial,<sup>10</sup> 303 patients with a clinical and radiologic suspicion of sarcoidosis stage I/II (51%

stage I) were randomized: 149 to conventional bronchoscopy and 155 to endosonography. The final diagnosis was sarcoidosis in 278 of the 303 patients (92%) which was based on tissue-proven granulomas in 250 of the 278 patients (90%) and in 28 of the 278 patients (10%) on clinical and radiologic follow-up. For stage I sarcoidosis, endosonography had a significantly higher diagnostic yield than bronchoscopy (84% vs. 38%,  $P < 0.001$ ). For stage II sarcoidosis, the difference was not statistically significant (66% vs. 77%,  $P = 0.18$ ). In the bronchoscopy group, biopsies demonstrated eosinophilic and granulomatous vasculitis in one patient and metastasized thyroid cancer in another. In the endosonography group, non-caseating granulomas without necrosis were found in 2 patients, of whom one received a diagnosis of tuberculous and the other of metastasized non-small cell lung carcinoma. In 2 more patients, a non-small cell lung carcinoma and colon carcinoma nodal metastasis were found.

The EBUS-TBNA increases the diagnostic yield of sarcoidosis (range 71–90% in the studies presented), and reduces the need for more invasive procedures. In every study illustrated above, alternative diagnoses were obtained in a minority of patients. Similar to our results, all authors described clinical follow-up as an alternative to invasive methods after negative EBUS-TBNA.

The role of EBUS-TBNA in the diagnosis of sarcoidosis has become irreplaceable, not only to confirm the diagnosis, but also to exclude other diseases, especially malignancy. Nevertheless, EBUS-TBNA can provide additional difficulties when a differential diagnosis, such as lymphoma, is concerned, and in these cases further invasive procedures can have considerable value.

In our experience, there was no question of performing EBUS-TBNA, since tuberculosis and lymphoma were diagnosed. On the other hand, among negative EBUS-TBNA patients who did not perform additional investigations, no alternative diagnosis emerged.

Nowadays, the great challenge is to know when just EBUS is enough or when to proceed with invasive investigation. What is the correct approach after an EBUS-TBNA negative result?

In our opinion, although looking for granulomatous inflammation is the concern, lymph node sampling by EBUS-TBNA can give us significant information. The appropriate patient selection is the key for the use of EBUS-TBNA in sarcoidosis, and the decision to proceed to further investigation must be based in the pre-test probability of sarcoidosis vs. alternative diagnosis, mainly in stage I sarcoidosis. This approach should be prospectively confirmed.

## References

1. Garwood S, Judson MA, Silvestri G, Hoda R, Fraig M, Doelken P. Endobronchial ultrasound for the diagnosis of pulmonary sarcoidosis. *Chest*. 2007;132:1298–304.
2. Wong M, Yasufuku K, Nakajima T, Herth FJ, Sekine Y, Shibuya K, et al. Endobronchial ultrasound: new insight for the diagnosis of sarcoidosis. *Eur Respir J*. 2007;29:1182–6.
3. Nakajima T, Yasufuku K, Kurosu K, Takiguchi Y, Fujiwara T, Chiyo M, et al. The role of EBUS-TBNA for the diagnosis of sarcoidosis—comparisons with other bronchoscopic diagnostic modalities. *Respir Med*. 2009;103:1796–800.
4. Tremblay A, Stather DR, Maceachern P, Khalil M, Field SK. A randomized controlled trial of standard vs. endobronchial ultrasonography-guided transbronchial needle aspiration in patients with suspected sarcoidosis. *Chest*. 2009;136:340–6.
5. Navani N, Booth HL, Kocjan G, Falzon M, Capitanio A, Brown JM, et al. Combination of endobronchial ultrasound-guided transbronchial needle aspiration with standard bronchoscopic techniques for the diagnosis of stage I and stage II pulmonary sarcoidosis. *Respirology*. 2011;16:467–72.
6. Plit M, Pearson R, Havryk A, Da Costa J, Chang C, Glanville AR. Diagnostic utility of endobronchial ultrasound-guided transbronchial needle aspiration compared with transbronchial and endobronchial biopsy for suspected sarcoidosis. *Intern Med J*. 2012;42:434–8.
7. Reich JM. Tissue confirmation of presumptive stage I sarcoidosis. *J Bronchology Interv Pulmonol*. 2013;20:103–5.
8. Narula T, Baughman RP, Mehta AC. Sarcoidosis Americana—route Europa. *J Bronchology Interv Pulmonol*. 2013;20:293–6.
9. Navani N, Booth HL, Kocjan G, Falzon M, Capitanio A, Brown JM, et al. Combination of endobronchial ultrasound after bronchoscopy to diagnosis thoracic sarcoidosis. *Eur Resp J*. 2010;35:1329–35.
10. von Bartheld MB, Dekkers OM, Szlubowski A, Eberhardt R, Herth FJ, in 't Veen JC, et al. Endosonography vs. conventional bronchoscopy for the diagnosis of sarcoidosis: the GRANULOMA randomized clinical trial. *JAMA*. 2013;309:2457–64.

I. Neves<sup>a,\*</sup>, M. Sucena<sup>a</sup>, A. Magalhães<sup>a</sup>, G. Fernandes<sup>a,b</sup>

<sup>a</sup> *Department of Pulmonology of Centro Hospitalar de São João, Porto, Portugal*

<sup>b</sup> *Faculty of Medicine, University of Porto, Portugal*

Corresponding author.

E-mail address: [inesneves.porto@gmail.com](mailto:inesneves.porto@gmail.com) (I. Neves).

<http://dx.doi.org/10.1016/j.rppneu.2014.04.002>