



Revista Portuguesa de Pneumologia
ISSN: 0873-2159
sppneumologia@mail.telepac.pt
Sociedade Portuguesa de Pneumologia
Portugal

Takhtfooladi, Hamed; Takhtfooladi, Mohammad; Moayer, Fariborz; Mobarakeh, Sayed
Melatonin attenuates lung injury in a hind limb ischemia---reperfusion rat model
Revista Portuguesa de Pneumologia, vol. 21, núm. 1, 2015, pp. 30-35
Sociedade Portuguesa de Pneumologia
Lisboa, Portugal

Available in: <http://www.redalyc.org/articulo.oa?id=169737160007>

- How to cite
- Complete issue
- More information about this article
- Journal's homepage in redalyc.org



Scientific Information System
Network of Scientific Journals from Latin America, the Caribbean, Spain and Portugal
Non-profit academic project, developed under the open access initiative



ORIGINAL ARTICLE

Melatonin attenuates lung injury in a hind limb ischemia–reperfusion rat model



Hamed Takhtfooladi^a, Mohammad Takhtfooladi^{b,*}, Fariborz Moayer^c,
Sayed Mobarakeh^d

^a Faculty of Veterinary Science, Karaj Branch, Islamic Azad University, Karaj, Iran

^b Department of Surgery, Faculty of Specialized Veterinary Sciences, Science and Research Branch, Islamic Azad University, Tehran, Iran

^c Department of Pathobiology, Faculty of Veterinary Medicine, Karaj Branch, Islamic Azad University, Karaj, Iran

^d Faculty of Medical Sciences, Shahid Sadoughi University, Yazd, Iran

Received 10 September 2013; accepted 8 January 2014

Available online 20 January 2015

KEYWORDS

Melatonin;
Ischemia–reperfusion;
Lung remote injury;
Histopathology;
Myeloperoxidase;
Nitric oxide

Abstract

Objective: This study evaluated the protective antioxidant effect of melatonin on lung injury as a remote organ after skeletal muscle ischemia–reperfusion in rats.

Methods: Thirty male Wistar rats were allocated randomly into three experimental groups: operated with no ischemia (Sham) group, ischemia–reperfusion group and ischemia–reperfusion + melatonin group. Hind limb ischemia was induced by clamping the femoral artery. After 2 h ischemia, the clamp was removed and the animal underwent 24 h reperfusion. Rats in the ischemia–reperfusion + melatonin group received melatonin (10 mg/kg i.v.), immediately before the clamp was removed. At the end of the trial, animals were euthanized and the lungs were removed for water content determination, histopathology and biochemical studies.

Results: In the ischemia–reperfusion + melatonin group, tissues showed less intense histological abnormalities such as neutrophilic infiltration, intra-alveolar hemorrhage and edema compared with the ischemia–reperfusion group. Histopathologically, there was a significant difference ($P < 0.05$) between the two groups. The lung water content in the ischemia–reperfusion + melatonin group was significantly lower than the ischemia–reperfusion group ($P < 0.05$). Lung tissue myeloperoxidase (MPO) activity and nitric oxide (NO) level were significantly ($P < 0.05$) increased by ischemia–reperfusion. The increase in these parameters was reduced by melatonin.

Comparing the ischemia–reperfusion + melatonin group with the sham group, no significant increase in all analyzed aspects of the research was observed.

* Corresponding author.

E-mail address: dr_ashrafzadeh@yahoo.com (M. Takhtfooladi).

Conclusions: These findings suggest that melatonin has preventive effects in lung tissue injury after transient femoral artery occlusion.

© 2013 Sociedade Portuguesa de Pneumologia. Published by Elsevier España, S.L.U. All rights reserved.

Introduction

The pathophysiology of ischemia–reperfusion injury has been previously described. Polymorphonuclear leukocytes and free radical species have been shown to have pivotal roles in the etiology.¹ Skeletal muscle ischemia–reperfusion resulting from trauma, limb revascularization, orthopedic surgery and free-flap reconstruction or any other condition not only leads to local damage, but also causes severe injury involving destruction of remote organs.^{2–4} Many studies have shown that several agents such as caffeic acid phenethyl ester or erdosteine,^{5,6} N-acetylcysteine,⁴ zinc aspartate,⁷ trapidil⁸ and tramadol⁹ are useful against lung injury induced by oxidative stress damage in ischemia–reperfusion.

Melatonin, the chief hormone of the pineal gland, is a well-known potent antioxidant and free radical scavenger^{10,11} that can counteract the damaging effects of free radicals.^{12,13} Melatonin also shows a protective effect on lung injuries induced by ischemia–reperfusion.¹⁴ There have been no studies to test the effect of melatonin on lung histological changes induced by skeletal muscle ischemia–reperfusion. The aim of this study was to examine the effects of melatonin on acute lung injury in a rat model of skeletal muscle ischemia–reperfusion by transient femoral artery occlusion.

Materials and methods

All experimental procedures were performed according to the guidelines for the ethical treatment of experimental animals and approved by Islamic Azad University School of Veterinary Science, Animal Care and Use Local Ethics Committee.

Experimental groups

Thirty male Wistar rats weighing 300 ± 35 g were used in this study. They were maintained under constant room temperature of $25 \pm 2^\circ\text{C}$, relative humidity of $75 \pm 5\%$, 12 h/12 h light/dark cycle, with *ad libitum* access to water and commercial food and were placed in individual cages. Animals were randomly allocated into three experimental groups of ten rats each:

Group I – Sham group with no ischemia–reperfusion. The animals were subjected to all operative procedures, except arterial occlusion and reperfusion. After isolation and exposure of the femoral artery for 2 h, the animals received 2 ml of 0.9% saline via the external jugular vein.

Group II (ischemia–reperfusion group) – The animals were subjected to 2 h of ischemia followed by 24 h of

reperfusion. Two milliliters of 0.9% saline was administered intravenously prior to reperfusion.

Group III (ischemia–reperfusion + melatonin group) – All animals underwent 2 hours of ischemia by occlusion of the femoral artery followed by 24 h of reperfusion. A solution of 10 mg/kg melatonin was administered immediately via the external jugular vein, with a total volume of 2 ml.

Surgery

Anesthesia was induced using ketamine plus xylazine (10 mg/kg and 50 mg/kg i.m., respectively). After induction of anesthesia, the left hind limb was prepared for sterile surgery. A skin incision was made on the medial surface of the left hind limb and the femoral artery was isolated and clamped with a vascular forceps for 2 h. Following the ischemic period, the vascular forceps was removed and then the surgical site was routinely closed. Rats were returned to their cages with a commercial balanced diet and water *ad libitum*.

Specimen collection

At the end of the trial, the rats were euthanized with an overdose of intraperitoneal pentobarbital injection (300 mg/kg) and the lungs were removed *en bloc*. The right lungs were used for water content determination and histopathological analysis under light microscope and the left lungs were stored at -20°C till the biochemical analysis. The lung tissue homogenate and supernatant samples were prepared as described by Yildirim et al.¹⁵

Biochemical assay

Myeloperoxidase (MPO) activity and nitric oxide (NO) levels were studied in lung tissues. The activity of MPO was analyzed spectrophotometrically as described by Wei et al.¹⁶ NO level in lung tissue was measured by Griess reaction.¹⁷

Lung wet/dry weight ratio

Lung wet/dry weight ratio was used as an indicator of pulmonary edema. The lower lobe of the right lung from each animal was weighed and placed in a vacuum oven (at 54°C) until a stable,¹⁸ dry weight was achieved. The ratio of lung wet weight to dry weight was then calculated.

Table 1 Histopathologic evaluation, myeloperoxidase (MPO) activity and level of nitric oxide (NO) in lung tissue for each group.

Groups	Histological score	MPO (U/g protein)	NO ($\mu\text{mol/g}$ protein)	Lung wet/dry weight
Sham	0.2 ± 0.46	0.06 ± 0.04	20.18 ± 1.06	4.10 ± 0.21
Ischemia–reperfusion	$2.3 \pm 0.51^*$	$0.47 \pm 0.11^*$	$58.07 \pm 11.45^*$	$8.12 \pm 1.37^*$
Ischemia–reperfusion + melatonin	$0.7 \pm 0.17^*$	$0.17 \pm 0.03^*$	$25.68 \pm 4.30^*$	$5.01 \pm 0.39^*$

* $P > 0.05$ versus sham group, $P < 0.05$ versus ischemia–reperfusion group.

* $P < 0.05$ versus sham group, $P < 0.05$ versus ischemia–reperfusion + melatonin group.

Histopathological examination

The anterior lobe of the right lung (tissue) was placed in a 10% formalin solution and processed routinely by embedding in paraffin and then tissues were sectioned into $5\ \mu\text{m}$ pieces and stained with hematoxylin & eosin stain. Pulmonary injury was graded into four grades as follows: grade 0, no diagnostic change; grade 1, mild neutrophil leukocyte infiltration and mild to moderate interstitial congestion; grade 2, moderate neutrophil leukocyte infiltration, perivascular edema formation, and partial destruction of pulmonary architecture; and grade 3, dense neutrophil leukocyte infiltration and complete destruction of pulmonary structure.¹⁹ A total of five slides from each lung sample were randomly screened, and the mean was accepted as the representative value of the sample.

The Statistical Package for the Social Sciences for Windows 11.5 was used for statistical analysis. All values were given as mean \pm standard deviation. Differences between groups were statistically analyzed by Kruskal–Wallis test (ANOVA) and chi-square test. Statistical significance was accepted as $P < 0.05$.

Results

All of the rats survived until the end of the study period. Data belonging to histological changes from lung samples after reperfusion are represented in Table 1. In the ischemia–reperfusion group, tissues showed histological changes with partial destruction of pulmonary architecture, neutrophilic infiltration, intra-alveolar hemorrhage and edema (Fig. 1). Grades 1, 2 and 3 of lesions were obtained in the ischemia–reperfusion group, with an average of 2.3. These pathological changes in the ischemia–reperfusion + melatonin group, particularly neutrophilic infiltration and edema, were much less than in the ischemia–reperfusion group (Fig. 2). Four animals in the ischemia–reperfusion + melatonin group presented no injury and the others had lesions grades 1 and 2, averaging 0.7. Histopathologically, there was a significant difference ($P = 0.001$) between the two groups. The average of histological changes in the sham group (0.2) was lower than the ischemia–reperfusion + melatonin group, but with no statistical significance (Fig. 3).

Measurement of lung water content was used to estimate pulmonary edema. Compared with the ischemia–reperfusion group, the lung water content in the ischemia–reperfusion + melatonin and sham groups was decreased significantly ($P = 0.000$). No significant difference in lung wet/dry weight ratio was found between

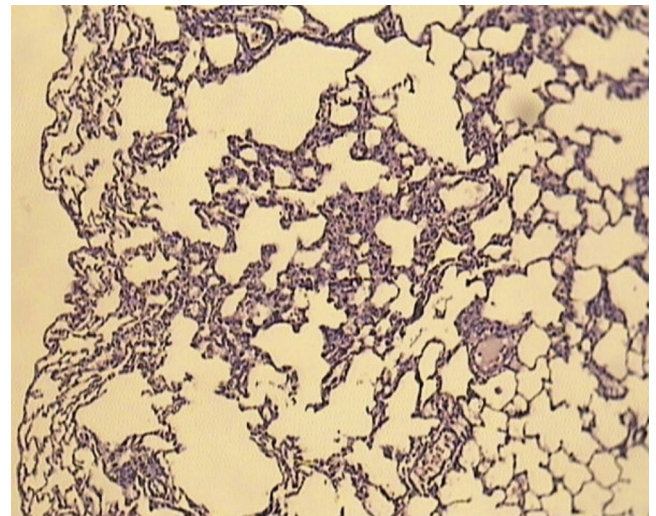

Figure 1 Light microscopic view of lung tissues from ischemia–reperfusion group. Extensive histological changes with inflammatory cell infiltration and partial destruction of lung architecture (magnification of 10×10 , H&E staining).

the ischemia–reperfusion + melatonin and sham groups ($P > 0.05$).

The NO level of lung tissue was increased in the ischemia–reperfusion group (Table 1). The treatment with melatonin recovered this increase and caused a reduction in comparison with the ischemia–reperfusion group

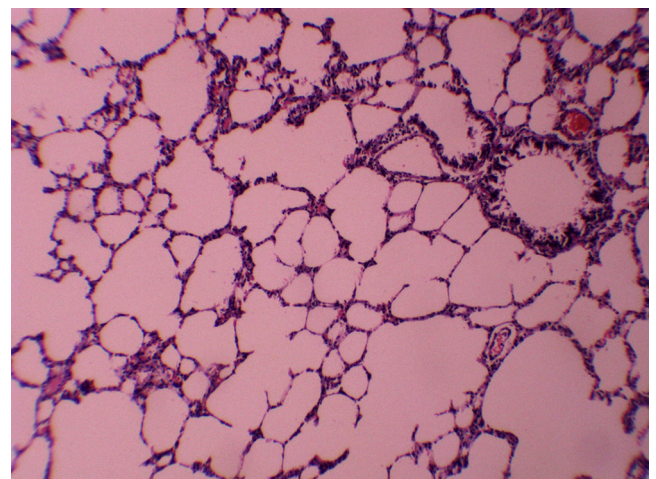

Figure 2 Light microscopic view of lung tissues from ischemia–reperfusion + melatonin group. More preservation of nearly normal structure (magnification of 10×10 , H&E staining).

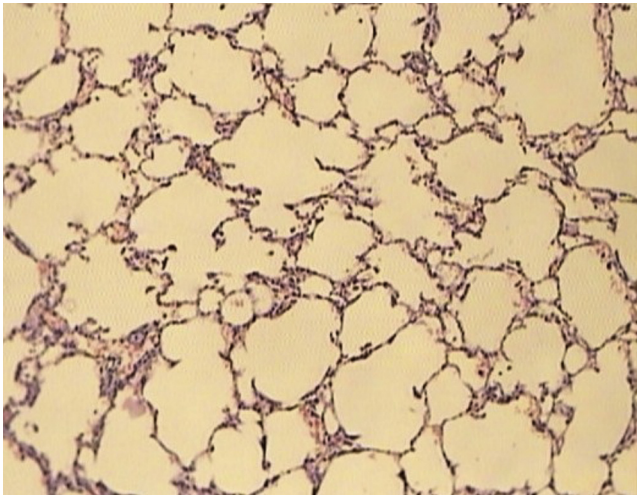

Figure 3 Representative photomicrograph of lung tissues in the sham group showing normal structure (magnification of 10×10 , H&E staining).

($P = 0.000$). No significant difference in NO level was found between the ischemia–reperfusion + melatonin and sham groups ($P > 0.05$).

The novel indicator for neutrophil function, MPO activity, in the ischemia–reperfusion group was found to be increased dramatically compared to the ischemia–reperfusion + melatonin and sham groups ($P = 0.000$) (Table 1). MPO activity comparison between the ischemia–reperfusion + melatonin and sham groups did not show significant results ($P > 0.05$).

Discussion

Peripheral arterial clamping, as a surgical procedure, is routinely used for orthopedic surgery or trauma in elective and emergency cases. Lung damage has been shown to occur following transient arterial occlusion. The ischemic damage resulted from a decrease in the blood flow to an organ. When restoring blood flow a more pronounced damage, so called reperfusion injury, occurs. In the development of ischemia–reperfusion injury, the enhanced generation of oxygen radicals has been suggested.²⁰ Free radicals have been previously demonstrated to play a significant role in the etiology of remote lung injury in animal models.^{4,21} It has been widely described that lung injury often occurs after skeletal muscle ischemia due to release of free radicals of reperfusion tissues.⁴

Melatonin and its metabolites have been shown to have antioxidant properties in *in vitro* and *in vivo* systems, both in cells and body fluids.^{22–24} Furthermore, melatonin plays an important role in activating antioxidant defences,^{25,26} and protects cells from oxidative loads and apoptosis induced by mitochondrial DNA deletion.²⁷ Both effects allow melatonin to reduce the extent of reactive oxygen species, improving the outcomes of oxidative related pathologies such as ischemia³⁵ and prevention of aging.^{28–30} It has been demonstrated that melatonin can prevent ischemia–reperfusion injury in cerebral artery

occlusion induced stroke, in traumatic brain and spinal cord injuries, in animal models.^{31–33} Besides the generation of free radicals, the ischemia–reperfusion injury is associated with exaggerated inflammatory response.³⁴ Activated polymorphonuclear leukocytes aggregate and adhere to endothelium, and impair blood flow and development of endothelial cell edema.³⁵ Recently, melatonin reduced morphological injury due to inhibition of neutrophils infiltration into the reperfused intestine with abolished P-selectin expression and intercellular adhesion molecule-1 up-regulation on endothelial cells.³²

Several methods have been used to define the role of neutrophils in reperfusion tissue injury. MPO plays a fundamental role in oxidant production by neutrophils. Neutrophils are a main potential source of oxygen-free radicals.³⁶ A previous study clearly demonstrated that skeletal muscle ischemia–reperfusion led to remote lung inflammation, which was characterized by increased MPO activity and significant neutrophil infiltration in the lung.³⁷ NO level is a significant determinant of the lung injury process which is caused by lower extremity ischemia–reperfusion.³⁸

The effects of melatonin on ischemia–reperfusion injury in an *ex vivo* rat heart model was studied by Lagneux et al.³⁹ The authors explained that the melatonin significantly reduced infarct size and the incidence of reperfusion arrhythmias.³⁹ In an experimental study Erkanlı et al.⁴⁰ reported that melatonin has a protective effect against skeletal muscle ischemia–reperfusion injury and can reduce the incidence of compartment syndrome after chronic or acute peripheral arterial occlusions. Other studies have shown that melatonin protects kidney,⁴¹ liver,⁴² testis⁴³ and intestine⁴⁴ against ischemia–reperfusion injury.

In the last few years, Okutan et al.¹⁴ investigated the protective role of melatonin in lung remote organ injury. For that purpose, they induced lung injury by the occlusion of infrarenal abdominal aorta for 30 min and reperfusion for 12 h. These authors administered melatonin intraperitoneally at 20 mg/kg, 1 h prior to trial. They found that pre-treating rats with melatonin significantly decreases malondialdehyde (MDA) levels as well as MPO activity. Based on this finding, they believed that their study indicated the potential of attenuating lung injury, and require further studies to show improvement in the morphology of the injured lungs. In the current research, we tested the hypothesis that 10 mg/kg i.v. of melatonin could protect the lungs after 2 h femoral artery occlusion and 24 h reperfusion. In this study melatonin inhibited MPO activity and decreased NO level which was increased by ischemia–reperfusion. Pulmonary architecture, neutrophilic infiltration, intra-alveolar hemorrhage and edema were much reduced in the treated group. However, there are further studies to be conducted to test the effects of various doses of melatonin treatment against ischemia–reperfusion injury in lung.

Sharma et al.¹⁸ showed that lungs undergoing ischemia–reperfusion displayed increased vascular permeability and pulmonary edema. The conclusion of increased vascular permeability is an assumption based on the lung wet/dry weight ratio. Significant lung edema occurred after ischemia–reperfusion in rat which was attenuated by melatonin treatment.

Data acquired demonstrates that melatonin can significantly decrease the severity of pulmonary edema, decrease vascular permeability, decrease leukocytes infiltration and inhibits cellular apoptosis, after skeletal muscle ischemia–reperfusion. Our findings support the potential use of melatonin as a therapeutic agent in the prevention of acute lung injury associated with skeletal muscle ischemia–reperfusion.

Ethical disclosures

Protection of human and animal subjects. The authors declare that the procedures followed were in accordance with the regulations of the relevant clinical research ethics committee and with those of the Code of Ethics of the World Medical Association (Declaration of Helsinki).

Confidentiality of data. The authors declare that no patient data appear in this article.

Right to privacy and informed consent. The authors declare that no patient data appear in this article.

Conflicts of interest

The authors have no conflicts of interest to declare.

References

1. Blaisdell FW. The pathophysiology of skeletal muscle ischemia and the reperfusion syndrome: a review. *Cardiovasc Surg.* 2002;10:620–30.
2. Beyersdorf F, Unger A, Wildhirt A. Studies of reperfusion injury in skeletal muscle: preserved cellular viability after extended periods of warm ischemia. *J Cardiovasc Surg.* 1991;32:664–76.
3. Takhtfooladi MA, Jahanshahi A, Jahanshahi GH, Sotoudeh A, Takhtfooladi HA, Khansari M. Protective effect of N-acetylcysteine on kidney as a remote organ after skeletal muscle ischemia–reperfusion. *Acta Cir Bras.* 2012;27:611–5.
4. Sotoudeh A, Takhtfooladi MA, Jahanshahi A, Khiabani Asl AH, Takhtfooladi HA, Khansari M. Effect of N-acetylcysteine on lung injury induced by skeletal muscle ischemia–reperfusion: histopathological study in rat model. *Acta Cir Bras.* 2012;27:168–71.
5. Calikoglu M, Tamer L, Sucu N. The effects of caffeic acid phenethyl ester on tissue damage in lung after hindlimb ischemia–reperfusion. *Pharmacol Res.* 2003;48:397–403.
6. Mehmet S, Efkani UZ, Rana S. The effects of erdosteine on lung injury induced by the ischemia–reperfusion of the hind-limbs in rats. *J Surg Res.* 2008;145:303–7.
7. Türlüt H, Kurutas EB, Bulbuloglu E, Yasim A, Özkaya M, Onder A, et al. Zinc aspartate alleviates lung injury induced by intestinal ischemia–reperfusion in rats. *J Surg Res.* 2009;151:62–7.
8. Somuncu S, Cakmak M, Erdoğan S, Caglayan O, Caglayan F, Akman H, et al. Protective effects of trapidil in lung after abdominal aorta induced ischemia–reperfusion injury: an experimental study. *Pediatr Surg Int.* 2005;21:983–8.
9. Takhtfooladi MA, Jahanshahi A, Sotoudeh A, Jahanshahi G, Takhtfooladi HA, Aslani K. Effect of tramadol on lung injury induced by skeletal muscle ischemia–reperfusion: an experimental study. *J Bras Pneumol.* 2013;39:434–9.
10. Reiter RJ, Tan DX, Manchester LC, Qi W. Biochemical reactivity of melatonin with reactive oxygen and nitrogen species: a review of the evidence. *Cell Biochem Biophys.* 2001;34:237–56.
11. Erdemir F, Parlaktaş BS, Özyurt H, Boztepe Ö, Atiş Ö, Şahin Ş. Antioxidant effect of melatonin in systemic circulation of rats after unilateral testicular torsion. *Türk J Med Sci.* 2008;38:1–6.
12. Uz E, Söğüt S, Sahin S, Var A, Ozyurt H, Güleç M, et al. The protective role of caffeic acid phenethyl ester (CAPE) on testicular tissue after testicular torsion and detorsion. *World J Urol.* 2002;20:264–70.
13. Chen YJ, Shiao MS, Wang SY. The antioxidant caffeic acid phenethyl ester induces apoptosis associated with selective scavenging of hydrogen peroxide in human leukemic HL-60 cells. *Anticancer Drugs.* 2001;12:143–9.
14. Okutan H, Savas C, Delibas N. The antioxidant effect of melatonin in lung injury after aortic occlusion-reperfusion. *Interact Cardiovasc Thorac Surg.* 2004;3:519–22.
15. Yildirim Z, Kotuk M, Erdogan H, Iraz M, Yagmurca M, Kuku I, et al. Preventive effect of melatonin on bleomycin-induced lung fibrosis in rats. *J Pineal Res.* 2006;40:27–33.
16. Wei H, Frenkel K. Relationship of oxidative events and DNA oxidation in SENCAR mice to in vivo promoting activity of phorbol ester-type tumor promoters. *Carcinogenesis.* 1993;14:1195–201.
17. Cortas NK, Wakid NW. Determination of inorganic nitrate in serum and urine by a kinetic cadmium-reduction method. *Clin Chem.* 1990;36:1440–3.
18. Sharma AK, Linden J, Kron IL, Laubach VE. Protection from pulmonary ischemia–reperfusion injury by adenosine A2A receptor activation. *Respir Res.* 2009, <http://dx.doi.org/10.1186/1465-9921-10-58>.
19. Koksel O, Yildirim C, Cinel L, Tamer L, Ozdulger A, Bastürk M, et al. Inhibition of poly(ADPribose) polymerase attenuates lung tissue damage after hind limb ischemia reperfusion in rats. *Pharmacol Res.* 2005;51:453–62.
20. Schoenberg MH, Beger HG. Reperfusion injury after intestinal ischemia. *Crit Care Med.* 1993;21:1376–86.
21. Weinbroum A, Nielsen VG, Tan S, Gelman S, Matalon S, Skinner KA, et al. Liver ischemia–reperfusion increases pulmonary permeability in the rat: role of circulating xanthine oxidase. *Am J Physiol.* 1995;268:G988–96.
22. Du Plessis SS, Hagenaar K, Lampiao F. The in vitro effects of melatonin on human sperm function and its scavenging activities on NO and ROS. *Andrologia.* 2010;42:112–6.
23. Zavodnik IB, Domanski AV, Lapshina EE, Bryszewska M, Reiter RJ. Melatonin directly scavenges free radicals generated in red blood cells and a cell-free system: chemiluminescence measurements and theoretical calculations. *Life Sci.* 2006;79:391–400.
24. Hardeband R, Backhaus C, Fadavi A, Hess M. N(1)-acetyl-5-methoxykynuramine contrasts with other tryptophan metabolites by a peculiar type of NO scavenging: cyclization to a cinnolinone prevents formation of unstable nitrosamines. *J Pineal Res.* 2007;43:104–5.
25. Rezzani R, Rodella LF, Bonomini F, Tengattini S, Bianchi R, Reiter RJ. Beneficial effects of melatonin in protecting against cyclosporine A-induced cardiotoxicity are receptor mediated. *J Pineal Res.* 2006;41:288–95.
26. Bearti VK, Srivastava RS. Pineal proteins upregulate specific antioxidant defense systems in the brain. *Oxid Med Cell Longev.* 2009;2:88–92.
27. Jou MJ, Peng TI, Yu PZ, Jou SB, Reiter RJ, Chen JY, et al. Melatonin protects against common deletion of mitochondrial DNA-augmented mitochondrial oxidative stress and apoptosis. *J Pineal Res.* 2007;43:389–403.
28. Reiter RJ, Guerrero JM, Garcia JJ, Acuña-Castroviejo D. Reactive oxygen intermediates, molecular damage, and aging. Relation to melatonin. *Ann N Y Acad Sci.* 1998;854:410–24.
29. Radogna F, Diederich M, Ghibelli L. Melatonin: a pleiotropic molecule regulating inflammation. *Biochem Pharmacol.* 2010;80:1844–52.

30. Fabrizio RL, Gaia F, Eleonora F, Claudia R, Stefania C, Claudio L, et al. Vascular endothelial cells and dysfunctions: role of melatonin. *Front Biosci (Elite)*. 2013;5: 119–29.
31. Pei Z, Cheung RT. Pretreatment with melatonin exerts anti-inflammatory effects against ischemia/reperfusion injury in a rat middle cerebral artery occlusion stroke model. *J Pineal Res*. 2004;37:85–91.
32. Cuzzocrea S, Costantino G, Mazzon E, Micali A, De Sarro A, Caputi AP. Beneficial effects of melatonin in a rat model of splanchnic artery occlusion and reperfusion. *J Pineal Res*. 2000;28:52–63.
33. Fujimoto T, Nakamura T, Ikeda T, Takagi K. Potent protective effects of melatonin on experimental spinal cord injury. *Spine*. 2000;25:769–75.
34. Hansen PR. Role of neutrophils in myocardial ischemia and reperfusion. *Circulation*. 1995;91:1872–85.
35. Lee YM, Chen HR, Hsiao G, Sheu JR, Wang JJ, Yen MH. Protective effects of melatonin on myocardial ischemia/reperfusion injury in vivo. *J Pineal Res*. 2002;33:72–80.
36. Weiss SJ, Ward PA. Immune complex induced generation of oxygen metabolites by human neutrophils. *J Immunol*. 1982;129:309–13.
37. Li P, Ogino K, Hoshikawa Y, Morisaki H, Cheng J, Toyama K, et al. Remote reperfusion lung injury is associated with AMP deaminase 3 activation and attenuated by inosine monophosphate. *Circ J*. 2007;71:591–6.
38. Tassiopoulos AK, Carlin RE, Gao Y, Pedoto A, Finck CM, Landas SK, et al. Role of nitric oxide and tumor necrosis factor on lung injury caused by ischemia–reperfusion of the lower extremities. *J Vasc Surg*. 1997;26:647–56.
39. Lagneux C, Joyeux M, Demenge P, Ribuot C, Godin-Ribuot D. Protective effects of melatonin against ischemia–reperfusion injury in the isolated rat heart. *Life Sci*. 2000;66:503–9.
40. Erkanlı K, Kayalar N, Erkanlı G, Ercan F, Sener G, Kirali K. Melatonin protects against ischemia/reperfusion injury in skeletal muscle. *J Pineal Res*. 2005;39:238–42.
41. Li Z, Nickkholgh A, Yi X, Bruns H, Gross ML, Hoffmann K, et al. Melatonin protects kidney grafts from ischemia/reperfusion injury through inhibition of NF- κ B and apoptosis after experimental kidney transplantation. *J Pineal Res*. 2009;46:365–72.
42. Liang R, Nickkholgh A, Hoffmann K, Kern M, Schneider H, Sobirey M, et al. Melatonin protects from hepatic reperfusion injury through inhibition of IKK and JNK pathways and modification of cell proliferation. *J Pineal Res*. 2009;46:8–14.
43. Koksall M, Oğuz E, Baba F, Ali eren M, Ciftci H, Demir ME, et al. Effects of melatonin on testis histology, oxidative stress and spermatogenesis after experimental testis ischemia–reperfusion in rats. *Eur Rev Med Pharmacol Sci*. 2012;16:582–8.
44. Pasbakhsh P, Saeednia S, Abolhassani F, Ghazi Khansari M, Mehrannia K, Sobhani AG. Melatonin prevents ischemia–reperfusion injury following superior mesenteric artery occlusion in the rat. *DARU*. 2008;16:95–101.