



Revista Portuguesa de Pneumologia

ISSN: 0873-2159

sppneumologia@mail.telepac.pt

Sociedade Portuguesa de Pneumologia
Portugal

Araújo, A.; Xiaogang, W.; Tente, D.; Figueiredo, M.
Unusual cause of haemoptysis: Inflammatory myofibroblastic tumour of the lung
Revista Portuguesa de Pneumologia, vol. 21, núm. 6, 2015, pp. 350-351
Sociedade Portuguesa de Pneumologia
Lisboa, Portugal

Available in: <http://www.redalyc.org/articulo.oa?id=169743149015>

- How to cite
- Complete issue
- More information about this article
- Journal's homepage in redalyc.org

redalyc.org

Scientific Information System

Network of Scientific Journals from Latin America, the Caribbean, Spain and Portugal

Non-profit academic project, developed under the open access initiative

Unusual cause of haemoptysis: Inflammatory myofibroblastic tumour of the lung



Inflammatory myofibroblastic tumour of the lung, or pulmonary inflammatory pseudo tumour, includes a spectrum of pulmonary lesions¹ of unknown aetiology.² It is an unusual tumour, or tumour-like mass, and accounts for less than 1% of all tumours of the lung, with no significant racial or geographical differences. It should be considered as a possible diagnosis in a patient usually younger than 40 years, male or female, presenting a pulmonary peripheral mass or nodule in the chest X-ray or CT scan. Although controversial, it is usually defined as a nonneoplastic process characterized by a proliferation of spindle cells, associated with a variably dense polymorphic infiltrate of mononuclear inflammatory cells. Because they mimic malignant tumours, both clinically and radiologically, they are also called quasi-neoplastic lesions.³ In the majority of cases growth of the lesions is slow, and the diagnosis is difficult before surgery.⁴ Although the aetiology is not well defined, a background history of respiratory infections is sometimes present, and because of that some authors suggest a reactive inflammatory origin. The behaviour of this lesion is variable and usually benign,⁵ but occasionally it may have a malignant course, with recurrence or metastasis in a minority of cases. The diagnosis is usually established after complete surgical resection, the treatment of choice, and curative in most cases. Recurrence is seen occasionally, if the resection is not complete, or the lesions are multiple. The great majority of inflammatory myofibroblastic tumours are pulmonary, but lesions have also been reported in other organs,⁶ such as digestive tract, larynx, heart or central nervous system.

A 24-year-old man, a non-smoker, presented at the emergency department with complaints of cough, haemoptysis, dyspnoea on exertion, fever (38°C) and excessive sweating at night, with two days of evolution. He had no relevant pathologic background, and physical examination was normal. On the chest X-ray we found a right infrahilar shadow, the bronchoscopy was normal as were the respiratory function and the blood tests. The first computed tomography (CT) of the chest showed a 44 mm heterogeneous (well-circumscribed and probably cavitated) ovoid mass (Fig. 1), located in the inner right upper lobe, near the middle lobe. The differential diagnosis was lung abscess, round pneumonia, pulmonary tuberculosis, aspergilloma and tumour. After a 3-week course of antibiotics, a second CT, now with intravenous iodinated contrast, showed a homogenous mass of the same size and location, and the patient was transferred for surgical evaluation, and resection of the right upper and middle lobe. Histopathological examination revealed spindle cell proliferation, with storiform or fascicular pattern, with foci of haemorrhage, inflammatory infiltrate of lymphocytes, neutrophils, eosinophils and aggregates of foam cell (Fig. 2). Rare Touton giant cells were also found. No significant cytological atypia was identified. The neoplastic cells were diffusely and strongly positive for immunostaining for ALK and histiocytic marker CD163, while weakly and focally positive for smooth muscle marker SMA and cytokeratin CAM5.2.

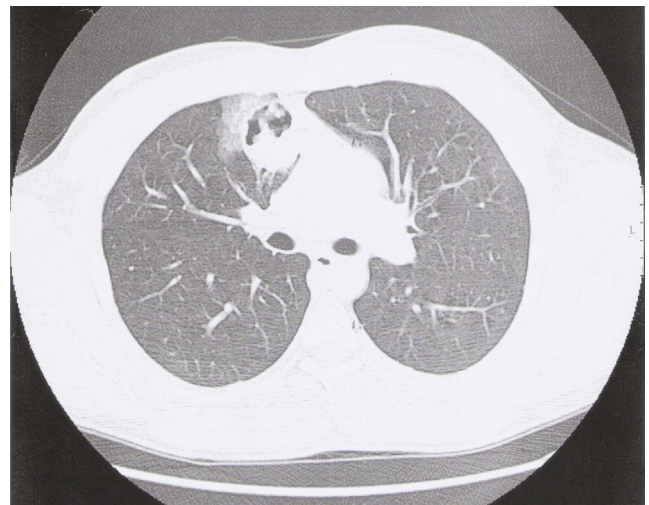

Figure 1 Ovoid mass in the first CT of the chest.

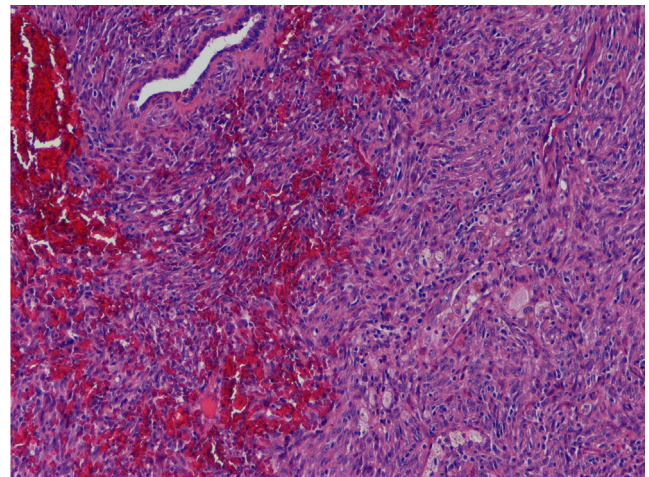

Figure 2 Spindle cells with storiform or fascicular pattern, haemorrhage and inflammatory infiltrate, including foam cells. There is a residual bronchial structure (HE, 100×).

The inflammatory myofibroblastic tumour is an uncommon tumour of the lung and an uncommon cause of haemoptysis, but must be considered in a young person⁷ with a mass or a nodular lesion, although its clinical and radiological presentation is nonspecific. Half of the patients are asymptomatic, the lesion being a radiological finding, but the usual patient complaints are cough, dyspnoea, haemoptysis, chest pain, fever and weight loss. In this case, despite the rarity of this entity, the form of presentation is consistent with that commonly described in the literature, but the chest pain, although a relatively common symptom, was not present. In our case, as is usual, the diagnosis was surgical,⁸ and the treatment was complete surgical resection.

Conflicts of interest

The authors have no conflicts of interest to declare.

References

1. Weinberger SE, Flaherty KR, Hollingsworth H. Inflammatory myofibroblastic tumor (plasma cell granuloma) of the lung. 2015 [in press].
2. Cerfolio RJ, Allen MS, Nascimento AG, Deschamps C, Trastek VF, Miller DL, et al. Inflammatory pseudotumors of the lung. *Ann Thorac Surg.* 1999;67:933–6.
3. Narla LD, Newman B, Spottswood SS, Narla S, Kolli R. Inflammatory pseudotumor. *RadioGraphics.* 2003;33:719–29.
4. Chen CK, Jan CI, Tsai JS, Huang HC, Chen PR, Lin YS. Inflammatory myofibroblastic tumor of the lung – a case report. *J Cardiothorac Surg.* 2010;5:55.
5. Mendoza Y, Pastor C. Tumor miofibroblástico pulmonar: a propósito de un caso. Presented in X Congreso Virtual Hispanoamericano de Anatomía Patológica; 2009. Available from www.conganat.org/10congreso/trabajo.asp?1d_trabajo=1896&tipo=1
6. Corrin B. Pathology of the lungs. Churchill Livingstone; 2000. p. 587–90.
7. Martens J, Owen J, Shrago S, Milton J. Radiological case: pulmonary inflammatory pseudotumour. *Appl Radiol.* 2008;37(7).
8. Pinilla I, Herrero Y, Torres MI, Nistal N, Pardo M. Tumor inflamatório miofibroblástico pulmonar. *Radiologia.* 2007;49(1).

A. Araújo^{a,*}, W. Xiaogang^b, D. Tente^b, M. Figueiredo^a

^a Respiratory Department, CHAA, Guimarães, Portugal

^b Anatomy Department, CHVNG/E, Gaia, Portugal

* Corresponding author.

E-mail address: duartearaujodr@sapo.pt (A. Araújo).

<http://dx.doi.org/10.1016/j.rppnen.2015.06.004>