



Revista Portuguesa de Pneumologia

ISSN: 0873-2159

sppneumologia@mail.telepac.pt

Sociedade Portuguesa de Pneumologia
Portugal

Perini, S.; Martinez, D.; Montanari, C. C.; Fiori, C. Z.

Enhanced expression of melanoma progression markers in mouse model of sleep apnea

Revista Portuguesa de Pneumologia, vol. 22, núm. 4, julio-agosto, 2016, pp. 209-213

Sociedade Portuguesa de Pneumologia

Lisboa, Portugal

Available in: <http://www.redalyc.org/articulo.oa?id=169747616007>

- How to cite
- Complete issue
- More information about this article
- Journal's homepage in redalyc.org

redalyc.org

Scientific Information System

Network of Scientific Journals from Latin America, the Caribbean, Spain and Portugal

Non-profit academic project, developed under the open access initiative



ORIGINAL ARTICLE

Enhanced expression of melanoma progression markers in mouse model of sleep apnea



CrossMark

S. Perini^a, D. Martinez^{a,b,c}, C.C. Montanari^{a,b,*}, C.Z. Fiori^{b,c}

^a Graduate Program in Medical Sciences, Universidade Federal do Rio Grande do Sul (UFRGS), RS, Brazil

^b Cardiology Unit, Hospital de Clínicas de Porto Alegre (HCPA), RS, Brazil

^c Graduate Program in Cardiology and Cardiovascular Sciences, UFRGS, RS, Brazil

Received 9 September 2015; accepted 10 November 2015

Available online 6 January 2016

KEYWORDS

Apnea;
Melanoma;
Biological markers

Abstract

Introduction: Obstructive sleep apnea has been associated with higher cancer incidence and mortality. Increased melanoma aggressivity was reported in obstructive sleep apnea patients. Mice exposed to intermittent hypoxia (IH) mimicking sleep apnea show enhanced melanoma growth. Markers of melanoma progression have not been investigated in this model.

Objective: The present study examined whether IH affects markers of melanoma tumor progression.

Methods: Mice were exposed to isocapnic IH to a nadir of 8% oxygen fraction for 14 days. One million B16F10 melanoma cells were injected subcutaneously. Immunohistochemistry staining for Ki-67, PCNA, S100-beta, HMB-45, Melan-A, TGF-beta, Caspase-1, and HIF-1alpha were quantified using Photoshop.

Results: Percentage of positive area stained was higher in IH than sham IH group for Caspase-1, Ki-67, PCNA, and Melan-A. The greater expression of several markers of tumor aggressiveness, including markers of ribosomal RNA transcription (Ki-67) and of DNA synthesis (PCNA), in mice exposed to isocapnic IH than in controls provide molecular evidence for a apnea–cancer relationship.

Conclusions: These findings have potential repercussions in the understanding of differences in clinical course of tumors in obstructive sleep apnea patients. Further investigation is necessary to confirm mechanisms of these descriptive results.

© 2015 Sociedade Portuguesa de Pneumologia. Published by Elsevier España, S.L.U. This is an open access article under the CC BY-NC-ND license (<http://creativecommons.org/licenses/by-nc-nd/4.0/>).

Introduction

Epidemiological data connects obstructive sleep apnea (OSA) with cancer mortality and incidence^{1–4} as well as with melanoma aggressivity.⁵ Intermittent hypoxia (IH), a

* Corresponding author.

E-mail address: carolmontanari@gmail.com (C.C. Montanari).

feature of OSA,⁶ is used as a model to investigate outcomes of this disease.⁷ Exposure to 6 h of one episode of hypoxia per minute to an oxygen nadir of 5% augments melanoma growth⁸ and metastasis in mice.⁹ In this model, both obesity and IH affect melanoma growth, with non-addictive effect.^{10,11}

Several proteins are altered specifically in melanoma and have prognostic value. S100 calcium binding protein B (S100- β) is a prognostic marker for melanoma stage, disease recurrence, and low overall patient survival¹² Augmented expression of proliferation marker Ki-67 indicates increased ribosomal RNA transcription.¹³ Greater expression of proliferating cell nuclear antigen (PCNA) in the cell nucleus indicates greater DNA synthesis. The presence of hypoxia-inducible factor 1- α (HIF-1 α) suggests the exposure of the cell to hypoxia. The protein transforming growth factor beta (TGF- β) controls proliferation, differentiation, and other functions in cells. Caspase-1 induces cell apoptosis and is a marker of malignancy. Melan-A and human melanoma black 45 (HMB-45) are antigens markers of melanocytes, used to identify a tumor as a melanoma.¹⁴

The various stages of tumor formation and progression can be regulated by hypoxia.^{15–18} Knowledge, however, focusing specifically on IH simulating OSA and its molecular effects in melanoma aggressiveness is incipient.

The aim of the present study is to test the hypothesis that an animal model simulating OSA intensifies the expression of aggressiveness markers. In this investigation, mice were exposed to 14 days of isocapnic IH, similar to severe OSA.

Methods

Animals

Twelve 2-month-old male C57BL/6 mice, weighing between 25 and 30 g at the beginning of the study, were used in the study; six exposed to isocapnic IH and six controls exposed to sham IH. Except for the gas mixture, both groups of melanoma-injected mice were subjected to the same protocol. The animals were housed under temperatures ranging between 22.5 and 24.5 °C with a 12:12-h light-dark cycle and received ad libitum standard mice chow and water. The protocol was approved by the Committee on the Ethics of Animal Experiments of the *Hospital de Clínicas de Porto Alegre* (Permit Number: 09-483) and conducted in accordance with the Guide for the Care and Use of Laboratory Animals.¹⁹

Isocapnic intermittent hypoxia

The isocapnic IH system was described in detail before.^{20–22} In brief, for 14 days, 8 h per day, from 9 AM to 5 PM, in the lights on period, the animals were kept in the hypoxia system. During 30 s a mixture with 92% nitrogen and 8% CO₂ was released into the hypoxia chamber. A nadir of inspired oxygen fraction of $7 \pm 1\%$ and a peak of inspired carbon dioxide of $6 \pm 1\%$ were reached as confirmed by sensors inside the cage. Next, room air was insufflated during 30 s to restore normoxia. The exposure to isocapnic IH started on the same day as the injection of melanoma cells.

Melanoma cells

To induce melanoma in the mice, 1×10^6 B16F10 cells (ATCC-CRL-6475; American Type Culture Collection, Manassas, VA, USA) were used. The cells were suspended in 150 μ l of phosphate buffered saline and injected subcutaneously in the left hind limb of each mouse.

On the last day of the experiment, each mouse was removed from the IH system to be immediately anesthetized with ketamine (100 mg/kg) and xylazine (10 mg/kg) intraperitoneally. The animals were not weighed at this moment. After deep anesthesia was confirmed, the tumors were excised and fixed. After tumor excision the mice were euthanized in a CO₂ chamber and the organs were macroscopically examined for metastasis.

Hematoxylin-eosin and immunohistochemistry

The paraffin blocks of the tumor were sectioned in 5 μ m slices. Sections were mounted on glass slides, stained with hematoxylin-eosin, and the tumor diameters measured. The immunohistochemical staining was processed using primary monoclonal mouse antibodies against: (1) HIF-1 α (1:200 dilution; sc-53546), (2) TGF- β (1:200 dilution; sc-398), (3) S100- β (1:400 dilution; sc-28533), (4) Melan-A (1:200 dilution; sc-20032), (5) Caspase-1 (1:200 dilution; sc-56036) (all Santa Cruz Biotechnology Inc., Santa Cruz, CA, USA), (6) HMB-45 (1:100 dilution; HMB-45; Dako, Carpinteria, CA, USA), (7) Ki-67 (1:50 dilution; SP6; Cell Marque, Rocklin CA, USA), and (8) PCNA (1:200 dilution; 307901; BioLegend, San Diego, CA, USA).

The secondary antibody was PicTure™-MAX Polymer Detection kit, 87-8983 (Invitrogen, Camarillo, CA, USA), which reacts with mouse antibodies. The color was developed with a DAB Chromogen. Sections were counterstained with hematoxylin-Harris and rinsed with ammoniacal water to obtain a light blue color.

Three pictures of each slide at 400 \times were quantified for immunohistochemistry staining by Adobe Photoshop™. Two different readers, blind to the exposure groups performed the staining analyses. The readings were averaged. When two measurements disagreed by more than 5%, readings from a third observer were utilized instead of the one with greater disparity among the three.²³

Statistical analysis

Statistical analysis was performed using SPSS (SPSS, Chicago, IL). Medians and quartiles [25th–75th] were utilized to express grouped data. Mann–Whitney test was used to compare measurements of percentage of stained area. Results were considered significant when the probability of alpha error was <0.05.

Results

The median tumor diameter in the hypoxia group, was 9 mm [interquartile range (IQR): 6–11 mm], 50% larger than in the control group, 6 mm [IQR: 4–13 mm]. The difference, however, did not reach significance ($P=0.6$). No macroscopic

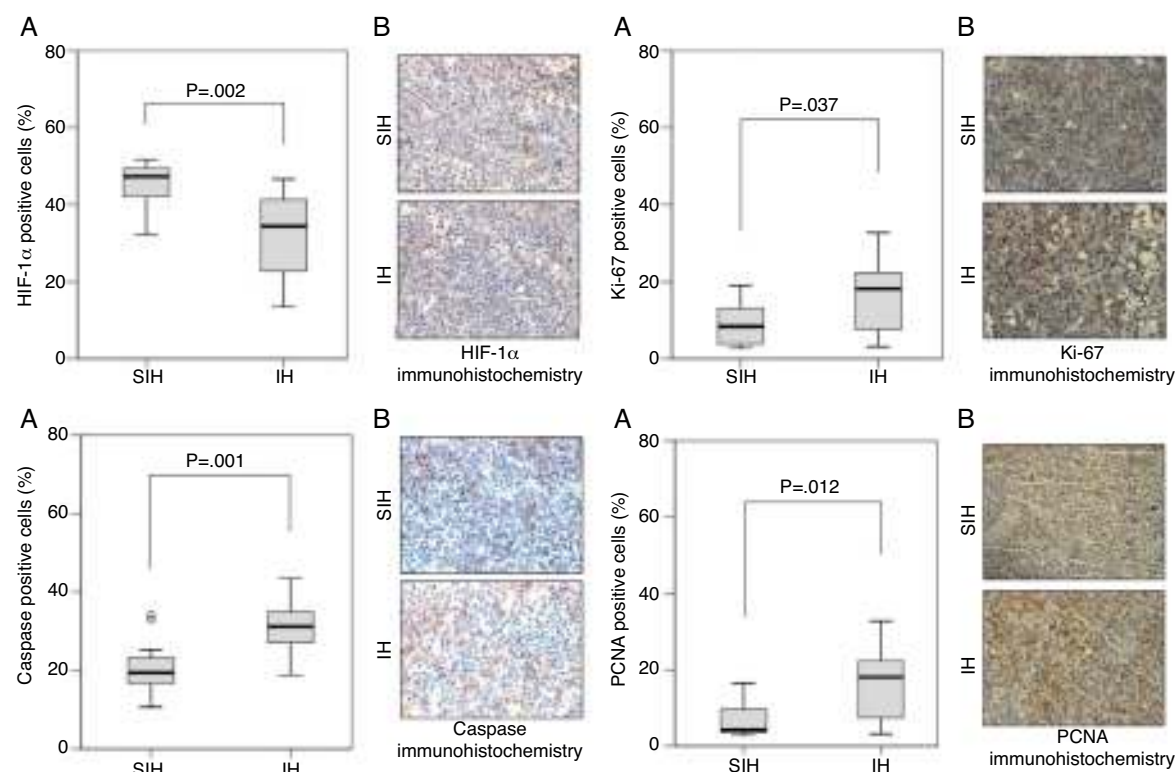

Figure 1 Percentage of positive area of HIF-1 α , Caspase-1, Ki-67, and PCNA. Box-plots of: (A) percentage of positive area; (B) reproduction of the immunohistochemistry slides in control (sham IH; SIH) and intermittent hypoxia (IH) groups.

evidence of metastases was observed in brain and lungs of mice.

Caspase-1, Ki-67, and PCNA were significantly different between hypoxia and control groups in terms of the percentage of positive area of the markers (Fig. 1). HIF-1 α and Melan-A had significant differences between hypoxia and control groups only in percentage of positive area; HMB-45, and TGF- β had not significant differences between hypoxia and control groups; S100- β had similar percentage of positive area in the hypoxia and control groups (Fig. 2).

Discussion

Our results indicate that an isocapnic IH model, mimicking OSA, increases the aggressiveness of melanoma. The tumors from the hypoxia group can be considered of higher grade than the ones from the control group. This is the first report of increased expression of Ki-67 and PCNA by IH. Besides supporting previous findings,^{7–10} the present results suggest a malignancy-enhancing effect of OSA.

The PCNA is a protein essential both for DNA replication and repair used as a proliferation marker. It participates as a DNA polymerase accessory in the synthesis of DNA during the S phase and interacts with cellular proteins involved in the regulation of cell cycle.^{24,25} Enhanced expression of PCNA is associated with increases in metastasis and with lower survival rates. In advanced gastric cancer,²⁶ proliferation indices, i.e., the percentage of cells dividing, above 50% as marked by either PCNA or Ki-67 are associated with a three times higher mortality at 40 months.

Ki-67, a nuclear and nucleolar protein linked to the proliferation of somatic cells, is expressed in phases G1, S, G2, and mitosis, but not in the G0 phase. This makes Ki-67 one of the most often utilized markers to determine the fraction of proliferating cells in various tumors. The expression of Ki-67 in melanocytic lesions has a role as diagnostic biomarker, and a marker of poor prognosis.²⁷ Anorectal melanoma patients with 40% or more of the nuclei positive for Ki-67 are all deceased in 40 months, while less than 40% of the patients with Ki-67 scores below this threshold died in the same period. No patient with more than 80% of PCNA positive nuclei survived more than 30 months while about 60% of the patients with lower PCNA scores were alive at this time point.²⁸

In the present study, the tumor size of the hypoxia group, despite being 50% larger than that of the control group, is non-significantly different. Previous reports^{7–10} utilized longer duration of exposure and IH with a lower inspired oxygen nadir than the present experiment. Since the tumor growth is exponential, it might have been possible to reach a significant difference in size by allowing a few more days of exposure. Although all animals were injected with the same number of cells, each tumor may derive from implants of different sizes, increasing the variability of this measurement. Additionally, unexpected cell lysis during injection could have triggered inflammatory/immune responses that would alter tumor growth, increasing the unevenness of tumor size.

No metastases were observed in our study after 14 days, agreeing with the literature on this subject. Under IH, Almendros et al.⁹ have observed spontaneous lung

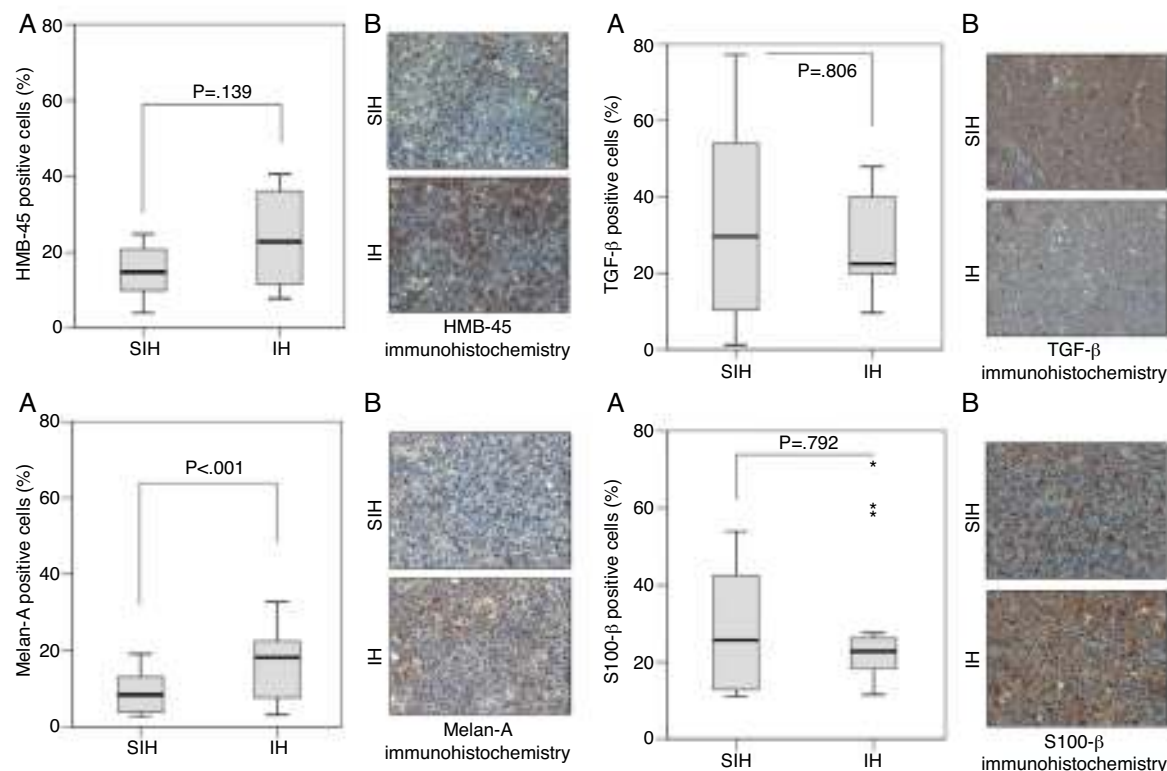

Figure 2 Percentage of positive area of HMB-45, Melan-A, TGF-β, and S100-β. Box-plots of: (A) percentage of positive area; (B) reproduction of the immunohistochemistry slides in control (sham IH; SIH) and intermittent hypoxia (IH) groups.

metastases after 30 days of the tumor cells injection. In their study, 13 out of 18 mice under IH survived until day 30. The veterinarian in charge of our animals considered that prolonging the study beyond 14 days would cause unnecessary suffering to the mice. The model used by them, with tumor cells being injected in a tail vein proved to be a suitable way to obtain metastasis in 21 days, before tumor growth causes death and distress to the experimental animals.

Melanoma showed to be an appropriate cancer model to test the hypothesis of hypoxia affecting cancer aggressiveness. More than 430 hypoxia-responsive genes have been identified in the B16F10 murine melanoma cell line, *in vitro*.²⁹

The finding of HIF-1α expression being lower under IH is an unexpected finding. In presence of hypoxia, ubiquitination of HIF-1α is reduced, allowing the protein to accumulate.³⁰ IH, however, occurring during 8 h per day, is a much more complex phenomenon than constant hypoxia. In apnea-like IH the tissues undergo hypoxic episodes of short duration. In our model, hypoxia totals 4 h, i.e., 480 cycles with 30 s of declining P_O₂. The rest of the day, for around 16 h per day out of the hypoxic chamber plus 4 h of room air breathing at each 30-s recovery period, the cells are in their usual normoxic conditions. This permits full recovery of HIF-1α levels from the regulating processes that would increase its expression. A model of IH alternating 1 h of 1% oxygen with 30 min of 20% oxygen promotes angiogenesis.¹⁶ It is possible to speculate that the IH promoted formation of extra blood vessels, enhancing oxygen supply to tumor cells.

Greater positive area of Melan-A staining in the IH group may indicate a greater expression of melanocytic proteins.³¹ This is indicative of melanocytic proliferation but not necessarily of greater malignancy.

One limitation of the present study is the lack of power to accept the negative results. At the time the experiments were carried out no evidence of a cancer-IH relation existed. The ethics committee insisted on a small number of animals in this first exploratory phase. The positive findings, however, based in immunohistochemistry are solid enough to originate future research. An ideal project should include genetic and pharmacological interventions that would allow understanding of the mechanisms activated by the IH. The investigation of mechanisms, however, is outside the scope of the search for melanoma markers that might be affected in OSA.

The enhanced expression of markers of tumor aggressiveness under IH may suggest a molecular basis for the apnea-cancer relationship. Additional investigation of the molecular mechanisms triggered by IH that are relevant to malignancy is warranted by these results.

Ethical responsibilities

Protection of human and animal subjects. The authors declare that the procedures followed were in accordance with the regulations of the relevant clinical research ethics committee and with those of the Code of Ethics of the World Medical Association (Declaration of Helsinki).

Confidentiality of data. The authors declare that no patient data appear in this article.

Right to privacy and informed consent. The authors declare that no patient data appear in this article.

Conflicts of interest

The authors have no conflicts of interest to declare.

Acknowledgements

This study was supported by the Research Incentive Fund of the *Hospital de Clínicas de Porto Alegre* (FIPE – HCPA), Porto Alegre, Brazil. We are indebted to the pathologists Drs. Dennis Baroni and Maria Isabel Edelweiss assistance in the tumor assessment.

References

- Nieto FJ, Peppard PE, Young T, Finn L, Hla KM, Farré R. Sleep-disordered breathing and cancer mortality: results from the Wisconsin Sleep Cohort Study. *Am J Respir Crit Care Med*. 2012;186:190–4.
- Campos-Rodriguez F, Martinez-Garcia MA, Martinez M, Duran-Cantolla J, Peña Mde L, Masdeu MJ, et al., Spanish Sleep Network. Association between obstructive sleep apnea and cancer incidence in a large multicenter Spanish cohort. *Am J Respir Crit Care Med*. 2013;187:99–105.
- Marshall NS, Wong KK, Cullen SR, Knudman MW, Grunstein RR. Sleep apnea and 20-year follow-up for all-cause mortality, stroke, and cancer incidence and mortality in the busselton health study cohort. *J Clin Sleep Med*. 2014;10(4):355–62.
- Kendzerska T, Leung RS, Hawker G, Tomlinson G, Gershon AS. Obstructive sleep apnea and the prevalence and incidence of cancer. *CMAJ*. 2014;186(13):985–92.
- Martínez-García MÁ, Martorell-Calatayud A, Nagore E, Valero I, Selma MJ, Chiner E, et al. Association between sleep disordered breathing and aggressiveness markers of malignant cutaneous melanoma. *Eur Respir J*. 2014;43(6):1661–8.
- Dempsey JA, Veasey SC, Morgan BJ, O'Donnell CP. Pathophysiology of sleep apnea. *Physiol Rev*. 2010;90:47–112.
- Almendros I, Farré R, Planas AM, Torres M, Bonsignore MR, Navajas D, et al. Tissue oxygenation in brain, muscle, and fat in a rat model of sleep apnea: differential effect of obstructive apneas and intermittent hypoxia. *Sleep*. 2011;34:1127–33.
- Almendros I, Montserrat JM, Ramírez J, Torres M, Duran-Cantolla J, Navajas D, et al. Intermittent hypoxia enhances cancer progression in a mouse model of sleep apnoea. *Eur Respir J*. 2012;39:215–7.
- Almendros I, Montserrat JM, Torres M, Dalmases M, Cabañas ML, Campos-Rodríguez F, et al. Intermittent hypoxia increases melanoma metastasis to the lung in a mouse model of sleep apnea. *Respir Physiol Neurobiol*. 2013;186:303–7.
- Almendros I, Montserrat JM, Torres M, Bonsignore MR, Chimenti L, Navajas D, et al. Obesity and intermittent hypoxia increase tumor growth in a mouse model of sleep apnea. *Sleep Med*. 2012;13:1254–60.
- Almendros I, Wang Y, Becker L, Lennon FE, Zheng J, Coats BR, et al. Intermittent hypoxia-induced changes in tumor-associated macrophages and tumor malignancy in a mouse model of sleep apnea. *Am J Respir Crit Care Med*. 2014;189(5):593–601.
- Sviatova V, Tani E, Kleina R, Sperga M, Skoog L. Immunohistochemical analysis of the S100A1, S100B CD44 and Bcl-2 antigens and the rate of cell proliferation assessed by Ki-67 antibody in benign and malignant melanocytic tumours. *Melanoma Res*. 2010;20(2):118–25.
- Bullwinkel J, Baron-Lühr B, Lüdemann A, Wohlenberg C, Gerdes J, Scholzen T. Ki-67 protein is associated with ribosomal RNA transcription in quiescent and proliferating cells. *J Cell Physiol*. 2006;206(3):624–35.
- Ordóñez NG. Value of melanocytic-associated immunohistochemical markers in the diagnosis of malignant melanoma: a review and update. *Hum Pathol*. 2014;45(2):191–205.
- Toffoli S, Michiels C. Intermittent hypoxia is a key regulator of cancer cell and endothelial cell interplay in tumours. *FEBS J*. 2008;275:2991–3002.
- Toffoli S, Roegiers A, Feron O, Van Steenbrugge M, Ninane N, Raes M, et al. Intermittent hypoxia is an angiogenic inducer for endothelial cells: role of HIF-1. *Angiogenesis*. 2009;12:47–67.
- Rankin EB, Giaccia AJ. The role of hypoxia-inducible factors in tumorigenesis. *Cell Death Differ*. 2008;15:678–85.
- Rofstad EK, Gaustad JV, Egeland TA, Mathiesen B, Galappathi K. Tumors exposed to acute cyclic hypoxic stress show enhanced angiogenesis, perfusion and metastatic dissemination. *Int J Cancer*. 2010;127:1535–46.
- National Research Council (US) Committee for the Update of the Guide for the Care and Use of Laboratory Animals. Guide for the Care and Use of Laboratory Animals. 8th ed. Washington, DC: National Academies Press (US); 2011.
- Martínez D, Fiori CZ, Baronio D, Carissimi A, Kaminski RS, Kim LJ, et al. Brown adipose tissue: is it affected by intermittent hypoxia? *Lipids Health Dis*. 2010;9:121.
- Baronio D, Martínez D, Fiori CZ, Bambini-Junior V, Forgiarini LF, Pase da Rosa D, et al. Altered aquaporins in the brains of mice submitted to intermittent hypoxia model of sleep apnea. *Respir Physiol Neurobiol*. 2013;185:217–21.
- Fiori CZ, Martínez D, Baronio D, da Rosa DP, Kretzmann NA, Forgiarini LF, et al. Downregulation of uncoupling protein-1 mRNA expression and hypoadiponectinemia in a mouse model of sleep apnea. *Sleep Breath*. 2014;18(3):541–8.
- Lehr HA, Mankoff DA, Corwin D, Santeusano G, Gown AM. Application of photoshop-based image analysis to quantification of hormone receptor expression in breast cancer. *J Histochem Cytochem*. 1997;45:1559–65.
- Moldovan GL, Pfander B, Jentsch S. PCNA, the maestro of the replication fork. *Cell*. 2007;129(4):665–79.
- Gould Rothberg BE, Bracken MB, Rimm DL. Tissue biomarkers for prognosis in cutaneous melanoma: a systematic review and meta-analysis. *J Natl Cancer Inst*. 2009;101(7):452–74.
- Czyżewska J, Guzińska-Ustymowicz K, Pryczynicz A, Kemona A, Bandurski R. Immunohistochemical evaluation of Ki-67 PCNA and MCM2 proteins proliferation index (PI) in advanced gastric cancer. *Folia Histochem Cytobiol*. 2009;47(2):289–96.
- Søland TM, Brusevold IJ. Prognostic molecular markers in cancer – quo vadis? *Histopathology*. 2013;63(3):297–308.
- Ben-Izhak O, Bar-Chana M, Sussman L, Dobiner V, Sandbank J, Cagnano M, et al. Ki67 antigen and PCNA proliferation markers predict survival in anorectal malignant melanoma. *Histopathology*. 2002;41(6):519–25.
- Olbryt M, Habryka A, Tyszkiewicz T, Rusin A, Cichoń T, Jarząb M, et al. Melanoma-associated genes, MXI1, FN1, and NME1, are hypoxia responsive in murine and human melanoma cells. *Melanoma Res*. 2011;21:417–25.
- Altun M, Zhao B, Velasco K, Liu H, Hassink G, Paschke J, et al. Ubiquitin-specific protease 19 (USP19) regulates hypoxia-inducible factor 1 α (HIF-1 α) during hypoxia. *J Biol Chem*. 2012;287(3):1962–9.
- Chen YT, Stockert E, Jungbluth A, Tsang S, Coplan KA, Scanlan MJ, et al. Serological analysis of Melan-A(MART-1), a melanocyte-specific protein homogeneously expressed in human melanomas. *Proc Natl Acad Sci U S A*. 1996;93(12):5915–9.