



Revista Portuguesa de Pneumologia

ISSN: 0873-2159

sppneumologia@mail.telepac.pt

Sociedade Portuguesa de Pneumologia
Portugal

Sasso, A.A.D.; Zanetti, G.; Souza, C.A.; Escuissato, D.L.; Irion, K.L.; Guimarães, M.D.;
Soares Souza Jr, A.; Penha, D.; Marchiori, E.
High resolution computed tomography of the chest in the evaluation of patients with Birt---
Hogg---Dubé syndrome
Revista Portuguesa de Pneumologia, vol. 23, núm. 3, mayo-junio, 2017, pp. 162-164
Sociedade Portuguesa de Pneumologia
Lisboa, Portugal

Available in: <http://www.redalyc.org/articulo.oa?id=169750820009>

- How to cite
- Complete issue
- More information about this article
- Journal's homepage in redalyc.org

redalyc.org

Scientific Information System

Network of Scientific Journals from Latin America, the Caribbean, Spain and Portugal

Non-profit academic project, developed under the open access initiative

High resolution computed tomography of the chest in the evaluation of patients with Birt–Hogg–Dubé syndrome



To the Editor,

Birt–Hogg–Dubé syndrome (BHDS) is a rare autosomal dominant hereditary disease characterized by the development of cutaneous lesions, renal tumors and pulmonary cysts.^{1,2} The genetic defect responsible for BHDS was mapped to a gene located on chromosome 17p11.2, which encodes a tumor suppressor protein, folliculin.^{1,4} Pulmonary cysts were described in the majority of patients with BHDS.^{1,3,4} The cutaneous findings classically described consist of the triad of hamartomas of the hair follicles (fibrofolliculomas), trichodyscomas, and skin polyps or soft fibroids (acrochordons). Renal tumors, when present, are often multiple and bilateral.^{3,6} BHDS is probably underdiagnosed, due to the great variability in its clinical presentation. Although several studies have shown an increased prevalence of pulmonary cysts and spontaneous pneumothorax in patients with BHDS there are few published studies exploring the tomographical aspects. The purpose of our study was to review the high resolution computed tomography scans (HRCT) of 9 patients with BHDS, analyze the most frequent tomographic patterns and their distribution in the pulmonary parenchyma, and discuss the morphological characteristics of lung cystic lesions.

We retrospectively reviewed the clinical records and chest HRCT scans of 9 patients with BHDS, six female and three males, with ages ranging from 22 to 66 years (mean of 45.6 years), randomly collected in different institutions located in three countries (Brazil, Canada and England). The diagnosis was confirmed by the association of clinical, radiological and genetic data, based on the current criteria for BHDS.⁵ The main diagnostic findings were presented in Table 1. The HRCT scans were independently reviewed by two observers and the discordant results were resolved by consensus.

Multiple skin lesions suggestive of fibrofolliculomas were reported in four patients. Most of the lesions were described as whitish papules on the face, neck or thoracic region, and histopathological confirmation was achieved by biopsy. Two patients had a history of renal cell carcinoma, one of them with associated oncocyctic cells, tumors typically found in BHDS.^{2,3} Two patients performed genetic tests that confirmed the presence of mutations in the folliculin gene, characteristics of BHDS, in addition to the presence of cysts, with no cutaneous or renal lesions or diagnosis of the syndrome in first-degree relatives. Six patients had relatives diagnosed with BHDS. In the case of families with cystic disease, pneumothorax or renal tumor as isolated findings, definitive diagnosis of BHDS should be performed by detecting mutation of the folliculin gene.

In our study chest pain was described in three patients and was related to spontaneous pneumothorax. History of spontaneous pneumothorax was present in five cases (Fig. 1). The majority of patients with BHDS and pulmonary cysts are asymptomatic. Spontaneous pneumothorax may be the only manifestation of the syndrome and although a single episode of pneumothorax may occur in these patients,

Table 1 Main diagnostic findings.

Case, gender, age	Diagnostic findings
1. M, 54	MC, family history, fibrofolliculomas, pneumothorax
2. F, 33	MC, family history, pneumothorax
3. M, 66	MC, fibrofolliculomas, renal tumor
4. F, 26	MC, positive genetic tests
5. M, 44	MC, family history, renal tumor, pneumothorax
6. F, 66	MC, family history, fibrofolliculomas
7. F, 48	MC, family history, renal mixed cancer, pneumothorax
8. F, 51	MC, family history, fibrofolliculomas
9. F, 22	MC, positive genetic tests, pneumothorax

MC, multiple cysts; M, male; F, female.

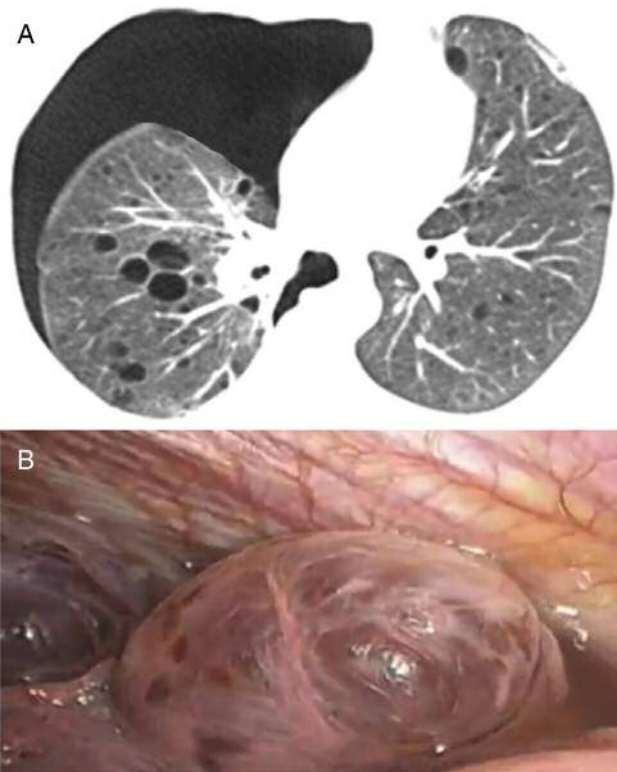

Figure 1 High resolution computed tomography of the thorax, axial scan at the level of the lower lobes (A) showing right pneumothorax, in addition to several cysts in the pulmonary parenchyma. Videothoracoscopy (B) evidenced the presence of subpleural cysts.

recurrence has been reported in about 80% of cases.^{2,4} Although diffuse pulmonary cysts are a very frequent HRCT finding in individuals with BHDS, few studies focused on their HRCT presentation.^{6,7} Multiple bilateral pulmonary

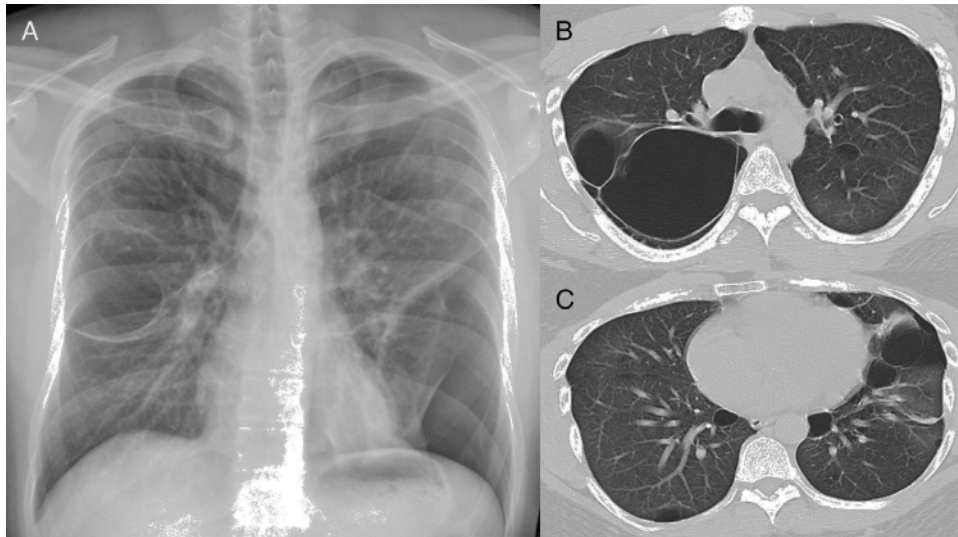

Figure 2 In A, chest X-ray in postero-anterior incidence shows a round hypertransparent area in the middle third of the right lung and left pneumothorax, besides parenchymal bands in the middle third of the left lung. In B and C, high resolution computed tomography of the thorax with axial sections at the level of the bronchial bifurcation (B) and the lower lobes of the lungs (C), performed days after the pneumothorax drainage, showing pulmonary cysts and small left residual pneumothorax (arrows).

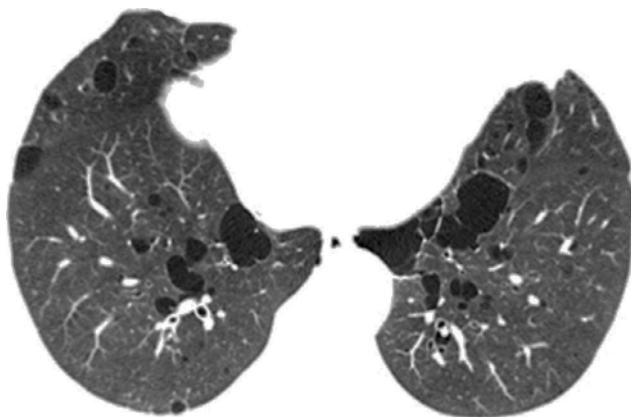

Figure 3 High resolution computed tomography of the thorax, axial scan at the level of the lower lobes showing multiple lung cysts of thin walls and varied sizes, presenting oval and irregular shapes.

cysts were identified in all of our cases (Figs. 2 and 3). The cysts varied in number, size and shape among patients in the series, and in size and shape in each case. The lung parenchyma adjacent to the cysts did not present changes. There was predominance of cysts in the inferior zone in seven cases, no distribution preference was observed in one case, and there was superior zone prevalence also in another case. In the literature, cysts also present bilaterally, usually located in the lower lung regions.^{6,7} Regarding size, pulmonary cysts were classified as small (<1 cm), medium (1–2 cm) and large (>2 cm). Six patients presented all three types, two patients had small and medium cysts and one patient had only one small and one large cyst. Four patients presented irregular cysts with internal septa as loculated or multiloculated cystic lesions (Fig. 4). The wall of the cysts was thin, less than

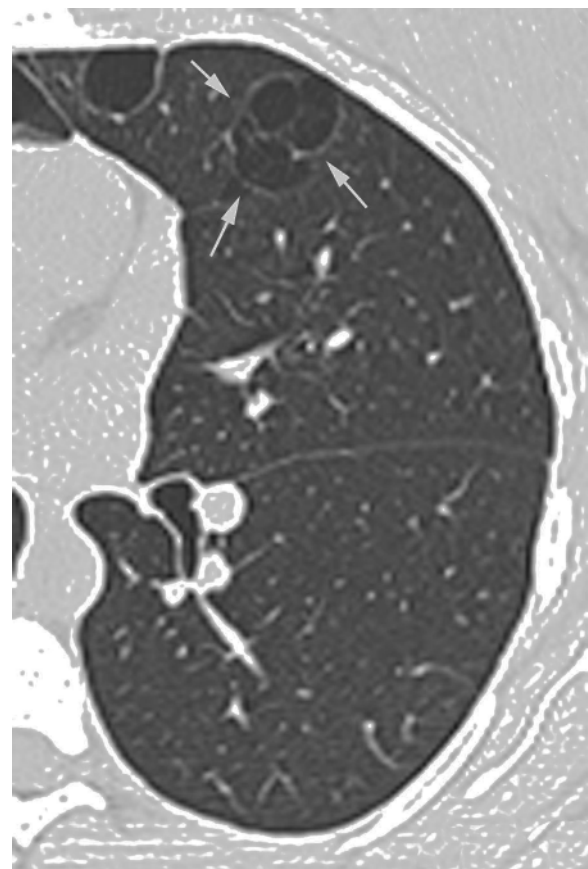

Figure 4 High resolution computed tomography of the thorax, axial scan at the level of the lower left lung, showing pulmonary cysts in the lingula, one of them with septations in the interior, assuming multiloculated appearance (arrows).

or equal to 2 mm in eight patients. The pattern of large cysts, particularly located in the lower portions of the lungs, with a multiseptated and lobulated appearance, was previously described in the literature.⁷ Among cystic lung diseases, lymphangioleiomyomatosis was the greatest challenge in the differential diagnosis of BHDS, especially when associated with tuberous sclerosis complex.^{1,6}

Our study presented some limitations, in that it was retrospective and patients were examined with a variety of tomographic techniques due to the different institutions involved in the study. Despite these limitations, we believe that this variation did not significantly impact on the results of the study. In conclusion, pulmonary cysts in imaging studies may be the initial finding in patients with BHDS and the careful analysis of its characteristics may suggest the presence of BHDS, highlighting the role of CT in early diagnosis. Knowledge about symptoms of BHDS by pulmonologists and radiologists is fundamental in patient care, as it leads to the early detection and management of complications, particularly renal malignancy.

Conflict of interest

The authors have no conflicts of interest to declare.

References

1. Gupta N, Seyama K, McCormack FX. Pulmonary manifestations of Birt-Hogg-Dubé syndrome. *Fam Cancer*. 2013;12:387–96.
2. Dal Sasso AA, Belém LC, Zanetti G, Souza CA, Escuissato DL, Irion KL, et al. Birt-Hogg-Dubé syndrome. State-of-the-art review with emphasis on pulmonary involvement. *Respir Med*. 2015;109:289–96.
3. Agarwal PP, Gross BH, Holloway BJ, Seely J, Stark P, Kazerooni EA. Thoracic CT findings in Birt-Hogg-Dubé syndrome. *AJR Am J Roentgenol*. 2011;196:349–52.
4. Toro JR, Pautler SE, Stewart L, Glenn GM, Weinreich M, Toure O, et al. Lung cysts, spontaneous pneumothorax, and genetic

- associations in 89 families with Birt-Hogg-Dubé syndrome. *Am J Respir Crit Care Med*. 2007;175:1044–53.
5. Menko FH, van Steensel MA, Giraud S, Friis-Hansen L, Richard S, Ungari S, et al. Birt-Hogg-Dubé syndrome: diagnosis and management. *Lancet Oncol*. 2009;10:1199–206.
 6. Tobino K, Gunji Y, Kurihara M, Kunogi M, Koike K, Tomiyama N, et al. Characteristics of pulmonary cysts in Birt-Hogg-Dubé syndrome: thin-section CT findings of the chest in 12 patients. *Eur J Radiol*. 2011;77:403–9.
 7. Tobino K, Hirai T, Johkoh T, Kurihara M, Fujimoto K, Tomiyama N, et al. Differentiation between Birt-Hogg-Dubé syndrome and lymphangioleiomyomatosis: quantitative analysis of pulmonary cysts on computed tomography of the chest in 66 females. *Eur J Radiol*. 2012;81:1340–6.

A.A.D. Sasso^a, G. Zanetti^a, C.A. Souza^b, D.L. Escuissato^c, K.L. Irion^{d,e}, M.D. Guimarães^f, A. Soares Souza Jr^g, D. Penha^g, E. Marchiori^{a,*}

^a Federal University of Rio de Janeiro, Rio de Janeiro, Brazil

^b The Ottawa Hospital, University of Ottawa, Ottawa, Ontario, Canada

^c Federal University of Paraná, Curitiba, Brazil

^d Liverpool Heart and Chest Hospital, Liverpool, United Kingdom

^e Royal Liverpool University Hospital NHS Trusts., Liverpool, United Kingdom

^f A.C. Camargo Cancer Center, São Paulo, Brazil

^g Faculdade de Medicina de São José do Rio Preto, São Paulo, Brazil

*Corresponding author.

E-mail address: edmarchiori@gmail.com (E. Marchiori).

<http://dx.doi.org/10.1016/j.rppnen.2017.02.003>
2173-5115/

© 2017 Sociedade Portuguesa de Pneumologia. Published by Elsevier España, S.L.U. This is an open access article under the CC BY-NC-ND license (<http://creativecommons.org/licenses/by-nc-nd/4.0/>).

Pulmonary placental transmogrification: The last 16 years in a reference centre



Dear Editor,

Pulmonary placental transmogrification (PPT) is an extremely rare benign lesion of the lung, first described by McChesney in 1979.¹ Histopathologically it resembles immature placental tissue, although it does not bear any biological and biochemical properties of a placenta.² This condition has been described in patients with emphysema associated with cigarette smoking, congenital bullous emphysema and hamartomas of the lung.³

We present this retrospective study of all cases of pulmonary hamartoma (103) and bullous emphysema (410) diagnosed in our Pathology Department of the *Centro Hospitalar Lisboa Norte, EPE* between 01/01/2000 and

31/12/2015 (a Portuguese reference medical centre with a long-standing tradition of cardio-thoracic surgery). Histologic slides of all these cases were retrospectively reviewed for the presence of villus-like papillary projections and/or placenta-like structures. Placental transmogrification was identified in 3 of 513 cases (0.58%): one case (1/103, 0.97%) with clinical information of hamartoma and two of emphysema (2/410, 0.49%). The features of these cases are summarized in [Table 1](#).

Conducting a review of the medical literature, we have found only 30 cases since the first description of PPT. The age of presentation is between 24 and 72 years with a clear male predominance.

From a clinical point of view, placental transmogrification may cause nonspecific symptoms such as dyspnoea and/or pneumothorax, as with two of our patients.

Radiologically, PPT can appear as a large bullous emphysema lesion and rarely as a solitary pulmonary lung nodule, such as hamartoma. In our study, we present both; two cases