



Revista Brasileira de Ciência Avícola

ISSN: 1516-635X

revista@facta.org.br

Fundação APINCO de Ciência e Tecnologia
Avícolas
Brasil

Freitas, FLC; Almeida, KS; Machado, RZ; Machado, CR
Lipid and glucose metabolism of broilers (*Gallus gallus domesticus*) experimentally infected with
Eimeria acervulina Tyzzer, 1929 oocysts
Revista Brasileira de Ciência Avícola, vol. 10, núm. 3, julio-septiembre, 2008, pp. 157-162
Fundação APINCO de Ciência e Tecnologia Avícolas
Campinas, SP, Brasil

Available in: <http://www.redalyc.org/articulo.oa?id=179713993004>

- How to cite
- Complete issue
- More information about this article
- Journal's homepage in redalyc.org

redalyc.org

Scientific Information System
Network of Scientific Journals from Latin America, the Caribbean, Spain and Portugal
Non-profit academic project, developed under the open access initiative



Lipid and Glucose Metabolism of Broilers (*Gallus gallus domesticus*) Experimentally Infected with *Eimeria acervulina* Tyzzer, 1929 Oocysts

■ Author(s)

Freitas FLC¹
Almeida KS²
Machado RZ¹
Machado CR³

¹ Departamento de Patologia Animal da Universidade Estadual Paulista (UNESP), Campus de Jaboticabal-SP, São Paulo, Brazil.

² Escola de Medicina Veterinária e Zootecnia da Universidade Federal do Tocantins (EMVZ - UFT), Campus de Araguaína, Tocantins, Brazil.

³ Department of Animal Morphology and Physiology (UNESP), Campus de Jaboticabal-SP, São Paulo, Brazil.

■ Mail Address

Fagner LC Freitas
Departamento de Patologia Animal
Via de acesso Prof. Paulo Donato Castellane,
s/n
14.884-900. Jaboticabal, SP, Brazil.
Fone (fax): (16) 3209-2646

E-mail: fagner@fcav.unesp.br

■ Keywords

Broilers, *Eimeria acervulina*, Fatty acids, glucose, total cholesterol, triglycerides.

Study funded by Fundação de Amparo a Pesquisa do Estado de São Paulo

ABSTRACT

Lipid and glucose metabolism of 76 ten-day-old Cobb male broilers, experimentally infected with *Eimeria acervulina*, was studied for 30 days. Birds were distributed in 2 groups: one infected with 1×10^6 *E. acervulina* sporulated oocysts, and the other inoculated with distilled water. Pathological and biochemical liver changes were assessed, as well as plasma glucose concentrations and total cholesterol, HDL, LDL, VLDL, fatty-acid, and triglyceride levels in the serum. The infected broilers presented hypoglycemia associated with a reduction in liver glycogen. In addition, these birds developed fatty liver, and there were changes in all lipid classes in the serum. Lipid and glucose metabolism was dramatically changed in broilers experimentally infected with 1×10^6 *E. acervulina* oocysts.

INTRODUCTION

Eimeriosis is a severe animal health problem, considering its high incidence and the several organic changes it may cause. Kessler *et al.* (1979) asserted that this disease hinders poultry production development, as it is easily transmissible, and expensive to control. The growing meat demand in the international and domestic markets promoted an increase in drug and vaccine consumption in poultry farms with the aim of reducing mortality. However, the misuse of anticoccidial drugs, associated with health management failures, contributed to the emergence of resistant strains, resulting in the permanence of this parasite in the farms.

Among the *Eimeria* species that parasite broilers, *Eimeria acervulina* is noteworthy as it affects the intestinal absorption of nutrients required for broiler growth and metabolism (Allen, 1988; Bensadoun and Rothfeld, 1972). The lesions caused by this parasite disturb nutrient absorption, triggering several changes in carbohydrate, lipid, protein, and macro- and trace mineral metabolism (Witlock and Ruff, 1977). Both the mechanisms involved in these changes and the time they occur after infection are not fully elucidated.

In Brazil, there are no published studies on metabolic changes of broilers infected with *E. acervulina*, and studies carried out abroad and in previous decades used slow-growing broilers, which makes their results difficult to extrapolate to modern, fast-growing broiler genetic lines.

The present study aimed at evaluating lipid and glucose metabolism of broilers experimentally infected with *E. acervulina* oocysts.

MATERIAL AND METHODS

In this experiment, 76 ten-day-old male Cobb broilers, derived from the hatchery of the company Frango Sertanejo S.A, located in Guapiaçú,



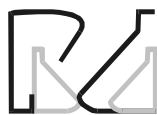

São Paulo, Brazil, were used. Birds were group based on body weight, and randomly distributed in two experimental groups. Group A birds were inoculated with 1mL of a solution containing 1×10^6 *E. acervulina* sporulated oocysts, and group C birds were used as controls, and were inoculated with 1mL distilled water. Each group consisted of 38 birds. The inoculating dose was based on the anticoccidial drug assessment guide written by Woldsworth *et al.* (2004). Birds were manually restrained and orally inoculated with the aid of an automatic pipette.

Each group was housed in 1m long x 2m wide x 1,5m high metal cages with iron mesh floors. Trough feeders and drinkers, containing balanced feed with no anticoccidial drugs and clean water, respectively, were cleaned and disinfected every 12h in order to prevent infection. A two-phase feeding regime, using a corn and soybean meal feed, was adopted: starter (1 to 21 days of age) and grower (22 to 30 days of age). Feeds were formulated according to standards established by the NRC (1998), and fed *ad libitum*.

Blood was collected, with no previous fasting, directly from the heart using disposable syringes and needles. One ml of blood was placed in sterile test tubes containing ethylenediaminetetraacetic acid sodium fluoride (EDTA - fluoride), and 4ml in sterile test tubes with no anti-clotting agents to obtain plasma and serum, respectively, after centrifugation. The test tubes were submitted to the Research Lab of the Clinical Department of the School of Agriculture and Veterinary Sciences of Universidade Estadual Paulista, Jaboticabal campus, for biochemical analysis. Plasma glucose was determined by enzymatic test (Hexokinase - Labtest Sistemas de Diagnósticos Ltda - Belo Horizonte/MG) carried out immediately after collection. Serum lipids were measured as follows: lipoprotein triacylglycerols were quantified using the method proposed by Nagele *et al.* (1984); total cholesterol was quantified according to the method proposed by Alain *et al.* (1974) and modified by Good *et al.* (1966); and HDL cholesterol using commercial kits (Labtest Sistemas de Diagnósticos Ltda - Belo Horizonte/MG). LDL cholesterol was calculated according to the formula: $LDL = \text{total cholesterol} - HDL - VLDL$. Free fatty acids were measured by the method of Stuart (1986) using a commercial kit (Wako Chemicals NEFA Company, Code 994 - 75409E, Germany). Total liver lipids were gravimetrically determined after extraction with chloroform-methanol (2:1, v/v) as described by Bligh & Dyer (1959). Liver glycogen was measured using the technique described by Carrol *et al.* (1956).

Glucose, total cholesterol, HDL, LDL, and VLDL cholesterol, and triacylglycerols were measured in the periods of 0 to 15, 20, 25, and 30 dpi (days post-infection); fatty acid levels were obtained in the periods of 0 to 10, 15, 20, 25, and 30 dpi; liver glycogen and total lipids were determined in the periods of 0 to 15, 20, and 30 dpi. In order to check these measurements, blood samples were collected from two birds per group. Birds were sacrificed by neck dislocation, and their livers were removed for chemical and pathological analyses. For histopathology, liver samples were placed in buffered formalin at 10%, and later embedded in paraffin, cut in a microtome, placed in slides, and stained with hematoxylin-eosin (HE).

Data were analyzed using the non-parametric statistical test of Wilcoxon at 5% significance level.

RESULTS AND DISCUSSION

The infected birds presented hypoglycemia, which remained during most of the experimental period ($p < 0,05$) (Figure 1). The low levels of plasma glucose possibly activated the pancreatic secretion of glucagon, which mobilized liver glycogen to try to reinstate glucose homeostasis, as suggested by the study carried out of Allen & Mcmurtry (1984) who observed high glucagon levels during the first week after the infection with *E. acervulina* oocysts. This process is easier to observe during the first week after infection, as glucose levels followed liver glycogen breakdown ($p < 0,05$) (Figure 2). According to Freeman (1970), anorexia and intestinal tract inflammation inhibit glucose absorption, using up liver glycogen reserves, and in severe infections, hypoglycemia is due to inhibition of liver glycogenolysis. Figures 1 and 2 also show that, on certain days, the glucose levels of the infected birds were similar to those of the control group. In addition to glycogen breakdown with subsequent release of glucose, other factors possibly contributed to this. Firstly, not all regions of the small intestine were damaged, i.e., it is possible that there was compensatory absorption by segments that were not affected by the parasite. Secondly, segments of the distal jejunum and ileum (areas not as affected by the infection) may have healed, making absorption return to normal levels.

On 1, 2, and 3 days post-infection (dpi), total liver lipid levels of the infected broilers decreased, and then returned to normal levels. However, on 8 dpi, there was a dramatic increase ($p < 0,05$) (Figure 3) due to the onset of liver steatosis (fatty liver), which continued



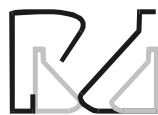

until the end of the experimental period (Figure 4a). The histopathological exam of the liver revealed multifocal inflammatory infiltrates and the presence of intra-cytoplasmic lipids with homogenous distribution (Figure 4b).

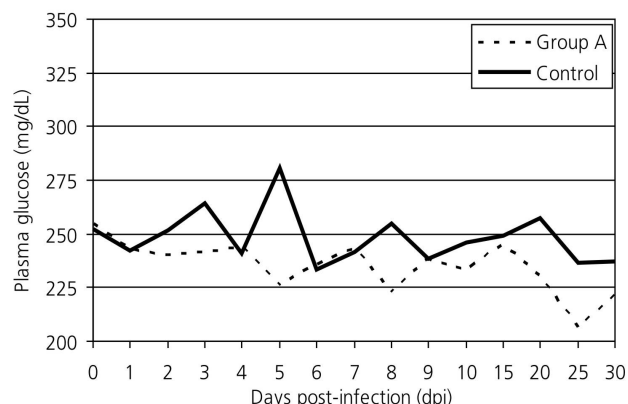

Figure 1 - Plasma glucose levels of broilers (*Gallus gallus domesticus*) experimentally infected with 1×10^6 *E. acervulina* oocysts.

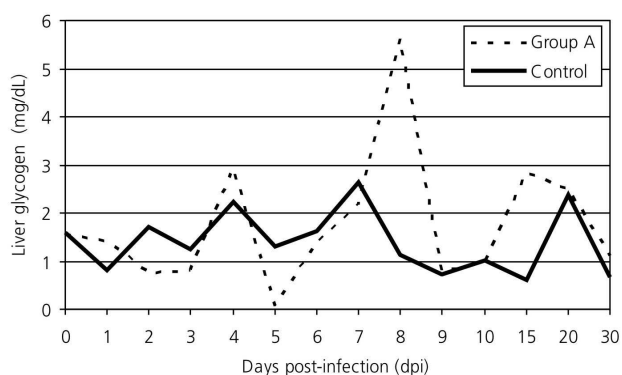

Figure 2 - Liver glycogen levels of broilers (*Gallus gallus domesticus*) experimentally infected with 1×10^6 *E. acervulina* oocysts.

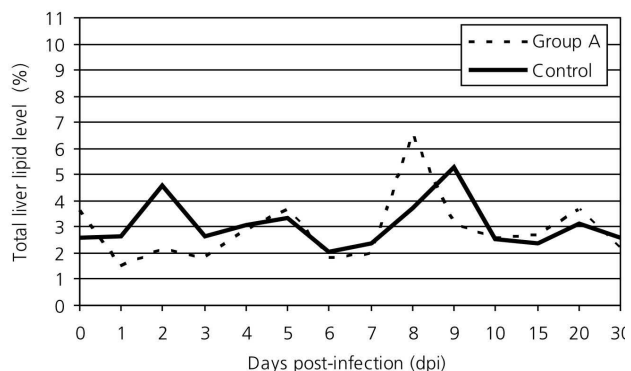

Figure 3 - Total liver lipid levels of broilers (*Gallus gallus domesticus*) experimentally infected with 1×10^6 *E. acervulina* oocysts.

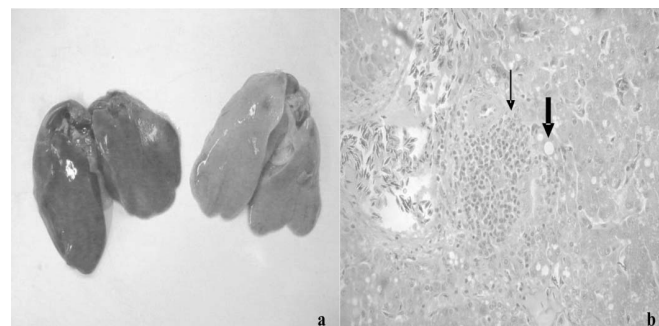

Figure 4 - Gross and microscopic pathological changes observed in the liver of broilers infected with 1×10^6 *Eimeria acervulina* oocysts. a) Normal liver of control group (left) and yellowish color, characteristic of fatty liver (right). b) Presence of inflammatory infiltrate (thin arrow) and intra-cytoplasmic lipid droplets (thick arrow).

Liver steatosis occurs whenever an agent interferes in the cell metabolism of fatty acids, increasing their synthesis or impairing their utilization, transport, or excretion. This is relevant as in birds 70% of fatty acid synthesis occurs in the liver, whereas the adipose tissue is the main site of fat synthesis in most other domestic animal species (Machado, 2002). *E. acervulina* caused reduction in serum fatty acid levels in the first week post-infection, but these returned to normal values on 8 dpi, possibly due to the increase of fatty acid synthesis in the liver ($p < 0.05$) (Figure 5), as it was simultaneous to the onset of steatosis. Under normal conditions, the fatty acids absorbed by the intestine are removed from the blood stream by hepatocytes - which are also able to synthesize them - and destined to the synthesis of cholesterol and its esters; of complex lipids, such as phospholipids and sphingolipids; and of triacylglycerols (Bensadoun & Rothfeld, 1972). Total cholesterol levels were reduced during the entire experimental period ($p < 0.05$) (Figure 6), possibly due to failure in its synthesis by the liver and intestine, which also synthesize cholesterol (Machado, 2002) and was damaged by *E. acervulina*. As cholesterol is an important component of other molecules, it is possible that its reduction caused by parasitism affects the synthesis of steroid hormones, vitamin D and bile salts. Phospholipid levels were not evaluated in the present experiment, but in the study of Allen (1988) these lipids were reduced in broilers infected with *E. acervulina* during the acute phase of infection. Triacylglycerol levels decreased during the first week, and as the fatty acids, their serum concentration increased on 8 dpi ($p < 0.05$) (Figure 7).

Another factor that may have contributed to lipid metabolism disorder in the present experiment was the clinical anemia presented by the infected birds



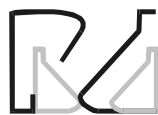

during the first two weeks post-infection. *E. acervulina* infection causes mild to moderate tissue hypoxia, depending on the infecting dose (Freitas *et al.*, 2006). Tissue hypoxia causes ATP reduction, which in association with the lack of nitrogen factors, reduces the utilization of triacylglycerols or fatty acids for the synthesis of more complex lipids. According to Pereira (2004), steatosis is caused by an increase in fatty acid synthesis from acetyl-CoA excess, which results from its reduced oxidation in the citric acid cycle. These fatty acids combine with a large amount of α -glycerol phosphate (derived from accelerated glycolysis due to the reduction in ATP synthesis), and form triacylglycerols, which accumulate in the cytoplasm of hepatocytes.

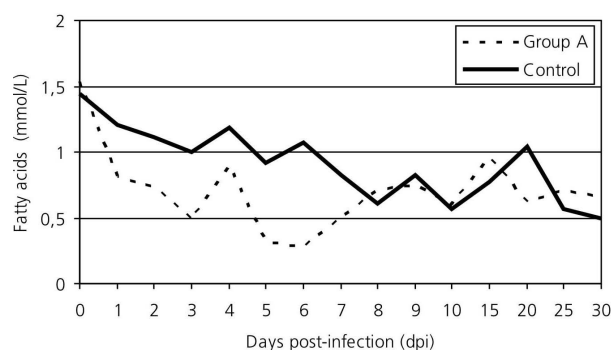

Figure 5 - Serum fatty acid levels of broilers (*Gallus gallus domesticus*) experimentally infected with 1×10^6 *E. acervulina* oocysts.

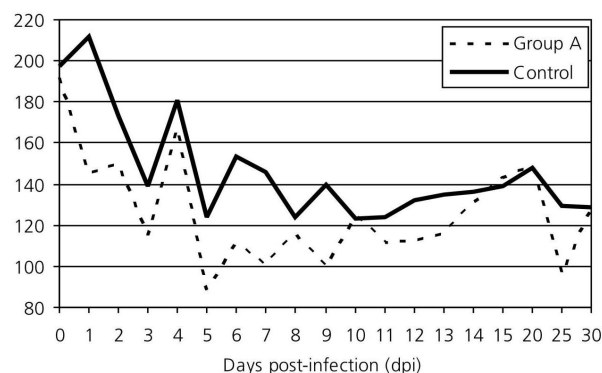

Figure 6 - Total serum cholesterol levels of broilers (*Gallus gallus domesticus*) experimentally infected with 1×10^6 *E. acervulina* oocysts.

Birds infected with *E. acervulina* have severe intestinal inflammatory reaction with catarrhal exudation, resulting in epithelial sloughing with intestinal villi loss and atrophy (Kawazoe, 2000). These lesions interfere in the host's nutritional status due to the competition for nutrients by the invading microorganism, nutrient mobilization for defense

mechanisms, and impaired nutrient digestion and absorption (Colnago, 1999). Malnutrition or lack of protein leads to the deficiency of lipotropic factors, which are essential for the production of phospholipids, and reduced apolipoprotein synthesis, decreasing lipoprotein synthesis and triacylglycerol excretion (Schaefer *et al.*, 1978). Associated with functional changes of the cell cytoskeleton, these factors may disturb the movement and the fusion of cell vesicles that contain lipoproteins with the plasmatic membrane of the hepatocytes.

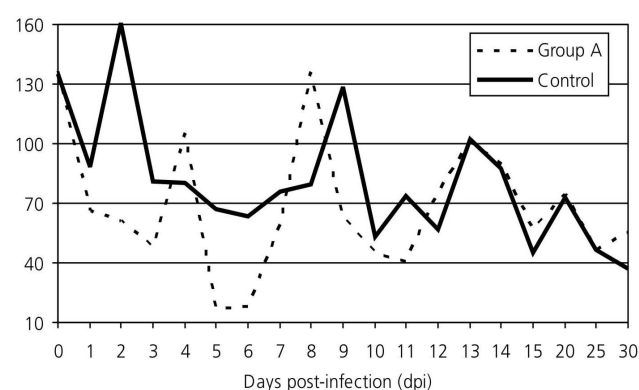

Figure 7 - Serum tricyclerid levels of broilers (*Gallus gallus domesticus*) experimentally infected with 1×10^6 *E. acervulina* oocysts.

Macari & Luquetti (2002) asserted that liver damage reduce lipid and protein synthesis. Another factor may have also contributed for the observed fat deposition in the liver. Yun *et al.* (2000) reported high serum cytokine levels in broilers infected with *Eimeria* spp. studies carried out with guinea pigs and humans show that high cytokine levels inhibit lipoprotein lipase and stimulate lipid absorption by the liver, resulting in liver steatosis; however, there are no studies that evidence a direct relation between cytokines, lipoprotein lipase, and fat deposition in animals infected with *Eimeria* species that parasite broilers (Barter, 2005; Esteve *et al.*, 2005).

In the present study, high-density lipoproteins (HDL), low-density lipoproteins (LDL), and very low-density lipoproteins (VLDL) bound to cholesterol were reduced during most of the experimental period ($p < 0,05$). Glucagon also inhibits VLDL synthesis (Tarlow *et al.*, 1977; Allen & McMurtry, 1984; Allen, 1988), which, in association with nutrient malabsorption and liver changes, was possibly responsible for the low levels of this lipoprotein bound to cholesterol. The LDL fraction is considered as a derivative of VLDL (Schaefer *et al.*, 1978), and its primary functions are to transport



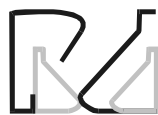

cholesterol to peripheral tissues and to regulate the synthesis of new cholesterol molecules at these sites (Goldstein & Brown, 1975). LDL was probably reduced due to a decrease in lipoprotein lipase function or in VLDL synthesis. HDL has a different function, capturing cholesterol released in the plasma by dead cells and membrane turnover, and transporting throughout the body (Schaefer *et al.*, 1978). HDL binds to the cholesterol released by the peripheral tissues and esterifies it, transferring esters to the liver or tissues that use cholesterol to synthesize steroid hormones (Sampietro *et al.*, 2005).

Allen (1988) studied the metabolic effects of *E. acervulina* in poultry and observed, between 4 and 8 dpi, a reduction in plasma lipid and lipoprotein levels, with the lowest levels between 4 and 5 dpi, when, according to Witlock & Ruff (1977), this parasite severely damages duodenal mucosa villi and epithelium. In that study, Allen (1988) also verified that the period between 4 and 6 dpi is associated to anorexia, nutrient malabsorption, influencing total plasma lipid concentrations. Yvone (1978), studying the lipid metabolism of birds infected with *E. acervulina*, observed a decrease in plasma carotenoid levels during the acute phase of infection, and Allen (1988) found a reduced HDL levels in birds infected by the same parasite.

CONCLUSION

The intestinal lesions caused by *E. acervulina* infection had a dramatic effect on lipid and glucose metabolism, as shown by the reduction of plasma glucose levels and of all serum lipids, as well as fat deposition in the liver. This evidences the damaging effect of the infection on broiler nutrient absorption and digestion, resulting in severe economic losses for broilers producers.

REFERENCES

- Allain CA, Poon LS, Chan CSG, Richmond W, Fu PC. Enzymatic determination of total serum-cholesterol. *Clinical Chemistry* 1974; 20(4):470-475.
- Allen PC. The effect of *Eimeria acervulina* infection on plasma lipids and lipoproteins in young broiler chicks. *Veterinary Parasitology* 1988; 30(1):17-30.
- Allen PC, McMurtry JP. Changes in pancreatic hormones associated with coccidiosis. *Poultry Science* 1984; 63(6):1129-1135.
- Barter P. The inflammation: lipoprotein cycle. *Atherosclerosis* 2005; 6(1):15-20.
- Bensadoun A, Rothfeld A. The form of absorption of lipids in the chicken, *Gallus domesticus*. *Proceedings of the Society for Experimental Biology and Medicine* 1972; 141(1):814-817.
- Bligh EJ, Dyer NJ. Rapid method of total lipid extract purification. *Canada Journal of Biochemistry and Physiology* 1959; 37(1):911-917.
- Carrol NV, Longley RW, Roe JH. The determination of glycogen in liver and muscle by use of anthrone reagent. *Journal of Biological Chemistry* 1956; 220(1):583-593.
- Colnago GLA. Coccidiose como doença nutricional. *Simpósio Internacional De Coccidiose*; 1999; Foz do Iguaçu, Paraná. Brasil. p. 35-44.
- Esteve E, Ricart W, Real JM. Dyslipidemia and inflammation: an evolutionary conserved mechanism. *Clinical Nutrition* 2005; 24(1):16-31.
- Freeman BM. Carbohydrate stores in chickens infected with *Eimeria tenella*. *Parasitology* 1970; 61(1):245-251.
- Freitas FLC, Almeida KS, Tebaldi JH, Machado RZ, Machado CR. Alterações hematológicas em frangos de corte (*Gallus gallus domesticus*) infectados experimentalmente com *Eimeria acervulina* Tyzzer, 1929. *Revista da Universidade Rural, Série Ciências da Vida* 2006; 26(1):181-182.
- Goldstein JL, Bronw MS. Familial hypercholesterolemia: a genetic regulatory defect in cholesterol metabolism. *American Journal Medicine* 1975; 58(1):147-150.
- Good NE, Winget GD, Winter W, Connolly TN, Izawa S, Singh RMM. Hydrogen ion buffers for biological research. *Biochemistry* 1966; 5(2):467.
- Holdsworth PA, Conway DP, McKenzie ME, Dayton AD, Chapman HD, Mathis GF, Skinner JT, Mundt HC, Williams RB. World Association for the Advancement of Veterinary Parasitology (WAAVP) guidelines for evaluating the efficacy of anticoccidial drugs in chickens and turkeys. *Veterinary Parasitology* 2004; 121(1):189-212.
- Kawazoe U. Coccidiose. In: Berchieri Júnior A, Macari M, editor. *Doenças das aves*. Campinas: FACTA; 2000. 800p.
- Kessler RH, Silva NRS, Hoffmann RT, Wagner EM. Ocorrência de *Eimeria acervulina* (TYZZER, 1929) em *Gallus gallus domesticus* no Rio Grande do Sul. *Arquivos da Faculdade de Veterinária da Universidade Federal do Rio Grande do Sul* 1979; 7(1):105-119.
- Macari M, Luquetti BC. Fisiologia Cardiovascular. In: Macari M, Furlan RL, Gonzales E. *Fisiologia aviária aplicada a frangos de corte*. Jaboticabal: FUNEP-UNESP; 2002. 375p.
- Machado CM. Crescimento do Tecido Adiposo. In: Macari M, Furlan RL, Gonzales E. *Fisiologia aviária aplicada a frangos de corte*. Jaboticabal: FUNEP-UNESP; 2002. 375p.
- Nagele V, Heagele OE, Sauer G, Wiedeman E, Lehmann P, Wahlefeld



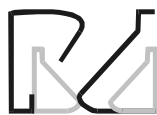

AW, Gruber WJ. Journal Clinical Chemistry Biochemistr al 1984; 22(1):164-165.

NRC (National Research Council). Nutrient requirements of swine. 10th ed. Washington: National Academy Press; 1998.

Pereira FEL. Degenerações. morte celular. alterações do interstício. In: Brasileiro Filho G. Bogliolo patologia geral. Rio de Janeiro: Guanabara Koogan; 2004. 367p.

Sampietro T, Bigazzi F, Pino BD, Puntoni M, Bionda A. HDL: The new target of cardiovascular medicine. International Journal of Cardiology 2006; 108(1):143-154.

Schaefer EJ, Eisenberg S, Levy RI. Lipoprotein apoprotein metabolism. Journal Lipid Research 1978; 19(1):667-687.

Stuart NM, Bauman DE. Effect of chronic growth hormone treatment on responses to epinephrine and thyrotropin-releasing hormone in lactating cows. Journal Disease Science 1986; 69(1):44-51.

Tarlow DM, Watkins PA, Reed RE, Miller RS, Zwergel EE, Lane MD. Lipogenesis, synthesis and secretion of very low density lipoproteins by avian liver cells in non-proliferating monolayer culture. Journal Cellular Biology 1977; 73(1):332-353.

Witlock DR, Ruff MD. Comparison of the intestinal surface damage caused by *Eimeria mivati*, *E. necatrix*, *E. maxima*, *E. brunetti* and *E. acervulina* by scanning electron microscopy. Journal Parasitology 1977; 63(1):193-199.

Yun CH, Lillehoj HS, Lillehoj EP. Intestinal immune responses to coccidiosis. Developmental and Comparative Immunology 2000; 24(1):303-324.

Yvone P. Effect of coccidiosis on the nutrition of the host. In: Long PL, Boorman KN, Freeman BM. Avian Coccidiosis. British Poultry Science, 1978. p.269-280.