



Revista Brasileira de Fisioterapia

ISSN: 1413-3555

rbfisio@ufscar.br

Associação Brasileira de Pesquisa e Pós-Graduação em Fisioterapia
Brasil

Garcia, Kessey M. B.; Davidson, Josy; Goulart, Ana L.; dos Santos, Amelia M. N.
Association between preterm birth and thoracic musculoskeletal static alterations in
adolescents

Revista Brasileira de Fisioterapia, vol. 19, núm. 1, enero-febrero, 2015, pp. 10-17
Associação Brasileira de Pesquisa e Pós-Graduação em Fisioterapia
São Carlos, Brasil

Available in: <http://www.redalyc.org/articulo.oa?id=235035423002>

- How to cite
- Complete issue
- More information about this article
- Journal's homepage in redalyc.org



Scientific Information System

Network of Scientific Journals from Latin America, the Caribbean, Spain and Portugal

Non-profit academic project, developed under the open access initiative

Association between preterm birth and thoracic musculoskeletal static alterations in adolescents

Kessey M. B. Garcia, Josy Davidson, Ana L. Goulart,
Amelia M. N. dos Santos

ABSTRACT | Objective: To compare thoracic musculoskeletal static alterations in adolescents born prematurely with those born at term and investigate neonatal and post-neonatal variables associated with thoracic alterations. **Method:** This is a cross-sectional study with 57 adolescents aged 10-15 years born prematurely and 57 adolescents born at term paired by gender and age. Photographs of the head and thorax in the front, back, and right side views were studied using a computer program. The two groups were compared in regards to: elevation of clavicles, elevation of shoulders, protrusion of the head, and anteroposterior and mediolateral thoracic length. Factor associated with thoracic disorders were evaluated by linear regression analysis. **Results:** The Preterm group had mean gestational age of 32.0 ± 2.8 weeks and the birth weight was 1462 ± 338 and 3342 ± 430 g for the Preterm and Term adolescents, respectively. Preterm adolescents had higher elevation of the left shoulder ($22.7 \pm 5.4^\circ$ vs. $20.6 \pm 5.3^\circ$; sim, $p=0.038$) and the right shoulder ($22.2 \pm 4.4^\circ$ vs. $18.5 \pm 5.7^\circ$; $p<0.001$). Smaller protrusion of the head ($27.8 \pm 6.1^\circ$ vs. $32.4 \pm 7.9^\circ$; $p=0.008$), mediolateral thoracic length (22.9 ± 2.3 cm vs. 25.1 ± 3.1 cm; $p<0.001$) and anteroposterior thoracic length (19.7 ± 2.2 cm vs. 21.1 ± 3.4 cm; $p<0.001$) were found in preterm adolescents. By multiple regression analysis, factors associated with higher shoulder elevation were birth weight <1500 g ($p<0.001$) and mechanical ventilation during neonatal period >5 days ($p=0.009$). **Conclusion:** Adolescents born prematurely presented greater thoracic musculoskeletal static alterations compared to those born at term. Factors associated with these alterations were: very low birth weight and longer duration of mechanical ventilation in the neonatal unit.

Keywords: physical therapy, adolescent; prematurity; thorax; posture; photogrammetry.

HOW TO CITE THIS ARTICLE

Garcia KMB, Davidson J, Goulart AL, dos Santos AMN. Association between preterm birth and thoracic musculoskeletal static alterations in adolescents. *Braz J Phys Ther.* 2015 Jan-Feb; 19(1):10-17. <http://dx.doi.org/10.1590/bjpt-rbf.2014.0074>

● Introduction

As the survival rate of preterm newborns has increased, so has neonatal and postnatal morbidity^{1,2}, requiring a long-term follow up and continuous evaluation of health problems stemming from premature birth, such as respiratory disorders that can persist into childhood, adolescence, and possibly even adulthood^{3,4}. These alterations could compromise functional capacity and biomechanical conditions, worsening lung function and rib cage structure.

A study with children aged 6-9 years born prematurely with very low birth weight compared with children born at full term, paired by sex and age, showed that children born prematurely walked shorter distances during the six-minute walking test. By linear multiple regression analysis, these authors found that bronchopulmonary dysplasia had a negative influence on the walking distance during the test⁵.

Similar to what is seen in patients with chronic lung disease⁶⁻⁸, it is possible that respiratory disorders and mechanical ventilation in the neonatal period may lead to long-term alterations in the thoracic cage. In infants born prematurely, thoracic alterations were found in more than 65% of 121 infants born at 31.1 ± 2.8 weeks of gestation in the first year of age⁹. In that study, 40.5% of infants born prematurely had shoulder elevation, 45.5% presented costal retraction, and 14.0% had both thoracic alterations. Those authors showed that factors associated with these thoracic alterations were respiratory distress syndrome in the neonatal period (OR: 3.2; 95% CI: 1.2-8.9), need for oxygen therapy at 28 days of life (OR: 11.1; 95% CI: 1.3-92.6), and low index of height/age (OR: 4.6; 95% CI: 1.3-15.2), showing the influence of the neonatal respiratory condition on musculoskeletal static thoracic characteristics at one year of age⁹. In the same way, Barros¹⁰ studied

28 infants born prematurely in their first year of life and found thoracic deformities in 36% and shoulder elevation or costal retractions in 68% of the studied infants.

These findings raise questions in regard to the persistence of such alterations at older age. However, there are no studies addressing alterations in the rib cage in adolescents stemming from premature birth.

In this context, the aim of the present study was to compare static musculoskeletal characteristics of the thoracic cage in adolescents born prematurely with those born at full term and to evaluate neonatal and post-neonatal variables associated with these thoracic disorders.

● Method

A cross-sectional study was conducted involving two groups of adolescents aged 10 to 15 years, matched by age and gender (1:1). The inclusion criteria for the Preterm group were adolescents born with a gestational age <37 weeks and a birth weight <2000 g, followed up at the Multi Disciplinary Premature Outpatient Clinic of a public university. The inclusion criteria for the Term group were healthy adolescents born at term with birth weight >2500 g, who were discharged from the maternity within three days of life; who neither presented any clinical complication nor required oxygen therapy in the neonatal period, had not been hospitalized after discharge from the maternity until the day they were included in the study, and were attending a public school.

The exclusion criteria were congenital malformation, neuromuscular disease, chromosome disorder, any orthopedic anatomical defect which could interfere with static posture or severe neurological impairment based on magnetic resonance or computed tomography imaging performed in the neonatal period and/or during follow up and a neurologic evaluation performed by a pediatric neurologist during follow up at the Premature Outpatient Clinic.

This study was approved by the Ethics Committee of *Universidade Federal de São Paulo* (UNIFESP), São Paulo, SP, Brazil (#1830-07), and parents/guardians signed an informed consent form.

The following demographic and clinical data were collected from the Term group: gender, birth weight, gestational age, and duration of stay in the

maternity at the time of birth. Besides these data, the following were also collected from the Preterm group: gestational age based on the best obstetric estimate or pediatric assessment¹¹, Apgar score, clinical complications in the neonatal unit, duration of mechanical ventilation and duration of hospitalization in the neonatal unit. Upon enrollment in the study, the following data were collected from both groups: chronological age, weight, stature, and body mass index¹².

Photography

Photographs of the head and thorax in the front, back, and right side views were taken using a digital camera (Sony Cyber-shot® DSC-T10) placed on a tripod at a distance of three meters from the participant and one meter from the floor. The adolescents wore bathing suits for the visualization of the anatomic points marked with half-moon polystyrene disks placed on the acromia, manubrium, and trapezius muscles, based on Davidson et al.⁹, as well as the ear lobes, seventh cervical vertebra (C7), third thoracic vertebra (T3), and inferior angle of the scapulae, based on Ferreira et al.¹³.

Image analysis

Postural measures (Figure 1) were evaluated in order to control possible interference from the body position on the conformation of the thoracic cage during photography. The following postural measures were evaluated by photogrammetry by a previously trained physical therapist⁹ based on recommendations by Ferreira et al.¹³:

- Inclination of the head (1A): angle between both ear lobes and line parallel to the ground;
- Inclination of the shoulders (1B): angle between the acromia and line parallel to the ground;
- Asymmetry of scapulae (1C): difference in distance between right and left scapula and C7;
- Forward lean of head (1D): angle between C7, ear lobe, and line parallel to the ground;
- Alignment of head in relation to shoulder (1E): angle between acromion, ear lobe, and line perpendicular to the ground;

For the evaluation of the angles and measures related to thoracic alterations, the following were analyzed (Figure 2):

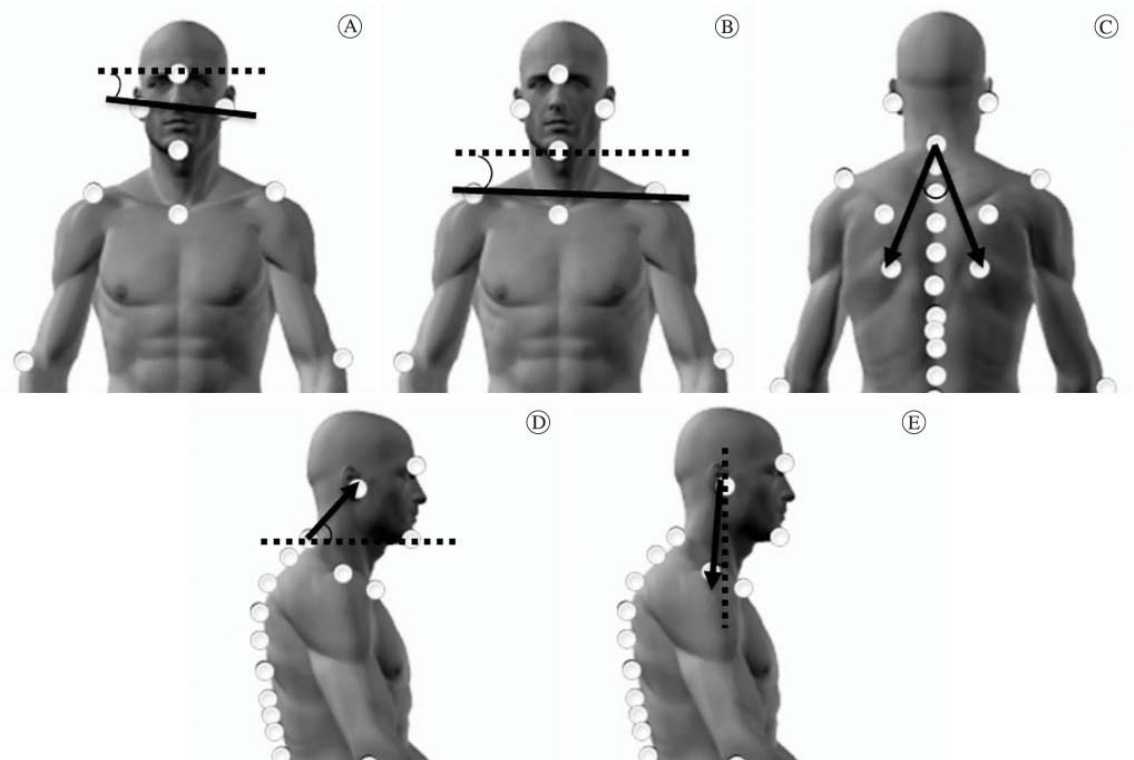

Figure 1. Representation of posture measures; inclination of head (1A); inclination of shoulders (1B); asymmetry of scapulae (1C); forward lean of head (1D); alignment of head in relation to shoulder (1E).

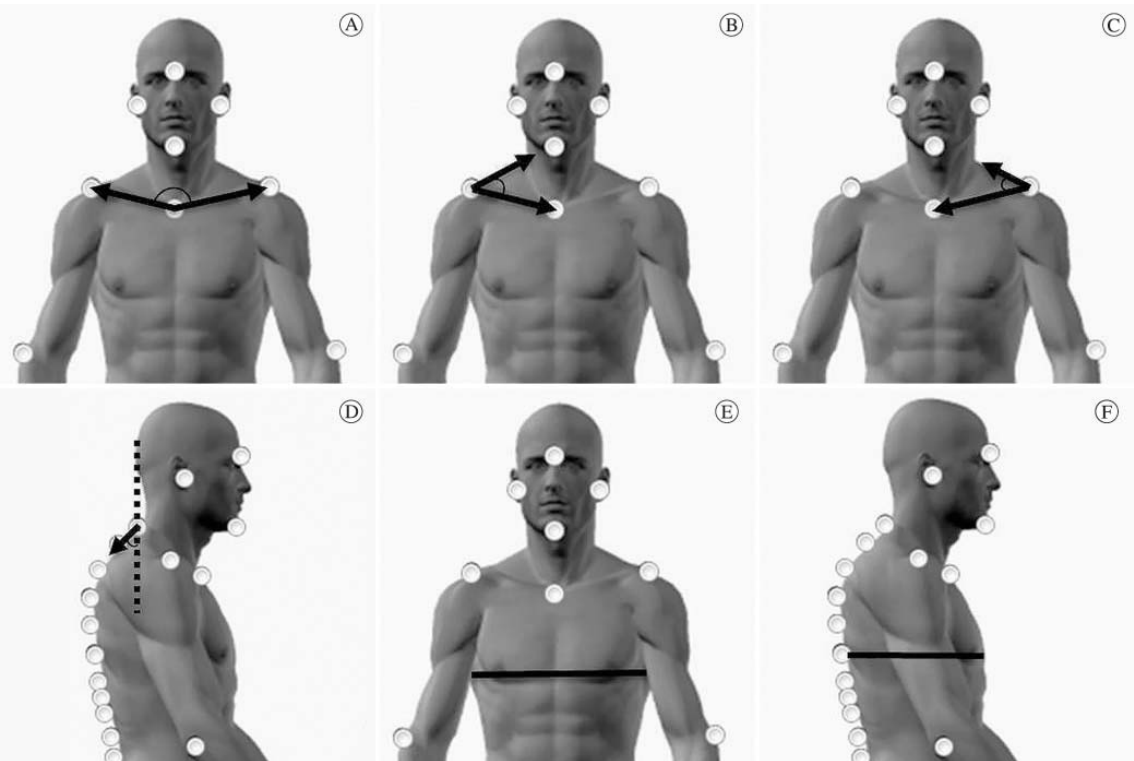

Figure 2. Representation of measures for evaluation of thoracic alterations; elevation of clavicles (2A); elevation of right and left shoulder (2B and 2C); protrusion of head (2D); mediolateral thoracic distance (2E); anteroposterior thoracic distance (2F).

- Elevation of clavicles (2A): angle between the acromia and manubrium⁹;
- Elevation of shoulders (2B and 2C): angle between acromion, trapezius, and manubrium (right and left)⁹;
- Protrusion of head (2D): angle between C7, T3, and a line perpendicular to the ground¹³;
- Thorax dimensions (2E and 2F): mediolateral and anteroposterior distance of the thorax¹³.

A postural assessment software program (SAPO) was used for the analysis of the images, obeying the following sequence: opening of file, plumb line calibration of image, 100% zoom, marking of desired anatomic points and release of report. Besides the angles related to the thorax, the thoracic distances formed between the dermis extremities on the mammary line in the front view (2E) and side view (2F) were calculated using the software tool, Edge Detection¹³. This software has been reported as a reliable method with good reproducibility and intra- and inter-rater agreement for most angle measures in adults and children^{9,14-16}.

Statistical analysis

Convenience sampling was performed with the inclusion of all adolescents born prematurely and followed at the Premature Outpatient Clinic of the institution. The numerical variables were expressed as mean and standard deviation or median, range, Q1-Q3 (first and third quartile) and compared using either the Student t-test (normal distribution) or the Mann-Whitney test (non-normal distribution). The categorical variables were expressed as frequency and compared using either the chi-squared (χ^2) test or Fisher's exact test. Factors associated with thoracic alterations were studied by univariate linear regression analysis, considering clinical variables that may have interfered with these alterations. Then, variables with clinical interest and a statistical significance level of $p < 0.2$ in the univariate analysis were included in the multiple linear regression model.

The sample power for the evaluation of the angles and measures related to thoracic alterations was calculated after data analysis.

The statistical analyses were conducted using SPSS for Win/v.17.0 (IBM SPSS Statistics, Somers, NY, USA). $P < 0.05$ was considered statistically significant.

Results

During the study period, 76 adolescents aged 10 to 15 years were monitored at the Premature Outpatient Clinic. Nine (11.8%) subjects were excluded from the study; 8 (10.5%) due to neurological sequel from intra-ventricular hemorrhage, periventricular leukomalacia, epilepsy or chromosome disorder, and 1 (1.3%) due to differences in the length of the lower limbs. Among the 67 eligible adolescents, 10 (14.9%) were not included [4 (6.0%) due to refusals on the part of parents/guardians and 6 (9.0%) because matching was not possible]. Thus, 57 (85.1%) adolescents in the Preterm group were matched by age and gender with 57 adolescents born at full term.

Adolescents born at term had gestational age > 37 weeks, mean birth weight of 3342 ± 430 g (median: 3400 g; range: 2585–4000 g; Q1 [1st quartile–Q3: 3rd quartile: 2995–3750 g). None of them presented any clinical complication nor required oxygen therapy in the neonatal period and were discharged from the neonatal unit within three days of age.

The premature group had a lower birth weight than the control group (1462 ± 338 g vs. 3342 ± 430 g; $p < 0.001$). In the premature group, mean gestational age was 32.0 ± 2.8 weeks (median: 32.0; range: 26.9 to 36.6 weeks; Q1–Q3: 29.3–33.9), mean Apgar score at first minute was 7 ± 2 (median: 7; range: 1 to 9; Q1–Q3: 6–8) and mean Apgar score at fifth minute was 9 ± 1 (median: 9; range: 6 to 10; Q1–Q3: 9–9).

Regarding clinical status in the neonatal period, 17 (29.8%) participants in the premature group experienced respiratory distress syndrome, 6 (10.5%) developed neonatal sepsis, 1 (1.8%) developed meningitis, 18 (31.6%) intraventricular hemorrhage, 6 (10.5%) were oxygen dependent at 28 days of life, and 2 (3.5%) were oxygen dependent at 36 weeks of corrected gestational age. During hospitalization in the neonatal unit, 19 (33.3%) preterm children were submitted to mechanical ventilation for a mean of 2 ± 7 days (median: zero; range: 0 to 48 days; Q1–Q3: 0–1). Mean of days of hospital stay in the neonatal unit for those born prematurely was 37 ± 22 days (median: 33; range: 10–130 days; Q1–Q3: 20–48 days).

At study entry, the Preterm group was similar to the control group with regard to age (11.5 ± 1.3 vs. 11.4 ± 1.3 years; $p = 0.949$), weight (39.2 ± 9.8 vs. 39.3 ± 7.1 Kg; $p = 0.946$), height (145.5 ± 10.7 vs. 146.5 ± 9.3 cm; $p = 0.586$), body mass index (18.3 ± 3.3 vs. 18.3 ± 2.6 Kg/cm²; $p = 0.916$), percentage of obese adolescents (3.5 vs. 0%; $p = 0.496$), percentage of patients with current asthma (5.3 vs. 7.0%; $p = 0.717$),

and percentage of adolescents with physical activities for at least twice/week (98.5% vs. 100%; $p=0.500$). Fifty-four adolescents in the Preterm group (94.7%) were right-handed and 3 (5.3%) were left-handed, whereas 54 (94.7%) adolescents in the Term group were right-handed, 2 (3.5%) were left-handed and 1 (1.8%) was ambidextrous ($p=0.463$).

The measures related to posture in the cervical and thoracic region were similar in both groups, with the exception of the alignment of the head in relation to the shoulders (Table 1). The measures of angles and those related to thoracic alterations, including sample power, are shown in Table 2. Statistically significant differences were found between groups in the angular and linear measures related to the thoracic cage, with the exception of the angle between the acromia and manubrium (elevation of clavicles) and the ratio between the mediolateral and anteroposterior thoracic distances (Table 2).

Univariate linear regression analysis showed that shoulder elevation, head protrusion and thorax size thoracic were associated with gestational age <37 weeks. In adolescents born prematurely, compared to those born at term, the following differences were found by the univariate linear regression: the angle of head protrusion was -4.649° (95% CI: $-7,30$ to $-2,00$; $p=0.001$) lower; the mediolateral thoracic length was

-1.46 cm (95% CI: -2.74 to -0.40 ; $p=0.007$) shorter; and the anteroposterior thoracic length was -2.16 cm (95% CI: -3.16 to -1.16 ; $p<0.001$) shorter. Moreover, the degree of shoulder elevation was positively associated with birth weight <1500 grams, gestational age <37 weeks, need for mechanical ventilation for more than five days, and need for oxygen therapy for more than 10 days (Table 3).

By multivariate linear regression analysis, after adjustment for variables with level of p value <0.2, gestational age <37 weeks was significantly associated with lower head protrusion, smaller thorax size and shoulder elevation. Moreover, the shoulder elevation was also found to be higher in adolescents with birth weight <1500 g and those submitted to mechanical ventilation >5 days during neonatal period, compared to those without these characteristics (Table 3).

● Discussion

To our knowledge, this is the first study to assess thoracic alterations in adolescents born prematurely. This study showed that such adolescents exhibit higher shoulder elevation, retracted head posture, and smaller thorax compared to adolescents born at term. Moreover, shoulder elevation was positively

Table 1. Analysis of posture measures of the two groups of adolescents.

	Preterm Group (n=57)	Term Group (n=57)	p	Sample power
Inclination of the head (degrees)	2.7±2.1	2.3±1.7	0.236 [#]	<65%
Inclination of the shoulder (degrees)	1.5±1.3	1.7±1.2	0.460 [#]	<65%
Asymmetry of the scapula (degrees)	17.3±12.3	15.3±12.7	0.400 [#]	<65%
Anterior inclination of the head (degrees)	45.7±6.1	44.9±10.4	0.631 [#]	<65%
Head alignment in relation to shoulder (degrees)	9.4±6.1	12.6±9.2	0.028 [#]	85%

[#]p: Mann-Whitney test.

Table 2. Analysis of thoracic measures of adolescents included in study.

	Preterm Group (n=57)	Term Group (n=57)	p	Sample power
Elevation of clavicles (degrees)	172.8±7.0	175.3±8.0	0.075 [#]	<65%
Elevation of right shoulder (degrees)	22.4±4.4	18.5±5.7	<0.001 [#]	95%
Elevation of left shoulder (degrees)	22.7±5.4	20.6±5.3	0.038 [#]	70%
Protrusion of head (degrees)	27.8±6.1	32.4±7.9	0.001 [#]	95%
Mediolateral thoracic length (A) (cm)	22.9±2.3	25.1±3.1	0.008 [#]	95%
Anteroposterior thoracic length (B) (cm)	19.7±2.2	21.1±3.4	<0.000 [#]	95%
A/B ratio	1.2±0.1	1.2±0.1	0.085 ^{&}	95%

[#]p: Mann-Whitney test; [&]p: t-test.

Table 3. Univariate and multivariate linear regression analysis for factors associated with shoulder elevation (degree).

	Beta	95% CI	p
Univariate linear regression analysis			
Birth weight < 1500 grams	5.147°	2.976-7.319	<0.001
Gestational age < 37 weeks	3.668°	1.769-5.568	<0.001
Need for O ₂ therapy > 28 days of life	1.440°	-2.421-5.381	0.458
Need for mechanical ventilation > 5 days	7.593°	3.299-11.886	0.001
Oxygen therapy for > 10 days	5.082°	1.641-8.523	0.004
Current wheezing	1.192°	-3.009-5.393	0.575
Overweight/obesity	0.221°	-2.154-2.596	0.854
Multivariate linear regression analysis			
Birth weight < 1500 grams	4.45°	2.27-6.63	<0.001
Need for mechanical ventilation > 5 days	5.57°	1.43-9.72	0.009

O₂: Oxygen.

associated with very low birth weight and need for mechanical ventilation for more than five days in the neonatal unit.

Higher shoulder elevation may be due to increased respiratory effort, which affects the rib cage muscles, with an increase in the activity of the erector spinae, large dorsal, greater pectoral, and trapezius muscles as previously reported in patients with chronic respiratory problems such as asthma, mouth breathers, and chronic obstructive pulmonary diseases^{6-8,17}.

The extension of the cervical vertebrae with lesser head protrusion is believed to occur when there is narrowing of the pharynx. With the extension of the cervical spine, there is the release of the airways, thereby facilitating breathing in individuals with airway obstruction, such as those with asthma and/or mouth breathing^{18,19}. It is possible that the same mechanism may occur in adolescents born prematurely, who presented lesser head protrusion, favoring a retracted head posture.

The higher shoulder elevation and retracted posture found in this study in adolescents born prematurely may be related to patterns of obstructive disorders observed in pulmonary function tests in preterm children and adolescents, mainly in those who also developed bronchopulmonary dysplasia²⁰.

The anteroposterior and mediolateral measures of the thorax which were smaller in the Preterm group reflect the smaller size of the thoracic cage and this may be related to lung function given that children and adolescents born prematurely can have smaller lung volumes^{21,22} that could lead to lesser growth of the thoracic cage. Moreover, the respiratory muscles

may become altered over time due to the respiratory muscle work in childhood, causing distortions and lesser development of the thoracic cage in children with respiratory disorders^{6,7} or in premature children with bronchopulmonary dysplasia^{22,23}. A similar situation may occur in patients with chronic lung conditions, such as asthma or cystic fibrosis, due to the shortening of the thoracic musculature and flattening of the diaphragm^{6,7}.

The mechanics and conformation of the thorax vary depending on gender, age, and body mass. As an integral part of the thoracic structure, the spinal column also influences the conformation of the rib cage. A study involving children and adolescents between eight and 14 years of age found changes in the vertical alignment with age; moreover, greater lordosis was found among females in comparison with males during flexion of the shoulders, which may be attributed to greater muscle weakness in girls in the post-menarche period²⁴.

Other studies demonstrated the importance of nutritional status on lung function, which could indirectly affect thoracic conformation. Obese children and adolescents between six and 14 years of age present lesser respiratory muscle strength in comparison with those within the ideal weight range, especially with regard to expiratory capacity, which can compromise ventilatory capacity²⁵. This limitation has also been observed in other age groups, demonstrating lesser functional residual capacity in obese adults²⁶⁻²⁸. Moreover, excess weight and obesity affect posture, balance, and both upper and lower limb strength^{29,30}.

For these reasons, in order to control variables that could interfere with the thoracic frame and size, in this study, the two groups of adolescents were paired by age and gender, and other variables that could alter our results such as weight, height, and body mass index were found to be similar between groups.

Cervical and thoracic postures were also evaluated to verify the positioning of the adolescents during photography. In order to minimize and control the influence of global posture, other measurements of the thorax and head position were analyzed (Table 2). This evaluation demonstrated that measures related to global posture were similar in both groups, except for the alignment of the head in relation to the shoulders, which was reduced in the Preterm group. This finding indicates a retracted head posture in relation to the shoulders in adolescents born prematurely, which may represent a better position to ensure the opening of the airways.

As shown by the adjusted linear regression analysis, this study highlighted the hypothesis that preterm birth, particularly if followed by mechanical ventilation during the neonatal period, may lead to thoracic alterations in adolescence. In this study, after adjustment for covariate variables, very low birth weight and mechanical ventilation for more than had five days were associated with higher shoulder elevation.

It is possible that the thoracic alterations found in the present study are accompanied by lung function impairment stemming from premature birth and associated comorbidities, as previously reported for children and adolescents with chronic lung disease⁷ and premature children with pulmonary dysplasia^{9,21}. Lung tests would allow assessing the association between lung impairment in adolescents with musculoskeletal alterations of the thoracic cage as well as quantifying and determining the type of functional abnormality. A study is currently underway by our research group to assess the association between postural change and impaired lung function in infants born prematurely.

Convenience sampling and a lack of a sample size calculation are the limitations of this study. However, in the post hoc analysis, considering a two-tailed test and 5% alpha error, the sample power of this study was greater than 95% for elevation of the right shoulder, head protrusion, and for thorax size.

While there is no standard of normality for musculoskeletal structures of the thorax, significant differences were found between adolescents born

prematurely and those born at full term. It is possible that such differences may be attributed to the premature birth because, in addition to the neonatal characteristics, the adolescents were similar regarding variables that could affect the conformation of the thoracic cage.

This study highlights the influence of the preterm birth over respiratory system development and reinforces the need for long-term follow up of these patients by a multi-professional team in order to search for any thoracic alterations and plan for early interventions. Thus, it can be concluded that adolescents born prematurely presented greater thoracic musculoskeletal static alterations compared to those born at full term and that the factors associated with these alterations were very low birth weight and longer duration of mechanical ventilation in the neonatal unit.

• Acknowledgements

To Coordenação de Aperfeiçoamento de Pessoal de Nível Superior (CAPES), Brazil for their financial support.

• References

1. Khashu M, Narayanan M, Bhargava S, Osioviich H. Perinatal outcomes associated with preterm birth at 33 to 36 weeks' gestation: a population-based cohort study. *Pediatrics*. 2009;123(1):109-13. <http://dx.doi.org/10.1542/peds.2007-3743>. PMID:19117868
2. Miller RJ, Sullivan MC, Hawes K, Marks AK. The effects of perinatal morbidity and environmental factors on health status of preterm children at age 12. *J Pediatr Nurs*. 2009;24(2):101-14. <http://dx.doi.org/10.1016/j.pedn.2008.02.031>. PMID:19268232
3. Moster D, Lie RT, Markestad T. Long-term medical and social consequences of preterm birth. *N Engl J Med*. 2008;359(3):262-73. <http://dx.doi.org/10.1056/NEJMoa0706475>. PMID:18635431
4. Crump C, Winkleby MA, Sundquist J, Sundquist K. Risk of asthma in young adults who were born preterm: a Swedish national cohort study. *Pediatrics*. 2011;127(4):e913-20. <http://dx.doi.org/10.1542/peds.2010-2603>. PMID:21422091
5. Tsopanoglou SP, Davidson J, Goulart AL, Barros MCM, Santos AMN. Functional capacity during exercise in very-low-birth-weight premature children. *Pediatr Pulmonol*. 2014;49(1):91-8. <http://dx.doi.org/10.1002/ppul.22754>. PMID:23359551
6. Lopes EA, Fanelli-Galvani A, Prisco CC, Gonçalves RC, Jacob CM, Cabral AL, et al. Assessment of muscle shortening and static posture in children with persistent asthma. *Eur J Pediatr*. 2007;166(7):715-21. <http://dx.doi.org/10.1007/s00431-006-0313-y>. PMID:17109164

7. Belli JF, Chaves TC, de Oliveira AS, Grossi DB. Analysis of body posture in children with mild to moderate asthma. *Eur J Pediatr*. 2009;168(10):1207-16. <http://dx.doi.org/10.1007/s00431-008-0911-y>. PMID:19132386
8. Silveira W, Mello FC, Guimarães FS, Menezes SL. Postural alterations and pulmonary function of mouth-breathing children. *Braz J Otorhinolaryngol*. 2010;76(6):683-6. <http://dx.doi.org/10.1590/S1808-86942010000600002>. PMID:21180932
9. Davidson J, Santos AM, Garcia KM, Yi LC, João PC, Miyoshi MH, et al. Photogrammetry: an accurate and reliable tool to detect thoracic musculoskeletal abnormalities in preterm infants. *Physiotherapy*. 2012;98(3):243-9. <http://dx.doi.org/10.1016/j.physio.2011.05.007>. PMID:22898582
10. Barros CF. Estudo da incidência dos distúrbios respiratórios e de alterações da caixa torácica em prematuros nascidos na santa casa de misericórdia de Santos. *Rev Bras Fisioter*. 2010;14(Supl 1):195.
11. Ballard JL, Khoury JC, Wedig K, Wang L, Eilers-Walsman BL, Lipp R. New Ballard Score, expanded to include extremely premature infants. *J Pediatr*. 1991;119(3):417-23. [http://dx.doi.org/10.1016/S0022-3476\(05\)82056-6](http://dx.doi.org/10.1016/S0022-3476(05)82056-6). PMID:1880657
12. WHO Multicentre Growth Reference Study Group. WHO Child Growth Standards based on length/height, weight and age. *Acta Paediatr Suppl*. 2006;450:76-85. PMID:16817681.
13. Ferreira EA, Duarte M, Maldonado EP, Burke TN, Marques AP. Postural assessment software (PAS/SAPO): validation and reliability. *Clinics (Sao Paulo)*. 2010;65(7):675-81. <http://dx.doi.org/10.1590/S1807-59322010000700005>. PMID:20668624
14. Iunes DH, Castro FA, Salgado HS, Moura IC, Oliveira AS, Bevilacqua-Grossi D. Confiabilidade intra e interexaminadores e repetibilidade da avaliação postural pela fotogrametria. *Rev Bras Fisioter*. 2005;9(3):327-34.
15. Sacco ICN, Alibert S, Queiroz BWC, Pripas D, Kieling I, Kimura AA, et al. Reliability of photogrammetry in relation to goniometry for postural lower limb assessment. *Rev Bras Fisioter*. 2007;11(5):411-7. <http://dx.doi.org/10.1590/S1413-35552007000500013>.
16. Santos MM, Silva MPC, Sanada LS, Alves CRJ. Photogrammetric postural analysis on healthy seven to ten-year old children: interrater reliability. *Rev Bras Fisioter*. 2009;13(4):350-5. <http://dx.doi.org/10.1590/S1413-35552009005000047>.
17. Robles-Ribeiro PG, Ribeiro M, Lianza S. Relationship between peak expiratory flow rate and shoulders posture in healthy individuals and moderate to severe asthmatic patients. *J Asthma*. 2005;42(9):783-6. <http://dx.doi.org/10.1080/02770900500308411>. PMID:16316874
18. Yi LC, Jardim JR, Inoue DP, Pignatari SS. The relationship between excursion of the diaphragm and curvatures of the spinal column in mouth breathing children. *J Pediatr (Rio J)*. 2008;84(2):171-7. <http://dx.doi.org/10.2223/JPED.1771>. PMID:18372937.
19. Chaves TC, de Andrade e Silva TS, Monteiro SA, Watanabe PC, Oliveira AS, Grossi DB. Cranio-cervical posture and hyoid bone position in children with mild and moderate asthma and mouth breathing. *Int J Pediatr Otorhinolaryngol*. 2010;74(9):1021-7. <http://dx.doi.org/10.1016/j.ijporl.2010.05.031>. PMID:20566222
20. Lum S, Kirkby J, Welsh L, Marlow N, Hennessy E, Stocks J. Nature and severity of lung function abnormalities in extremely pre-term children at 11 years of age. *Eur Respir J*. 2011;37(5):1199-207. <http://dx.doi.org/10.1183/09031936.00071110>. PMID:20947682
21. Sanchez-Solis M, Garcia-Marcos L, Bosch-Gimenez V, Pérez-Fernandez V, Pastor-Vivero MD, Mondéjar-Lopez P. Lung function among infants born preterm, with or without bronchopulmonary dysplasia. *Pediatr Pulmonol*. 2012;47(7):674-81. <http://dx.doi.org/10.1002/ppul.21609>. PMID:22170860
22. Narang I, Rosenthal M, Cremonesini D, Silverman M, Bush A. Longitudinal evaluation of airway function 21 years after preterm birth. *Am J Respir Crit Care Med*. 2008;178(1):74-80. <http://dx.doi.org/10.1164/rccm.200705-701OC>. PMID:18420969
23. Edwards DK 3rd, Hilton SW. Flat chest in chronic bronchopulmonary dysplasia. *AJR Am J Roentgenol*. 1987;149(6):1213-6. <http://dx.doi.org/10.2214/ajr.149.6.1213>. PMID:3500611
24. De Boeck K, Smith J, Van Lierde S, Van Gijssels D, Devlieger H. Flat chest in survivors of bronchopulmonary dysplasia. *Pediatr Pulmonol*. 1994;18(2):104-7. <http://dx.doi.org/10.1002/ppul.1950180209>. PMID:7970916
25. Mickle KJ, Munro BJ, Steele JR. Gender and age affect balance performance in primary school-aged children. *J Sci Med Sport*. 2011;14(3):243-8. <http://dx.doi.org/10.1016/j.jsams.2010.11.002>. PMID:21276751
26. Santiago SQ, Silva MLP, Davidson J, Aristóteles LRCRB. Avaliação da força muscular respiratória em crianças e adolescentes com sobrepeso/obesos. *Rev Paul Pediatr*. 2008;26(2):146-50. <http://dx.doi.org/10.1590/S0103-05822008000200009>.
27. Parameswaran K, Todd DC, Soth M. Altered respiratory physiology in obesity. *Can Respir J*. 2006;13(4):203-10. PMID:16779465.
28. Salome CM, King GG, Berend N. Physiology of obesity and effects on lung function. *J Appl Physiol* (1985). 2010;108(1):206-11. <http://dx.doi.org/10.1152/japplphysiol.00694.2009>. PMID:19875713
29. King AC, Challis JH, Bartok C, Costigan FA, Newell KM. Obesity, mechanical and strength relationships to postural control in adolescence. *Gait Posture*. 2012;35(2):261-5. <http://dx.doi.org/10.1016/j.gaitpost.2011.09.017>. PMID:22018701
30. Colné P, Frelut ML, Pèrès G, Thoumie P. Postural control in obese adolescents assessed by limits of stability and gait initiation. *Gait Posture*. 2008;28(1):164-9. <http://dx.doi.org/10.1016/j.gaitpost.2007.11.006>. PMID:18191568

Correspondence

Amélia Miyashiro Nunes dos Santos
Rua Marselhesa, 630, Vila Clementino
CEP 04020-060, São Paulo, SP, Brazil
e-mail: ameliاميashiro@yahoo.com.br