



Jornal Vascular Brasileiro

ISSN: 1677-5449

veridiana@organizasecretaria.com.br

Sociedade Brasileira de Angiologia e de  
Cirurgia Vascular  
Brasil

Nayak Badagabettu, Satheesha; Ravindra Shantakumar, Swamy; Devadas Shetty,  
Surekha; Prabhu, Gayathri

Bilateral low origin of testicular artery: a case report

Jornal Vascular Brasileiro, vol. 16, núm. 3, julio-septiembre, 2017

Sociedade Brasileira de Angiologia e de Cirurgia Vascular  
São Paulo, Brasil

Available in: <http://www.redalyc.org/articulo.oa?id=245053323014>

- How to cite
- Complete issue
- More information about this article
- Journal's homepage in redalyc.org

redalyc.org

Scientific Information System

Network of Scientific Journals from Latin America, the Caribbean, Spain and Portugal

Non-profit academic project, developed under the open access initiative

# Bilateral low origin of testicular artery: a case report

## *Origem bilateral baixa de artéria testicular: relato de caso*

Satheesha Nayak Badagabettu<sup>1</sup>, Swamy Ravindra Shantakumar<sup>1</sup>, Surekha Devadas Shetty<sup>1</sup>, Gayathri Prabhu<sup>1</sup>

### Abstract

The testicular artery is frequently subjected to radiographic imaging techniques such as angiography for diagnosis and treatment of conditions like epididymitis, testicular torsion, tumor, hematoma, and hydrocele and in cases of undescended testis. Radiologists and surgeons should therefore be aware of testicular artery variants. Although there are numerous studies and case reports that mention testicular artery variants, this is probably the first case, reporting a bilateral low origin of the testicular artery and discussing its probable embryological etiology.

**Keywords:** testicular artery; low origin; angiography; variation.

### Resumo

A artéria testicular é frequentemente examinada por técnicas de imagem como angiografia, para o diagnóstico e tratamento de condições como epididimite, torsão testicular, tumor, hematoma e hidrocele, e também em casos de criptorquidia. Sendo assim, radiologistas e cirurgiões devem estar cientes de variantes anatômicas da artéria testicular. Embora numerosos estudos e relatos de caso mencionem variantes da artéria testicular, este provavelmente é o primeiro caso a descrever origem bilateral baixa da artéria testicular e a discutir sua provável etiologia embriológica.

**Palavras-chave:** artéria testicular; origem baixa; angiografia; variação.

<sup>1</sup> Manipal University, Melaka Manipal Medical College, Department of Anatomy, Manipal, Karnataka, India.

Financial support: None.

Conflicts of interest: No conflicts of interest declared concerning the publication of this article.

Submitted: March 22, 2017. Accepted: May 15, 2017.

The study was carried out at Melaka Manipal Medical College, Manipal University, Manipal, Karnataka, India.

## INTRODUCTION

The testes are supplied by testicular arteries that arise from the ventral aspect of the abdominal aorta, at the level of the second lumbar vertebra, just below the origin of the renal arteries (Figure 1).<sup>1</sup> They descend obliquely behind the peritoneum to reach the pelvic cavity.<sup>2</sup> Variant origins of the testicular artery have been reported by several authors.<sup>1</sup> Knowledge of such variations is important from a developmental perspective, for research interest, and for avoiding

diagnostic complications during radiological examination or during surgical approach in the region.<sup>2</sup> We report here a rare variation in which bilateral testicular arteries had a low origin.

## CASE REPORT

During routine abdomen dissection class for undergraduate medical students, we came across a variant testicular artery origin in the cadaver of an adult male aged approximately 60 years. Both the testicular arteries had a low origin from the abdominal aorta, at a level corresponding to the third lumbar vertebra. (Figures 2 and 3). The left testicular artery arose from the left lateral edge of the aorta and the right testicular artery arose from the ventral aspect of the abdominal aorta, just above the origin of the inferior mesenteric artery. The left colic branch of the inferior mesenteric artery ran towards the left side, passing in front of the left testicular artery and behind the left testicular vein. All other vessels and structures appeared to be normal.

## DISCUSSION

There are a number of studies and reports in the literature regarding testicular artery variants. Anomalies of the testicular artery in terms of origin, course, and number were observed in 8.8 and 4.7 percent of cases in two studies, most of them with high origin.<sup>2,3</sup> The variations reported include double testicular

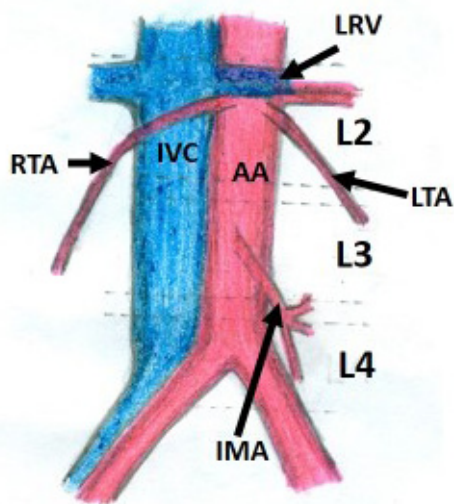

**Figure 1.** Schematic diagram showing the normal right and left testicular artery (RTA & LTA) originating from the abdominal aorta (AA) at the level of the second lumbar vertebra, just below the renal vessels. IMA, inferior mesenteric artery; IVC, inferior vena cava; RTV, right testicular vein.

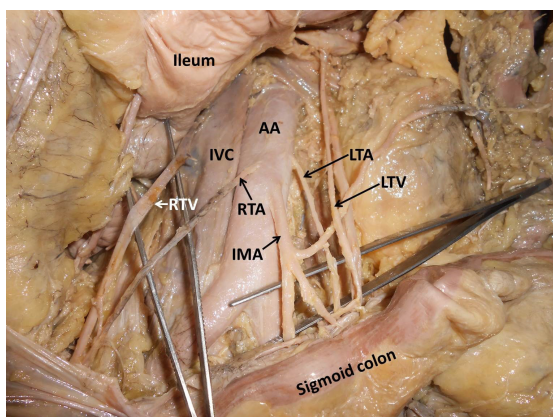

**Figure 2.** Dissection of posterior abdominal wall showing the major vessels along with the variant right and left testicular arteries (RTA & LTA) originating from the abdominal aorta (AA) just above the origin of the inferior mesenteric artery (IMA). IVC, inferior vena cava; LRV, left renal vessels.

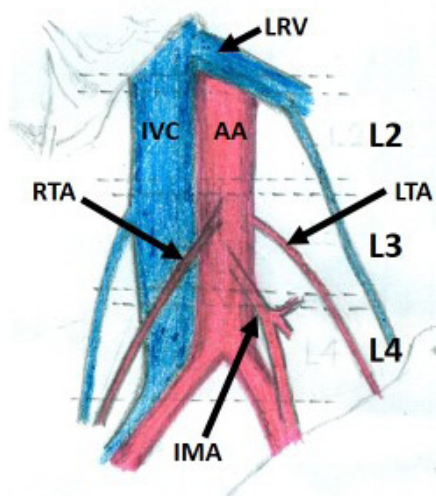

**Figure 3.** Schematic diagram showing the low origin of right and left testicular arteries (RTA & LTA) from the abdominal aorta (AA) at the level of the third lumbar vertebra, just above the origin of the inferior mesenteric artery (IMA). IMA, inferior mesenteric artery; IVC, inferior vena cava; LRV, left renal vessels.

arteries, common origin of both testicular arteries, absence of one testicular artery, a higher origin than normal, or origin from the lumbar artery, renal artery, polar renal arteries, middle or superior suprarenal arteries, common or internal iliac arteries, or superior epigastric artery.<sup>3</sup> According to Machnicki et al., variations of the testicular artery in both fetuses and adults can be classified into four types by origin: Type A - single testicular artery arising from the aorta, Type B - single testicular artery arising from the renal artery, Type C - two testicular arteries arising from the aorta supplying the same testis, Type D - two testicular arteries, one arising from the aorta and the other arising from the renal artery, supplying the same testis.<sup>4</sup> Pai et al. found a variant testicular artery in 14.7% of cases in a cadaveric study. A variant testicular artery originated from an inferior polar artery in five cases, from a renal artery in one case, there were three cases of high origin of the artery, and one case of double testicular artery.<sup>5</sup>

In human fetuses, variations in the origin of the gonadal arteries can be classified into four types: Type 1: from the suprarenal artery, Type 2: from the renal artery, Type 3: high origin from the abdominal aorta near the renal artery level, Type 4A: duplication of the testicular arteries, and Type 4B: two right testicular arteries from different vessels.<sup>2</sup>

Numerous case reports of variant testicular artery origins have been published, most of them mentioning high origin. Bergman et al. reported two variant origins of testicular arteries; one from the renal artery, the other from the inferior polar renal artery from the abdominal aorta.<sup>6</sup> A testicular artery originating 1 cm above the origin of the inferior phrenic artery was reported by Shinohara et al.<sup>7</sup> A similarly high origin has been reported by other authors as well.<sup>8-10</sup> A case in which the left testicular artery was entrapped between two divisions of left renal veins has also been reported.<sup>11</sup>

According to Felix, nine lateral mesonephric arteries of the embryo can be divided into three groups, namely: cranial, middle, and caudal. Any one of these nine lateral mesonephric arteries may eventually become the gonadal artery, although it commonly arises from the caudal group. The existence of a high-positioned gonadal artery has been explained as persistence of a mesonephric artery from the cranial part.<sup>12</sup> However, in the present case, persistence of the most caudal mesonephric artery may have led to formation of a low testicular artery origin.

Selective injection into the testicular artery for magnification angiography of testicular artery is performed in patients with a variety of different lesions of the scrotal structures, such as epididymitis,

testicular torsion, tumor, hematoma, and hydrocele.<sup>13</sup> Magnification testicular angiography can be used to study the vascular anatomy of the testis for diagnosis and determination of the characteristics, location, and nature of both intra and extra testicular masses.<sup>14</sup> Diagnostic clinicians and surgeons may come across low origin of testicular artery during angiography for radiological diagnosis and treatment of undescended testis or cryptorchidism.<sup>15,16</sup>

It has been reported that hemorrhagic complications following retroperitoneal operation are possible in cases of gonadal vascular variations.<sup>17,18</sup> The present case of low origin of testicular artery could lead to iatrogenic injuries during lower abdominal surgeries. In our survey of the literature, we did not find any reports of bilateral low origin of testicular arteries. While there are reports on variant origins of testicular arteries, the present case of low origin can be considered an extremely rare variation of the testicular artery.

## CONCLUSION

To the best of our knowledge, this is the first report of bilateral low origin of testicular arteries, which can be clinically and embryologically important.

## REFERENCES

1. Singh R, Jaiswal A, Shamal SN, Singh SP. Variation in the origin of the testicular arteries and drainage of the right testicular vein. *Int J Morphol*. 2011;29(2):614-6. <http://dx.doi.org/10.4067/S0717-95022011000200052>.
2. Çiçekcibaşı AE, Salbacak A, Seker M, Ziyilan T, Büyükmumcu M, Uysal II. The origin of gonadal arteries in human fetuses: anatomical variations. *Ann Anat*. 2002;184(3):275-9. PMID:12056759. [http://dx.doi.org/10.1016/S0940-9602\(02\)80126-1](http://dx.doi.org/10.1016/S0940-9602(02)80126-1).
3. Paraskevas GK, Ioannidis O, Raikos A, et al. High origin of a testicular artery: a case report and review of the literature. *J Med Case Reports*. 2011;5(1):75. PMID:21345184. <http://dx.doi.org/10.1186/1752-1947-5-75>.
4. Machnicki A, Grzybiak M. Variations in testicular arteries in fetuses and adults. *Folia Morphol*. 1997;56(4):277-85. PMID:9635363.
5. Pai MM, Vadgaonkar R, Rai R, et al. A cadaveric study of the testicular artery in the South Indian population. *Singapore Med J*. 2008;49(7):551-5. PMID:18695863.
6. Bergman RA, Cassel MD, Sahinoglu K, Heidger PM Jr. Human doubled renal and testicular arteries. *Ann Anat*. 1992;174(4):313-5. PMID:1416060. [http://dx.doi.org/10.1016/S0940-9602\(11\)80292-X](http://dx.doi.org/10.1016/S0940-9602(11)80292-X).
7. Shinohara H, Nakatani T, Fukuo Y, Morisawa S, Matsuda T. Case with highpositioned origin of the testicular artery. *Anat Rec*. 1990;226(2):264-6. PMID:2301743. <http://dx.doi.org/10.1002/ar.1092260216>.
8. Onderoğlu S, Yüksel M, Arik Z. Unusual branching and course of the testicular artery. *Ann Anat*. 1993;175(6):541-4. PMID:8297041. [http://dx.doi.org/10.1016/S0940-9602\(11\)80219-0](http://dx.doi.org/10.1016/S0940-9602(11)80219-0).
9. Brohi RA, Sargon MF, Yener N. High origin and unusual suprarenal branch of a testicular artery. *Surg Radiol Anat*. 2001;23(3):207-8. PMID:11490935. <http://dx.doi.org/10.1007/s00276-001-0207-7>.

10. Ozan H, Gümüşalan Y, Önderoğlu S, Simşek C. High origin of gonadal arteries associated with other variations. *Ann Anat.* 1995;177(2):156-60. PMID:7741277. [http://dx.doi.org/10.1016/S0940-9602\(11\)80066-X](http://dx.doi.org/10.1016/S0940-9602(11)80066-X).
11. Satheesha NB. Abnormal course of left testicular artery in relation to an abnormal left renal vein: a case report. *Kathmandu Univ Med J.* 2007;5(1):108-9. PMID:18603997.
12. Felix W. Mesonephric arteries (aa. mesonephricae). In: Keibel F, Mall FP, editors. *Manual of Human Embryology*. Philadelphia: Lippincott; 1912. p. 820-5. vol. 2.
13. Nordmark L, Nyberg G. Angiography of the testicular artery. IV. Magnification angiography in intrascrotal abnormalities. *Acta Radiol Diagn.* 1979;20(2):353-68. PMID:495183. <http://dx.doi.org/10.1177/028418517902000207>.
14. Korman M, Nordmark L. Angiography of the testicular artery. III. Testis and epididymis analysed with a magnification technique. *Acta Radiol Diagn.* 1977;18(6):625-33. PMID:343507. <http://dx.doi.org/10.1177/028418517701800603>.
15. Domellöf L, Hjälmås K, Nordmark L, Nyberg G. Angiography of the testicular artery as a diagnostic aid in boys with nonpalpable testis. *J Pediatr Surg.* 1978;13(6):534-6. PMID:30810. [http://dx.doi.org/10.1016/S0022-3468\(78\)80324-8](http://dx.doi.org/10.1016/S0022-3468(78)80324-8).
16. Yeung CK, Tam YH, Chan YL, Lee KH, Metreweli C. A new management algorithm for impalpable undescended testis with gadolinium enhanced magnetic resonance angiography. *J Urol.* 1999;162(3):998-1002. PMID:10458420. [http://dx.doi.org/10.1016/S0022-5347\(01\)68046-7](http://dx.doi.org/10.1016/S0022-5347(01)68046-7).
17. Ravary V, Cussenot O, Desgrandchamps F, et al. Variations in arterial blood supply and the risk of hemorrhage during percutaneous treatment of lesions of the pelviureteral junction obstruction: Report of a case of testicular artery arising from an inferior polar renal artery. *Surg Radiol Anat.* 1993;15(4):355-9. PMID:8128346. <http://dx.doi.org/10.1007/BF01627892>.
18. Klemm P, Frober R, Kohler C, Schneider A. Vascular anomalies in the paraaortic region diagnosed by laparoscopy in patients with gynaecologic malignancies. *Gynecol Oncol.* 2005;96(2):278-82. PMID:15661208. <http://dx.doi.org/10.1016/j.ygyno.2004.09.056>.

#### Correspondence

Swamy Ravindra Shantakumar  
Department of Anatomy, Melaka Manipal Medical College, Manipal University, Manipal  
Madhav nagar  
Manipal 576104 - Karnataka, India  
Tel.: +09986869220  
E-mail: ravindrammmc@gmail.com

#### Author information

SNB - PhD, Professor MSc (Anatomy), Department of Anatomy, Melaka Manipal Medical College, Manipal University.  
SRS - Senior grade lecturer, MSc (Anatomy), Department of Anatomy, Melaka Manipal Medical College, Manipal University.  
SDS - Senior grade lecturer, MSc (Anatomy), Department of Anatomy, Melaka Manipal Medical College, Manipal University.  
GP - Senior grade lecturer, MSc (Anatomy), Department of Anatomy, Melaka Manipal Medical College, Manipal University.

#### Author contributions

Conception and design: SNB  
Analysis and interpretation: SNB, SRS  
Data collection: SDS, GP  
Writing the article: SRS  
Critical revision of the article: SNB  
Final approval of the article\*: SNB, SRS, SDS, GP  
Statistical analysis: N/A.  
Overall responsibility: SNB, SRS

\*All authors have read and approved of the final version of the article submitted to J Vasc Bras.