



Dementia & Neuropsychologia

ISSN: 1980-5764

demneuropsych@uol.com.br

Associação Neurologia Cognitiva e do
Comportamento
Brasil

Engelhardt, Elias; Madeira Moreira, Denise; Laks, Jerson
Vascular dementia and the cholinergic pathways
Dementia & Neuropsychologia, vol. 1, núm. 1, enero-marzo, 2007, pp. 2-9
Associação Neurologia Cognitiva e do Comportamento
São Paulo, Brasil

Available in: <http://www.redalyc.org/articulo.oa?id=339528997005>

- How to cite
- Complete issue
- More information about this article
- Journal's homepage in redalyc.org



Scientific Information System
Network of Scientific Journals from Latin America, the Caribbean, Spain and Portugal
Non-profit academic project, developed under the open access initiative

Vascular dementia and the cholinergic pathways

Elias Engelhardt¹, Denise Madeira Moreira², Jerson Laks³

Abstract – Vascular cognitive impairment/vascular dementia have been the subject of a large number of studies, due to their high prevalence and broad preventive and compensatory therapeutic potential. The knowledge of the cerebral anatomy correlated to the vascular territories of irrigation enables understanding of clinical manifestations, as well as classification into the several types of syndromic presentations. The central cholinergic system exercises important neuromodulatory functions on cerebral circuits related to cognitive and behavioral integration, as well as on vasomotor control related to cerebral blood flow adjustments. The acquisition of data on the anatomy of the cholinergic pathways, including the localization of the nuclei of the basal prosencephalon and the routes of their projections, established an important milestone. The knowledge of the vascular distribution and of the trajectories of the cholinergic pathways allows identification of the strategic points where a vascular lesion can cause interruption. The ensuing denervation leads to cholinergic hypofunction in the involved territories. This information proves important to better evaluate the sites of vascular lesions, emphasizing their strategic localizations in relation to the cholinergic pathways, and offering more robust foundations for treatment aiming at enhancing cholinergic activity.

Key words: anatomy, vascular dementia, cognitive impairment, cholinergic fibers.

Demência vascular e as vias colinérgicas

Resumo – Comprometimento cognitivo vascular/demência vascular vem sendo objeto de numerosos estudos, levando em conta sua alta prevalência e as amplas possibilidades terapêuticas preventivas e compensatórias. O conhecimento da anatomia cerebral correlacionado aos territórios vasculares de irrigação permite a compreensão das manifestações clínicas, assim como a classificação dos diversos tipos de apresentações sindrômicas. O sistema colinérgico central exerce funções neuromoduladoras importantes dos circuitos relacionados à integração cognitiva e comportamental, além do controle vasomotor relacionado aos ajustes do fluxo sanguíneo cerebral. A obtenção de dados sobre a anatomia das vias colinérgicas, incluindo a localização dos núcleos do prosencéfalo basal e os trajetos das suas projeções, estabeleceu um marco importante. O conhecimento da distribuição vascular e do percurso das vias colinérgicas permite identificar pontos estratégicos onde a lesão vascular pode causar sua interrupção. A desnervação que se segue causa hipofunção colinérgica dos territórios acometidos. Essas informações são importantes para melhor avaliar os locais das lesões vasculares, enfatizando suas localizações estratégicas em relação às vias colinérgicas, oferecendo, desse modo, bases mais sólidas para o tratamento que visa aumentar a atividade colinérgica.

Palavras-chave: anatomia, demência vascular, comprometimento cognitivo, fibras colinérgicas.

The study of cholinergic hypofunction in Alzheimer's disease (AD) is already more than two decades old, and has recently been extended to other dementing illnesses, such as the Lewy body diseases (dementia with Lewy bodies, dementia and Parkinson's disease) and vascular dementia (VaD). This knowledge underpins the widely known cholinomimetic treatment strategy, with the effi-

cient use of cholinesterase inhibitors¹⁻⁴. Degeneration of the cholinergic nuclei of the basal prosencephalon (BP) and the derangement of their projections making up the cholinergic pathways can be seen in several primary dementing diseases.

Lesions of the BP and/or of the cholinergic pathways can be found at varied points of their course in VaD. The

¹MD, PhD, Cognitive and Behavioral Neurology Unit-INDC/UFRJ. ²MD, PhD, Neuroradiology Unit-INDC/UFRJ, Radiology Unit of PróCardíaco-RJ Hospital. ³MD, PhD, Coordinator of CDA-IPUB/UFRJ.

Dr. Elias Engelhardt – Av. Nossa Senhora de Copacabana, 749/708 - 22050-000 Rio de Janeiro RJ - Brazil. E-mail: eliasz@centroin.com

same can be seen in mixed presentations, the most commonly described being AD+CVD and MD (AD+VaD)⁵.

The knowledge of the cholinergic system, both in normal and pathological states, is important to fully understand how the cholinergic treatment strategy works in VaD and what benefits it offers.

The cholinergic nuclei of the basal prosencephalon

The central cholinergic system is made up of several clusters of neurons distributed across different levels of the brain. The BP lies in the basal part and comprises four clusters or groups of cholinergic neurons, the large nucleus basalis of Meynert (nbM) being among them. The others include the medial nucleus of the septum (nmS) and the nuclei of the diagonal band of Broca, along with the vertical (ndbBvl) and the horizontal (ndbBhl) limbs⁶⁻⁷.

The groups of cholinergic neurons in these nuclei are named according to the Ch nomenclature, and are found in nmS (Ch1), in ndbBvl (Ch2), in ndbBhl (Ch3), and in nbM (Ch4)^{6,8}.

The nmS plus ndbBvl comprise about 20 000 neurons, with 3 200 cholinergic neurons, in each hemisphere⁹⁻¹⁰. The nbM has about 200 000 neurons in each hemisphere, subdivided into sectors related with particular cortical areas, in approximately a mediolateral and anteroposterior topography^{11-13,6,14-15}.

All cholinergic neurons express acetylcholinesterase (AChE) and choline acetyltransferase (ChAT). The Ch1-Ch4 clusters differ by the presence of neurons (about 90%) containing the nerve growth factor receptor (NGFr), tirosine kinase (TRKa) and the neurotrophine receptor (p75NTR), not found in cholinergic neurons at other levels⁶.

The cholinergic system and its functions

The central cholinergic system exercises important functions including neuromodulation of brain circuits related to cognitive and behavioral integration¹⁶⁻²⁰ and to vasomotor control.

Vasomotor control is related to modulation of brain blood flow, exerted through two mechanisms:

- (i) circumscribed enhancement of perfusion related to increased neural activity in a given area caused by cholinergic stimulation, corresponding to 'functional hyperemia' resulting from neurovascular metabolic coupling²¹ and
- (ii) vasodilator action on arteries of varied caliber, mainly on terminal ramifications (arterioles, capillaries) ac-

complished through muscarinic receptors localized close to astrocytic terminations (gliovascular complexes) with liberation of nitric oxide to the smooth muscular fibers and pericytes²²⁻²⁵.

Vasomotor control has been studied in animal models, where vasodilatation was shown by cholinergic stimulation^{22,26-29}. An increase of perfusion was also seen in normal subjects and patients with AD or VaD with PET and SPECT imaging related to cholinergic intervention (use of cholinesterase inhibitors)^{5,30-34}.

Thus, this double activity, tissular and vascular, makes the cholinergic system important in normal functional condition. On the other hand, its hypofunction becomes an important target for interventions aiming to enhance its modulatory activity.

The anatomy of the cholinergic pathways

The projections from the BP cholinergic groups are directed toward several subcortical and cortical brain regions^{6,8-10,12,35-39}.

The projections to the hippocampal formation and entorhinal cortex originate mainly from Ch1-Ch2 and have a route that accompanies the fornix. The terminals reach mainly the CA2-CA4 sectors of the hippocampus and the dentate gyrus, with a lesser density to sector CA1 and subiculum.

The Ch3 group is directed to olfactory areas, reached through the medial prosencephalic fascicle.

The projections to other regions of the cortex originate in the Ch4 group and constitute two bundles, the medial and the lateral. Fibers detach from these bundles and supply subcortical regions and cerebral cortex.

The *medial cholinergic pathway* originates from the nbM, passes through the white matter of the straight and medial orbital gyri, around the rostrum of the corpus callosum and accompanies the cingulum bundle until the splenium, where it continues to the retrosplenial white matter. This pathway supplies ramifications to the medial orbitofrontal, subcallosal, cingulate, pericingulate, and retrosplenial cortical regions.

The *lateral cholinergic pathway* arises from the nbM and forms a compact bundle that subdivides in the capsular and perisylvian divisions that run through the external capsule and the claustrum, ramify widely in the centrum semiovale and subcortical white matter, and distribute fibers to the inferior frontal, frontoparietal operculum, temporal, insular, and para-hippocampal neocortex. The amygdala also receives fibers from the lateral pathway.

The cortical layers of all cytoarchitectonic regions present a dense cholinergic innervation. The density of

Table 1. Brain cholinergic system – cholinergic groups, main projections and most important destinations of the basal prosencephalon.

Basal prosencephalon – nuclei		Bundles/fascicles	Destination
Medial nucleus of septum (Ch1)	nmS	fornix	hippocampal formation
nucleus of diagonal band of Broca – vertical limb (Ch2)	ndbBvl		entorhinal cortex
			retrosplenial cortex
		medial prosencephalic	hypothalamus
Nucleus of the diagonal band of Broca – horizontal limb (Ch3)	ndbBhl	medial prosencephalic	olfactory bulb
basal nucleus of Meynert (Ch4)	nbM	ansa peduncularis	amygdala
		(ventral amigdalofugal)	
		medial pathway	<i>alo- and mesocortex</i>
			medial orbitofrontal, subcallosal, cingulate, pericingulate, retrosplenial
		lateral pathway	<i>neocortex</i>
			inferior frontal, dorsal frontoparietal, frontoparietal opercular, temporal (superior, middle and inferior), insular, inferotemporal, para-hippocampal

Figure 1. Basal prosencephalon and projections.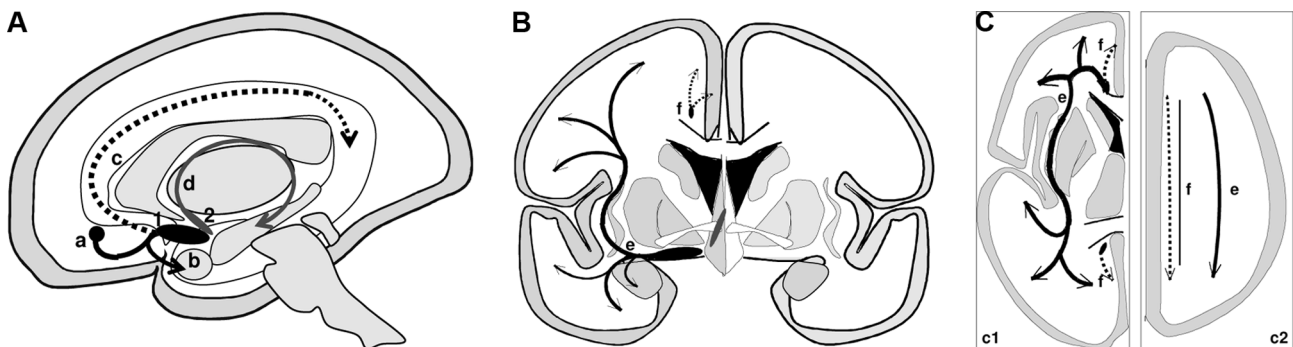

(A) Sagittal scheme of the brain to localize the nuclei of BP and their main projections. (B) Coronal schema with localization of medial and lateral cholinergic pathways. (C) Axial schemata, two levels (c1, basal ganglia level; c2, supracallosal level), with localization of medial and lateral cholinergic pathways. 1=nmS (Ch1)+ndbBvl (Ch2); 2=nbM (Ch4). a) lateral pathway projection to the amygdala; b) lateral pathway, initial part of the main projection; c) medial pathway and its course in the cingulum; d) septo-hippocampal projection; e) lateral path (black-continuous) in its external capsule-claustrum course; f) medial path (black-interrupted) in its cingulum course.

the cholinergic axons is higher in the more superficial cortical layers (I, II, and superior parts of layer III). There is a significant difference in the global density of the cholinergic axons among the several cytoarchitectonic regions. The highest fiber density is observed in the central limbic structures, such as the hippocampal formation and amygdala, followed by the cortical paralimbic areas, entorhinal and cingulate cortex; the cholinergic innervation of the

unimodal and heteromodal associative areas is of intermediary density, while that of the primary sensory areas is the lowest^{6,12,18} (Table 1, Figures 1 and 2). The cortical cholinergic axons are mainly amyelinic and establish symmetric and asymmetric synapses with a large number of cortical and subcortical neurons. It is likely that part of the released ACh and the action it exerts is extra-synaptic, reaching neurons and neuroglia relatively distant from

Table 2. Territories of the cerebral arteries related to cholinergic structures or their routes.

Artery	Territory
ACA	BP (Ch3 and Ch4-pt), septal region, frontal (basal), subcallosal area, cingulum, centrum semiovale (pt)
MCA	BP (Ch4-pt), claustrum, external and extreme capsules, centrum semiovale (pt)
PCA	centrum semiovale (pt)
AChA	BP (pt)
ACoA	BP (Ch1 e Ch2), septum, subcallosal area, cingulum (anterior pt), fornix (columns)
PCoA	—

ACA, anterior cerebral artery; MCA, middle cerebral artery; PCA, posterior cerebral artery; AChA, anterior choroidal artery; ACoA, anterior communicating artery; PCoA, posterior communicating artery; BP, basal prosencephalon; pt, part.

the site of neurotransmitter release by diffusion (volume transmission)⁴⁰⁻⁴³.

The cholinergic pathways and the cerebral vascular territories

The cholinergic projections of the septo-hippocampal path present a fairly compact constitution, running through the fornix to reach the hippocampal formation. The Meynert-cortical projections present a relatively compact origin, but once outside the basal ganglia territory, at the level of the centrum semiovale, the lateral pathway presents a fanlike distribution to reach their destination areas, while the medial pathway runs mainly through the cingulum and distributes ramifications along its route³⁸.

The main cerebral arteries – anterior cerebral artery (ACA), middle cerebral artery (MCA), anterior communicating artery (ACoA), posterior communicating artery (PCoA), anterior choroidal artery (AChA) – provide irrigation of the territories where the cholinergic projections travel^{5,46-51} (Table 2, Figure 2).

The cholinergic pathways and cerebrovascular disease

Ischemic or hemorrhagic processes represent the several cerebrovascular pathologies that can cause tissue damage and interruption of the cholinergic pathways. The ischemic processes cause territorial infarcts, watershed infarcts, lacunes, white matter demyelination, affecting areas of varied size⁵²⁻⁵⁶. It is possible to localize the points where lesions can interrupt these pathways by considering the routes of the cholinergic pathways³⁸ and the vascular territories (Table 2, Figure 2, Figure 3).

The lesions of the BP, severely affecting the septal area and/or the nbM, can occur due to ischemia in the territories of the ACA, ACoA and MCA. The projection of the septal area to the hippocampal formation, via the fornix,

Figure 2. Coronal schema of the brain – the cholinergic pathways (left side) (medial path=black-interrupted; lateral path=black-continuous) and the limits of the main vascular territories (right side).

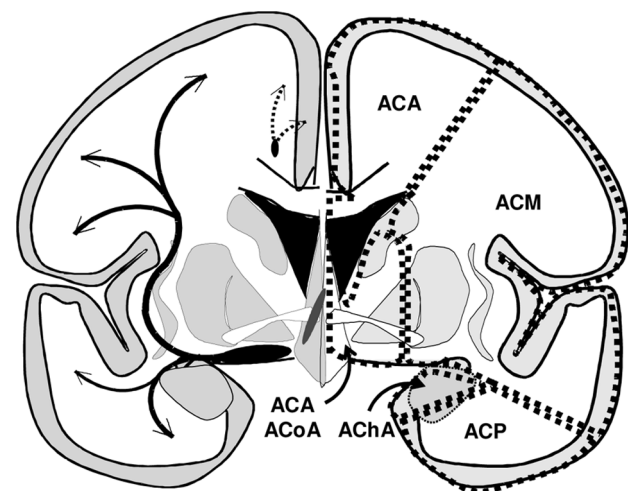

ACA, anterior cerebral artery; MCA, middle cerebral artery; PCA, posterior cerebral artery; ACoA, anterior communicating artery; AChA, anterior choroidal artery.

can be interrupted by lesions in the territory of the ACoA. The interruption of the wide Meynert-cortical projections may stem from a variety of lesion sites. The main medial pathway can be interrupted at any point of its route in the cingulum due to pathology in the ACA and ACoA territories, while the ramifications of this pathway, with a more radiating distribution, can be injured in territories of the same arteries at a variety of points. The main lateral pathway can be affected in its sublenticular and paralenticular route (external capsule and claustrum) due to lesions in the territories of the ACA, ACoA and MCA, and its wide and fanlike course

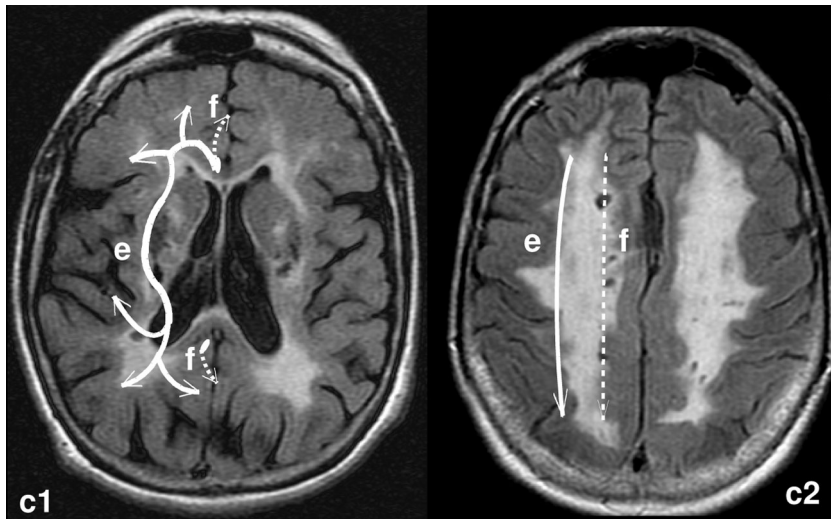

Figure 3. RM-FLAIR. Axial sections of the brain of a case with extensive subcortical demyelination. The cholinergic pathways are depicted to the left side (medial path= white-interrupted, lateral path=white continuous) on two levels (similar to Figure 1C).

can be affected in the white matter of the centrum semiovale, irrigated mainly by the ACA, MCA and PCA (Figure 2C, Figure 3).

Two neuropathologic studies indicate a relationship between CVD and the interruption of these pathways, besides the anatomic relations between the cholinergic pathways and the vascular territories.

One of these studies was conducted using brain tissue from a patient with CADASIL (cerebral autosomic dominant arteriopathy with subcortical infarcts and leukoencephalopathy), a disease that can be considered a model for pure CVD (VaD). The material was stained with a histochemical technique to show AChE revealing cholinergic denervation in several cortical areas, except for the hippocampal formation and entorhinal cortex. Even in the more affected areas a number of AChE positive fibers were seen. The cholinergic neurons of the nbM were undamaged, as verified by techniques for NGFr and AChE⁵⁷.

The other study was performed using brain tissue of patients with VaD of the Binswanger subtype. The material was stained with histochemical and immunohistochemical techniques to show AChE and ChAT. This material revealed severe reduction of AChE and ChAT positive fibers in the external capsule and claustrum, in comparison to controls. The nbM had large neurons preserved, but showed some chromatolytic changes and numerical reduction.

A neuroimage-neuropathological correlation was possible for some of the patients. MRI showed hyperintensities in the frontal periventricular white matter, extending to the subinsular white matter (where the external capsule is found). The brains of the same patients at autopsy showed loss of myelin in the corresponding regions⁵⁸. Therefore, underpinned by these two paradig-

matic studies, we can state that CVD may cause interruption of segments of the cholinergic pathways, leading to denervation and consequent cholinergic hypofunction of the affected territories.

Cholinergic hypofunction, variable according to the lesioned segment of the cholinergic pathways, causes integrative dysfunction of the target brain structures and disturbances of vasomotor control with consequent reduction in brain blood flow of the affected areas^{5,59}. These functional data gave rise to the proposal of a 'cholinergic neurovascular hypothesis'²².

Recently, two studies were dedicated to the relationship between the cholinergic pathways and the white matter hyperintensities, correlated to the clinical manifestations of VCI/VaD, with the aim of staging scales. These proposals relate the white matter lesions with their localization in relation to the cholinergic pathways. The staging was graduated according to the visually evaluated extension, and number of lesions localized, along the anatomical known routes of the cholinergic pathways. One of these rating scales classified the lesions in the cholinergic pathways as minimal (absence of lesions in nbM and absence of hyperintensities in medial pathway or external capsule), moderate (lesions in external capsule plus in lateral pathway) and severe (nbM infarction or external capsule plus lateral pathway hyperintensities or large hyperintensities in lateral pathway or hyperintensities in both lateral and medial pathways)⁶⁰. The other, more detailed rating, proposes an evaluation on 4 slices (low external capsule, high external capsule, corona radiata and centrum semiovale), separated into 10 regions. The severity of white matter lesions was visually rated on a 3-point scale (0-3) for each region, and weighted (1-4) to account for the decreasing concentration of cholin-

gic fibers as they project and fan out in the white matter⁶¹. The results of these studies suggest that the localization of the hyperintensities in the white matter holds special importance, considering that some of these may occur at strategic points and may be related to measurable clinical manifestations^{60,61}.

Thus, the knowledge of the anatomy of the cholinergic pathways and their relation to those vascular territories where an interruption can occur, allied to the consequent clinical manifestations, enable better evaluation of CVD clinical expression. It may also be able to lend a more solid basis for treatment strategies, such as the cholinergic approach.

Conclusion

CVD can cause clinical symptoms defining VCI/VaD according to its extension and localization. Two mechanisms play a role: one corresponding to tissue lesions of cortical areas and subcortical regions, including white matter responsible for disconnection related manifestations, while the other is related to the interruption of the cholinergic pathways at various localizations along their routes, producing manifestations consequent to cholinergic denervation which result in a hypocholinergic state of the affected territories.

Knowledge of cognitive-behavioral and vasomotor functions of the cholinergic system, allied to that of the anatomical localization of the course of its pathways, is important to better assess the sites of vascular lesion. Such knowledge permits strategic points of the cholinergic pathways to be highlighted and provides more solid bases for use of cholinergic therapeutic strategies.

Acknowledgement – To Luzinete N.O. Alvarenga for editorial assistance.

References

1. Bartus RT, Dean RL, Beer, Lippa AS. The cholinergic hypothesis of geriatric memory dysfunction. *Science* 1982; 217:408-417.
2. Bartus RT. On neurodegenerative diseases, models, and treatment strategies: lessons learned and lessons forgotten a generation following the cholinergic hypothesis. *Exp Neurol* 2000;163:495-529.
3. Birks J. Cholinesterase inhibitors for Alzheimer's disease. *Cochrane Database Syst Rev*; 2006.
4. Engelhardt E, Brucki SM, Cavalcanti JLS, Forlenza OV, Laks J, Vale FAC. Tratamento da doença de Alzheimer: recomendações e sugestões do Departamento Científico de Neurologia Cognitiva e do Envelhecimento da Academia Brasileira de Neurologia. *Arq Neuropsiquiatr* 2005;63:1104-1112.
5. Román GC, Kalaria RN. Vascular determinants of cholinergic deficits in Alzheimer's disease and vascular dementia. *Neurobiol Aging* (in press).
6. Mesulam MM. Structure and function of cholinergic pathways in the cerebral cortex, limbic system, basal ganglia, and thalamus of the human brain. In: Bloom FE, Kupfer DJ, editors. *Psychopharmacology: The Fourth Generation of Progress*. New York: Raven Press; 1995:135-146.
7. Mufson EJ, Ginsberg SD, Ikonomic MD et al. Human cholinergic basal forebrain: chemoanatomy and neurological dysfunction. *J Chem Neuroanat* 2003;26:233-242.
8. Nieuwenhuys R. Chemoarchitecture of the brain. Berlin: Springer-Verlag; 1985:7-11.
9. Gertz HJ, Cervos-Navarro J, Ewald V. The septo-hippocampal pathway in patients suffering from senile dementia of Alzheimer's type. Evidence for neuronal plasticity? *Neurosci Lett* 1987;76:228-232.
10. Fujishiro H, Umegaki H, Isojima D et al. Depletion of cholinergic neurons in the nucleus of the medial septum and the vertical limb of the diagonal band in dementia with Lewy bodies. *Acta Neuropathol* 2006;111:109-114.
11. Arendt T, Bigl V, Tennstedt A et al. Neuronal loss in different parts of the nucleus basalis is related to neuritic plaque formation in cortical target areas in Alzheimer's disease. *Neuroscience* 1985;14:1-14.
12. Geula C, Mesulam MM. Cholinergic Systems in Alzheimer's Disease. In: Terry RD, Katzman R, Bick KL, Sisodia SS, editors. *Alzheimer Disease*, 2nd ed, Philadelphia: Lippincott Williams & Wilkins; 1999:269-292.
13. McGeer PL, McGeer EG, Suzuki J et al. Aging, Alzheimer's disease, and the cholinergic system of the basal forebrain. *Neurology* 1984;34:741-745.
14. Mesulam M, Geula C. Nucleus Basalis (Ch4) and cortical cholinergic innervation in the human brain: observations based on the distribution of acetylcholinesterase and choline acetyltransferase. *J Comp Neurol* 1988;275:216-240.
15. Page KJ, Sofroniew MV. The ascending basal forebrain cholinergic system. *Prog Brain Res* 1996;107:513-22.
16. Everitt B, Robbins TW. Central cholinergic systems and cognition. *Ann Rev Psychol* 1997;48:649-684.
17. Gold PE. Acetylcholine modulation of neural systems involved in learning and memory. *Neurobiol Learn Mem* 2003;80:194-210.
18. Mesulam M. The cholinergic lesion of Alzheimer's disease: pivotal factor or side show. *Learn Mem* 2004;11:43-49.
19. Minger SL, Esiri MM, McDonald B, et al. Cholinergic deficits contribute to behavioral disturbances in patients with dementia. *Neurology* 2000; 55:1460-1467.
20. Sarter M, Bruno JP. Cognitive functions of cortical acetylcholine: toward a unifying hypothesis. *Brain Res Brain Res Rev* 1997; 23:28-46.

21. Iadecola C. Neurovascular regulation in the normal brain and in Alzheimer's disease. *Nat Rev Neurosci* 2004;5:347-360.
22. Claassen JAHR, Jansen WMM. Cholinergically mediated augmentation of cerebral perfusion in Alzheimer's disease and related cognitive disorders: The cholinergic-vascular hypothesis. *J Gerontol Med Sci* 2006;61:267-271.
23. Elhusseiny A, Cohen Z, Olivier A, et al. Functional acetylcholine muscarinic receptor subtypes in human brain microcirculation: identification and cellular localization. *J Cereb Blood Flow Metab* 1999;19:794-802.
24. Luiten PGM, de Jong Givan, der Zee EA, van Dijken H. Ultrastructural localization of cholinergic muscarinic receptors in rat brain cortical capillaries. *Brain Res* 1996; 720: 225-229.
25. Tong XK, Hamel E. Regional cholinergic denervation of cortical microvessels and nitric oxide synthase-containing neurons in Alzheimer's disease. *Neuroscience* 1999;92:163-174.
26. Barbelivien A, Bertrand N, Besret L, et al. Neurochemical stimulation of the rat substantia innominata increases cerebral blood flow (but not glucose use) through the parallel activation of cholinergic and non-cholinergic pathways. *Brain Res* 1999; 840:115-124.
27. Grantham C, Geerts H. The rationale behind cholinergic drug treatment for dementia related to cerebrovascular disease. *J Neurol Sci* 2002;203-4:131-136.
28. Sato A, Sato Y, Uchida S. Regulation of regional cerebral blood flow by cholinergic fibers originating in the basal forebrain. *Int J Dev Neuroscience* 2001;19:327-337.
29. Scremin OU, Li MG, Scremin AME et al. Cholinesterase inhibition improves blood flow in the ischemic cerebral cortex. *Brain Res Bull* 1997;42:59-70.
30. Blin J, Ivanoiu A, Coppens A, et al. Cholinergic neurotransmission has different effects on cerebral glucose consumption and blood flow in young normals, aged normals, and Alzheimer's disease patients. *Neuroimage* 1997;6:335-343.
31. Ceravolo R, Volterrani D, Tognoni G, et al. Cerebral perfusion effects of cholinesterase inhibitors in Alzheimer's disease. *Clin Neuropharmacol* 2004; 27:166-170.
32. Lojkowska W, Ryglewicz D, Jedrzejczak T, et al. The effect of cholinesterase inhibitors on the regional blood flow in patients with Alzheimer's disease and vascular dementia. *J Neurol Sci* 2003;216:119-126.
33. Lipczynska-Lojkowska W, Ryglewicz D, Jedrzejczak T, et al. The effect of rivastigmine on cognitive functions and regional cerebral blood flow in Alzheimer's disease and vascular dementia: follow-up for 2 years. *Neurol Neuroch Polska* 2004;38:471-481.
34. Nobili F, Koulibaly M, Vitali P et al. Brain perfusion follow-up in Alzheimer's patients during treatment with acetylcholinesterase inhibitors. *J Nucl Med* 2002;43:983-990.
35. Kitt CA, Mitchell SJ, DeLong MR et al. Fiber pathways of basal forebrain cholinergic neurons in monkeys. *Brain Res* 1987; 406:192-206.
36. Mesulam MM, Hersh LB, Mash DC, Geula C. Differential cholinergic innervation within functional subdivisions of the human cerebral cortex: a choline acetyltransferase study. *J Comp Neurol* 1992;318:16-28.
37. Paré D, Smith Y, Parent A, Steriade M. Projections of brainstem core cholinergic and non-cholinergic neurons of cat to intralaminar and reticular thalamic nuclei. *Neuroscience* 1988;25:69-86.
38. Selden NR, Gitelman DR, Salamon-Murayama N et al. Trajectories of cholinergic pathways within the cerebral hemispheres of the human brain. *Brain* 1998;121:2249-2257.
39. Steriade M, Paré D, Parent A, Smith Y. Projections of cholinergic and non-cholinergic neurons of the brainstem core to relay and associational thalamic Nuclei in the cat and macaque monkey. *Neuroscience* 1988;25:47-67.
40. Descarries L, Gisiger V, Steriade M. Diffuse Transmission by Acetylcholine in the CNS. *Progr Neurobiol* 1997; 53:603-625.
41. Sykova E. Extrasynaptic volume transmission and diffusion parameters of the extracellular space. *Neuroscience* 2004; 129: 861-876.
42. Sykova E. Glia and volume transmission during physiological and pathological states. *J Neural Transm* 2005;112:137-147.
43. Zoli M, Agnati LF. Wiring and volume transmission in the central nervous system: the concept of closed and open synapses. *Progr Neurobiol* 1996; 49:363-380.
44. Engelhardt E, Moreira DM, Nacif MS, Moscovici M. As vias colinérgicas e a demência vascular. *Rev Bras Neurol* 2006; 42:43-52.
45. Shute CC, Lewis PR. The ascending cholinergic reticular system: neocortical, olfactory and subcortical projections. *Brain* 1967; 90:497-520.
46. Adams RD, Victor M. Cerebrovascular diseases. In: Adams RD, Victor M. *Principles of neurology*. 5th ed, New York: McGraw-Hill, 1993:669-748.
47. Biller J. Vascular syndromes of the cerebrum. In: Brazes PW, Masseur JC, Biller J, editors. *Localization in clinical neurology*. 2nd ed, Boston: Little, Brown and Co., 1990:429-455.
48. Krayenbühl HÁ, Yasargil MG. Cerebral angiography. 2th ed. Londres: Butterworths; 1968:20-84.
49. Salamon G. Atlas de la vascularisation arterielle du cerveau chez l'homme. Paris: Sandoz Editions; 1973.
50. Serizawa T, Saeki N, Yamaura A. Microsurgical anatomy and clinical significance of the anterior communicating artery and its perforating branches. *Neurosurgery* 1997;40:1211-1216.
51. Woolsey AT, Hanaway J, Gado MH. The brain atlas. 2nd ed., Hodoboken: Wiley; 2003.

52. Chemerinski E, Robinson RG. The neuropsychiatry of stroke. *Psychosomatics* 2000;41:5-14.
53. Engelhardt E, Laks J, Cavalcanti JLS, Moreira DM, Madalen C. Demência vascular. *Rev Bras Neurol* 2004;40:5-26.
54. Erkinjuntti T. Clinicopathological study of vascular dementia. In: Prohovnik I, Wade J, Knezevic S, Tatemichi T, Erkinjuntti T, editors. *Vascular dementia: current concepts*, Chichester: Wiley; 1996:73-112.
55. Jellinger KA. The pathology of ischemic-vascular dementia: an update. *J Neurol Sci* 2002;203-204:153-157.
56. Markus HS. Cerebral perfusion and stroke. *J Neurol Neurosurg Psychiatry* 2004;75:353-361.
57. Mesulam M, Siddique T, Cohen B. Cholinergic denervation in a pure multi-infarct state. *Neurology* 2003; 60:1183-1185.
58. Tomimoto H, Ohtani R, Shibata M, Nakamura N. Loss of cholinergic pathways in vascular dementia of the Binswanger type. *Dement Geriatr Cogn Disord* 2005;19:282-288.
59. Román GC. Cholinergic dysfunction in vascular dementia. *Curr Psychiatry Rep* 2005;7:18-26.
60. Swartz RH, Sahlas DJ, Black SE. Strategic involvement of cholinergic pathways and executive dysfunction: does location of white matter signal hypertensities matter? *J Stroke Cerebrovasc Dis* 2003;12:29-36.
61. Bocti C, Swartz RH, Gao FQ, et al. A new visual rating scale to assess strategic white matter hyperintensities within cholinergic pathways in dementia. *Stroke* 2005;36:2126-2131.