



Dementia & Neuropsychologia

ISSN: 1980-5764

demneuropsych@uol.com.br

Associação Neurologia Cognitiva e do
Comportamento
Brasil

Tenenholz Grinberg, Lea; Heinsen, Helmut
Computer-assisted 3D reconstruction of the human basal forebrain complex
Dementia & Neuropsychologia, vol. 1, núm. 2, abril-junio, 2007, pp. 140-146
Associação Neurologia Cognitiva e do Comportamento
São Paulo, Brasil

Available in: <http://www.redalyc.org/articulo.oa?id=339528998007>

- How to cite
- Complete issue
- More information about this article
- Journal's homepage in redalyc.org



Scientific Information System
Network of Scientific Journals from Latin America, the Caribbean, Spain and Portugal
Non-profit academic project, developed under the open access initiative

Computer-assisted 3D reconstruction of the human basal forebrain complex

Lea Tenenholz Grinberg¹, Helmut Heinsen²

Abstract – The basal forebrain complex (BFC) is a small but intricate structure. Its organization and function is hard to investigate using conventional methods, especially in humans. By combining new methods of research we present a comprehensive overview of this complex, in order to better understand its function in normal and diseased brains. **Methods:** The right and left BFC of a 29-year-old male were reconstructed from gallococyanin (Nissl) stained 440 µm-thick serial horizontal sections by using advanced computer-assisted 3D reconstruction software. **Results:** The reconstructed components in the present case include Ch2, Ch3, Ch4am-al, Ch4i, Ch4p, juxtacommissural, Ayala's medial (subpallidal) and lateral (periputaminar) subnuclei. These components are arranged in an arch-like course mainly beneath the anterior commissure. The bilateral volume of all subnuclei was 99.06 mm³, the left side accounting for 48.05 mm³. Some of the subnuclei exhibited volume asymmetry indices varying from 28.3 to 12.9%. The volume of Ayala's lateral or periputaminar nucleus was 9.7% higher on the right, than on the left side. **Conclusions:** Our methodological approach promises to be highly efficient and reproducible in studying morphofunctional correlations in complex cognitive features

Key words: human, adults, models/ structural, substantia innominata, nucleus basalis of Meynert, quantitative analysis, neurons/cytology.

Reconstrução computadorizada tridimensional do complexo prosencefálico basal humano

Resumo – O complexo prosencefálico basal (CPB) é uma estrutura complicada, apesar de pequena. É difícil estudar sua organização e função por métodos convencionais, especialmente em humanos. Ao combinar novos métodos de investigação, apresentamos uma abordagem completa deste complexo, com objetivo de auxiliar a compreensão de sua função em cérebros controles e acometidos por doenças. **Métodos:** Os CPBs direito e esquerdo de um homem de 29 anos de idade foram reconstruídos tridimensionalmente com uso de um software potente, à partir de secções histológicas horizontais de 440 µm de espessura. **Resultados:** Os núcleos reconstruídos no presente caso são: Ch2, Ch3, Ch4am-al, Ch4i, Ch4p, e os subnúcleos juxtacommissural, Ayala medial (ou subpallidal) e lateral (periputaminar). Essas estruturas se arranjam em forma de arco, praticamente acompanhando a comissura anterior. O volume bilateral de todas as estruturas é de 99.06 mm³, sendo que o lado esquerdo responde por 48.05 mm³. Alguns dos subnúcleos exibem índices de assimetria variando de 28.3 a 12.9%. O volume do subnúcleo de Ayala lateral ou periputaminar é 9.7% maior à direita. **Conclusão:** O método apresentado tem grande potencial de ser bastante eficiente e reprodutível para estudos de correlação morfofuncional relacionadas a características cognitivas complexas.

Palavras-chave: humano, adulto, modelos/estruturas, substância innominata, núcleo basal de Meynert, análise quantitativa, neurônios; citologia.

Large chromophilic neurons of the basal forebrain complex (BFC) are the major source of cholinergic innervation to isocortical and allocortical regions as well as to subcortical nuclei. The BFC is implicated in attention, memory and learning processes.^{1,2} Classically, this complex is subdivided into four cell groups: Ch1 corresponding to the medial septal nucleus; Ch2 and Ch3 corresponding to

the nucleus of vertical and horizontal limb of the diagonal band of Broca, respectively; and Ch4 also referred to as the nucleus basalis of Meynert.^{3,5} More recently, emphasis has been placed on another group of cells, the so-called Ayala's nucleus.^{6,7}

The BFC is affected in several neurodegenerative disorders including Alzheimer's disease, Parkinson's disease,

¹LTG, MD, PhD, Department of Pathology of Faculty of Medical Sciences of University of São Paulo, Brazil; Israeli Institute of Education and Research Albert Einstein of São Paulo, Brazil. ²HH, MD, Prof., Labor fuer Morphologische Hirnforschung der Klinik und Poliklinik fuer Psychiatrie und Psychotherapie.

Dr. Helmut Heinsen – Labor fuer Morphologische Hirnforschung der Klinik und Poliklinik fuer Psychiatrie und Psychotherapie, Oberduerrbacher Str. 6, D-97080 Wuerzburg, Germany. E-mail: heinsen@mail.uni-wuerzburg.de

Korsakoff's disease,^{8,9} progressive supranuclear palsy¹⁰ and corticobasal degeneration.¹¹ Cholinesterase inhibitors intended to compensate the loss of acetylcholine in the cerebral cortex, are frequently used in current pharmacological therapies for Alzheimer's disease

For methodological reasons, most of the investigations carried out to date have been based on animal models comprising mainly rodents and to a lesser extent, primates.^{12,13} Although these studies depict considerable details regarding neuroanatomy, connections and biochemical features, the human BFC is likely to display an even more specific degree of organization.¹⁴ In addition, considering the selective vulnerability of the cells of this complex shown in neurodegeneration, it is important to have a more detailed understanding of the human BFC in order to allow more specific investigations into this complex.

A 3D reconstruction of the human BFC was previously published in 2006.⁷ Currently, further data based on bilateral horizontal sections will be presented in order to provide more detailed aspects on size, shape, parcellation and asymmetry of this complex.

Methods

The brain of a 29-year-old male, whose cause of death was pulmonary arrest, was formalin-fixed within the first 24 hours after death. The detailed procedure of fixation, dehydration, celloidin mounting and gallocyanin staining of the brain was described by Heinsen et al.¹⁵ In brief, the frontal, parieto-occipital and most lateral part of the temporal lobes of the present case, were severed leaving the central parts of the tel- and diencephalon intact. This central part/block was dehydrated in graded series of ethanol solutions (70, 80, 96%) for 1 week per stage and soaked in celloidin. This hardened celloidin-embedded block was sectioned horizontally on a sliding microtome at a thickness of 440 µm. Every slice was stained with gallocyanin, dehydrated, coverslipped and mounted with Permount®, as outlined in detail by Heinsen et al.¹⁵

In addition, both hemispheres of a 66-year-old male were processed in an identical manner and serially cut in the coronal plane. The brain was removed 8hrs after death and the preservation of the tissue was excellent. However, bilateral artifacts at the caudal level of the substantia innominata prevented a 3D reconstruction of the BFC in this case.

Computer assisted 3D reconstruction

A total number of 50 consecutive gallocyanin stained sections of the central block containing all parts of the BFC were photographed with a digital SLR-camera with close-up lenses mounted. These pictures were imported into a

computer-assisted 3D reconstruction program (Amira 3.1®, Mercury Computer Systems Inc.). Each individual section was aligned manually by means of the Amira align editor. We applied Mesulams et al. terminology on the nuclei of the BFC, i.e. Ch2 and Ch3 corresponds to the vertical and the horizontal limb of the diagonal band of Broca, respectively, and Ch4 to the basal nucleus of Meynert.^{3,12,16} Ch1, the medial septal nucleus, was not reconstructed in this case. Furthermore, we adopted the terminology proposed by Simic et al.⁶ and Boban et al.¹⁷ for the medial and lateral parts of Ayala's nucleus. Finally, we favored the term anterior commissure – juxtacommissural cells (for the sake of simplicity, called just juxtacommissural) for clusters of large basophilic neurons closely arranged around the anterior commissure.⁷ Subsequently, the outlines of all subnuclear components of the BFC, as well as the profiles of both fornices and anterior commissure were identified in each gallocyanin stained section and traced manually on the digital pictures with the help of a graphic tablet. Amira® converts all the outlines into digital coordinates for generating a surface based upon the individual outlines. Moreover, the in-built modules of Amira® can calculate surface areas and volumes of 3D reconstructed objects.

The volumetric side differences of each subnucleus were expressed by the asymmetry index of Eidelberg and Galaburda.¹⁸ Negative values represent right-sided volume predominance, whereas positive values indicate the opposite.

Results

The BFC is a term that denotes a number of subcortical nuclei, coinciding externally with the region of the anterior perforated substance (APS). Its dorsal limits are formed by the striatum together with its fundus striati. On mediosagittally cut hemispheres, the anterior commissure, the paraterminal (subcallosal) gyrus and the diagonal band - which emerges in a ventrolateral course from the ventral tip of the paraterminal gyrus - are additional macroscopically visible structures belonging to the basal forebrain. Furthermore, the fornical columns and the anterior commissure are used as reference structures for the localization of BFC components. Figures 1 and 2 are from two different horizontal sections through the BFC. The plane in Figure 1 passes through the most dorsal part of the yoke-like anterior commissure (see also red line on Figure 6). Rostral to the anterior commissure, the round profiles of the paraterminal gyrus can be identified. At this plane of section the paraterminal gyri, as well as the fornical columns are descending in parallel. Both are separated by the anterior commissure. In a closer view, dispersed fine black dots representing single large multipolar neurons of the vertical limb of the diagonal band of Broca can be distinguished within the

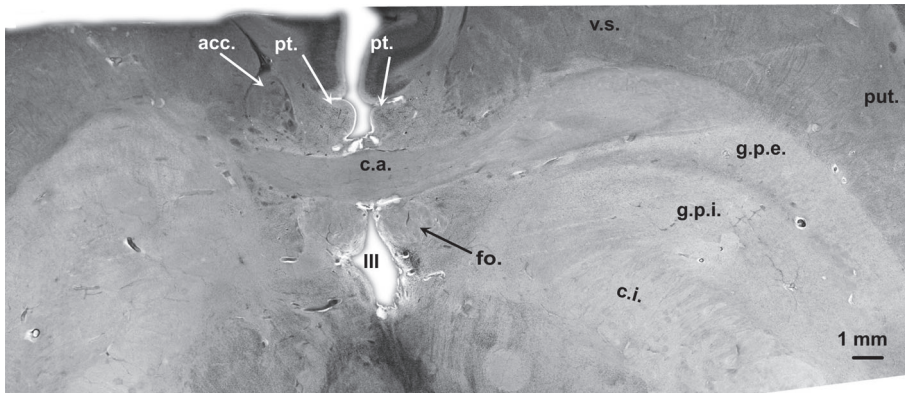

Figure 1. Horizontal gallocyanin stained section through the fornix and dorsomedial parts of the anterior commissure. Red line in Figure 6 indicates plane of section in Figure 1.

Figure 2. Horizontal gallocyanin stained section 4.4 mm ventral to plane of section indicated in Figure 1. Plane of section is indicated in Figure 6 by the white line.

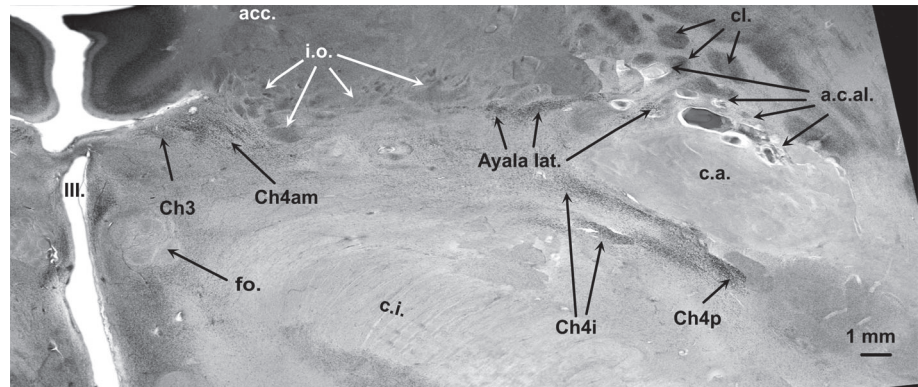

Figure 3. Coronal gallocyanin stained section through the right hemisphere of a 66-year-old male. Figure 1-3, gallocyanin-stained 440 μ m-thick celloidin mounted sections.

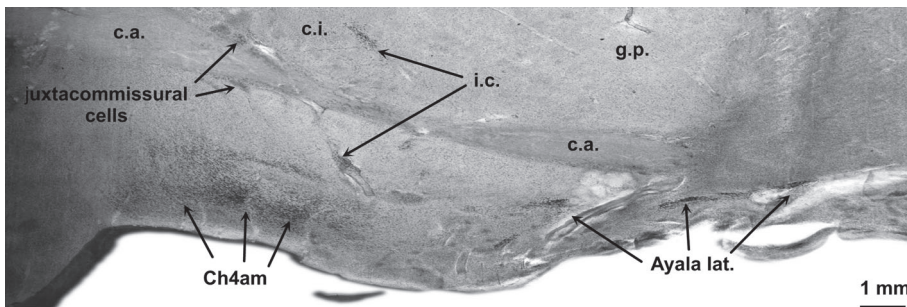

a.c.al., central anterolateral arteries; acc. ncl., accumbens; Ayala lat., lateral or periputamen part of Ayala's nucleus; c.a., anterior commissure; Ch4am, basal ncl. of Meynert, anteromedial part; Ch4i, basal ncl. of Meynert, intermediate part; Ch4p, basal ncl. of Meynert, posterior part; c.i., internal capsule; cl, claustrum; fo, fornix; g.p., globus pallidus; g.p.e., external globus pallidus; g.p.i., internal globus pallidus; i.c., interstitial cells; III, third ventricle; i.o., olfactory islands; pt, paraterminal (subcallosal) gyrus; put, putamen; v.p., ventral pallidum; v.s., ventral striatum.

Figure 4. Microscopic view of large chromophilic neurons of Ch4am (A), of Ayala's lateral or periputamen nucleus (B), and of Ch4p (C).

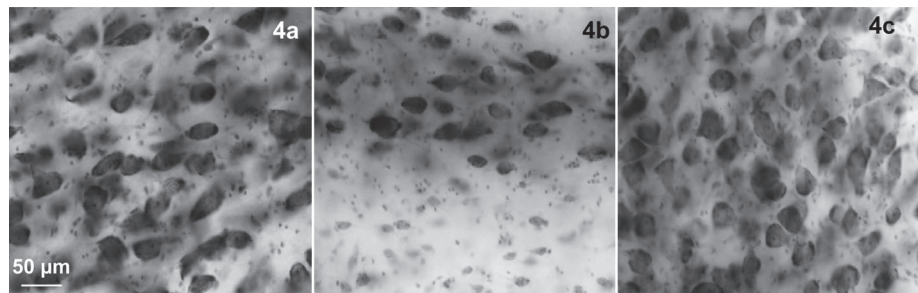

Table 1. Volumes of the subnuclear components of the BFC in mm³. Asymmetry index according to Eidelberg and Galaburda (20). A minus sign indicates a predominant right-sided volume of a nuclear complex in the BFC.

Nucleus	Side			Asymmetry index
	Left mm ³	Right mm ³	Total mm ³	
Ayala medial	0.52	0.57	1.09	-0.023
Ayala lateral	0.25	0.37	0.62	-0.097
Pericommissural	0.10	0.36	0.46	-0.283
Ch2*	3.9	2.27	6.17	0.132
Ch3†	17.27	14.86	32.13	0.038
Ch4am_al‡	17.91	23.22	41.13	-0.129
Ch4i§	4.45	3.92	8.37	0.032
Ch4p	3.65	5.44	9.09	0.099
Total	48.05	51.01	99.06	-0.015

*nucleus of the vertical limb of the diagonal band of Broca; †nucleus of the horizontal limb of the diagonal band of Broca; ‡ anteromedial-anterolateral parts of the nucleus basalis of Meynert; § intermediate part of the nucleus basalis of Meynert pars intermedia; ||posterior part of the nucleus basalis of Meynert.

paraterminal gyrus. The plane of section is slightly inclined to the right side; therefore the profiles of the anterior commissure do not completely match. On both sides, the anterior commissure is abutting the ventral striatum rostrally and the globus pallidus laterally and caudally. The plane of section in Figure 2 is parallel to that in Figure 1, however, it is exactly 4.4 mm more ventral than the former one (see also white line in Figure 6). Mainly the right hemisphere is depicted in Figure 2 at a higher magnification than in Figure 1. The right fornical column and the lateral parts of the anterior commissure can be easily identified. At this plane of section, the paraterminal gyrus is no longer visible since its ventrolateral extension, called the horizontal limb of the diagonal band of Broca, is following another direction, traversing the surface of the anterior perforate substance. The region between the caudal rim of the ventral striatum (or nucleus accumbens at this plane of section) and the ventral parts of the internal capsule, as well as the regions lateral to the fornix or medial to the outlines of the anterior commissure is called substantia innominata.

The substantia innominata comprises: conspicuous cell islands mainly composed of small-sized neurons (i.e., olfactory islands), nuclei of the lateral hypothalamus that are cell-sparse and difficult to delineate, and irregular aggregates of rather large darkly stained (chromophilic) neurons that constitute the BFC. Some of these neuronal aggregates are closely associated with perforating branches of the central anterolateral arteries (Figure 2, a.c.a.l.). At this plane of section the latter are easily identifiable by conspicuous perivascular spaces.

The subnuclei of the BFC are parcellated according to

size, shape, density, and staining characteristics of their constituent neurons and by their topography. Three examples of cytological criteria are given in Figure 4A-C. From medial to lateral, the outlines of Ch3, Ch4am, lateral or periputaminale Ayala's nucleus, Ch4i and Ch4p can be delineated in Figure 2. Juxtacommissural cells cannot be seen at both horizontal levels (Figures 1 and 2), however they can be identified in the coronal plane of section in Figure 3.

The complicated spatial arrangement of the BFC can be only perceived after a computer-assisted 3D reconstruction of the subnuclear profiles (Figures 5 and 6). In our 3D reconstruction the most rostral parts of the lateral or periputaminale Ayala's nucleus are found about 1.5 mm frontal to the plane of the most rostral parts of Ch4am. In a dorso-ventral view, the components of the BFC are mainly confined to the trajectory of the anterior commissure (Figure 5). Exceptions to this rule are Ch2 and dorsal Ch3 nuclei, as well as most of the components of Ayala's nucleus, which are located rostral to the anterior commissure. Parts of the Ch4i and Ch4p are likewise not completely covered by the caudal rim of the anterior commissure. In a rostrocaudal view (Figure 6) it is clearly recognizable that the intermediate parts of the anterior commissure and the Ch4am subnucleus take a disparate course. Consequently, the intermediate parts of these structures are separated by a wide cleft.

The juxtacommissural cells (Figure 3) are characterized by their close association with the anterior commissure. However, they are arranged in widely dispersed patches and do not form a continuous sheath around the internal capsule.

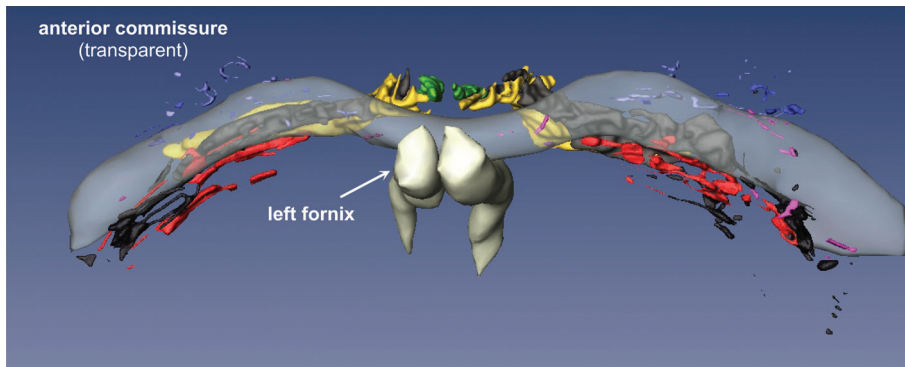

Figure 5. Basal forebrain complex seen from dorsal after reconstruction with Amira.

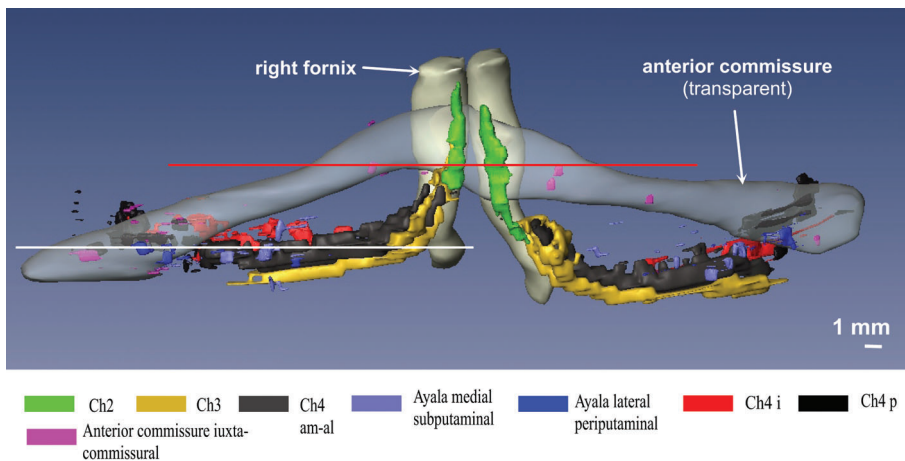

Figure 6. Basal forebrain complex in a fronto-occipital perspective.

We have excluded from our 3D reconstruction, large basophilic neurons that cluster apart from the Ch1 to Ch4 continuum. These interstitial (12;16) or outlying cells (19) can be easily recognized in coronal sections (Figure 3, i.c.). In a 66-year-old male a perivascular aggregate of large basophilic cells proved to be continuous in serial sections with a more dorsal cell cluster at the ventrolateral side of the internal capsule.

The total volume of all components of the BFC is 99.06 mm³. Some of the components exhibit quite conspicuous side differences, e.g., the right juxtacommissural complex is 28.3% larger than the left one (Figure 4, Table 1). The left-sided Ch2 subnucleus is longer in the vertical axis (Figure 6) and its volume is 13.9% higher on the left, than on the right side (Table 1). The volumes of the Ch4am-al subnuclei are also asymmetric with 12.9% predominance of the right side. The asymmetry between the lateral (periputaminale) Ayala's subnuclei are less marked. In the present case, the volume of the right-sided subnucleus was larger by 9.7% (Table 1).

Discussion

The subnuclei of the BFC are subject to age-related nerve cell loss, as well as early appearance of neurofibril-

lary tangles in Alzheimer's disease.²⁰⁻²⁶ In addition, neuronal loss in the BFC has been hypothesized to represent a common mechanism leading to dementia in some neurodegenerative diseases.⁸ Therefore, its integrity is crucial for cognition, attention, and memory.

In a recent publication, we succeeded in correlating MRI signal changes with the coordinates of the Ch4am-al–Ch4p subnuclear continuum.²⁷ This kind of point-to-point MRI-neuroanatomy correlation may be a significant methodological achievement to verify the integrity of the BFC and can be used for advanced in-vivo imaging methods aiming to diagnose early Alzheimer's disease, as well as to monitor its progression or to study the effects of new drugs to slow down or to halt progression of Alzheimer's disease.

Our present reconstruction based on horizontal serial sections yields similar results to the previous work based on coronal serial sections.⁷ A slight difference can be detected when comparing the spatial relationship between Ch2 and Ch3. In our first reconstruction, Ch2 and Ch3 were running in parallel. However, the present reconstruction based on horizontal serial sections reveals that these subnuclei neurons are intricately interwoven. The complex arrangement of the Ch2 and Ch3 components can be better traced in horizontal sections through the human BFC.

The juxtacommissural cells were not included in this reconstruction due to their considerable interindividual variation concerning size, shape and localization. It is not clear whether Mesulam et al.¹² were implicitly including the components of Ayala's nucleus into their interstitial cell clusters. The rostral components of the lateral nucleus of Ayala are located conspicuously apart from the Ch4 complex. Together with its particular cytoarchitectonics features (Figure 4B) and specific connections with Broca's area,⁶ this spatial separation would be a further argument to categorize Ayala's nucleus as an entity.

Several authors have described asymmetries in the neuronal number of the BFC.^{21,28-32} Special focus was directed on Ayala's nucleus whose asymmetry was explained by its cholinergic axons to Broca's speech area.^{6,17} We succeeded in visualizing size and shape differences of the periputaminol or lateral Ayala's subnucleus by computer-assisted 3D reconstruction.⁷ While only 3D reconstructions from the left hemisphere were available in our previous publication, both hemispheres were available for the current study. The lateral Ayala's subnucleus is an inconspicuous nuclear group compared to the other subnuclei (Figures 5 and 6). In contrast with the observations of Simic et al.,⁶ the right Ayala's nucleus was 9.7% bigger than left nucleus. On the other hand, the volume differences between the Ch2 and Ch4am-al subnuclei were far more expressed, ranging from 28.3 to 12.9% (Table 1). These asymmetries could either represent an extreme example of the well-known individual variability of the human CNS or result from uncertainties in the cytoarchitectonic parcellation of the outlines. Further studies involving a larger number of subjects are necessary to confirm these asymmetry findings. Lowes-Hummel et al.³⁰ described a higher neuron number in the right BFC in their samples. Furthermore, such asymmetries could reflect size differences in the cortical projection areas.^{21,22}

We were unable to find published volume data for the complete BFC in humans. However, Halliday et al.³³ published bilateral Ch4 volumes varying from 76 to 154 mm³. This is in line with our present data of 58.6 mm³ in the case investigated. Previous authors have shown that the components of the BFC receive multivariate afferents and send their cholinergic axons to different brain regions.^{2,34-36,41} Therefore, considering our preliminary results, we believe it necessary to study the subnuclei of the BFC together with the regions connected to them. A combination of in-situ post-mortem MRI, computer-assisted 3D reconstructions and classical stereological analyses will help to avoid methodological errors and to correct shrinkage factors due to histological procedures. In addition, a statistical analysis of the quantitative results correlated with clinicofunctional data of the patients will facilitate unraveling the morpho-

functional peculiarities of the human brain. This objective can be achieved by combining the specific facilities of the University of Sao Paulo and the Wuerzburg University in a similar way as has been documented in this publication.

Acknowledgement – We would like to thank Mrs. E-K. Broschk for her excellent technical assistance.

References

1. Mesulam MM. The cholinergic contribution to neuromodulation in the cerebral cortex. *Semin Neurosci* 1995;7:297-307.
2. Heimer L, van Hoesen GW. The limbic lobe and its output channels: implications for emotional functions and adaptive behavior. *Neurosci Biobehav Rev* 2006;30:126-147.
3. Mesulam MM, Mufson EJ, Wainer BH, Levey AI. Central cholinergic pathways in the rat: an overview based on an alternative nomenclature (Ch1-Ch6). *Neuroscience* 1983;10:1185-1201.
4. Selden NR, Gitelman DR, Salamon-Murayama N, Parrish TB, Mesulam MM. Trajectories of cholinergic pathways within the cerebral hemispheres of the human brain. *Brain* 1998;121:2249-2257.
5. Alonso JR, U HS, Amaral DG. Cholinergic innervation of the primate hippocampal formation: II. Effects of fimbria/fornix transection. *J Comp Neurol* 1996;375:527-551.
6. Simic G, Mrzljak L, Fucic A, Winblad B, Lovric H, Kostovic I. Nucleus subputaminalis (Ayala): the still disregarded magnocellular component of the basal forebrain may be human specific and connected with the cortical speech area. *Neuroscience* 1999;89:73-89.
7. Heinsen H, Hampel H, Teipel SJ. Nucleus subputaminalis: neglected part of the basal nucleus of Meynert - Response to Boban et al: computer-assisted 3D reconstruction of the nucleus basalis complex, including the nucleus subputaminalis (Ayala's nucleus). *Brain* 2006;129:U1-U4.
8. Arendt T, Bigl V, Arendt A, Tennstedt A. Loss of neurons in the nucleus basalis of Meynert in Alzheimer's disease, paralysis agitans and Korsakoff's Disease. *Acta Neuropathol* 1983;61:101-108.
9. Sassin I, Schultz C, Thal DR, et al. Evolution of Alzheimer's disease-related cytoskeletal changes in the basal nucleus of Meynert. *Acta Neuropathol* 2000;100:259-269.
10. Hauw JJ, Agid Y. Progressive supranuclear palsy (PSP) or Steele-Richardson-Olszewski disease. In: Dickson DW, editor. *Neurodegeneration: the molecular pathology of dementia and movement disorders*. Basel: ISN Neuropath Press; 2003:103-114.
11. Dickson DW, Bergeron C, Chin SS, et al. Office of rare diseases neuropathologic criteria for corticobasal degeneration. *J Neuropathol Exp Neurol* 2002;61:935-946.
12. Mesulam MM, Mufson EJ, Levey AI, Wainer BH. Cholinergic

- innervation of cortex by the basal forebrain: cytochemistry and cortical connections of the septal area, diagonal band nuclei, nucleus basalis (substantia innominata), and hypothalamus in the rhesus monkey. *J Comp Neurol* 1983;214:170-197.
13. Geula C, Schatz CR, Mesulam MM. Differential localization of NADPH-diaphorase and calbindin-d(28k) within the cholinergic neurons of the basal forebrain, striatum and brainstem in the rat, monkey, baboon and human. *Neuroscience* 1993;54:461-476.
 14. Mesulam MM, Hersch LB, Mash DC, Geula C. Differential cholinergic innervation within functional subdivisions of the human cerebral cortex: a choline acetyltransferase study. *J Comp Neurol* 1992;318:316-328.
 15. Heinsen H, Arzberger T, Schmitz C. Celloidin mounting (embedding without infiltration) - a new, simple and reliable method for producing serial sections of high thickness through complete human brains and its application to stereological and immunohistochemical investigations. *J Chem Neuroanat* 2000;20:49-59.
 16. Mesulam MM. Cholinergic pathways and the ascending reticular activating system of the human brain. *Ann N Y Acad Sci* 1995;757:169-179.
 17. Boban M, Kostovic I, Simic G. Nucleus subputaminalis: neglected part of the basal nucleus of Meynert. *Brain* 2006;129:2005-2006.
 18. Eidelberg D, Galaburda AM. Symmetry and asymmetry in the human posterior thalamus. *Arch Neurol* 1982;39:325-332.
 19. Hedreen JC, Struble RG, Whitehouse PJ, Price DL. Topography of the magnocellular basal forebrain system in human brain. *J Neuropathol Exp Neurol* 1984;43:1-21.
 20. Arendt T, Bigl V, Tennstedt A, Arendt A. Correlation between cortical plaque count and neuronal loss in the nucleus basalis in Alzheimer's disease. *Neurosci Lett* 1984;48:81-85.
 21. Arendt T, Bigl V, Tennstedt A, Arendt A. Neuronal loss in different parts of the nucleus basalis is related to neuritic plaque formation in cortical target areas in Alzheimer's disease. *Neuroscience* 1985;14:1-14.
 22. Cullen KM, Halliday GM, Double KL, Brooks WS, Creasey H, Broe GA. Cell loss in the nucleus basalis is related to regional cortical atrophy in Alzheimer's disease. *Neuroscience* 1997;78:641-652.
 23. Cullen KM, Halliday GM. Neurofibrillary degeneration and cell loss in the nucleus basalis in comparison to cortical Alzheimer pathology. *Neurobiol Aging* 1998;19:297-306.
 24. Lehericy S, Hirsch EC, Cerverapierot P, et al. Heterogeneity and selectivity of the degeneration of cholinergic neurons in the basal forebrain of patients with Alzheimer's disease. *J Comp Neurol* 1993;330:15-31.
 25. McGeer PL, McGeer EG, Suzuki J, Dolman CE, Nagai T. Aging, Alzheimer's disease, and the cholinergic system of the basal forebrain. *Neurology* 1984;34:741-745.
 26. Whitehouse PJ, Price DL, Clark AW, Coyle JT, DeLong MR. Alzheimer disease: evidence for selective loss of cholinergic neurons in the nucleus basalis. *Ann Neurol* 1981;10:122-126.
 27. Teipel SJ, Flatz WH, Heinsen H, et al. Measurement of basal forebrain atrophy in Alzheimer's disease using MRI. *Brain* 2005;128:2626-2644.
 28. Amunts VV. Structural asymmetry of the basal nucleus of Meynert in men and women. *Zh Nevrol Psikhiatr Im S S Korsakova* 2006;106:50-54.
 29. Doucette R, Ball MJ. Left-right symmetry of neuronal cell counts in the nucleus basalis of Meynert of control and of Alzheimer-diseased brains. *Brain Res* 1987;422:357-360.
 30. Lowes-Hummel P, Gertz HJ, Ferszt R, Cervos-Navarro J. The basal nucleus of Meynert revised: the nerve cell number decreases with age. *Arch Gerontol Geriatr* 1989;8:21-27.
 31. Vogels OJ, Broere CA, Ter Laak HJ, Ten Donkelaar HJ, Nieuwenhuys R, Schulte BP. Cell loss and shrinkage in the nucleus basalis Meynert complex in Alzheimer's disease. *Neurobiol Aging* 1990;11:3-13.
 32. Zubenko GS, Moossy J, Hanin I, Martinez AJ, Rao GR, Kopp U. Bilateral symmetry of cholinergic deficits in Alzheimer's disease. *Arch Neurol* 1988;45:255-259.
 33. Halliday GM, Cullen K, Cairns MJ. Quantitation and three-dimensional reconstruction of Ch4 nucleus in the human basal forebrain. *Synapse* 1993;15:1-16.
 34. Lewis PR, Shute CC. The cholinergic limbic system: projections to hippocampal formation, medial cortex, nuclei of the ascending cholinergic reticular system, and the subfornical organ and supra-optic crest. *Brain* 1967;90:521-540.
 35. Kievit J, Kuypers HG. Subcortical afferents to the frontal lobe in the rhesus monkey studied by means of retrograde horseradish peroxidase transport. *Brain Res* 1975;85:261-266.
 36. Mesulam MM, Mufson EJ. Neural inputs into the nucleus basalis of the substantia innominata (Ch4) in the rhesus monkey. *Brain* 1984;107:253-274.
 37. Rye DB, Wainer BH, Mesulam MM, Mufson EJ, Saper CB. Cortical projections arising from the basal forebrain: a study of cholinergic and noncholinergic components employing combined retrograde tracing and immunohistochemical localization of choline acetyltransferase. *Neuroscience* 1984;13:627-643.
 38. Jones BE, Cuello AC. Afferents to the basal forebrain cholinergic cell area from pontomesencephalic - catecholamine, serotonin, and acetylcholine - neurons. *Neuroscience* 1989;31:37-61.
 39. Russchen FT, Amaral DG, Price JL. The afferent connections of the substantia innominata in the monkey, *Macaca fascicularis*. *J Comp Neurol* 1985;242:1-27.
 40. Mesulam MM. The systems-level organization of cholinergic innervation in the human cerebral cortex and its alterations in Alzheimer's disease. *Prog Brain Res* 1996;109:285-297.
 41. Gaykema RP, Zaborszky L. Direct catecholaminergic-cholinergic interactions in the basal forebrain. II. Substantia nigra-ventral tegmental area projections to cholinergic neurons. *J Comp Neurol* 1996;374:555-577.