



Dementia & Neuropsychologia

ISSN: 1980-5764

demneuropsych@uol.com.br

Associação Neurologia Cognitiva e do
Comportamento
Brasil

Oliveira Filho, Jamary

Stroke and brain atrophy in chronic Chagas disease patients. A new theory proposition

Dementia & Neuropsychologia, vol. 3, núm. 1, enero-marzo, 2009, pp. 22-26

Associação Neurologia Cognitiva e do Comportamento

São Paulo, Brasil

Available in: <http://www.redalyc.org/articulo.oa?id=339529012005>

- How to cite
- Complete issue
- More information about this article
- Journal's homepage in redalyc.org



Scientific Information System

Network of Scientific Journals from Latin America, the Caribbean, Spain and Portugal

Non-profit academic project, developed under the open access initiative

Stroke and brain atrophy in chronic Chagas disease patients

A new theory proposition

Jamary Oliveira-Filho

Abstract – Chagas disease (CD) remains a major cause of cardiomyopathy and stroke in developing countries. Brain damage in CD has been attributed exclusively to the effects of structural heart disease on the brain, including cardioembolism and low cardiac output symptoms. However, CD patients also develop stroke and brain atrophy independently of cardiac disease severity. Chronic inflammation directed against *T. cruzi* may act as a trigger for endothelial damage, platelet activation, acceleration of atherosclerosis and apoptosis, all of which lead to stroke and brain atrophy. In the present article, evidence supporting this new theory is presented, along with considerations towards mechanistically-based targeted treatment.

Key words: Chagas disease, American trypanosomiasis, cognition, cerebrovascular disorders, pathogenesis.

Resumo – A doença de Chagas (DC) permanece uma causa importante de cardiomiopatia e acidente vascular cerebral em países em desenvolvimento. A lesão cerebral na DC tem sido atribuída aos efeitos da doença cardíaca estrutural no cérebro, incluindo cardioembolia e sintomas de baixo débito cardíaco. No entanto, pacientes com DC desenvolvem acidente vascular cerebral e atrofia cerebral independentemente da gravidade da cardiomiopatia. Inflamação crônica direcionada contra o *T. cruzi* pode agir como desencadeante de lesão endotelial, ativação plaquetária, aceleração de aterosclerose e apoptose, todos predispondo a acidente vascular cerebral e atrofia cerebral. Nesse artigo, as evidências que dão suporte a esta nova teoria são apresentadas, juntamente com argumentos direcionados a um tratamento baseado no mecanismo do dano cerebral.

Palavras-chave: doença de Chagas, Tripanossomíase americana, cognição, doenças cerebrovasculares, patogênese.

Chagas disease, also called American trypanosomiasis, is one of the leading causes of cardiopathy and stroke in Latin America.¹⁻³ It is caused by a protozoan, *Trypanosoma cruzi*, and transmitted mostly by an insect vector. Between 16 and 18 million individuals are infected worldwide, most in an asymptomatic “indeterminate” form which may last decades before reactivation into a chronic form of tissue inflammation (usually heart, gut and peripheral nervous system), making eradication of the disease extremely challenging.¹ The numbers are awe-striking: in endemic areas, up to 25% of the population bear positive serologic tests for Chagas disease,⁴ usually infected as children; 30% will go on to develop a chronic form of cardiopathy and 10% will suffer a stroke often as young adults.⁵

In developed countries, most interest in Chagas dis-

ease has been directed at two more recent phenomena: the possibility of blood-borne transmission from immigrants of endemic areas;⁶⁻⁸ and the resurgence of acute forms of Chagas disease, including encephalitic forms, in patients with HIV co-infection.^{9,10} These forms will not be discussed here. While both are potentially important, the present article will focus on three more general questions relevant to all individuals infected with *T. cruzi*: is there evidence for brain involvement in Chagas disease? If so, what are the mechanisms for this involvement? Finally, what potential treatments exist?

Historical aspects

At the beginning of the 20th century, Carlos Chagas was a sanitarian tasked with implementing anti-malarial strate-

MD, PhD, Associate Professor, Coordinator of the Stroke Clinic, Federal University of Bahia. Head of Neurology Service and Neurocritical Care Unit, Hospital Espanhol in Salvador, BA, Brazil.

Jamary Oliveira-Filho – Rua Waldemar Falcão, 2106 / apt. 201 - 40296-710 Salvador BA - Brazil. E-mail: jamaryof@ufba.br

Disclosure: The author reports no conflicts of interest.

Received January 11, 2009. Accepted in final form February 12, 2009.

gies in Minas Gerais state, Brazil. With a curious mind, he heard from the local population of a disease inflicted by an insect bite and proceeded to describe not only the disease, but also its pathogen and mode of transmission. The main characteristics of the disease process were discovered, with an acute phase affecting most organ systems and a high parasitemia; an asymptomatic phase lasting up to 30 years; and a chronic phase with low parasitemia and reactivation of inflammation in two major organ systems, the heart and the gut.¹¹

At the time, Carlos Chagas suggested that there might be a chronic encephalitic form of the disease with progressive cognitive abnormalities. This idea was later refuted by other authors,^{12,13} who attributed brain symptomatology and pathological findings not to local inflammation, but to passive cardiopathy-related congestion and brain infarcts.

Pathological series

Only a handful of pathological series have investigated central nervous system involvement in Chagas disease.¹²⁻¹⁸ In the acute phase, inflammation is intense in the brain, cerebellum and brainstem. Multiple glial nodules occur with inflammation predominating in the white matter. The parasites are found mostly in glial cells, forming intracellular pseudocysts of the amastigote form of the trypanosome. Rare involvement of neurons and brain vessels is also found.

In the chronic cardiomyopathy phase, no parasites were found in the brain in the series described, except for rare patients co-infected by HIV.^{9,10} Most changes are attributable to passive congestion by left ventricular heart failure, low cardiac output, neuronal ischemia, and brain infarcts frequently stemming from a left ventricular apical thrombus. Rare cases of vasculitic and focal encephalitic involvement have also been described, but parasites were found very rarely in these cases of immunocompetent patients.^{12,15}

Brain atrophy was also observed by two separate investigators, Alencar and Queiroz.¹⁵⁻¹⁷ This finding is often overlooked in the literature and deserves further mention. While Alencar attributed brain atrophy to chronic ischemia,^{16,17} Queiroz noted that, when compared to other patients who died with a similar severity of heart involvement due to dilated idiopathic cardiomyopathy, Chagas disease patients more frequently presented with brain atrophy.^{13,15} Although he was unable to find a pathological mechanism for this brain atrophy, Queiroz was the first to note that further factors other than structural heart disease must be involved.

Other case series identified a unique population: patients with a history of Chagas disease who died of ischemic stroke, but without clinical or pathological signs of cardiac disease.¹⁹ Since these patients died without a thor-

ough investigation of stroke etiology, the cause of ischemic stroke in these cases remains unknown. Another limitation of previous pathological series was that no specific immune staining technique looking for more subtle, chronic inflammation was used.

Stroke and Chagas disease

Dilated cardiomyopathy due to Chagas disease is a highly embolic disease. Intracardiac thrombus is found in 36%²⁰ to 76%²¹ of autopsies, and in 23% of patients in a recent transesophageal and transthoracic echocardiographic study.²² Stroke is a major cause of death and incapacity in these patients, occurring in 10% to 20% of patients.^{5,22} These figures may be an underestimation, since microembolism may lead to mild cognitive dysfunction and not a more obvious acute stroke syndrome. In a recent study, our group detected microembolic signals on transcranial Doppler monitoring more frequently in Chagas disease patients than in patients with other cardiomyopathies (16.3% vs. 2.2%, $p < 0.05$).²³

Despite the obvious association between cardiac disease and ischemic stroke in Chagas disease, we and others have found patients with non-cardioembolic stroke mechanisms.^{5,19,24,25} In these patients, chronic inflammation due to Chagas disease may be sufficient to trigger endothelial dysfunction, platelet activation, the coagulation cascade, atherogenesis or a combination of the aforementioned mechanisms. Recently, using microarray analysis, we have detected activation of various genes in peripheral blood leukocytes associated with inflammation, atherogenesis and apoptosis, which are more frequently seen in Chagas disease patients compared to controls.²⁶

Thus, four additive mechanisms may contribute to ischemic stroke risk in Chagas disease: 1) cardioembolism causing classical acute stroke syndromes; 2) microembolism potentially causing cognitive dysfunction; 3) chronic inflammation leading to atherogenesis or activation of the coagulation system; and 4) less frequently, watershed infarcts from low cardiac output states.

Brain atrophy

As previously mentioned, pathological series raised the question of whether brain atrophy could be directly related to Chagas disease.¹⁵⁻¹⁷ However, this phenomenon may have been mere chance, as these series could not correct for known confounders of brain volume such as age, gender, co-morbidities, alcohol use, duration and severity of cardiomyopathy. Thus, we have recently compared volumes of brain, cerebellum and ventricles in 41 patients with Chagas disease and 32 controls with other cardiomyopathies matched for age and gender.²⁷ These patients also

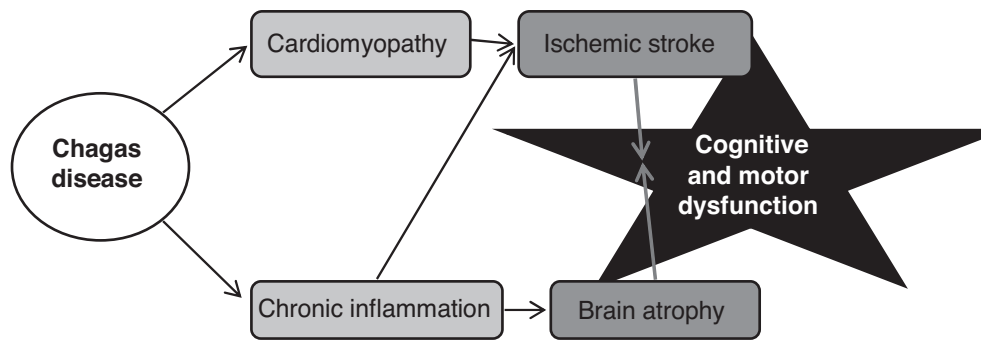

Figure 1. Proposed theory for brain dysfunction in Chagas disease. Chagas disease causes both structural heart damage and chronic activation of the immune system, mostly by Th1-type cytokines. Structural cardiomyopathy and chronic inflammation exert independent and synergistic effects on ischemic stroke risk, while chronic inflammation may induce brain atrophy. Finally, both multiple brain infarcts and brain atrophy impact brain dysfunction such as motor and cognitive deficits.

had similar cardiac disease severity and duration. Brain volume was a mean 15% lower in Chagas disease patients ($p < 0.001$). However, these patients harbored the same number of brain infarcts.

What, then, is the mechanism for this brain atrophy? Recently, normal volunteers in the Framingham Heart Study were submitted to magnetic resonance imaging scans.²⁸ In these individuals, high levels of TNF- α and IL-6, both markers of systemic inflammation, were found to be associated with brain atrophy. These same markers have been shown to be increased in patients with chronic chagasic cardiomyopathy²⁹⁻³¹ and may represent a link between chronic inflammation and a progressive form of brain atrophy.

Cognitive dysfunction

Despite the previous data showing brain involvement due to infarcts and atrophy, few groups have formally investigated cognitive function in Chagas disease. We found only one previous study on cognitive function in Chagas disease, in which the authors compared Chagas patients with normal controls.³² Several cognitive domains were affected, such as non-verbal reasoning, orientation, problem-solving and sequencing. However, these same abnormalities may be due to the presence of cardiomyopathy and its effects on the brain (i.e., from hypoperfusion or brain infarcts).

Another study evaluated 27 patients with either indeterminate or stage A cardiac form of Chagas disease (without structural cardiac damage) and an equal number of controls.³³ Unspecific white matter demyelination and electroencephalographic abnormalities were found but not associated with significant cognitive dysfunction. Brain atrophy was not described in this study.³³

In the present volume of *Dementia & Neuropsychologia*, we have published the first formal cognitive evaluation of Chagas disease patients controlling for the presence of cardiac disease, with the disease being the same in cases and controls alike.³⁴ Subtle abnormalities of visuo-spatial and visual memory deficits were detected. We have recently expanded the cognitive battery to include the clock drawing test and Luria's sequence and have found both to be more frequently abnormal in Chagas disease patients clinically unaffected by stroke (unpublished observation).

New theory proposition

Why propose a new theory? The short answer is that the current theory does not explain the type of brain involvement we and others see in Chagas disease patients. Current theory suggests that all brain involvement in Chagas disease is due to heart-related phenomena.

We propose that brain involvement in Chagas disease may be due to two main non-competing mechanisms (Figure 1). The first and probably most frequent involves structural heart damage from *T. cruzi*, formation of intracardiac thrombosis and embolization to the brain. The second co-existing mechanism involves the immune response to *T. cruzi*. Chronic inflammation, acting mostly by Th1-type cytokines (high TNF- α and IFN- γ , low IL-10),^{29-31,35} may accelerate atherosclerosis leading to ischemic stroke, and induce apoptosis leading to brain atrophy. Both structural heart disease and chronic inflammation impact cognition and stroke risk, but have potentially very different treatments.

Treatment considerations

Current treatment paradigms directly reflect the classic view of passive brain involvement due to heart disease.

Ischemic stroke due to Chagas disease is typically treated with oral anticoagulation (warfarin). Both “silent” infarcts and cognitive dysfunction go unnoticed and untreated.

We agree that patients with Chagas disease cardiomyopathy who suffer an ischemic stroke should be anticoagulated with warfarin, as should any other patient with other etiologies of dilated cardiomyopathy (e.g., ischemic, idiopathic). However, it is among the patient group without evidence of structural heart damage or embolic arrhythmias; or patients with cognitive dysfunction associated with brain atrophy, that no effective treatment has been tested at all. Should these patients be receiving anticoagulant, antiplatelet, anti-inflammatory, immune modulation or combined treatments? Current uncertainties are the perfect setting for high quality clinical trials. We owe this to our patients.

Grant supports – Dr. Oliveira-Filho has received support from the National Institutes of Health (NIH grant number 1 R21 TW006679-01) and the Brazilian Research Council (CNPq Productivity in Research Grant; CNPq National Institute of Science and Technology in Tropical Diseases Grant).

References

- Control of Chagas disease. Report of a WHO Expert Committee. World Health Organ Tech Rep Ser 1991;811:1-95.
- Anez N, Crisante G, Rojas A. Update on Chagas disease in Venezuela: a review. Mem Inst Oswaldo Cruz 2004;99:781-787.
- Aras R, Gomes I, Veiga M, Melo A. Vectorial transmission of Chagas' disease in Mulungu do Morro, Northeastern of Brazil. Rev Soc Bras Med Trop 2003;36:359-363.
- Aras R, Veiga M, Gomes I, et al. Prevalence of Chagas' disease in Mulungu do Morro northeastern Brazil. Arq Bras Cardiol 2002;78:441-443.
- Oliveira-Filho J, Viana LC, Vieira-de-Melo RM, et al. Chagas disease is an independent risk factor for stroke: baseline characteristics of a chagas disease cohort. Stroke 2005;36:2015-2017.
- Navin TR, Roberto RR, Juranek DD, et al. Human and sylvatic *Trypanosoma cruzi* infection in California. Am J Public Health 1985;75:366-369.
- Frank M, Hegenscheid B, Janitschke K, Weinke T. Prevalence and epidemiological significance of *Trypanosoma cruzi* infection among Latin American immigrants in Berlin, Germany. Infection 1997;25:355-358.
- Reesink HW. European strategies against the parasite transfusion risk. Transfus Clin Biol 2005;12:1-4.
- Cordova E, Boschi A, Ambrosioni J, Cudos C, Corti M. Reactivation of Chagas disease with central nervous system involvement in HIV-infected patients in Argentina, 1992-2007. Int J Infect Dis 2008;12:587-592.
- Sartori AM, Ibrahim KY, Nunes Westphalen EV, et al. Manifestations of Chagas disease (American trypanosomiasis) in patients with HIV/AIDS. Ann Trop Med Parasitol 2007;101:31-50.
- Chagas C. Nova entidade mórbida do homem. Resumo geral de estudos etiológicos e clínicos. Mem Inst Oswaldo Cruz 1911;3:219-275.
- Pittella JE, Meneguette C, Barbosa AJ. Histopathological and immunohistochemical study of the brain and heart in the chronic cardiac form of Chagas' disease. Arq Neuropsiquiatr 1993;51:8-15.
- de Queiroz AC, Ramos EA. [Anatomo-pathological study of the brain in idiopathic cardiomegaly]. Arq Neuropsiquiatr 1979;37:405-411.
- Pitella JE. Ischemic cerebral changes in the chronic chagasic cardiopathy. Arq Neuropsiquiatr 1984;42:105-115.
- de Queiroz AC. Estudo anatomopatológico do encéfalo na forma crônica da doença de Chagas. Rev Pat Trop 1978;7:135-145.
- Alencar A. Atrofia cerebral cortical na cardiopatia crônica Chagásica. O Hospital 1964;66:807-815.
- Alencar A. Atrofia do cérebro e anóxia na cardiopatia crônica da doença de Chagas. An Acad Bras Cien 1964;36:193-197.
- Alencar A. Alterações cerebrales em pacientes com cardiopatia crônica Chagásica. Arq Neuropsiquiatr 1967;25:191-198.
- Andrade Z, Sadigursky, M. Tromboembolismo em chagásicos sem insuficiência cardíaca. Gazeta Medica 1971:59-64.
- Samuel J, Oliveira M, Correa De Araujo RR, Navarro MA, Muccillo G. Cardiac thrombosis and thromboembolism in chronic Chagas' heart disease. Am J Cardiol 1983;52:147-151.
- Rocha HP, Andrade ZA. Pulmonary thrombo-embolic phenomena in subjects of chronic Chagas' myocarditis. Arq Bras Med 1955;45:355-364.
- Nunes MC, Barbosa MM, Rocha MO. Peculiar aspects of cardiogenic embolism in patients with Chagas' cardiomyopathy: a transthoracic and transesophageal echocardiographic study. J Am Soc Echocardiogr 2005;18:761-767.
- Jesus PAP, Vieira-de-Melo RM, Lacerda AM, et al. Chagas disease and microembolic signals on transcranial doppler are predictors of death in patients with congestive heart failure. Neurology 2007;68(suppl):394.
- Carod-Artal FJ, Vargas AP, Horan TA, Nunes LG. Chagasic cardiomyopathy is independently associated with ischemic stroke in Chagas disease. Stroke 2005;36:965-970.
- Carod-Artal FJ, Vargas AP, Melo M, Horan TA. American trypanosomiasis (Chagas' disease): an unrecognised cause of stroke. J Neurol Neurosurg Psychiatry 2003;74:516-518.
- Oliveira-Filho J, Camargo ECS, Oliveira LMB, et al. Genomic response profile in cardiomyopathy and stroke associated with Chagas disease: A microarray analysis study. Cerebrovasc Dis 2008;25(suppl. 2):107.
- Oliveira-Filho J, Vieira-de-Melo RM, Reis PSO, et al. Chagas disease is independently associated with brain atrophy. J Neurol (in press).

28. Jefferson AL, Massaro JM, Wolf PA, et al. Inflammatory biomarkers are associated with total brain volume: the Framingham Heart Study. *Neurology* 2007;68:1032-1038.
29. Abel LC, Rizzo LV, Ianni B, et al. Chronic Chagas' disease cardiomyopathy patients display an increased IFN-gamma response to *Trypanosoma cruzi* infection. *J Autoimmun* 2001;17:99-107.
30. Cunha-Neto E, Rizzo LV, Albuquerque F, et al. Cytokine production profile of heart-infiltrating T cells in Chagas' disease cardiomyopathy. *Braz J Med Biol Res* 1998;31:133-137.
31. Ferreira RC, Ianni BM, Abel LC, et al. Increased plasma levels of tumor necrosis factor-alpha in asymptomatic/"indeterminate" and Chagas disease cardiomyopathy patients. *Mem Inst Oswaldo Cruz* 2003;98:407-411.
32. Mangone CA, Sica RE, Pereyra S, et al. Cognitive impairment in human chronic Chagas' disease. *Arq Neuropsiquiatr* 1994;52:200-203.
33. Wackermann PV, Fernandes RM, Elias J, Jr., Dos Santos AC, Marques W, Jr., Barreira AA. Involvement of the central nervous system in the chronic form of Chagas' disease. *J Neurol Sci* 2008;269:152-157.
34. Dias JS, Lacerda AM, Vieira-de-Melo RM, et al. Cognitive dysfunction in chronic Chagas disease cardiomyopathy. *Dement Neuropsychol* 2009;3:27-33.
35. Costa GC, Rocha MO, Moreira PR, et al. Functional IL-10 Gene Polymorphism Is Associated with Chagas Disease Cardiomyopathy. *J Infect Dis* 2009;199:451-454.