



Brazilian Journal of Otorhinolaryngology

ISSN: 1808-8694

revista@aborlccf.org.br

Associação Brasileira de
Otorrinolaringologia e Cirurgia Cérvico-
Facial
Brasil

Cavalcanti do Egito Vasconcelos, Belmiro; Granja Porto, Gabriela; de Aguiar Soares Carneiro, Suzana
Célia

Post-trauma exophthalmos caused by a carotid-cavernous fistula

Brazilian Journal of Otorhinolaryngology, vol. 75, núm. 5, septiembre-octubre, 2009, p. 767

Associação Brasileira de Otorrinolaringologia e Cirurgia Cérvico-Facial

São Paulo, Brasil

Available in: <http://www.redalyc.org/articulo.oa?id=392437889023>

- How to cite
- Complete issue
- More information about this article
- Journal's homepage in redalyc.org

redalyc.org

Scientific Information System

Network of Scientific Journals from Latin America, the Caribbean, Spain and Portugal

Non-profit academic project, developed under the open access initiative

Post-trauma exophthalmos caused by a carotid-cavernous fistula

Belmiro Cavalcanti do Egito Vasconcelos¹, Gabriela
Granja Porto², Suzana Célia de Aguiar Soares
Carneiro³

Keywords: exophthalmos, wounds, carotid-cavernous fistula, injuries.

INTRODUCTION

Fistulae may be defined as direct connections between arteries and veins¹. Carotid-cavernous fistulae (CCF) are formed secondarily to abnormal communications between the cavernous portion of the carotid artery and the venous plexus of the cavernous sinus¹⁻³.

Traumatic fistulae usually result from injuries to the internal carotid artery in its course to the cavernous sinus⁴. These types of fistula frequently appear a few weeks after trauma with signs and symptoms related to increased venous pressure transmitted through the ophthalmic vein, a valve-free vessel².

This paper presents the means to diagnose carotid-cavernous fistulae and a case report.

CASE PRESENTATION

A 17-year-old male was injured in his face as a result of an accident with a firearm. Initial treatment consisted of conservative debridement; the wound was cleaned and soft tissue sutured. Fifteen days after the accident the patient came back to our service complaining of left eye pain and edema in the ipsilateral orbit. Physical examination revealed proptosis and limited mobility of the left eye (Fig. 1A). Murmur was observed in the left orbit. No cranial nerve deficit was identified. Before such clinical findings, the patient was diagnosed with carotid-cavernous fistula (CCF) and was referred to the ophthalmologist for further examination and vascular therapy. Contrast-enhanced CT scans showed a much dilated superior ophthalmic vein suggestive of fistula (Fig. 1B). Brain digital angiography revealed the presence of a post-traumatic CCF with direct cavernous sinus opacification and filling of the superior ophthalmic vein (Fig. 1C). CCF balloon embolization was subsequently attempted by a vascular surgeon using the bifemoral approach with no success.

A microcatheter was then passed through the right vertebral artery. The de-

vice was navigated from the left posterior communicating artery, anteriorly to the intracavernous position and distally to the left carotid; the fistula was embolized with detachable coils and completely removed using this approach (Fig. 1D). Three weeks into treatment both the fistula and the proptosis regressed. Orbit murmur could no longer be observed. The patient recovered from the symptoms and remained free of neurologic deficit.

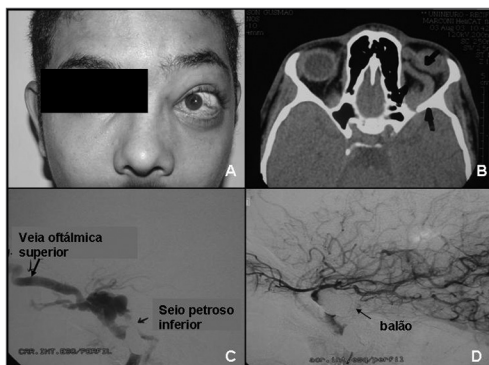

Figure 1 (A-D) - A - Proptosis; B - CT scan reveals much dilated superior ophthalmic vein; C - brain digital angiography; D - carotid-cavernous fistula balloon embolization.

DISCUSSION

Carotid-cavernous fistulae are rare trauma complications³. Incidence rates range between 0.2-0.3% in all cases of head and face trauma⁵. Pulsating exophthalmia, orbit murmur, conjunctival hyposphagma, ophthalmoplegia, eye pain, and reduced visual acuity are the most frequently observed signs and symptoms⁵. Our patient presented ecchymosis, limited eye mobility, eye pain, proptosis, and orbit murmur, as also found in the literature.

There is consensus in the literature^{2,3,4} over the use of transarterial balloons to treat CCF. Ideally, fistulae should be embolized at the time the injury is diagnosed⁵, as performed in our case.

The size of both cavernous sinus and fistula may affect the CCF embolization

CONCLUSION

Carotid-cavernous fistulae are rarely seen in the daily practice of oral and maxillofacial surgery. Although they may appear at a later time secondary to face trauma, oral and maxillofacial surgeons must pay close attention to the early symptoms reported by the patient and progressive ipsilateral orbit edema at 15 days after trauma.

REFERENCES

1. Koebe CJ, Horowitz M, Jungreis C, Levy E, Pless M. Alcohol Embolization of Carotid-Cavernous Indirect Fistulae. *Neurosurgery*. 2003;52(5):1111-6.
2. Mostafa G, Sing RF, Matthews BD, Heniford BT. Traumatic Carotid Cavernous Fistula. *J Am Coll Surg*. 2002;194(6):841.
3. Jacobson BEBA, Nesbit GMM, Ahuja AMD, Stanley B. Traumatic Indirect Carotid-Cavernous Fistula: Report of two Cases. *Neurosurgery*. 1996;39(6):1235-8.
4. Fu Y, Ohata K, Tsuyuguchi N, Hara M. Direct Surgery for Posttraumatic Carotid-cavernous Fistula as a Result of an Intradural Pseudoaneurysm: Case Report. *Neurosurgery*. 2002;51(4):1071-4.
5. Iida K, Kurisu K, Arita K, et al. Critical Cerebral Ischemia Revealed by Magnetic Resonance Imaging in a Traumatic Carotid-Cavernous Fistula without High-Risk Patterns on Angiograms: A Case Report. *J Trauma*. 2002;53:109-11.
6. Ahn JY, Lee BH, Joo JY. Stent-assisted Guglielmi detachable coil embolisation for the treatment of a traumatic carotid cavernous fistula. *J Clin Neurosci*. 2003;10(1):96-8.

¹ PhD, Graduate Program Coordinator at UPE.

² MSc in Oral and Maxillofacial Surgery and Trauma, Doctoral student in Oral and Maxillofacial Surgery and Trauma.

³ MSc in Oral and Maxillofacial Surgery and Trauma, Doctoral student in Oral and Maxillofacial Surgery and Trauma.

Paper submitted to the BJORL-SGP (Publishing Management System - Brazilian Journal of Otorhinolaryngology) on June 15, 2007; and accepted on September 22, 2007. cod. 4611