



Brazilian Journal of Otorhinolaryngology

ISSN: 1808-8694

revista@aborlccf.org.br

Associação Brasileira de  
Otorrinolaringologia e Cirurgia Cérvico-  
Facial  
Brasil

Fiuza Funicello Dualibi, Ana Paula; Martins, Ana Maria; Moreira, Gustavo Antônio;  
Frasson de Azevedo, Marisa; Fujita, Reginaldo Raimundo; Nagata Pignatari, Shirley  
Shizue

The impact of laronidase treatment in otolaryngological manifestations of patients with  
mucopolysaccharidosis

Brazilian Journal of Otorhinolaryngology, vol. 82, núm. 5, septiembre-octubre, 2016, pp.  
522-528

Associação Brasileira de Otorrinolaringologia e Cirurgia Cérvico-Facial  
São Paulo, Brasil

Available in: <http://www.redalyc.org/articulo.oa?id=392447453006>

- How to cite
- Complete issue
- More information about this article
- Journal's homepage in redalyc.org

redalyc.org

Scientific Information System

Network of Scientific Journals from Latin America, the Caribbean, Spain and Portugal

Non-profit academic project, developed under the open access initiative



# Brazilian Journal of OTORHINOLARYNGOLOGY

[www.bjorl.org](http://www.bjorl.org)



## ORIGINAL ARTICLE

### The impact of laronidase treatment in otolaryngological manifestations of patients with mucopolysaccharidosis<sup>☆</sup>



Ana Paula Fiuza Funicello Dualibi<sup>a,\*</sup>, Ana Maria Martins<sup>b</sup>,  
Gustavo Antônio Moreira<sup>b</sup>, Marisa Frasson de Azevedo<sup>a</sup>,  
Reginaldo Raimundo Fujita<sup>a</sup>, Shirley Shizue Nagata Pignatari<sup>a</sup>

<sup>a</sup> Universidade Federal de São Paulo (EPM–UNIFESP), Escola Paulista de Medicina, Departamento de Otorrinolaringologia e Cirurgia de Cabeça e Pescoço, São Paulo, SP, Brazil

<sup>b</sup> Universidade Federal de São Paulo (EPM–UNIFESP), Escola Paulista de Medicina, Departamento de Pediatria, São Paulo, SP, Brazil

Received 24 July 2015; accepted 3 September 2015

Available online 17 December 2015

#### KEYWORDS

Mucopolysaccharidosis I;  
Laronidase;  
Enzymatic  
replacement therapy;  
URT infections;  
Sleep apnea;  
Hearing loss

#### Abstract

**Introduction:** Mucopolysaccharidosis (MPS) is a lysosomal storage disease caused by deficiency of  $\alpha$ -L-iduronidase. The otolaryngological findings include hearing loss, otorrhea, recurrent otitis, hypertrophy of tonsils and adenoid, recurrent rhinosinusitis, speech disorders, snoring, oral breathing and nasal obstruction.

**Objective:** To evaluate the impact of enzymatic replacement therapy with laronidase (Aldurazyme<sup>®</sup>) in patients with mucopolysaccharidosis (MPS I), regarding sleep and hearing disorders, and clinical manifestations in the upper respiratory tract (URT).

**Methods:** Nine patients with MPS I (8 Hurler-Scheie, and 1 Scheie phenotypes) of both sexes, ages ranging between 3 and 20 years, were included in this study. Patients were evaluated between seven and 11 months before the treatment and between 16 and 22 months after the onset of the enzymatic replacement. They were all submitted to a clinical and otolaryngological evaluation, including nasofibroscopical, polysomnographic and audiologic exams.

**Results:** The results' data showed decreasing of the frequency of ear, nose and throat infections, with improvement of the rhinorrhea and respiratory quality. No remarkable changes were observed regarding macroglossia and tonsil and adenoid hypertrophy. Audiometric and polysomnographic evaluations did not show statistical significance.

<sup>☆</sup> Please cite this article as: Dualibi AP, Martins AM, Moreira GA, de Azevedo MF, Fujita RR, Pignatari SS. The impact of laronidase treatment in otolaryngological manifestations of patients with mucopolysaccharidosis. Braz J Otorhinolaryngol. 2016;82:522–8.

\* Corresponding author.

E-mail: [jpedualibi@uol.com.br](mailto:jpedualibi@uol.com.br) (A.P. Dualibi).

**Conclusion:** Enzymatic replacement therapy in patients with mucopolysaccharidosis I provides control of recurrent URT infections, rhinorrhea and respiratory quality, however it is does not seem to improve audiologic and polisomnographic parameters, with no effect on adenoid and tonsils hypertrophy and macroglossia.

© 2015 Associação Brasileira de Otorrinolaringologia e Cirurgia Cérvico-Facial. Published by Elsevier Editora Ltda. This is an open access article under the CC BY license (<http://creativecommons.org/licenses/by/4.0/>).

## PALAVRAS-CHAVE

Mucopolissacaridose I;  
Laronidase;  
Terapia de reposição  
enzimática;  
Infecções do TRS;  
Apneia do sono;  
Perda auditiva

## Impacto do tratamento com laronidase nas manifestações otorrinolaringológicas de pacientes com mucopolissacaridose

### Resumo

**Introdução:** Mucopolissacaridose (MPS) é uma doença de depósito lisossômico causada pela deficiência de  $\alpha$ -L-iduronidase. Os achados otorrinolaringológicos incluem perda auditiva, otorreia, otites de repetição, hipertrofia adenotonsilar, rinossinusite recorrente, distúrbios da fala, roncos, respiração bucal e obstrução nasal.

**Objetivo:** Avaliar o impacto da terapia de reposição enzimática com laronidase (Aldurazyme®) em pacientes com mucopolissacaridose I (MPS I) em relação ao sono, distúrbios auditivos e manifestações clínicas do trato respiratório superior (TRS).

**Método:** Nove pacientes com MPS I (oito com fenótipo Hurler-Scheie e um com fenótipo Scheie), de ambos os sexos, com idades variando entre 3 e 20 anos, foram incluídos neste estudo. Os pacientes foram avaliados entre 7 e 11 meses antes do tratamento e entre 16 e 22 meses após o início da reposição enzimática. Todos foram submetidos a uma avaliação clínica e otorrinolaringológica, incluindo nasofibrosopia, polissonografia e exames radiológicos.

**Resultados:** Os dados dos resultados mostraram diminuição da frequência de infecções de orelha, nariz e garganta, com melhora da rinorreia e da qualidade respiratória. Mudanças significativas não foram observadas em relação à macroglossia e à hipertrofia adenotonsilar. Avaliações audiométricas e polissonográficas não apresentaram significância estatística.

**Conclusão:** A terapia de reposição enzimática em pacientes com mucopolissacaridose I fornece controle de infecções recorrentes do TRS, rinorreia e qualidade respiratória, porém, não parece melhorar os parâmetros audiológicos e polissonográficos, ou exercer efeito sobre a hipertrofia adenotonsilar e macroglossia.

© 2015 Associação Brasileira de Otorrinolaringologia e Cirurgia Cérvico-Facial. Publicado por Elsevier Editora Ltda. Este é um artigo Open Access sob uma licença CC BY (<http://creativecommons.org/licenses/by/4.0/>).

## Introduction

Mucopolysaccharidosis (MPS) is a lysosomal storage disease caused by deficiency of an enzyme involved in the degradation of glycosaminoglycans (GAGs). They are classified according to the involved enzyme and GAG in seven types: I (Hurler, Hurler Scheie and Scheie), II (Hunter), III (Sanfillipo), IV (Morquio), VI (Maroteaux Lamy), VII (Sly) e IX (Natowicz).<sup>1-3</sup>

MPS I is caused by deficiency of  $\alpha$ -L-iduronidase, which leads to intralysosomal deposits of dermatan and heparan sulfate. It is an autosomic recessive genetic disease, with estimated incidence varying from 1:100,000 for severe cases to 1:800,000 for cases with mild manifestations.<sup>4</sup>

Clinical manifestations of MPS I are extremely heterogeneous, with symptoms that evolve in many ways, from very mild manifestations of late development, without cognitive disorders, and high life time expectation (Scheie), to very severe cases of early onset, rapidly progressive, with neural degeneration and limited capabilities

in life, usually manifested by the first decade (Hurler), and passing through an intermediary level of severity (Hurler-Scheie).<sup>1,2,5</sup>

The disease may involve nervous, skeleton, digestive, cardiac, superior and inferior respiratory systems presenting different levels of severity in an independent manner. Regarding the otolaryngological findings, the most frequent symptoms include hearing loss, otorrhea, recurrent otitis, hypertrophy of tonsils and adenoid, recurrent rhinosinusitis, speech disorders, snoring, oral breathing and nasal obstruction.<sup>1,2,6</sup>

Obstructive sleep apnea and hypopnea syndrome (OSAHS) is frequently diagnosed in MPS I patients. Obstructive and restrictive factors such as reduction of the thoracic volume (musculoskeletal alterations), restriction of the diaphragmatic movement due to hepatosplenomegaly, presence of atelectasis secondary to the reduction of the lung volume, deposit of GAGs into the pulmonary interstitial tissue, tracheal stenosis, vocal cord thickening, adenoid and tonsil hypertrophy, macroglossia, short neck, thickened high

positioned epiglottis, presence of abundant thick nasal mucous, and limited mouth opening are mainly responsible for the respiratory disorders.<sup>6–11</sup> Hearing loss is also common in patients with MPS I. Although the nature of hearing loss may be conductive, sensorineural or mixed, conductive hearing loss is more frequent and can be explained by several factors, such as the thickening of the middle ear mucus and eardrum produced by deposits of GAGs, Eustachian tube obstruction, ossicular chain malformation, hypopneumatization of the temporal bone and presence of thick copious mucus. Mechanisms to explain the sensorineural hearing loss are unclear. It is believed that a progressive hyperplasia of the arachnoid membrane can compress the cochlear nerve, and that the storage of GAGs inside neurovascular structures of the inner ear, along with alterations of the hairy cells consequent to metabolic disorders usually present in patients with MPS, may be contributory factors.<sup>2,9,12–17</sup>

Due to the multisystem involvement, treatment is usually multidisciplinary. Until the 1970s, treatment consisted in palliative methods to improve the quality of life. Currently, the two principal therapeutic tools of MPS I are based on enzymatic replacement (ERT) and transplantation of hematopoietic cells (HCT). The enzymes produced by stem cells from bone marrow or umbilical cord restore to the patient the ability of degradation. Since 1981, more than 200 children have been submitted to this type of treatment. The HCT produces resolution or improvement of OSAHS and conductive hearing loss. The major problem related to this treatment is the high rate of morbidity and mortality (40%), and the difficulty to find compatible bone marrow. Because of the high risk related to this therapy, it is restricted to children with severe disease, preferable before the 18th month of life, when the CNS alterations usually begin to occur.<sup>18–21</sup>

Laronidase (Aldurazyme®) is the enzyme used in MPS I, and it is produced by recombinant DNA technique. Clinical trials with ERT have shown improving of the respiratory status. It was approved by commercial use in 2003, and since then more than 330 patients have been treated.<sup>22–26</sup> Although improvement of the respiratory conditions is frequently mentioned in the majority of the reports, few studies have addressed the hearing problems and other otolaryngological findings that remain unclear.<sup>27,28</sup>

The individuals included in this study are part of the first clinical trial of treatment of MPS I with laronidase in Brazil.

The objective was to evaluate the impact of ERT with laronidase in respiratory and audiological manifestations of patients with MPS I and clinical manifestations in the upper respiratory tract (URT).

## Method

Nine patients with MPS I (no-Hurler phenotype) were evaluated after approval of the Committee of Ethics in Research (protocol 0337/05).

Each patient received 52 infusions of laronidase, 0.54 mg/kg/dose.

They were all submitted to at least two otolaryngological evaluations, including nasofibrosopic, polysomnographic and audiological examination, between seven and 11 months

before and between 16 and 22 months after the beginning of the treatment.

Tonsils 3 and 4 according to Brodsky classification, and adenoids occupying more than 70% of the choanae were considered hypertrophic.<sup>29</sup>

The data obtained from polysomnographic examination (PSG) were analyzed according to the parameters defined by the American Thoracic Society (index of apnea hipopnea >1 event/h in children under 14 years of age and >5 events/h in older children).<sup>30,31</sup>

Audiological evaluation was accomplished by conventional audiometric exam alone or with visual reinforcement. Analysis of the data was based on SRT ("speech reception threshold"). It was considered normal when the SRT was < or equal 20 (dB). Imitanciometric curve was interpreted according to Jerger classification (1970).<sup>32,33</sup>

Statistical evaluation was analyzed by the Friedman test (non-parametric). The value of rejection for hypothesis of nullity was fixed for values < or equal 0.05. Significance was marked as (\*). Non-significant (NS).

## Results

From the nine patients initially evaluated, two did not return for the second visit after the beginning of treatment and were not included in the statistical analysis. Four patients were female and five male, and ages ranged between 3 and 20 years (median of 8 years).

One patient did not have a pre-treatment polysomnographic exam and was not included in the final polysomnographic evaluation.

Three patients had undergone ENT surgery before the start of this study: in addition to myringotomy with ventilating tube placement, one patient underwent adenoidectomy at the age of 7, one patient was referred to adenotonsillectomy at the age of 4 and another patient held elective tracheotomy and adenoidectomy at 4 years of age.

Fig. 1 shows that nasal obstruction, snoring, oral breathing, apnea, rhinorrhea, and recurrent URT infections improved with ERT in practically all patients.

Otolaryngological examination showed that macroglossia and appearance of the tympanic membrane (retraction) did not change after ERT. In the three patients without tympanic membrane retraction, two had patent ventilating tubes in place. All patients experienced reduction of nasal mucus after ERT (Fig. 2).

Naso-fiberscopic examination also showed reduction of the nasal secretion, however, reduction of tonsil size was not observed (Fig. 3).

The results obtained by audiometric evaluation are shown in Table 1. Statistical analysis did not demonstrate significance of the differences between pre- and post-ERT.

Tympanometry was performed in only five patients, since two had bilateral patent ventilating tubes in place at the moment of the evaluation. In the first evaluation four of them presented B-type curve and one patient presented A-type curve, remaining unchanged after ERT.

Results obtained with polysomnographic exams are shown in Table 2. Statistical analysis did not show significance between the parameters pre- and post-therapy.

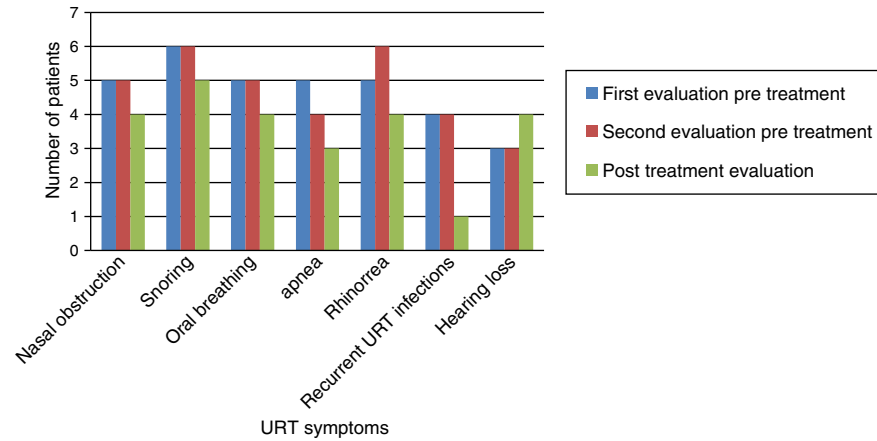

**Figure 1** Otolaryngological symptoms obtained from directed anamnesis.

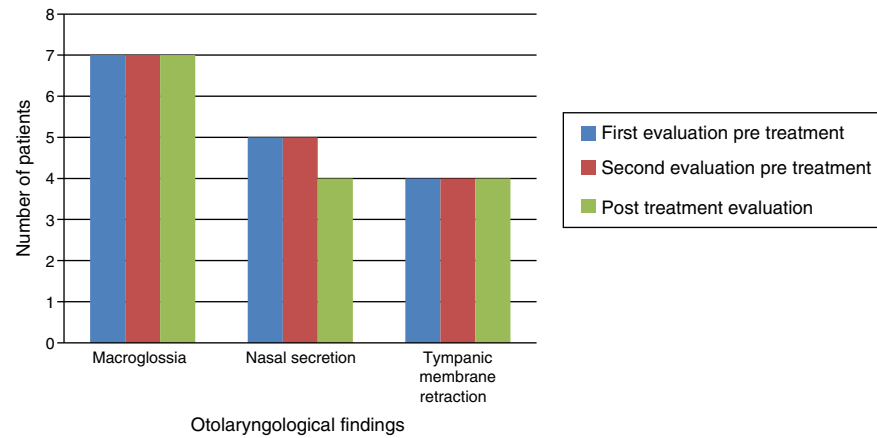

**Figure 2** Otolaryngological findings.

## Discussion

Since the first description of MPS, at the beginning of the 20th century, the knowledge of this progressive disease of large phenotypic diversity, as well as significant limitation

of quality and expectancy of life have expanded considerably. However, despite the remarkable improvement of the understanding of its natural history and treatment, many questions remain unsolved. There is a lack of information regarding the evolution of non-treated patients, and the

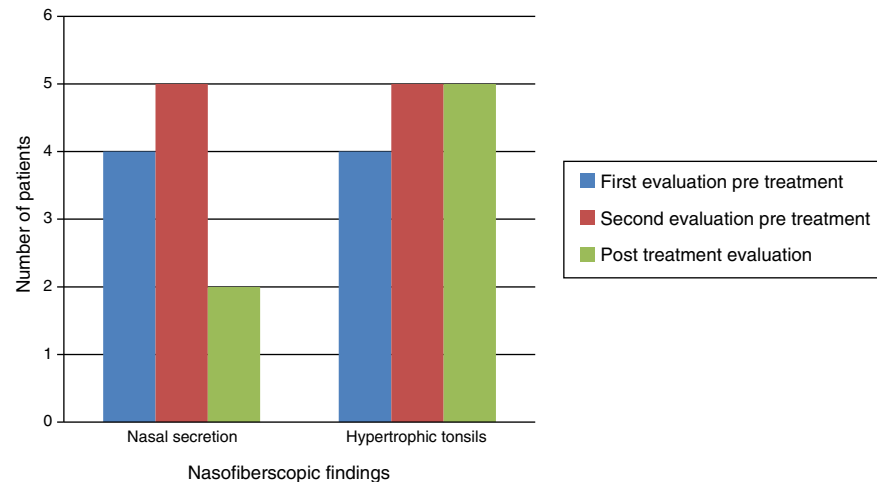

**Figure 3** Major findings at the naso-fiberscopy examination.

**Table 1** Results of STR (dB).

Patients	1st evaluation pre treatment		2nd evaluation pre treatment		3rd evaluation post treatment	
	RE	LE	RE	LE	RE	LE
1	30	35	15	20	20	15
2	20	20	25	25	20	30
3	50	60	50	60	65	55
4	55	50	60	35	55	35
5	80	60	90	95	75	80
6	45	50	75	70	80	70
7	75	75	60	60	55	70

Friedman's test:  $\chi^2$  calc = 0.240; N.S.,  $p = 0.887$ .

rarity and large phenotypic heterogenicity of MPS I make the development of a study of clinical relevance difficult, particularly due to the diversity of clinical presentations. The absence of specific scores and biomarkers represents an additional problem to monitor the efficacy of any kind of therapeutic protocol.<sup>4</sup>

Most of the studies enrolling patients with MPS I and ERT have addressed more advanced stages of the disease. The present study is prospective, observational longitudinal, and the patients were already presenting established lesions. This may have contributed to the low expressive results.

Otolaryngological complaints (oral breathing, snoring, hearing loss, nasal obstruction, rhinorrhea, recurrent URT infections) and clinical findings (macroglossia, hypertrophy of tonsils and adenoid, nasal secretion and retraction of tympanic membrane) are frequently reported in the medical literature.<sup>8–12</sup>

In our study, we observed a decrease in frequency of practically all otolaryngologic complains after ERT, with marked reduction in rhinorrhea and URT recurrent infections. We believe that the reduction of the GAG deposits in the middle ear and URT, and consequent improvement of the nasal flow and Eustachian tube could have been the reason for such improvement. Interestingly, hypoacusia frequency increased after ERT.

Most of our results are similar to those reported in the literature. In phase I/II clinical trials, authors have reported 90% of the patients presenting with recurrent URT

infections, and improvement after ERT.<sup>23</sup> Sardón et al. described two patients under ERT, with significant reduction of the tracheotomy secretions in one of the patients after 40 weeks of laronidase, although no improvement of the hypoacusia could be observed.<sup>28</sup> Tokic et al., in 2007, reported two cases of MPS I submitted to ERT, with remarkable improvement of the URT recurrent infections in both patients, and also improvement of the audiological parameters.<sup>29</sup>

Along the time, naso-fiberoptic examination showed continuous increase of hypertrophy of tonsils and adenoids, as much as nasal secretions, in evaluations before ERT. After the beginning of ERT, nasal secretion showed important reduction, but no changes regarding tonsils' hypertrophy were observed. There are no references in the literature regarding the volume of the tonsils and adenoids in MPS I patients submitted to ERT. However, some authors performed tonsillectomy and adenoidectomy in at least five patients undergoing ERT, and this fact may reflect the absence of improvement of this clinical parameter.<sup>27</sup>

Regarding the hearing loss, there is a consensus among the reports that MPS I patients present with hypoacusia, and although some authors report improvement after HCT, few have evaluated the evolution of dysacusia after ERT. Sardón et al., in 2005, evaluated two patients performing brain evoked response audiometry (BERA), detecting conductive hearing loss in one. The patient did not present improvement after ERT.<sup>23</sup> Tokic et al., in 2007, also evaluated two

**Table 2** Apnea–hypopnea indexes (IAH) and time of sleep with oxygen saturation inferior to 90%.

Patients	IAH			T sat < 90%		
	1st	2nd	3rd	1st	2nd	3rd
1	10.9	12.3	12.3	2.7	12.5	12.5
2	11.2	1.3	39.3	2	0	7
3	0.3	0	0.4	10	20	32
4	48.1	54.5	60.6	100	91	94
5	9.3	14	10.6	3.4	7	2
6	17.6	15.4	14.1	2.3	0.2	0

Friedman's test.

IAH,  $\chi^2$  calc = 1.826; N.S.,  $p = 0.401$ .

Time of sleep with oxygen sat < 90%,  $\chi^2$  calc = 0.087; N.S.,  $p = 0.957$ .



patients hearing by using traditional audiometry. A mixed conductive-sensorineural hearing loss was observed in one patient, with no changes after ERT, and conductive hearing loss was observed in the other, which presented improvement of the thresholds from 30 dB to 10 dB in one ear and 90 dB to 60 dB in the other ear after ERT.<sup>29</sup>

One hundred percent of our patients presented hearing loss of varying levels. Two patients had ventilation tubes in place and were not submitted to tympanometry. Type-B curve was observed in 80% of the remaining five patients. There was no statistical significance of the values between just before and after ERT, however, according to the medians, it was possible to verify that the hearing loss was getting worse before ERT, and had a slight increase after treatment. Along with the improvement of the URT infections and rhinorrhea, a better result regarding the hearing thresholds was also expected, but possibly other factors such as ossicular chain malformation, thickening of the middle ear mucosa, and Eustachian tube dysfunction were responsible for the maintenance of the audiological status. On the other hand, sensorineural hearing losses are usually progressive and tend to worsen the audiological threshold of MPS I patients, even during ERT, since the enzyme does not cross the hematoencephalic barrier.<sup>17</sup>

When first submitted to polysomnographic examination, all patients presented OSAHS, except one patient who had had tracheostomy before the beginning of the study, and no OSAHS was registered in any occasion. Overall, the results did not show statistical difference between the pre- and post-ERT measurements, however, based on the medians, we observed that the polysomnographic parameters were deteriorating before therapy and presented stabilization after the ERT. This phenomenon was also observed for the medians of the time of oxyhemoglobin under 90%.

According to the literature most of the patients improved their respiratory status after ERT. Phases I/II clinical trials have shown that all patients with OSAHS presented reduction of the IAH after 52 weeks of ERT (mean of 2.1–1 event/h); two patients had reduction of sleep time with oxygen saturation under 90%; one patient had improvement in sleep time. After six years of follow-up, five out of six patients were re-evaluated, four presented improvement or stabilization of the respiratory status, and one patient was worse.<sup>26</sup>

Phase III study also showed reduction of the IAH in patients treated with enzyme when compared to a placebo group (reduction of 6 events/h in the treated group, increase of 0.3 event/h in the placebo group). In a study addressing children under the age of 5 years, reduction of 8.5% of the IAH was observed. However, among six patients who presented normal IAH before treatment, four remained normal and two got worse after therapy.<sup>25</sup> Tokic et al. also reported normalization to the IAH in two patients after 12 weeks of treatment, along with improvement of the respiratory pattern.<sup>29</sup>

Few isolated reports, however, present contrary results regarding the respiratory quality. Sardón et al. had a patient with tracheotomy who did not show improvement of the respiratory quality after ERT.<sup>23</sup> Thomas et al. described a severely diseased patient treated with ERT for three years with no changes on the progression of the obstructive picture.<sup>34</sup>

Due to the progressive pattern of MPS I, stabilization or reduction of lesions and speed of the disease progression are considered as benefits from the therapy.<sup>2,26</sup>

When a questionnaire is completed by the patients, studies have shown improvement in daily activities performance. Our patients have also described a general improvement, even regarding the hypoacusia, sleep and respiratory quality, which we could not demonstrate through the results of the objective exams (audiometric and polysomnographic evaluations).

Current challenges for ERT, besides the development of an early diagnostic protocol (neonatal screening test), consist of prediction of the severity of the disease, in order to make an adequate choice of treatment, to develop an adequate treatment for the neuropathies, and to find ways for an effective monitoring, with specific instruments to quantify the improvement of life quality as well as efficacy and effectiveness of the employed therapy. Longer follow-ups can also contribute to the knowledge of the side effects of the ERT as much as the evaluation of the evolution of each system in order to plan associated treatment programs.<sup>2,35,36</sup>

Although this was a study project of a small sampling, overall there was a remarkable improvement of the quality of life of patients and a high level of satisfaction by the relatives and health care professionals produced by the ERT.

## Conclusion

According to the results obtained from this study, we observed that MPS I patients submitted to ERT with laronidase (Aldurazyme®) present improvement of the URT recurrent infections, rhinorrhea, and general respiratory status, without however presenting expressive and significant improvement of the hearing loss, tympanometric curve pattern, sleep disorders, macroglossia and tonsils and adenoid hypertrophy.

## Conflicts of interest

The authors declare no conflicts of interest.

## References

1. Neufeld EF, Muenzer J. The mucopolysaccharidoses. In: Scriver CR, Beaudet AL, Sly WS, Valle D, editors. *The metabolic bases of inherited disease*. 8th ed. New York: McGraw Hill; 2001. p. 3421–52.
2. Wraith JE. The first 5 years of clinical experience with laronidase enzyme replacement therapy for mucopolysaccharidosis I. *Expert Opin Pharmacother*. 2005;6:489–506.
3. Martins AM. Mucopolissacaridoses: Manual de Orientações; 2003 <http://www.unifesp.br/centros/creim/downloads/gz-mps-apostila-2003.pdf>
4. Pastores GM, Arn P, Beck M, Clarke JTR, Guffon N, Kaplan P, et al. The MPS I Registry: design, methodology and early findings of a global disease registry for monitoring patients with mucopolysaccharidosis type I. *Mol Genet Metabol*. 2007;91:37–47.
5. Wraith JE, Hopwood JJ, Fuller M, Meikle PJ, Brooks DA. Laronidase treatment of mucopolysaccharidosis I. *Biodrugs*. 2005;19:1–7.

6. Nayak DR, Balakrishnan R, Adolph S. Endoscopic adenoidectomy in a case of Scheie syndrome (MPS IH). *Int J Pediatr Otorhinolaryngol.* 1998;44:177–81.
7. Brady RO. Enzyme replacement for lysosomal diseases. *Annu Rev Med.* 2006;57:283–96.
8. Leighton SEJ, Papsin B, Vellodi A, Dinwiddie R, Lane R. Disordered breathing during sleep in patients with mucopolysaccharidoses. *Int J Pediatr Otorhinolaryngol.* 2001;58:127–38.
9. Ruckenstein MJ, MacDonald RE, Clarke JTR, Forte V. The management of otolaryngological problems in the mucopolysaccharidoses: a retrospective review. *J Otolaryngol.* 1991;20:177–83.
10. Semenza GL, Pyeritz RE. Respiratory complications of mucopolysaccharide storage disorders. *Medicine.* 1988;67:209–19.
11. Shapiro J, Strome M, Crocker AC. Airway obstruction and sleep apnea in Hurler and Hunter syndromes. *Ann Otol Rhinol Laryngol.* 1985;94:458–61.
12. Gocer C, Linthicum FH. Hurler disease. *Otol Neurotol.* 2004;25:81–2.
13. Bredenkamp JK, Smith ME, Dudley JP, Williams JC, Crumley RL, Crockett DM. Otolaryngologic manifestations of the mucopolysaccharidoses. *Ann Otol Rhinol Laryngol.* 1992;101:472–8.
14. Friedmann I, Spellacy E, Crow J, Watts RWE. Histopathological studies of the temporal bones in Hurler's disease. *J Laryngol Otol.* 1985;99:29–41.
15. Hayes E, Babin R, Platz C. The otologic manifestations of mucopolysaccharidosis. *Am J Otol.* 1980;2:65–9.
16. Komura Y, Kaga K, Ogawa Y, Yamaguchi Y, Tsuzuku T, Suzuki JI. ABR and temporal bone pathology in Hurler's disease. *Int J Pediatr Otorhinolaryngol.* 1998;43:179–88.
17. Schachern PA, Shea DA, Papparella MM. Mucopolysaccharidosis IH (Hurler's Syndrome) and human temporal bone histopathology. *Ann Otol Rhinol Laryngol.* 1984;93:65–9.
18. Guffon N, Souillet G, Maire I, Straczek J, Guibaud P. Follow up of nine patients with Hurler syndrome after bone marrow transplantation. *J Pediatr.* 1998;33:119–25.
19. Malone BN, Whitley CB, Duvall AJ, Belani K, Sibley RK, Ramsay NKC, et al. Resolution of obstructive sleep apnea in Hurler syndrome after bone marrow transplantation. *Int J Pediatr Otorhinolaryngol.* 1988;15:23–31.
20. Papsin BC, Vellodi A, Bailey CM, Ratcliffe PC, Leighton SEJ. Otologic and laryngologic manifestations of mucopolysaccharidoses after bone marrow transplantation. *Otolaryngol Head Neck Surg.* 1998;118:30–6.
21. Peters C, Steward CG. Hematopoietic cell transplantation for inherited metabolic diseases: an overview of outcomes and practice guidelines. *Bone Marrow Transplant.* 2003;31:229–39.
22. Kakkis ED, Muenzer J, Tiller GE, Waber L, Belmont J, Passage M, et al. Enzyme replacement therapy in mucopolysaccharidosis I. *N Engl J Med.* 2001;344:182–8.
23. Clarke LA, Wraith JE, Beck M, Kolodny EH, Pastores GM, Muenzer J. Aldurazyme® enzyme replacement therapy for MPS I: 48-week extension data. *Am J Hum Genet.* 2003;73:623.
24. Wraith JE, Clarke LA, Beck M, Kolodny EH, Pastores GM, Muenzer J, et al. Enzyme replacement therapy for mucopolysaccharidosis I: a randomized, double-blinded, placebo-controlled, multinational study of recombinant human  $\alpha$ -L-iduronidase (laronidase). *J Pediatr.* 2004;144:581–8.
25. Sifuentes M, Doroshov R, Hoft R, Mason G, Walot I, Diamant M, et al. A follow-up study of MPS I patients treated with laronidase enzyme replacement therapy for 6 years. *Mol Genet Metabol.* 2007;90:171–80.
26. Wraith JE, Beck M, Lane R, Ploeg A, Shapiro E, Xue Y, et al. Enzyme replacement therapy in patients who have mucopolysaccharidosis I and are younger than 5 years: results of a multinational study of recombinant human  $\alpha$ -L-iduronidase (laronidase). *Pediatrics.* 2007;120:e37–46.
27. Sardón O, Pardos CG, Mintegui J, Ruiz EP, Coll MJ, Chabás A, et al. Evolución de dos pacientes con Síndrome de Hurler en tratamiento con enzima recombinante humana  $\alpha$ -L-iduronidasa. *An Pediatr (Barc).* 2005;63:61–7.
28. Tokić V, Barisic I, Huzjak N, Petkovic G, Fumic K, Paschke E. Enzyme replacement therapy in two patients with an advanced severe (Hurler) phenotype of mucopolysaccharidosis I. *Eur J Pediatr.* 2007;166:727–32.
29. Brodsky L. Modern assessment of tonsils and adenoids. *Pediatr Clin North Am.* 1989;36:1551–71.
30. American Thoracic Society. Indications and standards for cardiopulmonary sleep studies. *Am Rev Respir Dis.* 1989;153:866–78.
31. American Thoracic Society. Indications and standards for cardiopulmonary sleep studies in children. *Am J Respir Crit Care Med.* 1996;153:559–68.
32. Pereira LD, Ziliotto KN. Logoaudiometria. In: Campos CAH, Costa HOO, editors. *Tratado de Otorrinolaringologia da Sociedade Brasileira de ORL.* 1st ed. São Paulo: Editora Roca; 2002. p. 490–9.
33. Jerger J. Clinical experience with impedance audiometry. *Arch Otolaryngol.* 1970;92:311–24.
34. Thomas JA, Jacobs S, Kierstein J, Van Hove J. Outcome after three years of laronidase enzyme replacement therapy in a patient with Hurler syndrome. *J Inher Metab Dis.* 2006;29:762.
35. Millington DS. Newborn screening for lysosomal storage disorders. *Clin Chem.* 2005;51:808–9.
36. Terlatto NJ, Cox GF. Can mucopolysaccharidosis type I disease severity be predicted based on a patient's genotype? A comprehensive review of the literature. *Genet Med.* 2003;5:286–94.