



Brazilian Journal of Otorhinolaryngology

ISSN: 1808-8694

revista@aborlccf.org.br

Associação Brasileira de  
Otorrinolaringologia e Cirurgia Cérvico-  
Facial  
Brasil

Karatas, Abdullah; Pehlivanoglu, Filiz; Salviz, Mehti; Kuvat, Nuray; Taylan Cebi, Isil;  
Dikmen, Burak; Sengoz, Gonul

The effects of the time of intranasal splinting on bacterial colonization, postoperative  
complications, and patient discomfort after septoplasty operations

Brazilian Journal of Otorhinolaryngology, vol. 82, núm. 6, noviembre-diciembre, 2016, pp.  
654-661

Associação Brasileira de Otorrinolaringologia e Cirurgia Cérvico-Facial  
São Paulo, Brasil

Available in: <http://www.redalyc.org/articulo.oa?id=392448357007>

- How to cite
- Complete issue
- More information about this article
- Journal's homepage in redalyc.org

redalyc.org

Scientific Information System

Network of Scientific Journals from Latin America, the Caribbean, Spain and Portugal

Non-profit academic project, developed under the open access initiative



# Brazilian Journal of OTORHINOLARYNGOLOGY

[www.bjorl.org](http://www.bjorl.org)



## ORIGINAL ARTICLE

### The effects of the time of intranasal splinting on bacterial colonization, postoperative complications, and patient discomfort after septoplasty operations<sup>☆</sup>



Abdullah Karatas<sup>a,\*</sup>, Filiz Pehlivanoglu<sup>b</sup>, Mehti Salviz<sup>a</sup>, Nuray Kuvat<sup>b</sup>,  
Isil Taylan Cebi<sup>a</sup>, Burak Dikmen<sup>a</sup>, Gonul Sengoz<sup>b</sup>

<sup>a</sup> Haseki Training and Research Hospital, Ear Nose and Throat Clinic, Istanbul, Aksaray, Turkey

<sup>b</sup> Haseki Training and Research Hospital, Infectious Diseases and Clinical Microbiology, Istanbul, Aksaray, Turkey

Received 1 June 2015; accepted 15 November 2015

Available online 6 February 2016

#### KEYWORDS

Nasal splint;  
Patient comfort;  
Septoplasty

#### Abstract

**Introduction:** The main reason for nasal tampon placement after septoplasty is to prevent post-operative hemorrhage, while the secondary purpose is internal stabilization after operations involving the cartilaginous-bony skeleton of the nose. Silicone intranasal splints are as successful as other materials in controlling postoperative hemorrhages of septal origin. The possibility of leaving the splints intranasally for extended periods helps stabilize the septum in the mid-line. However, there is nothing in the literature about how long these splints can be retained inside the nasal cavity without increasing the risk of infection, postoperative complications, and patient discomfort.

**Objective:** The current study aimed to evaluate the association between the duration of intranasal splinting and bacterial colonization, postoperative complications, and patient discomfort.

**Methods:** Patients who had undergone septoplasty were divided into three groups according to the day of removal of the silicone splints. The splints were removed on the fifth, seventh, and tenth postoperative days. The removed splints were microbiologically cultured. Early and late complications were assessed, including local and systemic infections, tissue necrosis, granuloma formation, mucosal crusting, synechia, and septal perforation. Postoperative patient discomfort was evaluated by scoring the levels of pain and nasal obstruction.

**Results:** No significant difference was found in the rate of bacterial colonization among the different groups. Decreased mucosal crusting and synechia were detected with longer usage intervals of intranasal silicone splints. Postoperative pain and nasal obstruction were also diminished by the third postoperative day.

<sup>☆</sup> Please cite this article as: Karatas A, Pehlivanoglu F, Salviz M, Kuvat N, Cebi IT, Dikmen B, et al. The effects of the time of intranasal splinting on bacterial colonization, postoperative complications, and patient discomfort after septoplasty operations. Braz J Otorhinolaryngol. 2016;82:654–61.

\* Corresponding author.

E-mail: [akrts2000@yahoo.ca](mailto:akrts2000@yahoo.ca) (A. Karatas).

**Conclusions:** Silicone splints were well tolerated by the patients and any negative effects on postoperative patient comfort were limited. In fact, prolonged splint usage intervals reduced late complications. Long-term silicone nasal splint usage is a reliable, effective, and comfortable method in patients with excessive mucosal damage and in whom long-term stabilization of the bony and cartilaginous septum is essential.

© 2016 Associação Brasileira de Otorrinolaringologia e Cirurgia Cérvico-Facial. Published by Elsevier Editora Ltda. This is an open access article under the CC BY-NC-ND license (<http://creativecommons.org/licenses/by-nc-nd/4.0/>).

## PALAVRAS-CHAVE

Splint nasal;  
Conforto do paciente;  
Septoplastia

## Efeitos do tempo de permanência de *splints* intranasais sobre a colonização bacteriana, complicações no pós-operatório e desconforto do paciente após septoplastia

### Resumo

**Introdução:** A principal razão para a colocação de tampões nasais em septoplastias é a prevenção de hemorragia pós-operatória, enquanto o objetivo secundário é a estabilização interna após cirurgias que envolvam o esqueleto cartilaginoso do nariz. Os *splints* intranasais de silicone são tão eficazes como outros materiais para o controle de hemorragias do septo no pós-operatório. A possibilidade de manter os *splints* intranasais por longos períodos ajuda a estabilizar o septo na linha média. No entanto, não há nada na literatura sobre quanto tempo esses *splints* podem ser mantidos na cavidade nasal sem aumentar o risco de infecção, complicações no pós-operatório e causar desconforto ao paciente.

**Objetivos:** O presente estudo teve como objetivo avaliar a associação entre o tempo de tamponamento com *splints* intranasais e colonização bacteriana, complicações no pós-operatório e desconforto do paciente.

**Método:** Os pacientes submetidos a septoplastia foram divididos em três grupos, de acordo com o dia da remoção dos *splints* de silicone. Os *splints* foram removidos no 5º, 7º e 10º dias de pós-operatório, e a seguir, cultivados microbiologicamente. Complicações precoces e tardias foram avaliadas, incluindo infecções locais e sistêmicas, necrose do tecido, formação de granulomas, crostas na mucosa, sinéquias e perfuração do septo. O desconforto do paciente no pós-operatório foi avaliado com o uso de pontuação dos níveis de dor e de obstrução nasal.

**Resultados:** Nenhuma diferença significativa foi encontrada na taxa de colonização bacteriana entre os diferentes grupos. Diminuições da formação de crostas na mucosa e de sinéquias foram detectadas com tempos mais longos de uso de *splints* de silicone. A dor e a obstrução nasal também diminuíram no terceiro dia de pós-operatório.

**Conclusões:** O uso de *splints* de silicone foi bem tolerado pelos pacientes, e seus efeitos negativos sobre o conforto do paciente no pós-operatório foram limitados. De fato, o tempo prolongado de uso teve um efeito redutor sobre as complicações tardias. O uso prolongado de *splint* nasal de silicone é um método confiável, eficaz e pouco desconfortável em pacientes com lesão excessiva da mucosa e naqueles cuja estabilização óssea e cartilaginosa do septo a longo prazo é essencial.

© 2016 Associação Brasileira de Otorrinolaringologia e Cirurgia Cérvico-Facial. Publicado por Elsevier Editora Ltda. Este é um artigo Open Access sob uma licença CC BY-NC-ND (<http://creativecommons.org/licenses/by-nc-nd/4.0/>).

## Introduction

Surgical interventions directed at the nasal septum are frequently applied in the daily practices of Ear, Nose, and Throat (ENT) specialists. Septal surgery for functional and esthetic purposes is commonly performed. The methods and materials used in nasal packing are numerous in septoplasty. Various materials including cotton tape, gauze, paraffin gauze, Tefla, Merocel, sponges, and silicone nasal splints have been recommended for this purpose.<sup>1</sup>

Although these materials have been employed primarily to prevent possible hemorrhage following several interventions, they are also expected to contribute to the stabilization of the nasal cartilaginous bony skeleton at the midline and promote mucosal healing.<sup>2,3</sup> Additionally, nasal packing is used to prevent synechiae or restenosis, particularly after surgery.<sup>2,3</sup> Recently, silicone nasal splints have been used after both functional interventions directed at the septum and after esthetic procedures. Nasal obstruction is less frequent when appropriate nasal lavages are performed and

silicone splints aid hemostasis as much as other materials.<sup>1,2</sup> However, the support they provide to assist in maintaining the septum in the midline and their facilitating effect on mucosal healing in cases of possible mucosal injury are the main reasons for the selection of silicone nasal splints.<sup>2-4</sup>

Recently, silicone splints have become more preferable in septum surgery compared to the other materials. Silicone splints have the advantage of being safely and comfortably retained intranasally longer than other materials. This interval can be lengthened up to 10 days in some cases. However, some local and rare systemic complications (e.g., tissue necrosis, infections, etc.) may arise during intranasal tampon applications.<sup>5-11</sup>

Unfortunately, there is no information in the literature concerning how long these splints can be retained intranasally without increasing the risk of complications. Also, studies are limited concerning the effects of splint usage intervals on patient discomfort and complications, such as mucosal crusting and synechia. The current study aimed to evaluate the association of intranasal splinting intervals with bacterial colonization, early and late complications (tissue necrosis, mucosal crusting, and synechia), and patient discomfort. Another goal was to determine the optimal intranasal retention time for silicone splints after surgery.

## Methods

### Subjects

This was a prospective randomized clinical trial. Patients who had undergone septoplasty and functional septorhinoplasty between February 2014 and September 2014 at the Haseki Training and Research Hospital were included in the study. The patients were chosen by sealed envelope and randomly assigned into one of three groups (Groups 1-3). All patients underwent a detailed examination including nasal endoscopy, anterior rhinoscopy, and computed tomography (CT) scan, if necessary, in order to exclude other sinonasal pathologies. The patients receiving operations other than septoplasty, such as turbinate surgery, sinus surgery, and revision cases, were excluded from this study. Patients who required a rhinoplasty and osteotomy were also excluded. However, patients who had a high dorsal septal deviation and required open septoplasty were admitted to the study. These patients were preoperatively equally distributed to all groups. Patients with systemic diseases or immunosuppression were also excluded. Patients who failed to follow postoperative instructions and take medications properly were excluded in the evaluation phase.

Three patient groups were created according to the removal time of the silicone splints. The splints were removed on the fifth, seventh, and tenth postoperative days in Groups 1, 2, and 3, respectively. The number of patients in Groups 1, 2, and 3 were 32, 33, and 30, respectively. Group 1 consisted of 24 male and eight female patients with a mean age of  $30.0 \pm 8.1$  years (range: 19-47 years); Group 2 consisted of 25 male and eight female patients with a mean age of  $29.7 \pm 8.1$  years (range: 19-47 years); and Group 3 consisted of 20 male and ten female patients with a mean age of  $29.0 \pm 7.14$  years (range: 18-42 years). The

mean ages of the three groups were not different from each other ( $p = 0.890$ ). All subjects were volunteers and written informed consent was obtained once the patients were fully apprised of the design, aim, and clinical implications of the study.

### Surgical procedures

All procedures were performed under general anesthesia by the same surgeon. Either an open approach or Killian's method was chosen for the septoplasty technique according to the septal pathology. Polyglactin 910 suture (Vicryl Rapide™; Ethicon - CA, United States) was used in Killian's method and polypropylene suture (Prolene®; Ethicon - CA, United States) was used in the open approach. These suture materials were only used for closing at the initial incision lines. Transseptal sutures were not used in any patients. Silicone splints with airway tubes (Doyle™ Intranasal Airway Splint; Medtronic - MN, United States) were inserted in each nasal cavity after the surgery. Preoperative intravenous antibiotic prophylaxis with sulbactam-ampicillin was administered to all patients. Postoperative oral antibiotic treatments were administered until the removal of the silicone splints, in accordance with the routine practice in this clinic. In the current study, cefdinir tablets (300 mg) were administered postoperatively two times per day. Cefdinir was preferred for its Gram-positive and Gram-negative efficacy.<sup>12-14</sup> Additionally, nasal lavage with saline solution was prescribed four times per day.

### Patient discomfort

Postoperative patient discomfort was evaluated by visual analog scale (VAS) scoring of nasal obstruction and pain. VAS scores for postoperative pain measurements (0-10; 0: no pain, 10: unacceptable pain) were noted by the patients every morning before taking analgesics from the first postoperative day until the splints were removed. Postoperative nasal obstruction was also evaluated by VAS scoring (0 to 10; 0: no obstruction, 10: full obstruction) every morning after nasal lavage.

### Complications

Complications were evaluated in two categories, which included bacterial colonization/infection related to early complications and late complications (mucosal crusting and synechia).

At the control examination, all patients were observed and evaluated for pressure tissue necrosis and local and systemic infection signs (e.g., nasal vestibular hyperemia, tenderness, purulent discharge, septal hematoma, septal abscess, fever, and general poor health in the postoperative period).

Mucosal crusting and synechia were evaluated by nasal endoscopy on the tenth and 20th days after the removal of the splints. On the tenth day nasal endoscopic inspection, crusts covering more than 25% of the nasal septum area or causing a disruption of the nasal airflow were defined as prolonged mucosal crusting. All of these analyses were

**Table 1** Culture results according to the groups.

	5th (n = 32)		7th (n = 33)		10th (n = 30)		P
	n	%	n	%	n	%	
Gram-positive	15	46.9	10	30.3	15	50.0	0.229
Gram-negative	16	50.0	18	54.5	17	56.7	0.864
Fungus	0	0.0	0	0.0	1	3.3	0.484
No growth	1	3.1	5	15.2	2	6.7	0.106
Total	32	100.0	33	100.0	30 <sup>a</sup>	100	

<sup>a</sup> Two different bacterial colonization occurred together in five patients in Group 3.

performed by the same person. The surgeon who performed the operations did not participate in this evaluation.

### Microbiological procedures

Material removed from the right nasal cavity was included in the study in all patients. Tryptic soy broth (2 mL) was poured on the splints, which were then sent to the microbiology laboratory to be incubated for 2 h at 37 °C. A 0.01 mL sample from the fluid samples containing the splints was obtained and cultivated in chocolate agar and McConkey agar. Plaques kept in the incubator were evaluated after 24 and 48 h and colony counts were performed. Bacterial identification was performed for each colony using conventional methods.

### Statistical analysis

Rate and frequency values were used in the descriptive statistics. The chi-squared test and Fischer's test (when chi-squared test conditions were not met) were used in the analysis of categorical data. SPSS 22.0 software (SPSS Inc. – Chicago, IL, United States) was used for statistical analysis.

Ethical approval for the study was obtained from the Haseki Training and Research Hospital Ethics Committee on February 5, 2014 (Protocol No. 38).

## Results

### Bacterial colonization and infection-related early complications

No significant differences between the three groups regarding bacterial colonization rates of Gram-positive and Gram-negative bacteria ( $p=0.229$ ), fungi ( $p=0.864$ ), or

other microorganisms ( $p=0.484$ ), and no growth ( $p=0.106$ ) were found (Table 1).

When Gram-negative bacterial colonization was evaluated according to the intranasal splint retention interval, the growth rate of the main pathogenic species (*Enterobacter* spp., *Escherichia coli*, and *Klebsiella* spp.) and other species were not significantly different among Groups 1–3 ( $p=0.616$ ,  $p=0.322$ ,  $p=0.582$ , and  $p=0.962$ , respectively; Table 2).

When Gram-positive bacterial colonization was evaluated according to the intranasal splint retention interval, the growth rate of methicillin-resistant *Staphylococcus epidermidis* (MRSE), methicillin sensitive *S. epidermidis* (MSSE), methicillin-resistant *Staphylococcus aureus* (MRSA), methicillin-sensitive *S. aureus* (MSSA), and other types of species were not significantly different among Groups 1–3 ( $p=0.317$ ,  $p=0.132$ ,  $p=1$ ,  $p=0.601$ , and  $p=0.108$ , respectively; Table 3).

When the staphylococci with and without methicillin-resistance were analyzed together, the growth rate of MRSE/MRSA (major pathogenic species), MSSE/MSSA (can be found in nasal flora), and other species in Groups 1–3 were not significantly different ( $p=0.239$ ,  $p=0.134$ , and  $p=0.108$ , respectively; Table 4).

All patients were observed and evaluated for infection related to early local and systemic complications (e.g., pressure tissue necrosis, nasal vestibular hyperemia, tenderness, purulent discharge, septal hematoma, abscess, fever, and general poor health). No local or systemic complications in the postoperative period were detected.

### Patient discomfort

In all groups, the mean pain VAS scores were higher in the first three days than in the other days. The mean pain

**Table 2** Distribution of the main Gram-negative pathogen bacteria among the groups.

	5th (n = 32)		7th (n = 33)		10th (n = 30)		P
	n	%	n	%	n	%	
<i>Enterobacter</i> spp.	4	12.5	4	12.1	6	20.0	0.616
<i>E. coli</i>	3	9.4	6	18.2	2	6.7	0.322
<i>Klebsiella</i> spp.	4	12.5	2	6.1	4	13.3	0.582
Others	5	15.6	6	18.2	5	16.7	0.962
Total	16	50.0	18	54.6	17	56.7	0.864

**Table 3** Distribution of Gram-positive bacteria among the groups.

	5th (n = 32)		7th (n = 33)		10th (n = 30)		p
	n	%	n	%	n	%	
MRSE	1	3.1	4	12.1	4	13.3	0.317
MSSE	8	25	3	9.1	3	10.0	0.132
MRSA	0	0	1	3.0	0	0	1
MSSA	2	6.3	1	3.0	2	6.7	0.601
Others	4	12.5	1	3.0	6	20.0	0.108
Total	15	46.9	10	30.3	15	50.0	0.229

MRSE, methicillin resistant *Staphylococcus epidermidis*; MSSE, methicillin sensitive *Staphylococcus epidermidis*; MRSA, methicillin resistant *Staphylococcus aureus*; MSSA, methicillin sensitive *Staphylococcus aureus*.

**Table 4** Distribution of Gram-positive bacteria among the groups according to the methicillin resistance.

	5th (n = 32)		7th (n = 33)		10th (n = 30)		p
	n	%	n	%	n	%	
MRSE/MRSA	1	3.1	5	15.2	4	13.3	0.239
MSSE/MSSA	10	31.3	4	12.1	5	16.7	0.134
Others	4	12.5	1	3.0	6	20.0	0.108
Total	15	46.9	10	30.3	15	50.0	0.229

MRSE, methicillin resistant *Staphylococcus epidermidis*; MSSE, methicillin sensitive *Staphylococcus epidermidis*; MRSA, methicillin resistant *Staphylococcus aureus*; MSSA, methicillin sensitive *Staphylococcus aureus*.

VAS scores decreased significantly after the third day in all groups ( $p < 0.05$ ) (Fig. 1).

In all groups, the mean nasal obstruction VAS scores were low or similar with preoperative values for all days. Therefore, it could be suggested that there was a tolerable level of nasal obstruction for the patients (Fig. 2).

### Late complications

Mucosal crusting: prolonged mucosal crusting was detected in 12 patients in Group 1, six patients in Group 2, and

two patients in Group 3. The rate of mucosal crusting was decreased with prolonged intranasal splinting intervals ( $p = 0.0105$ ; Table 5).

### Synechiae

Synechiae were found in six patients in Group 1, two patients in Group 2, and no synechiae were found in Group 3. The rate of synechia formation was significantly decreased with prolonged intranasal splinting intervals ( $p = 0.0244$ ; Table 5).

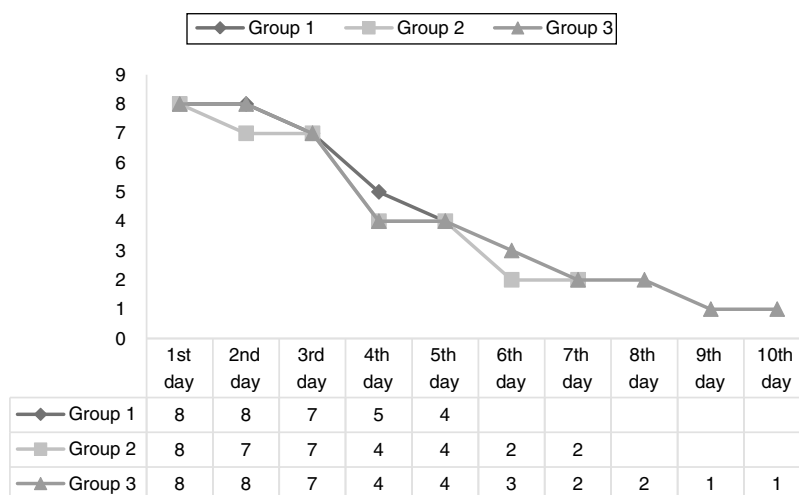**Figure 1** Postoperative pain scores in the groups.



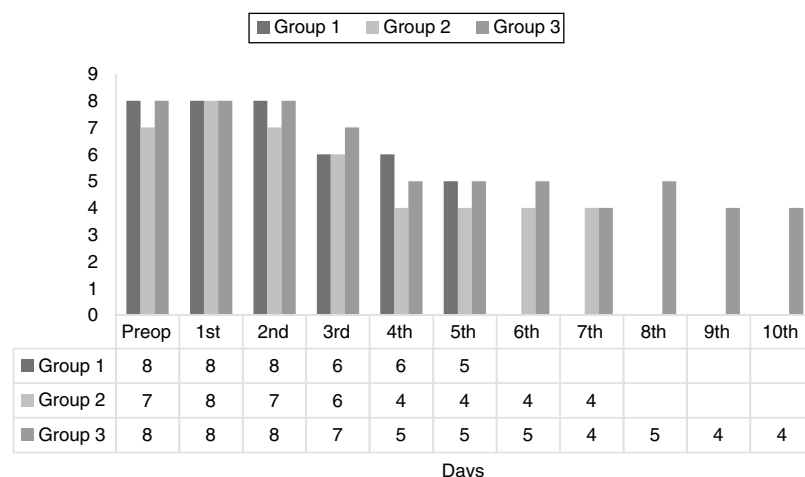

**Figure 2** Nasal obstruction scores in the groups.

**Table 5** Late complications in the groups.

	5th (n = 32)		7th (n = 33)		10th (n = 30)		p
	n	%	n	%	n	%	
Mucosal crusting	12	37.5	6	18.2	2	6.6	0.0105
Synechia	6	18.8	2	6.0	0	0.0	0.0244

## Discussion

Nasal packing methods and application intervals are variable after septoplasty operations. Several surgeons do not use any nasal packing materials, preferring transseptal sutures only. Patient discomfort and local or systemic adverse reactions due to nasal packing resulted in different applications concerning the selection of packing materials, postoperative antibiotic therapies, and the duration of nasal packing. The use of antibiotics in patients with nasal packing is controversial. Nasal packing applications have been accepted as a technique that might possibly result in local and even systemic infections including Staphylococcal Toxic Shock Syndrome (STSS).<sup>5–11</sup> Therefore, as a routine application in many clinics, oral antibiotics are continued until the tampons are removed. Recommendations for postoperative antibiotherapy are commonly found in classical textbooks.<sup>15,16</sup> However, a number of reports have been published recently in the medical literature suggesting that postoperative antibiotherapy is unnecessary after septoplasty or rhinoplasty. Georgiou et al., in their review of antibiotic prophylaxis in rhinoplasty and septoplasty, evaluated the outcomes of 11 different studies.<sup>17</sup> These studies confirmed that the risk of infection is very low in elective nasal operations and thus, routine antibiotic prophylaxis is unnecessary. Antibiotic prophylaxis has been recommended in cases of complicated revisions, in patients with a tendency to develop infection, and in patients in whom long-term nasal tampon applications are planned.<sup>17,18</sup> However, although there are published reports

not recommending postoperative antibiotic prophylaxis, many ENT specialists continue to prescribe oral antibiotics until the removal of the tampons.

In a study performed by the American Rhinology Association, the rate of antibiotic prescription of the surgeons after septoplasty was reported as 70%. The rationale for antibiotic use was reported as infection control in 60% of cases, prevention of toxic shock in 31.5% of cases, medico-legal purposes in 4.9% of cases, and preventing foul odors in 3.1% of cases.<sup>19</sup> In the current study, cefdinir tablets (300 mg) were administered postoperatively two times a day. We found that there were no changes in bacterial colonization properties due to splinting intervals and no infections were related to early complications. However, several pathogenic agents along with normal flora bacteria were isolated in the cultures (Tables 1–4). Therefore, we recommend that postoperative antibiotic prophylaxis should be prescribed until the removal of the nasal splints.

In their literature review, Weber et al. evaluated nasal packing materials (other than silicone splints) according to retention times and side effects. In their study, retention intervals for materials such as Merocel, paraffin gauze, gauze, fingerstalls, and silastic splints ranged from 24 to 72 h.<sup>20</sup> However, there has been no consensus in retention intervals of silicone nasal splints. In our study, we found that silicone nasal splints might be retained intranasally up to 10 days without increasing infection-related early complication rates.

Postoperative patient discomfort and late complications were the other two criteria which were evaluated in the

present study. In the literature, facial pain, headaches, nasal obstruction, xerostomia, and dysphagia due to nasal obstruction are major parameters in the assessment of postoperative patient discomfort.<sup>21,22</sup>

In our study, postoperative pain scores were higher in the first three days and decreased significantly after the fourth day. Splint usage intervals did not have any increasing effect on the pain scores. With the use of analgesics, pain complaints were sustained at a reasonable level.

Preoperative and postoperative nasal obstruction scores were comparable and VAS scores measured during the use of silicone splints were similar to preoperative values or lower. Therefore, nasal obstruction due to silicone nasal splints was considered acceptable. When the effect of splint usage intervals on pain and nasal obstruction scores was evaluated, long-term use of nasal splints was easily tolerated by the patients and did not have a serious negative effect on patient comfort.

Prolonged mucosal crusting and synechia are two late complications after septoplasty that can obstruct nasal airflow. We found that the longer splint usage interval resulted in decreased mucosal crusting and synechia rates. These findings correlate well with other studies suggesting that silicone splints have a positive effect on healing and epithelialization by providing the durability of nasal mucosa.<sup>2,3</sup>

## Limitations

No significant changes in bacterial colonization properties due to splint usage intervals were detected and no infection-related early complications were observed in this study. However, toxic shock syndrome (TSS) is a rare but very important systemic infection that can result from nasal packing applications (silicone splints and other materials).<sup>3-11</sup> The sample size of this study was very small for the assessment of a rare complication such as TSS; therefore, studies with larger sample sizes are needed to obtain a conclusive decision concerning STSS risk.

## Conclusion

The use of silicone splints was well tolerated by patients; negative effects on the postoperative patient comfort were limited. In fact, a prolonged splint usage time interval had a reducing effect on later complications such as mucosal crusting and synechia. Long-term silicone nasal splint usage is a reliable, effective, and comfortable method for patients with excessive mucosal damage and in whom long-term stabilization of the bony and cartilaginous septum is essential.

## Financial support

Financial support was provided by the management of the Haseki Training and Research Hospital.

## Conflicts of interest

The authors declare no conflicts of interest.

## References

1. Acioğlu E, Edizer DT, Yigit O, Onur F, Alkan Z. Nasal septal packing: which one? *Eur Arch Otorhinolaryngol.* 2012;269:1777–81.
2. Jung YG, Hong JW, Eun YG, Kim MG. Objective usefulness of thin silastic septal splints after septal surgery. *Am J Rhinol Allergy.* 2011;25:182–5.
3. Cook JA, Murrant NJ, Evans KL, Lavelle RJ. Intranasal splints and their effects on intranasal adhesions and septal stability. *Clin Otolaryngol Allied Sci.* 1992;17:24–8.
4. Asaka D, Yoshikawa M, Okushi T, Nakayama T, Matsuwaki Y, Otori N, et al. Nasal splinting using silicone plates without gauze packing following septoplasty combined with inferior turbinate surgery. *Auris Nasus Larynx.* 2012;39:53–8.
5. Márquez Moyano JA, Jiménez Luque JM, Sánchez Gutiérrez R, Rodríguez Tembleque L, Ostos Aumente P, Roldán Noguera J, et al. Toxic shock syndrome associated with nasal packing. *Acta Otorrinolaringol Esp.* 2005;56:376–8.
6. Allen ST, Liland JB, Nichols CG, Glew RH. Toxic shock syndrome associated with use of latex nasal packing. *Arch Intern Med.* 1990;150:2587–8.
7. Hull HF, Mann JM, Sands CJ, Gregg SH, Kaufman PW. Toxic shock syndrome related to nasal packing. *Arch Otolaryngol.* 1983;109:624–6.
8. Fishman G, Ophir D. Toxic shock syndrome. *Harefuah.* 1997;132:622–4.
9. Wagner R, Toback JM. Toxic shock syndrome following septoplasty using plastic septal splints. *Laryngoscope.* 1986;96:609–10.
10. Breda SD, Jacobs JB, Lebowitz AS, Tierno PM Jr. Toxic shock syndrome in nasal surgery: a physiochemical and microbiologic evaluation of MeroCel and Nugauze nasal packing. *Laryngoscope.* 1987;97:1388–91.
11. Moser N, Hood C, Ervin D. Toxic shock syndrome in a patient using bilateral silicone nasal splints. *Otolaryngol Head Neck Surg.* 1995;113:632–3.
12. Jacobsa MR, Jones RN, Giordano PA. Oral beta-lactams applied to uncomplicated infections of skin and skin structures. *Diagn Microbiol Infect Dis.* 2007;57:555–655.
13. Jonesa NR, Sadara HS. Update on the sefdinir spectrum and potency against pathogens isolated from uncomplicated skin and soft tissue infections in North America: are we evaluating the orally administered cephalosporins correctly? *Diagn Microbiol Infect Dis.* 2006;55:351–6.
14. Sadara HS, Streita JM, Fritschea TR, Jonesa RN. Potency and spectrum reevaluation of cefdinir tested against pathogens causing skin and soft tissue infections: a sample of North American isolates. *Diagn Microbiol Infect Dis.* 2004;49:283–7.
15. Richard LG, Lane FS. Nasal septoplasty and submucous resection. In: Bailey BJ, Calhaun KH, editors. *Atlas of head and neck surgery – otolaryngology*, vol. 1, 2nd ed. Philadelphia: Lippincott, PA: Williams & Wilkins; 2001. p. 462–6.
16. Habesoglu TE, Habesoglu M. Septoplasty. In: Hathiram BT, Khat-tar VS, editors. *Atlas of operative otorhinology and head neck surgery*. 1st ed. New Delhi: Jaypee Brothers Medical Publishers; 2013. p. 396–8.
17. Georgiou I, Farber N, Mendes D, Winkler E. The role of antibiotics in rhinoplasty and septoplasty: a literature review. *Rhinology.* 2008;46:267–70.
18. Dubin MR, Pletcher SD. Postoperative packing after septoplasty: is it necessary? *Otolaryngol Clin North Am.* 2009;42:279–85.
19. Rechtweg JS, Paolini RV, Belmont MJ, Wax MK. Postoperative antibiotic use of septoplasty: a survey of practice habits of the membership of the American Rhinologic Society. *Am J Rhinol.* 2001;15:315–20.



20. Weber R, Hochapfel F, Draf W. Packing and stents in endonasal surgery. *Rhinology*. 2000;38:49–62.
21. Bernardo MT, Alves S, Lima NB, Helena D, Condé A. Septoplasty with or without postoperative nasal packing? Prospective study. *Braz J Otorhinolaryngol*. 2013;79:471–4.
22. Wadhera R, Zafar N, Gulati SP, Kalra V, Ghai A. Comparative study of intranasal septal splints and nasal packs in patients undergoing nasal septal surgery. *Ear Nose Throat J*. 2014;93:396–408.