



Brazilian Journal of Otorhinolaryngology

ISSN: 1808-8694

revista@aborlccf.org.br

Associação Brasileira de
Otorrinolaringologia e Cirurgia Cérvico-
Facial
Brasil

da Rocha, Maíra; Higa Nakao, Bruno; Maccarini Manoel, Evandro; Figner Moussalem,
Guilherme; Freitas Gananca, Fernando

Vertebral artery dissection: an important differential diagnosis of vertigo
Brazilian Journal of Otorhinolaryngology, vol. 83, núm. 3, mayo-junio, 2017, pp. 367-369
Associação Brasileira de Otorrinolaringologia e Cirurgia Cérvico-Facial
São Paulo, Brasil

Available in: <http://www.redalyc.org/articulo.oa?id=392451025019>

- How to cite
- Complete issue
- More information about this article
- Journal's homepage in redalyc.org

redalyc.org

Scientific Information System

Network of Scientific Journals from Latin America, the Caribbean, Spain and Portugal

Non-profit academic project, developed under the open access initiative



Brazilian Journal of OTORHINOLARYNGOLOGY

www.bjorl.org



CASE REPORT

Vertebral artery dissection: an important differential diagnosis of vertigo[☆]



Dissecção da artéria vertebral: um importante diagnóstico diferencial de vertigem

Maíra da Rocha*, Bruno Higa Nakao, Evandro Maccarini Manoel, Guilherme Figner Moussalem, Fernando Freitas Ganança

Universidade Federal de São Paulo (UNIFESP), Departamento de Otorrinolaringologia e Cirurgia de Cabeça e Pescoço, São Paulo, SP, Brazil

Received 10 March 2015; accepted 18 August 2015

Available online 27 November 2015

Introduction

Vertebral artery dissection (VAD) is an important differential diagnosis in patients with vertigo, and can be confused with vestibular migraine. VAD can cause stroke in young patients, and its estimated incidence is 1–1.5/100,000/year.¹

Case report

SV, female, 34, reported high-intensity, stabbing left temporal headache with continuous occipital and posterior cervical radiation, which had started two days before. In the preceding day, the patient experienced disabling vertigo and vomiting that worsened with head movement. The patient went to the hospital where her condition partially improved with the use of anti-vertigo and painkiller medications. A computed tomography of her head was obtained

and was interpreted as normal and the patient was released with a presumptive diagnosis of vestibular migraine. Hours later, her problem evolved with diplopia, dysphagia, dysphonia, difficulty coughing, and oscillopsia; the patient returned and was admitted to the hospital. She had a history of hypothyroidism and migraine (eight years before, the patient suffered a pulsatile-type frontal headache in her premenstrual period, which stopped with the use of common painkiller drugs), and was taking oral contraceptives. She had no history of cervical trauma. At admission, her physical examination revealed a broad-based slow gait and left-side ptosis, enophthalmos, and miosis, with an arrhythmic pattern, and horizontal spontaneous nystagmus to the right. Cerebellar tests indicated severe dysmetria and eudiado-cokinesis. Tactile hypoesthesia in the left facial hemisphere and right hemibody were observed; this latter finding was associated with thermal hypoesthesia. No change in muscle strength was noted. Magnetic resonance angiography of the carotid and vertebral arteries was obtained, showing left vertebral artery dissection (VAD) with posterior inferior bulb infarction (Figs. 1–3). The search for autoimmune disease through autoantibody survey and for infectious diseases (human immunodeficiency virus, syphilis, and cultures) was negative. The video head impulse test suggested hypofunction with lesser lateral- and left anterior-channel gain (Fig. 4). Anticoagulation with full-dose enoxaparin was initiated during hospitalization, later replaced by warfarin,

[☆] Please cite this article as: Rocha M, Nakao BH, Manoel EM, Moussalem GF, Ganança FF. Vertebral artery dissection: an important differential diagnosis of vertigo. Braz J Otorhinolaryngol. 2017;83:367–9.

* Corresponding author.

E-mail: mairadarocha@gmail.com (M. Rocha).

Peer Review under the responsibility of Associação Brasileira de Otorrinolaringologia e Cirurgia Cérvico-Facial.

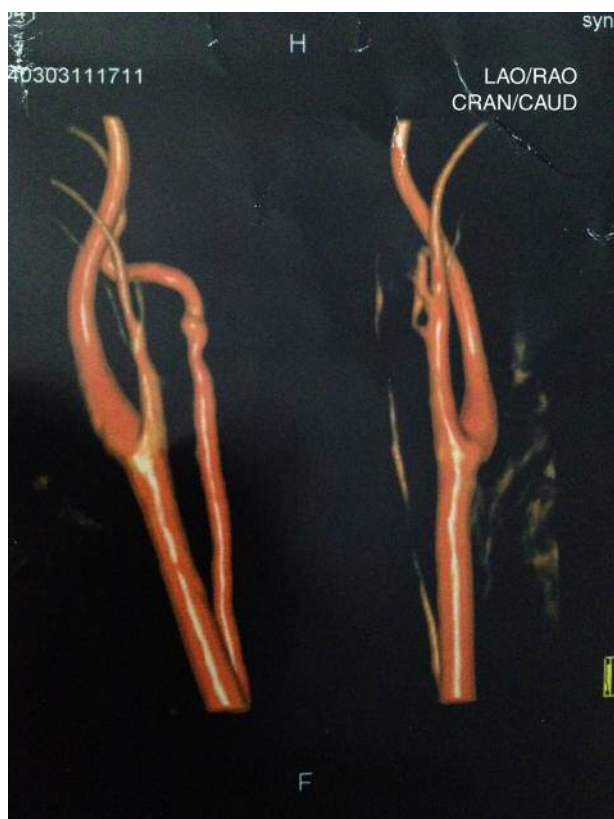

Figure 1 Angioresonance showing a filling defect of left vertebral artery, suggestive of vertebral artery dissection.

and resulted in a slow and gradual clinical improvement. The patient was discharged after 18 days of hospitalization. Three months after her hospital discharge, the patient was receiving vestibular rehabilitation and daily physical

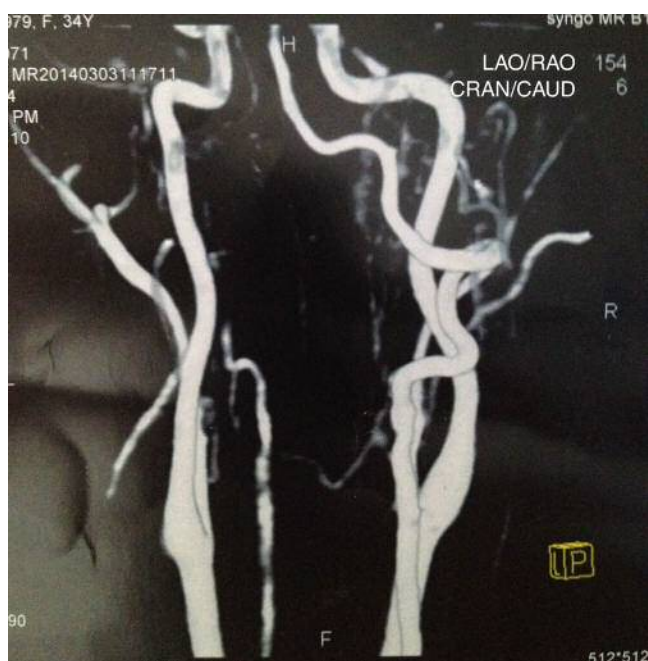

Figure 2 Angioresonance demonstrating a filling defect of left vertebral artery (posterior view).

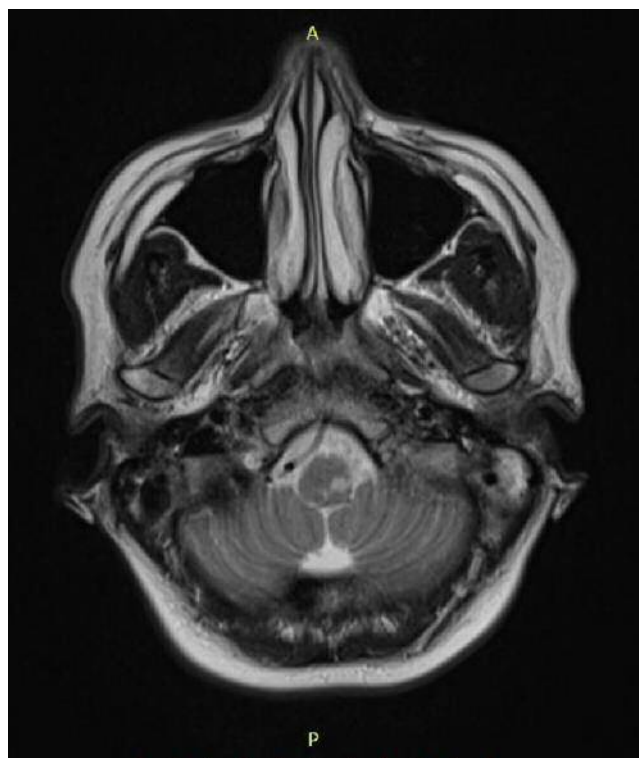

Figure 3 Axial T2-weighted magnetic resonance imaging of the brain with hyperintense signal in the posterior inferior bulb region.

therapy, with progressive improvement in motor skills. She is currently walking unassisted, but with slight imbalance.

Discussion

Connective tissue diseases and trauma are risk factors for VAD, but such occurrences are absent in most patients, requiring strong clinical suspicion for their diagnosis.¹

The association with migraine is well documented; migraine can act as a predisposing factor for nontraumatic VAD. It is postulated that repeated episodes of migraine could cause the involved arteries to become vulnerable to dissection.²

In a systematic review, vertigo was the most common symptom, present in 58% of cases of VAD, followed by headache and neck pain, which were the initial symptoms in 67% of cases.¹ The vertebral artery can nourish the cervical anterior spinal artery; an association between VAD and cervical cord ischemia has been described.³

The present case is characteristic of Wallenberg syndrome, caused by the occlusion of the posterior inferior cerebellar artery, usually as a result of VAD, in which the patient presents with dysphagia, dysphonia through involvement of the nucleus ambiguus of the vagus, vertigo, sensory changes in the face, ipsilateral Horner and cerebellar syndromes, and thermal and algic hemianesthesia of contralateral body.⁴

The treatment for VAD consists of anticoagulation, except in patients with intracranial involvement, due to the risk of subarachnoid hemorrhage. Instituted early, anticoagulation

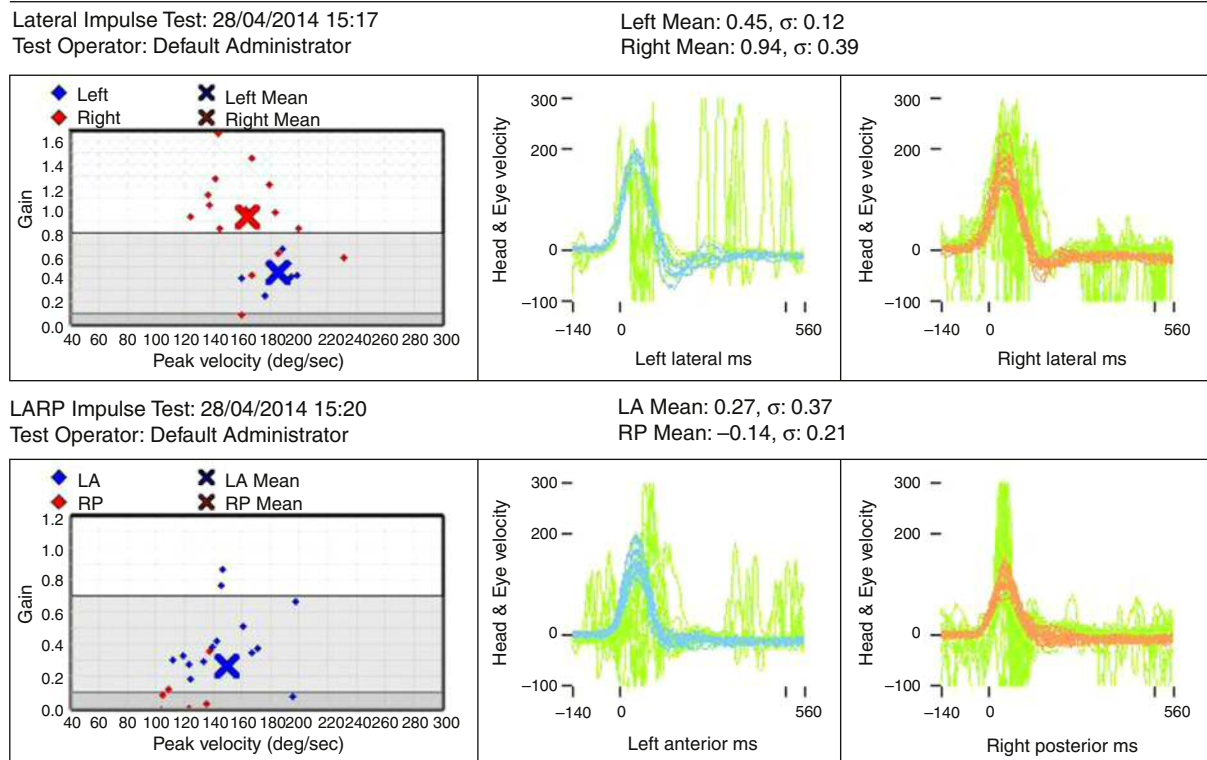

Figure 4 Video head impulse test showing decreased gain in left lateral and anterior channels. Left, left lateral channel; Right, right lateral channel; LA, left anterior channel; RP, right posterior channel.

improves the prognosis, which emphasizes the importance of early diagnosis.^{1,2} Due to possible adverse effects of anticoagulants, in many cases, preference is given to the use of antiplatelet agents.² The CADISS study was the first randomized clinical trial to compare antiplatelet *versus* anticoagulant treatment for extracranial cases of carotid and vertebral artery dissection. After three months of treatment, no differences were detected between groups regarding death or stroke.⁵

Stroke was diagnosed in 63% of cases, with the highest prevalence in patients with extracranial dissection; subarachnoid hemorrhage was observed in 10% of cases, all of them with intracranial VAD, probably due to the long course of the artery through the subarachnoid space.¹ Studying bulbar infarction, Kim et al. stated that VAD was responsible for 9.2% of the cases, and that 34.5% of these cases had been caused by large-vessel atherosclerosis, that has been blamed as the primary etiology.⁶ Most cases of VAD have a good progression, with a poor prognosis in only 10% of patients.¹

Conclusion

As this is a potentially treatable cause of stroke, VAD should be considered in patients with vertigo and craniocervical pain, even in those without risk factors. Early diagnosis is

critical for the early institution of anticoagulation to provide the best opportunity for an improved prognosis.

Conflicts of interest

The authors declare no conflicts of interest.

References

1. Gottesman RF, Sharma P, Robinson KA, Arnan M, Tsui M, Ladha K, et al. Clinical characteristics of symptomatic vertebral artery dissection. A systematic review. *Neurologist*. 2012;18:245–54.
2. Yen J-C, Chan L, Lai Y-J. Vertebral artery dissection presented as lateral medullary syndrome in a patient with migraine: a case report. *Acta Neurol Taiwan*. 2010;19:275–80.
3. Takahashi PG, Cury RG, Lopes CG, Simabukuro MM, Marchiori PE. Unilateral non traumatic vertebral artery dissection with cervical spinal cord infarction. *Arq Neuropsiquiatr*. 2012;70:162.
4. Sarrazin J-L, Toulgoat F, Benoudiba F. The lower cranial nerves: IX, X, XI, XII. *Diagn Interv Imaging*. 2013;94:1051–62.
5. CADISS trial investigators, Markus HS, Hayter E, Levi C, Feldman A, Venables G, et al. Antiplatelet treatment compared with anticoagulation treatment for cervical artery dissection (CADISS): a randomised trial. *Lancet Neurol*. 2015;14:361–7.
6. Kim K, Lee HS, Jung YH, Kim YD, Nam HS, Nam CM, et al. Mechanism of medullary infarction based on arterial territory involvement. *J Clin Neurol*. 2012;8:116–22.