



Brazilian Journal of Otorhinolaryngology

ISSN: 1808-8694

revista@aborlccf.org.br

Associação Brasileira de
Otorrinolaringologia e Cirurgia Cérvico-
Facial
Brasil

Shi Nee, Tan; Ami, Mazita; Min Han, Kong; Sabir Husin Athar, Primuharsa Putra
Postauricular neurofibroma - a rare occurrence
Brazilian Journal of Otorhinolaryngology, vol. 83, núm. 5, septiembre-octubre, 2017, pp.
600-601
Associação Brasileira de Otorrinolaringologia e Cirurgia Cérvico-Facial
São Paulo, Brasil

Available in: <http://www.redalyc.org/articulo.oa?id=392452562018>

- How to cite
- Complete issue
- More information about this article
- Journal's homepage in redalyc.org

redalyc.org

Scientific Information System

Network of Scientific Journals from Latin America, the Caribbean, Spain and Portugal

Non-profit academic project, developed under the open access initiative



Brazilian Journal of OTORHINOLARYNGOLOGY

www.bjorl.org



CASE REPORT

Postauricular neurofibroma – a rare occurrence[☆]



Neurofibroma retro-auricular – uma ocorrência rara

Tan Shi Nee^a, Mazita Ami^b, Kong Min Han^c, Primuharsa Putra Sabir Husin Athar^{d,*}

^a KPJ Healthcare University College, School of Medicine, Department of Otorhinolaryngology, Head & Neck Surgery, Selangor, Malaysia

^b KPJ Klang Specialist Hospital/KPJ Healthcare University College, Ear, Nose & Throat – Head & Neck Consultant Clinic, Selangor, Malaysia

^c University Kebangsaan Malaysia Medical Center, Department of Otorhinolaryngology, Head & Neck Surgery, Kuala Lumpur, Malaysia

^d KPJ Seremban Specialist Hospital/KPJ Healthcare University College, Ear, Nose & Throat – Head & Neck Consultant Clinic, Negeri Sembilan, Malaysia

Received 18 June 2015; accepted 14 September 2015

Available online 19 December 2015

Introduction

Neurofibromas are a type of benign tumor developed from the myelin sheath of the peripheral nervous system and frequently seen in neurofibromatosis type 1 (NF1). Neurofibroma of the head and neck regions is not uncommon.¹ There were only a few cases of isolated external ear neurofibroma without neurofibromatosis (NF) reported, as they rarely affect the external ear.¹ It is believed that neurofibromatosis is autosomal dominant; the type 1 neurofibromatosis is due to disruptive mutation of the NF1 gene, which codes for protein neurofibromin.

Case report

A 38-year-old Malay male with no comorbidity came to our otorhinolaryngology, head and neck clinic with the

complaint of a right postauricular swelling for the past two years. He was more concerned about the cosmetic disfiguring. The swelling was insidious at the onset and progressively increasing in size. It did not cause any pain. There was no history of bleeding from the swelling and no history of any such lesions in the body. No significant family history. Examination of the swelling showed presence of a single 4 cm × 5 cm mass, firm, with regular surface over the post auricular region. Subsequently, we performed a surgical removal of the mass for this patient via a postauricular approach under general anesthesia. The mass was partially adherent to the skin. After removing the excess skin which was adherent to it, the entire mass was completely excised. Histopathological report (Fig. 1) revealed that the lesion was composed of spindle-shaped cells with fusiform nuclei arranged in fascicles. No cellular atypia or necrosis seen. These histological features are suggestive of neurofibroma. Patient has an uneventful recovery, and a good cosmetic result was achieved. There is no recurrence during follow up for the past year.

Discussion

Neurofibromas are a benign neoplasm, derived from the myelin sheath of the peripheral nerve. They may occur in the presence of neurofibromatosis, a hereditary condition.²

[☆] Please cite this article as: Shi Nee T, Ami M, Min Han K, Sabir Husin Athar PP. Postauricular neurofibroma – a rare occurrence. Braz J Otorhinolaryngol. 2017;83:600–1.

* Corresponding author.

E-mail: putrani@yahoo.co.uk (P.P. Sabir Husin Athar).

Peer Review under the responsibility of Associação Brasileira de Otorrinolaringologia e Cirurgia Cérvico-Facial.

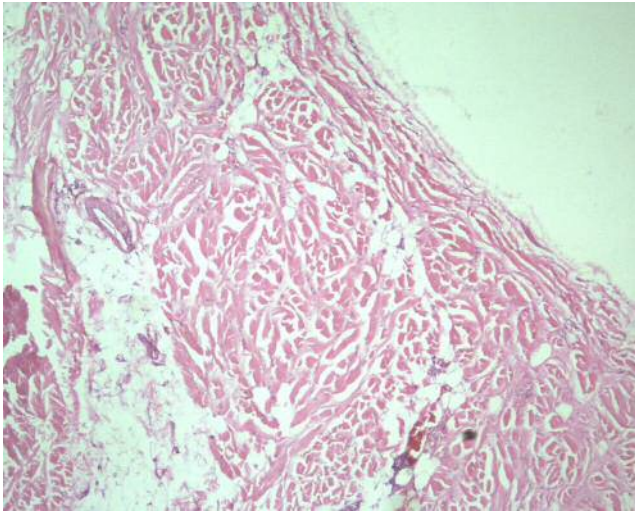

Figure 1 Microphotograph showing spindle shaped cells arranged in short fascicles, whirling and storiform pattern.

There are two types of neurofibromatosis: type 1 (NF1) and type 2 (NF2).

NF1 is an autosomal dominant type, which commonly presents with peripheral nerve sheath tumors called the neurofibromas.³ NF1 is caused by a change in a gene on the chromosome 17. NF2 usually grows into the spinal cord or brain and is caused by a change in chromosome 22. Bilateral vestibular schwannomas of the acoustic nerve and multiple meningiomas are characteristic, rarely with cutaneous manifestations.^{3,4}

There are two types of neurofibromas: dermal and plexiform. Dermal neurofibroma is also called discrete or cutaneous neurofibroma. They usually develop during adolescence and adulthood. They tend to involve the terminal nerves and may be numerous, but there is no apparent risk of malignant transformation. However, despite their benign nature, they may cause significant cosmetic problems and occasionally require removal.

Conversely, plexiform neurofibromas are usually congenital. They developed in childhood and are often extending deeply along the nerves and may involve all levels of skin, fascia, muscle, bone and even viscera. They can become very large and may cause functional impairment, with risk of malignant transformation in 6% in these tumors.^{4,5}

Change in the genetic material that causes NF1 or NF2 can be inherited from a parent, thus referred to as autosomal dominant, or may occur due to spontaneous mutation.¹ In our case report, there was no family history. Solitary lesions are not usually associated with the presence of systemic manifestations, unlike multiple lesions, which are commonly

seen in patients with NF or von Recklinghausen's disease.⁴

In our case report, the patient did not have any other features of NF1. Most tumors caused by NF require no treatment; however, when these tumors cause pain, growing rapidly, disfiguring or impairing function, they may need treatment.

Ghosh S.K et al. (2008) reported a case of neurofibroma of the external ear where he removed the entire lesion along with excess skin, and a good cosmetic result was achieved.¹

Shaïda AM et al. (2007) also reported a case of neurofibroma of the pinna in which surgical excision provided a satisfactory outcome and resulted in an excellent functional and cosmetic outcome.⁵

In our case, swelling over the postauricular region causing cosmetic deformity was the chief complaint, and we were able to obtain a satisfactory result with no recurrence on follow up for a year.

Final comments

Neurofibromas are commonly seen in a patient with a history of neurofibromatosis. In rare cases of solitary neurofibroma, depending on their size and site of lesion, complete excision is possible with any significant functional and cosmetic deformity. Here, we reported a rare case of neurofibroma, a nerve sheath tumor which presented to us with a swelling behind the ear, which caused cosmetical disfiguring. Complete excision via the postauricular approach gives a satisfactory result with no recurrence, as was achieved in our case.

Conflicts of interest

The authors declare no conflicts of interest.

References

1. Ghosh SK, Chakraborty D, Ranjan R, Barman D. Neurofibroma of the external ear – a case report. *Indian J Otolaryngol Head Neck Surg.* 2008;60:289–90.
2. Singh S, Tandon S, Lahiri A, Sharma S. Neurofibroma of the Pinna. *IJOHNS.* 2014;3:66.
3. Muir D, Neubauer D, Lim IT, Yachnis AT, Wallace MR. Tumorigenic properties of neurofibromin-deficient neurofibroma Schwann cells. *Am J Pathol.* 2001;158:501–13.
4. Wu J, Williams JP, Rizvi TA, Kordich JJ, Witte D, Meijer D, et al. Plexiform and dermal neurofibromas and pigmentation are caused by Nf1 loss in desert hedgehog-expressing cells. *Cancer Cell.* 2008;13:105–16.
5. Shaïda AM, Yung MW. Neurofibroma of the pinna. *Ear Nose Throat J.* 2007;86:36–7.