



Jornal Brasileiro de Patologia e Medicina Laboratorial

ISSN: 1676-2444

[jbpml@sbpc.org.br](mailto:jbpml@sbpc.org.br), [adagmar.andriolo@gmail.com](mailto:adagmar.andriolo@gmail.com)

Sociedade Brasileira de Patologia  
Clínica/Medicina Laboratorial

Benites Filho, Paulo R.; Pinto de Almeida, Luis G. M.; Zanis Neto, José; Pasquini, Ricardo; Bleggi-Torres, Luiz F.

Comparative study of abnormalities of central nervous system in children and adults autopsied after bone marrow transplantation

Jornal Brasileiro de Patologia e Medicina Laboratorial, vol. 43, núm. 6, diciembre, 2007, pp. 425-429

Sociedade Brasileira de Patologia Clínica/Medicina Laboratorial  
Rio de Janeiro, Brasil

Available in: <http://www.redalyc.org/articulo.oa?id=393541938006>

- How to cite
- Complete issue
- More information about this article
- Journal's homepage in [redalyc.org](http://redalyc.org)

[redalyc.org](http://redalyc.org)

Scientific Information System

Network of Scientific Journals from Latin America, the Caribbean, Spain and Portugal

Non-profit academic project, developed under the open access initiative

# Comparative study of abnormalities of central nervous system in children and adults autopsied after bone marrow transplantation

Primeira submissão em 01/06/06  
Última submissão em 23/07/07  
Aceito para publicação em 26/11/07  
Publicado em 20/12/07

*Estudo comparativo das alterações no sistema nervoso central de crianças e adultos autopsiados após transplante de medula óssea*

Paulo R. Benites Filho<sup>1</sup>; Luis G. M. Pinto de Almeida<sup>2</sup>; José Zanis Neto<sup>3</sup>; Ricardo Pasquini<sup>4</sup>; Luiz F. Bleggi-Torres<sup>5</sup>

key words	abstract
Bone marrow transplantation	Background: We compare neuropathological abnormalities in children and adults after bone marrow transplantation (BMT) by means of autopsy in the Department of Medical Pathology, Universidade Federal do Paraná (UFPR), Brazil. Methods: Autopsy reports of 180 patients were reviewed. They were divided in two groups: patients under 15 years old and those 15 or older. Age, gender, clinical diagnosis at time of BMT, survival time, neuropathological abnormalities and cause of death were analyzed. Results: In children (26.6% of total) and in the adult group (73.4% of total), the main clinical diagnoses prior to BMT were, respectively, severe aplastic anemia (31.2%) and chronic myeloid leukemia (36.3%). The mean survival time for children was 102.6 days and for adults, 185.9 days after BMT. Brain lesions were considered cause of death in 20.8% of pediatric cases and 11.3% of the adult group. Neuropathological abnormalities were morphologically similar in children and adults, with the following respectively prevalence: cerebrovascular diseases in 58.3 and 56% ( $p = 0.8655$ ), neurotoxoplasmosis in 6.2% and 3% ( $p = 0.3856$ ) and infections in 27 and 25.7% ( $p = 0.8489$ ). Conclusions: The pediatric patients had shorter survival than adults, with increasing prevalence of neurotoxoplasmosis, and brain lesions were considered cause of death in twice as many as compared to adult patients.
Brain diseases	
Autopsy	

resumo	unitermos
Introdução: Foram comparadas as anormalidades encontradas no sistema nervoso central de adultos e crianças submetidos à autópsia após transplante de medula óssea (TMO) no Departamento de Patologia Médica da Universidade Federal do Paraná (UFPR). Métodos: Relatórios das autópsias de 180 pacientes foram revistos. Foram considerados crianças os pacientes abaixo de 15 anos; adultos, aqueles com 15 ou mais. A idade, o sexo, o diagnóstico clínico na época do TMO, o tempo de sobrevivência, as anormalidades neuropatológicas e a causa da morte foram analisados. Resultados: Nas crianças (26,6% do total) e nos adultos (73,4% do total) o principal diagnóstico clínico prévio ao TMO foi, respectivamente, anemia aplásica severa (31,2%) e leucemia mieloide crônica (36,3%). O tempo médio de sobrevivência pós-TMO para crianças foi de 102,6 dias; para os adultos, 185,9. Lesões cerebrais foram consideradas causa de morte em 20,8% dos casos pediátricos e 11,3% do grupo adulto. As anormalidades neuropatológicas foram morfológicamente similares nas crianças e nos adultos e apresentaram, respectivamente, as seguintes prevalências: doenças cerebrovasculares em 58,3% e 56% ( $p = 0,8655$ ), neurotoxoplasmose em 6,2% e 3% ( $p = 0,3856$ ) e infecções em 27 e em 25,7% ( $p = 0,8489$ ). Conclusões: As crianças tiveram sobrevida menor, maior número de casos de neurotoxoplasmose e duas vezes mais lesões graves do sistema nervoso central que o grupo adulto.	Transplante de medula óssea Patologias cerebrais Autópsia

1. Medical resident at the Radiology Unit of Hospital de Clínicas, Universidade Federal do Paraná (UFPR).

2. Medical student and fellow at Programa Institucional de Bolsas de Iniciação Científica of Conselho Nacional de Desenvolvimento Científico e Tecnológico (PIBIC/CNPq), UFPR.

3. Adjunct professor at the Department of Internal Medicine, UFPR.

4. Professor and head, Bone Marrow Transplantation Unit, UFPR.

5. Professor and research fellow of CNPq, Department of Pathology, UFPR.

## Introduction

Over the past 30 years, bone marrow transplantation (BMT) as a therapeutic procedure has been used to treat several malignant diseases, genetic defects, immunodeficiency and metabolic disorders<sup>(1, 4, 6, 7, 19)</sup>. Advances in this field are due to progress in immunobiology, immunogenetics, cytotherapy regimen, and increase attention to the potential adverse late effects of this procedure<sup>(7)</sup>. Despite the benefits of BMT, the recipients are exposed to several potential sources of damage, including graft-versus-host disease and its treatment, toxic effects of preparative chemotherapy/radiation leading to opportunistic infections, interstitial pneumonia and veno-occlusive disease<sup>(1, 2, 4, 6, 7, 10, 12, 14, 19, 20, 23)</sup>.

Recent studies demonstrated neurological and neuropathological complications following BMT<sup>(4, 6, 7, 20)</sup>. Furthermore, there seems to be an age influence in survival time after BMT, besides evidence of some specific neurological complications in pediatric patients<sup>(7, 15, 21, 22)</sup>.

The authors present a comparative study of abnormalities of central nervous system in children and adults autopsied after BMT to confirm the eventual increased susceptibility of pediatric patients to develop central nervous system (CNS) lesions after BMT.

## Patients and methods

From July 1987 to June 1998, 845 patients at our institution underwent either allogeneic or autologous bone marrow transplantation. A total of 371 died and 196 were autopsied. The CNS of 180 patients was studied and their medical records were reviewed. From this amount, 177 were submitted to allogeneic BMT. These patients were divided in two groups: patients under 15 years old and those 15 or older. Age, gender, clinical diagnosis at time of BMT, survival time, neuropathological abnormalities and cause of death were analyzed.

Autopsy examination was performed and brains were removed and fixed for at least three weeks in 30% buffered formaldehyde solution. They were cut into several 1-cm thick coronal sections and tissue samples from at least 12 different areas (frontal, temporal, occipital and parietal lobes, insula, thalamus, hypothalamus, mammillary bodies, midbrain, pons, medulla oblongata, cerebellar hemisphere and vermis) were selected. Areas in the CNS, other than the above mentioned, containing any macroscopic lesion were also sampled. Tissue sections were then prepared by routine neuropathological techniques, and additional

special stains were carried out on histological sections whenever necessary. The presence of *Toxoplasma gondii* infection was confirmed by immunohistochemistry using polyclonal antibody (poAB) anti-*Toxoplasma gondii* (Biogenesis, Sandown, USA). Chi-square, Student's test and Cox-Mantel test were used for statistical analyses, and  $p < 0.05$  was defined as statistically significant.

## Results

Of the 180 autopsies performed, there were 48 children (26.6% of total), with mean age of 9.7 years, 62.5% male ( $n = 30$ ) and 37.5% ( $n = 18$ ) female. The adult group (73.4% of total) was composed of 132 patients with mean age of 28.4 years, 63.6% ( $n = 84$ ) male and 36.4% ( $n = 48$ ) female. The distribution of gender by age is shown at **Figure 1**.

In the pediatric group, severe aplastic anemia (31.2%) was the main clinical diagnosis prior to BMT, followed by Fanconi anemia (23%), acute and chronic myelogenous leukemia (10.4%), and lymphoblastic leukemia in 8% of the patients. Among adult patients, the most frequent underlying disorder included chronic myelogenous leukemia (36.3%), severe aplastic anemia (30.3%), acute myelogenous leukemia (14.3%), and myelodysplasia in 6% of the patients (**Table 1**).

Neuropathological abnormalities were found in 42 pediatric patients (87.5%) and were subarachnoid hemorrhage ( $n = 15$ ), intraparenchymal hemorrhage ( $n = 12$ ), fungal infections ( $n = 7$ ), neurotoxoplasmosis ( $n = 3$ ) and metabolic encephalopathy ( $n = 1$ ). In adults abnormalities were found in 91.6% ( $n = 121$ ) of patients and the most frequent were: subarachnoid hemorrhage ( $n = 48$ ), intraparenchymal hemorrhage ( $n = 36$ ), fungal infections ( $n = 9$ ), metabolic encephalopathy ( $n = 9$ ) and neurotoxoplasmosis ( $n = 4$ ) (**Table 2**). Furthermore, statistical analysis failed to show significant differences



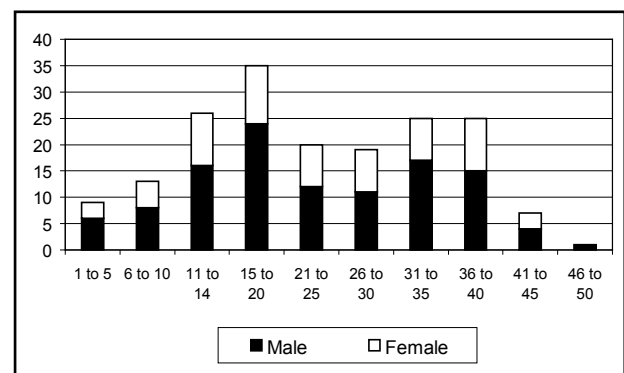

**Figure 1** – Distribution of gender by age of 180 patients

**Table 1** Clinical diagnosis prior to bone marrow transplantation

Disease	Pediatric	Adults
	Nº of patients (%)	Nº of patients (%)
Chronic myelogenous leukemia	5 (10.4)	48 (36.3)
Severe aplastic anemia	15 (31.2)	40 (30.3)
Acute myelogenous leukemia	5 (10.4)	19 (14.3)
Myelodysplasia	-	8 (6)
Fanconi anemia	11 (23)	5 (3.7)
Acute lymphocytic leukemia	4 (8.3)	5 (3.7)
Other causes	8 (16.6)	7 (5.3)
Total	48 (100)	132 (100)

**Table 2** Summary of neuropathological findings in BMT patients

Neuropathological findings	n (%)	
	Adults	Pediatric
SAH	48 (36.36)	15 (31.25)
IPH	36 (27.27)	12 (25)
Normal	11 (8.33)	6 (12.5)
FI	9 (6.81)	7 (14.58)
WE	9 (6.81)	1 (2.08)
NT	4 (3.03)	3 (6.25)
Others	15 (11.36)	4 (8.33)
Total	132 (100)	48 (100)

SAH: subarachnoid hemorrhages; IPH: intraparenchymal hemorrhages; FI: fungal infections; NT: neurotoxoplasmosis; WE: Wernicke's encephalopathy.

in fungal infections ( $p = 0.137$ ), neurotoxoplasmosis ( $p = 0.3856$ ), hemorrhage ( $p = 0.8655$ ) and bacterial infections ( $p = 0.8499$ ) in both study groups.

The mean survival time of the pediatric group after BMT was 102.6 days in comparison to 185.9 days of the adult patients ( $p = 0.0028$ ). Brain lesions were considered cause of death in 20.8% of pediatric cases and 11.3% of the adult group ( $p = 0.1417$ ).

## Discussion

BMT contributed to therapy of life-threatening hematological malignancies, bone marrow aplasias and certain genetic and metabolic disorders. However, there are broad-ranging side effects with negative consequences for the CNS. The preparatory regimens are cytotoxic, immunosuppressive and capable of damaging many

tissues, including the CNS. Delayed engraftment leads to prolonged low platelet and leukocyte counts, with risks of hemorrhage and opportunistic infections. Underlying malignant disease may not be completely eradicated by conditioning treatment and may recur despite engraftment of the new marrow<sup>(1, 2, 4, 6, 7, 10, 12, 14, 19, 20, 23)</sup>. Recent studies suggest differences among survival time, follow-up post-BMT, and neurological complications concerning pediatric patients<sup>(7, 15, 22)</sup>. In this work, we analyzed the abnormalities of CNS in children and adults autopsied after BMT, and our results might suggest an eventual increased susceptibility of pediatric patients to develop CNS lesions after this procedure.

Cerebrovascular lesions were the most prevalent finding in our groups. Subarachnoid hemorrhage was the commonest complication, followed by intraparenchymal hemorrhage. Patchell *et al.*<sup>(21)</sup> found vascular pathology in 6% of 55 autopsied patients, and in this work CNS hemorrhage was the second commonest lesion after infections. Mohrmann *et al.*<sup>(19)</sup> found 26.6% of cerebrovascular lesions in 109 patients, with a mean age of 25 years, and prevalence of subarachnoid hemorrhage (17.43%) and intraparenchymal hemorrhage (9.17%). A variety of circumstances may have contributed to the large number of hemorrhagic complications seen in our patients. Thrombocytopenia, secondary to chemotherapy, radiation, autoimmune, or drug-induced mechanisms have also been considered major risk factors for CNS bleeding post BMT<sup>(9, 12, 18-20)</sup>. Furthermore, infections and coagulopathies, with secondary liver dysfunction or disseminated intravascular coagulation, have also been correlated with bleeding disorder<sup>(19, 21)</sup>. Another contributory factor is the high prevalence of Fanconi anemia among our patients, since they are specially prone to subdural and subarachnoid hemorrhages<sup>(5)</sup>. A

possible reason for this finding is the associated vascular and endothelial fragility, particularly when they are exposed to alkylating agents<sup>(24)</sup>.

Ten cases (5.5%) of Wernickes encephalopathy (WE) were identified. The main aspects of these cases have already been discussed in a previous report<sup>(3)</sup>. WE was found in nine adult patients (6.81%) and in just one case in the pediatric group (2.08%). WE is characterized by a triad of altered mental status, ataxia and ophtalmoplegia, but its clinical course is usually oligosymptomatic<sup>(3, 13)</sup>. All patients had nonspecific clinical symptoms, until physical symptoms of severe metabolic acidosis were detected between days +13 and +37 post BMT.

CNS infections were documented in 27% of pediatric patients and 25.7% of adults ( $p = 0.8499$ ), suggesting that the immunosuppressive effects involving BMT are similar in both groups. We observed an increased prevalence of fungal infections and neurotoxoplasmosis in the pediatric group. In contrast, Kusnierz-Glaz *et al.*<sup>(15)</sup>, studying 500 patients post BMT with age ranging from 1 to 65 years, found a fourfold to fivefold higher probability of infectious complications in patients between 50 and 65 years old compared to patients between 1 and 49 years old. The main reasons for the high infection prevalence in BMT are severe neutropenia that persists for two to four weeks after the conditioning regimen and immune dysfunction due to high doses of cyclophosphamide lasting at least for four months after transplantation. Patients with severe aplastic

anemia have a higher incidence of infections than other presenting underlying diseases due to more engraftment failure, leading to longer periods of neutropenia. This could explain in part the higher incidence of infections in our pediatric group, since aplastic anemia was the most prevalent disease of this group<sup>(11)</sup>.

Toxoplasmosis is a rare but almost always fatal infection following allogeneic BMT<sup>(8)</sup>. The incidence of disseminated toxoplasmosis is 0.31 per 100 allogeneic BMT<sup>(16, 17)</sup>. In the present report, we found an incidence of 1.04 per 100 allogeneic BMT and 4.44% in autopsy. These differences could be related to different endemic regions. The usual onset of symptoms is between the second and sixth months, considered to be the immunosuppressor period among BMT patients<sup>(17)</sup>. All of our patients had clinical manifestations six months after BMT. Half of toxoplasmosis patients had aplastic anemia as underlying disease, with higher prevalence in male patients, but no statistical differences between pediatric and adult group was found ( $p = 0.3856$ ).

Due to recent advances in the treatment and prevention of bacterial and viral infections, fungal infections have become one of the major causes of morbidity and mortality in BMT patients<sup>(16)</sup>. In the present report, fungal infections were found in 8.33% ( $n = 16$ ) of the 180 analyzed brains. Furthermore, they were two times more prevalent in pediatric patients (14.58%) compared with adults (6.81%), but with no statistical significance ( $p = 0.1370$ ).

## References

1. ARMITAGE, J. O. Bone marrow transplantation. *N Engl J Med*, v. 330, n. 12, p. 827-38, 1994.
2. AUERBACH, A. D.; ROGATKO, A.; SCHRORDER-KURTH, T. M. International Fanconi Anemia Registry: relation of clinical symptoms to diepoxybutane sensitivity. *Blood*, v. 76, n. 2, p. 391-6, 1989.
3. BLEGGI-TORRES, L. F. *et al.* Iatrogenic Wernicke's encephalopathy in allogeneic bone marrow transplantation: a study of eight cases. *Bone Marrow Transplant*, v. 20, n. 5, p. 391-5, 1997.
4. BLEGGI-TORRES, L. F. *et al.* Neuropathological findings after bone marrow transplantation: an autopsy study of 180 cases. *Bone Marrow Transplant*, v. 25, n. 3, p. 301-7, 2000.
5. BLEGGI-TORRES, L. F. *et al.* Intracranial hemorrhage following bone marrow transplantation: an autopsy study of 58 patients. *Bone Marrow Transplant*, v. 29, n. 1, p. 29-32, 2002.
6. BOMBI, J. A. *et al.* Main autopsy findings in bone marrow transplantation patients. *Arch Pathol Lab Med*, v. 111, n. 2, p. 125-30, 1987.
7. BOULAD, F.; SANDS, S.; SKLAR, C. Late complication after bone marrow transplantation in children and adolescents. *Curr Probl Pediatr*, v. 28, n. 9, p. 277-97, 1998.
8. CHANDRASEKAR, P. H.; MOMIM, F. Disseminated toxoplasmosis in marrow recipients: a report of three cases and review of the literature. *Bone Marrow Transplant*, v. 19, n. 7, p. 685-9, 1997.
9. COLOSIMO, M. *et al.* Diagnosis and management of subdural haematoma complicating bone marrow transplant. *Bone Marrow Transplant*, v. 25, n. 5, p. 549-52, 2000.
10. DEEG, H. J. *et al.* Malignancies after bone marrow transplantation of aplastic anemia and Fanconi anemia: a joint Seattle and Paris analysis of results in 700 patients. *Blood*, v. 87, n. 1, p. 386-92, 1996.
11. ENGELHARD, D.; MARKS, M. I.; GOOD, R. A. Infections

- in bone marrow transplant recipients. *J Pediatrics*, v. 108, n. 3, p. 335-44, 1986.
12. GRAUS, F. *et al.* Neurologic complications of autologous and allogenic bone marrow transplantation in patients with leukemia: a comparative study. *Neurology*, v. 46, n. 4, p. 1004-9, 1996.
  13. HARPER, C. The incidence of Wernicke's encephalopathy in Australia – a neuropathological study of 131 cases. *J Neurol Neurosurg Psychiatry*, v. 46, n. 7, p. 341-5, 1983.
  14. KUPFER, G. M.; NÄF, D.; D'ANDREA, A. D. Molecular biology of Fanconi anemia. *Hematol Oncol Clin North Am*, v. 11, n. 6, p. 1045-56, 1997.
  15. KUSNIER-GLAZ, C. R. *et al.* Influence of age on the outcome of 500 autologous bone marrow transplant procedures for hematologic malignancies. *J Clin Oncol*, v. 15, n. 1, p. 18-25, 1997.
  16. MEDEIROS, B. C. *et al.* Central nervous system infections following bone marrow transplantation: an autopsy study report of 27 cases. *J Hematother Stem Cell Res*, v. 9, n. 4, p. 535-40, 2000.
  17. MEDEIROS, B. C. *et al.* Disseminated toxoplasmosis after bone marrow transplantation: report of 9 cases. *Transpl Infect Dis*, v. 3, n. 1, p. 24-8, 2001.
  18. MEHTA, J. *et al.* Early identification of patients at risk of death due to infections, hemorrhage, or graft failure after allogeneic bone marrow transplantation on the basis of the leukocyte counts. *Bone Marrow Transplant*, v. 19, n. 4, p. 349-55, 1997.
  19. MOHRMANN, R. L.; MAH, V.; VINTERS, H. V. Neuropathologic findings after bone marrow transplantation: an autopsy study. *Human Pathol*, v. 21, n. 6, p. 630-9, 1990.
  20. OPENSHAW, H.; SLATJIN, N. E. Neurological complication of bone marrow transplantation. In: FORMAN, S. J.; BLUME, K. G.; THOMAS, E. D. *Bone Marrow Transplantation*. Boston: Blackwell Scientific Inc, 1994, p. 482-96.
  21. PATCHELL, R. A. *et al.* Neurologic complications of bone marrow transplantation. *Neurology*, v. 35, n. 3, p. 300-6, 1985.
  22. PHIPPS, S. *et al.* Cognitive and academic functioning in survivors of pediatric bone marrow transplantation. *J Clin Oncol*, v. 18, n. 5, p. 1004-11, 2000.
  23. WIKLEE, T.; COYLE, K.; SHAPIRO, D. Bone marrow transplantation: today and tomorrow. *Am J Nurs*, v. 90, n. 5, p. 48-56, 1990.
  24. ZANIS NETO, J. *et al.* Bone marrow transplantation for patients with Fanconi anemia: a study of 24 cases from a single institution. *Bone Marrow Transplant*, v. 15, n. 2, p. 293-8, 1995.

#### Mailing address

Luiz Fernando Bleggi Torres  
Departamento de Patologia (Neuropatologia)  
Hospital de Clínicas – Universidade Federal do Paraná (UFPR)  
Rua General Carneiro, 181  
CEP 80060-900 – Curitiba-PR  
Tel./fax: (41) 264-1304  
e-mail: lfibt@terra.com.br