



Jornal Brasileiro de Patologia e Medicina
Laboratorial

ISSN: 1676-2444

jbpml@sbpc.org.br

Sociedade Brasileira de Patologia
Clínica/Medicina Laboratorial
Brasil

Gerson, Gunter; Bêco, Maria P. F. G.; Hirth, Carlos Gustavo; Cunha, Maria do Perpétuo
Socorro S.; Lima, Francisca Estefânia M. M.; Parente, Francisco Victor C.; Coêlho, River
A. B.

Giant retroperitoneal myelolipoma: case report and literature review

Jornal Brasileiro de Patologia e Medicina Laboratorial, vol. 51, núm. 1, enero-febrero,
2015, pp. 48-51

Sociedade Brasileira de Patologia Clínica/Medicina Laboratorial
Rio de Janeiro, Brasil

Available in: <http://www.redalyc.org/articulo.oa?id=393541986010>

- How to cite
- Complete issue
- More information about this article
- Journal's homepage in redalyc.org

redalyc.org

Scientific Information System

Network of Scientific Journals from Latin America, the Caribbean, Spain and Portugal

Non-profit academic project, developed under the open access initiative

Giant retroperitoneal myelolipoma: case report and literature review

Mielolipoma gigante em retroperitônio: relato de caso e revisão da literatura

Gunter Gerson¹; Maria P. F. G. Bêco¹; Carlos Gustavo Hirth¹; Maria do Perpétuo Socorro S. Cunha¹;
Francisca Estefânia M. M. Lima¹; Francisco Victor C. Parente¹; River A. B. Coêlho²

1. Hospital Haroldo Juaçaba/Instituto do Câncer do Ceará (HHJ/ICC). 2. Universidade Federal do Ceará (UFC).

ABSTRACT

Adrenal myelolipomas are unusual benign tumors with an average age of 60 years at onset, often associated with adrenal gland. A 63-year-old female presenting with abdominal discomfort and a large expanding mass in retroperitoneum occupying the right hemi-abdomen, with extrinsic compression of adjacent organs, underwent tumor resection. Macroscopic examination of the surgical specimen showed a large yellowish homogeneous lesion with areas of hemorrhage, covered by a thin fibrous capsule. Microscopic analysis revealed a neoplasm composed of mature adipocytes permeated by hematopoietic tissue. There was residual adrenal cortex around the lesion.

Key words: myelolipoma; retroperitoneum; tumor; adrenal.

INTRODUCTION

Myelolipomas are rare benign tumors, often associated with the adrenal gland, with an average age of 60 years at onset⁽¹⁾. Such tumors used to be incidental findings in autopsies; however, with the advent of imaging exams, such as ultrasonography, computed tomography (CT), and magnetic resonance imaging (MRI), the detection rates of these lesions have increased. Their estimated incidence in autopsies is 0.003%-0.4%^(2, 3), and they represent 7%-15% of adrenal incidentalomas⁽⁴⁾. The lesion is generally single, unilateral, and smaller than 5 cm of diameter, presenting slow growth. Yet, giant bilateral tumors have been reported^(5, 6). Although the most common affected site is the zona fasciculata of the adrenal cortex, the disease may rarely involve extra-adrenal sites⁽⁷⁾.

CASE REPORT

A 62-year-old female presented with abdominal pain and nausea, and was referred to the oncologic surgery service of

Hospital Haroldo Juaçaba/Instituto do Câncer do Ceará (HHJ/ICC), after clinical investigation and abdomen MRI. The imaging exam revealed a bulky well-defined expanding solid cystic lesion (**Figure 1**), occupying the right adrenal space and exerting significant mass effect on the right hepatic lobe, homolateral kidney and inferior vena cava (**Figure 2**). Due to the lesion size and its location in the retroperitoneum, the preoperative assessment could not exclude malignancy: the surgical approach was indicated for complete resection of the lesion. Grossly, the surgical specimen was a voluminous solid lesion of 21 × 18 × 9 cm and 2,468 g, covered by a fine translucent capsule. The sections showed a yellow compact homogeneous surface with hemorrhage foci, besides an orange yellow tissue suggestive of residual adrenal tissue around the lesion. Microscopic examination revealed a neoplasm constituted by typical mature adipocytes permeated by hematopoietic tissue containing the erythroid, myeloid and megakaryocytic lineages, with remnants of normal adrenal gland cortex at the periphery of the lesion (**Figures 3, 4 and 5**). The morphologic findings confirmed the diagnosis of giant myelolipoma of the adrenal gland. The patient was discharged on regular outpatient follow-up every six months, with no evidence of recurrence on abdominal CT scan so far.

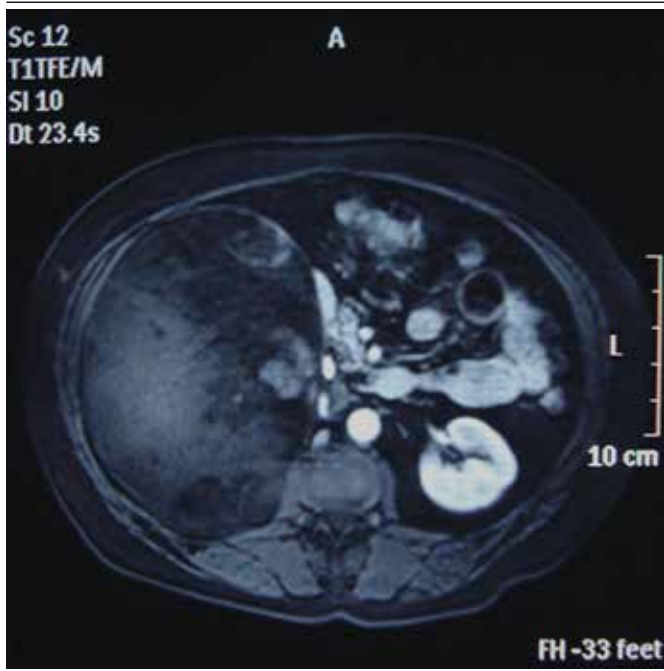

FIGURE 1 – Axial slice of abdomen MRI showing a large well-defined expanding solid cystic lesion, with areas of both hyper- and hypo-intense signal on T1 with contrast enhancement

MRI: magnetic resonance imaging; T1: spin-lattice relaxation time.

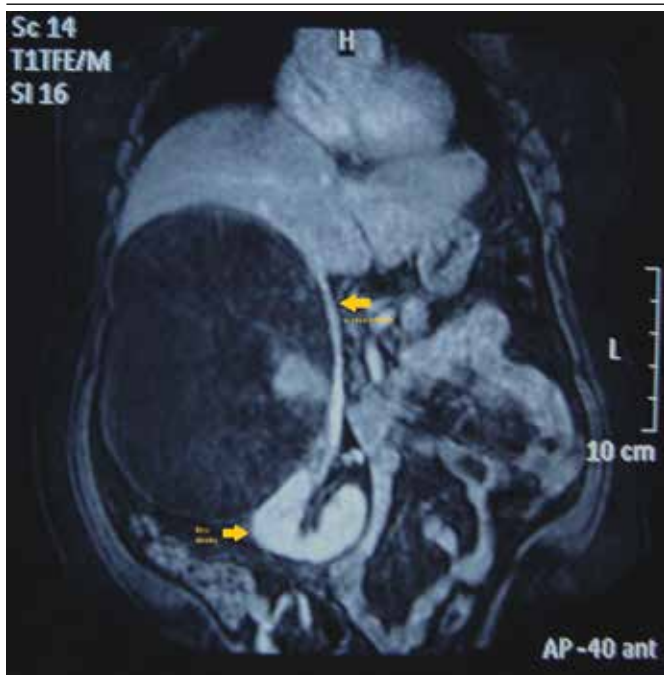

FIGURE 2 – Coronal contrast-enhanced T1-weighted abdominal MRI slice showing that the lesion occupies the adrenal area and exerts significant mass effect on the right hepatic lobe and the homolateral kidney (lower arrow), revealing hyper-intense signal in this phase. One may also notice the inferior vena cava partially compressed by the lesion (upper arrow)

MRI: magnetic resonance imaging; T1: spin-lattice relaxation time.

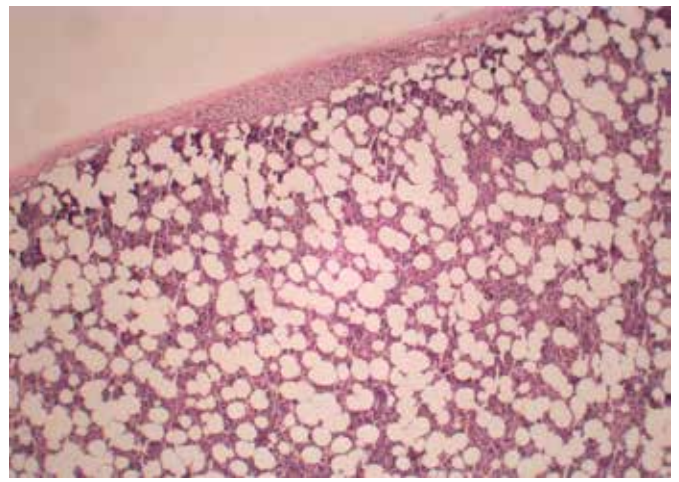

FIGURE 3 – Myelolipoma composed of mature adipose tissue and hematopoietic elements, with the presence of fibrous pseudocapsule and rim of adrenal cortex around the lesion (4x magnification)

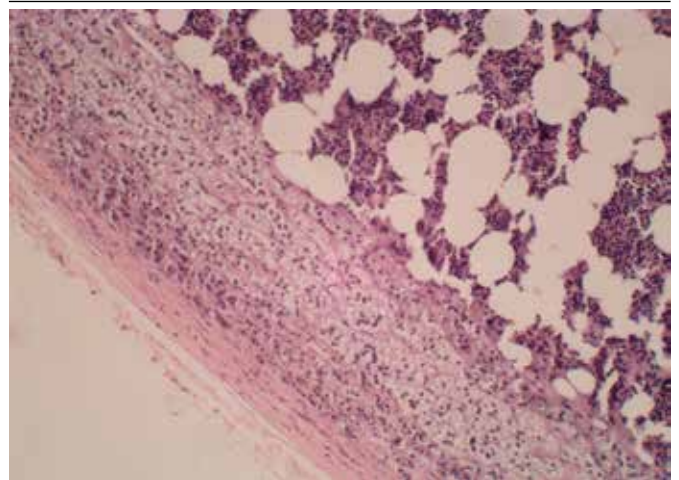

FIGURE 4 – Presence of zona fasciculata of the adrenal cortex of ordinary aspect around the lesion and fibrous pseudocapsule (20x magnification)

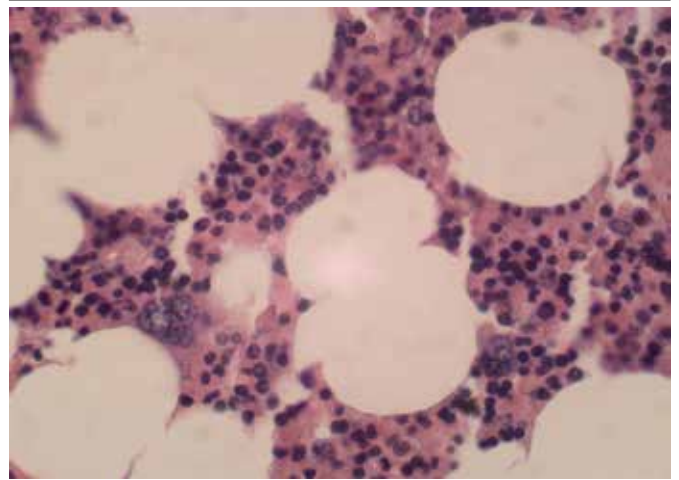

FIGURE 5 – Neoplasm formed by adipocytes and elements of the three hematopoietic lineages (erythroid, myeloid and megakaryocytic). On the left side of the image, a mature megakaryocyte stands out (40x magnification)

DISCUSSION

Myelolipomas are unusual benign tumors constituted by mature adipose tissue and hematopoietic tissue⁽⁸⁾. In 1957, Dyckman and Freedman reported the first operated case of myelolipoma⁽²⁾; in 1985, Blois and May published the first case diagnosed by CT scan and fine-needle aspiration (FNA)⁽⁹⁾.

These tumors used to be incidental findings in autopsy exams; however, with the advent of imaging exams, such as ultrasonography, CT and MRI, the detection rates of these lesions have increased. The incidence estimated in autopsies is 0.003%-0.4%^(2,3), and they account for 7%-15% of adrenal incidentalomas⁽⁴⁾. Less than 100 cases were described in the literature, where their incidence is estimated in 0.08%-0.25%^(10,11). The mean age at onset is 62 years, and the tumor affects men and women equally⁽¹⁾.

The lesions are normally unilateral and asymptomatic⁽¹²⁾, measuring around 5 cm of diameter. However, they may reach larger sizes⁽⁵⁾, as in the described case. The largest adrenal myelolipoma reported in the literature weighed approximately 6 kg⁽⁶⁾. They generally occur in zona fasciculata of the adrenal cortex, but extra-adrenal myelolipomas were found in several sites, including the presacral region, skull, mediastinum, thoracic spine, liver, stomach, spleen, mesentery, lymph nodes, retroperitoneum, testes and pelvis⁽⁷⁾.

Their etiopathogenesis is still uncertain, but different theories have been proposed, such as the development from stem cells rests, embolism of bone marrow cells, and extramedullary hematopoiesis. The most widely accepted theory is that by Meaglia and Schmidt, in 1992, which affirms that myelolipomas arise due to metaplasia of reticulo-endothelial cells of blood capillaries in the adrenal gland in response to stimuli, such as chronic stress, infection, necrosis, or inflammation^(1,3). Frequent association with obesity, type 2 diabetes mellitus, and arterial hypertension was observed⁽¹³⁾.

The most common symptom is abdominal pain, which may be attributed to intratumor hemorrhage, tumor necrosis, or compression of adjacent organs. Complications as rupture and

retroperitoneal hemorrhage are rare and occur in large tumors^(1,3). Tumors larger than 10 cm are four times more likely to bleed, thus surgical excision is necessary⁽¹⁴⁾. Adrenal myelolipomas are characteristically non-functioning and asymptomatic, but may be associated with endocrine disorders, as Addison's disease and hyperaldosteronism⁽⁵⁾, or may coexist with hyperplasia or hormone-producing adrenal gland tumors^(11, 12). Apparently, congenital adrenal hyperplasia and Cohen syndrome are the most commonly associated endocrine diseases⁽¹⁾.

The radiologic diagnosis cannot exclude malignancy. CT shows an encapsulated mass with tissue density equivalent to that of the fat tissue; therefore, the differential diagnosis between liposarcoma and myelolipoma must be established by histopathological analysis^(2, 8). Some authors recommend the conduction of CT-guided FNA to confirm the diagnosis of myelolipoma^(2, 3, 10). The aspirate is usually cellular, consisting of mature adipose tissue with many hematopoietic cells of the three hematopoietic lineages in a hemorrhagic background.

The macroscopic analysis shows, in the sections, adipose yellow tissue with rare areas of hemorrhage and residual adrenal tissue⁽¹⁵⁾. Myelolipomas are generally surrounded by a fine fibrous capsule and displace adjacent structures^(4, 9, 16). The microscopic exam reveals mature adipose tissue along with islands of elements of the three hematopoietic lineages with no maturation abnormalities⁽¹⁶⁾. In this case report, the macroscopic and microscopic findings were characteristic of myelolipoma. Lipoblasts, atypical adipocytes, mitotic activity, cellular pleomorphism, and necrosis were not observed. The residual adrenal tissue at the periphery of the lesion was composed of typical and uniform adrenal cortical cells. The frozen section procedure may also be useful to assess surgical margins, when considering the initial diagnostic possibility of malignancy at a preoperative exam.

Asymptomatic lesions smaller than 5 cm, showing no growth, could be followed-up in intervals of 1-2 years, with imaging controls. However, symptomatic lesions, those larger than 5 cm, or showing evident growth should be surgically excised⁽⁶⁾.

RESUMO

Mielolipomas são tumores benignos pouco comuns, com média de incidência de 60 anos, frequentemente associados à glândula adrenal. Relata-se caso de paciente do sexo feminino de 63 anos que apresentava quadro clínico de desconforto abdominal e volumosa formação expansiva em retroperitônio, ocupando hemiabdomen direito com compressão extrínseca de órgãos adjacentes, sendo submetida à ressecção tumoral. A análise macroscópica da peça cirúrgica mostrou volumosa lesão homogênea amarelada com áreas de hemorragia, recoberta por fina cápsula fibrosa. A análise microscópica revelou neoplasia constituída por adipócitos maduros permeados por tecido hematopoiético, notando-se cortical da suprarrenal residual na periferia da lesão.

Unitermos: mielolipoma; retroperitônio; tumor; adrenal.

REFERENCES

1. Lam KY, Lo CY. Adrenal lipomatous tumors: a 30-year clinicopathological experience at single institution. *J Clin Pathol.* 2001; 54(9): 707-12.
2. Akamatsu H, Koseki M, Nakaba H, et al. Giant adrenal myelolipoma: report of a case. *Surg Today.* 2004; 34(3): 283-5.
3. Wrightson WR, Hahm TX, Hutchinson JR, et al. Bilateral giant adrenal myelolipomas: a case report. *Am Surg.* 2002; 68(6): 588-9.
4. Chen KC, Chiang HS, Lin YH. Adrenal myelolipoma: a case report with literature review. *J Urol.* 2000; 11(4): 185-9.
5. Sakaki M, Izaki H, Fukumori T, et al. Mielolipoma gigante bilateral da glândula adrenal. *J Bras Patol Med Lab.* 2007; 43(4): 265-8.
6. Tyritzis SI, Adamakis I, Migdalis V, et al. Giant adrenal myelolipoma, a rare urological issue with increasing incidence: a case report. *Cases J.* 2009; 2: 8863.
7. Akhtar F, Ishtiaq S, Ali Z, Hassan U. Adrenal myelolipoma. *Ann Pak Inst Med Sci.* 2009; 5(4): 266-8.
8. Ares Valdes J. Adrenal myelolipoma: case report and bibliographic review. *Arch Esp Urol.* 2006; 59(1): 71-3.
9. Dell'Avanzato R, Castaldi F, Giovannini C, et al. Giant symptomatic myelolipoma of the right adrenal gland: a case report. *Chir Ital.* 2009; 61(2): 231-6.
10. Kalafatis P. Bilateral giant adrenal myelolipoma and polycystic ovarian disease. *Urol Int.* 1999; 63(2): 139-43.
11. Kalidindi RS. Bilateral giant adrenal myelolipomas. *Abdom Imaging.* 2006; 31(1): 125-7.
12. Patel VG, Babalola OA, Fortson JK, et al. Adrenal myelolipoma: report of a case and review of the literature. *Am Surg.* 2006; 72(7): 649-54.
13. Soliman HE, Zein TA, Milad MF, et al. Myelolipoma of the adrenal gland diagnosis and management. *Saudi Med J.* 2001; 22(5): 457-9.
14. McDonnell WV. Myelolipoma of adrenal. *AMA Arch Pathol.* 1956; 61(5): 416-9.
15. Lin PC, Yang FS. Bilateral giant adrenal myelolipomas a case report and literature review. *Chin J Radiol.* 2008; 33: 261-4.
16. Barman S, Mandal KC, Mukhopadhyay M. Adrenal myelolipoma: an incidental and rare benign tumor in children. *J Indian Assoc Pediatr Surg.* 2014; 19(4): 236-8.

MAILING ADDRESS

Gunter Gerson

Rua Joaquim Lima, 516, casa; Papicu; CEP: 60175-005; Fortaleza-CE, Brazil; e-mail: gunter_gerson@yahoo.com.br.