



Revista Brasileira de Parasitologia  
Veterinária

ISSN: 0103-846X

zacariascbpv@fcav.unesp.br

Colégio Brasileiro de Parasitologia  
Veterinária  
Brasil

Cerqueira da Silva, Moacir; Carmona da São Clemente, Sérgio; Picanço Júnior, José  
Antônio; Velasco Oliveira da Silva, Michele; Rodrigues Matos, Edilson  
Calypso sp. in Brachyplatystoma vaillantii trapped at the Vigia, State of Pará, Brazil  
Revista Brasileira de Parasitologia Veterinária, vol. 21, núm. 2, abril-junio, 2012, pp. 176-  
178  
Colégio Brasileiro de Parasitologia Veterinária  
Jaboticabal, Brasil

Available in: <http://www.redalyc.org/articulo.oa?id=397841484019>

- How to cite
- Complete issue
- More information about this article
- Journal's homepage in redalyc.org

redalyc.org

Scientific Information System

Network of Scientific Journals from Latin America, the Caribbean, Spain and Portugal

Non-profit academic project, developed under the open access initiative

# *Calyptospora* sp. in *Brachyplatystoma vaillantii* trapped at the Vigia, State of Pará, Brazil

*Calyptospora* sp. em *Brachyplatystoma vaillantii* capturadas no município de Vigia, Estado do Pará, Brasil

Moacir Cerqueira da Silva<sup>1\*</sup>; Sérgio Carmona da São Clemente<sup>2</sup>;  
 José Antônio Picanço Júnior<sup>3</sup>; Michele Velasco Oliveira da Silva<sup>4</sup>; Edilson Rodrigues Matos<sup>4</sup>

<sup>1</sup>Instituto da Saúde e Produção Animal, Universidade Federal Rural da Amazônia – UFRA, Belém, PA, Brasil

<sup>2</sup>Faculdade de Veterinária, Universidade Federal Fluminense – UFF, Niterói, RJ, Brasil

<sup>3</sup>Laboratório de Microscopia Eletrônica, Instituto Evandro Chagas – IEC, Belém, PA, Brasil

<sup>4</sup>Laboratório de Pesquisas Carlos Azevedo, Instituto da Saúde e Produção Animal, Universidade Federal Rural da Amazônia – UFRA, Belém, PA, Brasil

Received July 18, 2011

Accepted December 19, 2011

## Abstract

The article describes the first occurrence of hepatic coccidiosis in catfish of the species *Brachyplatystoma vaillantii*, captured in the coastal region of the Vigia city, state of Pará, Brazil, caused by species of the genus *Calyptospora*, family Calyptosporidae. Thirty specimens of piramutabas were examined where 60% were infected with liver location, featuring numerous mature and immature oocysts, grouped or isolated, with four sporocysts in pyriform shape. They were described on their morphology and dimensions of the oocysts and sporocysts, obtained from light microscopy and differential interference contrast.

**Keywords:** Coccidiosis, *Brachyplatystoma vaillantii*, *Calyptospora*, Piramutaba, liver.

## Resumo

O artigo descreve a primeira ocorrência de coccidiose hepática em bagres da espécie *Brachyplatystoma vaillantii*, capturados na região costeira do Município de Vigia, Estado do Pará, Brasil, causada por espécies do gênero *Calyptospora*, família Calyptosporidae. Foram examinados trinta exemplares de piramutabas, dos quais 60% encontravam-se parasitados com localização hepática, apresentando vários oocistos maduros e imaturos, agrupados ou isolados, com quatro esporocistos de formato piriforme. São descritas as características morfológicas e dimensões dos oocistos e esporocistos, obtidas a partir de microscopia de luz em campo claro e em contraste interferencial de fases.

**Palavras-chave:** Coccidiose, *Brachyplatystoma vaillantii*, *Calyptospora*, piramutaba, fígado.

Coccidia comprise a large group of obligate intracellular parasites frequently found in all classes of vertebrate hosts as well as in some invertebrates. Some pathogenic and parasitic forms affect mollusks and fish (MATOS et al., 2004). Indeed, coccidia are common in marine and freshwater fish including the genus *Calyptospora* (DAVIES; BALL, 1993; MOLNÁR, 2006). The family Calyptosporidae was first described in fishes by Overstreet et al. (1984) and comprises only five species: *Calyptospora funduli* (OVERSTREET et al., 1984); *C. empristica* (FOURNIE et al., 1985); *C. serrasalmi* (CHEUNG et al., 1986);

*C. tucunarensis* (BÉKÉSI; MOLNÁR, 1991), and *C. spinosa* (AZEVEDO et al., 1993).

Three species of the genus have been described parasitizing the liver of Brazilian fish: *C. serrasalmi* in *Serrasalmus niger* (CHEUNG et al., 1986), *C. tucunarensis* in *Cichla ocellaris* (BÉKÉSI; MOLNÁR, 1991), and *C. spinosa* in *Crenicichla lepidota* (AZEVEDO et al., 1993). Moreover, Bonar et al. (2006) reported the occurrence of *Calyptospora* sp. and *Dawestrema cycloancistrum* (Ancyrocephalinae) in seven juvenile specimens of fish species *Arapaima gigas* (aka pirarucu) which were exported from Manaus to the USA and became ill died four to six weeks after arrival showed lesions mainly in the liver, gills, brain, and gastrointestinal tract. Further, among the most common parasites found in the Amazon fish, Azevedo et al. (1993) found *C. spinosa* in fish of the species *Hoplosternum littorale* (aka tamoatá) and in *Crenicichla lepidota* (aka jacundá), all naturally occurring in the Amazon River basin.

\*Corresponding author: Moacir Cerqueira da Silva  
 Instituto da Saúde e Produção Animal, Universidade Federal Rural da Amazônia – UFRA, Av. Pte. Tancredo Neves, 2501, Terra Firme, CEP 66077-530, Belém, PA, Brasil  
 e-mail: moacir\_silva@oi.com.br

There is a lack of studies on ictioparasitoses in fish of high economic value such as the one contemplated by this study (Piramutaba *Brachyplatystoma vaillantii*). Such knowledge is important to correlate disease outbreaks with biotic and abiotic factors and for implementation of necessary mitigation measures to avoid or minimize the impact on fish stocks. Thus, the objective of this study was to describe the morphology of *Calyptospora* oocysts found in the liver of *B. vaillantii*, by conventional light microscopy and differential interference contrast and thereby to make an initial assessment of the coccidiosis affecting this fish from the Amazon River basin.

## Material and Methods

Thirty specimens of *B. vaillantii* weighing 380-450 g and measuring between 28.5 and 45.5 cm were captured in the estuary at the Municipality of Nazareth Vigia in the State of Pará, Brazil (00° 51' S and 48° 08' W) by fishermen and donated to this study. The specimens were necropsied following the methods described by Azevedo et al. (1993). To highlight the oocysts, sporocysts, and sporopodium contours we employed differential interference contrast (Nomarski) optics.

## Results and Discussion

In fresh preparations of the 18 *B. vaillantii* specimens found positive for liver coccidiosis and, a large amount of grouped and isolated spherical oocysts were observed (Figure 1a). In many cases, the host hepatic parenchyma was replaced by numerous groups of oocysts, distributed irregularly. Azevedo et al. (1993) found infections in which the liver of the host *C. lepidota* also held numerous groups of oocysts of *Calyptospora* sp. arranged irregularly in the liver parenchyma.

The main organ affected by *Calyptospora* sp. in the examined fish was the liver, corroborating the findings reported for *Arapaima gigas* (ALBUQUERQUE; BRASIL-SATO, 2010), *C. lepidota* (AZEVEDO et al., 1993; 1995), *C. ocellaris* (BÉKÉSI; MOLNÁR, 1991), fishes of the genus *Serrasalmus* (CASAL et al., 2007), *S. niger* (CHEUNG et al., 1986), and *Fundulus notti* (FOURNIE et al., 1985). The prevalence of infected livers disease was 60%, a finding similar to the rates reported by Azevedo et al. (1993) and Békési and Molnár (1991) in studying the infectious diseases caused by *Calyptospora* in fish species.

Morphological analysis revealed several groups of spherical oocysts, each containing four piriform sporocysts (Figure 1c), within which sporozoites and sporodiums with lateral projections were found (Figure 1b). Similar findings were reported previously by Azevedo et al. (1993) in *C. lepidota*, parasitized by *C. spinosa*. These findings are expected for the genus *Calyptospora*, which was originally shown to infect fish species by Overstreet et al. (1984).

Measurements showed that the mean diameter of oocysts was 20.8 µm, and the mean length and width of sporocysts were 8.9 and 4.15 µm, respectively. The biometric data obtained from sporulated oocysts were similar to those described by Fournie et al. (1985) regarding *C. empristica*, Duszynski et al. (1979) for *C. funduli*, Cheung et al. (1986) for *C. serrasalmi*, Békési and Molnár (1991)

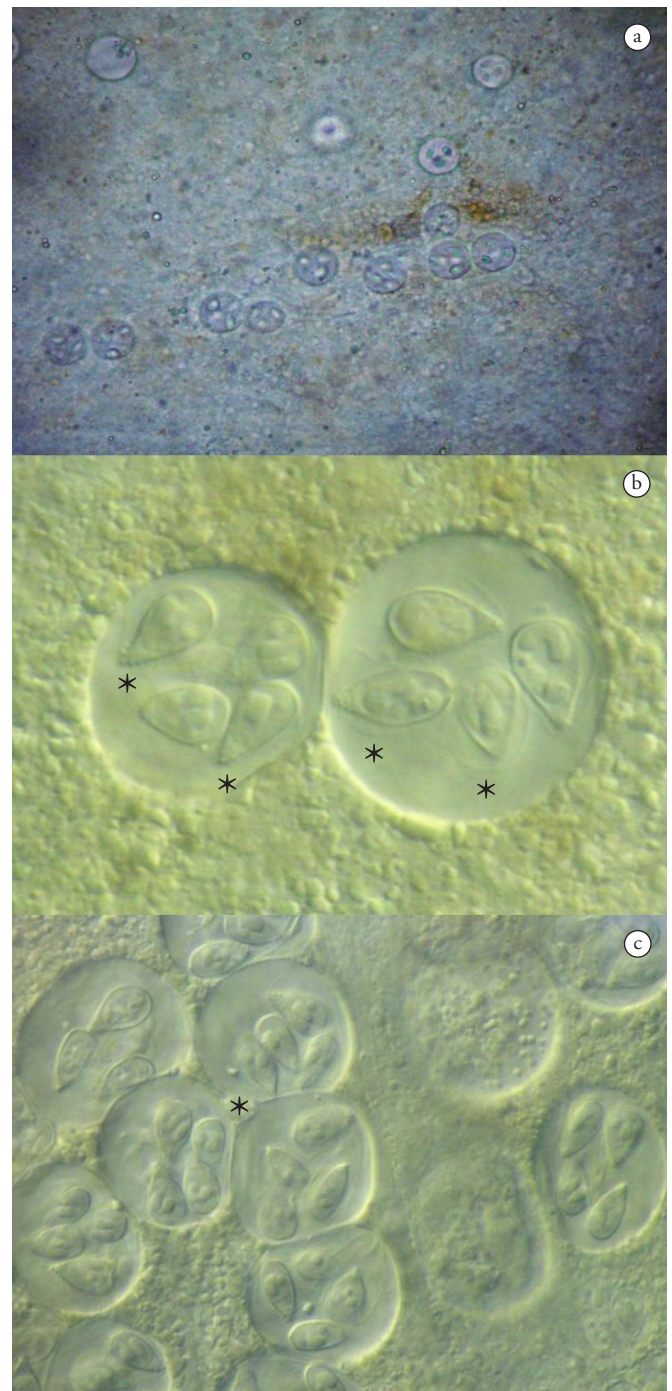

**Figure 1.** *Calyptospora* sporulated oocysts a) isolated and grouped, containing four sporocysts and distributed among liver cells of *B. vaillantii*. Fresh preparation, 400X.; b) Two sporocysts showing sporopodium with lateral projections (small arrow) and the veil (arrowheads) Nomarski, 1000X.; c) Grouped of sporulated oocysts among liver cells of *B. vaillantii* (\*). Nomarski, 1000X.

for *C. tucunarensis*, Azevedo et al. (1993) for *C. spinosa*, Bonar et al. (2006) for *Calyptospora* sp. and Albuquerque and Brasil-Sato (2010) for *Calyptospora* sp.

Table 1 shows the comparative biometric data regarding sporulated oocyst size and shape, and sporocyst length and



**Table 1.** Comparative measurements of sporulated oocysts and sporocysts of the genus *Calyptospora*.

Species	Origen	Oocyst diameter (µm)	Form	Sporocist(µm)		Reference
				Length	Width	
<i>C. empristica</i>	USA	19.6-24.5	Elliptical	7.0-9.5	4.5-7.5	Fournie et al. (1985)
<i>C. funduli</i>	USA	20.0-31.0	Ovoid	9.0-11.0	5.0-7.0	Duszynski et al. (1979)
<i>C. serrasalmi</i>	Brazil	22.0-25.0	Piriform	10.0-11.5	5.0-6.0	Cheung et al. (1986)
<i>C. tucunarensis</i>	Brasil	23.0-26.0	Racket, Elliptical body	7.2-9.1	3.5-5.0	Békési and Molnár (1991)
<i>C. spinosa</i>	Brazil	21.1-23.4	Elliptical	8.9-9.5	3.6-4.1	Azevedo et al. (1993)
<i>Calyptospora</i> sp.	Brazil	16.0-22.0	Piriform	8.0-10.0	4.5-5.0	Bonar et al. (2006)
<i>Calyptospora</i> sp.	Brazil	24.5	-	11.5	4.5	Albuquerque and Brasil-Sato (2010)
<i>Calyptospora</i> sp.	Brazil	20.8	Piriform	8.9	4.1	Current study

width, of the *Calyptospora* species described in the literature. A new morphological and structural description of *C. serrasalmi* revealed mean oocyst diameter of 25.4 µm (CASAL et al., 2007). Although the mean oocyst size found in the present study is smaller than that reported by Casal et al. (2007), it is similar to that described for *C. spinosa* by Azevedo et al. (1993). Analyses of shape and size of spocysts revealed they were similar to those reported for *C. serrasalmi* by Cheung et al. (1986) and *Calyptospora* sp. by Bonar et al. (2006), both studying Brazilian fishes.

The morphological and biometrical characteristics of the oocysts and sporocysts observed by light and Normarski microscopy, suggest that they belong to species of the genus *Calyptospora*; since coccidia oocysts of this taxonomic category are spherical and of similar size; and each contain four sporocysts. This finding corroborates the evidence reported by Azevedo et al. (1993), who noted the morphological similarity between sporocysts of *C. fundulea*, *C. empristica*, *C. serrasalmi*, and *C. tucunarensis*, also observed in this study.

## Conclusion

This study extend the occurrence of *Calyptospora* sp. for a new Neotropical host, the piramutaba *B. vaillantii*.

## Acknowledgements

This study was supported by the Coordenação de Aperfeiçoamento de Pessoal de Nível Superior pela bolsa de estudos (CAPES). We thank the Instituto Acquamazon for providing access to the fish, the Laboratório de Pesquisas Aquáticas Carlos Azevedo of the Universidade Federal Rural da Amazônia for helping with the histopathological studies, and the Laboratório de Microscopia Eletrônica do Instituto Evandro Chagas for help with Normaski optics and the Andrea Kaufmann-Zeh PhD. for revising the English translation.

## References

Albuquerque MC, Brasil-Sato MC. First report of *Calyptospora* sp. (Apicomplexa, Calyptosporidae) in forage characid fish from the Três Marias Reservoir, São Francisco Basin, Brazil. *Eur J Protistol* 2010; 46(2): 150-152. PMID:20163938.

Azevedo C, Matos P, Matos E. Morphological data of *Calyptospora spinosa* n. sp. (Apicomplexa, Calyptosporidae) parasite of *Crenicichla*

*lepidota* Heckel, 1840 (Teleostei) from Amazon River. *Eur J Protistol* 1993; 29(2): 171-175. [http://dx.doi.org/10.1016/S0932-4739\(11\)80270-1](http://dx.doi.org/10.1016/S0932-4739(11)80270-1)

Azevedo C, Matos P, Matos E. Ultrastructural data on sporogony of the coccidian parasite *Calyptospora spinosa* from the liver of the Amazonian fish, *Crenicichla lepidota* Heckel. *J Fish Dis* 1995; 18(6): 475-479. <http://dx.doi.org/10.1111/j.1365-2761.1995.tb00351.x>

Békési L, Molnár K. *Calyptospora tucunarensis* n. sp. (Apicomplexa: Sporozoa) from liver of tucunare *Cichla ocellaris* in Brazil. *Syst Parasitol* 1991; 18(2):127-132. <http://dx.doi.org/10.1007/BF00017665>

Bonar C, Poynton SL, Schulma FY, Rietcheck RL, Garner MM. Hepatic *Calyptospora* sp. (Apicomplexa) infection in a wild-born, aquarium-held clutch of juvenile arapaima *Arapaima gigas* (Osteoglossidae). *Dis Aquat Organ* 2006; 70(1-2): 81-92. PMID:16875394. <http://dx.doi.org/10.3354/dao070081>

Cheung PJ, Nigrelli RF, Ruggieri GD. *Calyptospora serrasalmi* sp. nov. (Coccidia: Calyptosporidae) from liver of the black piranha, *Serrasalmus niger* Schomburgk. *J Aquaricult Aquat Sci* 1986; 4(3): 54-57.

Casal G, Padovan I, Matos E, Padovan P, Matos P, Magalhães A, et al. Morphological and ultrastructural redescription of *Calyptospora serrasalmi* Cheung, Nigrelli & Ruggieri, 1986 (Apicomplexa: Calyptosporidae), a parasite found in two new host species of the genus *Serrasalmus*. *Braz J Morphol Sci* 2007; 24(1): 11-16.

Davies PJ, Ball SP. The biology of fish coccidia. *Adv Parasitol* 1993; 32: 293-366. [http://dx.doi.org/10.1016/S0065-308X\(08\)60210-9](http://dx.doi.org/10.1016/S0065-308X(08)60210-9)

Duszynski DW, Solangi MA, Overstreet RM. A new and unusual eimerian (Protozoa: Eimeriidae) from the kiver of the Gulf killifish, *Fundulus grandis*. *J Wildl Dis* 1979; 15: 543-552. PMID:522224.

Fournie JW, Hawkins WE, Overstreet RM. *Calyptospora empristica* n. sp. (Eimeriorina: Calyptosporidae) from the liver of the starhead topminnow, *Fundulus notti*. *J Eukaryot Microbiol* 1985; 32(3): 542-547. <http://dx.doi.org/10.1111/j.1550-7408.1985.tb04058.x>

Matos E, Casal PM, Corral L, Azevedo C. Microrganismos parasitos de animais aquáticos da Amazônia. In: Ranzani-Paiva MJ, Takemoto RM, Lizana MAP. *Sanidade de organismos aquáticos*. São Paulo: Varela; 2004. p. 159-178.

Molnár K. Phylum Apicomplexa. In: Woo PTK. *Fish Diseases and disorders: protozoan and metazoan infections*. Cambridge: Cabi Publishing; 2006. p. 183-204.

Overstreet RM, Hawkins WE, Fournie JW. The coccidian genus *Calyptospora* n. g. and Family Calyptosporidae n. fam. (Apicomplexa), with members infecting primarily fishes. *J Eukaryot Microbiol* 1984; 31(2): 332-339. <http://dx.doi.org/10.1111/j.1550-7408.1984.tb02972.x>