



Revista Brasileira de Parasitologia
Veterinária

ISSN: 0103-846X

zacariascbpv@fcav.unesp.br

Colégio Brasileiro de Parasitologia
Veterinária
Brasil

Mendes Pupio Maia, Leticia; de Mello Figueiredo Cerqueira, Aloysio; de Barros Macieira, Daniel; Moreira de Souza, Aline; Santos Moreira, Namir; Vieira da Silva, Adrianna; Belle Messick, Joanne; Fernandes Ferreira, Renata; Pereira Almosny, Nádia Regina
Cyttauxzoon felis and 'Candidatus Mycoplasma haemominutum' coinfection in a Brazilian domestic cat (*Felis catus*)

Revista Brasileira de Parasitologia Veterinária, vol. 22, núm. 2, abril-junio, 2013, pp. 289-291

Colégio Brasileiro de Parasitologia Veterinária
Jaboticabal, Brasil

Available in: <http://www.redalyc.org/articulo.oa?id=397841488019>

- How to cite
- Complete issue
- More information about this article
- Journal's homepage in redalyc.org

redalyc.org

Scientific Information System

Network of Scientific Journals from Latin America, the Caribbean, Spain and Portugal

Non-profit academic project, developed under the open access initiative

Cytauxzoon felis and ‘*Candidatus* *Mycoplasma haemominutum*’ coinfection in a Brazilian domestic cat (*Felis catus*)

Co-infecção por *Cytauxzoon felis* e ‘*Candidatus* *Mycoplasma haemominutum*’ em um gato doméstico (*Felis catus*) no Brasil

Leticia Mendes Pupio Maia¹; Aloysio de Mello Figueiredo Cerqueira²; Daniel de Barros Macieira¹; Aline Moreira de Souza¹; Namir Santos Moreira¹; Adrianna Vieira da Silva³; Joanne Belle Messick⁴; Renata Fernandes Ferreira¹; Nádia Regina Pereira Almosny^{1*}

¹Departamento de Patologia e Clínica Veterinária, Faculdade de Veterinária, Universidade Federal Fluminense – UFF, Niterói, RJ, Brasil

²Departamento de Microbiologia e Parasitologia, Instituto Biomédico, Universidade Federal Fluminense – UFF, Niterói, RJ, Brasil

³VetLab Análises Clínicas Veterinárias, Petrópolis, RJ, Brasil

⁴Department of Comparative Pathobiology, School of Veterinary Medicine, Purdue University, West Lafayette, IN, USA

Received May 22, 2012

Accepted December 21, 2012

Abstract

This article describes the first detection of *Cytauxzoon felis*, using molecular techniques, in a naturally infected domestic cat from Brazil, South America. Coinfection with ‘*Candidatus* *Mycoplasma haemominutum*’ was also found. The molecular identification of the piroplasmid species was performed by Polymerase Chain Reaction (PCR) and sequencing analysis. A 284 pb fragment of the gene encoding the 18S ribosomal RNA region was amplified and showed 99% identity with other *C. felis* strains from North America. In addition, PCR-RFLP (restriction fragment length polymorphism) analysis, which amplifies a 595 bp fragment of the gene encoding 16S ribosomal RNA of some bacterial species, identified the co-infecting species as ‘*Candidatus* *M. haemominutum*’.

Keywords: Cytauxzoonosis, hemoplasmosis, PCR, sequencing, feline.

Resumo

Este artigo descreve a primeira detecção de *Cytauxzoon felis* em um gato doméstico naturalmente infectado no Brasil, América do Sul, através de técnicas moleculares. Também foi encontrada co-infecção com ‘*Candidatus* *Mycoplasma haemominutum*’. A detecção molecular da espécie do piroplasmídeo foi realizada através da reação em cadeia pela polimerase (PCR) e sequenciamento. Um fragmento de 284 pb do gene codificador da região 18S do RNA ribossomal do parasito foi sequenciada e mostrou 99% de identidade com outros isolados de *C. felis* da América do Norte. Ademais, através da análise por meio de PCR-RFLP (Polimorfismo no comprimento de fragmentos de restrição), que amplifica um fragmento de 595 pb do gene codificador da porção 16 do RNA ribossomal de algumas espécies de bactérias, concluiu-se que a espécie com-infectante era ‘*Candidatus* *M. haemominutum*’.

Palavras-chave: Cytauxzoonose, hemoplasmoze, PCR, sequenciamento, felino.

Cytauxzoon felis, a protozoan parasite that infects domestic and wild felids, was first reported in domestic cats from the United States of America (the USA) in the mid-seventies (WAGNER, 1976). In the USA, bobcats (*Lynx rufus*) are the natural reservoir hosts for this parasite with high prevalence, but other felids such as Florida panthers (*Puma concolor coryi*) and domestic cats may also maintain long-term parasitemias and serve as reservoir hosts

(SHOCK et al., 2011). Two tick species, *Dermacentor variabilis* and *Amblyomma americanum*, are the only known vectors for *C. felis* in the USA (REICHARD et al., 2009).

In Brazil, natural *Cytauxzoon* sp. infections have been confirmed by molecular techniques in wild/exotic felids (PEIXOTO et al., 2007; ANDRÉ et al., 2009; FILONI et al., 2012), but few studies regarding natural cytauxzoonosis in domestic cats were solely based on the identification of parasites on blood smears (MENDES-DE-ALMEIDA et al., 2007).

This article describes the first report of *C. felis* natural infection in a domestic cat in Brazil, South America, using molecular techniques (PCR and sequencing analysis). Furthermore, the

*Corresponding author: Nádia Regina Pereira Almosny
 Departamento de Patologia e Clínica Veterinária, Faculdade de Veterinária,
 Universidade Federal Fluminense – UFF, Rua Vital Brazil Filho, 64,
 Santa Rosa, CEP 24230-340, Niterói, RJ, Brasil
 e-mail: almosny@vm.uff.br

occurrence of '*Candidatus Mycoplasma haemominutum*' co-infection was also confirmed by PCR-RFLP (restriction fragment length polymorphism) analysis.

A 5-year-old crossbred domestic cat was taken to a veterinary practice in the municipality of Areal, State of Rio de Janeiro, Brazil, presenting dehydration, vomiting, prostration and anorexia. At the time of admission, blood samples were collected for hematological and serum biochemical analyses: alanine aminotransferase (ALT), aspartate aminotransferase (AST), and Blood Urea Nitrogen (BUN). The animal was also tested for the presence of Feline Immunodeficiency Virus (FIV) antibodies and Feline Leukemia Virus (FeLV) infection using a commercial ELISA kit (Snap FIV Antibody/FeLV Antigen Combo; IDEXX Laboratories, Westbrook, ME, USA). Despite supportive therapy and antibiotics treatment (doxycycline 5 mg/kg, given by oral route every 12 hours), the animal died four days after the onset of symptoms.

Laboratorial findings consisted of neutrophilia with a mild left shift, severe lymphopenia, thrombocytopenia, and increased ALT, AST activities and BUN concentration. Piroplasms within erythrocytes, reactive monocytes and platelet clumps were observed during Giemsa-stained blood smear evaluation. The cat tested negative for both FIV antibodies and FeLV antigen (Snap FIV antibody/FeLV antigen Combo, Idexx Laboratories, Westbrook, ME, USA).

Genomic DNA was extracted from the cat's blood sample using a commercial kit (Illustra Blood Genomic Prep Mini Spin Kit, GE Healthcare, Piscataway, NJ, USA) according to the instructions provided by the manufacturer. Polymerase Chain Reaction (PCR) was performed with primer pair specific for *C. felis* 18S rRNA gene, as previously described by Birkenheuer et al. (2006). Both positive (known positive sample gently provided by Dr. Aivaldo Henrique da Fonseca, UFRRJ, RJ, Brazil) and negative (Ultra-Pure DNase/RNase-Free Distilled Water, Invitrogen, Carlsbad, CA, USA) controls were used in each set of reactions. The 284 bp DNA fragment was purified using the PureLink PCR Purification Kit (Invitrogen, Carlsbad, CA, USA) and subjected to direct sequencing in both directions. Alignment and sequence analysis were performed using the BioEdit Sequence Alignment Editor 7.0.1 (<http://mbio.ncsu.edu/BioEdit/bioedit.html>), and the sequence (GenBank Access number JX393072) was compared with different *Cytauxzoon* spp. sequences available in the GenBank (<http://www.ncbi.nlm.nih.gov/genbank/>). The alignment of this sequence with other isolates of *C. felis* from North America (AF399930, AY679105, and AY531524) and a captive felid from Brazil (GU903911) showed 99% nt identity.

A second PCR was performed targeting *Mycoplasma* spp. 16S rRNA, according to Criado-Fornelio et al. (2003), which amplifies a 618 bp product for '*Candidatus M. haemominutum*'. RFLP assay with *EcoRI* endonuclease was performed and the two fragments obtained (269 and 349 bp) were consistent with '*Candidatus M. haemominutum*' infection (Figure 1). Known positive samples containing DNA obtained from *M. haemofelis* and '*Candidatus M. haemominutum*' (kindly provided by Dr. Ana Márcia de Sá Guimarães, Purdue University, West Lafayette, IN, USA), and negative – water (Ultra-Pure DNase/RNase-Free Distilled Water, Invitrogen, Carlsbad, CA, USA) controls were also used.

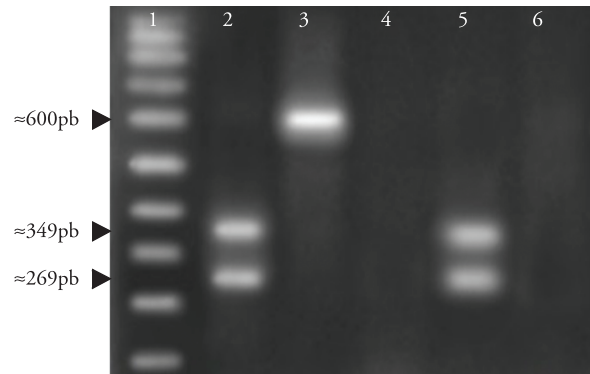

Figure 1. Agarose gel analysis of PCR for hemoplasmas 16S rRNA gene combined with *EcoRI* digestion results. Line 1 – Molecular weight marker (100 bp ladder; BioTools, Madrid, Spain); line 2 – '*Candidatus Mycoplasma haemominutum*' positive control; line 3 – *M. haemofelis* positive control; line 4 – Hemoplasma negative control; line 5 – '*Candidatus M. haemominutum*' positive sample; line 6 – Negative sample.

This is the first report of *C. felis* and '*Candidatus M. haemominutum*' natural coinfection in a domestic cat in Brazil. *Cytauxzoon felis* may cause hematological and clinical chemistry changes in infected cats, according to Meinkoth and Kocan (2005), and some of these changes (neutrophilia, lymphopenia, thrombocytopenia, increased ALT and AST activities and BUN concentration) were observed herein. '*Candidatus Mycoplasma haemominutum*' is a hemotrophic bacterial species that can induce anemia in cats – both alone or in combination with other pathogens (BIONDO et al., 2009; SANTOS et al., 2009). In this case, although anemia was not described, the association of both vector-borne organisms may have contributed to the aggravation of the clinical and hematological alterations that resulted in the fatal outcome.

The diagnosis of a domestic cat positive for *C. felis* DNA represents the first report of such infection under natural conditions confirmed by molecular techniques in South America. In Brazil, future research efforts using molecular techniques are needed to study these protozoa natural host(s), vector(s) and pathogenicity.

In addition, infections caused by both *C. felis* and hemoplasmas should be screened when there is suspicion of blood parasites in Brazilian domestic cats.

Acknowledgements

The authors are grateful to FAPERJ, CAPES and CNPq for the financial support. We also acknowledge Dr. Aivaldo da Fonseca (Universidade Federal Rural do Rio de Janeiro – Seropédica - RJ - Brazil) for providing *Cytauxzoon felis* positive control and Dr. Ana Márcia de Sá Guimarães (Purdue University – West Lafayette - IN – USA) for the hemoplasma positive controls.

References

- André MR, Adania CH, Machado RZ, Allegratti SM, Felipe PAN, Silva KF, et al. Molecular detection of *Cytauxzoon* spp. in asymptomatic Brazilian wild captive felids. *J Wild Dis* 2009; 45(1): 234-237. PMID:19204356.

- Biondo AW, Dos Santos AP, Guimarães AMS, Vieira RFC, Vidotto O, Macieira DB, et al. A review of the occurrence of hemoplasmas (hemotrophic mycoplasmas) in Brazil. *Rev Bras Parasitol Vet* 2009; 18(3): 1-7. PMID:19772768. <http://dx.doi.org/10.4322/rbpv.01803001>
- Birkenheuer AJ, Marr H, Alleman AR, Levy MG, Breitschwerdt EB. Development and evaluation of a PCR assay for the detection of *Cytauxzoon felis* DNA in feline blood samples. *Vet Parasitol* 2006; 137(1-2): 144-149. PMID:16417970. <http://dx.doi.org/10.1016/j.vetpar.2005.12.007>
- Criado-Fornelio A, Martinez-Marcos A, Buling-Saraña A, Barba-Carretero JC. Presence of *Mycoplasma haemofelis*, *Mycoplasma haemominutum* and piroplasmids in cats from southern Europe: a molecular study. *Vet Microbiol* 2003; 93(4): 307-317. [http://dx.doi.org/10.1016/S0378-1135\(03\)00044-0](http://dx.doi.org/10.1016/S0378-1135(03)00044-0)
- Filoni C, Catão-Dias JL, Cattori V, Willi B, Meli ML, Ramiro Corrêa SH, et al. Surveillance using serological and molecular methods for the detection of infectious agents in captive Brazilian neotropic and exotic felids. *J Vet Diagn Invest* 2012; 24(1): 166-173. PMID:21908268. <http://dx.doi.org/10.1177/1040638711407684>
- Meinkoth JH, Kocan AA. Feline cytauxzoonosis. *Vet Clin North Am Small Anim Pract* 2005; 35(1): 89-101. PMID:15627629. <http://dx.doi.org/10.1016/j.cvsm.2004.08.003>
- Mendes-de-Almeida F, Labarthe N, Guerrero J, Faria MC, Branco AS, Pereira CD, et al. Follow-up of the health conditions of an urban colony of free-roaming cats (*Felis catus* Linnaeus, 1758) in the city of Rio de Janeiro, Brazil. *Vet Parasitol* 2007; 147(1-2): 9-15. PMID:17481822. <http://dx.doi.org/10.1016/j.vetpar.2007.03.035>
- Peixoto PV, Soares CO, Scofield A, Santiago CD, Franca TN, Barros SS. Fatal cytauxzoonosis in captive-reared lions in Brazil. *Vet Parasitol* 2007; 145(3-4): 383-387. PMID:17306459. <http://dx.doi.org/10.1016/j.vetpar.2006.12.023>
- Reichard MV, Meinkoth JH, Edwards AC, Snider TA, Kocan KM, Blouin EF, et al. Transmission of *Cytauxzoon felis* to a domestic cat by *Amblyomma americanum*. *Vet Parasitol* 2009; 161(1-2): 110-115. PMID:19168288. <http://dx.doi.org/10.1016/j.vetpar.2008.12.016>
- Santos AP, Messick JB, Biondo AW, Oliveira ST, Pedralli V, Lasta CS, et al. Design, optimization, and application of a conventional PCR assay with an internal control for detection of 'Candidatus Mycoplasma turicensis' 16S rDNA in domestic cats from Brazil. *Vet Clin Pathol* 2009; 38(4): 443-452. PMID:19548972. <http://dx.doi.org/10.1111/j.1939-165X.2009.00158.x>
- Shock BC, Murphy SM, Patton LL, Shock PM, Olfenbuttel C, Beringer J, et al. Distribution and prevalence of *Cytauxzoon felis* in bobcats (*Lynx rufus*), the natural reservoir, and other wild felids in thirteen states. *Vet Parasitol* 2011; 175(3-4): 325-330. PMID:21071149. <http://dx.doi.org/10.1016/j.vetpar.2010.10.009>
- Wagner JE. A fatal cytauxzoonosis-like disease in cats. *J Am Vet Med Assoc* 1976; 168(7): 585-588. PMID:818065.